



Unexpected Favorable Outcome to PD-1 Antibody Plus Lenvatinib in a Patient With Recurrent Intestinal Follicular Dendritic Cell Sarcoma: A Case Report and Literature Review

Yanna Lei¹, Sha Zhao² and Ming Jiang^{1*}

¹ Center of Medical Oncology, West China Hospital, Sichuan University, Chengdu, China, ² Department of Pathology, West China Hospital, Sichuan University, Chengdu, China

OPEN ACCESS

Edited by:

Carlo Gabriele Tocchetti, University of Naples Federico II, Italy

Reviewed by:

Vishal Jindal, Beaumont Health, United States Stefania Napolitano, University of Campania Luigi Vanvitelli, Italv

> *Correspondence: Ming Jiang m18980605799@163.com

Specialty section:

This article was submitted to Cancer Immunity and Immunotherapy, a section of the journal Frontiers in Immunology

Received: 14 January 2021 Accepted: 23 August 2021 Published: 08 September 2021

Citation:

Lei Y, Zhao S and Jiang M (2021) Unexpected Favorable Outcome to PD-1 Antibody Plus Lenvatinib in a Patient With Recurrent Intestinal Follicular Dendritic Cell Sarcoma: A Case Report and Literature Review. Front. Immunol. 12:653319. doi: 10.3389/fimmu.2021.653319 **Background:** Follicular dendritic cell sarcoma (FDCS) is an uncommon malignant cancer, and there is no standard treatment to date. Resection followed by adjuvant chemotherapy or radiation is considered the most commonly used strategy for treatment. However, the treatment for patients who have progressed after systemic treatment is more controversial.

Case summary: In this case report, we describe a 57-year-old man with primary small intestine FDCS where surgery and second-line systemic chemotherapy failed. After disease progression (PD), the patient received sintilimab plus lenvatinib as third-line treatment and achieved a progression-free survival (PFS) with 7 months.

Conclusion: This is the first report of a FDCS patient treated with immune checkpoint inhibitors (ICIs) and antiangiogenic agents, sintilimab and lenvatinib, as third-line therapy. Our case provides a potential therapeutic option for patients with FDCS who progressed after multiline therapy.

Keywords: follicular dendritic cell sarcoma, immune checkpoint inhibitor, sintilimab, lenvatinib, antiangiogenesis

INTRODUCTION

Follicular dendritic cell sarcoma (FDCS) is a rare hematologic cancer that usually arises in lymph nodes and in extranodal sites, including liver, lung and head-and-neck soft tissue (1). Fewer than 1000 cases have been reported in the literature, and very few cases of primary small intestinal FDCS have been described thus far (2).

The combination of ICI and antiangiogenic therapy results in dramatic tumor reduction in several solid cancers, such as hepatocellular carcinoma (3) and renal cell cancer (4). However, no case report described such a treatment strategy in FDCS patients who progressed after multiline therapy. Here, we present a case study of recurrent FDCS that responded remarkably to the combination of sintilimab and lenvatinib. The PFS of third-line treatment reached 7 months, while the PFS of second-line treatment was 3 months. Furthermore, we discuss the rationality of such therapy based on published research. Previous reports on the treatment of FDCS are also briefly reviewed in this report.

CASE REPORT

A 57-year-old Chinese man presented to our hospital with acute left lower quadrant abdominal pain in April 2019. He denied dyspnea, fever, night sweats, and weight loss. He is a non-smoker and a teetotaller. He denied any personal or family history of cancer. Physical examination was unremarkable, and his Eastern Cooperative Oncology Group (ECOG) performance status (PS) was 1. An abdominal computed tomography (CT) scan showed an 8.9×5.7 cm solid mass in the left abdominal cavity (Figure 1A1), and many soft tissue density shadows were observed in the abdominal cavity, especially in the rectovesical pouch (Figure 1A2). Partial intestinal resection was performed with a mechanical side-to-side anastomosis and negative margins were confirmed intraoperatively in April 2019. The pathological result after the operation was as follows: small intestinal spindle cell tumor (Figures 2A, B). Combined with morphological and immunohistochemical results, follicular dendritic cell sarcoma was diagnosed pathologically. Multiple tumor nodules were found in mesentery. Immunohistochemistry (Figure 2C): tumor cells CD21 (+, partial), CD23 (+ partial), CD35 (weak positive), sstr-2 (+, partial), CD163 (+ partial), cd68/pgm-1 (+, focal area), HMB45 (-), PCK (-), ALK (-), LCA (-), EMA (-), STAT-6 (-), syn (-), TLE (-), DOG-1 (-), SDHB (without delated), CD117 (-), DES (-), CD34(-), SMA (-), S100 (-), Ki-67 (+, 10% - 20%), in situ hybridization EBER1/2 (-), PD-1 (-), and PD-L1 (+90%) (Figure 3). Nextgeneration sequencing (NGS) was applied in the specimen of the patient, but result of targeted genetic testing was negative. The CT after surgery showed multiple nodules in the mesentery, pelvic cavity and rectovesical pouch, and the largest nodule was 2.5*2.2 cm located in the rectovesical pouch (Figure 1B). However, PET/CT did not show focal hypermetabolism of those lesions corresponding to the nodules in CT (Figure 4). The laboratory tests, including complete blood count, liver function, renal function, serum lactate dehydrogenase level and cardiac function, were in normal limits.

The patient received eight cycles of CHOP chemotherapy (Cyclophosphamide 750 mg/m² d1, Doxorubicine 50 mg/m² d1, Vincristine 1.4 mg/m² d1 and Prednisone 100mg d1-5 every 3 weeks) from May 2019 to January 2020. Following two cycles of CHOP chemotherapy, partial response (PR) was achieved based on the CT evaluation, and the largest lesion in the rectovesical pouch

was 1.7*1.4 cm. (Figure 1C). Then, he accepted four additional cycles of CHOP. Due to the influence of coronavirus disease 2019 (COVID-19), he did not undergo imaging evaluation at the end of CHOP treatment. No serious nonhematological or late toxicities occurred during therapy. Unfortunately, only 2 months after receiving first-line chemotherapy, he had enlarged target nodal masses and newly occurring metastases in the mesentery by contrast-enhanced CT examinations in March 2020. The mass in the left midabdomen was 2.7 cm*2.8 cm (Figure 1D1), and the largest lesion in the rectovesical pouch was 2.0 cm*1.6 cm (Figure 1D2). Then, he achieved 2 cycles of ABVD chemotherapy (Adriamycin 25mg/m² d1,15, Bleomycin 10mg/m² d1,15, Vinblastine 6mg/m² d1,15 and Dacarbazine 375mg/m² d1,15 every 4 weeks) as a second-line treatment. Except for the mild nausea during the treatment, there was no other discomfort or obvious toxicity. However, the mass in the left midabdomen enlarged to 3.2 cm*3.0 cm, and the lesion in the rectovesical pouch increased to 2.0 cm*1.9 cm in June 2020 (Figure 1E). In June 2020, we administered to the patient a PD-1 inhibitor combined with an antiangiogenic agent: sintilimab 200 mg i.v. every three weeks and lenvatinib 14 mg orally once a day. After three cycles of treatment, the lesions size decreased (Figure 1F). After another three cycles of treatment, the mass lesion size continued to decrease, the mass in the left mid-abdomen shrank to 1.7 cm*2.2 cm (Figure 1G1), and the lesion in the rectovesical pouch also decreased in December 2020 (Figure 1G2). During the course of sintilimab combined with lenvatinib, the patients presented good tolerance to the combined approach. Myelosuppression, hypertension, diarrhea, or other adverse events, apart from fatigue, were not apparent. Disease developed again, as shown by a CT scan, in January 2021. PFS was 7 months following sintilimab and lenvatinib (Figure 5).

DISCUSSION

To our knowledge, this is the first report that provides a potential treatment option for FDCS patients with a combination of immune checkpoint inhibitors and antiangiogenic agents after the patient had progressed after chemotherapy.

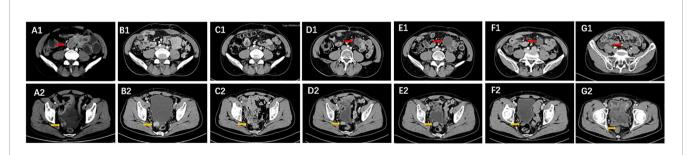

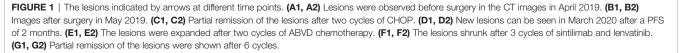

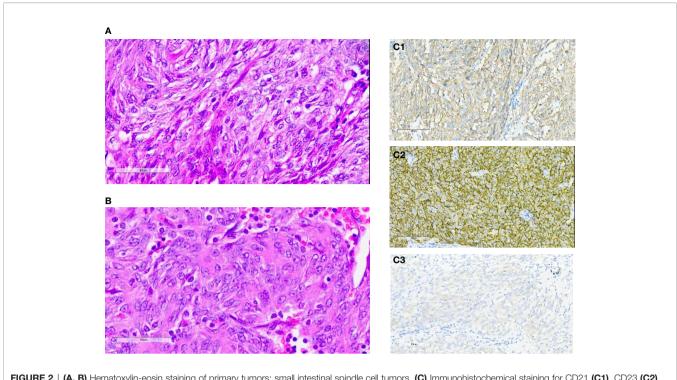

FIGURE 2 | (A, B) Hematoxylin-eosin staining of primary tumors: small intestinal spindle cell tumors. (C) Immunohistochemical staining for CD21 (C1), CD23 (C2) and CD35 (C3).

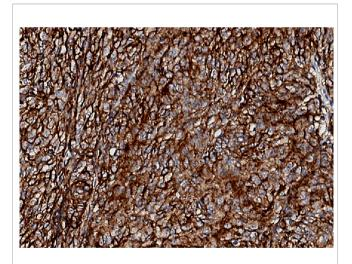

FIGURE 3 | Immunohistochemical staining of tumor cells for PD-LI (22C3) in our patient. PD-L1 expression was 90%.

The origin of follicular dendritic cells (FDCs) is uncertain. It is now generally believed that FDCS is caused by the abnormal proliferation and differentiation of follicular dendritic cells in the lymphoid follicle. Thus, FDCS is a malignancy of the hematopoietic system. Furthermore, previous studies suggested that although FDCs express phenotypic features of normal dendritic cells, the behavior is more akin to sarcoma rather than lymphoma (5). However, Krautler et al. revealed that FDCs

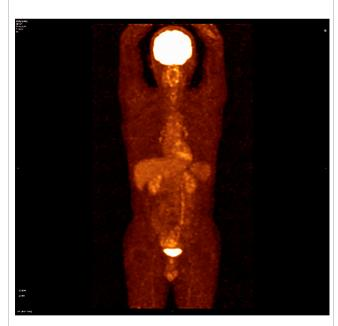

FIGURE 4 | PET/CT did not show focal hypermetabolism of those lesions corresponding to the nodules in CT.

arise from ubiquitous perivascular precursors (preFDCs) expressing platelet-derived growth factor receptor β (PDGFR β). Their work highlighted that FDCs are stromal in origin rather than developing from mural cells (6).

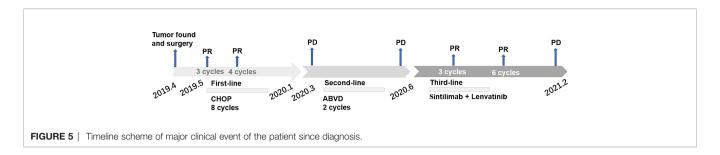

FDCSs have an unclear etiology. Approximately 10% to 20% of FDCS cases are correlated with antecedent or concurrent Castleman disease, which is a benign lymphoproliferative disease, and mostly in the hyaline vascular variant (7). Twothirds of FDC sarcomas occur in the lymph nodes, and one-third occur in extranodal sites (8). Most cases are asymptomatic, and lymphadenopathy is the most common clinical manifestation (7). The gold standard for the diagnosis is histopathological examination. Spindle cells can always be seen at the microscopic level. Immunohistochemical staining can distinguish FDCS from other spindle cell tumors. CD21, CD23 and CD35 could serve as markers of FDCS as they are usually positive in the majority of FDCS specimens (9, 10). In addition, clusterin was a sensitive and specific stain for FDCS. The rate of PD-L1 staining has been reported to be positive in 50%-80% of FDCS, which offers a rationale to use immunotherapy in patients with FDCS (11). Epidermal growth factor receptor (EGFR) is highly expressed in 100% of FDCS (12). Generally, the level of Ki-67 is approximately 20%, and positive Ki-67 expression is an important index of prognosis (13). Furthermore, PET/CT of our patient did not find focal hypermetabolism, although highuptake regions were reported in other cases (11, 14).

There is no guideline for the treatment of FDCS. Surgical excision is the main treatment of choice for localized FDCS. The efficacy of adjuvant chemotherapy and radiotherapy is unclear. A pooled analysis of 462 patients with dendritic cell tumors revealed that adjuvant radiotherapy had no significant effect on the overall survival of patients (15). The study conducted by De Pas, T. et al. did not support adjuvant treatments after surgery (16). However, the importance of adjuvant treatment was suggested in another study (17, 18). For unresectable, recurrent and metastatic tumors, systemic chemotherapy, with or without radiotherapy, is often used to control symptoms. FDCS is frequently treated with lymphoma chemotherapy regimens such as ABVD and CHOP, although there is no consensus on the role of chemotherapy. In addition, gemcitabine combined with docetaxel was also used for the treatment, and such treatment yielded an overall response rate of 80% (19).

Recently, new drugs are deeply changing therapeutic standards of cancers such as immunotherapy and targeted therapy. But data is insufficient regarding the efficacy of such treatment modalities for FDCS given their rarity. Nextgeneration sequencing (NGS) was not performed in most cases and molecular aspects of this rare disease are still unknown. Pazopanib is an anti-angiogenic multi-targeted tyrosine kinase inhibitor used for treating soft tissue sarcomas and renal cell carcinoma (20). A patient received pazopanib after multiline therapy and had a partial response for 9 months (21). In addition, a patient with IHC for CD117 was positive showed complete pathological remission to the combination of imatinib (a BCR-ABL1 tyrosine kinase inhibitor), gemcitabine, and cisplatin (22). Immunotherapy also serves as a therapeutic option for such disease although the effect remains controversial. A Phase II clinical trial (NCT03316573) test the safety and effectiveness of Pembrolizumab, a PD-1 antibody, in treating aggressive lymphoma or a histiocyte or dendritic cell neoplasm including FDCS. The results have not been published (https://clinicaltrials.gov/ct2/show/NCT03316573). A case report showed that nivolumab was attempted to treat a patient with FDCS without any success (23). Another case report presented two recurrent patients with FDCS who were treated successfully with ipilimumab and nivolumab (11). These two patients showed stable disease after 8-12 weeks of starting therapy and showed marked improvement in symptoms.

However, those treatment options are limited. The median progression-free survival and overall survival times following frontline therapy were 21 and 50 months, respectively (18). The local recurrence rates range from 23% to 43%, and metastasis rates range from approximately 21%. The objective response rate to second- and third-line therapy was only 16%. Thus, developing a new treatment regimen is urgent.

ICI therapy, represented by anti-PD-1, has resulted in remarkable efficacy in the treatment of various hematological and solid metastatic malignancies (24-26). Tumor cells often express a programmed death ligand-1 (PD-L1), which binds to the programmed death receptor-1 (PD-1) on activated T-cells to induce immune tolerance (27). ICI therapy is deemed as the most promising approach for cancer control which changed the landscape of cancer therapies dramatically. However, durable antitumor responses are restricted to a minority of patients and the objective response rates of monotherapy were far from satisfactory in the clinical trials. Clarifying the mechanisms of tumor immune evasion and immune drug resistance are necessary for improving clinical outcomes for patients. Accumulating evidence has confirmed abnormalities in the tumor microenvironment (TME) were correlated with the efficacy of PD-1/PD-L1 blockade and the angiogenic factors could contribute to the immunosuppression in the TME by inducing vascular abnormalities, suppressing antigen presentation and immune effector cells (28-31).

Angiogenesis also plays a significant role in the pathogenesis of cancer, which could promote tumor proliferation and

metastasis. Antiangiogenesis therapy is another promising strategy that has shown certain clinical responses in various solid cancers, such as colorectal cancer (32), hepatocellular carcinoma (33) and renal cell carcinoma (34, 35). However, the efficacy is still limited when used alone. Studies have shown that antiangiogenic agents have synergistic effects with PD-1/ PD-L1 antibodies. Preclinical and clinical studies have confirmed the scientific rationale for the combination of PD-1/PD-L1 antibodies plus angiogenesis (36-38). This combination therapy could enhance T cell recruitment by normalizing tumor blood vessels (39). Tumor cells and vascular endothelial cells can release vascular endothelial growth factor (VEGF), which can promote tumor growth, invasion and metastasis and contribute to the immunosuppressive microenvironment (40-44). ICI combination with antiangiogenesis therapy has shown remarkable antitumor activity in multiple kinds of tumor types (45-49). For example, the results of IMBrave150 trial (50) and KEYNOTE-426 trial (51) demonstrated the survival advantage and safety of such combination therapy and thus changed the first-line treatment choice. However, no previous study has evaluated the efficacy of such combination therapy in FDCS.

The expression levels of PD-L1 were the most common biomarker of immunotherapy. Patients with PD-L1 overexpression are more likely to benefit from ICI. However, a subset of patients with high PD-L1 expression do not benefit from immunotherapy and PD-L1-negative patients also respond well to ICI (52, 53). Thus, predicting response remains challenging and PD-L1 expression alone was insufficient which restrain the application of ICI to some extent. Several potentially predictive biomarkers also have been studied which can be classified as tumorrelated markers, tumor microenvironment-related biomarkers and host-related biomarkers (54-56). Tumor-related markers mainly including tumor mutational burden (TMB), microsatellite instability (MSI) and mismatch repair deficiency (MMR). Generally, high MSI is correlated with a stronger immune response (57) and patients with high-TMB are more likely to benefit from ICIs (58, 59). Infiltration of immune cells and the function of immune cells in the tumor microenvironment serve as prognostic factors in predicting the response (29, 60). Recent studies also indicated that the gut microbiome was associated with the efficacy of ICIs (61, 62). Further efforts are still required to translate

REFERENCES

- Sasaki M, Izumi H, Yokoyama T, Kojima M, Hosono A. Follicular Dendritic Cell Sarcoma Treated With a Variety of Chemotherapy. *Hematol Oncol* (2017) 35:905–8. doi: 10.1002/hon.2364
- Perkins SM, Shinohara ET. Interdigitating and Follicular Dendritic Cell Sarcomas: A SEER Analysis. Am J Clin Oncol (2013) 36:395–8. doi: 10.1097/COC.0b013e31824be22b
- Yang X, Wang D, Lin J, Yang X, Zhao H. Atezolizumab Plus Bevacizumab for Unresectable Hepatocellular Carcinoma. *Lancet Oncol* (2020) 21:e412. doi: 10.1016/S1470-2045(20)30430-7
- Rini BI, Plimack ER, Stus V, Gafanov R, Hawkins R, Nosov D, et al. Pembrolizumab Plus Axitinib Versus Sunitinib for Advanced Renal-Cell Carcinoma. New Engl J Med (2019) 380:1116–27. doi: 10.1056/NEJMoa1816714

whose markers into the clinical setting and to more accurately identify patients who will benefit from immunotherapy.

Considering the high expression of PD-L1 in our patient, the limitation of monotherapy and the synergistic effect of ICI combined with anti-angiogenesis therapy, such treatment regimen was given. Sintilimab, a fully human IgG4 monoclonal antibody which binds to PD-1 to block the interaction of PD-1 with PD-L1 and PD-L2, has been approved in China to treat patients with relapsed or refractory Hodgkin's lymphoma (63). Lenvatinib is an oral multikinase antiangiogenic drug. During this combined treatment regimen, our patient did not complain any severe discomfort.

In conclusion, our case report provides clinical evidence of the efficacy and a manageable safety profile of a patient with advanced FDSC to the combination of immunotherapy and antiangiogenic agent, sintilimab plus lenvatinib, as subsequent-line therapy. This case supplements the limited literature and provides a new therapeutic option for such rare disease. But our report also has limitations. For example, the PD-L1 expression is 90% in our case and the efficacy of monotherapy is unknown. Expanding the sample size and increasing the observation time are still needed in future research to verify its clinical application value. Additionally, due to multiple strategies could be used to treat such disease and the poor prognosis, a multidisciplinary evaluation is essential for diagnosing and determining an optimal treatment regimen for patients with FDCS. We also highlight the application of NGS technologies which may assist with future elucidation of effective treatments.

ETHICS STATEMENT

Written informed consent was obtained from the patient for publication of this case report.

AUTHOR CONTRIBUTIONS

MJ treated the patient. YL wrote the case report. MJ and SZ reviewed in review the manuscript. All authors contributed to the article and approved the submitted version.

- Agaimy A, Michal M, Hadravsky L, Michal M. Follicular Dendritic Cell Sarcoma: Clinicopathologic Study of 15 Cases With Emphasis on Novel Expression of MDM2, Somatostatin Receptor 2A, and PD-L1. Ann Diagn Pathol (2016) 23:21-8. doi: 10.1016/j.anndiagpath. 2016.05.003
- Krautler NJ, Kana V, Kranich J, Tian Y, Perera D, Lemm D, et al. Follicular Dendritic Cells Emerge From Ubiquitous Perivascular Precursors. *Cell* (2012) 150:194–206. doi: 10.1016/j.cell.2012.05.032
- Wu A, Pullarkat S. Follicular Dendritic Cell Sarcoma. Arch Pathol Lab Med (2016) 140:186–90. doi: 10.5858/arpa.2014-0374-RS
- Ke X, He H, Zhang Q, Yuan J, Ao Q. Epstein-Barr Virus Positive Inflammatory Follicular Dendritic Cell Sarcoma Presenting as Solitary Colonic Mass: Two Rare Cases and Literature Review. *Histopathology* (2020) 77:832–40. doi: 10.1111/his.14169

- Schorn L, Lommen J, Depprich R, Kübler N, Rana M, Heydt C, et al. Multiple Recurrent Follicular Dendritic Cell Sarcoma: A Case Report. *Mol Clin Oncol* (2020) 13:23. doi: 10.3892/mco.2020.2093
- Asiry S, Khader S, Villanueva-Siles E, Hakima L. Follicular Dendritic Cell Sarcoma: Cytomorphologic Features and Diagnostic Challenges. *Diagn* cytopathol (2021) 49:457–61. doi: 10.1002/dc.24691
- Lee M-Y, Bernabe-Ramirez C, Ramirez DC, Maki RG. Follicular Dendritic Cell Sarcoma and Its Response to Immune Checkpoint Inhibitors Nivolumab and Ipilimumab. *BMJ Case Rep* (2020) 13:e234363. doi: 10.1136/bcr-2020-234363
- Vermi W, Giurisato E, Lonardi S, Balzarini P, Rossi E, Medicina D, et al. Ligand-Dependent Activation of EGFR in Follicular Dendritic Cells Sarcoma Is Sustained by Local Production of Cognate Ligands. *Clin Cancer Res* (2013) 19:5027–38. doi: 10.1158/1078-0432.Ccr-13-1275
- Li L, Shi Y-H, Guo Z-J, Qiu T, Guo L, Yang H-Y, et al. Clinicopathological Features and Prognosis Assessment of Extranodal Follicular Dendritic Cell Sarcoma. World J Gastroenterol (2010) 16:2504–19. doi: 10.3748/ wjg.v16.i20.2504
- Chen H, Shen Y, Liu M. Primary Hepatic Follicular Dendritic Cell Sarcoma: A Case Report. World J Clin cases (2019) 7:785–91. doi: 10.12998/wjcc.v7.i6.785
- Saygin C, Uzunaslan D, Ozguroglu M, Senocak M, Tuzuner N. Dendritic Cell Sarcoma: A Pooled Analysis Including 462 Cases With Presentation of Our Case Series. Crit Rev Oncol Hematol (2013) 88:253–71. doi: 10.1016/ j.critrevonc.2013.05.006
- De Pas T, Spitaleri G, Pruneri G, Curigliano G, Noberasco C, Luini A, et al. Dendritic Cell Sarcoma: An Analytic Overview of the Literature and Presentation of Original Five Cases. *Crit Rev Oncol Hematol* (2008) 65:1–7. doi: 10.1016/j.critrevonc.2007.06.003
- Pang J, Mydlarz WK, Gooi Z, Waters KM, Bishop J, Sciubba JJ, et al. Follicular Dendritic Cell Sarcoma of the Head and Neck: Case Report, Literature Review, and Pooled Analysis of 97 Cases. *Head Neck* (2016) 38(Suppl 1):E2241–E9. doi: 10.1002/hed.24115
- Jain P, Milgrom S, Patel K, Nastoupil L, Fayad L, Wang M, et al. Characteristics, Management, and Outcomes of Patients With Follicular Dendritic Cell Sarcoma. Br J haematol (2017) 178:403–12. doi: 10.1111/ bjh.14672
- Conry RM. Response of Follicular Dendritic Cell Sarcoma to Gemcitabine and Docetaxel: Report of Two Cases and Literature Review. *Clin Sarcoma Res* (2014) 4:6. doi: 10.1186/2045-3329-4-6
- Pal SK, Hossain DMS, Zhang Q, Frankel PH, Jones JO, Carmichael C, et al. Pazopanib as Third Line Therapy for Metastatic Renal Cell Carcinoma: Clinical Efficacy and Temporal Analysis of Cytokine Profile. J Urol (2015) 193:1114–21. doi: 10.1016/j.juro.2014.09.110
- Shah P, Shah S, Agostino N. Disease Response to Pazopanib in Follicular Dendritic Cell Sarcoma. Case Rep Oncol (2020) 13:1131–5. doi: 10.1159/ 000509771
- Azim HA, Elsedewy E, Azim HA. Imatinib in the Treatment of Follicular Dendritic Sarcoma: A Case Report and Review of Literature. *Onkologie* (2007) 30:381–4. doi: 10.1159/000103586
- Cingam S, Al Shaarani M, Takalkar A, Peddi P. Follicular Dendritic Sarcoma Masquerading as Fibrosing Mediastinitis. *BMJ Case Rep* (2017) 2017: bcr2016218889. doi: 10.1136/bcr-2016-218889
- Hirsch L, Zitvogel L, Eggermont A, Marabelle A. PD-Loma: A Cancer Entity With a Shared Sensitivity to the PD-1/PD-L1 Pathway Blockade. Br J Cancer (2019) 120:3–5. doi: 10.1038/s41416-018-0294-4
- Konstantinidou M, Zarganes-Tzitzikas T, Magiera-Mularz K, Holak TA, Dömling A. Immune Checkpoint PD-1/PD-L1: Is There Life Beyond Antibodies? Angew Chem Int Ed Engl (2018) 57:4840–8. doi: 10.1002/ anie.201710407
- Liu B, Song Y, Liu D. Recent Development in Clinical Applications of PD-1 and PD-L1 Antibodies for Cancer Immunotherapy. J Hematol Oncol (2017) 10:174. doi: 10.1186/s13045-017-0541-9
- Guan J, Lim KS, Mekhail T, Chang CC. Programmed Death Ligand-1 (PD-L1) Expression in the Programmed Death Receptor-1 (PD-1)/PD-L1 Blockade: A Key Player Against Various Cancers. Arch Pathol Lab Med (2017) 141:851. doi: 10.5858/arpa.2016-0361-RA
- Sun J, Blaskovich M, Jain R, Delarue F, Paris D, Brem S, et al. Blocking Angiogenesis and Tumorigenesis With GFA-116, a Synthetic Molecule That

Inhibits Binding of Vascular Endothelial Growth Factor to Its Receptor. *Cancer Res* (2004) 64:3586–92. doi: 10.1158/0008-5472.Can-03-2673

- Sadeghi Rad H, Monkman J, Warkiani M, Ladwa R, O'Byrne K, Rezaei N, et al. Understanding the Tumor Microenvironment for Effective Immunotherapy. *Medicinal Res Rev* (2021) 41:1474–98. doi: 10.1002/ med.21765
- Luo Q, Zhang L, Luo C, Jiang M. Emerging Strategies in Cancer Therapy Combining Chemotherapy With Immunotherapy. *Cancer Lett* (2019) 454:191–203. doi: 10.1016/j.canlet.2019.04.017
- Tang H, Qiao J, Fu Y. Immunotherapy and Tumor Microenvironment. Cancer Lett (2016) 370:85–90. doi: 10.1016/j.canlet.2015.10.009
- 32. Grothey A, Van Cutsem E, Sobrero A, Siena S, Falcone A, Ychou M, et al. Regorafenib Monotherapy for Previously Treated Metastatic Colorectal Cancer (CORRECT): An International, Multicentre, Randomised, Placebo-Controlled, Phase 3 Trial. *Lancet* (2013) 381:303–12. doi: 10.1016/S0140-6736 (12)61900-X
- 33. Bruix J, Qin S, Merle P, Granito A, Huang Y-H, Bodoky G, et al. Regorafenib for Patients With Hepatocellular Carcinoma Who Progressed on Sorafenib Treatment (RESORCE): A Randomised, Double-Blind, Placebo-Controlled, Phase 3 Trial. *Lancet* (2017) 389:56–66. doi: 10.1016/S0140-6736(16)32453-9
- Choueiri TK, Escudier B, Powles T, Mainwaring PN, Rini BI, Donskov F, et al. Cabozantinib Versus Everolimus in Advanced Renal-Cell Carcinoma. New Engl J Med (2015) 373:1814–23. doi: 10.1056/NEJMoa1510016
- Motzer RJ, Hutson TE, Glen H, Michaelson MD, Molina A, Eisen T, et al. Lenvatinib, Everolimus, and the Combination in Patients With Metastatic Renal Cell Carcinoma: A Randomised, Phase 2, Open-Label, Multicentre Trial. *Lancet Oncol* (2015) 16:1473–82. doi: 10.1016/S1470-2045(15)00290-9
- Mpekris F, Voutouri C, Baish J, Duda D, Munn L, Stylianopoulos T, et al. Combining Microenvironment Normalization Strategies to Improve Cancer Immunotherapy. *Proc Natl Acad Sci USA* (2020) 117:3728–37. doi: 10.1073/ pnas.1919764117
- 37. Saeed A, Park R, Sun W. The Integration of Immune Checkpoint Inhibitors With VEGF Targeted Agents in Advanced Gastric and Gastroesophageal Adenocarcinoma: A Review on the Rationale and Results of Early Phase Trials. J Hematol Oncol (2021) 14:13. doi: 10.1186/s13045-021-01034-0
- Huang Y, Kim B, Chan C, Hahn S, Weissman I, Jiang W. Improving Immune-Vascular Crosstalk for Cancer Immunotherapy. *Nat Rev Immunol* (2018) 18:195–203. doi: 10.1038/nri.2017.145
- Fukumura D, Kloepper J, Amoozgar Z, Duda DG, Jain RK. Enhancing Cancer Immunotherapy Using Antiangiogenics: Opportunities and Challenges. Nat Rev Clin Oncol (2018) 15:325–40. doi: 10.1038/nrclinonc.2018.29
- Kudo M. Scientific Rationale for Combined Immunotherapy With PD-1/PD-L1 Antibodies and VEGF Inhibitors in Advanced Hepatocellular Carcinoma. *Cancers* (2020) 12:1089. doi: 10.3390/cancers12051089
- Furukawa K, Nagano T, Tachihara M, Yamamoto M, Nishimura Y. Interaction Between Immunotherapy and Antiangiogenic Therapy for Cancer. *Molecules* (2020) 25:3900. doi: 10.3390/molecules25173900
- 42. Ott PA, Hodi FS, Buchbinder EI. Inhibition of Immune Checkpoints and Vascular Endothelial Growth Factor as Combination Therapy for Metastatic Melanoma: An Overview of Rationale, Preclinical Evidence, and Initial Clinical Data. *Front Oncol* (2015) 5:202. doi: 10.3389/fonc.2015.00202
- 43. Yasuda S, Sho M, Yamato I, Yoshiji H, Wakatsuki K, Nishiwada S, et al. Simultaneous Blockade of Programmed Death 1 and Vascular Endothelial Growth Factor Receptor 2 (VEGFR2) Induces Synergistic Anti-Tumour Effect In Vivo. *Clin Exp Immunol* (2013) 172:500–6. doi: 10.1111/cei.12069
- 44. Yi M, Jiao D, Qin S, Chu Q, Wu K, Li A. Synergistic Effect of Immune Checkpoint Blockade and Anti-Angiogenesis in Cancer Treatment. *Mol Cancer* (2019) 18:60. doi: 10.1186/s12943-019-0974-6
- 45. Lee M, Ryoo B, Hsu C, Numata K, Stein S, Verret W, et al. Atezolizumab With or Without Bevacizumab in Unresectable Hepatocellular Carcinoma (GO30140): An Open-Label, Multicentre, Phase 1b Study. *Lancet Oncol* (2020) 21:808–20. doi: 10.1016/s1470-2045(20)30156-x
- 46. McDermott D, Huseni M, Atkins M, Motzer R, Rini B, Escudier B, et al. Clinical Activity and Molecular Correlates of Response to Atezolizumab Alone or in Combination With Bevacizumab Versus Sunitinib in Renal Cell Carcinoma. Nat Med (2018) 24:749–57. doi: 10.1038/s41591-018-0053-3
- Xu J, Zhang Y, Jia R, Yue C, Chang L, Liu R, et al. Anti-PD-1 Antibody SHR-1210 Combined With Apatinib for Advanced Hepatocellular Carcinoma,

Gastric, or Esophagogastric Junction Cancer: An Open-Label, Dose Escalation and Expansion Study. *Clin Cancer Res* (2019) 25:515–23. doi: 10.1158/1078-0432.CCR-18-2484

- Herbst RS, Arkenau H-T, Santana-Davila R, Calvo E, Paz-Ares L, Cassier PA, et al. Ramucirumab Plus Pembrolizumab in Patients With Previously Treated Advanced Non-Small-Cell Lung Cancer, Gastro-Oesophageal Cancer, or Urothelial Carcinomas (JVDF): A Multicohort, Non-Randomised, Open-Label, Phase 1a/B Trial. Lancet Oncol (2019) 20:1109–23. doi: 10.1016/S1470-2045(19)30458-9
- Hodi FS, Lawrence D, Lezcano C, Wu X, Zhou J, Sasada T, et al. Bevacizumab Plus Ipilimumab in Patients With Metastatic Melanoma. *Cancer Immunol Res* (2014) 2:632–42. doi: 10.1158/2326-6066.CIR-14-0053
- Galle PR, Finn RS, Qin S, Ikeda M, Zhu AX, Kim T-Y, et al. Patient-Reported Outcomes With Atezolizumab Plus Bevacizumab Versus Sorafenib in Patients With Unresectable Hepatocellular Carcinoma (IMbrave150): An Open-Label, Randomised, Phase 3 Trial. Lancet Oncol (2021) 22:991–1001. doi: 10.1016/ S1470-2045(21)00151-0
- 51. Powles T, Plimack E, Soulières D, Waddell T, Stus V, Gafanov R, et al. Pembrolizumab Plus Axitinib Versus Sunitinib Monotherapy as First-Line Treatment of Advanced Renal Cell Carcinoma (KEYNOTE-426): Extended Follow-Up From a Randomised, Open-Label, Phase 3 Trial. Lancet Oncol (2020) 21:1563–73. doi: 10.1016/s1470-2045(20)30436-8
- Patel SP, Kurzrock R. PD-L1 Expression as a Predictive Biomarker in Cancer Immunotherapy. *Mol Cancer Ther* (2015) 14:847–56. doi: 10.1158/1535-7163.MCT-14-0983
- 53. Fan J, Shen X, Wang Y, Zhou H-L, Liu G, Li Y-L, et al. Biomarkers for Immune Checkpoint Therapy Targeting Programmed Death 1 and Programmed Death Ligand 1. *BioMed Pharmacother* (2020) 130:110621. doi: 10.1016/j.biopha.2020.110621
- Ren D, Hua Y, Yu B, Ye X, He Z, Li C, et al. Predictive Biomarkers and Mechanisms Underlying Resistance to PD1/PD-L1 Blockade Cancer Immunotherapy. *Mol Cancer* (2020) 19:19. doi: 10.1186/s12943-020-1144-6
- Shum B, Larkin J, Turajlic S. Predictive Biomarkers for Response to Immune Checkpoint Inhibition. *Semin Cancer Biol* (2021) S1044-579X(21)00097-3. doi: 10.1016/j.semcancer.2021.03.036
- Lei Y, Li X, Huang Q, Zheng X, Liu M. Progress and Challenges of Predictive Biomarkers for Immune Checkpoint Blockade. *Front Oncol* (2021) 11:617335. doi: 10.3389/fonc.2021.617335
- 57. Marabelle A, Le D, Ascierto P, Di Giacomo A, De Jesus-Acosta A, Delord J, et al. Efficacy of Pembrolizumab in Patients With Noncolorectal High Microsatellite Instability/Mismatch Repair-Deficient Cancer: Results From

the Phase II KEYNOTE-158 Study. J Clin Oncol Off J Am Soc Clin Oncol (2020) 38:1–10. doi: 10.1200/jco.19.02105

- Schrock AB, Ouyang C, Sandhu J, Sokol E, Jin D, Ross JS, et al. Tumor Mutational Burden Is Predictive of Response to Immune Checkpoint Inhibitors in MSI-High Metastatic Colorectal Cancer. Ann Oncol (2019) 30:1096–103. doi: 10.1093/annonc/mdz134
- Rizvi NA, Hellmann MD, Snyder A, Kvistborg P, Makarov V, Havel JJ, et al. Cancer Immunology. Mutational Landscape Determines Sensitivity to PD-1 Blockade in Non-Small Cell Lung Cancer. *Science* (2015) 348:124–8. doi: 10.1126/science.aaa1348
- 60. Taube JM, Klein A, Brahmer JR, Xu H, Pan X, Kim JH, et al. Association of PD-1, PD-1 Ligands, and Other Features of the Tumor Immune Microenvironment With Response to Anti-PD-1 Therapy. *Clin Cancer Res* (2014) 20:5064–74. doi: 10.1158/1078-0432.CCR-13-3271
- Li Y, Tinoco R, Elmén L, Segota I, Xian Y, Fujita Y, et al. Gut Microbiota Dependent Anti-Tumor Immunity Restricts Melanoma Growth in Rnf5 Mice. *Nat Commun* (2019) 10:1492. doi: 10.1038/s41467-019-09525-y
- Routy B, Le Chatelier E, Derosa L, Duong CPM, Alou MT, Daillère R, et al. Gut Microbiome Influences Efficacy of PD-1-Based Immunotherapy Against Epithelial Tumors. *Science* (2018) 359:91–7. doi: 10.1126/ science.aan3706
- Hoy SM. Sintilimab: First Global Approval. Drugs (2019) 79:341–6. doi: 10.1007/s40265-019-1066-z

Conflict of Interest: The authors declare that the research was conducted in the absence of any commercial or financial relationships that could be construed as a potential conflict of interest.

Publisher's Note: All claims expressed in this article are solely those of the authors and do not necessarily represent those of their affiliated organizations, or those of the publisher, the editors and the reviewers. Any product that may be evaluated in this article, or claim that may be made by its manufacturer, is not guaranteed or endorsed by the publisher.

Copyright © 2021 Lei, Zhao and Jiang. This is an open-access article distributed under the terms of the Creative Commons Attribution License (CC BY). The use, distribution or reproduction in other forums is permitted, provided the original author(s) and the copyright owner(s) are credited and that the original publication in this journal is cited, in accordance with accepted academic practice. No use, distribution or reproduction is permitted which does not comply with these terms.