



Anti-PD-1 Immunotherapy Combined With Stereotactic Body Radiation Therapy and GM-CSF as Salvage Therapy in a PD-L1-Negative Patient With Refractory Metastatic Esophageal Squamous Cell Carcinoma: A Case Report and Literature Review

OPEN ACCESS

Edited by:

Kevin X. Liu, Massachusetts General Hospital and Harvard Medical School, United States

Reviewed by:

Christine Elissa Eyler, Duke University, United States Sayeda Yasmin-Karim, Harvard Medical School, United States

*Correspondence:

Liyuan Zhang zhangliyuan126@126.com

[†]These authors have contributed equally to this work and share first authorship

Specialty section:

This article was submitted to Radiation Oncology, a section of the journal Frontiers in Oncology

Received: 16 April 2020 Accepted: 27 July 2020 Published: 02 September 2020

Citation:

Zhao X, Kong Y and Zhang L (2020) Anti-PD-1 Immunotherapy Combined With Stereotactic Body Radiation Therapy and GM-CSF as Salvage Therapy in a PD-L1-Negative Patient With Refractory Metastatic Esophageal Squamous Cell Carcinoma: A Case Report and Literature Review. Front. Oncol. 10:1625. doi: 10.3389/fonc.2020.01625

Xiangrong Zhao^{1,2†}, Yuehong Kong^{1,2†} and Liyuan Zhang^{1,2*}

¹ Department of Radiotherapy & Oncology, The Second Affiliated Hospital of Soochow University, Suzhou, China, ² Institute of Radiotherapy & Oncology, Soochow University, Suzhou, China

Esophageal squamous cell carcinoma (ESCC) is a malignancy with poor prognosis, which is often diagnosed at a late stage. Effective treatment options are limited when patients fail standard systemic therapy. The application of PD-1 inhibitors have led to a paradigm shift in the treatment of ESCC, but its efficacy as monotherapy is limited. Previous studies have shown that the antitumor effects may be reinforced when a PD-1 inhibitor is combined with radiotherapy or GM-CSF. This study aimed to report a case of a patient about advanced unresectable ESCC negative expression of PD-L1, who experienced tumor progression after chemoradiotherapy and targeted therapy.A significant systemic effect was seen after PD-1 inhibitor combined with GM-CSF and stereotactic body radiotherapy (SBRT) for metastatic lesions, however, severe pneumonia occurred after the triple-combination therapy. This study also reviewed several reports about the efficacy and safety of combination therapy.

Keywords: immunotherapy, radiotherapy, PD-L1, esophageal squamous cell carcinoma, GM-CSF

INTRODUCTION

Esophageal carcinoma is the sixth leading cause of cancer-related death in the world, with high malignancy and poor prognosis (1). More than half of patients with ESCC were initially diagnosed in an advanced or metastatic stage and treated with platinum-based chemotherapy regimens, commonly combined with fluoropyrimidine or taxane, as the main treatment. However, the long-term survival of these regimens remains poor, and the overall survival (OS) is as short as 7.7–15.5 months (2–4). The treatment options are more limited if ESCC progresses during or after standard first-line chemotherapy. Single-agent second-line chemotherapy, such as irinotecan, is recommended, resulting in poor OS of approximately 5 months. In addition, the incidence of adverse events caused by chemotherapy is high, seriously affecting the quality of life of patients.

1

Targeted therapy, such as apatinib or anlotinib, was approved as backline treatment in China, but it had no obvious breakthrough in efficacy, with a median OS of only 6 months (5, 6). Hence, it was believed that the treatment of advanced esophageal cancer had entered the bottleneck.

In 2019, pembrolizumab was officially approved for secondline and above treatment of PD-L1 positive combined positive score(CPS) \geq 10 patients with advanced ESCC, which led to longer OS compared with chemotherapy (9.3 and 6.7 months, respectively) with statistical significance (7). However, the objective response rate (ORR) was only 6.4% in PD-L1-negative patients (7). Previous studies showed that the antitumor effects might be reinforced when a PD-1 inhibitor was combined with radiotherapy or GM-CSF. Recently, a substantial amount of data has emerged showing that stereotactic ablative radiotherapy (SABR), also known as SBRT, can enhance the immune system to kill tumors and achieve better tumor control. This reaction can be strengthened by the use of a PD-1 inhibitor or GM-CSF (8, 9). In addition, PD-L1-negative patients can benefit more from SBRT combined with a PD-1 inhibitor compared with PD-L1-positive ones (10). GM-CSF can promote the proliferation, maturation and migration of dendritic cells. Dendritic cells are antigenpresenting cells and play important roles in the anti-tumor effect of T cells (11). GM-CSF has also shown encouraging results in combination with a PD-1 inhibitor or radiotherapy in cancer treatment (12-14). The combination of PD-1 inhibitors with GM-CSF or radiotherapy induced remarkable antitumor immune effects (14) and produced objective abscopal effects in some patients with metastatic solid tumors (15).

In the present case, the tumor burden was significantly reduced by the triple-combination treatment, the suggested mechanisms might involve radio-sensitization of immunotherapy.

CASE PRESENTATION

In 2018, a 57-year-old non-smoker male patient was diagnosed with 90-mm-long ESCC with multiple lymph nodes and lung metastases. Immunohistochemical staining of the tumor tissue showed that the PD-L1 expression was <1% (Supplementary Figure 1). The patient received intensitymodulated radiotherapy (IMRT) from February 28 to April 11, 2018, with doses of 60 Gy/28 f in primary esophageal tumor area and 56 Gy/28 f in metastatic lymph nodes and 50.4 gy/28 f in mediastinal lymphatic drainage with tumor involvement area. At the same time, chemotherapy with six cycles of nedaplatin (35 mg/m² on $d1^{-2}$) and paclitaxel (135 mg/m²) on d1) at 3-week intervals was administered. Unfortunately, the patient's lung lesions progressed 2 months after the end of chemotherapy, indicating primary resistance to first-line chemoradiotherapy. Considering the poor condition, the patient was treated with apatinib, but lung metastases progressed in the 3-month evaluation. The patient was then rechallenged with 3 months of anlotinib, but the lung lesions continued to progress. Consequently, the treatment plan was changed, and the PD-1 inhibitor was combined with radiotherapy and GM-CSF from

March 2019. The patient received the PD-1 inhibitor (sintilimab 200 mg) on the first day and then was treated with SBRT (3 doses of 8 Gy, daily) for one metastatic lesion in the right lung. On the second day after radiotherapy, GM-CSF 200 µg daily was subcutaneously injected for 2 weeks. This course was repeated every 3 weeks. Three courses of triple-combination therapy were administrated in total and every course was targeted different metastases with SBRT (Figure 1A, Supplementary Figures 3-5). Imaging assessment was performed after three cycles of triplecombination treatment, which revealed remarkable tumor regression at both the irradiated sites and distant unirradiated sites (Figure 2). However, only the mediastinal lymph nodes enlarged (Supplementary Figures 2B,F). Given the significant reduction of tumor burden (Figure 3), the patient continued to receive two cycles of sintilimab (200 mg/q3w) after triplecombination therapy. Later, the enlarged lymph nodes shrunk, indicating that the prior change in the lesion was pseudoprogression (Supplementary Figures 2D,H). In July 2019, the patient was diagnosed with new brain metastases with a Response Evaluation Criteria in Solid Tumors (RECIST1.1) score of PD (progressive disease) and progression-free survival (PFS) of 4 months (Figure 1B).

Grade 1-2 adverse events based on the Common Toxicity Criteria for Adverse Events (version4.0) include fatigue, poor appetite, hypothyroidism, and abnormal liver function. However, these adverse events did not significantly reduce the patient's quality of life. After five cycles of sintilimab, the patient began to have symptoms such as fever, cough, and dyspnea, which gradually aggravated. Chest computed tomography showed inflammatory changes in the lungs and partial lung consolidation (Figure 4A) and sputum culture suggested Acinetobacter epidermidis infection, considering radiation pneumonia combined with bacterial infection, immune-related pneumonia cannot be ruled out. The antitumor therapy was stopped when the patient was diagnosed with grade 3-4 pneumonia. Intravenous methylprednisolone 40 mg every 12 h and antibiotics were administrated. Methylprednisolone was reduced to 40 mg once a day 3 days later. After taking a sufficient amount of steroids and antibiotics for 2 weeks, the patient's symptoms improved significantly and methylprednisolone was reduced to oral 20 mg daily. The chest CT showed that pulmonary infiltration was absorbed and the patient was discharged (Figures 4B,C). However, he had a "flare" of symptoms of pneumonia because he did not follow doctor's advice to slowly tapered off steroids but direct deactivation. We followed up the patient's chest CT (Figure 4D) and continued to administrate steroids and antibiotics. Eventually, the patient and family members refused ventilator-assisted ventilation and died of respiratory failure in August 2019 (Figure 1B).

DISCUSSION

In recent years, immune checkpoint inhibitors have shown encouraging results in the treatment of metastatic esophageal cancer (16–18). In the KEYNOTE-180 study, a clinically meaningful antitumor activity was observed, the ORR of ESCC

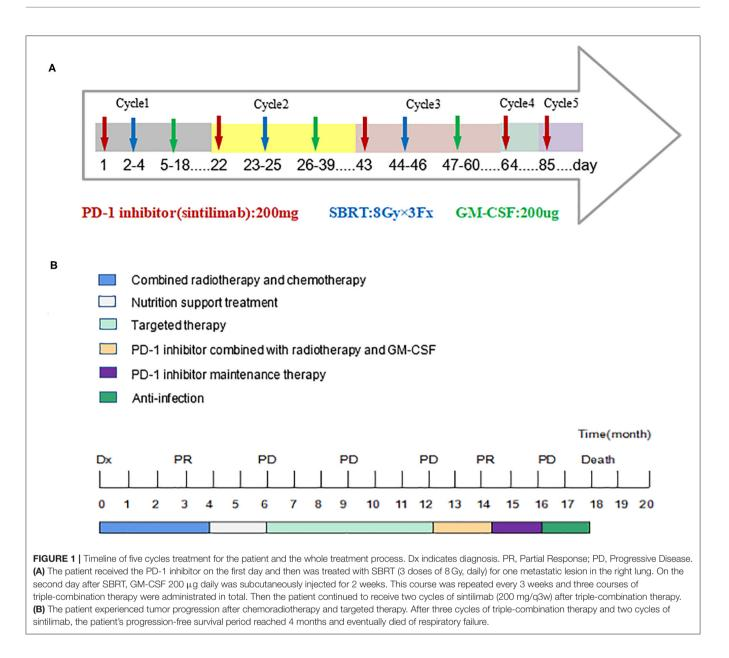

patients (14.3%) was higher than that of adenocarcinoma patients (5.2%). The ORR of PD-L1-positive (CPS \geq 10) population was higher than that of PD-L1-negative (CPS < 10) population (14 vs. 6%) (17). The KEYNOTE-181 was a phase 3 trial where pembrolizumab was used in the second line of therapy in patients with advanced or metastatic ESCC or adenocarcinoma/Siewert-type gastroesophageal junction(GEJ) tumors. In the subgroup of PD-L1 CPS \geq 10, pembrolizumab treatment showed significant benefits in mOS compared with chemotherapy (9.3 and 6.7 months, respectively) (7). In the ATTRACTION-3 study, patients with advanced ESCC refractory or intolerant to previous chemotherapy treatment with nivolumab had achieved a significant improvement in OS and safety profile vs. chemotherapy. It was also showed that the survival benefit of nivolumab was not related to tumor PD-L1 expression, but the

patients with PD-L1 expression \geq 1% had a 15% lower risk of death than the ones with PD-L1 expression <1% (18).

A phase I study investigated the efficacy and safety of camrelizumab in ≥ 2 line treatment of ESCC. The treatment with camrelizumab resulted in an ORR of 33.3%, a disease control rate (DCR) of 56.7%, and median PFS of 3.6 months. The incidence of treatment-related adverse events (TRAEs) and grade 3 TRAEs was 83.3 and 10%, respectively. Notably, the disease control rate was 33.3% in PD-L1-negative tumors and 66.7% in PD-L1-positive tumors (19). ESCORT was a phase III trial that evaluated the efficacy and safety of camrelizumab vs. chemotherapy for locally advanced or metastatic ESCC that progressed after first-line treatment, regardless of PD-L1 expression (NCT03099382). The final results of this study were reported at the 15th OESO World Conference. Camrelizumab provided a better survival

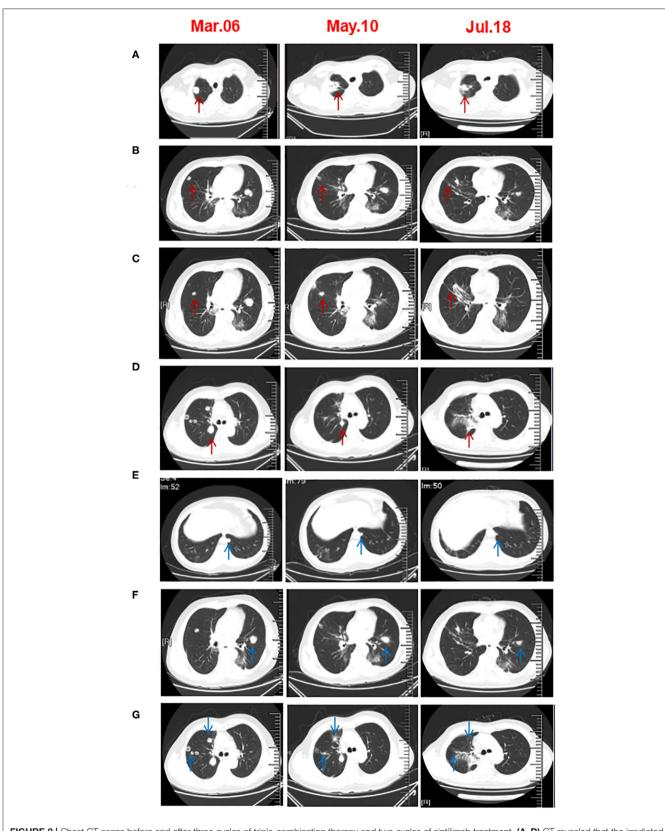

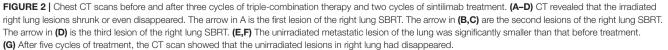

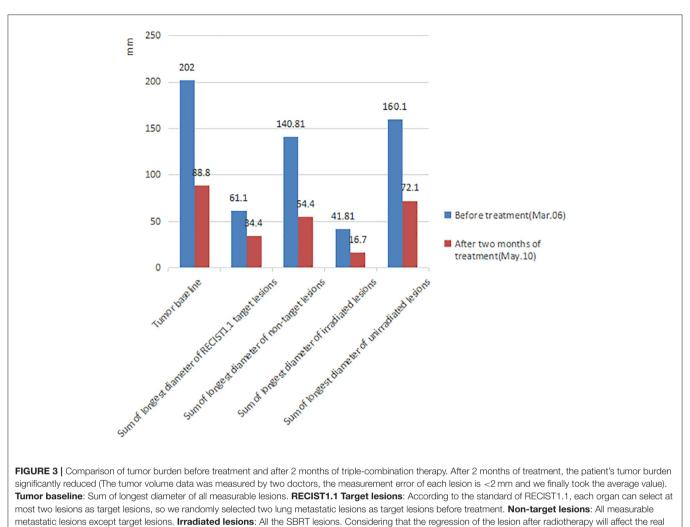



benefit compared with chemotherapy with PD-L1 \geq 1% (mOS: 9.2 vs. 6.3 months). The ORR was 20.2% in the study group and 6.4% in the control group. Currently, a phase 3 trial is ongoing to compare cisplatin combined with paclitaxel(TP) plus sintilimab with TP as the first-line treatment in patients with locally advanced unresectable or metastatic ESCC (CTR20181308). Although a large proportion of patients with ESCC have tumors with PD-L1 expression (18.4–82.8%) (20), how PD-L1-negative patients can benefit from immunotherapy needs to be explored.

Strategies to combine other treatment modalities such as radiotherapy are being investigated as means of improving the response rates to a PD-1/PD-L1 inhibitor (21). SBRT can cause more immunogenic death of tumor cells, promote tumor-associated antigen release and presentation, and induce stronger systemic antitumor effects (22). This response can be augmented by the addition of systemic immune-enhancement measures, such as the use of GM-CSF or PD-1/PD-L1 inhibitors (8, 9). Radiotherapy also significantly increases the infiltration of immune cells, thus changing the "immune desert" tumor microenvironment into "immune-inflamed" one (23, 24). Radiotherapy can not only promote antitumor immunity but also produce an immunosuppressive effect. PD-L1 expression can be significantly upregulated by radiotherapy (25), but this negative effect can be offset when combined with anti-PD-1/PD-L1 therapy. In addition, SBRT avoids lymphopenia, indicating a better combination strategy compared with conventionally fractionated radiotherapy or chemotherapy (26).

Several prospective clinical studies showed the safety and efficiency of SBRT combined with a PD-1 inhibitor. A phase I prospective clinical trial of SBRT combined with pembrolizumab in advanced solid tumors showed that the overall ORR was 13.2% with acceptable toxicity (27). Another phase II trial study (PEMBRO-RT) titled "SBRT (3 doses of 8 Gy) sequential pembrolizumab control single drug pembrolizumab in the treatment of advanced non-small cell lung cancer (NSCLC)," the ORR after 12 weeks was 36% in the study group vs. 18% in the control group. The subgroup analysis showed that PD-L1-negative patients benefited the most from radiotherapy without any increase in toxicity (10).

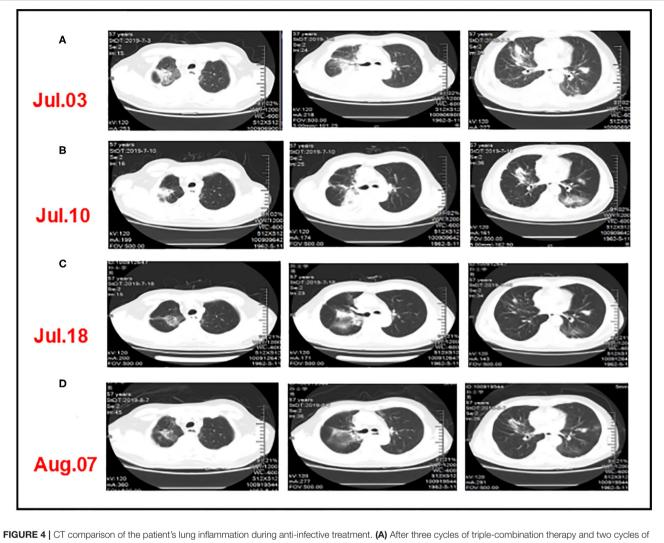

FIGURE 4 | CT comparison of the patient's lung inflammation during anti-infective treatment. (A) After three cycles of triple-combination therapy and two cycles of sintilimab monotherapy, chest computed tomography showed inflammatory changes in the lungs and partial lung consolidation. (B,C) The chest CT showed that pulmonary infiltration was absorbed after taking a sufficient amount of steroids and antibiotics. (D) The patient had a "flare" of pneumonitis symptoms when quickly tapered off steroids.

GM-CSF can promote the proliferation of dendritic cells and M1-type macrophages, and enhance antigen presentation to amplify the immune effect of the body (28, 29). The results of a clinical trial of GM-CSF combined with immune checkpoint inhibitors for advanced metastatic melanoma showed that the immune response disease control rate after 24 weeks was 41% and the ORR was 32% (11). The application of a PD-1 inhibitor combined with GM-CSF in the treatment of advanced biliary cancer was found to be safe and effective in a phase II study (14). A prospective study in 2015 showed that local radiotherapy combined with GM-CSF reinforced antitumor effects, inducing tumor regression outside the radiation field, which was called the abscopal effect (13).

In the present case, the lung lesions significantly reduced after three cycles of triple-combination therapy (Figure 2), but the mediastinal lymph nodes enlarged after three cycles of triple-combination therapy (Supplementary Figure 2). The use of PD-1 inhibitor was continued as maintenance treatment, and the lymph nodes shrunk 3 months later (Supplementary Figure 2), which might indicated pseudoprogression in lymph nodes related to T-cell infiltration rather than tumor cell proliferation (30). Unfortunately, we did not perform endoscopic lymph node aspiration for further confirmation. Dynamic efficacy predictors during cancer treatment were important areas of exploration. Some studies confirmed that high levels of tumor-infiltrating lymphocytes were associated with better survival in patients with ESCC (31, 32). Furthermore, several reports indicated that the efficacy of PD-1 inhibitors might be related to peripheral blood lymphocytes. Inflammatory markers such as neutrophil-tolymphocyte ratio (NLR), platelet-to-lymphocyte ratio (PLR), and lactate dehydrogenase (LDH) may be potential predictive and prognostic factors related to immunotherapy, as shown in recent studies (33–35). The NLR/PLR was defined as an absolute neutrophil/platelet count divided by an absolute lymphocyte count. However, no consistent cutoff values were obtained (34–36). In the present case, the NLR changes did not respond to the treatment effect (**Supplementary Figure 7**), but the PLR and LDH level decreased during the evaluation after two and three cycles of treatment, indicating the therapeutic effect (**Supplementary Figure 8**).

Although we innovatively used triple-combination therapy and achieved short-term benefits in this case, we do note that this patient had severe pneumonia which led to his death, suggesting that we should pay more attention to the safety of combination therapy. Some evidence has shown that administration of immune checkpoint inhibitors (ICI) after radiotherapy of lung lesions may cause recall effects (37, 38). Study showed that immune-related (IR) pneumonitis was more common in NSCLC patients treated with ICI who received curative-intent chest radiotherapy, but no radiotherapy parameter was significantly associated with IR pneumonitis (39). The PACIFIC study showed the safety of radiotherapy combined with ICI. Compared with the placebo group, the incidence of pneumonia or radiation pneumonitis in the durvalumab group was 33.9 and 24.8%, and that in grades 3 and 4 was 3.4 and 2.6%, respectively (40). PEMBRO-RT study showed that the incidence of pneumonia in the experimental group was more than that in the control group, but there was no significant difference in the grade 3 to 5 pneumonia (10). The sequence of radiotherapy combined with ICI is still controversial and the use of ICI after radiotherapy may reduce severe pneumonia just as PACIFIC and PEMBRO-RT study did. But KEYNOTE-799 indicated that chemoradiotherapy and simultaneous ICI were well tolerated, and the incidence of pneumonia above grade 3 was 3.4% (41).

In this case, the pneumonia was related to radiation dose of the right lung, for the right lung had been irradiated in 2018 and received three times of SBRT in 2019 (**Supplementary Figures 3–6**). It is unclear whether the ICI and GM-CSF can aggravate the initial lung injury caused by radiation. In the clinical course, the corticosteroids played important role in the treatment of pneumonia but rebound effects can occur if incorrect use of corticosteroids.

In summary, the triple-combination therapy was effective in the treatment of chemotherapy-refractory and PD-L1-negative

REFERENCES

- Fitzmaurice C, Abate D, Abbasi N, Abbastabar H, Abd-Allah F, Abdel-Rahman O, et al. Global, Regional, and National Cancer incidence, mortality, years of life lost, years lived with disability, and disability-adjusted life-years for 29 cancer groups, 1990 to 2017: a systematic analysis for the global Burden of Disease Study. *JAMA Oncol.* (2019) 5:1749–68. doi: 10.1001/jamaoncol. 2019.2996
- Prithviraj GK, Baksh K, Fulp W, Meredith K, Hoffe S, Shridhar R, et al. Carboplatin and paclitaxel as first-line treatment of unresectable or metastatic esophageal or gastric cancer. *Dis Esophagus*. (2015) 28:782–7. doi: 10.1111/dote.12279

metastatic ESCC, the suggested mechanism might involve the radio-sensitization of anti-PD-1 immunotherapy. Safety should be paid more attention to the combination therapy. Therefore, more clinical researches are needed to explore the efficacy and safety of triple-combination therapy and our related clinical research is ongoing (42) (chictr.org.cn No. ChiCTR 19000 20175).

DATA AVAILABILITY STATEMENT

All datasets presented in this study are included in the article/**Supplementary Material**.

ETHICS STATEMENT

The studies involving human participants were reviewed and approved by Ethics Committee of the Second Affiliated Hospital of Soochow University. The patients/participants provided their written informed consent to participate in this study. Written informed consent was obtained from the individual(s) for the publication of any potentially identifiable images or data included in this article.

AUTHOR CONTRIBUTIONS

All authors listed have made a substantial, direct and intellectual contribution to the work, and approved it for publication.

FUNDING

This work was supported by the National Natural Science Foundation of China (NO. 81773362), State Key Laboratory of Radiation Medicine and Protection, Soochow University, Suzhou, 215123, China (NO. KJS1961), Suzhou Key Laboratory for Combined Radiotherapy and Immunotherapy of Cancer (NO. szs2020309).

SUPPLEMENTARY MATERIAL

The Supplementary Material for this article can be found online at: https://www.frontiersin.org/articles/10.3389/fonc. 2020.01625/full#supplementary-material

- Liu Y, Ren Z, Yuan L, Xu S, Yao Z, Qiao L, et al. Paclitaxel plus cisplatin vs. 5-fluorouracil plus cisplatin as first-line treatment for patients with advanced squamous cell esophageal cancer. *Am J Cancer Res.* (2016) 6:2345–50.
- Hiramoto S, Kato K, Shoji H, Okita N, Takashima A, Honma Y, et al. A retrospective analysis of 5-fluorouracil plus cisplatin as first-line chemotherapy in the recent treatment strategy for patients with metastatic or recurrent esophageal squamous cell carcinoma. *Int J Clin Oncol.* (2018) 23:466–72. doi: 10.1007/s10147-018-1239-x
- Li J, Wang L. Efficacy and safety of apatinib treatment for advanced esophageal squamous cell carcinoma. *Onco Targets Ther.* (2017) 10:3965–9. doi: 10.2147/OTT.S132756
- 6. Huang J, Xiao J, Fang W, Lu P, Fan Q, Shu Y, et al. Anlotinib in chemotherapy-refractory metastatic esophageal squamous cell carcinoma

(ESCC): A randomized, double-blind, multicenter phase II trial. Am Soc Clin Oncol. (2019) 37:95. doi: 10.1200/JCO.2019.37.4_suppl.95

- Kojima T, Muro K, Francois E, Hsu C-H, Moriwaki T, Kim S-B, et al. Pembrolizumab vs. chemotherapy as second-line therapy for advanced esophageal cancer: phase III KEYNOTE-181 study. *Am Soc Clin Oncol.* (2019) 37(4_suppl.):2-2. doi: 10.1200/JCO.2019.37.4_suppl.2
- Bernstein MB, Krishnan S, Hodge JW, Chang JY. Immunotherapy and stereotactic ablative radiotherapy (ISABR): a curative approach? *Nat Rev Clin Oncol.* (2016) 13:516–24. doi: 10.1038/nrclinonc.2016.30
- Brooks ED, Chang JY. Time to abandon single-site irradiation for inducing abscopal effects. Nat Rev Clin Oncol. (2019) 16:123–35. doi: 10.1038/s41571-018-0119-7
- Theelen W, Peulen HMU, Lalezari F, van der Noort V, de Vries JF, Aerts J, et al. Effect of pembrolizumab after stereotactic body radiotherapy vs pembrolizumab alone on tumor response in patients with advanced non-small cell lung cancer: results of the PEMBRO-RT phase 2 randomized clinical trial. *JAMA Oncol.* (2019) 5:1276–82. doi: 10.1001/jamaoncol.2019.1478
- Kwek SS, Kahn J, Greaney SK, Lewis J, Cha E, Zhang L, et al. GM-CSF and ipilimumab therapy in metastatic melanoma: clinical outcomes and immunologic responses. *Oncoimmunology*. (2016) 5:e1101204. doi: 10.1080/2162402X.2015.1101204
- 12. Tian H, Shi G, Wang Q, Li Y, Yang Q, Li C, et al. A novel cancer vaccine with the ability to simultaneously produce anti-PD-1 antibody and GM-CSF in cancer cells and enhance Th1-biased antitumor immunity. *Signal Transduct Target Ther.* (2016) 1:16025. doi: 10.1038/sigtrans.2016.25
- Golden EB, Chhabra A, Chachoua A, Adams S, Donach M, Fenton-Kerimian M, et al. Local radiotherapy and granulocyte-macrophage colonystimulating factor to generate abscopal responses in patients with metastatic solid tumours: a proof-of-principle trial. *Lancet Oncol.* (2015) 16:795–803. doi: 10.1016/S1470-2045(15)00054-6
- Kelley RK, Mitchell E, Behr S, Hwang J, Keenan B, Cheung A, et al. Phase II trial of pembrolizumab (PEM) plus granulocyte macrophage colony stimulating factor (GM-CSF) in advanced biliary cancers (ABC). Am Soc Clin Oncol. (2018) 36:386. doi: 10.1200/JCO.2018.36.4_suppl.386
- Liu M, Cai X, Zeng Y. EP1. 04-28 The abscopal effects of the combination of radiotherapy and GM-CSF for patients with metastatic thoracic cancers. *J Thorac Oncol.* (2019) 14:S980. doi: 10.1016/j.jtho.2019.08.2153
- Doi T, Piha-Paul SA, Jalal SI, Saraf S, Lunceford J, Koshiji M, et al. Safety and antitumor activity of the anti-programmed death-1 antibody pembrolizumab in patients with advanced esophageal carcinoma. *J Clin Oncol.* (2018) 36:61–7. doi: 10.1200/JCO.2017.74.9846
- Shah MA, Kojima T, Hochhauser D, Enzinger P, Raimbourg J, Hollebecque A, et al. Efficacy and safety of pembrolizumab for heavily pretreated patients with advanced, metastatic adenocarcinoma or squamous cell carcinoma of the esophagus: the phase 2 KEYNOTE-180 study. *JAMA Oncol.* (2019) 5:546–50. doi: 10.1001/jamaoncol.2018.5441
- Kato K, Cho BC, Takahashi M, Okada M, Lin CY, Chin K, et al. Nivolumab vs. chemotherapy in patients with advanced oesophageal squamous cell carcinoma refractory or intolerant to previous chemotherapy (ATTRACTION-3): a multicentre, randomised, open-label, phase 3 trial. *Lancet Oncol.* (2019) 20:1506–17. doi: 10.1016/S1470-2045(19)30626-6
- Huang J, Xu B, Mo H, Zhang W, Chen X, Wu D, et al. Safety, activity, and biomarkers of SHR-1210, an anti-PD-1 antibody, for patients with advanced esophageal carcinoma. *Clin Cancer Res.* (2018) 24:1296–304. doi: 10.1158/1078-0432.CCR-17-2439
- Lawrence MS, Stojanov P, Polak P, Kryukov GV, Cibulskis K, Sivachenko A, et al. Mutational heterogeneity in cancer and the search for new cancerassociated genes. *Nature*. (2013) 499:214–8. doi: 10.1038/nature12213
- Kordbacheh T, Honeychurch J, Blackhall F, Faivre-Finn C, Illidge T. Radiotherapy and anti-PD-1/PD-L1 combinations in lung cancer: building better translational research platforms. *Ann Oncol.* (2018) 29:301–10. doi: 10.1093/annonc/mdx790
- Palma DA, Louie AV, Rodrigues GB. New strategies in stereotactic radiotherapy for oligometastases. *Clin Cancer Res.* (2015) 21:5198–204. doi: 10.1158/1078-0432.CCR-15-0822
- Demaria S, Coleman CN, Formenti SC. Radiotherapy: changing the game in immunotherapy. *Trends Cancer.* (2016) 2:286–94. doi: 10.1016/j.trecan.2016.05.002

- 24. Herrera FG, Bourhis J, Coukos G. Radiotherapy combination opportunities leveraging immunity for the next oncology practice. *CA Cancer J Clin.* (2017) 67:65–85. doi: 10.3322/caac.21358
- Oweida A, Lennon S, Calame D, Korpela S, Bhatia S, Sharma J et al. Ionizing radiation sensitizes tumors to PD-L1 immune checkpoint blockade in orthotopic murine head and neck squamous cell carcinoma. *Oncoimmunology.* (2017) 6:e1356153. doi: 10.1080/2162402X.2017.1356153
- 26. Crocenzi T, Cottam B, Newell P, Wolf RF, Hansen PD, Hammill C, et al. A hypofractionated radiation regimen avoids the lymphopenia associated with neoadjuvant chemoradiation therapy of borderline resectable and locally advanced pancreatic adenocarcinoma. *J Immunother Cancer.* (2016) 4:45. doi: 10.1186/s40425-016-0149-6
- Luke JJ, Lemons JM, Karrison TG, Pitroda SP, Melotek JM, Zha Y, et al. Safety and clinical activity of pembrolizumab and multisite stereotactic body radiotherapy in patients with advanced solid tumors. *J Clin Oncol.* (2018) 36:1611–8. doi: 10.1200/JCO.2017.76.2229
- Solinas G, Germano G, Mantovani A, Allavena P. Tumor-associated macrophages (TAM) as major players of the cancer-related inflammation. *J Leukoc Biol.* (2009) 86:1065–73. doi: 10.1189/jlb.0609385
- van de Laar L, Coffer PJ, Woltman AM. Regulation of dendritic cell development by GM-CSF: molecular control and implications for immune homeostasis and therapy. *Blood.* (2012) 119:3383–93. doi: 10.1182/blood-2011-11-370130
- Wolchok JD, Hoos A, O'Day S, Weber JS, Hamid O, Lebbe C, et al. Guidelines for the evaluation of immune therapy activity in solid tumors: immune-related response criteria. *Clin Cancer Res.* (2009) 15:7412–20. doi: 10.1158/1078-0432.CCR-09-1624
- 31. Qian D, Wang Y, Zhao G, Cao F, Er P, Chen X, et al. Tumor remission and tumor-infiltrating lymphocytes during chemoradiation therapy: predictive and prognostic markers in locally advanced esophageal squamous cell carcinoma. *Int J Radiat Oncol Biol Phys.* (2019) 105:319–28. doi: 10.1016/j.ijrobp.2019.06.079
- 32. Chen X, Zhang W, Qian D, Guan Y, Wang Y, Zhang H, et al. Chemoradiotherapy-Induced CD4(+) and CD8(+) T-cell alterations to predict patient outcomes in esophageal squamous cell carcinoma. *Front Oncol.* (2019) 9:73. doi: 10.3389/fonc.2019.00073
- Weide B, Martens A, Hassel JC, Berking C, Postow MA, Bisschop K, et al. Baseline biomarkers for outcome of melanoma patients treated with pembrolizumab. *Clin Cancer Res.* (2016) 22:5487–96. doi: 10.1158/1078-0432.CCR-16-0127
- 34. Pinto MP, Balmaceda C, Bravo ML, Kato S, Villarroel A, Owen GI, et al. Patient inflammatory status and CD4+/CD8+ intraepithelial tumor lymphocyte infiltration are predictors of outcomes in high-grade serous ovarian cancer. *Gynecol Oncol.* (2018) 151:10–7. doi: 10.1016/j.ygyno.2018. 07.025
- Zhao QT, Yuan Z, Zhang H, Zhang XP, Wang HE, Wang ZK, et al. Prognostic role of platelet to lymphocyte ratio in non-small cell lung cancers: a meta-analysis including 3,720 patients. *Int J Cancer.* (2016) 139:164–70. doi: 10.1002/ijc.30060
- Deng M, Ma X, Liang X, Zhu C, Wang M. Are pretreatment neutrophillymphocyte ratio and platelet-lymphocyte ratio useful in predicting the outcomes of patients with small-cell lung cancer? *Oncotarget*. (2017) 8:37200– 7. doi: 10.18632/oncotarget.16553
- Shibaki R, Akamatsu H, Fujimoto M, Koh Y, Yamamoto N. Nivolumab induced radiation recall pneumonitis after two years of radiotherapy. *Ann Oncol.* (2017) 28:1404–5. doi: 10.1093/annonc/mdx115
- Schoenfeld JD, Nishino M, Severgnini M, Manos M, Mak RH, Hodi FS. Pneumonitis resulting from radiation and immune checkpoint blockade illustrates characteristic clinical, radiologic and circulating biomarker features. J Immunother Cancer. (2019) 7:112. doi: 10.1186/s40425-019-0583-3
- Voong KR, Hazell SZ, Fu W, Hu C, Lin CT, Ding K et al. Relationship between prior radiotherapy and checkpoint-inhibitor pneumonitis in patients with advanced non-small-cell lung cancer. *Clin Lung Cancer*. (2019) 20:e470–9. doi: 10.1016/j.cllc.2019.02.018
- Antonia SJ, Villegas A, Daniel D, Vicente D, Murakami S, Hui R et al. Durvalumab after chemoradiotherapy in stage III non-small-cell lung cancer. N Engl J Med. (2017) 377:1919–29. doi: 10.1056/NEJMoa1709937

- Jabbour SK, Lee KH, Frost N, Kowalski D, Breder VV, Pollock T, et al. Phase II study of pembrolizumab (pembro) plus platinum doublet chemotherapy and radiotherapy as first-line therapy for unresectable, locally advanced stage III NSCLC: KEYNOTE-799. Am Soc Clin Oncol. (2020) 38:9008. doi: 10.1200/JCO.2020.38.15_suppl.9008
- 42. Kong Y, Zhao X, Zou L, Xing P, Ma Y, Tian Y, et al. PD-1 inhibitor combined with radiotherapy and GM-CSF as salvage therapy in patients with chemotherapy-refractory metastatic solid tumors. *Am Soc Clin Oncol.* (2020) 38:e15173. doi: 10.1200/JCO.2020.38.15_suppl. e15173

Conflict of Interest: The authors declare that the research was conducted in the absence of any commercial or financial relationships that could be construed as a potential conflict of interest.

Copyright © 2020 Zhao, Kong and Zhang. This is an open-access article distributed under the terms of the Creative Commons Attribution License (CC BY). The use, distribution or reproduction in other forums is permitted, provided the original author(s) and the copyright owner(s) are credited and that the original publication in this journal is cited, in accordance with accepted academic practice. No use, distribution or reproduction is permitted which does not comply with these terms.