

Glycodelin As A Biomarker Of Advanced Lung Adenocarcinoma Brain Metastases In Patients Treated With EGFR Tyrosine Kinase Inhibitors

This article was published in the following Dove Press journal:
Cancer Management and Research

Zexu Ni^{1,*}
Lingling Zhang^{2,3,*}
Jinhua Zheng¹
Xiaojie Su¹
Shucaï Zhang²

¹Department of Pathology, Dongguan Tungwah Hospital, Dongguan 523110, People's Republic of China; ²Department of Oncology, Beijing Chest Hospital, Capital Medical University; Beijing Tuberculosis and Thoracic Tumor Research Institute, Beijing 101149, People's Republic of China; ³Department of Oncology, Peking University International Hospital, Beijing 102206, People's Republic of China

*These authors contributed equally to this work

Objective: Brain metastasis (BM) is a serious complication of advanced lung adenocarcinoma and is a prominent factor leading to lung cancer mortality. In this study, the expression of the glycodelin protein was analyzed in EGFR-mutant tyrosine kinase inhibitor-sensitive advanced lung adenocarcinoma.

Methods: This study features a retrospective analysis of 74 advanced lung adenocarcinoma patients treated at our hospital from January 2010 to December 2017. The expressions of glycodelin were assessed by standard immunohistochemistry and correlated with clinicopathological factors and overall survival (OS) outcomes.

Results: Patients with advanced lung adenocarcinoma with glycodelin overexpression were prone to BM ($P < 0.05$), and exhibited significantly shortened OS (11.8 months vs 20.4 months, $P < 0.05$). Multivariate regression analysis showed that overexpression of glycodelin and brain metastases were independent factors affecting the prognosis of advanced lung adenocarcinoma ($P < 0.05$).

Conclusion: The overexpression of glycodelin is closely related to the presence of brain metastasis in lung adenocarcinoma, and can be used as an auxiliary diagnostic index for prognosis of advanced lung adenocarcinoma.

Keywords: glycodelin, advanced lung adenocarcinoma, brain metastasis, prognosis

Introduction

Lung cancer is the leading cause of cancer death worldwide, and its morbidity and mortality are rapidly increasing.¹ Non-small-cell lung cancer (NSCLC) accounts for approximately 85% of lung cancer cases.² Lung adenocarcinoma with epidermal growth factor (EGFR) gene mutations can benefit significantly from EGFR tyrosine kinase inhibitors (TKI), which have become the first-line therapy for patients harboring such cancers. However, prognosis for patients with advanced lung adenocarcinoma is still poor, especially for patients with brain metastases (BM). The median overall survival of lung adenocarcinoma patients with BM is approximately 9.3–19.1 months.^{3,4} The development of clinically useful prognostic molecular markers is crucial to identify subsets of advanced lung adenocarcinoma patients with poor survival outcomes.

Glycodelin is a protein that has been well described during the menstrual cycle and pregnancy.^{5,6} Besides its function during pregnancy and implantation, glycodelin is overexpressed in hormone-related cancers, such as ovarian cancer and breast cancer.^{7,8} Additionally, glycodelin is also expressed in melanoma, malignant

Correspondence: Shucaï Zhang
Department of Oncology, Beijing Chest Hospital, Capital Medical University;
Beijing Tuberculosis and Thoracic Tumor Research Institute, Beijing 101149,
People's Republic of China
Email sczhang6304@163.com

pleural mesothelioma, and NSCLC.^{9,10} The prognostic value of glycodeilin expression in NSCLC has been previously described,¹¹ but whether its expression is associated with clinicopathologic features like BM and EGFR mutation has not been reported.

The aim of this study was to evaluate glycodeilin expression levels in advanced lung adenocarcinoma by standard immunohistochemistry (IHC) in order to interrogate potential associations between glycodeilin expression and brain metastasis and poor survival outcome.

Methods

Patients

The clinical study was reviewed and approved by Medical Ethics Committee of Donghua Hospital of Dongguan (Guangdong, China) and informed consent forms were signed by all patients or guardians. We retrospectively collected clinical information from 74 patients with histologically confirmed metastatic lung adenocarcinoma, treated at the Donghua Hospital of Dongguan from January 2010 to December 2017. We examined patients whose cancers harbored activating EGFR mutation (exon 19 deletion or exon 21 L858R mutation) who were treated with EGFR-TKI in the first or second-line setting. The inclusion criteria were as follows: patients diagnosed as stage IV pulmonary adenocarcinoma by bronchus or CT-guided biopsy; EGFR exon 19 or 21 activating mutation present, and patient received EGFR-TKIs during the treatment; Eastern Cooperative Oncology Group performance status (ECOG) was 0–2; function of the bone marrow, heart, liver, kidney and other organs was not abnormal; lesions measured by imaging; survival period longer than 3 months; and a brain enhancement MRI was performed before treatment. Patients with arteriovenous thrombosis, active infection, cardiovascular infarction, stroke, and severe trauma were excluded.

Immunohistochemistry (IHC)

Before the first-line therapy, tumor tissue samples were obtained for immunohistochemical (IHC) evaluation of glycodeilin overexpression, as previously described.¹² After incubation in methanol/H₂O₂ for 30 min, sections were washed in phosphate buffered saline (PBS), then treated with goat serum (Vectastain[®] ABC kit, Vector Laboratories, Burlingame, CA, USA). Incubation with polyclonal anti-glycodeilin antibody (sc-12289, Santa Cruz Biotechnology, Heidelberg, Germany) was performed overnight at 4°C. Sections were then incubated

with biotinylated secondary goat-anti-rabbit antibody (Vectastain[®] ABC kit) and avidin-biotinylated peroxidase (Vectastain[®] ABC kit). Peroxidase staining reaction was performed with 1 mg/mL diaminobenzidine/H₂O₂ for 5 min, and the reaction was stopped with tap water. Sections were counterstained with hematoxylin and then cover-slipped. For controls, the primary antibody was replaced with pre-immune rabbit serum. Staining was observed with an Olympus BX51 microscope (Olympus Corporation, Tokyo, Japan).

IHC Evaluation

Glycodeilin staining was mainly observed in the cytoplasm, and positively stained cells were brown or yellow. The immunostaining was evaluated with a semi-quantitative scoring system based on a combination of staining intensity and the proportion of the stained tumor cells.¹³ The immunoreactive score (values 0–9) was calculated by multiplying the signal intensity (negative = 0; weakly positive = 1; moderate positive = 2; strong positive = 3) and the percentage of positive tumor cells (< 10% = 1; 10–50% = 2; > 50% = 3). An immunoreactive score of 4 was determined to be the cut-off point to consider glycodeilin overexpression. Stained sections were evaluated independently by two pathologists who were blind to patient information. If the results were different, a third pathologist would evaluate for confirmation.

Follow Up

All patients were followed up from the initial treatment through December 2018, using outpatient review or telephone follow-up. The routine items informed by outpatient reexamination include craniocerebral MRI, chest CT, upper abdominal CT, radionuclide bone imaging, and superficial lymph node ultrasonography. Overall survival (OS) was the time from initial treatment to death or last follow-up.

Statistical Analysis

Statistical analysis was performed using SPSS 19.0 statistical software (SPSS Inc., Chicago, IL, USA). Correlation between overexpression and clinicopathological characteristics was evaluated by the Pearson Chi-square test. Survival curves were plotted using the Kaplan–Meier method and differences in survival rate were assessed using the log rank test. Univariate and multivariate analysis of prognostic factors was performed using Cox proportional hazards modeling. A two-sided P-value < 0.05 was considered statistically significant.

Results

Glycodelin Expression And Clinicopathological Features

Overall, 40 patients were female, and the mean patient age was 55.1 years (± 10.2). Fifteen patients developed brain metastasis. We found that 40.5% (30/74) of the advanced lung adenocarcinoma patients exhibited strong glycodelin expression by immunohistochemical staining (Figure 1). Further histopathological analysis (Table 1) showed that glycodelin overexpression was associated with age, and the risk of brain metastasis in patients with overexpression of glycodelin was significantly increased ($P < 0.05$). There were no significant differences in glycodelin expression associated with smoking status or gender ($P > 0.05$).

Glycodelin Overexpression And Prognosis

OS in the glycodelin overexpression group was 11.8 months (95% CI 9.8–13.8 months), and was significantly shorter compared to 20.5 months in the glycodelin negative group (95% CI 15.8–24.1 months; $P < 0.001$; Figure 2). We performed multivariate Cox model analyses to determine whether glycodelin and clinicopathological factors are independent predictors of OS outcome in patients with advanced lung adenocarcinoma. We found that over expression of glycodelin (HR 3.02, 95% CI 1.68–4.80, $P < 0.001$) and brain metastasis (HR 0.32, 95% CI 0.11–3.2, $P = 0.04$) were both independent factors significantly correlated with poor OS for patients with advanced lung adenocarcinoma (Table 2).

Discussion

Glycodelin is overexpressed in several kinds of cancer, including NSCLC. According to previous reports, glycodelin

overexpressed in more than 75% of lung adenocarcinoma.^{10,11}

In this study, the expression levels of glycodelin were significantly overexpressed in 40.5% of lung adenocarcinomas, which is lower than previously reported. This may be due to the high cutoff value chosen to indicate overexpression, and the patient cohort in our study is larger than in previous reports. Additionally, ethnic differences may also affect the expression of glycodelin. We found that overexpression of glycodelin is associated with age and brain metastasis, and was not significantly associated with smoking status, gender, or EGFR mutation subtype; these results need to be further confirmed in a larger study population.

These data demonstrate that glycodelin may be a valuable biomarker for NSCLC diagnosis, monitoring, and prognosis. It has been reported that glycodelin expression is a poor prognostic factor for NSCLC patients, especially for female patients,^{11,12} our study yielded a similar result, as the OS for adenocarcinoma patients treated with EGFR-TKIs was 11.8 months in the glycodelin overexpression group and 20.5 months in the glycodelin negative group. This difference in survival may be due to the immunomodulatory functions of glycodelin. Previous reports indicated that higher glycodelin expression may increase immune system suppression and promote the metastatic spread of tumor cells.¹¹ Glycodelin overexpression has been associated with the activation of a number of signaling pathways, and glycodelin expression in lung cancer cell lines was associated with the transforming growth factor (TGF)- β pathway, the phosphoinositide 3-kinase (PI3K)/protein kinase B (AKT) pathway, and the mitogen-activated protein kinase kinase (MEK)/extracellular-signal regulated kinases (ERK) pathway,¹⁴ these data need to be further confirmed in vivo.

In this study, we discovered that the risk of brain metastasis was increased in patients with advanced lung

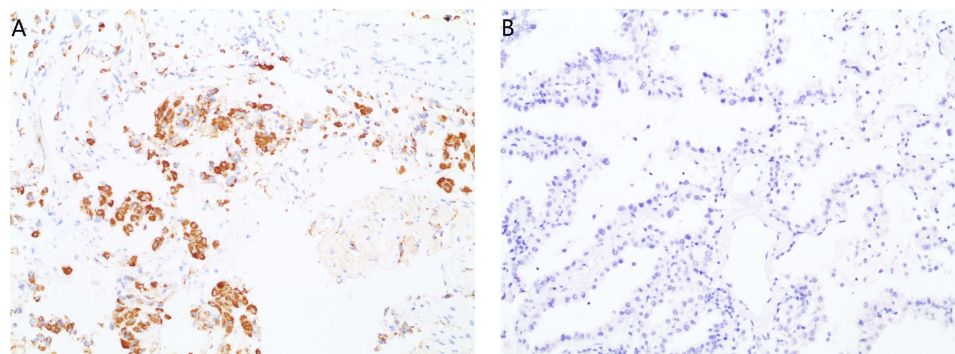

Figure 1 Positive (A) and negative (B) Glycodelin protein expression by immunohistochemistry in advanced lung adenocarcinoma (original magnification 200 \times).

Table 1 Relationship Between Glycodelin Protein Expression And Clinicopathological Characteristics In Advanced Adenocarcinoma Patients (n=74)

| Factors | Glycodelin Protein Expression | | P |
|-----------------------|-------------------------------|----------|---------|
| | Negative | Positive | |
| Age(years) | | | |
| <60 | 33 | 12 | |
| ≥60 | 11 | 18 | <0.05* |
| Gender | | | |
| Male | 19 | 15 | |
| Female | 25 | 15 | 0.56 |
| History of smoking | | | |
| Never | 28 | 21 | |
| Smoker | 16 | 9 | 0.57 |
| ECOG PS | | | |
| 0-1 | 19 | 8 | |
| 2 | 25 | 22 | 0.15 |
| Brain metastasis | | | |
| Absent | 40 | 19 | |
| Present | 4 | 11 | < 0.05* |
| EGFR mutation subtype | | | |
| Exon 19 del | 20 | 19 | |
| L858R mutation | 24 | 11 | 0.13 |

Note: *P< 0.05 was considered statistically significant.

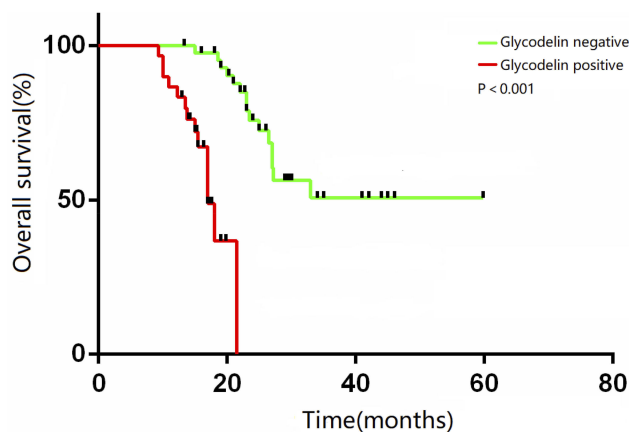

Figure 2 Kaplan-Meier curves of overall survival in advanced lung adenocarcinoma patients.

adenocarcinoma harboring glycodelin overexpression. NSCLC BM patients often have poor prognosis, with a median overall survival time of only 7 months.¹⁵ The median survival time of BM patients with tumoral EGFR mutations is more favorable, and ranges from 19 to 26 months,^{4,16} though slightly improved, this poor survival

Table 2 Multivariate Cox Regression Analysis Of Factors Possibly In Influencing Overall Survival In Patients With Advanced NSCLC (n= 74)

| Variable | HR (95% CI) | P-value |
|-------------------------------|------------------|----------|
| Gender | | |
| Male | 1 | |
| Female | 0.83 (0.22–2.15) | 0.78 |
| Age(years) | | |
| <60 | 1 | |
| ≥60 | 1.16(0.47 –2.88) | 0.59 |
| ECOG PS | | |
| 1 | 1 | |
| ≥2 | 1.37(0.55–2.82) | 0.48 |
| History of moking | | |
| Never | 1 | |
| Smoker | 1.56(0.56–2.86) | 0.55 |
| Brain metastasis | | |
| Presen | 1 | |
| Absent | 0.32(0.11–3.2) | 0.04* |
| Glycodelin protein expression | | |
| Negative | 1 | |
| Positive | 3.02(1.68–4.80) | <0.001** |

Notes: P<0.05 marked with*; P<0.001 marked with**.

time remains unsatisfactory. All of the patients in our study were treated with first generation EGFR-TKI drugs; these first-generation drugs are inefficient at penetrating the blood-brain barrier, and cannot control brain metastatic disease, which ultimately leads to patient mortality. Targeting glycodelin might be a new therapeutic strategy for the treatment of NSCLC BM patients. Whether glycodelin overexpression directly affects the sensitivity to first generation TKI drugs remains to be confirmed. In addition, it remains to be determined whether glycodelin expression is important in the prognosis of patients treated with oxetinib, a third-generation TKI drug that can efficiently penetrate the blood-brain barrier.

Our study had several limitations. First, this was a retrospective study, not a prospective study. Second, there are inherent methodological limitations and variations in the performance and scoring of standard IHC analysis and results, such as were used in this study. Furthermore, additional studies with a larger clinical sample cohort from different centers would be of value to further validate our results. Our results require further confirmation in a larger number of advance lung adenocarcinoma cases.

In summary, this study demonstrated that glycodeilin overexpression is an independent prognostic factor for poor overall survival in advanced lung adenocarcinoma patients with EGFR-TKI sensitive mutations. Moreover, the risk of brain metastasis is increased in patients with glycodeilin overexpression. Further study is warranted to determine if interfering with the protein functions of glycodeilin improves patient survival.

Acknowledgments

Lingling Zhang is currently working in the Department of Oncology, Peking University International Hospital, Beijing 102206, People's Republic of China Zexu Ni and Lingling Zhang are co-first authors for this study.

Disclosure

The authors report no conflicts of interest in this work.

References

1. Siegel RL, Miller KD, Jemal A. Cancer statistics, 2018. *CA Cancer J Clin.* 2018;68(1):7–30. doi:10.3322/caac.21442
2. Ettinger DS, Akerley W, Borghaei H, et al. Non-small cell lung cancer. *JNCCN.* 2012;10(10):1236–1271.
3. Baek MY, Ahn HK, Park KR, et al. Epidermal growth factor receptor mutation and pattern of brain metastasis in patients with non-small cell lung cancer. *Korean J Intern Med.* 2018;33(1):168–175. doi:10.3904/kjim.2015.158
4. Welsh JW, Komaki R, Amini A, et al. Phase II trial of erlotinib plus concurrent whole-brain radiation therapy for patients with brain metastases from non-small-cell lung cancer. *J Clin Oncol.* 2013;31(7):895–902. doi:10.1200/JCO.2011.40.1174
5. Bersinger NA, Birkhauser MH, Yared M, Wunder DM. Serum glycodeilin pattern during the menstrual cycle in healthy young women. *Acta Obstet Gynecol Scand.* 2009;88(11):1215–1221. doi:10.3109/00016340903294264
6. Alok A, Karande AA. The role of glycodeilin as an immune-modulating agent at the feto-maternal interface. *J Reprod Immunol.* 2009;83(1–2):124–127. doi:10.1016/j.jri.2009.06.261
7. Mandelin E, Lassus H, Seppala M, et al. Glycodeilin in ovarian serous carcinoma: association with differentiation and survival. *Cancer Res.* 2003;63(19):6258–6264.
8. Hautala LC, Greco D, Koistinen R, et al. Glycodeilin expression associates with differential tumour phenotype and outcome in sporadic and familial non-BRCA1/2 breast cancer patients. *Breast Cancer Res Treat.* 2011;128(1):85–95. doi:10.1007/s10549-010-1065-y
9. Schneider MA, Muley T, Kahn NC, et al. Glycodeilin is a potential novel follow-up biomarker for malignant pleural mesothelioma. *Oncotarget.* 2016;7(44):71285–71297. doi:10.18632/oncotarget.12474
10. Schneider MA, Granzow M, Warth A, et al. Glycodeilin: a new biomarker with immunomodulatory functions in non-small cell lung cancer. *Clin Cancer Res.* 2015;21(15):3529–3540. doi:10.1158/1078-0432.CCR-14-2464
11. Schneider MA, Muley T, Weber R, et al. Glycodeilin as a serum and tissue biomarker for metastatic and advanced NSCLC. *Cancers.* 2018;10(12). doi:10.3390/cancers10110400.
12. Kunert-Keil C, Steinmuller F, Jeschke U, Gredes T, Gedrange T. Immunolocalization of glycodeilin in human adenocarcinoma of the lung, squamous cell carcinoma of the lung and lung metastases of colonic adenocarcinoma. *Acta Histochem.* 2011;113(8):798–802. doi:10.1016/j.acthis.2010.11.009
13. Spano JP, Andre F, Morat L, et al. Chemokine receptor CXCR4 and early-stage non-small cell lung cancer: pattern of expression and correlation with outcome. *Ann Oncol.* 2004;15(4):613–617. doi:10.1093/annonc/mdh136
14. Weber R, Meister M, Muley T, et al. Pathways regulating the expression of the immunomodulatory protein glycodeilin in non-small cell lung cancer. *Int J Oncol.* 2019;54(2):515–526. doi:10.3892/ijo.2018.4654
15. Zimmermann S, Dziadziuszko R, Peters S. Indications and limitations of chemotherapy and targeted agents in non-small cell lung cancer brain metastases. *Cancer Treat Rev.* 2014;40(6):716–722. doi:10.1016/j.ctrv.2014.03.005
16. Jiang T, Su C, Li X, et al. EGFR TKIs plus WBRT demonstrated no survival benefit other than that of TKIs alone in patients with NSCLC and EGFR mutation and brain metastases. *J Thorac Oncol.* 2016;11(10):1718–1728. doi:10.1016/j.jtho.2016.05.013

Cancer Management and Research

Publish your work in this journal

Cancer Management and Research is an international, peer-reviewed open access journal focusing on cancer research and the optimal use of preventative and integrated treatment interventions to achieve improved outcomes, enhanced survival and quality of life for the cancer patient.

Submit your manuscript here: <https://www.dovepress.com/cancer-management-and-research-journal>

Dovepress

The manuscript management system is completely online and includes a very quick and fair peer-review system, which is all easy to use. Visit <http://www.dovepress.com/testimonials.php> to read real quotes from published authors.