Can CAPRIN-1 Be Responsible for the Recurrence Potential of Odontogenic Keratocysts?

Nelli Yildirimyan¹, Mehmet Ali Altay², İrem Hicran Özbudak³

¹Department of Oral and Maxillofacial Surgery, School of Dentistry, Istanbul Medipol University, Istanbul, Türkiye. ²Department of Oral and Maxillofacial Surgery, School of Dentistry, Akdeniz University, Antalya, Türkiye. ³Department of Pathology, School of Medicine, Akdeniz University, Antalya, Türkiye.

Corresponding Author: Nelli Yildirimyan Istanbul Medipol Universitesi Birlik Mah. Bahçeler Cad. No:5 Esenler/İstanbul 34231 Türkiye Phone: +90-535-748-6808 E-mail: <u>nelli.yildirimyan@medipol.edu.tr</u>

ABSTRACT

Objectives: The purpose of this retrospective study is to compare dentigerous cysts and odontogenic keratocysts for cytoplasmic activation/proliferation - associated protein-1 antibodies via immunohistochemical staining to obtain a new perspective about the specific behavioural characteristics of odontogenic keratocysts at the molecular level.

Material and Methods: Forty dentigerous cysts (DC) and forty odontogenic keratocysts (OKC) tissue samples were examined using immunohistochemical staining to detect cytoplasmic activation/proliferation - associated protein-1 (CAPRIN-1) antibodies. Nuclear and/or cytoplasmic staining was evaluated as "positive". Cell staining rate (%) and cell staining intensity were determined, and a staining intensity distribution (SID) score was calculated for each sample. Cases were considered "negative" if they showed no staining for CAPRIN-1 antibodies, thus were given a SID score of zero. According to the SID scores, the expression levels were rated as negative, mild, moderate, or high.

Results: Of 80 samples, 16 that could adversely affect immunohistochemical evaluation were excluded. Ten negative, 21 positive and three negative, 30 positive CAPRIN-1 expressions were observed in DC and OKC groups, respectively. The difference between the negative and positive cases within groups was significant only in the OKC group (P = 0.000). The SID score range and mean were 0 to 160 and 31.1 (SD 35.7) for DC and 0 to 160 and 57.3 (SD 42.3) for OKC groups. CAPRIN-1 expression was significantly higher in the OKC group (P = 0.043).

Conclusions: The molecular basis for increased mitotic activity, high recurrence rates or presence of satellite cysts in odontogenic keratocysts may be attributed to the expression of cytoplasmic activation/proliferation - associated protein-1.

Keywords: cell proliferation; dentigerous cyst; jaw cysts; odontogenic cysts; recurrence.

Accepted for publication: 29 June 2024 **To cite this article:** Yildirimyan N, Altay MA, Özbudak İH. Can CAPRIN-1 Be Responsible for the Recurrence Potential of Odontogenic Keratocysts? J Oral Maxillofac Res 2024;15(2):e4 URL: <u>http://www.ejomr.org/JOMR/archives/2024/2/e4/v15n2e4.pdf</u> doi: <u>10.5037/jomr.2024.15204</u>

INTRODUCTION

Dentigerous cyst (DC) is a developmental odontogenic cyst that originates from the follicle around the crown of an unerupted or partially erupted tooth [1]. DC is the second most common odontogenic cyst making up almost 20% of all odontogenic cysts [2]. Another developmental odontogenic cyst is the odontogenic keratocyst (OKC) which is the third most common odontogenic cyst responsible for almost 10 to 20% of all odontogenic cysts [3]. OKCs are unique pathologies due to their locally aggressive behaviour, high recurrence rate and characteristic histologic appearance. OKCs treated with enucleation only have a recurrence rate of approximately one in four cases. Recurrences are observed even when Carnoy's solution is applied or OKCs are treated with resection, but at lower rates [4].

p16 is an essential gene that controls the cell cycle. It slows down the cell cycle by inactivating certain cyclin-dependent kinases (CDKs) [5]. p16 prevents any uncontrollable proliferations at the G1 - S interphase of the cell cycle. Therefore, p16 is considered essential in tumour progression $[\underline{6}]$. On the other hand, cytoplasmic activation/proliferation associated protein-1 (CAPRIN-1) is an RNA-binding protein (RBP) that ensures cellular homeostasis via its involvement in RNA regulatory processes [7]. CAPRIN-1 accelerates the cell cycle from G1 to S phase and promotes cell growth. Cells with no CAPRIN-1 expression exhibit delays to progress from G1 to early S phase [8]. Thus, CAPRIN-1 has a role in tumour growth and tumour invasion, and is also blamed to accelerate processes related to tumorigenesis [9]. When suppressed, CAPRIN-1 decreases the cell's proliferation rate and prolongs the G1 phase of the cell cycle [10].

To the authors' knowledge, this study is the first to investigate and compare CAPRIN-1 expression in both OKCs and DCs. It aims to provide an explanation for specific features of odontogenic keratocysts, such as their high recurrence potential and aggressive character, at a molecular level. Main null hypothesis of this retrospective study is that there will be no differences in cytoplasmic activation/ proliferation - associated protein-1 expressions between odontogenic keratocysts and dentigerous cysts.

MATERIAL AND METHODS

Forty patients each, with a diagnosis of either DC or OKC, were randomly selected from the hospital database. All patients were operated on at Akdeniz University, Faculty of Dentistry, Department of Oral and Maxillofacial Surgery between January 6, 2014 and December 27, 2019 and the diagnoses were made by the Department of Pathology at Akdeniz University, Faculty of Medicine (Antalya, Turkey). Syndromic cases of OKC were not included in this study. Paraffin-embedded tissue blocks of archived samples were used for immunohistochemical (IHC) analysis. Pathological diagnoses were made according to the updated fourth edition of World Health Organization's Classification of Head and Neck Tumors [1]. Patient details (age, gender, and location of pathology) were obtained from hospital records. This study followed The Declaration of Helsinki on medical protocol. This project has been reviewed and approved by the regional Ethical Review Board, Akdeniz University (Protocol No. 2018-746).

Two tissue sections were obtained from each paraffinembedded tissue sample. One of them was stained using hematoxylin and eosin stain and was used as control. The other tissue section underwent IHC staining using CAPRIN-1 antibody. Breast and prostate cancer tissues were used for positive control testing (Figure 1).

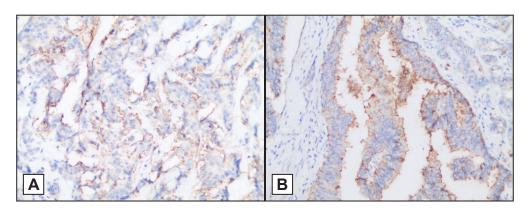

Figure 1. Breast (A) and prostate cancer (B) tissue samples, CAPRIN-1 positive control testing (hematoxylin and eosin stain, original magnification x40).

IHC staining of paraffin-embedded tissue samples of DC and OKC were completed according to the protocol and guidelines of the manufacturer (Applied Biological Materials Inc.; British Columbia, Canada: <u>https://www.abmgood.com</u>) using the Dako Omnis (Agilent Technologies Company; Santa Clara, CA, USA) device.

All evaluations were made under a light microscope Leica DM2500 (Leica Microsystems CMS GmbH; Wetzlar, Germany). Both cytoplasmic and nuclei stainability for CAPRIN-1 in the epithelium was considered "positive". Positive cases were further described by the rate of cell staining, expressed as percentage, according to the number of cells stained. A staining intensity value of +1, +2, or +3 was assigned for weakly, moderately, or strongly stained tissue samples, respectively. Then a staining intensity distribution (SID) score was calculated by multiplying the rate of cell staining by the staining intensity value. Cases with no staining were considered "negative" and were assigned a SID score of zero. CAPRIN-1 antibody expression level was graded according to the SID scores (Table 1).

Statistical analysis

Normal distribution of data was evaluated using the Shapiro-Wilk test. Either parametric or nonparametric tests were applied according to the distribution normality of the evaluated parameters. Continuous variables were expressed as mean,

 Table 1. CAPRIN-1 antibody expression level grading

Staining intensity distribution score	Overall CAPRIN-1 expression level	
No expression $= 0$	Negative	
1 - 100	Mild	
101 - 200	Moderate	
201 - 300	High	

standard deviation (SD) or minimum and maximum values. Categorical variables were presented as numbers or percentages. One sample binomial, one sample chi-square (χ^2), one sample Kolmogorov-Smirnov, independent samples t-test or Mann-Whitney U test was used according to the normality or continuity of data. IBM SPSS[®] version 22 (IBM Corp.; Armonk, NY, USA) statistical package program was used for all calculations. A statistical significance level was set at P < 0.05.

RESULTS

Sixteen tissue sections, nine from the DC and seven from the OKC group, were excluded from the study due to impaired epithelial integrity (n = 5) and severe inflammation that could negatively affect the IHC evaluation (n = 11). Therefore, 31 and 33 tissue sections from the DC and OKC groups were examined, respectively. Consort flow diagram was used to describe the study design and groups (Figure 2).

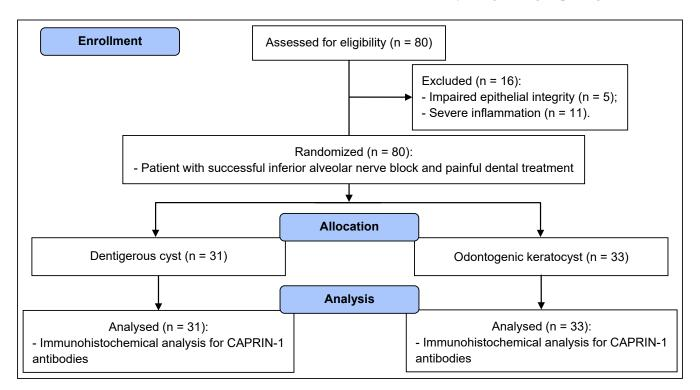

Figure 2. The CONSORT flow diagram.

Parameter Age (mean [SD])		Dentigerous cyst (n)	Odontogenic keratocyst (n)	P-value
		44.97 (SD 14.4)	37.15 (SD 16.64)	0.049ª
Gender	Female	6	9	> 0.05
	Male	25	24	
Location	Maxilla	2	8	> 0.05
	Mandible	29	25	
Staining intensity distribution (mean	1 [SD])	31.1 (SD 35.7)	57.3 (SD 42.3)	0.000 ^b
CAPRIN-1 expression level	Negative (0)	10	3	0.043°
	Mild	20	26	
	Moderate	1	4	
	High	-	-	-
CAPRIN-1 staining	Positive	21	30	0.04 ^d
	Negative	10	3	

Table 2. Detailed study data

^aStatistically significant at P < 0.05 (one sample Kolmogorov-Smirnov test).

 $^{\mathrm{b}}$ Statistically significant at P < 0.05 (Mann-Whitney U test).

°Statistically significant at P < 0.05 (chi-square test).

dStatistically significant at P < 0.05 (chi-square test).

SD = standard deviation; n = number.

All analysed parameters are summarized in Table 2. The incidence of both DC and OKC (Figure 3 and 4) was found to be statistically significantly higher in males than females (DC, P = 0.001; OKC, P = 0.015). However, there was no statistically significant difference between the DC and OKC groups in terms of gender distribution (P = 0.455). The age ranges of DC and OKC groups were 10 to 76 and 15 to 70, respectively. A statistically significant difference was found in terms of age between the groups (P = 0.049). Both DC and OKC were observed more frequently in the mandible (DC, P = 0.005; OKC, P = 0.005), but the difference between groups was not significant (P = 0.052).

IHC analysis for CAPRIN-1 revealed that within the DC group, the difference between negative and positive staining was not statistically significant (P = 0.72). Unlike DC, the OKC group showed a statistically significant difference between negative and positive cases in terms of staining (P = 0.000). The analysis between DC and OKC groups revealed a statistically significant difference for CAPRIN-1 staining (P = 0.04), as well as in terms of expression levels (P = 0.043), thus the null hypothesis was rejected.

DISCUSSION

DCs and OKCs are two commonly encountered pathological entities of the maxillofacial region.

OKCs have been classified under cysts and tumours at different times. This study followed the present WHO classification (2017) guidelines for OKCs [2]. Literature supports that both DC and OKC are more common among men and that it is almost 1.5 times higher than in women [11,12]. Demographic data collected on gender from this study is in line with the literature. When it comes to age, DC and OKC are mostly diagnosed at an age distribution of 10 to 30 and 10 to 40 years of age, respectively [13]. Mean age for a diagnosis of DC is reported as 32.8 and of OKC is 40.5 years [12]. This study reports a higher mean age for DC than OKC, which contradicts the literature but has been attributed to the relatively smaller sample size. Both DC and OKC are encountered more in the mandible than maxilla, which is attributed to the third molars that often stay impacted [3,11,14,15]. The result from this study also supports this data.

OKCs were re-classified under odontogenic cysts in 2017 due to insufficient evidence for their neoplastic origin; however, features specific to OKCs, such as the presence of satellite cysts and the high recurrence rate, have not changed [1,15]. Nevertheless, a molecular or cellular mechanism for these properties has not been fully elucidated even though its pathological definition has changed from tumour [13,16]. Recent studies focus on tumour to cyst suppressor genes, tissue oncogenes or inflammatory mediators in order to shine light on the development and unique characteristics of pathological entities on OKCs [17-19]. Several studies revealed

x10

x20

x20

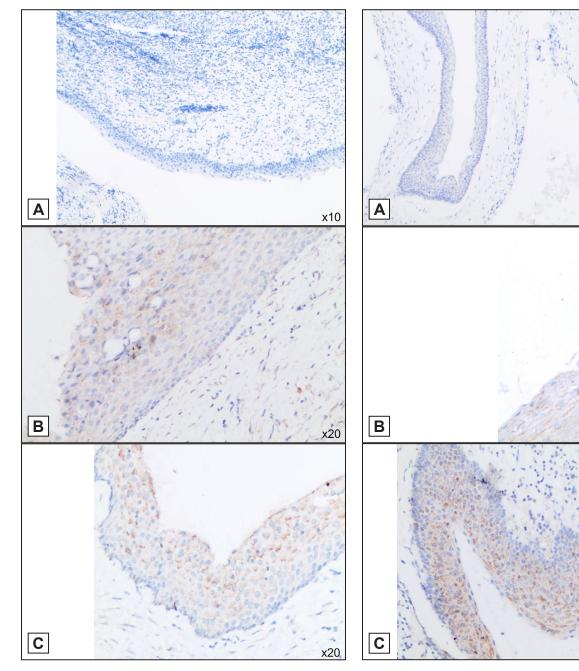

Figure 3. Hematoxylin and eosin stain: A = DC negative CAPRIN-1 expression (original magnification x10); B = DC mild CAPRIN-1 expression (original magnification x20); C = DC moderate CAPRIN-1 expression (original magnification x20).

that the expression of certain proteins in the OKC epithelium differs from other odontogenic cysts, which may result in cell cycle abnormalities [20,21]. CAPRIN-1 is a phosphoprotein associated with activation and proliferation and it is observed in all vertebrates [10]. CAPRIN-1 has been detected in various organs of the human body, including thymus, spleen, kidney, and liver [7-9,22,23]. Research on CAPRIN-1 not only shows its critical role in cell proliferation but also its importance regarding the development and function of the immune system, due to increased levels of CAPRIN-1 in

Figure 4. Hematoxylin and eosin stain: A = OKC negative CAPRIN-1 expression (original magnification x10); B = OKC mild CAPRIN-1 expression (original magnification x20); C = OKC moderate CAPRIN-1 expression (original magnification x20).

B-lymphocytes, T-lymphoblasts, thymocytes and hematopoietic progenitor cells [8]. As an RNAbinding protein, CAPRIN-1 has fundamental role in the cell cycle, as well as cell metabolism, maturation and stress responses [7,18]. CAPRIN-1 is associated with oncogenesis and tumorigenesis due to its effective role in the cell cycle. The proliferation rate decreases and the G1 phase of the cell cycle is prolonged in cells where CAPRIN-1 is suppressed [10].

Clinical studies on CAPRIN-1 are very limited. There are no studies examining the expression of CAPRIN-1

in the pathologies included in this study, let alone any odontogenic tissues. For this reason, data obtained from other clinical studies with CAPRIN-1were used to interpret the findings of this study.

Animal study by Wang et al. $[\underline{8}]$, revealed that external intervention of B lymphocyte series DT40 cells to create an absence of CAPRIN-1 leads to defects in cell proliferation. In detail, within the evaluated cells, a prolongation in the G1 phase of the cell cycle, a slowdown in proliferation and a decrease in cloning efficiency were observed [8]. The slow proliferation in CAPRIN-1-deficient cells has been associated with the fact that CAPRIN-1 is responsible for regulating RNA and protein synthesis of multiple signalling pathways that control this function, such as Ras, c-Myc, PI3K, and Rb [8]. Parallel to these results, the present study also concluded that CAPRIN-1 expressions were significantly higher in OKCs with a marked increase in mitotic activity and high proliferation in cyst epithelial cells compared to DCs. Another animal study by Sabile et al. [9], reported that ectopic expression of CAPRIN-1 increased primary tumour growth in mouse osteosarcoma cells, significantly increased the lung metastatic burden, and significantly reduced the survival rate of animals. In the light of these findings, it has been interpreted that CAPRIN-1 may have a function that accelerates the cell cycle of tumour cells in osteosarcoma metastasis [9]. On the study with human breast cancer cells, it was found that CAPRIN-1 promotes proliferation and invasion [10].

Similarly, externally created CAPRIN-1 deficiency resulted in the prolongation of the G1 phase of the cell cycle, slowing of proliferation and a decreased cloning efficiency [8]. CAPRIN-1 is responsible for regulating RNA and protein synthesis of multiple signalling pathways that control this function, such as Ras, c-Myc, PI3K, and Rb, which explains the slow rate of proliferation in CAPRIN-1-deficient cells has been associated [8]. This study, likewise, concluded that CAPRIN-1 expressions were significantly higher in OKCs, which are cysts characterized with a marked mitotic activity and higher proliferation rate in cyst epithelial cells compared to DCs.

Sabile et. al [9] reported that ectopic expression of CAPRIN-1 in mouse osteosarcoma cells increased the primary tumour growth and lung metastatic load and reduced the survival rate of animals. These findings suggested that CAPRIN-1 may accelerate the cell cycle of tumour cells in osteosarcoma metastasis [9]. Gong et al. [10] also reported that CAPRIN-1 may promote proliferation and invasion.

Tan et al. [24] studied hepatocellular carcinoma tissues obtained from patients who underwent liver

resection and reported that CAPRIN-1 showed a higher expression in cancer cells compared to the peri-tumoral tissues. They also associated this with a worse prognosis in patients [24].

These reference studies and the results from this study are compatible, although with minor differences. The high expression of CAPRIN-1 and its role on proliferation is emphasized in these reference studies, which are mainly on malignancies but the results from this study may also suggest an explanation to the local aggressive features of OKCs. Since the OKC group showed significantly higher CAPRIN-1 positive staining and had higher SID score averages than the DC group, CAPRIN-1 may be responsible for the high proliferative properties of not malignant cells but also of benign neoplasms.

To this date, many IHC analyses have been performed to investigate the changes observed at the molecular level in OKCs, to aid in the diagnosis of these lesions or to investigate them as potential therapeutic targets [25,26]. Sonic Hedgehog signalling proteins are of critical importance for tissue development and have been identified in OKCs [27]. Moreover, markers associated with proliferation and apoptosis, such as proliferating cell nuclear antigen (PCNA) and Ki-67, are also identified in OKCs [25,28]. It is noteworthy to mention that these markers are expressed in actively proliferating cells. More frequent and intense expressions of cell proliferation marker Ki-67 and tumour suppressor protein p53 are observed in OKCs [25]. Vascular endothelial growth factor (VEGF) and expressions of CD34, which is used to evaluate angiogenesis, and interleukin 1 alpha (IL-1a) and IL-6, which are cytokines that function in bone resorption, may also be suggested to have a role in the aggressive behaviour of OKCs [27,29].

In order to determine CAPRIN-1 as a useful diagnostic and prognostic factor in OKCs, studies with larger samples sizes as well as studies to compare cases with and without recurrence, syndrome-related cases or orthokeratotic odontogenic cysts should be planned. With a better understanding of the biology of OKCs, development of less aggressive treatments may be possible, especially for patients with large, recurrent, or multiple lesions. In the current literature, some molecularbased treatments have been tested and promising results have been reported. In 2011, Goldberg et al. [30] reported nearly complete resolution of three syndromic OKCs in a 55-year-old man treated with a sonic Hedgehog signalling pathway inhibitor. One cell culture study used cyclopamine, which also acts on the same pathway, was administered and a dosedependent cell growth inhibition was reported [31].

As an RNA-binding protein, CAPRIN-1 may also be studied to develop targeted therapy drugs.

CONCLUSIONS

This study is the first to analyse and compare cytoplasmic activation/proliferation associated protein-1 expression in odontogenic keratocyst Cytoplasmic dentigerous cyst. activation/ and proliferation - associated protein-1 expressions evaluated by staining intensity distribution scores differed between the statistically odontogenic keratocysts and dentigerous cysts groups and were higher in the odontogenic keratocysts group. cytoplasmic activation/proliferation Therefore, - associated protein-1, with its ribonucleic acidbinding mechanisms and roles in cellular metabolism, maturation, and proliferation processes, may explain the molecular basis of odontogenic keratocysts characteristic features such as increased mitotic activity, high recurrence risk or the presence of satellite cysts.

This study was undertaken to provide an explanation for specific features of odontogenic keratocysts, such as their high recurrence potential and aggressive character, at a molecular level. Cytoplasmic activation/proliferation - associated protein-1 expression was significantly higher in the odontogenic keratocyst group (P = 0.043). A better understanding of the biology of odontogenic keratocysts; development of less aggressive treatments may be possible, especially for patients with large, recurrent, or multiple lesions.

ACKNOWLEDGMENTS AND DISCLOSURE STATEMENTS

Source of Funding: this study was supported by Akdeniz University Scientific Research Projects Coordination Unit with project number TDH-2019-4239.

Conflict of interest: none declared.

REFERENCES

- El-Naggar AK, Chan JKC, Takata T, Grandis JR, Slootweg PJ. The fourth edition of the head and neck World Health Organization blue book: editors' perspectives. Hum Pathol. 2017 Aug;66:10-12. [Medline: <u>28583885</u>] [doi: <u>10.1016/j.humpath.2017.05.014</u>]
- Johnson NR, Gannon OM, Savage NW, Batstone MD. Frequency of odontogenic cysts and tumors: a systematic review. J Investig Clin Dent. 2014 Feb;5(1):9-14. [Medline: <u>23766099</u>] [doi: <u>10.1111/jicd.12044</u>]
- 3. Jones AV, Craig GT, Franklin CD. Range and demographics of odontogenic cysts diagnosed in a UK population over a 30-year period. J Oral Pathol Med. 2006 Sep;35(8):500-7. [Medline: <u>16918602</u>] [doi: <u>10.1111/j.1600-0714.2006.00455.x</u>]
- Johnson NR, Batstone MD, Savage NW. Management and recurrence of keratocystic odontogenic tumor: a systematic review. Oral Surg Oral Med Oral Pathol Oral Radiol. 2013 Oct;116(4):e271-6. [Medline: <u>22771402</u>] [doi: <u>10.1016/j.oooo.2011.12.028</u>]
- McCluggage WG. Immunohistochemistry as a diagnostic aid in cervical pathology. Pathology. 2007 Feb;39(1):97-111. [Medline: <u>17365826</u>] [doi: <u>10.1080/00313020601123961</u>]
- Silva SD, Nonogaki S, Soares FA, Kowalski LP. p16 (INK4a) has clinicopathological and prognostic impact on oropharynx and larynx squamous cell carcinoma. Braz J Med Biol Res. 2012 Dec;45(12):1327-33. [Medline: <u>22948376</u>] [PMC free article: <u>3854204</u>] [doi: <u>10.1590/S0100-879X2012007500140</u>]
- Yang ZS, Qing H, Gui H, Luo J, Dai LJ, Wang B. Role of caprin-1 in carcinogenesis. Oncol Lett. 2019 Jul;18(1):15-21. [Medline: <u>31289466</u>] [PMC free article: <u>6540157</u>] [doi: <u>10.3892/ol.2019.10295</u>]
- Wang B, David MD, Schrader JW. Absence of caprin-1 results in defects in cellular proliferation. J Immunol. 2005 Oct 1;175(7):4274-82. [Medline: <u>16177067</u>] [doi: <u>10.4049/jimmunol.175.7.4274</u>]
- Sabile AA, Arlt MJ, Muff R, Husmann K, Hess D, Bertz J, Langsam B, Aemisegger C, Ziegler U, Born W, Fuchs B. Caprin-1, a novel Cyr61-interacting protein, promotes osteosarcoma tumor growth and lung metastasis in mice. Biochim Biophys Acta. 2013 Aug;1832(8):1173-82. [Medline: 23528710] [doi: 10.1016/j.bbadis.2013.03.014]
- Gong B, Hu H, Chen J, Cao S, Yu J, Xue J, Chen F, Cai Y, He H, Zhang L. Caprin-1 is a novel microRNA-223 target for regulating the proliferation and invasion of human breast cancer cells. Biomed Pharmacother. 2013 Sep;67(7):629-36. [Medline: 23953883] [doi: 10.1016/j.biopha.2013.06.006]
- de Souza LB, Gordón-Núñez MA, Nonaka CF, de Medeiros MC, Torres TF, Emiliano GB. Odontogenic cysts: demographic profile in a Brazilian population over a 38-year period. Med Oral Patol Oral Cir Bucal. 2010 Jul 1;15(4):e583-90. [Medline: 20038885] [doi: 10.4317/medoral.15.e583]
- Tekkesin MS, Olgac V, Aksakalli N, Alatli C. Odontogenic and Nonodontogenic Cysts in Istanbul: Analysis of 5088 Cases. Head Neck 2012, 34 (6), 852-855. [Medline: <u>21850702</u>] [doi: <u>10.1002/hed.21820</u>]

- 13. Neville BW, Damm DD, Allen CM, Bouquot JE. Oral and maxillofacial pathology. 2nd ed. St. Louis: Saunders. 2002. p. 611-9.
- Grossmann SM, Machado VC, Xavier GM, Moura MD, Gomez RS, Aguiar MC, Mesquita RA. Demographic profile of odontogenic and selected nonodontogenic cysts in a Brazilian population. Oral Surg Oral Med Oral Pathol Oral Radiol Endod. 2007 Dec;104(6):e35-41. [Medline: <u>17942344</u>] [doi: <u>10.1016/j.tripleo.2007.05.028</u>]
- 15. Rajendra Santosh AB. Odontogenic Cysts. Dent Clin North Am. 2020 Jan;64(1):105-119. [Medline: <u>31735221</u>] [doi: <u>10.1016/j.cden.2019.08.002</u>]
- 16. Regezi JA, Sciubba JJ, Jordan RC. Cysts of the Jaws and Neck. In: Rudolph P, Alvis K, editors. Oral pathology: clinical pathologic correlations. Missouri: Elsevier Health Sciences; 2012. P. 241-258.
- Kimi K, Kumamoto H, Ooya K, Motegi K. Immunohistochemical analysis of cell-cycle- and apoptosis-related factors in lining epithelium of odontogenic keratocysts. J Oral Pathol Med. 2001 Aug;30(7):434-42. [Medline: <u>11488422</u>] [doi: <u>10.1034/j.1600-0714.2001.300709.x</u>]
- Kichi E, Enokiya Y, Muramatsu T, Hashimoto S, Inoue T, Abiko Y, Shimono M. Cell proliferation, apoptosis and apoptosis-related factors in odontogenic keratocysts and in dentigerous cysts. J Oral Pathol Med. 2005 May;34(5):280-6. [Medline: <u>15817071</u>] [doi: <u>10.1111/j.1600-0714.2005.00314.x</u>]
- Lombardi T, Odell EW, Morgan PR. p53 immunohistochemistry of odontogenic keratocysts in relation to recurrence, basal-cell budding and basal-cell naevus syndrome. Arch Oral Biol. 1995 Dec;40(12):1081-4. [Medline: <u>8850645</u>] [doi: <u>10.1016/0003-9969(95)00092-5</u>]
- Agaram NP, Collins BM, Barnes L, Lomago D, Aldeeb D, Swalsky P, Finkelstein S, Hunt JL. Molecular analysis to demonstrate that odontogenic keratocysts are neoplastic. Arch Pathol Lab Med. 2004 Mar;128(3):313-7. [Medline: <u>14987156</u>] [doi: <u>10.5858/2004-128-313-MATDTO</u>]
- Henley J, Summerlin DJ, Tomich C, Zhang S, Cheng L. Molecular evidence supporting the neoplastic nature of odontogenic keratocyst: a laser capture microdissection study of 15 cases. Histopathology. 2005 Dec;47(6):582-6. [Medline: <u>16324195</u>] [doi: <u>10.1111/j.1365-2559.2005.02267.x</u>]
- Zhang LL, Yang R, Zhang L, Li W, MacDonald-Jankowski D, Poh CF. Dentigerous cyst: a retrospective clinicopathological analysis of 2082 dentigerous cysts in British Columbia, Canada. Int J Oral Maxillofac Surg. 2010 Sep;39(9):878-82. [Medline: <u>20605411</u>] [doi: <u>10.1016/j.ijom.2010.04.048</u>]
- Gupta N, Badeaux M, Liu Y, Naxerova K, Sgroi D, Munn LL, Jain RK, Garkavtsev I. Stress granule-associated protein G3BP2 regulates breast tumor initiation. Proc Natl Acad Sci U S A. 2017 Jan 31;114(5):1033-1038. [Medline: <u>28096337</u>] [PMC free article: <u>5293063</u>] [doi: <u>10.1073/pnas.1525387114</u>]
- Tan N, Dai L, Liu X, Pan G, Chen H, Huang J, Xu Q. Upregulation of caprin1 expression is associated with poor prognosis in hepatocellular carcinoma. Pathol Res Pract. 2017 Dec;213(12):1563-1567. [Medline: <u>29037839</u>] [doi: <u>10.1016/j.prp.2017.07.014</u>]
- 25. Gomes CC, Guimarães LM, Diniz MG, Gomez RS. Molecular alterations in odontogenic keratocysts as potential therapeutic targets. J Oral Pathol Med. 2017 Nov;46(10):877-882. [Medline: <u>28489259</u>] [doi: <u>10.1111/jop.12591</u>]
- Cserni D, Zombori T, Stájer A, Rimovszki A, Cserni G, Baráth Z. Immunohistochemical Characterization of Reactive Epithelial Changes in Odontogenic Keratocysts. Pathol Oncol Res. 2020 Jul;26(3):1717-1724. [Medline: <u>31628579</u>] [PMC free article: <u>7297854</u>] [doi: <u>10.1007/s12253-019-00749-3</u>]
- Finkelstein MW, Hellstein JW, Lake KS, Vincent SD. Keratocystic odontogenic tumor: a retrospective analysis of genetic, immunohistochemical and therapeutic features. Proposal of a multicenter clinical survey tool. Oral Surg Oral Med Oral Pathol Oral Radiol. 2013 Jul;116(1):75-83. [Medline: <u>23672830</u>] [doi: <u>10.1016/j.0000.2013.03.018</u>]
- Lo Muzio L, Staibano S, Pannone G, Bucci P, Nocini PF, Bucci E, De Rosa G. Expression of cell cycle and apoptosisrelated proteins in sporadic odontogenic keratocysts and odontogenic keratocysts associated with the nevoid basal cell carcinoma syndrome. J Dent Res. 1999 Jul;78(7):1345-53. [Medline: 10403462] [doi: 10.1177/00220345990780070901]
- Alaeddini M, Salah S, Dehghan F, Eshghyar N, Etemad-Moghadam S. Comparison of angiogenesis in keratocystic odontogenic tumours, dentigerous cysts and ameloblastomas. Oral Dis. 2009 Sep;15(6):422-7. [Medline: <u>19413675</u>] [doi: <u>10.1111/j.1601-0825.2009.01566.x</u>]
- Goldberg LH, Landau JM, Moody MN, Kazakevich N, Holzer AM, Myers A. Resolution of odontogenic keratocysts of the jaw in basal cell nevus syndrome with GDC-0449. Arch Dermatol. 2011 Jul;147(7):839-41. [Medline: <u>21422324</u>] [doi: <u>10.1001/archdermatol.2011.50</u>]
- Ren C, Amm HM, DeVilliers P, Wu Y, Deatherage JR, Liu Z, MacDougall M. Targeting the sonic hedgehog pathway in keratocystic odontogenic tumor. J Biol Chem. 2012 Aug 3;287(32):27117-25. [Medline: <u>22679015</u>] [PMC free article: <u>3411054</u>] [doi: <u>10.1074/jbc.M112.367680</u>]

To cite this article: Yildirimyan N, Altay MA, Özbudak İH. Can CAPRIN-1 Be Responsible for the Recurrence Potential of Odontogenic Keratocysts? J Oral Maxillofac Res 2024;15(2):e4 URL: <u>http://www.ejomr.org/JOMR/archives/2024/2/e4/v15n2e4.pdf</u> doi: <u>10.5037/jomr.2024.15204</u>

Copyright © Yildirimyan N, Altay MA, Özbudak İH. Published in the JOURNAL OF ORAL & MAXILLOFACIAL RESEARCH (<u>http://www.ejomr.org</u>), 30 June 2024.

This is an open-access article, first published in the JOURNAL OF ORAL & MAXILLOFACIAL RESEARCH, distributed under the terms of the <u>Creative Commons Attribution-Noncommercial-No Derivative Works 3.0 Unported License</u>, which permits unrestricted non-commercial use, distribution, and reproduction in any medium, provided the original work and is properly cited. The copyright, license information and link to the original publication on (<u>http://www.ejomr.org</u>) must be included.