



HHS Public Access

Author manuscript

Rom Neurosurg. Author manuscript; available in PMC 2022 January 05.

Published in final edited form as:

Rom Neurosurg. 2021 December 15; 35(4): 499–502.

Cerebral amyloid angiopathy: early presentation in a patient with prior neurosurgical interventions. Case report

Alec Clark¹, Arnav Barpujari², Brandon Lucke-Wold³, Ken Porche⁴, Dimitri Laurent⁵, Matthew Koch⁶, Matthew Decker⁷

¹Medical Student, University of Central Florida, USA

²Undergraduate Student, University of Florida, USA

³MD, PhD, MCTS, PGY4 Neurosurgery Resident, University of Florida, USA

⁴MD, PGY5 Neurosurgery Resident, University of Florida, USA

⁵MD, PGY6 Neurosurgery Resident, University of Florida, USA

⁶MD, Assistant Professor, Department of Neurosurgery, University of Florida, USA

⁷MD, MBA, MPH, Assistant Professor, Department of Neurosurgery, University of Florida, USA

Abstract

Background: Cerebral amyloid angiopathy (CAA) has classically been described as a disease of the elderly. Genetic predisposition has been linked to the APOE e3/e3 allele. Evidence suggests that brain insult in the form of injury, prior surgical intervention, or radiation can exacerbate the clearance of toxic proteins in patients susceptible to CAA.

Case: We describe a unique case of CAA in a 30-year-old male who had prior surgical interventions for spina bifida, Chiari malformation, and hydrocephalus as a child.

Conclusions: The case is used to teach important components regarding diagnosis, clinical suspicion, and highlight the need for further investigation regarding the emerging role of the glymphatic system and its role in clinical pathology.

Keywords

cerebral amyloid angiopathy; glymphatic system; cranial surgery; haemorrhagic stroke

Background

Cerebral amyloid angiopathy (CAA) is characterized by the accumulation of amyloid fibrils along the walls of small to medium-sized arterial blood vessels (1). The pathogenesis of CAA remains unknown; however, in most cases of disease presentation, it is presumably

This is an Open Access article, distributed under the terms of the Creative Commons Attribution Non-Commercial No Derivatives License (<https://creativecommons.org/licenses/by-nc-nd/4.0/>) which permits non-commercial re-use, distribution, and reproduction in any medium, provided the original work is unaltered and is properly cited.

Corresponding author: **Brandon Lucke-Wold**, Department of Neurosurgery, University of Florida, USA, brandon.lucke-wold@neurosurgery.ufl.edu.

caused by an irregular production or diminished clearance of amyloid beta protein (A β) (1). As a result, there is a significant buildup of A β protein levels, ultimately leading to its aggregation along the walls of small and medium sized leptomeningeal and cortical arteries (1). Impaired vasodilation and alteration in vascular reactivity have been identified as early markers of the disease (1). Collectively, these phenomena bring about oxidative stress, which further propagates the accumulation of A β (1). A study conducted by Yamada et al., investigating amyloid deposition in the brain of human subjects between the ages of 55 to 101 found that the incidence of amyloid deposition increases over time with advancing age. As such, CAA is considered a disease of the elderly (2). Little is known however if prior intracranial surgery can accelerate CAA in predisposed individuals.

Surgical intervention has the potential to damage healthy brain tissue and can lead to neuroinflammation, which has been postulated to accelerate amyloid pathology. Specifically, early surgical interventions can damage the blood-brain barrier (BBB), inhibit neurogenesis in the hippocampus, and lead to neural progenitor cell death. In patients without genetic predisposition for CAA, it has been postulated that the glymphatic system helps regulate neuroinflammation and clear toxic protein aggregates. In patients with APOE e3/3, this system may become overwhelmed with insult and result in malfunction (3). Additionally, vascular changes may involve early damage to vascular endothelial cells (3). A study conducted by Sugihara et al. employed immunohistochemistry to examine 123 autopsy brains from patients aged 30 to 59 (4). In their findings, Sugihara and colleagues report that the prevalence of cerebral A β deposits was two times higher in the patients who had received brain surgical interventions (27.8%) as compared to those who had not (14.8%) (4). Moreover, findings from this study also demonstrate that amyloid angiopathy was significantly more evident ($P < 0.05$) (4). This case report highlights a 30-year-old male who had early childhood surgical intervention for Spina bifida, Chiari malformation, and hydrocephalus who subsequently developed early onset CAA. We postulate potential mechanisms that may have contributed and warrant further investigation.

Case

This case report is of a 30-year-old male who had shunted hydrocephalus, Chiari decompression, spina bifida, seizures, and cerebral palsy. He presented originally at age 29 with a right frontoparietal hemorrhagic stroke with multiple other small intracranial hemorrhages including a left thalamic hemorrhage. He required a right decompressive hemicraniectomy with subsequent cranioplasty. Workup at that time for Col4a and aortopathy was negative. Diagnostic angiography was negative for vascular lesion. He was eventually discharged to rehab and made good clinical improvement with return to baseline functioning. 15 months after initial hemorrhage he developed symptoms of staring into space, right sided weakness, and aphasia. A left frontal intracranial hemorrhage was noted (Figure 1). Patient was admitted for further workup. Electroencephalography was done with abundant left frontal rhythmic delta activity but no seizures. Shunt tap was performed with no infectious or autoimmune etiology including negative findings for meningitis, JC virus, Varicella, fungal infection, malignancy panel, antiphospholipid battery, and ANCA. He was taken for diagnostic angiography where non-specific vasculopathy was noted. Magnetic Resonance Imaging with vasculitis protocol was done and concerning for CAA (Figure

2). Rheumatology was consulted and CT chest, abdomen, and pelvis (CAP) was negative for vasculitis. Brain biopsy was completed and pathology was consistent with cerebral amyloid angiopathy and not acute vasculitis. APOE testing was positive for homozygous APOE e3/e3. He was discharged to long-term rehab and has been improving in strength and function. He remains non-verbal but is able to eat with assistance and smiles with family.

Discussion

CAA is associated with the accumulation of A β protein along the blood vessel walls in the brain. It is typically a disease presenting in elderly patients. Early-onset disease is generally associated with hereditary forms of CAA (5). However, history of prior brain surgery and/or radiation has also previously been shown to be associated with CAA in younger patients aged 30-59 (4). There are relatively few reported cases of biopsy-confirmed CAA years after initial surgical intervention. No cases have been associated with a specific childhood spina bifida, Chiari malformation, or shunted hydrocephalus. However, there has been documented vascular pathology after brain tumor radiation therapy that coincides with diagnostic criteria for cerebral amyloid angiopathy-related inflammation (CAA-RI), a subtype of CAA (6). Roongpiboonsopit et al. demonstrated evidence of cerebral microbleeds (CMBs) in 18/27 patients followed for a median of 4.1 years after craniospinal intervention (7). Five of these patients were children (median age 6.3 years). CMBs were primarily found in a lobar distribution which overlaps with the diagnostic criteria for CAA-RI, which suggests pathological and potentially functional similarity to CAA pathogenesis (6).

The exact correlation between history of prior cranial intervention and CAA remains unclear. A possible mechanism is decreased clearance of A β protein. Cerebral A β proteins are cleared through para-vascular pathways (8). The more recently discovered glymphatic system uses peri-vascular channels to facilitate excretion of central nervous system waste products, and has been suggested to play a direct role in A β protein clearance (9, 10). Early surgical intervention could theoretically impair lymphatic A β clearance, leading to an acceleration of CAA. McRobb et. al suggest another mechanism of early onset CAA is the downregulation of ADAM10, a protein that modulates the production of A β protein in the brain (11). Both of these topics warrant further investigation in pre-clinical studies with subsequent validation from clinical patient samples.

Conclusion

In summary, decreased clearance of A β protein by impaired glymphatic systems and downregulation of protein modulators may be a contributor to the pathogenesis of CAA and should be carefully considered in patients with APOE e3/e3 allele who had prior cranial interventions. Other sources of increased A β production should also be investigated.

List of Abbreviations:

A β	amyloid beta
BBB	blood brain barrier

CAA	cerebral amyloid angiopathy
CMB	cerebral microbleeds
CAP	chest, abdomen, and pelvis

References

1. Gatti L, Tinelli F, Scelzo E, Arioli F, Di Fede G, Obici L, et al. Understanding the Pathophysiology of Cerebral Amyloid Angiopathy. *Int J Mol Sci.* 2020;21(10).
2. Yamada M, Tsukagoshi H, Otomo E, Hayakawa M. Systemic amyloid deposition in old age and dementia of Alzheimer type: the relationship of brain amyloid to other amyloid. *Acta Neuropathol.* 1988;77(2):136–41. [PubMed: 3067504]
3. Turnquist C, Harris BT, Harris CC. Radiation-induced brain injury: current concepts and therapeutic strategies targeting neuroinflammation. *Neurooncol Adv.* 2020;2(1):vdaa057. [PubMed: 32642709]
4. Sugihara S, Ogawa A, Nakazato Y, Yamaguchi H. Cerebral beta amyloid deposition in patients with malignant neoplasms: its prevalence with aging and effects of radiation therapy on vascular amyloid. *Acta Neuropathol.* 1995;90(2):135–41. [PubMed: 7484088]
5. Zhang-Nunes SX, Maat-Schieman ML, van Duinen SG, Roos RA, Frosch MP, Greenberg SM. The cerebral beta-amyloid angiopathies: hereditary and sporadic. *Brain Pathol.* 2006;16(1):30–9. [PubMed: 16612980]
6. Wu JJ, Yao M, Ni J. Cerebral amyloid angiopathy-related inflammation: current status and future implications. *Chin Med J (Engl).* 2021;134(6):646–54. [PubMed: 33625036]
7. Roongpiboonsopit D, Kuijf HJ, Charidimou A, Xiong L, Vashkevich A, Martinez-Ramirez S, et al. Evolution of cerebral microbleeds after cranial irradiation in medulloblastoma patients. *Neurology.* 2017;88(8):789–96. [PubMed: 28122904]
8. van Veluw SJ, Hou SS, Calvo-Rodriguez M, Arbel-Ornath M, Snyder AC, Frosch MP, et al. Vasomotion as a Driving Force for Paravascular Clearance in the Awake Mouse Brain. *Neuron.* 2020;105(3):549–61 e5. [PubMed: 31810839]
9. Jessen NA, Munk AS, Lundgaard I, Nedergaard M. The Glymphatic System: A Beginner's Guide. *Neurochem Res.* 2015;40(12):2583–99. [PubMed: 25947369]
10. Braun M, Iliff JJ. The impact of neurovascular, blood-brain barrier, and glymphatic dysfunction in neurodegenerative and metabolic diseases. *Int Rev Neurobiol.* 2020;154:413–36. [PubMed: 32739013]
11. McRobb LS, McKay MJ, Gamble JR, Grace M, Moutrie V, Santos ED, et al. Ionizing radiation reduces ADAM10 expression in brain microvascular endothelial cells undergoing stress-induced senescence. *Aging (Albany NY).* 2017;9(4):1248–68. [PubMed: 28437250]

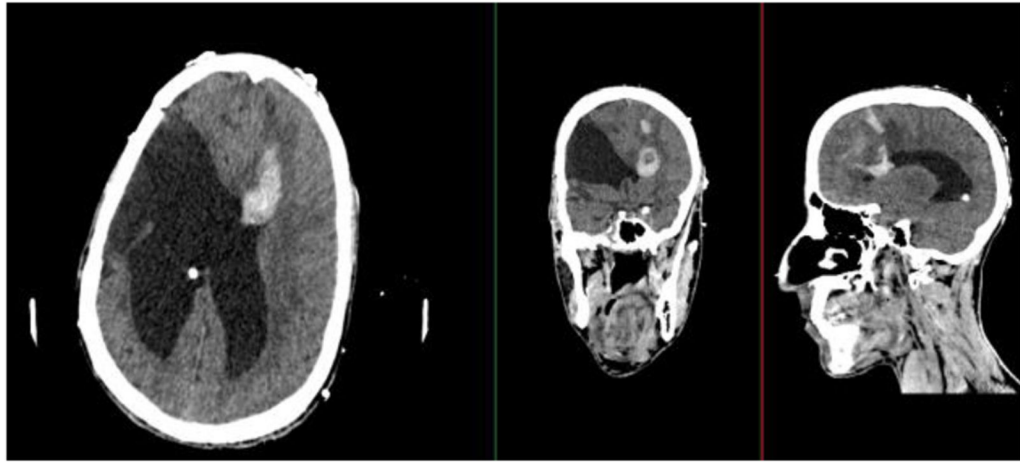

Figure 1.
Prior encephalomalacia from previous right frontoparietal intraparenchymal hemorrhage.
New acute left frontal hemorrhagic stroke.

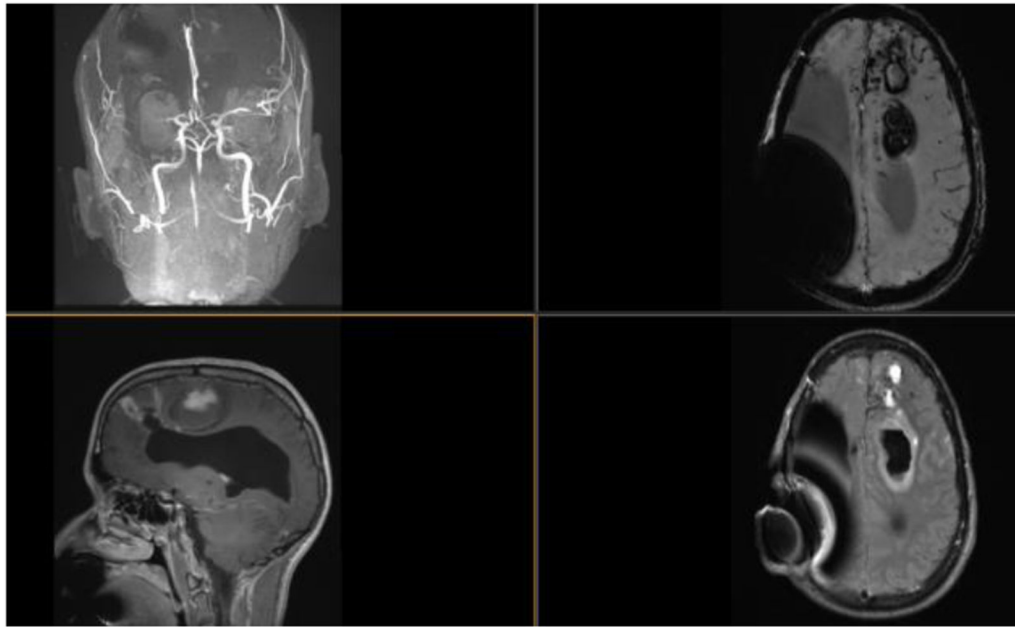

Figure 2. MRI/MRA consistent with cerebral amyloid angiography but not vasospasm. SWI imaging with classic presentation for CAA.