



# T-Cell Large Granular Lymphocyte Leukemia: An Interdisciplinary Issue?

Johanna Schreiber<sup>1,2\*</sup>, Alexander Pichler<sup>2</sup>, Christoph Kornauth<sup>3</sup>, Hannes Kaufmann<sup>1</sup>, Philipp B. Staber<sup>2</sup> and Georg Hopfinger<sup>1\*</sup>

<sup>1</sup> Department of Internal Medicine III, Division of Hematology and Oncology, Klinik Favoriten, Vienna, Austria, <sup>2</sup> Department of Medicine I, Division of Hematology, Medical University of Vienna, Vienna, Austria, <sup>3</sup> Department of Pathology, Medical University of Vienna, Vienna, Austria, Vienna, Austria

Keywords: large granular lymphocyte (LGL), T-LGL leukemia, STAT3, rheumatoid arthritis, neutropenia, splenomegaly

#### OPEN ACCESS

#### Edited by:

Anjali Mishra, Sidney Kimmel Cancer Center, United States

### Reviewed by:

Kavita Umrau, Memorial Sloan Kettering Cancer Center, United States Renato Zambello, University of Padua, Italy

#### \*Correspondence:

Georg Hopfinger georg.hopfinger@ gesundheitsverbund.at Johanna Schreiber johanna.schreiber1@ gesundheitsverbund.at; johanna.schreiber@meduniwien.ac.at

#### Specialty section:

This article was submitted to Hematologic Malignancies, a section of the journal Frontiers in Oncology

Received: 30 October 2021 Accepted: 18 January 2022 Published: 10 February 2022

#### Citation:

Schreiber J, Pichler A, Kornauth C, Kaufmann H, Staber PB and Hopfinger G (2022) T-Cell Large Granular Lymphocyte Leukemia: An Interdisciplinary Issue? Front. Oncol. 12:805449. doi: 10.3389/fonc.2022.805449 INTRODUCTION

Large granular lymphocytic leukemia (LGLL) is an indolent and rare lymphoproliferative disorder of mature cytotoxic T-cells or Natural Killer (NK)-cells accounting for 2-5% of chronic lymphoproliferative disorders in North America and Europe (1, 2).

LGLL is associated in up to 15-40% with autoimmune disorders, with rheumatoid arthritis (RA) being the most common (10-18%). Rheumatoid factor (RF) and antinuclear antibody (ANA) are detected in about half of the patients (1). As symptoms are nonspecific, diagnosis can be delayed. A close collaboration with a specialist in hematology is recommended.

According to the WHO classification 2017 (3), LGLL is divided into T-LGL leukemia (T-LGLL, 85%), chronic lymphoproliferative disorder of NK-cells (CLPD-NK, 10%) and the more aggressive NK-LGL leukemia (ANKL, 5%). T-LGLL and CLPD-NK have a median age of 60 years and tend to have an indolent course, whereas aggressive NK-LGL leukemia more often affects younger patients and is highly associated with EBV (3–6).

LGL leukemia (LGLL) should be considered in patients with marked neutropenia, lymphocytosis, recurrent infections, anemia and autoimmune disorders. Typical "B" symptoms are seen in only 20-30% of LGLL patients (7). Most patients with T-LGLL present with chronic neutropenia resulting in recurrent infections but courses without any infections are possible (1, 8, 9). Lymphocytosis is observed in about 50%, thrombocytopenia in < 25% and anemia in 10-30% of LGL patients. Splenomegaly is seen in about a quarter of patients, whereas hepatomegaly and lymphadenopathy are rare (1, 2, 8, 10).

Diagnosis is based on cytology (blood smear), flow cytometry of peripheral blood and detection of clonality of T-cell receptor (TCR) rearrangement (see Figure 1).

Large granular lymphocytes represent a morphological subtype that are larger  $(15-18\mu m)$  than most circulating lymphocytes (7-10 $\mu$ m). LGL cells show an abundant cytoplasm containing prominent azurophilic granules and a round or reniform nucleus with mature chromatin (see **Figure 1**) (9).

Most patients present with a persistent increased number of circulating LGL ranging from 1-6 G/L. According to the 2017 WHO classification (12), a threshold of > 2 G/L (normal: <0.3 G/L) persistent circulating LGLs for more than 6 months is mandatory. However, numerous patients have a lower number of clonal LGLs, typically presenting with other clinical or hematologic features

1

such as RA or cytopenia. Accordingly, cases with LGL counts of <2 G/L meeting all other criteria are consistent with diagnosis as well (13).

The majority of T-LGL cells are CD3+, CD8+, CD16+, CD57+, CD45RA+, TCR $\alpha\beta$ +, and CD4-, CD56-, CD27-, CD45R0-, CD28-, CD62L-, CD5<sup>dim</sup> and/or CD7<sup>dim</sup>. Rarely LGLL is CD4+ with or without coexpression of CD8. NK-LGL leukemia and NK-LGL lymphocytosis are characterized by the following phenotype: CD2+, CD3-, CD3 $\epsilon$ +, TCR $\alpha\beta$ -,CD4-, CD8+, CD16<sup>+</sup>, CD56+, CD57<sup>+/-</sup> (1).

Diagnosis is confirmed by detection of TCR rearrangement by PCR allowing distinguishing reactive LGL proliferation from real leukemic proliferation. The majority are  $\alpha\beta$  variants, while 10% are  $\gamma\delta$  variants (14). Clonality can also be assessed by flow cytometry for different TCR chain domains (V $\beta$ , V $\gamma$ , V $\delta$ ) using various antibodies. The current V $\beta$  mAbs panel covers 65% of the V $\beta$  spectrum (15). Detection of  $\gamma\delta$ TCR and its subtypes (V $\delta$ 1 and V $\delta$ 2) at protein level by flow cytometry represents a fast practical method for determining the clonality of  $\gamma\delta$  T-cells (16). As NK-LGL do not express TCR, restricted expression of activating isoforms of killer immunoglobulin-like receptor (KIR) can be used (17).

Bone marrow aspirate and/or biopsy with immunohistochemistry is not routinely recommended but can support the diagnosis in uncertain cases. Typical features observed in case of bone marrow infiltration of LGLL are hypercellularity with individual or small clusters of LGLs localized primarily in sinusoids. Often, reactive, predominantly CD20+ B-lymphoid aggregates are seen with peripherally accentuated CD3+ T-cells. Expression of cytotoxic markers TiA1, granzyme B and granzyme M are considered characteristic histopathologic findings of LGLL (18–21).

As T-LGLL can mimic other T-cell lymphoid malignancies, careful differentiation from lymphomatous and leukemic disorders affecting T-cells e.g. CLPD-NK, ANKL and from conditions with reactive LGL expansions, is required. Several conditions can lead to the development of reactive LGL proliferation, including viral infections (e.g. HIV, CMV, EBV, HBV and HCV), hemophagocytic syndrome, immune thrombocytopenia (ITP), non-Hodgkin lymphoma (NHL), solid tumors, splenectomy. These are typically poly- or oligoclonal (2, 7).

Furthermore, differentiation from Felty syndrome with typical triad of rheumatoid arthritis, neutropenia and splenomegaly might be difficult (1, 19, 20, 22, 23).

The etiology of T-LGL leukemia is still unknown. It is believed that the initial step relies on chronic antigen exposure leading to dysregulation of apoptosis, mainly due to dysregulation of the JAK/STAT pathway (1). Constitutive activation of STAT3 is often related to STAT3 gain of function mutations in 30-40% of T-LGLL (24, 25). STAT5b mutation is less frequent (2%) but highly prevalent in the rare subset of CD4+ T-LGL (1, 26–29). Therefore, mutations in STAT3 and STAT5b were included in the 2017 WHO classification of LGL disease (3, 12). In addition, proinflammatory cytokines such as platelet-derived growth factor and IL-6, IL-12, IL-15 contribute to leukemic LGL persistence and proliferation (30). Interestingly, Felty syndrome might be associated with somatic STAT3

mutations indicating a potential common pathogenesis (23). STAT3 and STAT5b mutation might have an impact on clinical outcome, as STAT3 mutation is associated with symptomatic disease and a specific phenotype: CD16+, CD56-, CD8+, T $\gamma$ \delta. Additionally, the immunophenotypic signature CD56<sup>neg/dim</sup>/CD16<sup>+</sup>/CD57<sup>-</sup> in CLPD-NK patients is associated with a more symptomatic disease and the presence of STAT3 mutation (31). T-LGLL harboring a STAT5b mutation and being CD3+, CD8+, CD56+, CD16- and CD57- shows a more aggressive course with poor prognosis, whereas expression of CD4 and CD56 antigens as well as CD56, CD3, T $\gamma$ \delta-LGLL are often associated with a more indolent course (11, 27).

To illustrate our proposed algorithm (see **Figure 1**), we will further discuss two clinical cases of LGL-Leukemia.

# **CASE REPORTS**

# Indolent Course of a $\gamma\delta$ T-LGL-Leukemia

A 42 year-old-male was seen by a rheumatologist for joint pain. However, no rheumatologic disease was found. Due to a leukocytosis of 17.7 G/l (3.9-10.2 G/L), the patient was referred to our clinic. B-symptoms or recurrent infections were denied. Past medical history included diabetes type 2, hypertension and obesity. The physical examination was unremarkable and the ultrasound showed neither lymphadenopathy nor hepatosplenomegaly. Laboratory findings revealed an increase

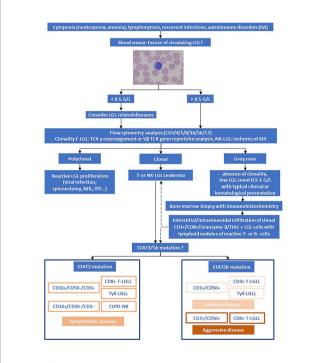

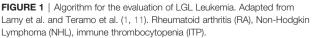

of absolute lymphocytes (7.1 G/L) without neutropenia, anemia or thrombocytopenia. Serologic examination showed no viral infection or autoimmune disorder (RF, ANA negative). Peripheral blood smears demonstrated an increase of predominantly mature lymphocytes occasionally with cytoplasmic azurophilic granules. Flow cytometry revealed an increase in γδ T-cells with a CD2+, CD3+, CD16+, CD56+, CD5+, CD7+ and CD4-/CD8- phenotype, which constituted approximately 45% (2.1 G/L) of T-cells. Cytogenetic study showed a normal male karyotype and a T-cell receptor  $\gamma\delta$  gene rearrangement. In the bone marrow biopsy, a diffuse interstitial and intrasinusoidal infiltration of atypical CD3+, CD5+ Tlymphocytes with expression of cytotoxic molecules TiA1 and Granzyme B was observed. STAT3 mutation was not detected. An asymptomatic course of T-LGLL was diagnosed, prompting a watch and wait strategy with laboratory and clinical controls every 3-6 months. After three years, the patient is in continuous observation without any symptoms.

# $\gamma\delta$ T-LGL-Leukemia Presenting With Immune Thrombocytopenia and Pure Red Cell Aplasia

A 70 year old patient presented with severe normochromic normocytic anemia with hemoglobin of 2.6 g/dL (13.5-17.2 g/ dL), thrombocytopenia of 50 G/L (150-370 G/L) and normal total leukocyte and lymphocyte count. Past medical history encompassed stage II gastric carcinoma 12 years ago that was treated with gastrectomy and splenectomy, as well as perioperative chemotherapy. Thirteen months earlier to this presentation he had been admitted to the gastroenterology department due to microcytic hypochromic anemia (hemoglobin 7.5 g/dL) and thrombocytopenia (36 G/L). Bleeding as well as local recurrence were excluded by gastro-, colon- and capsule- endoscopy. Additionally, lab results showed a chronic kidney disease (CKD) with creatinine 2.31 (0.67-1.17 g/ dl) and GFR 27.7 ml/min (>90 ml/min) with a concomitant iron deficiency assuming a renal anemia with substrate deficiency. The patient had received iron supplementation plus s.c. erythropoietin and had been discharged to outpatient care.

Endoscopies showed no evidence of bleeding. Next, the patient was referred to our hematology department. Neither "B" symptoms nor recurrent infections were reported. Serology revealed antibodies against glycoprotein IIb/IIa, Ib/IX confirming chronic ITP and cortisone therapy was initialized. Peripheral blood smear examination identified a slightly increased number of circulating LGL (0,985 G/L). Flow cytometry revealed an abnormal population of γδ T-cells with CD3+, CD16-, CD57<sup>mid</sup>, CD56<sup>dim</sup>, CD8<sup>dim</sup> and representing 42% of T lymphocytes. A bone marrow biopsy demonstrated selective pure red cell aplasia (PRCA), signs of dysmegakaryopoiesis, and a discrete proliferation of partially intrasinusoidal localized CD8+ CD3+ and TiA1+ T-cells. Granulocytopoiesis was largely regular. Cytogenetic and fluorescence in situ hybridization evaluation showed a normal karyotype (46, XY) and no chromosomal or genetic aberrations ruling out other hematological malignancies e.g. myelodysplastic syndrome. No viral (Parvovirus B19, HBV, HCV, EBV, CMV) or serological (ANA, ANCA, RF) positivity were found at the initial laboratory workup. Chest and abdominal computed tomography ruled out the presence of thymoma and other malignancies. Although STAT3 mutation was not detected, TCR gene rearrangement showed a clonal pattern of the TCRγδ. These findings were consistent with the diagnosis of T LGLassociated PRCA. Immunosuppressive therapy was indicated because of autoimmune mediated thrombocytopenia and blood cell (RBC) transfusion dependency (every 1-2 weeks). Due to the patient's CKD, Cyclophosphamide (CP) p.o. with a dose of 50mg daily was started with careful monitoring of complete blood count to avoid myelotoxicity and prednisone therapy was continued. Erythropoietin injections were stopped. In addition, the patient received intravenous iron chelation therapy due to high ferritin levels (> 3800 µg/l). Platelet count and transfusion dependency improved and the patient is still on CP treatment. Treatment duration is planned for 6-12 months.

# **Treatment Considerations and Discussion**

As most patients with T-LGLL have an indolent course, only half of patients require systemic treatment at the time of diagnosis and overall survival at 10 years is 70%. In asymptomatic patients, a watch and wait strategy with laboratory and clinical controls every 6 months is suggested. Treatment is only indicated in case of symptomatic disease or impaired blood values as follows: Severe neutropenia ANC <0.5 G/L or neutropenia-associated infections, anemia hemoglobin <10 g/dL or need for RBC transfusion, thrombocytopenia with platelets <50 G/L, symptomatic autoimmune diseases, symptomatic splenomegaly, and severe Bsymptoms. The main goal of treatment is relief of symptoms, reduction of infections and transfusion independence. Disease related deaths are primarily related to severe infections occurring in <10% of patients. However LGLL is not curable by conventional treatment (1, 22, 32).

Immunosuppressive therapy such as methotrexate (MTX), cyclophosphamide (CP), and cyclosporine (CsA) either alone or in combination with prednisone remains the backbone of the treatment for LGL leukemia (1, 22). Initial response might be quicker when adding prednisone but has no impact on eradication of LGL clones (4). As therapy responses might be delayed, patients should be treated for at least 4 months before response assessment (1, 22). Whether MTX or CP should be given as first line therapy is not clear. To clarify this situation, a phase II randomized trial comparing first-line MTX versus CP (NCT01976182) is ongoing (26).

MTX is often preferred in the setting of neutropenia and/or rheumatoid arthritis. It is used p.o. or i.v. weekly in a dose of 10 mg/m (2) and can be continued indefinitely if tolerated. Response is achieved in approximately 55% with time to response ranging from 2 to 12 weeks and a median duration of response ranging from 2 to 4 years. In case of severe neutropenia, oral prednisone (1 mg/kg per day) is administered in addition to MTX for the first month and tapered off by the end of the second month (22).

For CP, in a dose of 50-100 mg/m (2), response rates 55-66% are described. Treatment is limited to no more than 12 months

(33). Case series demonstrated response rates to CP ranging from 60-100% in LGLL-associated PRCA (34).

If primary therapy is ineffective, a switch between MTX and CP is suggested (1). Analysis of a French cohort with 229 patients of LGL showed in 11/15 cases a clinical response with CP failed treatment of MTX (4). CsA is mostly reserved for the treatment of resistant disease (24). Dose ranges from 2–10 mg/kg/day, mostly 3 mg/kg/day and it shows an ORR of 56% and maintained as long as is it reasonably tolerated (4, 22, 24).

Other second-line agents are bendamustine, purine analogs and alemtuzumab (25, 32). Alemtuzumab, an anti-CD52 monoclonal antibody, demonstrated an ORR of 74% in a small phase II trial. However, due to toxicity, its use is limited to refractory cases and prophylactic antibiotics and CMV monitoring are necessary (1, 22, 35). Purine analogs (e.g. 2chlorodeoxyadenosine, pentostatin and fludarabine) display a high ORR of 80% with a short period of treatment (1-3 courses) and the potential of inducing durable remission. However, data is limited and based on small case series and case reports (22, 33, 36–39).

There is no consensus regarding clinical management of aggressive forms of LGLL. Clinical behavior is close to aggressive leukemia and some clinicians propose a CHOP-like based or cytosine arabinoside-containing polychemotherapy, followed by autologous or allogeneic hematopoietic cell transplantation (1, 32, 40).

Considering the pathogenesis of LGL leukemia, various specific inhibitors were evaluated in T-LGLL. Tofacitinib, a JAK3-specific inhibitor, showed in T-LGLL patients an improvement of RA symptoms and a hematological response in 6/9 (67%) cases (26, 41). BNZ-1 a multi-cytokine inhibitor that inhibits interleukin (IL)-2, IL-15 and IL-9 signaling showed promising results in reducing cytokine mediated cell survival being investigated in a phase I/II trial (42). However, results are pending. The histone deacetylase (HDAC) inhibitor Belinostat has recently demonstrated a marked activity in refractory T-LGL (43). Interestingly, anti-CD20 MoAb Rituximab showed promising response in RA-associated LGL-leukemia (44).

Our first patient had a rare subtype of T-LGL with a specific phenotype: CD3+, CD16+, CD56+ and CD5+ but CD4-/CD8-. Regarding differential diagnoses, CD4-/CD8- T-LGL displays an immunophenotype and clinical pattern overlapping with the

# REFERENCES

- Lamy T, Moignet A, Loughran TP. LGL Leukemia: From Pathogenesis to Treatment. Blood (2017) 129(9):1082–94. doi: 10.1182/blood-2016-08-692590
- Loughran TP. Clonal Diseases of Large Granular Lymphocytes. *Blood* (1993) 82(1):1–14. doi: 10.1182/blood.V82.1.1.bloodjournal8211
- Swerdlow S, Campo E, Harris NL, Jaffe ES, Pileri SA, Stein H, et al. WHO Classification of Tumours of Haematopoietic and Lymphoid Tissues (2017). Available at: https://publications.iarc.fr/Book-And-Report-Series/Who-Classification-Of-Tumours/WHO-Classification-Of-Tumours-Of-Haematopoietic-And-Lymphoid-Tissues-2017.
- 4. Bareau B, Rey J, Hamidou M, Donadieu J, Morcet J, Reman O, et al. Analysis of a French Cohort of Patients With Large Granular Lymphocyte Leukemia: A

aggressive lymphoma hepatosplenic T-cell lymphoma (HSTCL). (45) <sup>(p4)</sup>As HSTCL is usually CD5 and CD57 negative, it is helpful in distinguishing it from T $\gamma\delta$ -LGLL (46). Moreover, in contrast to described cases in literature, our patient showed an asymptomatic course without splenomegaly or autoimmune cytopenia (11, 27, 47). A *STAT3* mutation was not detected. According to Teramo et al., CD3+, CD56+ and T $\gamma\delta$ -LGLL seems to correlate with an indolent presentation, which is compatible with the immunophenotypic profile and indolent course of our patient (11).

Our second patient with a  $\gamma\delta$ -T cell subpopulation being CD3+, CD16-, CD57<sup>mid</sup>, CD56<sup>dim</sup>  $\gamma\delta$ -T cells showed a symptomatic course with ITP and PRCA. T-LGL is seen in 15% to 20% of patients with PRCA (48). Frequent red blood cell transfusions caused iron overload. Treatment with cortisone and CP resulted in transfusion independence and further confirmed the therapeutic potential of CP for T-LGLL combined with PRCA. The precise underlying mechanism of CP in LGLL-associated PRCA is still not known. It is suspected to work by reducing cytotoxic T-lymphocytes that damage antibody-bound erythroblasts directly (49).

In conclusion, LGL is a rare disease and prospective data are scarce. Diagnosis of LGL is complex and oligosymptomatic clinical presentation can delay diagnosis. Patients with LGL cells as described above should prompt a careful workup to rule out reactive LGL expansion from clonal LGL leukemia. Differential blood count, blood smear, immunophenotyping and TCR-rearrangement analysis are mandatory. If diagnosis of LGLL is confirmed, close controls depending on severity of either symptoms or lab findings are necessary for patients requiring therapy. However, the majority of cases are indolent and close monitoring is necessary.

# **AUTHOR CONTRIBUTIONS**

JS wrote the manuscript. JS, AP, CK, PS, HK, and GH contributed to the manuscript preparation and have read and approved all drafts. GH reviewed and approved the final version of the manuscript. All authors contributed to the article and approved the submitted version.

Report on 229 Cases. Haematologica (2010) 95(9):1534-41. doi: 10.3324/ haematol.2009.018481

- Poullot E, Zambello R, Leblanc F, Bareau B, De March E, Roussel M, et al. Chronic Natural Killer Lymphoproliferative Disorders: Characteristics of an International Cohort of 70 Patients. Ann Oncol Off J Eur Soc Med Oncol (2014) 25(10):2030–5. doi: 10.1093/annonc/mdu369
- Lim MS, de Leval L, Quintanilla-Martinez L. Commentary on the 2008 WHO Classification of Mature T- and NK-Cell Neoplasms. J Hematop (2009) 2 (2):65–73. doi: 10.1007/s12308-009-0034-z
- Lamy T, Loughran TP. Large Granular Lymphocyte Leukemia. Cancer Control J Moffitt Cancer Cent (1998) 5(1):25–33. doi: 10.1177/ 107327489800500103
- 8. Loughran TP, Kadin ME, Starkebaum G, Abkowitz JL, Clark EA, Disteche C, et al. Leukemia of Large Granular Lymphocytes: Association With Clonal

Chromosomal Abnormalities and Autoimmune Neutropenia, Thrombocytopenia, and Hemolytic Anemia. *Ann Intern Med* (1985) 102 (2):169-75. doi: 10.7326/0003-4819-102-2-169

- Shah A, Diehl LF, St Clair EW. T Cell Large Granular Lymphocyte Leukemia Associated With Rheumatoid Arthritis and Neutropenia. *Clin Immunol Orlando Fla* (2009) 132(2):145–52. doi: 10.1016/j.clim.2009.03.515
- Hara T, Mizuno Y, Nagata M, Okabe Y, Taniguchi S, Harada M, et al. Human Gamma Delta T-Cell Receptor-Positive Cell-Mediated Inhibition of Erythropoiesis *In Vitro* in a Patient With Type I Autoimmune Polyglandular Syndrome and Pure Red Blood Cell Aplasia. *Blood* (1990) 75 (4):941–50. doi: 10.1182/blood.V75.4.941.941
- Teramo A, Barilà G, Calabretto G, Vicenzetto C, Gasparini VR, Semenzato G, et al. Insights Into Genetic Landscape of Large Granular Lymphocyte Leukemia. *Front Oncol* (2020) 10:152. doi: 10.3389/fonc.2020.00152
- Matutes E. The 2017 WHO Update on Mature T- and Natural Killer (NK) Cell Neoplasms. *Int J Lab Hematol* (2018) 40(Suppl 1):97–103. doi: 10.1111/ ijlh.12817
- Swerdlow SH, Campo E, Pileri SA, Harris NL, Stein H, Siebert R, et al. The 2016 Revision of the World Health Organization Classification of Lymphoid Neoplasms. *Blood* (2016) 127(20):2375–90. doi: 10.1182/blood-2016-01-643569
- O'Keefe CL, Plasilova M, Wlodarski M, Risitano AM, Rodriguez AR, Howe E, et al. Molecular Analysis of TCR Clonotypes in LGL: A Clonal Model for Polyclonal Responses. J Immunol Baltim Md 1950 (2004) 172(3):1960–9. doi: 10.4049/jimmunol.172.3.1960
- Giudice V, D'Addona M, Montuori N, Selleri C. The Value of Flow Cytometry Clonality in Large Granular Lymphocyte Leukemia. *Cancers* (2021) 13 (18):4513. doi: 10.3390/cancers13184513
- Chen X, Zhao S, Liu L, Qiao C, Wang Y, Fan L, et al. Flow Cytometric Pattern of Tcrvδ Subtype Expression Rapidly Identifies γδt Cell Lymphoma. Front Oncol (2020) 10:844. doi: 10.3389/fonc.2020.00844
- Zambello R, Falco M, Della Chiesa M, Trentin L, Carollo D, Castriconi R, et al. Expression and Function of KIR and Natural Cytotoxicity Receptors in NK-Type Lymphoproliferative Diseases of Granular Lymphocytes. *Blood* (2003) 102(5):1797–805. doi: 10.1182/blood-2002-12-3898
- Morice WG, Jevremovic D, Hanson CA. The Expression of the Novel Cytotoxic Protein Granzyme M by Large Granular Lymphocytic Leukaemias of Both T-Cell and NK-Cell Lineage: An Unexpected Finding With Implications Regarding the Pathobiology of These Disorders. Br J Haematol (2007) 137(3):237–9. doi: 10.1111/j.1365-2141.2007.06564.x
- Burks EJ, Loughran TP. Pathogenesis of Neutropenia in Large Granular Lymphocyte Leukemia and Felty Syndrome. *Blood Rev* (2006) 20(5):245–66. doi: 10.1016/j.blre.2006.01.003
- Lamy T, Loughran TP. Clinical Features of Large Granular Lymphocyte Leukemia. Semin Hematol (2003) 40(3):185–95. doi: 10.1016/s0037-1963(03) 00133-1
- Osuji N, Beiske K, Randen U, Matutes E, Tjonnfjord G, Catovsky D, et al. Characteristic Appearances of the Bone Marrow in T-Cell Large Granular Lymphocyte Leukaemia. *Histopathology* (2007) 50(5):547–54. doi: 10.1111/ j.1365-2559.2007.02656.x
- 22. Lamy T, Loughran TP. How I Treat LGL Leukemia. Blood (2011) 117 (10):2764–74. doi: 10.1182/blood-2010-07-296962
- Savola P, Brück O, Olson T, Kelkka T, Kauppi MJ, Kovanen PE, et al. Somatic STAT3 Mutations in Felty Syndrome: An Implication for a Common Pathogenesis With Large Granular Lymphocyte Leukemia. *Haematologica* (2018) 103(2):304–12. doi: 10.3324/haematol.2017.175729
- 24. Battiwalla M, Melenhorst J, Saunthararajah Y, Nakamura R, Molldrem J, Young NS, et al. HLA-DR4 Predicts Haematological Response to Cyclosporine in T-Large Granular Lymphocyte Lymphoproliferative Disorders. *Br J Haematol* (2003) 123(3):449–53. doi: 10.1046/j.1365-2141.2003.04613.x
- Rosamilio R, Giudice V, Ferrara I, Annunziata S, Pezzullo L, Villani G, et al. Prolonged Complete Hematologic Response in Relapsed/Refractory T-Large Granular Lymphocyte Leukemia After Bendamustine Treatment. *Transl Med UniSa* (2016) 15:80–3.
- Wahnschaffe L, Herling M. Hijacking the Pathway: Perspectives in the Treatment of Mature T-Cell Leukemias. *HemaSphere* (2021) 5(6):e573. doi: 10.1097/HS9.00000000000573

- Andersson EI, Tanahashi T, Sekiguchi N, Gasparini VR, Bortoluzzi S, Kawakami T, et al. High Incidence of Activating STAT5B Mutations in CD4-Positive T-Cell Large Granular Lymphocyte Leukemia. *Blood* (2016) 128 (20):2465–8. doi: 10.1182/blood-2016-06-724856
- Barilà G, Teramo A, Calabretto G, Vicenzetto C, Gasparini VR, Pavan L, et al. Stat3 Mutations Impact on Overall Survival in Large Granular Lymphocyte Leukemia: A Single-Center Experience of 205 Patients. *Leukemia* (2020) 34 (4):1116–24. doi: 10.1038/s41375-019-0644-0
- Kawakami T, Sekiguchi N, Kobayashi J, Imi T, Matsuda K, Yamane T, et al. Frequent STAT3 Mutations in CD8+ T Cells From Patients With Pure Red Cell Aplasia. *Blood Adv* (2018) 2(20):2704–12. doi: 10.1182/ bloodadvances.2018022723
- 30. Teramo A, Gattazzo C, Passeri F, Lico A, Tasca G, Cabrelle A, et al. Intrinsic and Extrinsic Mechanisms Contribute to Maintain the JAK/STAT Pathway Aberrantly Activated in T-Type Large Granular Lymphocyte Leukemia. *Blood* (2013) 121(19):3843–54, S1. doi: 10.1182/blood-2012-07-441378
- Barilà G, Teramo A, Calabretto G, Ercolin C, Boscaro E, Trimarco V, et al. Dominant Cytotoxic NK Cell Subset Within CLPD-NK Patients Identifies a More Aggressive NK Cell Proliferation. *Blood Cancer J* (2018) 8(6):51. doi: 10.1038/s41408-018-0088-1
- Moignet A, Lamy T. Latest Advances in the Diagnosis and Treatment of Large Granular Lymphocytic Leukemia. Am Soc Clin Oncol Educ Book Am Soc Clin Oncol Annu Meet (2018) 38:616–25. doi: 10.1200/EDBK\_200689
- 33. Osuji N, Matutes E, Tjonnfjord G, Grech H, Del Giudice I, Wotherspoon A, et al. T-Cell Large Granular Lymphocyte Leukemia: A Report on the Treatment of 29 Patients and a Review of the Literature. *Cancer* (2006) 107 (3):570–8. doi: 10.1002/cncr.22032
- Go RS, Lust JA, Phyliky RL. Aplastic Anemia and Pure Red Cell Aplasia Associated With Large Granular Lymphocyte Leukemia. Semin Hematol (2003) 40(3):196–200. doi: 10.1016/s0037-1963(03)00140-9
- 35. Dumitriu B, Ito S, Feng X, Stephens N, Yunce M, Kajigaya S, et al. Alemtuzumab in T-Cell Large Granular Lymphocytic Leukaemia: Interim Results From a Single-Arm, Open-Label, Phase 2 Study. *Lancet Haematol* (2016) 3(1):e22–9. doi: 10.1016/S2352-3026(15)00227-6
- Fortune AF, Kelly K, Sargent J, O'Brien D, Quinn F, Chadwick N, et al. Large Granular Lymphocyte Leukemia: Natural History and Response to Treatment. Leuk Lymphoma (2010) 51(5):839–45. doi: 10.3109/10428191003706947
- 37. Edelman MJ, O'Donnell RT, Meadows I. Treatment of Refractory Large Granular Lymphocytic Leukemia With 2-Chlorodeoxyadenosine. Am J Hematol (1997) 54(4):329–31. doi: 10.1002/(sici)1096-8652(199704) 54:4<329::aid-ajh13>3.0.co;2-6
- Sternberg A, Eagleton H, Pillai N, Leyden K, Turner S, Pearson D, et al. Neutropenia and Anaemia Associated With T-Cell Large Granular Lymphocyte Leukaemia Responds to Fludarabine With Minimal Toxicity. Br J Haematol (2003) 120(4):699–701. doi: 10.1046/j.1365-2141.2003.04148.x
- Tsirigotis P, Venetis E, Kapsimali V, Rontogianni D, Varvitsioti E, Pappa V, et al. 2-Deoxycoformycin in the Treatment of T-Large Granular Lymphocyte Leukemia. *Leuk Res* (2003) 27(9):865–7. doi: 10.1016/s0145-2126(03)00019-5
- 40. Marchand T, Lamy T, Finel H, Arcese W, Choquet S, Finke J, et al. Hematopoietic Stem Cell Transplantation for T-Cell Large Granular Lymphocyte Leukemia: A Retrospective Study of the European Society for Blood and Marrow Transplantation. *Leukemia* (2016) 30(5):1201-4. doi: 10.1038/leu.2015.256
- Bilori B, Thota S, Clemente MJ, Patel B, Jerez A, Afable Ii M, et al. Tofacitinib as a Novel Salvage Therapy for Refractory T-Cell Large Granular Lymphocytic Leukemia. *Leukemia* (2015) 29(12):2427–9. doi: 10.1038/leu.2015.280
- Wang TT, Yang J, Zhang Y, Zhang M, Dubois S, Conlon KC, et al. IL-2 and IL-15 Blockade by BNZ-1, an Inhibitor of Selective γ-Chain Cytokines, Decreases Leukemic T-Cell Viability. *Leukemia* (2019) 33(5):1243–55. doi: 10.1038/s41375-018-0290-y
- Poh C, Arora M, Ghuman S, Tuscano J. Belinostat in Relapsed/Refractory T-Cell Large Granular Lymphocyte Leukemia. *Acta Haematol* (2021) 144(1):95– 9. doi: 10.1159/000506918
- 44. Lobbes H, Dervout C, Toussirot E, Felten R, Sibilia J, Wendling D, et al. Rituximab for Rheumatoid Arthritis-Associated Large Granular Lymphocytic Leukemia, a Retrospective Case Series. *Semin Arthritis Rheumatol* (2020) 50 (5):1109–13. doi: 10.1016/j.semarthrit.2020.05.020

- Benjamini O, Jain P, Konoplev SN, Yin CC, Abruzzo L, Wotherspoon AC, et al. CD4(-)/CD8(-) Variant of T-Cell Large Granular Lymphocytic Leukemia or Hepatosplenic T-Cell Lymphoma: A Clinicopathologic Dilemma. Clin Lymphoma Myeloma Leuk (2013) 13(5):610–3. doi: 10.1016/ j.clml.2013.04.010
- 46. Ahmad E, Kingma DW, Jaffe ES, Schrager JA, Janik J, Wilson W, et al. Flow Cytometric Immunophenotypic Profiles of Mature Gamma Delta T-Cell Malignancies Involving Peripheral Blood and Bone Marrow. *Cytometry B Clin Cytom* (2005) 67B(1):6–12. doi: 10.1002/cyto.b.20063
- 47. Chen YH, Chadburn A, Evens AM, Winter JN, Gordon LI, Chenn A, et al. Clinical, Morphologic, Immunophenotypic, and Molecular Cytogenetic Assessment of CD4-/CD8- γδ T-Cell Large Granular Lymphocytic Leukemia. Am J Clin Pathol (2011) 136(2):289-99. doi: 10.1309/ AJCPTFFQ18JMYKDF
- Sanikommu SR, Clemente MJ, Chomczynski P, Afable MG, Jerez A, Thota S, et al. Clinical Features and Treatment Outcomes in Large Granular Lymphocytic Leukemia (LGLL). *Leuk Lymphoma* (2018) 59(2):416–22. doi: 10.1080/10428194.2017.1339880
- 49. Qiu ZY, Qin R, Tian GY, Wang Y, Zhang YQ. Pathophysiologic Mechanisms And Management Of Large Granular Lymphocytic Leukemia Associated Pure

Red Cell Aplasia. OncoTargets Ther (2019) 12:8229-40. doi: 10.2147/ OTT.S222378

**Conflict of Interest:** The authors declare that the research was conducted in the absence of any commercial or financial relationships that could be construed as a potential conflict of interest.

**Publisher's Note:** All claims expressed in this article are solely those of the authors and do not necessarily represent those of their affiliated organizations, or those of the publisher, the editors and the reviewers. Any product that may be evaluated in this article, or claim that may be made by its manufacturer, is not guaranteed or endorsed by the publisher.

Copyright © 2022 Schreiber, Pichler, Kornauth, Kaufmann, Staber and Hopfinger. This is an open-access article distributed under the terms of the Creative Commons Attribution License (CC BY). The use, distribution or reproduction in other forums is permitted, provided the original author(s) and the copyright owner(s) are credited and that the original publication in this journal is cited, in accordance with accepted academic practice. No use, distribution or reproduction is permitted which does not comply with these terms.