



Autoimmune Encephalitis With Psychotic Manifestations and Cognitive Impairment Presenting as Schizophrenia: Case Report and Literature Review

Yuanyuan Luo^{1,2*†}, Jieying Li^{1,2†}, Fugui Jiang^{1,2}, Arui Tan^{1,2}, Xiaohong Qin^{1,2}, Xiaoqiang Xiao^{1,2}, Zuxing Wang^{1,2}, Peijia Wang^{1,2}, Yang Yi^{1,2}, Juan Li^{1,2}, Shuai Yuan³, Lei Liu⁴ and Jun Xiao^{1,2*}

OPEN ACCESS

Edited by:

Izabela Guimaraes Barbosa, Federal University of Minas Gerais, Brazil

Reviewed by:

Breno Fiuza Cruz, Federal University of Minas Gerais, Brazil Sukhvir K. Wright, Aston University, United Kingdom

*Correspondence:

Jun Xiao 1458935803@qq.com Yuanyuan Luo 1107088906@qq.com

[†]These authors have contributed equally to this work and share first authorship

Specialty section:

This article was submitted to Schizophrenia, a section of the journal Frontiers in Psychiatry

Received: 01 December 2021 Accepted: 17 January 2022 Published: 14 February 2022

Citation:

Luo Y, Li J, Jiang F, Tan A, Qin X, Xiao X, Wang Z, Wang P, Yi Y, Li J, Yuan S, Liu L and Xiao J (2022) Autoimmune Encephalitis With Psychotic Manifestations and Cognitive Impairment Presenting as Schizophrenia: Case Report and Literature Review. Front. Psychiatry 13:827138. doi: 10.3389/fpsyt.2022.827138 ¹ Sichuan Provincial Center for Mental Health, Sichuan Academy of Medical Science & Sichuan Provincial People's Hospital, Chengdu, China, ² Key Laboratory of Psychosomatic Medicine, Chinese Academy of Medical Sciences, Chengdu, China, ³ The Fourth People's Hospital of Chengdu, Chengdu, China, ⁴ Department of Neurology, Beijing Tongren Hospital, Capital Medical University, Beijing, China

Autoimmune encephalitis is characterized by mental and behavioral symptoms, seizures, and cognitive impairment. The presence of schizophrenia needs to be distinguished from that of autoimmune encephalitis. Herein, we describe the case of a woman who exhibited abnormal mental behavior and cognitive impairment. The patient had experienced similar symptoms more than 20 years previously and had been diagnosed with schizophrenia. The patient's psychotic symptoms improved after treatment with antipsychotic drugs; however, cognitive impairment persisted. She was diagnosed with anti-N-methyl-D-aspartate (NMDA)-receptor concurrent with anti-a-amino-3-hydroxy-5-methyl-4-isoxazolepropionic acid (AMPA)-receptor encephalitis. She showed improvement after treatment with steroids and intravenous immunoglobulins (IVIgs). Furthermore, we reviewed the literature and found that, including the present case, 10 patients have been diagnosed with anti-NMDA concurrent with anti-AMPA-receptor encephalitis. Three of these patients were men and seven were women, and their ages ranged from 21 to 71 years. Moreover, seven (70%) patients had a history of tumors. Symptoms of these patients included psychotic symptoms, varying degrees of consciousness disturbance, seizures, dyskinesia, dystonia, autonomic dysfunction, agitation, and verbal reduction. Brain magnetic resonance imaging findings showed scattered fluid-attenuated inversion recovery hyperintensity in subcortical white matter and/or medial temporal lobe in seven (70%) patients. After combination treatment, including tumor removal and administration of steroids, IVIg, plasma exchange, or immunity inhibitors, the symptoms improved in part of the patients. It is necessary to exclude autoimmune encephalitis for patients with psychiatric manifestations and cognitive impairment. Timely combination therapy is important in anti-NMDA-receptor concurrent with anti-AMPA-receptor encephalitis.

Keywords: autoimmune encephalitis, anti-AMPAR encephalitis, anti-NMDAR encephalitis, schizophrenia, psychotic

1

INTRODUCTION

Autoimmune encephalitis is associated with antibodies against neuronal cell-surface or synaptic proteins, including neurotransmitter receptors; this disorder can develop with core symptoms that are similar to those of infectious encephalitis, including mental symptoms, cognitive impairment, and epilepsy (1, 2). Some neuronal surface antigens associated with this condition have been identified as follows: N-methyl-Daspartate (NMDA) receptor, α -amino-3-hydroxy-5-methyl-4-isoxazolepropionic acid (AMPA) receptor, metabotropic glutamate receptor, contactin-associated protein-like 2 (Caspr2), gamma-aminobutyric acid-B (GABAb) receptor, glycine receptor, leucine-rich glioma-inactivated 1 (LG11) (3, 4). The symptoms caused by these antibodies are similar to those of schizophrenia, dementia, and sleep disorders (5–7).

NMDA, AMPA, and metabotropic glutamate receptors are the major excitatory neurotransmitter glutamate receptors of the central nervous system. NMDA receptors are ligands and voltage-gated ionotropic receptors that promote the influx of Ca^{2+} and Na^{+} (8, 9) and play a key physiological role in synaptic functions such as synaptic plasticity, learning, and memory (10). Patients with anti-NMDA-receptor encephalitis present with abnormal (psychiatric) behaviors or cognitive dysfunction; speech dysfunction (pressured speech, verbal reduction, or mutism); seizures; movement disorders, dyskinesia, rigidity, or abnormal postures; decreased level of consciousness; and autonomic dysfunction or central hypoventilation (10, 11). In addition, AMPA-type ionotropic glutamate receptors, which are the major brain excitatory neurotransmitter receptors, are tetrameric ligand-gated ion channels comprising GluA1-4 subunits (12). Patients with anti-AMPA-receptor encephalitis mainly present with short-term memory loss, confusion, mood disturbances, sleep disorders, seizures, and psychosis (13, 14).

Previous studies have found that patients with no or minimal neurological features who have tested positive for neuronal autoantibodies show sufficient differences from typical autoimmune encephalitis and have proposed a novel category of autoimmune psychosis (15, 16). Pollak et al. proposed a novel and conservative approach to recognize autoimmune psychosis (16). However, it was found that the criteria for autoimmune psychosis have limited utility in the absence of neurological symptoms or when paraclinical test results are normal (17). Another study had revealed that anti-NMDAreceptor encephalitis as defined by consensus criteria rarely occurred in psychiatric patients (18). In addition, there were no differences between seropositive and seronegative anti-NMDAreceptor antibodies patients in the score improvement for Positive and Negative Syndrome Scale after completing 4 weeks of amisulpride treatment (19). Therefore, further studies are required to identify the characteristics of autoimmune psychosis.

Psychotic manifestations are often observed among patients with autoimmune disorders (20, 21). Anti-NMDA-receptor encephalitis might be present in a subset of patients with psychosis, and immunotherapy can be considered a treatment option for patients who fail to respond to other therapies (22). Moreover, although pure psychotic manifestations of antibody-associated autoimmune encephalitis without any additional neuropsychiatric findings are rare (23), it is easy to overlook autoimmune encephalitis, particularly when the neurological symptoms are atypical. In this study, we present our experience with a patient with autoimmune encephalitis who was initially diagnosed with schizophrenia and also review previous cases.

CASE PRESENTATION

A 50-year-old woman presented to the hospital with slow reaction, memory deterioration, sleep disorder, mood disturbances, and abnormal behaviors including repetitive stereotyped words and behaviors, decreased social interaction, and incontinence (Figure 1). The patient's condition worsened before the diagnosis of encephalitis was made. Worsening was indicated by mutism, reduced activity, movement disorder, dystonia, incontinence, confusion, seizures, and autonomic dysfunction. The modified Rankin Scale (mRS) (24, 25) score was 4. Notably, the patient had experienced similar symptoms >20 years previously and was diagnosed with schizophrenia. The diagnostic criteria referred to International Classification of diseases. The main symptoms previously were mood disturbances (anxiety and fear), abnormal behaviors (repetitive stereotyped behaviors, decreased social interaction, and catatonic stupor), verbal reduction, slow reaction, and memory deterioration, and after treatment with antipsychotic drugs, the patient's mental symptoms improved, but persistent cognitive impairment was noted. In addition, the patient had a history of a hydatidiform mole that was surgically removed 15 years previously.

Blood test results showed normal levels of antinuclear antibodies and comprehensive metabolism. The presence of tumors was ruled out via chest and abdomen computed tomography and breast ultrasound. Video electroencephalography showed an epilepsy wave. Initial cerebrospinal fluid (CSF) study revealed that lymphocyte count increased with normal protein (total protein, 0.478 g/L; glucose, 3.77 mmol/L; chlorine 127.0 mmol/L; nucleated cell at 70 cells/µL including 8% neutrophils and 85.2% lymphocytes). Infection studies revealed negative results for cryptococcus and tuberculosis as well as other bacteria and fungi. Investigation for autoimmune encephalitis was performed by collecting antibodies, including LGI1 protein, GABAb receptor, NMDA receptor, Caspr2, AMPA1 receptor, AMPA2 receptor, Hu, Yo, Ri, CV2, Ma2, and amphiphysin from the serum and CSF. Anti-AMPA receptor 2 (1:32) (Figure 2A) and anti-NMDA receptor (1:32) (Figure 2B) antibodies were detected in the CSF, and anti-AMPA receptor 2 (1:32) was detected in serum (Figure 2C).

The patient was started on high-dose steroid therapy on the 10th day after onset, and the dose was subsequently and gradually reduced (**Figure 1**). After 1 month, her cognitive function (total scores on Mini-mental State Examination and Montreal Cognitive Assessment were 5 and 3, respectively) and movement disorder were partially improved. Abnormal behaviors were not observed, although the patient still showed verbal reduction,

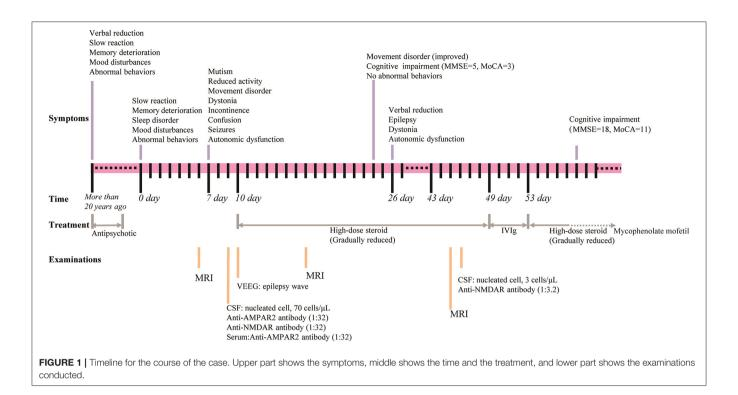

epilepsy, dystonia, and autonomic dysfunction. Brain magnetic resonance imaging (MRI) revealed that scattered fluid-attenuated inversion recovery (FLAIR) hyperintensity had increased in the subcortical white matter and medial temporal lobe at 17 days (Figure 3B) and 45 days (Figure 3C) after onset compared with 6 days (Figure 3A) after onset. Moreover, repeated CSF analysis revealed that anti-NMDA receptor antibody (1:3.2) was positive but anti-AMPA1 and anti-AMPA2 receptor antibodies were negative. Thereafter, a combination treatment including intravenous immunoglobulin (IVIg) at 2 g/kg for 5 days, steroids, and a second-line drug (mycophenolate mofetil) was administered. At the last follow-up, cognitive function was improved (total scores on Mini-mental State Examination and Montreal Cognitive Assessment were 18 and 11, respectively), and no abnormal mental symptoms, dystonia, seizures, and autonomic dysfunction were noted. The patient's mRS score was 2. The disease did not recur during the 30 weeks of follow-up.

REVIEW OF PREVIOUSLY REPORTED CASES OF ANTI-AMPA CONCURRENT WITH ANTI-NMDA-RECEPTOR ENCEPHALITIS

To evaluate the clinical characteristics and outcome of anti-AMPA concurrent with anti-NMDA-receptor encephalitis in the clinical setting, we reviewed the previously reported studies (13, 26, 27). Including our patient, 10 patients with anti-AMPAreceptor concurrent with anti-NMDA-receptor encephalitis have been reported, but only 4 had complete clinical data (**Table 1**). Three patients were men and seven were women, giving a mento-women ratio of 3:7. The ages of the patients ranged from 21 to 71 years. Seven (70%) patients showed abnormal brain MRI, eight (80%) had tumors, and one had a hydatidiform mole. All patients had varying degrees of consciousness disturbance (100%). Four patients for whom complete clinical data were available had seizures (100%), three had dyskinesia (75%), three had dystonia (75%), two had psychiatric symptoms (50%), two showed verbal reduction (50%), one had autonomic dysfunction and agitation, and one required intubation. After combined treatment, which included tumor resection and administration of steroids, IVIg, plasma exchange, cyclophosphamide, infusion of rituximab, or another second-line options, three patients showed complete response to the treatment, six patients showed partially response, and one patient died of neuroblastoma.

DISCUSSION

Autoimmune encephalitis is associated with many disorders and has been detected in patients with Alzheimer's disease (6), schizophrenia (5), bipolar disorder (28), and depression (29). Previous studies found that multiple antibodies, including glial and neuronal surface antibodies, can appear at the same time in patients with autoimmune encephalitis (26). Our patient presented with cognitive impairment, mood disturbances, speech dysfunction, sleep disorder, dystonia, autonomic dysfunction, and epilepsy. Moreover, the patient's CSF test was positive for anti-NMDA-receptor concurrent with anti-AMPA-receptor antibodies. The patient's symptoms improved after combination treatment with steroids and IVIg. Surprisingly, the patient had shown similar symptoms previously, resulting in her being

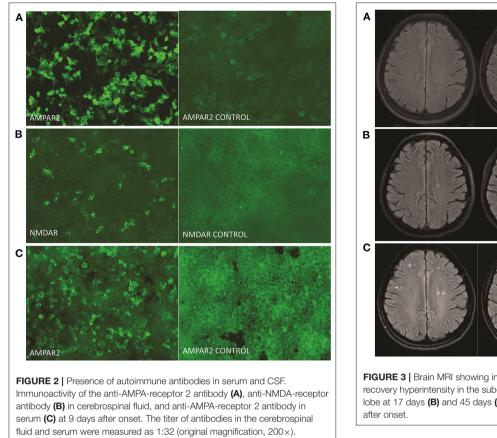

 B
 Image: Constraint of the state of t

diagnosed with schizophrenia. Her symptoms alleviated after treatment with antipsychotic drugs, but cognitive impairment and mood disorder were still noted.

Previous studies indicated that patients diagnosed with bipolar disorder, autistic traits, or psychotic disorder presented with autoimmune encephalitis a few years after the original diagnosis (20, 22, 28, 30), demonstrating that autoimmune encephalitis with prevalent psychiatric manifestations may be misdiagnosed and mistreated. Anti-NMDA-receptor encephalitis frequently has a relapsing course (30-32). During recovery, patients still present with alterations in behavior, memory, cognition, and executive functions (33). However, anti-AMPA-receptor encephalitis results in rapid deterioration of neurological function (14, 34). Research has revealed that anti-NMDAR IgA antibody in the brain likely interferes with neuronal function without causing acute neuronal degeneration or inflammatory changes and results in slow progressive cognitive impairment (35). Therefore, it is speculated that the patient may had anti-NMDA-receptor encephalitis but not anti-AMPA-receptor encephalitis >20 years previously. Patients with acute onset, atypical course of illness, neuropsychiatric symptoms, cognitive impairment, and rapid deterioration should be screened for autoimmune encephalitis (28, 36).

Ionotropic glutamate receptors are integral membrane proteins with a tetrameric structure containing four discrete

extracellular ligand-binding, transmembrane, and intracellular carboxyl-terminal domains (12). Sequences are similar among all glutamate receptor subunits, including AMPA, kainate, NMDA, and δ receptor (12). The antigens on the surface of the same cell can be simultaneously or successively affected when the immune system is abnormal (37). Jones et al. displayed a model of active immunization exists which developed a fulminant encephalitis; which is characterized by B-cell infiltrates, plasma cells, microglial activation, CD4⁺ T cells, rare neuronal loss, and antibodies against several epitopes of the GluN1 and GluN2 subunits of the NMDA receptor (38). Therefore, we speculated that receptors with the same structure might be affected at the same time in abnormal immune environments. Tumors and herpes simplex encephalitis can result in abnormal immunity (39, 40). The pathogenesis of autoimmune encephalitis is related to herpes simplex virus infection and tumors such as lung cancer, breast cancer, ovarian teratoma, and thymic cancer (3, 26, 41). Tumors often show anti-AMPA receptors and other additional antibodies at the same time (13). Literature review also showed that 8 of 10 patients had tumors. Therefore, it is necessary to screen tumors when two antibodies are identified.

AMPA receptor mediates most of the fast excitatory synaptic transmission in the brain and is important for synaptic plasticity, memory, and learning (42, 43). Anti-AMPA-receptor encephalitis manifests as limbic encephalitis with short-term

Luo et al.

TABLE 1 | Clinical features of patients with anti-AMPA-receptor concurrent with anti-NMDA-receptor encephalitis.

No.	Age/sex	Sympton onset until diagnosis (week)	Clinical presentation	MRI	E	EG	CSF	
1	25/F	2	Psychosis, confusion, agitation, verbal reduction, seizures, dyskinesias, fever, hypertension, required intubation	Normal NA		A	Normal WBC and protein	
2	71/M	5	Somnolent, seizures, disoriented, tremor	Abnormality in the hypothalamic region with Generalized mass effect on pituitary gland; T2/FLAIR slowing increased signal in the right temporal lobe slowing			Normal WBC, elevated protein	
3	50/F	1	Mutism, reduced activity, movement disorder, dystonia, incontinence, confusion, seizures, autonomic dysfunction	FLAIR hyperintensity scattered v subcortical white matter, medial		pilepsy wave	Nucleated cell, 70 cells/µL, including 8% neutrophils, 85. 2% lymphocytes	
4	30/M	NA	Difficulty walking, seizures, unarousable, increased spasticity, neuropsychiatric abnormalities	Brain MRI revealed FLAIR hyper scattered within mostly the subor matter as well as an enhancing to the left caudate nucleus	stly the subcortical white n enhancing lesion adjacent		WBC 97 (95% lymphocytes), protein 70 mg/dL, and glucose 65 mg/dL	
5-10*	(21-61)/5F, 1M	(21-61)/5F, 1M NA Severe symptoms of 4 Pts: bilateral medial temporal lobes NA anti-NMDA receptor encephalitis, consciousness level of all patients decreased, and required intensive care. 1 case had ocular muscle weakness.		A	NA			
No.	Antibodies	Tumor	Symptom onset until start of treatment (week)	Neurologic outcome measuring mRS (compared with mRS at diagnosis)	Therapy		Treatment response	Follow-up, (week)
1	AMPAR, NMDAR	Ovarian teratoma	2	0 (5)	Tumor resection, steroids, IVIg		Full	50
2	AMPAR, NMDAR	Thymic carcinoid	3	1 (4)	Tumor resection, steroids, plasma exchange		Full	78
3	AMPAR, NMDAR	Hydatid mole	1.5	2 (4)	IVIg, steroide, second line		Full	30
4	AMPAR, VGKCR, NM	DAR Thymoma	NA	NA	Tumor resection, steroids, IVIg, cyclophosphamide, infusion of rituximab		Part	8
5-10*	AMPAR, NMDAR	4 Pts: ovarian teratoma; 1 breas cancer; 1 GABAb		5 Pts: mRS score 4(0–6); 1 died of neuroblastoma	6 Pts: first line; 4 Pts: second line; 5 Pts tumor removal		NA	NA

*The 5–10 cases did not have complete data.

F, female; M, male; WBC, white blood cell; Pts, patients; FLAIR, fluid-attenuated inversion recovery; mRS, modified Rankin Scale; IVIg, intravenous immunoglobulins.

memory loss, confusion, mood disturbances, epilepsy, psychosis, and sleep disorders (7, 13). Patients with anti-AMPA-receptor encephalitis may exhibit rapid deterioration of neurological function and present with additional antibodies (14, 34). Höftberger et al. revealed that the coexistence of onconeuronal antibodies predicted a poor outcome (13). AMPA receptorsdependent depolarization can remove the inhibition of NMDA receptors which are blocked by Mg^{2+} at resting potential (12), and NMDA receptors act as coincident detectors that sense postsynaptic depolarization at the same time or shortly after the release of glutamate or other excitatory amino acids. This process allows NMDA receptors to mediate cellular mechanisms of learning and memory (8, 12). We speculated that this may be the reason for the rapid deterioration of our patient's condition.

AMPA and NMDA receptors distributed in multiple areas of the brain, and the receptors in the corresponding parts showed corresponding symptoms. The presence of NMDA receptors in the presynapse is observed in several areas of the brain, such as the cortex, hippocampus, cerebellum, and spinal cord (9). AMPA receptors are broadly distributed in the cortex, hippocampus, cerebellum, basal ganglia (44) and peripheral nervous system (45). Previous studies displayed that the brain MRI in anti-AMPA and anti-NMDA-receptor encephalitis revealed a scattered FLAIR hyperintensity within mostly the subcortical white matter (27) and temporal lobe (13), which were consistent with our patient.

Early treatment and no admission to an intensive care unit were identified as predictors of good outcome (46, 47). The symptoms of our patient also improved markedly through early treatment. Literature review found that patients respond well to treatment in the third week after onset. Therapy usually combined two or more treatment options, including tumor resection, steroids, IVIg, plasma exchange, cyclophosphamide, infusion of rituximab, or other second-line options. The study case also showed that combination treatment could improve symptoms more than single treatment could. Therapeutic plasma exchange might be an effective rescue therapy to rapidly improve the symptoms of patients with severe steroid/IVIG

REFERENCES

- Graus F, Titulaer MJ, Balu R, Benseler S, Bien CG, Cellucci T, et al. A clinical approach to diagnosis of autoimmune encephalitis. *Lancet Neurol.* (2016) 15:391–404. doi: 10.1016/S1474-4422(15)00401-9
- Gardoni F, Stanic J, Scheggia D, Benussi A, Borroni B, Di Luca M. NMDA and AMPA receptor autoantibodies in brain disorders: from molecular mechanisms to clinical features. *Cells.* (2021) 10:77. doi: 10.3390/cells10010077
- Lancaster E, Martinez-Hernandez E, Dalmau J. Encephalitis and antibodies to synaptic and neuronal cell surface proteins. *Neurology*. (2011) 77:179–89. doi: 10.1212/WNL.0b013e318224afde
- Michael S, Waters P, Irani SR. Stop testing for autoantibodies to the VGKCcomplex: only request LGI1 and CASPR2. *Pract Neurol.* (2020) 20:377–84. doi: 10.1136/practneurol-2019-002494
- Kayser MS, Dalmau J. Anti-NMDA receptor encephalitis, autoimmunity, and psychosis. *Schizophr Res.* (2016) 176:36–40. doi: 10.1016/j.schres.2014. 10.007

refractory antibody-associated autoimmune encephalitis (48). It was speculated that early combination therapy would have a better outcome, high survival rate, and low recurrence rate (47). However, long-term follow-up is necessary to observe the improvement of neurological dysfunctions.

In general, patients with anti-NMDA-receptor concurrent with anti-AMPA-receptor encephalitis present with abundant symptoms and often have a history of tumors. Most of them had positive brain MRI results. With timely combination therapy, patients should have a good outcome. The results of the present study indicate the necessity to exclude autoimmune encephalitis for first-episode psychosis and to screen the tumors while anti-NMDA receptor is concurrent with anti-AMPA receptor. This case emphasized the importance of identifying autoimmune encephalitis in patients with schizophrenia and provided insights into the treatment of anti-NMDA-receptor concurrent with anti-AMPA-receptor encephalitis.

DATA AVAILABILITY STATEMENT

The original contributions presented in the study are included in the article/supplementary material, further inquiries can be directed to the corresponding authors.

ETHICS STATEMENT

The studies involving human participants were reviewed and approved by Ethics Committee of Sichuan Provincial People's Hospital. The patients/participants provided their written informed consent to participate in this study. Written informed consent was obtained from the individual(s) for the publication of any potentially identifiable images or data included in this article.

AUTHOR CONTRIBUTIONS

All authors listed have made a substantial, direct, and intellectual contribution to the work and approved it for publication.

- Palese F, Bonomi E, Nuzzo T, Benussi A, Mellone M, Zianni E, et al. Anti-GluA3 antibodies in frontotemporal dementia: effects on glutamatergic neurotransmission and synaptic failure. *Neurobiol Aging*. (2020) 86:143–55. doi: 10.1016/j.neurobiolaging.2019.10.015
- Graus 7. Muñoz-Lopetegi Α, F. Dalmau Santamaria I, Sleep disorders autoimmune encephalitis. J. in Lancet (2020) 19:1010-22. 10.1016/S1474-4422(20) Neurol doi 30341-0
- Paoletti P, Bellone C, Zhou Q. NMDA receptor subunit diversity: impact on receptor properties, synaptic plasticity and disease. Nat Rev Neurosci. (2013) 14:383–400. doi: 10.1038/ nrn3504
- Franchini L, Carrano N, Di Luca M, Gardoni F. Synaptic GluN2A-Containing NMDA receptors: from physiology to pathological synaptic plasticity. *Int J Mol Sci.* (2020) 21:1538. doi: 10.3390/ijms21 041538
- 10. Hansen KB, Yi F, Perszyk RE, Furukawa H, Wollmuth LP, Gibb AJ, et al. Structure, function, and allosteric modulation of NMDA

receptors. J Gen Physiol. (2018) 150:1081-105. doi: 10.1085/jgp.20 1812032

- Dalmau J, Armangué T, Planagumà J, Radosevic M, Mannara F, Leypoldt F, et al. An update on anti-NMDA receptor encephalitis for neurologists and psychiatrists: mechanisms and models. *Lancet Neurol.* (2019) 18:1045–57. doi: 10.1016/S1474-4422(19)30244-3
- Traynelis SF, Wollmuth LP, McBain CJ, Menniti FS, Vance KM, Ogden KK, et al. Glutamate receptor ion channels: structure, regulation, and function. *Pharmacol Rev.* (2010) 62:405–96. doi: 10.1124/pr.109.002451
- Höftberger R, van Sonderen A, Leypoldt F, Houghton D, Geschwind M, Gelfand J, et al. Encephalitis and AMPA receptor antibodies: Novel findings in a case series of 22 patients. *Neurology*. (2015) 84:2403–12. doi: 10.1212/WNL.00000000001682
- Yang S, Qin J, Li J, Gao Y, Zhao L, Wu J, et al. Rapidly progressive neurological deterioration in anti-AMPA receptor encephalitis with additional CRMP5 antibodies. *Neurol Sci.* (2016) 37:1853–5. doi: 10.1007/s10072-016-2680-0
- Al-Diwani A, Pollak TA, Langford AE, Lennox BR. Synaptic and neuronal autoantibody-associated psychiatric syndromes: controversies and hypotheses. *Front Psychiatry*. (2017) 8:13. doi: 10.3389/fpsyt.201 7.00013
- Pollak TA, Lennox BR, Müller S, Benros ME, Prüss H, Tebartz van Elst L, et al. Autoimmune psychosis: an international consensus on an approach to the diagnosis and management of psychosis of suspected autoimmune origin. *Lancet Psychiatry*. (2020) 7:93–108. doi: 10.1016/S2215-0366(19) 30290-1
- 17. Guasp M, Giné-Servén Ε, Maudes Ε, Rosa-Justicia Μ, Boix-Quintana E, Martínez-Hernández Ε. et al. Clinical. neuroimmunologic, and CSF investigations in first episode psychosis. Neurology. (2021) 97:e61-75. doi: 10.1212/WNL.000000000 0012191
- Kelleher E, McNamara P, Dunne J, Fitzmaurice B, Heron EA, Whitty P, et al. Prevalence of N-methyl-d-aspartate receptor antibody (NMDAR-Ab) encephalitis in patients with first episode psychosis and treatment resistant schizophrenia on clozapine, a population based study. *Schizophr Res.* (2020) 222:455–61. doi: 10.1016/j.schres.2019.11.023
- Pollak TA, Vincent A, Iyegbe C, Coutinho E, Jacobson L, Rujescu D, et al. Relationship between serum NMDA receptor antibodies and response to antipsychotic treatment in first-episode psychosis. *Biol Psychiatry*. (2021) 90:9–15. doi: 10.1016/j.biopsych.2020.11.014
- Mayorova MA, Butoma BG, Churilov LP, Gilburd B, Petrova NN, Shoenfeld Y. Autoimmune concept of schizophrenia: historical roots and current facets. *Psychiatr Danub*. (2021) 33:3–17. doi: 10.24869/psyd.2021.3
- Steiner J, Prüss H, Köhler S, Frodl T, Hasan A, Falkai P. Autoimmune encephalitis with psychosis: warning signs, step-by-step diagnostics and treatment. World J Biol Psychiatry. (2020) 21:241–54. doi: 10.1080/15622975.2018.1555376
- Murashko AA, Pavlov KA, Pavlova OV, Gurina OI, Shmukler A. Antibodies against N-Methyl D-aspartate receptor in psychotic disorders: a systematic review. *Neuropsychobiology*. (2021) 17:1–18. doi: 10.1159/00 0515930
- 23. Bien CG, Rohleder C, Mueller JK, Bien CI, Koethe D, Leweke FM. Neural autoantibodies in cerebrospinal fluid and serum in clinical high risk for psychosis, first-episode psychosis, and healthy volunteers. *Front Psychiatry.* (2021) 12:654602. doi: 10.3389/fpsyt.202 1.654602
- Broderick JP, Adeoye O, Elm J. Evolution of the modified rankin scale and its use in future stroke trials. *Stroke*. (2017) 48:2007–12. doi: 10.1161/STROKEAHA.117.017866
- Van Swieten JC, Koudstaal PJ, Visser MC, Schouten HJ, van Gijn J. Interobserver agreement for the assessment of handicap in stroke patients. *Stroke.* (1988) 19:604–7. doi: 10.1161/01.STR.19.5.604
- Martinez-Hernandez E, Guasp M, García-Serra A, Maudes E, Ariño H, Sepulveda M, et al. Clinical significance of anti-NMDAR concurrent with glial or neuronal surface antibodies. *Neurology*. (2020) 94:e2302–10. doi: 10.1212/WNL.00000000009239
- 27. Safadi AL, Wang T, Maria GD, Starr A, Delasobera BE, Mora CA, et al. Recurrent thymoma-associated paraneoplastic encephalitis resulting

from multiple antibodies: a case report. *Neurohospitalist*. (2020) 10:139–42. doi: 10.1177/1941874419880423

- Quaranta G, Maremmani AG, Perugi G. Anti-AMPA-receptor encephalitis presenting as a rapid-cycling bipolar disorder in a young woman with turner syndrome. *Case Rep Psychiatry*. (2015) 2015:273192. doi: 10.1155/2015/273192
- 29. Adell A. Brain NMDA receptors in schizophrenia and depression. Biomolecules. (2020) 10:947. doi: 10.3390/biom10060947
- Cleland N, Lieblich S, Schalling M, Rahm C. A 16-year-old girl with anti-NMDA-receptor encephalitis and family history of psychotic disorders. *Acta Neuropsychiatr.* (2015) 27:375–9. doi: 10.1017/neu.2015.32
- Nakajima H, Unoda K, Hara M. Severe relapse of anti-NMDA receptor encephalitis 5 years after initial symptom onset. *eNeurologicalSci.* (2019) 16:100199. doi: 10.1016/j.ensci.2019.100199
- Xu X, Lu Q, Huang Y, Fan S, Zhou L, Yuan J, et al. Anti-NMDAR encephalitis: a single-center, longitudinal study in China. *Neurol Neuroimmunol Neuroinflamm*. (2020) 7:e633. doi: 10.1212/NXI.00000000000633
- Kayser MS, Dalmau J. Anti-NMDA receptor encephalitis in psychiatry. Curr Psychiatry Rev. (2011) 7:189–93. doi: 10.2174/157340011797183184
- Wei YC, Liu CH, Lin JJ, Lin KJ, Huang KL, Lee TH, et al. Rapid progression and brain atrophy in anti-AMPA receptor encephalitis. *J Neuroimmunol.* (2013) 261:129–33. doi: 10.1016/j.jneuroim.2013.05.011
- 35. Prüss H, Höltje M, Maier N, Gomez A, Buchert R, Harms L, et al. IgA NMDA receptor antibodies are markers of synaptic immunity in slow cognitive impairment. *Neurology*. (2012) 78:1743–53. doi: 10.1212/WNL.0b013e318258300d
- Rosenthal-Simons A, Durrant AR, Heresco-Levy U. Autoimmuneinduced glutamatergic receptor dysfunctions: conceptual and psychiatric practice implications. *Eur Neuropsychopharmacol.* (2013) 23:1659–71. doi: 10.1016/j.euroneuro.2013.05.008
- Van Obberghen EK, Cohen M, Rocher F, Lebrun-Frenay C. Multiple immune disorders after natalizumab discontinuation: After the CIRIS, the SIRIS. *Rev Neurol.* (2017) 173:222–4. doi: 10.1016/j.neurol.2017.03.008
- Jones BE, Tovar KR, Goehring A, Jalali-Yazdi F, Okada NJ, Gouaux E, et al. Autoimmune receptor encephalitis in mice induced by active immunization with conformationally stabilized holoreceptors. *Sci Transl Med.* (2019) 11:eabh4284. doi: 10.1126/scitranslmed.aaw0044
- Venkatesan A, Benavides DR. Autoimmune encephalitis and its relation to infection. Curr Neurol Neurosci Rep. (2015) 15:3. doi: 10.1007/s11910-015-0529-1
- Vogrig A, Muñiz-Castrillo S, Desestret V, Joubert B, Honnorat J. Pathophysiology of paraneoplastic and autoimmune encephalitis: genes, infections, and checkpoint inhibitors. *Ther Adv Neurol Disord*. (2020) 13:1756286420932797. doi: 10.1177/1756286420932797
- Dalmau J, Tüzün E, Wu HY, Masjuan J, Rossi JE, Voloschin A, et al. Paraneoplastic anti-N-methyl-D-aspartate receptor encephalitis associated with ovarian teratoma. *Ann Neurol.* (2007) 61:25–36. doi: 10.1002/ana.21050
- Chater TE, Goda Y. The role of AMPA receptors in postsynaptic mechanisms of synaptic plasticity. *Front Cell Neurosci.* (2014) 8:401. doi: 10.3389/fncel.2014.00401
- Haselmann H, Mannara F, Werner C, Planagumà J, Miguez-Cabello F, Schmidl L, et al. Human autoantibodies against the AMPA receptor subunit GluA2 induce receptor reorganization and memory dysfunction. *Neuron*. (2018) 100:91–105.e9. doi: 10.1016/j.neuron.2018.07.048
- Laurido-Soto O, Brier MR, Simon LE, McCullough A, Bucelli RC, Day GS. Patient characteristics and outcome associations in AMPA receptor encephalitis. J Neurol. (2019) 266:450–60. doi: 10.1007/s00415-018-9153-8
- Ashok VR, Nagabushana D, Yashwanth G, Mahadevan A, Netravathi M. A rare case of wobbly, psychotic patient with frozen eyes - anti-AMPA receptor encephalitis. *Neurol India*. (2021) 69:149–52. doi: 10.4103/0028-3886. 310087
- Titulaer MJ, McCracken L, Gabilondo I, Armangué T, Glaser C, Iizuka T, et al. Treatment and prognostic factors for long-term outcome in patients with anti-NMDA receptor encephalitis: an observational cohort study. *Lancet Neurol.* (2013) 12:157–65. doi: 10.1016/S1474-4422(12)70310-1
- Broadley J, Seneviratne U, Beech P, Buzzard K, Butzkueven H. Prognosticating autoimmune encephalitis: a systematic review. *J Autoimmun.* (2019) 96:24–34. doi: 10.1016/j.jaut.2018.10.014

 Zhang Y, Huang HJ, Chen WB, Liu G, Liu F, Su YY. Clinical efficacy of plasma exchange in patients with autoimmune encephalitis. *Ann Clin Transl Neurol.* (2021) 8:763–73. doi: 10.1002/acn 3.51313

Conflict of Interest: The authors declare that the research was conducted in the absence of any commercial or financial relationships that could be construed as a potential conflict of interest.

Publisher's Note: All claims expressed in this article are solely those of the authors and do not necessarily represent those of their affiliated organizations, or those of the publisher, the editors and the reviewers. Any product that may be evaluated in this article, or claim that may be made by its manufacturer, is not guaranteed or endorsed by the publisher.

Copyright © 2022 Luo, Li, Jiang, Tan, Qin, Xiao, Wang, Wang, Yi, Li, Yuan, Liu and Xiao. This is an open-access article distributed under the terms of the Creative Commons Attribution License (CC BY). The use, distribution or reproduction in other forums is permitted, provided the original author(s) and the copyright owner(s) are credited and that the original publication in this journal is cited, in accordance with accepted academic practice. No use, distribution or reproduction is permitted which does not comply with these terms.