



# **New Insights in the Diagnosis of Rare Adenocarcinoma Variants of the Cervix—Case Report and Review of Literature**

Cristina Secosan <sup>1</sup><sup>(b)</sup>, Oana Balint <sup>1</sup>,\*, Aurora Ilian <sup>1</sup>, Lavinia Balan <sup>1</sup>, Ligia Balulescu <sup>1</sup>, Andrei Motoc <sup>2</sup><sup>(b)</sup>, Delia Zahoi <sup>2</sup>, Dorin Grigoras <sup>1</sup> and Laurentiu Pirtea <sup>1</sup><sup>(b)</sup>

- <sup>1</sup> Department of Obstetrics and Gynecology, Victor Babes University of Medicine and Pharmacy, 300041 Timisoara, Romania; cristina.secosan@gmail.com (C.S.); aurora1985@yahoo.com (A.I.); bln\_lavinia@yahoo.com (L.B.); ligia\_balulescu@yahoo.com (L.B.); grigorasdorin@ymail.com (D.G.); laurentiupirtea@gmail.com (L.P.)
- <sup>2</sup> Department of Anatomy and Embryology, Victor Babes University of Medicine and Pharmacy, 300041 Timisoara, Romania; amotoc@umft.ro (A.M.); dzahoi@umft.ro (D.Z.)
- \* Correspondence: oana.balint@gmail.com; Tel.: +40-740-282-844

Abstract: We report the case of a 29-year-old patient with low-grade squamous intraepithelial lesion (L-SIL), negative human papilloma virus (HPV), positive p16/Ki-67 dual-staining and colposcopy suggestive for severe dysplastic lesion. The patient underwent a loop electrosurgical excision procedure (LEEP), the pathology report revealing mesonephric hyperplasia and adenocarcinoma. The patient also opted for non-standard fertility-sparing treatment. The trachelectomy pathology report described a zone of hyperplasia at the limit of resection towards the uterine isthmus. Two supplementary interpretations of the slides and immunohistochemistry (IHC) were performed. The results supported the diagnosis of mesonephric adenocarcinoma, although with difficulty in differentiating it from mesonephric hyperplasia. Given the discordant pathology results that were inconclusive in establishing a precise diagnosis of the lesion and the state of the limits of resection, the patient was referred to a specialist abroad. Furthermore, the additional interpretation of the slides and IHC were performed, the results suggesting a clear cell carcinoma. The positive p16/Ki-67 dual-staining prior to LEEP, the non-specific IHC and the difficulties in establishing a diagnosis made the case interesting. Given the limitations of cytology and the fact that these variants are independent of HPV infection, dual staining p16/Ki-67 could potentially become useful in the diagnosis of rare adenocarcinoma variants of the cervix, however further documentation is required.

**Keywords:** immunohistochemistry; dual-staining; p16/Ki-67; cervix; adenocarcinoma; clear cell; mesonephric

# 1. Introduction

A small percentage of cervical cancer such as serous carcinoma (SC), clear cell carcinoma (CCC), mesonephric adenocarcinomas (MSN) and adenocarcinomas exhibiting gastric differentiation (GAS) have been described as non-human papilloma virus (HPV) related to cervical adenocarcinomas. This is due to the very low or no prevalence of HPV infection in these patients (0–30%). Although existing data is scarce regarding the prevalence of HPV in unusual types of cervical carcinoma, it has been stipulated that these types of cervical cancer are unrelated to or independent of HPV infection. Hence, HPV testing is not conclusive in these patients [1,2]. Cytology is also considered to have limited benefits in the diagnosis of rare forms of cervical cancer. Only a very small percentage of patients present an abnormal Pap smear [3–5]. On the other hand, p16 staining on the biopsy specimens has revealed diffuse staining not linked to HPV infection in some cases [6–8], and Ki-67 can be positive in certain cases regardless of HPV status [9]. Based on the premises that p16 and/or Ki-67 could be positive in the absence of HPV infection, dual-staining



Citation: Secosan, C.; Balint, O.; Ilian, A.; Balan, L.; Balulescu, L.; Motoc, A.; Zahoi, D.; Grigoras, D.; Pirtea, L. New Insights in the Diagnosis of Rare Adenocarcinoma Variants of the Cervix—Case Report and Review of Literature. *Healthcare* 2022, 10, 1410. https://doi.org/ 10.3390/healthcare10081410

Academic Editors: Andrzej Skret, Masafumi Koshiyama and Edward J Pavlik

Received: 1 May 2022 Accepted: 11 July 2022 Published: 28 July 2022

**Publisher's Note:** MDPI stays neutral with regard to jurisdictional claims in published maps and institutional affiliations.



**Copyright:** © 2022 by the authors. Licensee MDPI, Basel, Switzerland. This article is an open access article distributed under the terms and conditions of the Creative Commons Attribution (CC BY) license (https:// creativecommons.org/licenses/by/ 4.0/). could become a useful screening test in patients with rare non-HPV related variants of cervical cancer.

## 2. Case Report

We report the case of a 29-year-old patient whose history of the disease dates back five years prior to diagnosis when she presented a high grade squamous intraepithelial lesion (H-SIL) upon cytological examination. The patient had no history of in utero exposure to diethylstilbestrol (DES). A loop electrosurgical excision procedure (LEEP) was proposed at the time, but the patient refused the procedure and opted for electrocoagulation of the cervical lesion. Despite the recommendation for annual cervical surveillance, the patient received only one Pap smear in the following five years, the result being negative for intraepithelial or malignant lesions (NILM) cytology.

Five years after the H-SIL result, the patient arrived for consultation in our office for the first time. Given her background, a cervical cytology, HPV genotyping by standard DNA and a CINtec test (p16/Ki-67) were performed. The results were L-SIL cytology, negative HPV and positive p16/Ki-67. A colposcopy was performed afterwards and revealed changes suggestive of a severe dysplastic lesion.

The patient underwent LEEP and the pathology report revealed atypical mesonephric hyperplasia with a malignant transformation zone—mesonephric adeno-carcinoma with moderate cell pleomorphism, moderate mitotic activity, without invasion of the lymphovascular space, and resection limits tangential to the lesion (Figure 1a,b).

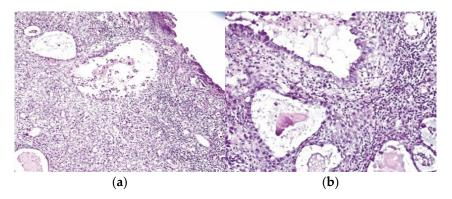

**Figure 1.** (**a**,**b**) (detail)—H&E stain—conization specimen—atypical mesonephric hyperplasia with a malignant transformation zone—mesonephric adenocarcinoma with moderate cell pleomorphism, moderate mitotic activity, without invasion of the lymphovascular space.

The abdomino-pelvic magnetic resonance imaging (MRI) carried out after the LEEP identified a 2.2/1.6/1.6 cm formation with suspicion of malignancy which did not exceed the contour of the cervical wall, and no radiologically detectable pelvic lymphadenopathy.

Non-standard fertility sparing treatment was proposed at the MDT (multidisciplinary team meeting), i.e., radical trachelectomy, taking into account the clinical and paraclinical data, namely: 30-year-old nulligesta, nulliparous patient, with desire for fertility preservation; the dimensions of the lesion on the MRI 2.2/1.6/1.6 cm without exceeding the contour of the cervical wall; the pathological report which showed a rare form, but with a weak tendency to aggressiveness (moderate mitotic activity; moderate cell pleomorphism; without invasion of the lymphovascular space). Informed consent was obtained from the patient after explaining the risks and benefits of non-standard fertility- sparing surgical treatment.

Radical vaginal trachelectomy was performed with laparoscopic pelvic lymphadenectomy. The surgery was performed by a surgeon with extensive experience in this type of procedure. The frozen section was performed for the sentinel lymph node and revealed no lymph node invasion.

The pathology report was the following: vaginal fragment:vaginal wall with nonspecific chronic inflammation, at the level of the subepithelial stroma we found micro focaries of mesonephric remains within the histological limits of benignity (Figure 2). The lower limit of vaginal resection shows no malignant tumor tissue; uterine isthmus endocervix—upper limit of resection with benign mesonephric hyperplasia with areas of atypical mesonephric hyperplasia, showing moderate atypia (Figure 3); cervix with previous conization-chronic ulcero-granulomatous cervicitis, condilomatous squamous epithelium; at the level of the subepithelial stroma, there is a tumoral proliferation consisting of delimited tubular structures of cubic cells, non-ciliated, with moderate, eosinophilic or clear cytoplasm, presenting in the lumen an eosinophilic hyaline secretion producing a histological appearance of atypical mesonephric hyperplasia; zone of stromal invasion and malignant transformation-endocervical mesonephric adenocarcinoma with moderate cell pleomorphism and mitotic activity, intraluminal detritus, added inflammation (Figure 4a–c); right ilioobturator lymphadenctomy specimen—eleven lymphonodules with sinus histiocytosis, lipomatosis, no tumor metastasis; left ilioouturator lymphadenctomy specimen-seven lymphonodules with sinus histiocytosis, lipomatosis, no tumor metastasis. The stage according to FIGO classification was pT1b1 N0 Mx.

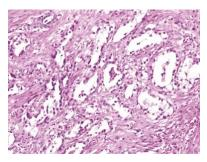

**Figure 2.** H&E stain—Vaginal wall with non-specific chronic inflammation, at the level of the subepithelial stroma we find micro focaries of mesonephric remains within the histological limits of benignity.

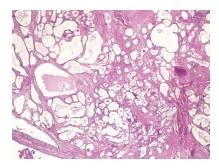

**Figure 3.** H&E stain—Trachelectomy specimen—Uterine isthmus—endocervix—upper limit of resection with benign mesonephric hyperplasia with areas of atypical mesonephric hyperplasia, showing moderate atypia.

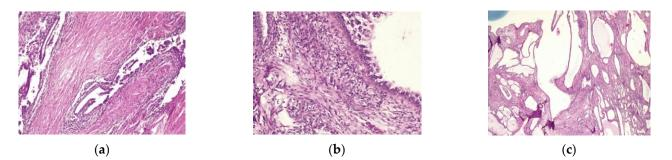

**Figure 4.** (**a**–**c**)—detail—H&E stain—Trachelectomy specimen—Cervix with previous conization chronic ulcero-granulomatous cervicitis, condilomatous squamous epithelium; at the level of the subepithelial stroma there is a tumoral proliferation consisting of delimited tubular structures of cubic cells, non-ciliated, with moderate, eosinophilic or clear cytoplasm, presenting in the lumen an eosinophilic hyaline secretion producing a histological appearance of atypical mesonephric hyperplasia; zone of stromal invasion and malignant transformation—endocervical mesonephric adenocarcinoma with moderate cell pleomorphism and mitotic activity, intraluminal detritus, added inflammation.

Faced with this description of a zone of hyperplasia at the limit of resection towards the uterine isthmus, two supplementary interpretations of the slides in two different independent laboratories were requested and an immunohistochemistry was performed, and the immunohistochemistry results are presented in Table 1.

First laboratory: haematoxylin and eosin stain (H&E) staining: Fragments of vaginal and cervical wall with circumferential glandular proliferation especially developed at the level of the cervix, with a predominant tubulocystic pattern. Tubular glandular structures of variable size, bungs, infiltrative, lined with monostratified cubic or cylindrical epithelium, focally flattened, with pale eosinophilic or clear cytoplasm, round or oval nuclei, non-uniform in some areas and with evident pleomorphism in others other areas, irregular nuclear contour, some atypical nuclei, vesicular, with very rare mitoses (2–3/50 large objective microscopic fields). No appearance of perineural or vascular invasion. The lesion was located focally at the level of the vaginal wall. Conclusion: atypical endocervical glandular proliferation, difficult to label as mesonephric adenocarcinoma, associated with large areas of atypical mesonephric hyperplasia, diffuse form; the same type of lesion is present at the level of the vaginal wall and in the deep limit of resection (parameter), R1 LV0. NB: the differential diagnosis between mesonephric hyperplasia and mesonephric adenocarcinoma is difficult to achieve; to correlate with clinical data and re-evaluate in a reference center for gynecological pathology.

Second laboratory: Microscopic description: tissue fragments with appearance of vaginal and cervical wall showing malignant tumor proliferation consisting of agglomerated glandular structures, infiltrative, margined by cubic and rarely cylindrical cells, with moderate pleomorphism, rare mitoses (two to three atypical mitoses/10 HPF), with irregular tachychromia nuclei and some vesicles. The glandular lumen presents homogeneous, eosinophilic amorphous material. The limit of surgical resection is infiltrated by the tumor. Conclusion: the histopathological appearance may be compatible with mesonephric adenocarcinoma; the immunohistochemical aspect orients towards a mesonephric adenocarcinoma.

The abdomino-pelvic MRI performed after surgery (trachelectomy) revealed the modification of the anatomy of the cervix in the postoperative context; area (10–12 mm) at the junction with the uterine body with appearance similar to the lesion described previously (MRI prior to trachelectomy)—tumor remains? No pelvic lymphadenopathy. Moderate fluid accumulations noted in the pouch of Douglas. **Table 1.** Immunohistochemistry (IHC) and molecular features of the specimen compared to results presented in literature for Mesonephric hyperplasia (MH), Mesonephric adenocarcinoma and Clearcell carcinoma of the cervix [10–16]; Abbreviations: pos = positive; neg = negative; ER = estrogen receptor; PR = progesterone receptor; CEA = carcinoembryonic antigen; TTF1 = thyroid transcription factor 1; First laboratory—Bioclinica, Timisoara, Romania; Second laboratory—Regina Maria, Cluj, Romania; Third laboratory—Belfast, Northern Ireland, UK.

	ER	PR	CD10	CK7	CK20	mCEA	Inhibin
First laboratory	neg	neg	neg	-	-	neg	focal pos
Second laboratory	neg	-	focal pos	pos	neg	-	-
Third laboratory	neg	neg	neg	-	-	-	-
Mesonephric adenocarcinoma	neg	neg	pos	pos	-	neg	variably pos
Mesonephric hyperplasia Clear-cell carcinoma	neg neg	neg neg	pos	- pos	-	- neg	-
	TTF1	p53	GATA3	Ki-67	p16	PAX8	PAX2
First laboratory	neg	focal pos	intense diffuse pos	12%	-	-	-
Second laboratory	-	-	-	-	-	-	-
Third laboratory	neg	-	neg	-	-	focal positive	-
Mesonephric adenocarcinoma	variably pos	neg	pos	15–20%	-	pos	pos
Mesonephric hyperplasia	-	-	pos	less than 1%	neg	pos	-
Clear-cell carcinoma	-	pos	neg	_	neg/pos	-	-
	Calretinin	Napsin A	HNF 1B	ARID1A	Racemase	KRAS/ NRAS mutation	AE1/AE3
First laboratory	-	-	-	-	-	-	-
Second laboratory	-	-	-	-	-	-	focal positive
Third laboratory	-	diffuse pos	diffusepos	retention of nuclear staining	focal positive	not found	-
Mesonephric adenocarcinoma	variably pos	-	-	-	-	Canonical activating KRAS and NRAS mutations not found	-
Mesonephric hyperplasia	10%	-	-	-	-	not found	-
Clear-cell carcinoma	-	pos	pos	-	-	-	-

Given the discordant pathology reports that were too inconclusive to establish a precise diagnosis of the lesion (hyperplasia or adenocarcinoma) and the state of the limits of resection, the patient and the blocks were referred to a specialist abroad. Supplementary IHC and interpretation of slides was performed in a third and fourth laboratory, with the following results: Belfast Royal Group of Hospitals: Histology of the sections taken from this cervical conization shows unremarkable surface squamous epithelium. Within the underlying tissue, an adenocarcinoma is present predominantly composed of dilated glandular structures lined by attenuated epithelium. Small tubular structures are also present lined by cells with clear cytoplasm and focally with a hobnail appearance. The immunohistochemistry is presented in Table 1. Canonical activating KRAS mutations, NRAS mutations, gain of 1q, no microsatellite instability. TP53 mutations are variably present. Although mesonephric carcinoma comes into the differential diagnosis, given the morphology and the immunophenotype, this represents a clear cell carcinoma. Institut Bergonie, Bordeaux, France: on the examined material we identified an epithelial tumoral proliferation of carcinomatous type, with deep development unrelated to the malpighien epithelial lining. In the connective tissue of the cervix, we identified an adenocarcinoma consisting mainly of dilated glandular structures, bordered by a clarified epithelial lining. There are also small tubular structures bordering an epithelial lining made up of cells with

clear cytoplasm and a focally clapboard appearance. No KRAS mutations were present. Although the differential diagnosis arises between a mesonephric tumor, in particular a mesonephric carcinoma, we consider the most likely diagnosis is clear cell carcinoma of the cervix. Of course, an endometrial origin cannot be excluded.

The final diagnosis was therefore clear cell carcinoma and, given the limited reports of successful fertility sparing treatments in the literature, the final multidisciplinary team (MDT) decision was in favor of laparoscopic hysterectomy with vaginal cuff, left adnexectomy and transposition of the right ovary. The investigations, pathophysiological and etiological information including treatment history of the case are presented in Table 2. So far, the patient has 3 years of disease free survival and is under regular monitoring.

**Table 2.** Schematic presentation of investigations, pathophysiological and etiological information including treatment history of the case. Abbreviations: H-SIL = high grade squamous epithelial lesion; LEEP = loop electrosurgical excision procedure; NILM = negative for intraepithelial or malignant lesions; L-SIL = Low-grade squamous intraepithelial lesion; HPV = human papilloma virus; CINtest = dual staining p16/Ki-67 MRI = magnetic resonance imaging; MDT = multidisciplinary team; HPV = human papilloma virus; CINtest = dual staining p16/Ki-67.

Five years prior to first consultation in our office	Cervical cytology: H-SIL LEEP proposed, patient refused; opted for electrocoagulation;				
	another cervical cytology in the following 5 years: NILM				
	Cervical cytology: L-SIL				
	HPV genotyping: negative				
First consultation in our office	CINtec test: positive				
	Colposcopy: severe dysplastic lesion				
	LEEP proposed				
	atypical mesonephric hyperplasia with a malignant				
	transformation zone-mesonephric adeno-carcinoma with				
LEEP	moderate cell pleomorphism, moderate mitotic activity,				
	without invasion of the lymphovascular space, resection				
	limits tangential to the lesion				
Abdomino-pelvic MRI after	2.2/1.6/1.6 cm formation with suspicion of malignancy which				
LEEP	does not exceed the contour of the cervical wall, and no				
LEEI	radiologically detectable pelvic lymphadenopathy.				
	Uterine isthmus—endocervix—upper limit of resection with				
Radical vaginal trachelectomy	benign mesonephric hyperplasia with areas of atypical				
with laparoscopic pelvic	mesonephric hyperplasia, showing moderate atypia;				
lymphadenectomy	Cervix with previous conization –appearance of atypical				
	mesonephric hyperplasia; zone of stromal invasion and				
	malignant transformation—endocervical mesonephric				
	adenocarcinoma with moderate cell pleomorphism and				
	mitotic activity, intraluminal detritus, added inflammation				
	Right ilioobturator lymphadenctomy specimen—eleven				
	lymphonodules with sinus histiocytosis, lipomatosis, no				
	tumor metastasis; left ilioouturator lymphadenctomy				
	specimen—seven lymphonodules with sinus histiocytosis,				
	lipomatosis, no tumor metastasis.				
	The stage according to FIGO classification was pT1b1 N0 Mx.				
	Modification of the anatomy of the cervix in the postoperative				
	context; area (10–12 mm) at the junction with the uterine body				
Abdomino-pelvic MRI	with appearance similar to the lesion described previously				
performed after trachelectomy	(MRI prior to trachelectomy)—tumor remains? No pelvic				
1 5	lymphadenopathy. Moderate fluid accumulations noted in the				
	pouch of Douglas.				
	laparoscopic hysterectomy with vaginal cuff, left				
Final MDT decision	adnexectomy and transposition of right ovary				
	······································				

## 3.1. Definitions

Cervical adenocarcinomas represent a heterogeneous group of tumors. According to the 2020 WHO Classification, adenocarcinomas of the gastric type, mesonephric type and clear cell type have been classified as HPV-independent cervical adenocarcinomas [10,11].

#### 3.2. Presentation

Usually, patients present non-specific symptoms, such as irregular vaginal or postcoital bleeding.

#### 3.3. Incidence

Several reports have shown an increase in the overall rate of cervical adenocarcinomas, especially in young patients [17–24]. Nevertheless, the incidence of mesonephric adenocarcinoma remains uncertain since it is often misdiagnosed and confused with more common adenocarcinomas or mistaken for benign florid mesonephric hyperplasia [25–27]. Clear cell carcinoma of the cervix represents a very rare variant of adenocarcinoma accounting for only four percent of all cervical carcinomas [3].

## 3.4. Age

Clear cell carcinoma and mesonephric adenocarcinoma are usually diagnosed in older patients, with a mean age of 52 years for mesonephric adenocarcinoma [14], and 71 years for clear cell carcinoma. However, a bimodal age distribution has been described for CCC, with the first peak occurring in women aged between 17 and 37 years (mean age is 26 years), and the second peak occurs in women aged between 44 and 88 years (mean age is 71 years) [28].

#### 3.5. Cervical Cytology

Unlike the more common squamous epithelial carcinoma, cytology is considered to have limited benefit in the diagnosis of rare forms of cervical cancer; only a very small percentage of patients present an abnormal Pap smear. A minority of patients will present ASC-H or atypical glandular cytologic features, especially if liquid based cytology has been implemented [3–5].

## 3.6. HPV Genotyping

Although there are conflicting data from small series and isolated case reports, larger studies and the WHO 2020 Classification concluded that unusual variants of cervical adenocarcinomas are independent of HPV infection, with only rare exceptions, and p16 overexpression in some cases does not correlate with HPV status [9,10,15,29–34].

#### 3.7. Pathogenesis

Mesonephric carcinomas are assumed to arise from mesonephric duct remnants of the female genital tract in the lateral part of the cervix [35]. Most tumors exhibit a widely infiltrative and confluent pattern of growth and usually tend to infiltrate the lower uterine segment [36,37]. Because of the widespread distribution within the cervix at the time of diagnosis, the initial site of origin in the lateral part of the cervix is often no longer apparent [27]. Similarly, primary clear cell carcinoma of the cervix shows predominantly endophytic growth and tends toward deep infiltration in the cervix and extending to uterine corpus [36,38,39].

The etiology and pathogenesis of CCC remain unclear. Intrauterine exposure to DES has been suggested as a risk factor, but it is rarely encountered [3,38,40]. Current research suggests that many factors, including cervical endometriosis, could contribute to the occurrence of CCC [3,41].

### 3.8. Pathology

The diagnosis of mesonephric adenocarcinoma is often challenging and its incidence is underestimated because of frequent misclassification. Typically, it exhibits a mixture of morphologic patterns. Therefore, they are often confused with other, more common adenocarcinomas, such as serous, clear cell or endometroid adenocarcinomas [14,36,37,42]. The typical background lesion of a mesonephric carcinoma is florid mesonephric hyperplasia, characterized by a densely eosinophilic luminal secretion [14,43]. In contrast to mesonephric hyperplasia, a mesonephric carcinoma does not have a lobular architecture and the nuclei appear cytologically malignant.

The diagnosis of clear cell carcinoma of the uterine cervix is mainly established based on histopathological examination that depicts cuboidal or hobnail cells with clear cytoplasm and markedly atypical nuclei, arranged in tubulocystic, papillary, or solid architectural patterns [3,10,38,44].

## 3.9. Immunohistochemical Study

Given its potential mimicry of other neoplasms, an immunohistochemistry can be helpful in the differential diagnosis of mesonephric adenocarcinoma (Table 1). Positive immunostaining for CD10, CK7 and calretinin along with a negative immunostaining for CEA is suggestive for a mesonephric origin. Mesonephric adenocarcinoma is also usually positive for epithelial membrane antigen (EMA) and vimentin, whereas ER/PR are usually absent [16,45,46]. PAX8 staining is usually positive in mesonephric carcinomas [27,47]. CA125 is also usually positive in mesonephric carcinoma but negative in benign mesonephric structures [27]. The immunohistochemical study is usually noncontributory to the diagnosis of clear cell carcinoma of the uterine cervix [15,48]. Park et al. [15] conducted a study on of a total of 26 cases of unusual subtypes including clear cell carcinoma (CCC, n = 9), gastric-type adenocarcinoma (GAS, n = 11), minimal deviation adenocarcinoma (MDA, n = 3), mesonephric adenocarcinoma (MSN, n = 1), serous adenocarcinoma (SER, n = 3)n = 1), and malignant mixed Mullerian tumor (n = 1). They concluded that negative staining for PR and ER may serve as a general marker of endocervical neoplasia. GAS/MDA may be differentiated from all other adenocarcinomas with either positive HIK1083 stain or negative/focal p16 stain. CCC may be distinguished from all other adenocarcinomas, except MSN, with a negative CEA stain. MSN may be identified with negative CEA, ER, and PR stains [15]. Unusual variants of endocervical adenocarcinoma (UEA) are not related to HPV infection, with only rare exceptions, and p16 overexpression in non-UEA does not correlate with HPV status. p16 staining (block-type in HPV-associated and negative or mosaic-type in HPV-independent neoplasms) is much more reliable at predicting HPV status. As such, an argument can be made for undertaking p16 staining in all cervical SCC and, if staining is not block type, an HPV-independent neoplasm should be considered and HPV testing undertaken using highly sensitive molecular techniques [15,35]. The Ki-67 proliferation index is less than 1% in mesonephric hyperplasia compared to 15–20% in mesonephric carcinoma. MSN are almost always p16 negative or focally positive (nonblock-type immunoreactivity) [16,35,49].

In our case, IHC exhibited by the tumor presented certain aspects in favor of CCC (Napsin A, HNF 1B, p53) and others in favor of mesonephric adenocarcinoma (GATA3, PAX8, inhibin), rendering the differential diagnosis difficult (Table 1). Also, the first laboratory identified GATA3 expression as diffusely positive, whereas the third laboratory identified it as negative. The different GATA3 result in the third laboratory could be considered the biggest error, but it is a case that can occur in actual clinical practice. We believe this finding is important because it suggests caution in the initial diagnosis through immunostaining.

A meta-analysis of studies of dual immunocytochemical staining of Pap smears with p16/Ki-67 demonstrated a high level of sensitivity and moderate specificity for the detection of squamous cell intraepithelial lesions of the cervix and cervical cancer. Therefore, p16/Ki-67 dual-staining could represent a reliable complementary method for detecting high-grade

squamous intraepithelial lesions (HSIL). However, up to date, no meta-analysis studies have evaluated the accuracy of p16/Ki-67 dual-staining for the interpretation of cases with adenocarcinoma variants of the cervix. Based on the premises that p16 and/or Ki-67 could be positive in the absence of HPV infection, dual-staining could become a useful screening test in patients with rare, non-HPV related, variants of cervical cancer [50,51]. In our case, the patient exhibited a positive dual-staining test prior to conization. Despite the report of only one case, the particularity of positive dual-staining in our patient and the theoretical probability of positive dual-staining in the absence of HPV infection render the evaluation of p16/Ki-67 in rare variants interesting and worth documenting. Also, the possibility of performing the test from the cytology sample after conization in rare adenocarcinomas should be taken into consideration.

## 3.10. Prognosis

HPV-independent cervical adenocarcinomas are typically diagnosed at advanced stages, with a higher prevalence of lymph nodes metastases and have a worse prognosis [35]. Because this disease is so rare, many of its aspects remain unclear. One multicenter study that included 34 cases of CCC from the post-DES era reported that clear cell histology in and of itself does not appear to portend a worse prognosis [52]. Given the bimodal age distribution of CCC patients, the effectiveness of fertility-preserving treatment is a key issue that requires clarification [28]. To date, only a few case reports have implied that fertility-preserving treatment is feasible in patients with early-stage CCC [53,54]. Serum CA125 has been suggested as helpful in monitoring prognosis [44].

#### 3.11. Minimally Invasive or Open Surgery Approach

The Laparoscopic Approach to Cervical Cancer (LACC) study reported that laparoscopic or robot-assisted radical hysterectomy was associated with lower rates of disease-free survival and overall survival than open abdominal radical hysterectomy among women with early-stage cervical cancer [55].

However, the prospective study lacks some relevant data, such as tumor size in 1/3 of the cases and information regarding paraventricular and vaginal involvement in 7–10% of the cases, and only 39.5% of the cases reached the 4.5-year follow-up end point.

In addition, the 2019 NCCN guidelines, version 2, suggest that laparotomy, laparoscopy, or robotic laparoscopy is an acceptable radical hysterectomy approach, and laparoscopic radical hysterectomy has been demonstrated to be associated with more favorable morbidity profiles, lower costs of care, and comparable survival relative to abdominal radical hysterectomy through decades of research [56–59].

In response to the LACC study, the SUCCOR study evaluated disease-free survival in patients with stage IB1 (FIGO 2009) with cervical cancer undergoing open vs. minimally invasive radical hysterectomy, and investigated the association between protective surgical maneuvers and the risk of relapse. Despite the baseline increased risk of relapse and death compared to open surgery, protective maneuvers to avoid tumor spread at the time of colpotomy (such as vaginal closure/vaginal cuff and avoiding the uterine manipulator) have proven efficient. Minimally invasive surgery associated with risk-reducing maneuvers presented similar rates of relapse to the open surgery approach [60].

Furthermore, conization before radical surgery has been proven effective in reducing the risk of relapse and death [61].

Regarding our case, risk reducing by performing a vaginal cuff and avoiding the use of a uterine manipulator during laparoscopic hysterectomy were performed.

#### 4. Conclusions

To conclude, it is important to recognize these unique variants of cervical adenocarcinoma at an early stage, as they can associate a poor clinical outcome given the usually advanced stage at the time of diagnosis. Cytological diagnosis is difficult in differentiating hyperplasia or inflammation from malignant cells in the majority of cases and discordant immunohistochemistry results between laboratories can be frequently encountered in clinical practice [62–64]. These findings suggest caution in the initial diagnosis through immunostaining.

The positive p16/Ki-67 dual-staining prior to LEEP, the non-specific IHC and the difficulties in establishing a diagnosis make our case an interesting one. Mesonephric adenocarcinoma and clear cell carcinoma of the cervix are so rare that many aspects remain unclear and diagnosis is often difficult. Accurate histological recognition could thus aid in the initiation of prompt therapy, thus delaying or avoiding recurrences.

Dual staining p16/Ki-67 prior to biopsy has been documented in the diagnosis of squamous and glandular lesions of the cervix, but it has not been studied so far in the diagnosis of rare adenocarcinoma variants of the cervix [63]. In this context, it could potentially be useful given the limitations of cytology and the fact that these variants are independent of HPV infection.

**Author Contributions:** Conceptualization, C.S., O.B. and L.P.; validation, C.S., L.P. and D.Z.; formal analysis, A.M.; investigation and resources C.S., L.B. (Lavinia Balan) and L.B. (Ligia Balulescu); writing—original draft preparation, C.S. and O.B.; writing—review and editing, A.M., D.Z., L.P.; visualization, L.B. (Lavinia Balan) and A.I.; supervision, L.P. and D.G.; funding acquisition, C.S. All authors have read and agreed to the published version of the manuscript.

**Funding:** This research was funded by a doctoral research school grant (IMUNOCERV) from the Victor Babes University of Medicine and Pharmacy Timisoara, number 13/September 2017, grant IMUNO-CERV.

**Institutional Review Board Statement:** The study was conducted according to the guidelines of the Declaration of Helsinki, and approved by the Institutional Review Board (or Ethics Committee) of Victor Babes University of Medicine and Pharmacy Timisoara (IMUNOCERV, date of approval—September 2017).

**Informed Consent Statement:** Written informed consent has been obtained from the patient to publish this paper.

Data Availability Statement: Data are available from the first author, upon reasonable request.

Acknowledgments: I would like to express my very great appreciation to Dinulescu Teodora and Moldovan Mihaela from the Department of Pathology of Timisoara County Hospital for their valuable and constructive suggestions during the planning and development of this research work and for the H&E images provided for this case; Taban Sorina from the Department of Morphopathology of the University of Medicine and Pharmacy "Victor Babes" Timisoara; Bioclinica Laboratoty, Timisoara; Regina Maria Laboratory, Cluj; Glenn McCluggage from the Department of Cellular Pathology of Belfast Health and Social Care Trust; Sabrina Croce from the Department of Pathology of Institut Bergonié, Bordeaux; Denis Querleu from the Department of Gynecological Surgery of Institut Bergonié, Bordeaux—for the help provided in the diagnosis and treatment of such a challenging case.

**Conflicts of Interest:** The authors declare that they have no conflict of interest. The funders had no role in the design of the study; in the collection, analyses, or interpretation of data; in the writing of the manuscript, or in the decision to publish the results.

### References

- Holl, K.; Nowakowski, A.M.; Powell, N.; McCluggage, W.G.; Pirog, E.C.; Collas De Souza, S.; Tjalma, W.A.; Rosenlund, M.; Fiander, A.; Castro Sánchez, M.; et al. Human papillomavirus prevalence and type-distribution in cervical glandular neoplasias: Results from a European multinational epidemiological study. *Int. J. Cancer* 2015, 137, 2858–2868.
- 2. Tjalma, W. HPV negative cervical cancers and primary HPV screening. Facts Views Vis. ObGyn. 2018, 10, 107–113.
- Limaiem, F.; Mahdy, H. Cervical Clear Cell Carcinoma; StatPearls Publishing: Treasure Island, FL, USA, 2022. Available online: https://www.ncbi.nlm.nih.gov/books/NBK546591/ (accessed on 12 March 2022).
- Tantitamit, T.; Hamontri, S.; Rangsiratanakul, L. Clear cell adenocarcinoma of the cervix in second generation young women who are without maternal exposure to diethylstilbestrol: A case report. *Gynecol. Oncol. Rep.* 2017, 20, 34–36.
- Sawaya, G.F.; Kuppermann, M. Identifying a "range of reasonable options" for cervical cancer screening. Obstet. Gynecol. 2015, 125, 308–310.

- 6. Houghton, O.; Jamison, J.; Wilson, R.; Carson, J.; McCluggage, W.G. p16 Immunoreactivity in unusual types of cervical adenocarcinoma does not reflect human papillomavirus infection. *Histopathology* **2010**, *57*, 342–350.
- Glasbey, J.C.; Nepogodiev, D.; Omar, O.; Simoes, J.F.F.; Ademuyiwa, A.; Fiore, M. COVIDSurg Collaborative. Delaying surgery for patients with a previous SARS-CoV-2 infection. Br. J. Surg. 2020, 107, e601–e602.
- 8. Goyal, A.; Yang, B. Differential patterns of PAX8, p16, and ER immunostains in mesonephric lesions and adenocarcinomas of the cervix. *Int. J. Gynecol. Pathol. Off. J. Int. Soc. Gynecol. Pathol.* **2014**, *33*, 613–619.
- Stolnicu, S.; Park, K.J.; Kiyokawa, T.; Oliva, E.; McCluggage, W.G.; Soslow, R.A. Tumor Typing of Endocervical Adenocarcinoma: Contemporary Review and Recommendations from the International Society of Gynecological Pathologists. *Int. J. Gynecol. Pathol. Off. J. Int. Soc. Gynecol. Pathol.* 2021, 40 (Suppl. S1), 75–91.
- 10. Moch, H. IAFROC-I. In *Female Genital Tumours: WHO Classification of Tumours*, 5th ed.; WHO: Geneva, Switzerland, 2020; Volume 4, pp. 407–414.
- PathologyOutlines.com. Available online: https://www.pathologyoutlines.com/topic/cervixWHO.html.website (accessed on 24 February 2022).
- 12. Montalvo, N.; Redrobán, L.; Galarza, D. Mesonephric adenocarcinoma of the cervix: A case report with a three-year follow-up, lung metastases, and next-generation sequencing analysis. *Diagn Pathol.* **2019**, *14*, 71.
- Stolnicu, S.; Barsan, I.; Hoang, L.; Patel, P.; Chiriboga, L.; Terinte, C.; Pesci, A.; Aviel-Ronen, S.; Kiyokawa, T.; Alvarado-Cabrero, I.; et al. Diagnostic Algorithmic Proposal Based on Comprehensive Immunohistochemical Evaluation of 297 Invasive Endocervical Adenocarcinomas. *Am. J. Surg. Pathol.* 2018, 42, 989–1000.
- 14. Dierickx, A.; Göker, M.; Braems, G.; Tummers, P.; Van den Broecke, R. Mesonephric adenocarcinoma of the cervix: Case report and literature review. *Gynecol. Oncol. Rep.* **2016**, *17*, 7–11.
- Park, K.J.; Kiyokawa, T.; Soslow, R.A.; Lamb, C.A.; Oliva, E.; Zivanovic, O.; Juretzka, M.M.; Pirog, E.C. Unusual endocervical adenocarcinomas: An immunohistochemical analysis with molecular detection of human papillomavirus. *Am. J. Surg. Pathol.* 2011, 35, 633–646.
- Silver, S.A.; Devouassoux-Shisheboran, M.; Mezzetti, T.P.; Tavassoli, F.A. Mesonephric adenocarcinomas of the uterine cervix: A study of 11 cases with immunohistochemical findings. *Am. J. Surg. Pathol.* 2001, 25, 379–387.
- 17. Bergström, R.; Sparén, P.; Adami, H.O. Trends in cancer of the cervix uteri in Sweden following cytological screening. *Br. J. Cancer* **1999**, *81*, 159–166.
- Smith, H.O.; Tiffany, M.F.; Qualls, C.R.; Key, C.R. The rising incidence of adenocarcinoma relative to squamous cell carcinoma of the uterine cervix in the United States—A 24-year population-based study. *Gynecol. Oncol.* 2000, 78, 97–105.
- 19. Zappa, M.; Visioli, C.B.; Ciatto, S.; Iossa, A.; Paci, E.; Sasieni, P. Lower protection of cytological screening for adenocarcinomas and shorter protection for younger women: The results of a case-control study in Florence. *Br. J. Cancer* **2004**, *90*, 1784–1786.
- 20. Miller, B.E.; Flax, S.D.; Arheart, K.; Photopulos, G. The presentation of adenocarcinoma of the uterine cervix. *Cancer* **1993**, 72, 1281–1285.
- Vizcaino, A.P.; Moreno, V.; Bosch, F.X.; Muñoz, N.; Barros-Dios, X.M.; Parkin, D.M. International trends in the incidence of cervical cancer: I. Adenocarcinoma and adenosquamous cell carcinomas. *Int. J. Cancer* 1998, 75, 536–545.
- 22. Arraiz, G.A.; Wigle, D.T.; Mao, Y. Is cervical cancer increasing among young women in Canada? *Can. J. Public Health* **1990**, *81*, 396–397.
- 23. Chilvers, C.; Mant, D.; Pike, M.C. Cervical adenocarcinoma and oral contraceptives. Br. Med. J. (Clin. Res. Ed.) 1987, 295, 1446–1447.
- 24. Eide, T.J. Cancer of the uterine cervix in Norway by histologic type, 1970–1984. J. Natl. Cancer Inst. 1987, 79, 199–205.
- 25. Hart, W.R. Symposium part II: Special types of adenocarcinoma of the uterine cervix. *Int. J. Gynecol. Pathol. Off. J. Int. Soc. Gynecol. Pathol.* 2002, 21, 327–346.
- Ferry, J.A.; Scully, R.E. Mesonephric remnants, hyperplasia, and neoplasia in the uterine cervix. A study of 49 cases. *Am. J. Surg. Pathol.* 1990, 14, 1100–1111.
- Kenny, S.L.; McBride, H.A.; Jamison, J.; McCluggage, W.G. Mesonephric adenocarcinomas of the uterine cervix and corpus: HPV-negative neoplasms that are commonly PAX8, CA125, and HMGA2 positive and that may be immunoreactive with TTF1 and hepatocyte nuclear factor 1-β. *Am. J. Surg. Pathol.* 2012, *36*, 799–807.
- Hanselaar, A.; van Loosbroek, M.; Schuurbiers, O.; Helmerhorst, T.; Bulten, J.; Bernhelm, J. Clear cell adenocarcinoma of the vagina and cervix. An update of the central Netherlands registry showing twin age incidence peaks. *Cancer* 1997, 79, 2229–2236.
- 29. Pirog, E.C.; Kleter, B.; Olgac, S.; Bobkiewicz, P.; Lindeman, J.; Quint, W.G.; Richart, R.M.; Isacson, C. Prevalence of human papillomavirus DNA in different histological subtypes of cervical adenocarcinoma. *Am. J. Pathol.* **2000**, *157*, 1055–1062.
- Stolnicu, S.; Talia, K.L.; McCluggage, W.G. The Evolving Spectrum of Precursor Lesions of Cervical Adenocarcinomas. *Adv. Anat. Pathol.* 2020, 27, 278–293.
- Nishio, S.; Mikami, Y.; Tokunaga, H.; Yaegashi, N.; Satoh, T.; Saito, M.; Okamoto, A.; Kasamatsu, T.; Miyamoto, T.; Shiozawa, T.; et al. Analysis of gastric-type mucinous carcinoma of the uterine cervix—An aggressive tumor with a poor prognosis: A multi-institutional study. *Gynecol. Oncol.* 2019, 153, 13–19.
- 32. McCluggage, W.G. Recent Developments in Non-HPV-related Adenocarcinomas of the Lower Female Genital Tract and Their Precursors. *Adv. Anat. Pathol.* 2016, 23, 58–69.
- 33. Talia, K.L.; McCluggage, W.G. The developing spectrum of gastric-type cervical glandular lesions. Pathology 2018, 50, 122–133.

- 34. Mikami, Y.; McCluggage, W.G. Endocervical glandular lesions exhibiting gastric differentiation: An emerging spectrum of benign, premalignant, and malignant lesions. *Adv. Anat. Pathol.* **2013**, *20*, 227–237.
- 35. McCluggage, W.G. Progress in the pathological arena of gynecological cancers. *Int. J. Gynaecol. Obstet. Off. Organ. Int. Fed. Gynaecol. Obstet.* **2021**, 155, 107–114.
- Nomoto, K.; Hayashi, S.; Tsuneyama, K.; Hori, T.; Ishizawa, S. Cytopathology of cervical mesonephric adenocarcinoma: A report of two cases. *Cytopathology* 2013, 24, 129–131.
- 37. Anagnostopoulos, A.; Ruthven, S.; Kingston, R. Mesonephric adenocarcinoma of the uterine cervix and literature review. *BMJ Case Rep.* **2012**, 2012, bcr0120125632.
- 38. Stolnicu, S.; Hoang, L.; Soslow, R.A. Recent advances in invasive adenocarcinoma of the cervix. Virchows Arch. 2019, 475, 537–549.
- Wang, D.; Zhao, C.; Fu, L.; Liu, Y.; Zhang, W.; Xu, T. Primary Clear Cell Adenocarcinoma of the Cervix: A Clinical Analysis of 18 Cases without Exposure to Diethylstilbestrol. *Obstet. Gynecol. Int.* 2019, 2019, 9465375.
- Zhu, Y.; Ren, C.; Yang, L.; Zhang, X.; Liu, L.; Wang, Z. Performance of p16/Ki67 immunostaining, HPV E6/E7 mRNA testing, and HPV DNA assay to detect high-grade cervical dysplasia in women with ASCUS. BMC Cancer 2019, 19, 271.
- 41. Hiromura, T.; Tanaka, Y.O.; Nishioka, T.; Satoh, M.; Tomita, K. Clear cell adenocarcinoma of the uterine cervix arising from a background of cervical endometriosis. *Br. J. Radiol.* **2009**, *82*, e20–e22.
- 42. Nili, F.; Salarvand, S.; Saffar, H.; Kalaghchi, B.; Ghalehtaki, R. Mesonephric Adenocarcinoma of Uterine Cervix: A Case Report and Review of the Literature. *Iran. J. Pathol.* 2021, *16*, 227–231.
- Menon, S.; Kathuria, K.; Deodhar, K.; Kerkar, R. Mesonephric adenocarcinoma (endometrioid type) of endocervix with diffuse mesonephric hyperplasia involving cervical wall and myometrium: An unusual case report. *Indian J. Pathol. Microbiol.* 2013, 56, 51–53.
- 44. Tan, Y.T.; Zhang, X.; Lin, Z.Q.; Chen, Q.; Wang, L.J.; Zhang, B.Z. Primary clear cell carcinoma of the cervix: Report of five cases and review of the literature. *Zhonghua Fu Chan Ke Za Zhi* 2008, 43, 120–123.
- 45. Clement, P.B.; Young, R.H.; Keh, P.; Ostör, A.G.; Scully, R.E. Malignant mesonephric neoplasms of the uterine cervix. A report of eight cases, including four with a malignant spindle cell component. *Am. J. Surg. Pathol.* **1995**, *19*, 1158–1171.
- 46. Lang, G.; Dallenbach-Hellweg, G. The histogenetic origin of cervical mesonephric hyperplasia and mesonephric adenocarcinoma of the uterine cervix studied with immunohistochemical methods. *Int. J. Gynecol. Pathol. Off. J. Int. Soc. Gynecol. Pathol.* **1990**, *9*, 145–157.
- Fregnani, J.H.T.G.; Soares, F.A.; Novik, P.R.; Lopes, A.; Latorre, M.R.D.O. Comparison of biological behavior between early-stage adenocarcinoma and squamous cell carcinoma of the uterine cervix. *Eur. J. Obstet. Gynecol. Reprod. Biol.* 2008, 136, 215–223.
- 48. Mukonoweshuro, P.; McCluggage, W.G. Clear Cell Carcinoma of the Cervix with Choriocarcinomatous Differentiation: Report of an Extremely Rare Phenomenon associated with Mismatch Repair Protein Abnormality. *Int. J. Gynecol. Pathol. Off. J. Int. Soc. Gynecol. Pathol.* **2017**, *36*, 323–327.
- Liang, J.; Mittal, K.R.; Wei, J.J.; Yee, H.; Chiriboga, L.; Shukla, P. Utility of p16INK4a, CEA, Ki67, P53 and ER/PR in the differential diagnosis of benign, premalignant, and malignant glandular lesions of the uterine cervix and their relationship with Silverberg scoring system for endocervical glandular lesions. *Int. J. Gynecol. Pathol. Off. J. Int. Soc. Gynecol. Pathol.* 2007, 26, 71–75.
- Chen, C.C.; Huang, L.W.; Bai, C.H.; Lee, C.C. Predictive value of p16/Ki-67 immunocytochemistry for triage of women with abnormal Papanicolaou test in cervical cancer screening: A systematic review and meta-analysis. *Ann. Saudi Med.* 2016, 36, 245–251.
- 51. Volkova, L.V.; Pashov, A.I.; Omelchuk, N.N. Cervical Carcinoma: Oncobiology and Biomarkers. Int. J. Mol. Sci. 2021, 22, 12571.
- 52. Thomas, M.B.; Wright, J.D.; Leiser, A.L.; Chi, D.S.; Mutch, D.G.; Podratz, K.C.; Dowdy, S.C. Clear cell carcinoma of the cervix: A multi-institutional review in the post-DES era. *Gynecol. Oncol.* **2008**, *109*, 335–339.
- 53. Singh, P.; Nicklin, J.; Hassall, T. Neoadjuvant chemotherapy followed by radical vaginal trachelectomy and adjuvant chemotherapy for clear cell cancer of the cervix: A feasible approach and review. *Int. J. Gynecol. Cancer Off. J. Int. Gynecol. Cancer Soc.* **2011**, *21*, 137–140.
- 54. Jiang, X.; Jin, Y.; Li, Y.; Huang, H.F.; Wu, M.; Shen, K.; Pan, L.Y. Clear cell carcinoma of the uterine cervix: Clinical characteristics and feasibility of fertility-preserving treatment. *Onco Targets Ther.* **2014**, *7*, 111–116.
- 55. Ramirez, P.T.; Frumovitz, M.; Pareja, R.; Lopez, A.; Vieira, M.; Ribeiro, R.; Buda, A.; Yan, X.; Shuzhong, Y.; Chetty, N.; et al. Minimally Invasive versus Abdominal Radical Hysterectomy for Cervical Cancer. *N. Engl. J. Med.* **2018**, *379*, 1895–1904.
- Kim, J.H.; Kim, K.; Park, S.J.; Lee, J.Y.; Kim, K.; Lim, M.C.; Kim, J.W. Comparative Effectiveness of Abdominal versus Laparoscopic Radical Hysterectomy for Cervical Cancer in the Postdissemination Era. *Cancer Res. Treat.* 2019, *51*, 788–796.
- Mendivil, A.A.; Rettenmaier, M.A.; Abaid, L.N.; Brown, J.V., III; Micha, J.P.; Lopez, K.L.; Goldstein, B.H. Survival rate comparisons amongst cervical cancer patients treated with an open, robotic-assisted or laparoscopic radical hysterectomy: A five year experience. *Surg. Oncol.* 2016, 25, 66–71.
- Gil-Moreno, A.; Carbonell-Socias, M.; Salicrú, S.; Centeno-Mediavilla, C.; Franco-Camps, S.; Colas, E.; Oaknin, A.; Pérez-Benavente, A.; Díaz-Feijoo, B. Radical Hysterectomy: Efficacy and Safety in the Dawn of Minimally Invasive Techniques. *J. Minim. Invasive Gynecol.* 2019, 26, 492–500.
- Corrado, G.; Vizza, E.; Legge, F.; Pedone Anchora, L.; Sperduti, I.; Fagotti, A.; Mancini, E.; Gallotta, V.; Zampa, A.; Chiofalo, B.; et al. Comparison of Different Surgical Approaches for Stage IB1 Cervical Cancer Patients: A Multi-institution Study and a Review of the Literature. *Int. J. Gynecol. Cancer Off. J. Int. Gynecol. Cancer Soc.* 2018, *28*, 1020–1028.

- 60. Chiva, L.; Zanagnolo, V.; Querleu, D.; Martin-Calvo, N.; Arévalo-Serrano, J.; Căpîlna, M.E.; Fagotti, A.; Kucukmetin, A.; Mom, C.; Chakalova, G.; et al. SUCCOR study: An international European cohort observational study comparing minimally invasive surgery versus open abdominal radical hysterectomy in patients with stage IB1 cervical cancer. *Int. J. Gynecol. Cancer Off. J. Int. Gynecol. Cancer Soc.* 2020, *30*, 1269–1277.
- Chacon, E.; Manzour, N.; Zanagnolo, V.; Querleu, D.; Núñez-Córdoba, J.M.; Martin-Calvo, N.; Căpîlna, M.E.; Fagotti, A.; Kucukmetin, A.; Mom, C.; et al. SUCCOR cone study: Conization before radical hysterectomy. *Int. J. Gynecol. Cancer Off. J. Int. Gynecol. Cancer Soc.* 2022, 32, 117–124.
- 62. Yu, L.; Fei, L.; Liu, X.; Pi, X.; Wang, L.; Chen, S. Application of p16/Ki-67 dual-staining cytology in cervical cancers. *J. Cancer* 2019, 10, 2654–2660.
- 63. Ravarino, A.; Nemolato, S.; Macciocu, E.; Fraschini, M.; Senes, G.; Faa, G.; Negri, G. CINtec PLUS immunocytochemistry as a tool for the cytologic diagnosis of glandular lesions of the cervix uteri. *Am. J. Clin. Pathol.* **2012**, *138*, 652–656.
- 64. Nucci, M.R. Symposium part III: Tumor-like glandular lesions of the uterine cervix. Int. J. Gynecol. Pathol. 2002, 21, 347–359.