

CORRECTION

Correction: Anatomical Variations in the Sinoatrial Nodal Artery: A Meta-Analysis and Clinical Considerations

Jens Vikse, Brandon Michael Henry, Joyeeta Roy, Piravin Kumar Ramakrishnan, Wan Chin Hsieh, Jerzy A. Walocha, Krzysztof A. Tomaszewski

The image for Fig 1 is incorrect. Please see the corrected Fig 1 here.



GOPEN ACCESS

Citation: Vikse J, Henry BM, Roy J, Ramakrishnan PK, Hsieh WC, Walocha JA, et al. (2016) Correction: Anatomical Variations in the Sinoatrial Nodal Artery: A Meta-Analysis and Clinical Considerations. PLoS ONE 11(3): e0150051. doi:10.1371/journal. pone.0150051

Published: March 1, 2016

Copyright: © 2016 Vikse et al. This is an open access article distributed under the terms of the Creative Commons Attribution License, which permits unrestricted use, distribution, and reproduction in any medium, provided the original author and source are credited.



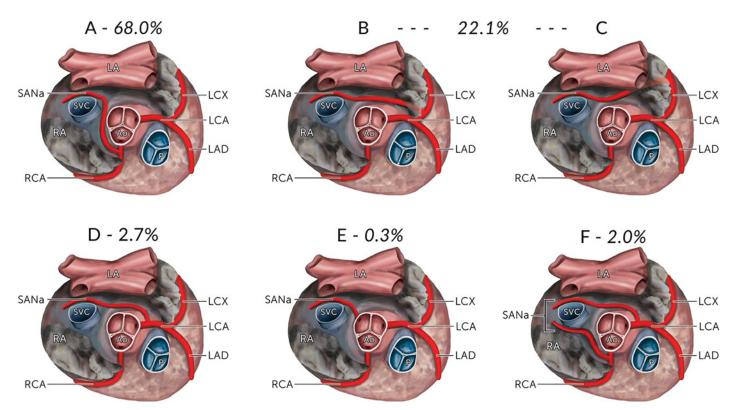

Fig 1. The various origins of the sinoatrial nodal artery (SANa) as seen from a superior view with their calculated pooled prevalence in the overall population. (A) From the Right Coronary Artery; (B) From the Left Circumflex Artery (proximal); (C) From the Left Circumflex Artery (distal); (D) From the Left Coronary Artery; (E) From the Aorta; (F) Dual origin from the Right Coronary Artery and the Left Circumflex Artery. The prevalence rates for B and C are reported as a combined rate. LA, Left Atrium; RA, Right Atrium; SVC, Superior Vena Cava; Ao, Aorta; P, Pulmonary Trunk; RCA, Right Coronary Artery; LCA, Left Coronary Artery; LCX, Left Circumflex Artery; LAD, Left Anterior Descending Artery; SANa, Sinoatrial Nodal Artery.

doi:10.1371/journal.pone.0150051.g001

Reference

Vikse J, Henry BM, Roy J, Ramakrishnan PK, Hsieh WC, Walocha JA, et al. (2016) Anatomical Variations in the Sinoatrial Nodal Artery: A Meta-Analysis and Clinical Considerations. PLoS ONE 11(2): e0148331. doi:10.1371/journal.pone.0148331 PMID: 26849441