



Review

# Deciphering the Contribution of BP230 Autoantibodies in Bullous Pemphigoid

Connor Cole 1,\*, Luca Borradori 2 and Kyle T. Amber 1,3

- <sup>1</sup> Division of Dermatology, Rush University Medical Center, Chicago, IL 60612, USA; kyle\_amber@rush.edu
- Department of Dermatology, Inselspital, Bern University Hospital, University of Bern, 3010 Bern, Switzerland; luca.borradori@insel.ch
- Department of Internal Medicine, Rush University Medical Center, Chicago, IL 60612, USA
- \* Correspondence: connor\_cole@rush.edu

**Abstract:** Bullous pemphigoid (BP) is a subepidermal autoimmune blistering disease predominantly affecting elderly patients and carries significant morbidity and mortality. Patients typically suffer from severe itch with eczematous lesions, urticarial plaques, and/or tense blisters. BP is characterized by the presence of circulating autoantibodies against two components of the hemidesmosome, BP180 and BP230. The transmembrane BP180, also known as type XVII collagen or BPAG2, represents the primary pathogenic autoantigen in BP, whereas the intracellular BP230 autoantigen is thought to play a minor role in disease pathogenesis. Although experimental data exist suggesting that anti-BP230 antibodies are secondarily formed following initial tissue damage mediated by antibodies targeting extracellular antigenic regions of BP180, there is emerging evidence that anti-BP230 IgG autoantibodies alone directly contribute to tissue damage. It has been further claimed that a subset of patients has a milder variant of BP driven solely by anti-BP230 autoantibodies. Furthermore, the presence of anti-BP230 autoantibodies might correlate with distinct clinical features. This review summarizes the current understanding of the role of BP230 and anti-BP230 antibodies in BP pathogenesis.

**Keywords:** bullous pemphigoid; BP230; autoimmune blistering disease; immunobullous disease; dystonin



Citation: Cole, C.; Borradori, L.; Amber, K.T. Deciphering the Contribution of BP230 Autoantibodies in Bullous Pemphigoid. *Antibodies* 2022, 11, 44. https://doi.org/10.3390/antib11030044

Academic Editor: E. Helen Kemp

Received: 29 April 2022 Accepted: 17 June 2022 Published: 28 June 2022

**Publisher's Note:** MDPI stays neutral with regard to jurisdictional claims in published maps and institutional affiliations



Copyright: © 2022 by the authors. Licensee MDPI, Basel, Switzerland. This article is an open access article distributed under the terms and conditions of the Creative Commons Attribution (CC BY) license (https://creativecommons.org/licenses/by/4.0/).

# 1. Introduction

Bullous pemphigoid (BP) is the most common autoimmune subepidermal blistering disease and is generally seen in elderly patients. The typical clinical manifestations of BP include eczematous lesions and urticarial plaques in variable combination with tense blisters which predominantly develop on the trunk and the proximal region of the upper and lower limbs. Atypical forms without obvious blistering are observed in up to 20% of cases [1,2]. Patients also typically experience severe pruritus. Mucosal involvement, almost invariably limited to the oral cavity, can be seen in nearly one-fifth of patients [2–4].

Immunologically, the disease is characterized by the presence of circulating and tissue-bound IgG autoantibodies directed against BP180 and BP230. Autoantibodies of the IgE and IgA class are also less frequently detectable. The two target antigens, BP180 (a transmembrane collagenous protein, also called type XVII collagen or BPAG2) and BP230 (a cytoplasmic protein of the plakin family) are important components of hemidesmosomes, which promote dermo-epidermal adhesion and epidermal integrity.

The diagnosis of BP relies on clinical and immunopathological findings. While light microscopy studies of blistered skin specimens characteristically demonstrate subepidermal blister formation with an infiltrate rich in eosinophils, histopathological findings may be often nonspecific and are invariably not sufficient to diagnose BP [1]. Direct immunofluorescence microscopy studies, which typically demonstrate linear deposits of IgG and/or C3 along the basement membrane zone, as well as immunoserological tests, are usually required and necessary for its diagnosis. ELISAs to search for circulating autoantibodies

Antibodies 2022, 11, 44 2 of 11

against BP180 and/or BP230 or indirect immunofluorescence studies using NaCl-separated normal human skin are very useful for the proper classification and diagnosis of patients with suspected BP. Systemic oral corticosteroids or high potency topical corticosteroids are regarded as the first-line of therapy for both moderate and severe disease. The disease has significant mortality and well-documented associations with several neurological conditions [5].

There are ample data indicating that BP180 plays a primary role in the pathogenicity of BP, with nearly 90% of BP patients having IgG autoantibodies targeting the extracellular membrane proximal region of BP180, termed the NC16A domain. However, as many as 80% and 68% of BP patients also have circulating anti-BP230 IgG and IgE autoantibodies, respectively [6–17].

Although the exact pathogenic role of the cytoplasmic protein BP230 in BP pathogenesis has not yet been fully elucidated, results obtained from several mouse models of BP strongly suggest that autoantibodies against BP230 alone directly contribute to tissue damage and blister formation [18–22]. In addition, it is likely that the serological profile affects the clinical features observed in BP [23]. This review will summarize current knowledge about BP230 and anti-BP230 antibodies and their relevance in BP pathogenesis.

# 2. BP230 Structure and Expression

BP230, also known as bullous pemphigoid antigen 1 is a 230 kDa intracellular protein [24]. It was the first protein that was identified as a target by circulating autoantibodies from BP sera as assessed by immunoprecipitation studies. BP230/BPAG1e represents the epithelial protein isoform encoded by the dystonin (*DST*) gene (hence referred to as BPAG1e). The other major isoforms BPAG1a and BPAG1b are predominantly expressed in the brain and skeletal muscle, respectively.

BP230/BPAG1e is an important component of hemidesmosomes, junctional adhesion complexes present in the epidermis and other stratified squamous epithelia, including the cornea. BP230/BPAG1e is a member of the plakin family of cytolinkers, such as desmoplakin and plectin [25–27]. It contains an N-terminus followed by a spectrin repeat, a plakin domain, a coiled-coil rod domain, two plakin repeat domains, and a C-terminal extremity [28]. The N-terminal portion of the protein interacts with the  $\alpha6\beta4$  integrin and with BP180 (Figure 1). The C-terminal regions encompassing the plakin repeat domain and the C-extremity mediate the binding of BPAG1e to the epidermal specific intermediate filament K5/K14 and K6/K17. These interactions are critical in promoting stable adhesion between the epidermal cells and the basement membrane as well as cytoskeletal architecture [29,30]. DST-knockout mice develop discrete signs of skin blistering as a result of basal keratinocyte fragility with cytoskeletal disruption [31]. In addition, these mice demonstrate degeneration of sensory nerves with severe dystonia as well as skeletal muscle defects. These observations confirm the important role of the various BPAG1 isoforms in the maintenance of keratinocyte, skeletal muscle, and neuronal cell homeostasis and resilience.

BPAG1a and BPAG1b constitute the two other major isoforms encoded by the DST gene, showing a similar domain organization. BPAG1a has a predicted molecular mass of 625 kDa. In mice, it has been found to be predominantly expressed in the brain, as well as the lung, liver, kidney, ovary, spleen, and testis. BPAG1b is 834 kDa and shares a very similar structure with BPAG1a with the exception of one region between the plakin domain and spectrin repeats which contains two plakin repeat domains and two spectrin repeats. This isoform is expressed in the myocardium and skeletal muscle of mice, as well as the liver, ovary, testis, spleen, vertebral cartilage, and tongue epithelium [32,33]. It is important to note that no data for specific isoform expression in humans have been obtained as of yet. The functions of BPAG1a/b on the cellular level include interactions with microtubules, vesicular transport, effects on Golgi positioning, and regulation of the actin network [34,35]. Pathogenic variants in *DST* which selectively affect the BPAG1a/b isoforms in humans can result in severe neurological diseases including encephalopathy, delayed visual maturation, and mental retardation [36].

Antibodies 2022, 11, 44 3 of 11

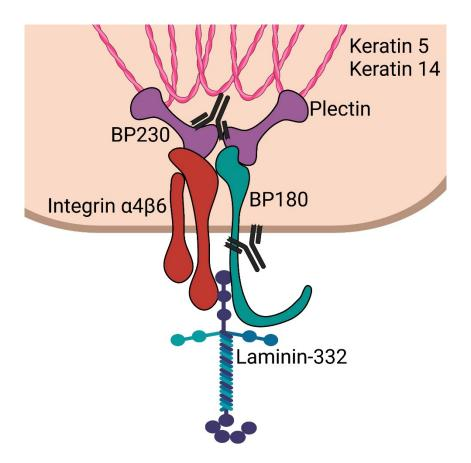

**Figure 1.** Schematic of epidermal hemidesmosome. BP230 and plectin bind to keratin intermediate filaments. These subsequently complex with integrin  $\alpha4\beta6$  and BP180 (collagen 17). These then interact with laminin-332 in the lamina lucida. Antibodies are shown targeting the C-terminus of BP230 and the NC16a domain of BP180, which are most often targeted in bullous pemphigoid.

#### 3. The Pathogenic Contribution of BP230 Autoantibodies

There are compelling data that support the role of BP180 in the pathogenesis of BP. Several in vitro and in vivo studies have shown ample evidence that the binding of anti-BP180 autoantibodies to their target antigen results in the activation of the complement cascade and granulocytes [37–41]. Although circulating autoantibodies recognize several antigenic regions throughout the BP180 molecule, the NC16A domain, located in the extracellular cell membrane proximal portion of BP180, appears to be the immunodominant region. The latter is recognized by 85% of patients' sera [7,42–44].

In contrast to the transmembrane BP180, the intracellular BP230 antigen was originally thought to play a minor pathogenic role. However, anti-BP230 antibodies are found in the majority of BP patients [13,35]. Although several studies have investigated their contribution to the BP disease process, the pathogenic relevance of anti-BP230 antibodies has been a matter of debate for decades [18,19,45]. In 2003, Kiss et al. found that passive transfer of anti-BP230 IgG can induce clinical and immunopathological features of BP in neonatal mice [19]. Another study demonstrated that rabbits immunized with BP230-derived peptides developed antibodies that could deposit on the BMZ and trigger an enhanced inflammatory response following UVB-induced epithelial injury [18]. Two recent studies by Haeberle et al. and Muramatsu et al. provide additional evidence supporting the pathogenicity of BP230. They demonstrated the production of anti-BP230 IgG autoantibodies in mice with dysfunctional regulatory T cells [20,21]. Haeberle et al. also reported that the monoclonal antibody 20B12 against BP230 is capable of inducing subepidermal blistering in neonatal mice [20]. However, this model lacked eosinophilic infiltrate in the

Antibodies 2022, 11, 44 4 of 11

BMZ and thus did not replicate the characteristic histology of BP. This is, however, generally the case in passive transfer murine models of BP.

A novel tissue-specific conditional knockout mouse model has been very useful to gain significant insight into the effect of autoimmunity against BP230 [46]. To investigate the role of BPAG1 antibodies in the pathogenicity of BP, Makita et al. generated a mouse model with the conditional knockout of BPAG1 confined to keratin-5 expressing stratified epithelial cells. These mice were then immunized against the C-terminal portion of BP230. The latter is thought to contain the immunodominant antigenic regions that are recognized by anti-BP230 antibodies in BP. Splenocytes from these mice were then transferred into immunodeficient mice. These recipient mice developed a BP-like phenotype displaying scaling and erosions on multiple areas of skin as well as histologically, subepidermal blistering. In addition, direct immunofluorescence studies showed IgG deposition along the dermo-epidermal junction. The study additionally found that skin wounding resulted in increased blistering in these mice. Overall, these findings provided strong evidence that antibodies to BP230, and specifically autoreactivity of the C-terminal domain, may have a pathogenic role in the development of tissue damage and blister formation in BP.

On the other hand, Feldrihan et al. reported that rabbit polyclonal anti-BP230 IgG antibodies subcutaneously transferred into neonatal and adult mice did not induce experimental BP [45]. In this study, however, the transferred anti-BP230 antibodies were not able to activate the complement system in vivo, an observation most likely explaining the lack of obvious clinical effect. The latter study has additional important limitations. For example, since the employed mice expressed their own native BP230 it is conceivable that they developed immune tolerance to the injected antibodies. Furthermore, the autoantibodies may require a separate trigger or tissue damage resulting in the exposure of the intracellular BP230 antigen to either cause or aggravate disease in the used mouse strains. Finally, longer administration and observation times than those used by the authors may be needed to reach the disease threshold. Feldrihan et al. suggested that BP230 could support ongoing disease initiated by the granulocyte and complement activation of BP180 antibodies, or that BP230 could trigger disease via non-inflammatory mechanisms.

As previously noted, IgE autoantibodies against BP230 are also present in a significant number of BP patients. While anti-BP180 IgE antibodies have more robust mechanistic data [47,48], the presence of anti-BP230 IgE autoantibodies has been associated with increased local eosinophil recruitment. Additionally, the presence of BP230 IgE autoantibodies has been associated with increased resistance to topical corticosteroids [49]. Given its intracellular localization, it remains unclear whether anti-BP230 IgE autoantibodies drive similar immune activation and granulocyte mediated blistering as anti-BP180 IgE.

# 4. Synergistic Effect of BP230 Autoantibodies with BP180 Autoantibodies in Bullous Pemphigoid

Several mechanisms for the generation of antibodies against BP230 and their role in BP have been described. It has been proposed that anti-BP230 autoantibodies develop in the course of the disease as a result of an intermolecular epitope spreading phenomenon. This refers to an immune response that develops to a secondary epitope(s) that is distinct and not cross-reactive with the epitope which initially caused the disease [50]. In the case of BP, antibodies targeting extracellular epitopes on BP180 may induce cellular damage which leads to the exposure of the intracellular BP230 as well as to the intracellular BP180 cytoplasmic domain [8,51,52]. Autoantibodies to BP230 could then form throughout the clinical course of the disease. Multicenter studies have shown that epitope spreading events in BP primarily occur during the early stage of the disease and are associated with increased disease severity [51,53]. The latter study also suggested that antibody response to BP230 occurred after BP180 reactivity in a subset of patients [53]. Another mouse model study from 2010 focusing on the dynamics of the IgG response to BP180 found that the development of antibodies targeting extracellular epitopes preceded IgG binding to intracellular epitopes [54]. This evidence further supports the concept of a

Antibodies 2022, 11, 44 5 of 11

primary pathogenic extracellular epitope (BP180 ectodomain) causing tissue damage and subsequent IgG recognition of BP230 [29]. There are reports suggesting that the N-terminal region of BP230 may be the initially recognized region following basal membrane damage, followed by the C-terminal region which then becomes another immunodominant antigenic portion [8–10,55].

# 5. BP230 Autoantibodies as Only Mediators and Triggers of Bullous Pemphigoid?

There is also evidence that a subset of BP cases may be primarily driven by an immune response to BP230. Hayakawa et al. performed a study dividing BP patients into three groups depending on if their sera displayed reactivity with BP180, BP230, or both [23]. They identified 41 out of 153 patients whose sera reacted with only BP230. These so-called BP230-BP patients displayed lower clinical severity and better response to treatment when compared to the BP180-BP and BP180-BP230-BP groups. Based on this data, they proposed to designate this group of BP patients as having anti-BP230-type BP, corresponding most likely to a milder form of BP. The study by Hayakawa et al. is nevertheless not only limited by its retrospective nature, but also by the lack of a comprehensive in-depth characterization of the immunological profile of affected patients by different complementary technical approaches. For example, patients' reactivity with BP180 was only studied using a commercially available ELISA-BP180 which only contains the NC16A domain. The other available data are less robust. One case report described a patient who displayed only anti-BP230 IgG and IgE during early disease and later developed anti-BP180 IgG as the disease progressed [6]. Inoue et al. also identified a patient with mucous membrane pemphigoid who had isolated anti-BP230 IgG present with no reactivity to BP180 throughout their disease course [56]. Additionally, psoriasis patients appear to be at increased risk for the development of BP by exposing BP230 [57]. However, there are several other possible mechanisms that could explain the increased risk of developing pemphigoid diseases among psoriasis patients, including local inflammation, increased activation of Th17 cells, and the production of neutrophil chemoattractants and subsequent metalloprotease release, laminin degradation, and accelerated epidermal senescence [58].

In brief, while most BP cases may be caused by initial reactivity to BP180 and progression via tissue damage and epitope spreading, some cases may develop by means of different mechanisms in which BP230 is the primary pathogenic target. It is conceivable that damage to the basal cell layer leads to the extracellular exposure of BP230 with a first immune response to BP230 which is then followed by the generation of antibodies binding to extracellular epitopes of BP180 and the activation of inflammatory cells and the complement cascade. This idea is indirectly supported by Hall et al. who provided evidence that anti-BP230 antibodies are capable of inducing subepidermal blister formation in injected experimental rabbits only upon initial tissue damage and inflammation induced by UVB light [14].

# 6. Associations of BP230 Autoantibodies with Clinical Characteristics

Although experimental evidence now exists indicating that autoantibodies to BP230 contribute to tissue damage in animal models, it is as of yet unclear whether the presence of such autoantibodies affects and has an impact on the clinical features and course in patients. For example, it has been claimed that patients with anti-BP230 antibodies have distinct clinical characteristics, such as mucosal involvement, nodular and prurigo-like lesions, neuropsychiatric comorbidity, or even increased mortality [52]. In apparent contrast, other studies have shown that the absence of anti-BP230 autoantibodies was an independent predictor of mucosal involvement in BP patients [53,59]. The presence of IgE anti-BP230 antibodies may also be clinically relevant. In a study by Hashimoto et al., IgE against BP180 was associated with disease severity, while anti-BP230 IgE was not. Conversely, in another study, the presence of anti-BP230 antibodies, but not of anti-BP180 antibodies, was found to be associated with the nodular prurigo-like phenotype of BP [59]. Because of the various methodological limitations of these reports, most invariably encompassing retrospective

Antibodies 2022, 11, 44 6 of 11

case series or single reports, these contentions need to be validated by adequate prospective studies encompassing larger numbers of BP patients with systematic comprehensive serological studies using different technical approaches.

# 7. Significance of BP230 to Neurological Disorders and BP

The epidemiological association between BP and several neurological diseases has been well confirmed in independent studies from different continents [60–63]. The exact reason responsible for this association between BP and conditions such as Parkinson's disease, multiple sclerosis, and dementia remains unclear, although cross-reactivity between neuronal and epidermal antigens has been implicated. Using multivariate analysis, a large retrospective study of 273 BP patients showed that the presence of anti-BP230 antibodies, in addition to other variables, such as older age and female sex, was associated with the coexistence of neuropsychiatric disorders. After adjusting for confounders, anti-BP230 seropositivity proved to be the only independently significant predictor for comorbidity of neuropsychiatric diseases, such as dementia, epilepsy, multiple sclerosis, depression, and bipolar disorder in BP patients [64]. In another smaller study, BP patients with a comorbid neurological disease were found to have higher levels of both BP180 and BP230 autoantibodies, with a higher seropositivity rate for BP230 [65]. Although the BPAG1a/BPAG1b and BP230/BPAG1e isoforms share a homologous region, the existence of immunological cross-reactivity between these isoforms in patients with both BP and neurological disorders has not been yet convincingly demonstrated with well-performed experimental studies and adequate controls [36,66,67]. Furthermore, only a minority of the affected patients seem to possess autoantibodies directed against the shared plakin domain of BPAG1 [68]. The latter is usually not regarded as an immunodominant region in BP230/BPAG1e [8,10,12]. Finally, the expression pattern of BPAG1a in the central nervous system does not correlate with the various and heterogenous neurological diseases associated with BP [69].

# 8. BP230 Autoantibodies in Pruritus of the Elderly

Itch is almost invariably present and severe in patients with BP [70,71]. IgG autoantibodies against BP antigens and/or circulating autoantibodies directed against the epidermal basement membrane zone have been detected in a subgroup of elderly patients with various pruritic disorders by several approaches, such as immunoblotting, ELISA and/or indirect IF microscopy. These patients did not fulfill one of the key criteria for the diagnosis of BP, which is positive direct immunofluorescence studies. It is possible that some of these patients suffer from an early form of BP and later on develop the fullblown clinical picture of BP. In this context, it would be useful to carefully study, in a large prospective cohort, the dynamic of clinical features and of the immunological profile of patients presenting with pruritus and circulating autoantibodies against BP180 and/or BP230 but who do not show tissue-bound immunoreactants. Although the feasibility of such an observational and follow-up study is uncertain, the data gathered may provide new useful insights into the development of overt BP in paucisymptomatic patients at risk for BP [72-80]. Interestingly, IgG autoantibodies against BP230 seem to be more commonly detectable in patients with pruritic skin disorders than anti-BP180 antibodies [76–78,80]. In another report encompassing 112 BP patients, pruritus was associated with the presence of anti-BP230 IgG, but not of anti-BP180 IgG antibodies [81]. Feliciani et al. also found that 33% of elderly patients with pruritic disorders demonstrated antibody reactivity against either BP180 or BP230. Out of this group, 80% of patients showed reactivity to BP230 while 40% had antibodies against BP180 [77]. A recent study also identified a small subset of elderly patients with pruritus who had a similar autoantibody profile, with anti-BP230 being once again more frequently detected than anti-BP180 [74]. In this latter report, the authors also showed that some elderly patients with pruritus have autoreactive T-cells directed against the N- and C-domains of BP180. These autoreactive T-cells exhibited a cytokine profile similar to that typically observed in BP patients [82]. IgE antibodies against BP230, and to a lesser extent BP180, have also been found in pruritic elderly patients [83]. It is

Antibodies 2022, 11, 44 7 of 11

important to also note that age-related senescence of the skin, which includes impairments in physical and immunological barrier function, is thought to be a significant factor in the susceptibility of elderly patients to the development of BP in general [84].

When taken together, these findings underline our gaps in knowledge about the relationship between BP and the various chronic, pruritic, non-specific eczematous eruptions observed in the elderly. Itching and chronic scratching of the skin may cause cellular damage leading to the exposure and better recognition of intracellular and extracellular components, such as BP230 and BP180, which is then followed by loss of self-tolerance and triggering of a targeted humoral response. In this scenario, BP230 antibodies may develop following antigen unmasking in predisposed patients. Alternatively, circulating anti-BP230 antibodies may induce pruritic skin lesions which in turn may lead to overt BP. Following a prodromal phase, autoantibodies and an autoreactive Th2 response result in the development of overt BP [76]. In the early phase of the disease, with low levels of tissue-bound immunoreactants, the limited sensitivity of DIF may explain false-negative results.

### 9. Conclusions

BP230's contribution to the pathogenesis of BP has gradually grown more nuanced. It is quite possible that anti-BP230 autoantibodies are sufficient to mediate the development of BP in affected patients. Recent experimental findings utilizing the adoptive transfer of splenocytes from BP230 immunized conditional BP230 knockouts provide significant support to a direct pathogenic mechanism [46]. The mechanism by which blistering is induced remains to be elucidated. For example, whether there is steric hindrance or alterations in the expression of key molecules in the hemidesmosome is unclear. While the development of autoantibodies to BP180 is thought to lead to intermolecular epitope spreading with subsequent development of anti-BP230 antibodies, do these anti-BP180 autoantibodies affect the pathogenicity of anti-BP230 antibodies? As the role of anti-BP180 antibodies targeting the NC16a domain in inducing macropinocytosis is well characterized, does this internalization regulate anti-BP230 endocytosis [85]? Additionally, the pathogenicity of anti-BP230 IgE autoantibodies is yet to be determined. Given its intracellular location, it is conceivable that it has a different mechanism of action on immune activation than anti-BP180 autoantibodies. Lastly, given the presence of anti-BP230 autoantibodies and the increased incidence of anti-BP180 antibodies, it remains to be determined whether these antibodies have a pathologic function, or are simply a result of antigen unmasking without a significant impact on itch.

**Author Contributions:** Conceptualization, K.T.A. and L.B.; writing—original draft preparation, C.C.; writing—review and editing, K.T.A., L.B. and C.C.; visualization, K.T.A.; supervision, K.T.A. All authors have read and agreed to the published version of the manuscript.

**Funding:** KTA is supported in part by Office of Research Infrastructure Programs of the National Institute of Health (R21OD030057).

**Institutional Review Board Statement:** Not applicable.

**Informed Consent Statement:** Not applicable. **Data Availability Statement:** Not applicable.

**Conflicts of Interest:** The authors declare no conflict of interest.

## References

1. Cozzani, E.; Gasparini, G.; Burlando, M.; Drago, F.; Parodi, A. Atypical presentations of bullous pemphigoid: Clinical and immunopathological aspects. *Autoimmun. Rev.* **2015**, *14*, 438–445. [CrossRef] [PubMed]

- 2. Di Zenzo, G.; Thoma-Uszynski, S.; Fontao, L.; Calabresi, V.; Hofmann, S.C.; Hellmark, T.; Sebbag, N.; Pedicelli, C.; Sera, F.; Lacour, J.-P.; et al. Multicenter prospective study of the humoral autoimmune response in bullous pemphigoid. *Clin. Immunol.* **2008**, *128*, 415–426. [CrossRef] [PubMed]
- 3. Kridin, K.; Bergman, R. Assessment of the Prevalence of Mucosal Involvement in Bullous Pemphigoid. *JAMA Dermatol.* **2019**, 155, 166–171. [CrossRef] [PubMed]

Antibodies 2022, 11, 44 8 of 11

 Chen, X.; Zhao, W.; Jin, H.; Li, L. Risk Factors for Mucosal Involvement in Bullous Pemphigoid and the Possible Mechanism: A Review. Front. Med. 2021, 8, 680871. [CrossRef] [PubMed]

- 5. Miyamoto, D.; Santi, C.G.; Aoki, V.; Maruta, C.W. Bullous pemphigoid. An. Bras. Dermatol. 2019, 94, 133–146. [CrossRef]
- 6. Ishiura, N.; Fujimoto, M.; Watanabe, R.; Nakashima, H.; Kuwano, Y.; Yazawa, N.; Echigo, T.; Okochi, H.; Tamaki, K. Serum levels of IgE anti-BP180 and anti-BP230 autoantibodies in patients with bullous pemphigoid. *J. Dermatol. Sci.* 2008, 49, 153–161. [CrossRef]
- 7. Matsumura, K.; Amagai, M.; Nishikawa, T.; Hashimoto, T. The majority of bullous pemphigoid and herpes gestationis serum samples react with the NC16a domain of the 180-kDa bullous pemphigoid antigen. *Arch. Dermatol. Res.* **1996**, *288*, 507–509. [CrossRef]
- 8. Skaria, M.; Jaunin, F.; Riou, S.; Saurat, J.-H.; Favre, B.; Borradori, L.; Hunziker, T.; Schumann, H.; Bruckner-Tuderman, L.; Hertl, M.; et al. IgG Autoantibodies from Bullous Pemphigoid Patients Recognize Multiple Antigenic Reactive Sites Located Predominantly Within the B and C Subdomains of the COOH-Terminus of BP230. *J. Investig. Dermatol.* 2000, 114, 998–1004. [CrossRef]
- 9. Hamada, T.; Nagata, Y.; Tomita, M.; Salmhofer, W.; Hashimoto, T. Bullous pemphigoid sera react specifically with various domains of BP230, most frequently with C-terminal domain, by immunoblot analyses using bacterial recombinant proteins covering the entire molecule. *Exp. Dermatol.* **2001**, *10*, 256–263. [CrossRef]
- 10. Blöcker, I.; Dähnrich, C.; Probst, C.; Komorowski, L.; Saschenbrecker, S.; Schlumberger, W.; Stöcker, W.; Zillikens, D.; Schmidt, E. Epitope mapping of BP230 leading to a novel enzyme-linked immunosorbent assay for autoantibodies in bullous pemphigoid. *Br. J. Dermatol.* **2012**, *166*, 964–970. [CrossRef]
- 11. Kromminga, A.; Sitaru, C.; Hagel, C.; Herzog, S.; Zillikens, D. Development of an ELISA for the detection of autoantibodies to BP230. *Clin. Immunol.* **2004**, *111*, 146–152. [CrossRef] [PubMed]
- 12. Thoma-Uszynski, S.; Uter, W.; Schwietzke, S.; Hofmann, S.C.; Hunziker, T.; Bernard, P.; Treudler, R.; Zouboulis, C.C.; Schuler, G.; Borradori, L.; et al. BP230- and BP180-specific Auto-Antibodies in Bullous Pemphigoid. *J. Investig. Dermatol.* **2004**, 122, 1413–1422. [CrossRef] [PubMed]
- 13. Yoshida, M.; Hamada, T.; Amagai, M.; Hashimoto, K.; Uehara, R.; Yamaguchi, K.; Imamura, K.; Okamoto, E.; Yasumoto, S.; Hashimoto, T. Enzyme-linked immunosorbent assay using bacterial recombinant proteins of human BP230 as a diagnostic tool for bullous pemphigoid. *J. Dermatol. Sci.* 2006, 41, 21–30. [CrossRef] [PubMed]
- Tampoia, M.; Lattanzi, V.; Zucano, A.; Villalta, D.; Filotico, R.; Fontana, A.; Vena, G.A.; Di Serio, F. Evaluation of a New ELISA Assay for Detection of BP230 Autoantibodies in Bullous Pemphigoid. Ann. N. Y. Acad. Sci. 2009, 1173, 15–20. [CrossRef]
- 15. Charneux, J.; Lorin, J.; Vitry, F.; Antonicelli, F.; Reguiai, Z.; Barbe, C.; Tabary, T.; Grange, F.; Bernard, P. Usefulness of BP230 and BP180-NC16a enzyme-linked immunosorbent assays in the initial diagnosis of bullous pemphigoid: A retrospective study of 138 patients. *Arch. Dermatol.* **2011**, 147, 286–291. [CrossRef]
- 16. Fania, L.; Caldarola, G.; Müller, R.; Brandt, O.; Pellicano, R.; Feliciani, C.; Hertl, M. IgE recognition of bullous pemphigoid (BP)180 and BP230 in BP patients and elderly individuals with pruritic dermatoses. *Clin. Immunol.* **2012**, *143*, 236–245. [CrossRef]
- 17. Ghohestani, R.F.; Cozzani, E.; Delaporte, E.; Nicolas, J.F.; Parodi, A.; Claudy, A. IgE antibodies in sera from patients with bullous pemphigoid are autoantibodies preferentially directed against the 230-kDa epidermal antigen (BP230). *J. Clin. Immunol.* 1998, 18, 202–209. [CrossRef]
- 18. Hall, R.P., 3rd; Murray, J.C.; McCord, M.M.; Rico, M.J.; Streilein, R.D. Rabbits immunized with a peptide encoded for by the 230-kD bullous pemphigoid antigen cDNA develop an enhanced inflammatory response to UVB irradiation: A potential animal model for bullous pemphigoid. *J. Investig. Dermatol.* 1993, 101, 9–14. [CrossRef]
- 19. Kiss, M.; Husz, S.; Jánossy, T.; Marczinovits, I.; Molnár, J.; Korom, I.; Dobozy, A. Experimental bullous pemphigoid generated in mice with an antigenic epitope of the human hemidesmosomal protein BP230. *J. Autoimmun.* **2005**, *24*, 1–10. [CrossRef]
- 20. Haeberle, S.; Wei, X.; Bieber, K.; Goletz, S.; Ludwig, R.J.; Schmidt, E.; Enk, A.H.; Hadaschik, E.N. Regulatory T-cell deficiency leads to pathogenic bullous pemphigoid antigen 230 autoantibody and autoimmune bullous disease. *J. Allergy Clin. Immunol.* **2018**, 142, 1831–1842.e7. [CrossRef]
- 21. Muramatsu, K.; Ujiie, H.; Kobayashi, I.; Nishie, W.; Izumi, K.; Ito, T.; Yoshimoto, N.; Natsuga, K.; Iwata, H.; Shimizu, H. Regulatory T-cell dysfunction induces autoantibodies to bullous pemphigoid antigens in mice and human subjects. *J. Allergy Clin. Immunol.* 2018, 142, 1818–1830.e6. [CrossRef] [PubMed]
- 22. Iwata, H.; Kamio, N.; Aoyama, Y.; Yamamoto, Y.; Hirako, Y.; Owaribe, K.; Kitajima, Y. IgG from Patients with Bullous Pemphigoid Depletes Cultured Keratinocytes of the 180-kDa Bullous Pemphigoid Antigen (Type XVII Collagen) and Weakens Cell Attachment. *J. Investig. Dermatol.* 2009, 129, 919–926. [CrossRef] [PubMed]
- 23. Hayakawa, T.; Teye, K.; Hachiya, T.; Uehara, R.; Hashiguchi, M.; Kawakami, T.; Li, X.; Tsuchisaka, A.; Ohara, K.; Sogame, R.; et al. Clinical and immunological profiles of anti-BP230-type bullous pemphigoid: Restriction of epitopes to the C-terminal domain of BP230, shown by novel ELISAs of BP230-domain specific recombinant proteins. *Eur. J. Dermatol.* **2016**, *26*, 155–163. [CrossRef] [PubMed]
- 24. Sawamura, D.; Li, K.; Chu, M.L.; Uitto, J. Human bullous pemphigoid antigen (BPAG1). Amino acid sequences deduced from cloned cDNAs predict biologically important peptide segments and protein domains. *J. Biol. Chem.* **1991**, 266, 17784–17790. [CrossRef]

Antibodies 2022, 11, 44 9 of 11

25. Green, K.J.; Parry, D.A.; Steinert, P.M.; Virata, M.L.; Wagner, R.M.; Angst, B.D.; Nilles, L.A. Structure of the human desmoplakins. Implications for function in the desmosomal plaque. *J. Biol. Chem.* **1990**, 265, 2603–2612. [CrossRef]

- 26. Wiche, G.; Becker, B.; Luber, K.; Weitzer, G.; Castañon, M.J.; Hauptmann, R.; Stratowa, C.; Stewart, M. Cloning and sequencing of rat plectin indicates a 466-kD polypeptide chain with a three-domain structure based on a central alpha-helical coiled coil. *J. Cell Biol.* 1991, 114, 83–99. [CrossRef]
- 27. Ruhrberg, C.; Watt, F. The plakin family: Versatile organizers of cytoskeletal architecture. *Curr. Opin. Genet. Dev.* 1997, 7, 392–397. [CrossRef]
- 28. Fontao, L.; Favre, B.; Riou, S.; Geerts, D.; Jaunin, F.; Saurat, J.-H.; Green, K.J.; Sonnenberg, A.; Borradori, L. Interaction of the Bullous Pemphigoid Antigen 1 (BP230) and Desmoplakin with Intermediate Filaments Is Mediated by Distinct Sequences within Their COOH Terminus. *Mol. Biol. Cell* 2003, 14, 1978–1992. [CrossRef]
- 29. Borradori, L.; Chavanas, S.; Schaapveld, R.Q.J.; Gagnoux-Palacios, L.; Calafat, J.; Meneguzzi, G.; Sonnenberg, A. Role of the bullous pemphigoid antigen 180 (BP180) in the assembly of hemidesmosomes and cell adhesion–reexpression of BP180 in generalized atrophic benign epidermolysis bullosa keratinocytes. *Exp. Cell Res.* **1998**, 239, 463–476. [CrossRef]
- 30. Schaapveld, R.Q.; Borradori, L.; Geerts, D.; van Leusden, M.R.; Kuikman, I.; Nievers, M.G.; Niessen, C.M.; Steenbergen, R.D.; Snijiders, P.J.; Sonnenberg, A. Hemidesmosome formation is initiated by the beta4 integrin subunit, requires complex formation of beta4 and HD1/plectin, and involves a direct interaction between beta4 and the bullous pemphigoid antigen 180. *J. Cell Biol.* 1998, 142, 271–284. [CrossRef]
- 31. Guo, L.; Degenstein, L.; Dowling, J.; Yu, Q.-C.; Wollmann, R.; Perman, B.; Fuchs, E. Gene targeting of BPAG1: Abnormalities in mechanical strength and cell migration in stratified epithelia and neurologic degeneration. *Cell* 1995, 81, 233–243. [CrossRef]
- 32. Leung, C.L.; Zheng, M.; Prater, S.M.; Liem, R.K.H. The BPAG1 locus: Alternative splicing produces multiple isoforms with distinct cytoskeletal linker domains, including predominant isoforms in neurons and muscles. *J. Cell Biol.* **2001**, *154*, 691–697. [CrossRef]
- 33. Jefferson, J.J.; Leung, C.L.; Liem, R.K.H. Dissecting the sequence specific functions of alternative N-terminal isoforms of mouse bullous pemphigoid antigen 1. *Exp. Cell Res.* **2006**, *312*, 2712–2725. [CrossRef] [PubMed]
- 34. Poliakova, K.; Adebola, A.; Leung, C.L.; Favre, B.; Liem, R.K.H.; Schepens, I.; Borradori, L. BPAG1a and b associate with EB1 and EB3 and modulate vesicular transport, Golgi apparatus structure, and cell migration in C2.7 myoblasts. *PLoS ONE* **2014**, 9, e107535. [CrossRef] [PubMed]
- 35. Slep, K.C.; Rogers, S.L.; Elliott, S.L.; Ohkura, H.; Kolodziej, P.A.; Vale, R.D. Structural determinants for EB1-mediated recruitment of APC and spectraplakins to the microtubule plus end. *J. Cell Biol.* **2005**, *168*, 587–598. [CrossRef]
- 36. Kunzli, K.; Favre, B.; Chofflon, M.; Borradori, L. One gene but different proteins and diseases: The complexity of dystonin and bullous pemphigoid antigen 1. *Exp. Dermatol.* **2016**, 25, 10–16. [CrossRef]
- 37. Sitaru, C. Bullous Pemphigoid: A Prototypical Antibody-Mediated Organ-Specific Autoimmune Disease. *J. Investig. Dermatol.* **2009**, 129, 822–824. [CrossRef]
- 38. Liu, Z.; Sui, W.; Zhao, M.; Li, Z.; Thresher, R.; Guidice, G.J.; Fairley, J.A.; Sitaru, C.; Zillikens, D.; Ning, G.; et al. Subepidermal blistering induced by human autoantibodies to BP180 requires innate immune players in a humanized bullous pemphigoid mouse model. *J. Autoimmun.* 2008, 31, 331–338. [CrossRef]
- 39. Liu, Z.; Diaz, L.A.; Troy, J.L.; Taylor, A.F.; Emery, D.J.; Fairley, J.; Giudice, G.J. A passive transfer model of the organ-specific autoimmune disease, bullous pemphigoid, using antibodies generated against the hemidesmosomal antigen, BP180. *J. Clin. Investig.* **1993**, 92, 2480–2488. [CrossRef]
- 40. Liu, Z.; Giudice, G.J.; Swartz, S.J.; Fairley, J.; Till, G.O.; Troy, J.L.; Diaz, L.A. The role of complement in experimental bullous pemphigoid. *J. Clin. Investig.* **1995**, *95*, 1539–1544. [CrossRef]
- 41. Liu, Z.; Giudice, G.J.; Zhou, X.; Swartz, S.J.; Troy, J.L.; Fairley, J.; Till, G.O.; Diaz, L.A. A major role for neutrophils in experimental bullous pemphigoid. *J. Clin. Investig.* **1997**, 100, 1256–1263. [CrossRef] [PubMed]
- 42. Giudice, G.J.; Emery, D.J.; Zelickson, B.D.; Anhalt, G.J.; Liu, Z.; Diaz, L.A. Bullous pemphigoid and herpes gestationis autoantibodies recognize a common non-collagenous site on the BP180 ectodomain. *J. Immunol.* 1993, 151, 5742–5750. [CrossRef]
- 43. Zillikens, D.; Rose, P.A.; Balding, S.D.; Liu, Z.; Olague-Marchan, M.; Diaz, L.A.; Giudice, G.J. Tight Clustering of Extracellular BP180 Epitopes Recognized by Bullous Pemphigoid Autoantibodies. *J. Investig. Dermatol.* 1997, 109, 573–579. [CrossRef] [PubMed]
- 44. Egan, C.A.; Taylor, T.B.; Petersen, M.J.; Meyer, L.J.; Zone, J.J. Bullous Pemphigoid Sera that Contain Antibodies to BPAg2 also Contain Antibodies to LABD97 that Recognize Epitopes Distal to the NC16A Domain. *J. Investig. Dermatol.* 1999, 112, 148–152. [CrossRef] [PubMed]
- 45. Feldrihan, V.; Licarete, E.; Florea, F.; Cristea, V.; Popescu, O.; Sitaru, C.; Chiriac, M.T. IgG antibodies against immunodominant C-terminal epitopes of BP230 do not induce skin blistering in mice. *Hum. Immunol.* **2014**, *75*, 354–363. [CrossRef]
- 46. Makita, E.; Matsuzaki, Y.; Fukui, T.; Matsui, A.; Minakawa, S.; Nakano, H.; Ito, K.; Kijima, H.; Sawamura, D. Autoantibodies to BPAG1e Trigger Experimental Bullous Pemphigoid in Mice. *J. Investig. Dermatol.* **2020**, *141*, 1167–1176.e3. [CrossRef]
- 47. Freire, P.C.; Muñoz, C.H.; Stingl, G. IgE autoreactivity in bullous pemphigoid: Eosinophils and mast cells as major targets of pathogenic immune reactants. *Br. J. Dermatol.* **2017**, *177*, 1644–1653. [CrossRef]

Antibodies 2022, 11, 44 10 of 11

48. Lin, L.; Hwang, B.-J.; Culton, D.A.; Li, N.; Burette, S.; Koller, B.H.; Messingham, K.A.; Fairley, J.A.; Lee, J.J.; Hall, R.P.; et al. Eosinophils Mediate Tissue Injury in the Autoimmune Skin Disease Bullous Pemphigoid. *J. Investig. Dermatol.* 2018, 138, 1032–1043. [CrossRef]

- 49. Shih, Y.C.; Yuan, H.; Shen, J.; Zheng, J.; Pan, M. BP230 IgE autoantibodies in topical-steroid-resistant bullous pemphigoid. J. Dermatol. 2021, 48, 1372–1380. [CrossRef]
- 50. Powell, A.M.; Black, M.M. Epitope spreading: Protection from pathogens, but propagation of autoimmunity? *Clin. Exp. Dermatol.* **2001**, *26*, 427–433. [CrossRef]
- 51. Di Zenzo, G.; Grosso, F.; Terracina, M.; Mariotti, F.; De Pità, O.; Owaribe, K.; Mastrogiacomo, A.; Sera, F.; Borradori, L.; Zambruno, G. Characterization of the anti-BP180 autoantibody reactivity profile and epitope mapping in bullous pemphigoid patients. *J. Investig. Dermatol.* **2004**, 122, 103–110. [CrossRef] [PubMed]
- 52. Mariotti, F.; Grosso, F.; Terracina, M.; Ruffelli, M.; Cordiali-Fei, P.; Sera, F.; Zambruno, G.; Mastrogiacomo, A.; Di Zenzo, G. Development of a novel ELISA system for detection of anti-BP180 IgG and characterization of autoantibody profile in bullous pemphigoid patients. *Br. J. Dermatol.* **2004**, *151*, 1004–1010. [CrossRef] [PubMed]
- 53. Di Zenzo, G.; Thoma-Uszynski, S.; Calabresi, V.; Fontao, L.; Hofmann, S.C.; Lacour, J.-P.; Sera, F.; Bruckner-Tuderman, L.; Zambruno, G.; Borradori, L.; et al. Demonstration of Epitope-Spreading Phenomena in Bullous Pemphigoid: Results of a Prospective Multicenter Study. *J. Investig. Dermatol.* **2011**, 131, 2271–2280. [CrossRef] [PubMed]
- 54. Di Zenzo, G.; Calabresi, V.; Olasz, E.B.; Zambruno, G.; Yancey, K.B. Sequential Intramolecular Epitope Spreading of Humoral Responses to Human BPAG2 in a Transgenic Model. *J. Investig. Dermatol.* **2010**, *130*, 1040–1047. [CrossRef] [PubMed]
- 55. Thoma-Uszynski, S.; Uter, W.; Schwietzke, S.; Schuler, G.; Borradori, L.; Hertl, M. Autoreactive T and B Cells from Bullous Pemphigoid (BP) Patients Recognize Epitopes Clustered in Distinct Regions of BP180 and BP230. *J. Immunol.* **2006**, 176, 2015–2023. [CrossRef] [PubMed]
- 56. Inoue, T.; Yagami, A.; Iwata, Y.; Ishii, N.; Hashimoto, T.; Matsunaga, K. Mucous membrane pemphigoid reactive only with BP230. *J. Dermatol.* **2016**, *43*, 1228–1229. [CrossRef]
- 57. Ohata, C.; Ishii, N.; Koga, H.; Fukuda, S.; Tateishi, C.; Tsuruta, D.; Furumura, M.; Hashimoto, T. Coexistence of autoimmune bullous diseases (AIBDs) and psoriasis: A series of 145 cases. *J. Am. Acad. Dermatol.* **2015**, *73*, 50–55. [CrossRef]
- 58. Dainichi, T.; Kabashima, K. Interaction of Psoriasis and Bullous Diseases. Front. Med. 2018, 5, 222. [CrossRef]
- 59. Hashimoto, T.; Ohzono, A.; Teye, K.; Numata, S.; Hiroyasu, S.; Tsuruta, D.; Hachiya, T.; Kuroda, K.; Hashiguchi, M.; Kawakami, T.; et al. Detection of IgE autoantibodies to BP180 and BP230 and their relationship to clinical features in bullous pemphigoid. *Br. J. Dermatol.* **2016**, *177*, 141–151. [CrossRef]
- 60. Ren, Z.; Hsu, D.; Brieva, J.; Silverberg, N.; Langan, S.; Silverberg, J. Hospitalization, inpatient burden and comorbidities associated with bullous pemphigoid in the USA. *Br. J. Dermatol.* **2016**, 176, 87–99. [CrossRef]
- 61. Lai, Y.; Yew, Y.; Lambert, W.; Lai, Y.; Yew, Y.; Lambert, W. Bullous pemphigoid and its association with neurological diseases: A systematic review and meta-analysis. *J. Eur. Acad. Dermatol. Venereol.* **2016**, *30*, 2007–2015. [CrossRef] [PubMed]
- 62. Försti, A.-K.; Jokelainen, J.; Ansakorpi, H.; Seppänen, A.; Majamaa, K.; Timonen, M.; Tasanen, K. Psychiatric and neurological disorders are associated with bullous pemphigoid—A nationwide Finnish Care Register study. *Sci. Rep.* **2016**, *6*, 37125. [CrossRef] [PubMed]
- 63. Teixeira, V.B.; Cabral, R.; Brites, M.M.; Vieira, R.; Figueiredo, A. Bullous pemphigoid and comorbidities: A case-control study in Portuguese patients. *An. Bras. Dermatol.* **2014**, *89*, 274–278. [CrossRef] [PubMed]
- 64. Stander, S.; Hammers, C.M.; Vorobyev, A.; Schmidt, E.; Hundt, J.E.; Sadik, C.D.; Lange, T.; Zillikens, D.; Kridin, L.K. Coexistence of bullous pemphigoid with neuropsychiatric comorbidities is associated with anti-BP230 seropositivity. *J. Eur. Acad. Dermatol. Venereol.* **2021**, *35*, 2067–2073. [CrossRef] [PubMed]
- 65. Petrera, M.R.; Tampoia, M.; Guida, S.; Abbracciavento, L.; Fumarulo, R.; Foti, C. Bullous Pemphigoid and Neurologic Diseases: Toward a Specific Serologic Profile? *Endocr. Metab. Immune Disord. Drug Targets* **2018**, *18*, 662–664. [CrossRef] [PubMed]
- Kokkonen, N.; Herukka, S.-K.; Huilaja, L.; Kokki, M.; Koivisto, A.M.; Hartikainen, P.; Remes, A.M.; Tasanen, K. Increased Levels
  of the Bullous Pemphigoid BP180 Autoantibody Are Associated with More Severe Dementia in Alzheimer's Disease. *J. Investig. Dermatol.* 2017, 137, 71–76. [CrossRef]
- 67. Recke, A.; Oei, A.; Hübner, F.; Fechner, K.; Graf, J.; Hagenah, J.; May, C.; Woitalla, D.; Salmen, A.; Zillikens, D.; et al. Parkinson disease and multiple sclerosis are not associated with autoantibodies against structural proteins of the dermal-epidermal junction. *Br. J. Dermatol.* **2016**, *175*, 407–409. [CrossRef]
- 68. Laffitte, E.; Burkhard, P.R.; Fontao, L.; Jaunin, F.; Saurat, J.-H.; Chofflon, M.; Borradori, L. Bullous pemphigoid antigen 1 isoforms: Potential new target autoantigens in multiple sclerosis? *Br. J. Dermatol.* **2005**, *152*, 537–540. [CrossRef]
- 69. Horie, M.; Watanabe, K.; Bepari, A.K.; Nashimoto, J.; Araki, K.; Sano, H.; Chiken, S.; Nambu, A.; Ono, K.; Ikenaka, K.; et al. Disruption of actin-binding domain-containing Dystonin protein causes *dystonia musculorum* in mice. *Eur. J. Neurosci.* **2014**, 40, 3458–3471. [CrossRef]
- 70. Murrell, D.F.; Daniel, B.S.; Joly, P.; Borradori, L.; Amagai, M.; Hashimoto, T.; Caux, F.; Marinovic, B.; Sinha, A.A.; Hertl, M.; et al. Definitions and outcome measures for bullous pemphigoid: Recommendations by an international panel of experts. *J. Am. Acad. Dermatol.* **2011**, *66*, 479–485. [CrossRef]
- 71. Sun, C.; Chang, B.; Gu, H. Non-bullous lesions as the first manifestation of bullous pemphigoid: A retrospective analysis of 24 cases. *J. Dermatol. Treat.* **2009**, 20, 233–237. [CrossRef] [PubMed]

Antibodies 2022, 11, 44 11 of 11

72. Bernhard, J.D. Do anti-basement membrane zone antibodies cause some cases of 'senile pruritus'? *Arch. Dermatol.* **1997**, 133, 1049–1050. [CrossRef] [PubMed]

- 73. Desai, N.; Allen, J.; Ali, I.; Venning, V.; Wojnarowska, F. Autoantibodies to basement membrane proteins BP180 and BP230 are commonly detected in normal subjects by immunoblotting. *Australas. J. Dermatol.* **2008**, *49*, 137–141. [CrossRef] [PubMed]
- 74. Hachisuka, H.; Kurose, K.; Karashima, T.; Mori, O.; Maeyama, Y. Serum from normal elderly individuals contains anti-basement membrane zone antibodies. *Arch. Dermatol.* **1996**, *132*, 1201–1205. [CrossRef] [PubMed]
- 75. Wieland, C.N.; Comfere, N.I.; Gibson, L.E.; Weaver, A.L.; Krause, P.K.; Murray, J.A. Anti-bullous pemphigoid 180 and 230 anti-bodies in a sample of unaffected subjects. *Arch. Dermatol.* **2010**, *146*, 21–25. [CrossRef] [PubMed]
- 76. Bakker, C.V.; Terra, J.B.; Pas, H.H.; Jonkman, M.F. Bullous pemphigoid as pruritus in the elderly: A common presentation. *JAMA Dermatol.* **2013**, 149, 950–953. [CrossRef] [PubMed]
- 77. Feliciani, C.; Caldarola, G.; Kneisel, A.; Podstawa, E.; Pfütze, M.; Pfützner, W.; Hertl, M. IgG autoantibody reactivity against bullous pemphigoid (BP) 180 and BP230 in elderly patients with pruritic dermatoses. *Br. J. Dermatol.* 2009, 161, 306–312. [CrossRef]
- 78. Hofmann, S.; Tamm, K.; Hertl, M.; Borradori, L. Diagnostic value of an enzyme-linked immunosorbent assay using BP180 recombinant proteins in elderly patients with pruritic skin disorders. *Br. J. Dermatol.* **2003**, *149*, 910–912. [CrossRef]
- 79. Jedlickova, H.; Racovska, J.; Niedermeier, A.; Feit, J.; Hertl, M. Anti-basement membrane zone antibodies in elderly patients with pruritic disorders and diabetes mellitus. *Eur. J. Dermatol.* **2008**, *18*, 534–538. [CrossRef]
- 80. Rieckhoff-Cantoni, L. Frequency of Bullous Pemphigoid—like Antibodies as Detected by Western Immunoblot Analysis in Pruritic Dermatoses. *Arch. Dermatol.* **1992**, *128*, 791. [CrossRef]
- 81. Gary, A.; Louison, C.J.-B.; Helot, M.-F.; Gilbert, D.; Bernard, P.; Roujeau, J.-C.; Bedane, C.; Delaporte, E.; Viallant, L.; Dreno, B.; et al. Relationship between clinical findings of patients with bullous pemphigoid and antigens recognized by their circulating antibasement membrane zone antibodies. *Ann. Dermatol. Venereol.* **2004**, *131*, 333–337. [CrossRef]
- 82. Didona, D.; Scarsella, L.; Fehresti, M.; Solimani, F.; Juratli, H.A.; Göbel, M.; Mühlenbein, S.; Holiangu, L.; Pieper, J.; Korff, V.; et al. Autoreactive Peripheral Blood T Helper Cell Responses in Bullous Pemphigoid and Elderly Patients with Pruritic Disorders. *Front. Immunol.* 2021, 12, 569287. [CrossRef] [PubMed]
- 83. Lamberts, A.; Kotnik, N.; Diercks, G.; Meijer, J.; Di Zenzo, G.; Pas, H.; Jonkman, M.; Gibbs, B.; Raap, U.; Horváth, B. IgE autoantibodies in serum and skin of non-bullous and bullous pemphigoid patients. *J. Eur. Acad. Dermatol. Venereol.* **2020**, 35, 973–980. [CrossRef]
- 84. Deotto, M.L.; Spiller, A.; Sernicola, A.; Alaibac, M. Bullous pemphigoid: An immune disorder related to aging (Review). *Exp. Ther. Med.* **2021**, 23, 1–8. [CrossRef] [PubMed]
- 85. Wada, M.; Nishie, W.; Ujiie, H.; Izumi, K.; Iwata, H.; Natsuga, K.; Nakamura, H.; Kitagawa, Y.; Shimizu, H. Epitope-Dependent Pathogenicity of Antibodies Targeting a Major Bullous Pemphigoid Autoantigen Collagen XVII/BP180. *J. Investig. Dermatol.* **2016**, 136, 938–946. [CrossRef] [PubMed]