



## Ammonia rises from the ashes!

### To the Editor:

We read with great interest the study by Hadjihambi *et al.*<sup>1</sup> showing that oxygen concentrations were reduced in the brains of rats with cirrhosis, which was probably mediated by hyperammonemia. The authors suggest that this brain hypoxia could participate in the pathogenesis of hepatic encephalopathy (HE), which is still a matter of debate.<sup>2</sup>

With respect to this, we would like to report our clinical experience of a 35-year-old woman who was admitted to the intensive care unit (ICU) for coma (Glasgow coma scale at 3), variceal bleeding and shock, revealing decompensated alcohol-related cirrhosis. Control of bleeding was rapidly obtained by vasoactive drugs and banding. She displayed hyperammonemia at 106 mmol/L. Neurological examination was unremarkable; specifically, there were no focal signs and an electroencephalogram showed diffuse slowing without any epileptic discharge. Coma was rapidly resolute with symptomatic ICU measures and lactulose through the nasogastric tube. Surprisingly, brain MRI revealed a diffuse cortical hypersignal (Fig. 1A). The patient was discharged at day 15 with mild neurological impairment, short-span memory loss and attention complaints. She stopped alcohol and was monitored regularly in our outpatient clinics. Control brain MRI performed 3 months after ICU discharge showed partial disappearance (Fig. 1B) and the one performed at 6 months the total disappearance of cortical hypersignals (Fig. 1C). Currently, cirrhosis is recompensated and all cognitive complaints have disappeared.

Diffuse cortical hypersignals on T2-weighted or FLAIR-weighted sequences are classically observed on brain MRI in a limited number of circumstances almost all associated with hypoxemia: cardiac arrest, severe hypoglycemia, status epilepticus or mitochondrial disease.<sup>3</sup> Rarely those abnormalities are observed in Creutzfeldt-Jakob disease. Very similar abnormalities have been described in some case reports in HE, but their pathogenesis was unclear.<sup>4</sup> We hypothesize that cortical hypersignals on brain MRI in HE are related to decreased cortical oxygenation mediated by hyperammonemia, as described by Hadjihambi *et al.*,<sup>1</sup> potentially compromising brain energy metabolism as previously shown by us and others.<sup>5,6</sup> We would like to outline that brain lesions were reversible in our case with strict control of ammonemia, together with control of bleeding and symptomatic ICU management.



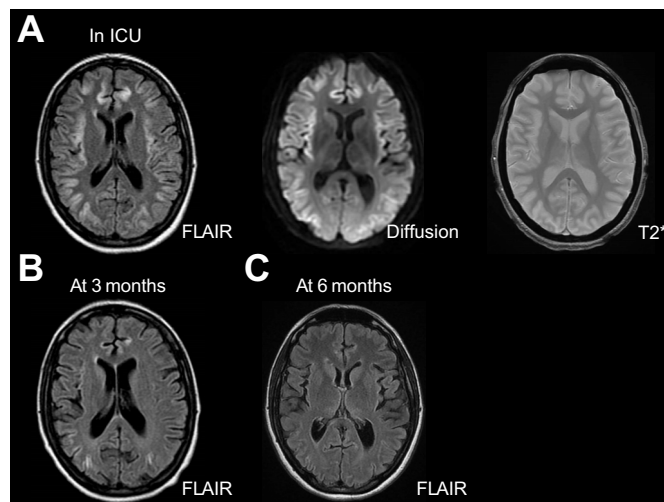

**Fig. 1. Brain MRI** (A) MRI imaging in ICU showing diffuse cortical hypersignals on both FLAIR and diffusion-weighted sequences. T2\* weighted sequence was normal (B) Partial disappearance of the cortical hypersignals at 3 months; (C) Total disappearance of the cortical hypersignals at 6 months. FLAIR, fluid attenuated inversion recovery; ICU, intensive care unit.

The reversibility of HE is debated after liver transplantation, even if neuropsychological sequelae do not perfectly mimic HE symptoms.<sup>7</sup> The combination of long periods of hyperammonemia before transplantation and a second hit (namely hypovolemia which is inherent to the liver transplantation procedure, especially the anhepatic phase) could be responsible for altered brain oxygenation. Hence, a strict control of ammonia levels before transplantation could be an appealing strategy to avoid neurological sequelae.<sup>8</sup>

Finally, hyperammonemia and its clinical consequences have been completely revisited lately, in both acute and outpatient settings.<sup>9,10</sup> Going back to basics, we provide evidence of the utility of strict ammonia control in clinical situations favoring hypoxia, which are very frequent in patients with decompensated cirrhosis.

### Financial support

The authors received no financial support to produce this manuscript.

### Conflicts of interest

The authors have nothing to disclose.

Please refer to the accompanying ICMJE disclosure forms for further details.

### Authors' contributions

Nicolas Weiss and Dominique Thabut wrote this manuscript and reviewed it critically.

Received 4 August 2022; accepted 9 August 2022; ; available online 18 August 2022

**Supplementary data**

Supplementary data to this article can be found online at <https://doi.org/10.1016/j.jhepr.2022.100559>.

**References**

- [1] Hadjihambi A, Cudalbu C, Pierzchala K, Simicic D, Donnelly C, Konstantinou C, et al. Abnormal brain oxygen homeostasis in an animal model of liver disease. *JHEP Rep* 2022 Aug;4(8):100509.
- [2] Weiss N, Jalan R, Thabut D. Understanding hepatic encephalopathy. *Intensive Care Med* 2018 Feb;44(2):231–234.
- [3] Koksels Y, Benson J, Huang H, Gencturk M, McKinney AM. Review of diffuse cortical injury on diffusion-weighted imaging in acutely encephalopathic patients with an acronym: 'crumpled'. *Eur J Radiol Open* 2018;5:194–201.
- [4] Arnold SM, Els T, Spreer J, Schumacher M. Acute hepatic encephalopathy with diffuse cortical lesions. *Neuroradiology* 2001 Jul;43(7):551–554.
- [5] Clément MA, Bosoi CR, Oliveira MM, Tremblay M, Bêmeur C, Rose CF. Bile-duct ligation renders the brain susceptible to hypotension-induced neuronal degeneration: implications of ammonia. *J Neurochem* 2021 May;157(3):561–573.
- [6] Weiss N, Barbier Saint Hilaire P, Colsch B, Isnard F, Attala S, Schaefer A, et al. Cerebrospinal fluid metabolomics highlights dysregulation of energy metabolism in overt hepatic encephalopathy. *J Hepatol* 2016 Dec;65(6):1120–1130.
- [7] Campagna F, Montagnese S, Schiff S, Biancardi A, Mapelli D, Angeli P, et al. Cognitive impairment and electroencephalographic alterations before and after liver transplantation: what is reversible? *Liver Transpl* 2014 Aug;20(8):977–986.
- [8] Weiss N, Thabut D. Neurological complications occurring after liver transplantation: role of risk factors, hepatic encephalopathy, and acute (on chronic) brain injury. *Liver Transpl* 2019 Mar;25(3):469–487.
- [9] null Shalimar, Sheikh MF, Mookerjee RP, Agarwal B, Acharya SK, Jalan R. Prognostic role of ammonia in patients with cirrhosis. *Hepatology* 2019 Sep;70(3):982–994.
- [10] Tranah TH, Ballester MP, Carbonell-Asins JA, Ampuero J, Alexandrino G, Caracostea A, et al. Plasma ammonia levels predict hospitalisation with liver-related complications and mortality in clinically stable outpatients with cirrhosis. *J Hepatol* 2022 Jul 21. S0168–8278(22)02947-6.

Nicolas Weiss<sup>1</sup>  
Dominique Thabut<sup>2,\*</sup>

<sup>1</sup>Sorbonne Université, AP-HP.Sorbonne Université, Hôpital de la Pitié-Salpêtrière, Département de Neurologie, Unité de Médecine Intensive Réanimation à Orientation Neurologique, Paris, France & Brain Liver Pitié-Salpêtrière (BLIPS) Study Group, INSERM UMR\_S 938, Centre de Recherche Saint-Antoine, Maladies Métaboliques, Biliaires et Fibro-inflammatoire Du Foie, Institute of Cardiometabolism and Nutrition (ICAN), Paris, France & Groupe de Recherche Clinique en REanimation et Soins Intensifs Du Patient en Insuffisance Respiratoire Aiguë (GRC-RESPIRE) Sorbonne Université, Paris, France;

<sup>2</sup>Sorbonne Université, AP-HP.Sorbonne Université, Hôpital de la Pitié-Salpêtrière, Service D'hépatogastroentérologie, Unité de Soins Intensifs D'hépatologie, Paris, France & Brain Liver Pitié-Salpêtrière (BLIPS) Study Group, INSERM UMR\_S 938, Centre de Recherche Saint-Antoine, Maladies Métaboliques, Biliaires et Fibro-inflammatoire Du Foie, Institute of Cardiometabolism and Nutrition (ICAN), Paris, France

\* Corresponding author. Address: Sorbonne Université, Service d'hépatogastroentérologie, AP-HP, Sorbonne Université, Hôpital Pitié-Salpêtrière, 47-83, boulevard de l'hôpital, 75013 Paris, France. Tel.: +33(0)1.42.16.00.00, fax : +33(0)1.42.16.00.01. E-mail address: [dominique.thabut@aphp.fr](mailto:dominique.thabut@aphp.fr) (D. Thabut).