



## Mechanic's Hand heralding Relapse in an Indian Adolescent with Anti-MDA5 Positive Juvenile Dermatomyositis

Keya Ganatra<sup>1</sup> , Rohit Aggarwal<sup>2</sup> , Latika Gupta<sup>3</sup> 

<sup>1</sup>Seth Gordhandas Sunderdas Medical College & King Edward Memorial Hospital, Mumbai, India, <sup>2</sup>Department of Medicine, University of Pittsburgh, Pittsburgh, PA, United States, <sup>3</sup>Department of Clinical Immunology and Rheumatology, Sanjay Gandhi Postgraduate Institute of Medical Sciences, Lucknow, India

### ABSTRACT

Anti-MDA5 antibodies characterise a distinct phenotype of dermatomyositis in adults as well as children, with ethnic disparity in clinical presentation and severity. They often present as a diagnostic conundrum with rash, ulceration, and polyarthritis, but minimal muscle disease. Mechanic's hands are typically associated with anti-synthetase syndrome, but their presence in anti-MDA5 antibody positive patients, although reported, is not well known. We present the case of a boy in whom mechanic's hand heralded a relapse of juvenile dermatomyositis which was suspected based on remotely assessed patient-reported outcome measures on teleconsultation. This report suggests that mechanic's hands should also prompt testing for myositis antibodies including anti-MDA5 in Indian children with JDM. Diligent awareness of the condition, and timely use of patient reported outcome measures of muscle power and skin assessment may guide management while delivering remote care in challenging situations such as a global pandemic.

*Mediterr J Rheumatol* 2022;33(2):268-70

<https://doi.org/10.31138/mjr.33.2.268>

Article Submitted: 24 Mar 2021; Revised Form: 12 Jun 2021; Article Accepted: 25 Jun 2021; Available Online: 30 Jun 2022

**Keywords:** autoimmune myositis, juvenile dermatomyositis, anti-MDA5 antibodies

Dear Editor,

An 18-year-old boy diagnosed with juvenile dermatomyositis (JDM) three years ago in remission on Methotrexate presented with erythematous rashes after disrupted medication supply due to logistic challenges during the COVID-19 pandemic. A relapse was suspected on Teleconsultation with a two-minute walk distance of 147.9 metres (normal >180 metres) and ten times arm lift time of 12.02 seconds (normal ~10-12 seconds). Physical examination confirmed relapse, with initial development of mechanic's hands,

#### Corresponding Author:

Latika Gupta  
Department of Clinical Immunology and  
Rheumatology  
Sanjay Gandhi Postgraduate Institute of  
Medical Sciences, Lucknow, India  
E-mail: drlatikagupta@gmail.com

followed a week later by a periorbital Heliotrope rash, Gottron's papules, patchy alopecia, and hyperpigmentation of ear lobes in areas of previous healed rashes (figure 1A-F). Manual muscle testing 8 score was 61 (maximum of 80) and muscle enzymes elevated (CK 213 U/l, LDH 1013 U/l, AST 140 U/l, ALT 81 U/l). The patient had no dyspnea, shortness of breath or other respiratory symptoms. On initial presentation 3 years ago, he was diagnosed with anti-Melanoma Differentiation Associated protein (MDA5) antibodies associated JDM when he presented with classic JDM rashes, muscle weakness, and bilateral basal ground glass opacities on contrast enhanced CT of chest suggestive of interstitial lung disease (ILD). However, the patient had no rash indicative of mechanic's hands at the time of initial presentation. Anti-MDA5 antibodies characterise a distinct phenotype



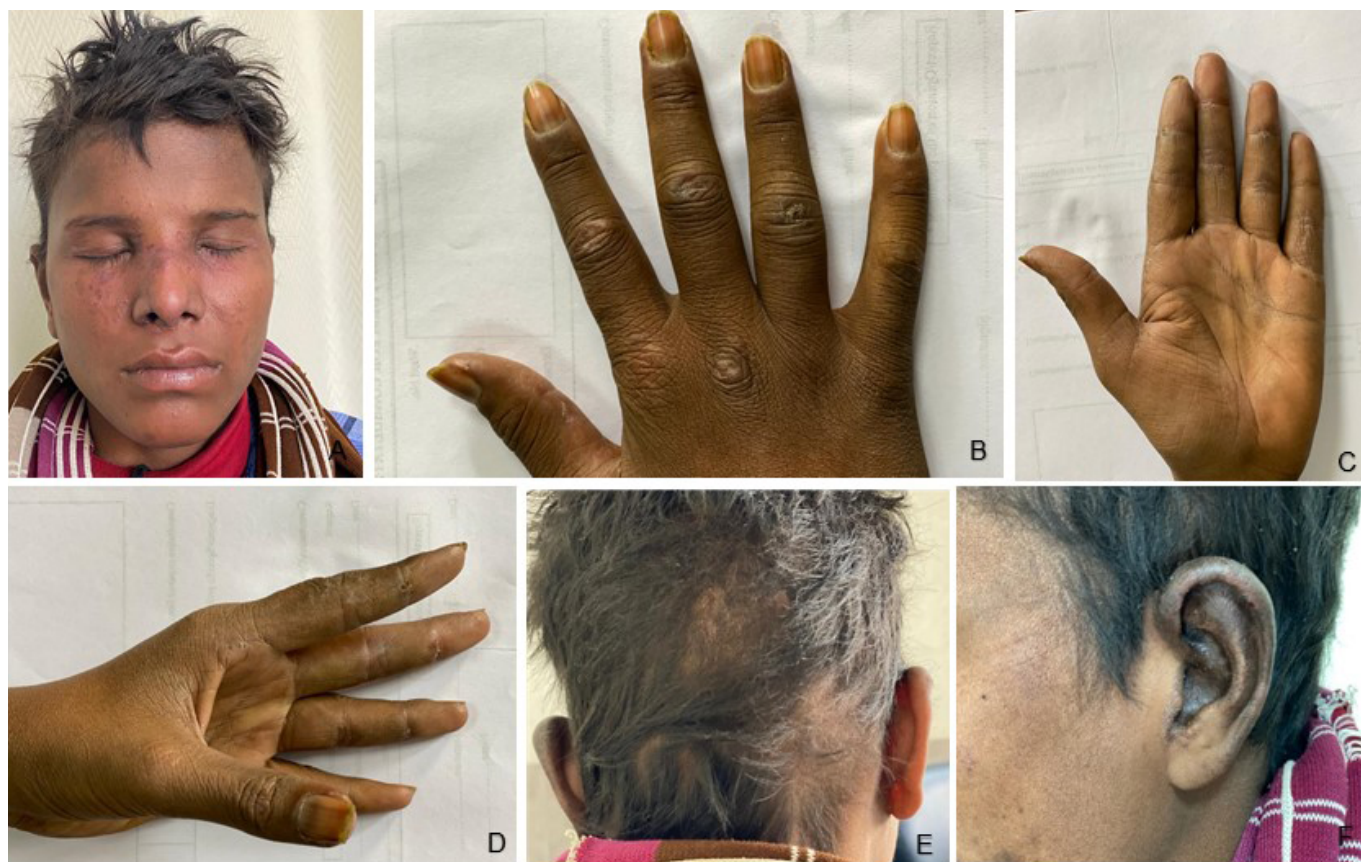

**Figures:** (A) Heliotrope Rash and lip oedema (B) Gottron's papules (C, D) Mechanic's hand (E) Patchy alopecia (F) Hyperpigmentation of ear lobes.

in adults as well as children, with ethnic disparity in clinical presentation and severity.<sup>1</sup> They often present as a diagnostic conundrum with rash, ulceration, and polyarthritis but minimal muscle disease. Severe forms of ILD are reportedly limited to the Japanese population. This case suggests that a similar phenotype may be manifest in Indian adolescents with JDM in association with chronic ILD.<sup>3</sup> Mechanic's hands are typically associated with anti-synthetase syndrome but its presence in anti-MDA5 antibody positive patients, although reported, is not well known.<sup>2,3</sup> Thus, mechanic's hand should also prompt testing for myositis antibodies including anti-MDA5 in Indian children with JDM. Diligent awareness of the condition, and timely use of remote measures of muscle power and skin assessment may guide management while delivering remote care in challenging situations, such as a global pandemic.<sup>4</sup>

#### KEY FEATURES:

1. The presence of Mechanic's hands in anti-MDA5 antibody positive patients, although reported, is not well known.

2. This report suggests that mechanic's hands should also prompt testing for myositis antibodies including anti-MDA5 in Indian children with JDM.

#### CONFLICT OF INTEREST

The authors declare no conflict of interest.

#### AUTHOR CONTRIBUTIONS

All authors were involved in the writing and editing of the manuscript.

#### ETHICAL APPROVAL

The patient consented to publication of his radiology findings, pathology findings and case data.

#### REFERENCES

1. Tansley SL, Betteridge ZE, Gunawardena H, Jacques TS, Owens CM, Pilkington C, et al. Anti-MDA5 autoantibodies in juvenile dermatomyositis identify a distinct clinical phenotype: a prospective cohort study. *Arthritis Res Ther* 2014;16:R138.
2. Allenbach Y, Uzunhan Y, Toquet S, Leroux G, Gally L, Marquet A, et al. Different phenotypes in dermatomyositis associated with anti-MDA5 antibody: Study of 121 cases. *Neurology* 2020 J;95:e70-8.
3. Gupta L, Naveen R, Gaur P, Agarwal V, Aggarwal R. Myositis-

- specific and myositis-associated autoantibodies in a large Indian cohort of inflammatory myositis. *Semin Arthritis Rheum* 2021;51:113–20.
4. Gupta L, Lilleker JB, Agarwal V, Chinoy H, Aggarwal R. COVID-19 and myositis – unique challenges for patients. *Rheumatology* 2021;60:907–10.