ORIGINAL ARTICLE



E-Cigarette, or Vaping, Product Use Associated Lung Injury (EVALI) with Acute Respiratory Failure in Three Adolescent Patients: a Clinical Timeline, Treatment, and Product Analysis

Ramya Billa¹ · Cody Tigges¹ · Niranjan Vijayakumar¹ · Joshua Radke² · Caitlin Pedati³ · Rebecca Weiner¹ · Daniel McCabe²

Received: 19 December 2019 / Revised: 19 February 2020 / Accepted: 20 February 2020 / Published online: 19 March 2020 🛞 American College of Medical Toxicology 2020

Abstract

Introduction E-cigarette, or vaping, product use associated lung injury (EVALI) has become a recent concern among public health officials. Factors that contribute to the concern include an increasing number of cases over time, the severity of the illness, and an unknown understanding of the pathophysiology and etiology of the illness.

Case Series We cared for three adolescent patients with acute respiratory failure secondary to EVALI. All three patients were treated with high-dose steroids in addition to antimicrobials, which resulted in clinical improvement and resolution of their respiratory failure. Pulmonary function testing was performed on these previously healthy patients both acutely and subacutely. Additionally, we report the results from the laboratory analysis of one vaping device fluid which revealed previously unpublished components within these products.

Discussion EVALI is a recent public health concern without a known etiology which can cause life-threatening lung injury in patients without prior lung pathology. We hope these cases will highlight the importance of return precautions in adolescents with vague respiratory symptoms and provide a cautionary tale to providers while they counsel patients regarding the use of these products.

Keywords EVALI · ARDS · Vaping · Lung injury

Introduction

E-cigarette, or vaping, product use associated lung injury (EVALI) has become a recent alarming public health concern [1-8]. Factors that contribute to the concern include an increasing number of cases over time, the severity of the illness, and an unknown understanding of

Responsible Editor: Richard Wang, DO

- ¹ Stead Family Department of Pediatrics, University of Iowa, Iowa City, IA, USA
- ² Department of Emergency Medicine, University of Iowa, Iowa City, IA, USA
- ³ Iowa Department of Public Health, Des Moines, IA, USA

the pathophysiology and etiology of the illness. Although a single etiology and the mechanism of toxicity are not known, patients tend to have a similar clinical course, starting with initial malaise and vague gastrointestinal symptoms, with a subsequent development of cough, dyspnea, and fevers. The patients can develop radiographic findings of bilateral pulmonary opacities [9], and they can progress to respiratory failure in severe cases. Herein, we report three recent cases of EVALI, all of whom initially reported to an outpatient clinic and were diagnosed with pneumonia, before progressive deterioration required admission to our Pediatric Intensive Care Unit (PICU). None of the three patients had prior lung pathology. They were treated with highdose steroids, had pulmonary function testing at the day of discharge, and quantitative analysis was completed on one of the products. All three patients and their parents provided verbal and written consent for this report; this case series was deemed exempt by our Institutional Review Board.

Daniel McCabe daniel-j-mccabe@uiowa.edu

Patient 1

A 15-year-old male with no significant past medical history (no prior pulmonary diagnoses and no daily medications) presented with a five-day history of cough progressing to respiratory failure. Due to increasing dyspnea, fevers, and selfresolving diarrhea, he presented to an urgent care clinic where he was found to be hypoxemic with an oxygen saturation (SpO₂) of 86% on room air. He was subsequently taken to a local emergency department (ED) and admitted to the hospital due to hypoxemia, fever (39.1 °C), tachycardia (132/min), and tachypnea (22/min). He received acetaminophen, nebulized albuterol and ipratropium, and supplemental oxygen. Over the following day, his support was escalated to high-flow nasal cannula (HFNC) due to worsening respiratory distress. He was transferred to our PICU after receiving ceftriaxone and azithromycin for a working diagnosis of pneumonia.

On admission to our PICU he was tachycardic (110/min), normotensive (103/84 mmHg), and afebrile. His respiratory rate was 13/min with Spo2 95% on HFNC 0.5 FiO₂ (20L/ min). A chest x-ray (CXR) revealed bilateral opacities which had worsened since time of admission (Fig. 1). Further history revealed he was using a tetrahydrocannabinol (THC) oil vaporizer ("vape") almost daily for one year. He used multiple products from multiple sources over this time period. Five days prior to admission, he inhaled from a vape pen and immediately felt a "burning in his lungs" which he had not experienced before.

A chest CT (computed tomography) was obtained on day 3 of hospitalization, and results showed diffuse central ground glass opacities with air bronchograms most notable in bilateral lower lobes (Fig. 1). His respiratory failure continued to progress, and he was intubated on day 6 of hospitalization (Table 1). He had a negative infectious workup including respiratory pathogen panel (influenza A [includes H1N1/2009]; influenza B; parainfluenza 1, 2, 3, and 4; respiratory syncytial virus A and B; adenovirus; human metapneumovirus; human rhinovirus/ enterovirus; coronavirus; Chlamydia pneumoniae; and Mycoplasma pneumoniae), Histoplasma urine antigen and Legionella urine antigen, urinalysis, urine culture, respiratory culture, and blood cultures. A hypersensitivity pneumonitis panel (antibodies directed at Aspergillus fumigatus #1, A. fumigatus #2, A. fumigatus #3, A. fumigatus #6, A. flavus, Aureobasidium pullulans, pigeon serum, Micropolyspora faeni, Thermoactinomyces vulgaris #1, T. candidus, Saccharomonospora viridis, Phoma betae [fungi/mold, IgE], pork [food, IgE], beef [food, IgE], and Animal Feather Mix [IgE]) was also negative. The patient was started on methylprednisolone 30 mg (0.5 mg/kg) IV every 12 hours on the day of intubation (day 5 of admission). His respiratory status improved, and he was extubated on day 16 of hospitalization. He was discharged with a prednisone taper, and outpatient pulmonology evaluation revealed nearly normal pulmonary function testing (PFTs; Table 2).

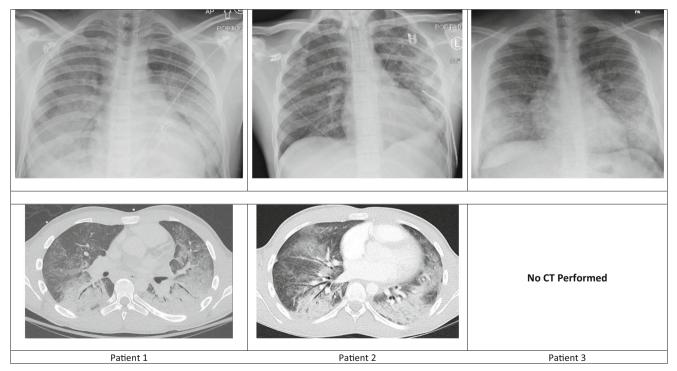

Fig. 1 Radiographic images of the patients' lungs early in the course of admission. Top row illustrates the chest x-ray which corresponds to the chest CT images shown in the second row.

	Day	-5	-2	0	1	2	3	4	5	6	7	8	9	11
Patient 1	Temperature (°C)	37.3	37.5	37.5	36.9	37	36.5	36.6	36.2	36	36.2	36.5	36.9	37.5
	HR	103	50	50	48	112	69	65	51	58	56	68	58	48
	RR	39	50	25	25	26	18	23	15	20	19	22	15	24
	Mode of support	HFNC	HFNC	MV	MV	MV	MV	MV	MV	MV	MV	MV	HFNC	RA
	FIO ₂	0.6	0.9	0.6	0.63	0.6	0.6	0.55	0.52	0.65	0.55	0.4	0.4	0.21
	SpO ₂ (%)	99	94	93	95	96	98	93	92	94	98	96	98	97
	S/F ratio	165	104.4	155	150.8	160	163.3	169.1	176.9	144.6	178.2	240	245	461.9
	P/F ratio	_	_	140	155.5	170	180	143.6	140.4	155.4	172.7	252.5	250	-
	OI	_	_	8.6	7.1	8.2	8.3	8.4	10.7	6.4	6.9	4.0	_	-
	CRP	21.3	20.0	7.9	5.8	2.9	1.3	1.0	0.8	0.8	< 0.5	-	< 0.5	-
Patient 2	Temperature (°C)			36.7	36.2	36.8	36.7	36.5	35.8	37.1	37	37.5	37.2	
	HR			68	60	50	49	59	62	52	52	67	67	
	RR			24	38	23	17	20	26	26	17	24	21	
	Mode of support			HFNC	HFNC	HFNC/MV	MV	MV	MV	HFNC	NC	RA	RA	
	FIO ₂			0.75	1.0	0.5	0.45	0.25	0.25	1.0	0.5	0.21	0.21	
	SpO ₂ (%)			97	97	100	95	92	94	95	94	95	95	
	S/F ratio			129.3	97	200	211.1	368	376	95	188	452.4	452.4	
	P/F ratio			_	178	252	273.3	332	292	_	-	-	_	
	OI			_	_	5.2	4.4	4.2	4.0	_	-	-	_	
	CRP			33.7	13.9	7.8	3.5	1.9	1.0	_	< 0.5	_	_	
Patient 3	Temperature (°C)			37.6	36.2	36.7	36.4	36.2						
	HR			104	67	67	73	72						
	RR			37	29	29	24	16						
	Mode of support			HFNC	HFNC	NC	RA	RA						
	FIO ₂			1.0	0.5	1.0	0.21	0.21						
	SpO ₂ (%)			96	87	98	92	94						
	S/F ratio			96	174	98	438.1	447.6						
	P/F ratio			_	_	-	_	_						
	OI			_	_	-	_	_						
	CRP			37.4	30.9	15.7	7.0	3.0						

Table 1Timeline of relevant vital signs and laboratory results. Vital signs were documented at 07:00 each day. Day 0, Day of methylprednisolonetreatment initiation.

HR, Heart rate (beats/min); RR, Respiratory rate (breaths/min)

Mode of support (RA, room air; NC, nasal cannula; HFNC, high flow nasal cannula; MV, mechanical ventilation)

FIO₂, Fraction of inspired oxygen; SpO₂, Peripheral oxygen saturation from pulse oximeter

S/F ratio, Saturation/FiO2 Ratio; P/F ratio, PaO2/FiO2 ratio

OI, Oxygenation index; $OI = (FiO_2 \times P_{AW})/P_aO_2$

CRP, C-reactive protein (mg/dL)

Patient 2

A 16-year-old male with no significant past medical history (no prior pulmonary diagnoses and no daily medications) presented with cough and dyspnea. He reported a headache 6 days prior to admission, for which he used a THC oil vaporizer. He had been vaping multiple products from multiple sources daily for almost 5 months to relieve anxiety. He had an episode of vomiting, fever (38.9 °C), and decreased appetite. He was evaluated by his primary care physician (PCP) after he developed worsening cough, chest tightness, and dyspnea, and was empirically started on azithromycin for clinical pneumonia. His symptoms progressed, and he presented to a local ED 3 days after PCP evaluation where he was found to be afebrile, tachypneic (39/min) with SpO₂ 94% on room air. CXR and chest CT both showed diffuse bilateral parenchymal and retrocardiac ground-glass airspace disease (Fig. 1). In addition to supplemental oxygen, he received ceftriaxone and 80 mg (2 mg/kg) methylprednisolone intravenously. He was transferred to our ED, where he was found to have progressive

Table 2Pulmonary function testing (PFT) for all three cases. All three cases had PFT performed on day of discharge from hospital. Post- broncho-dilator challenge not performed for Case 2 or 3. Follow-up PFT not performed for Case 3.

Patient	Age (years)/gender	Height (cm)	Day from discharge	PFT variables	Pre-bronchodilator		Post-bronchodilator		DLCO (% predicted)	
					Result	%Pred	Result	%Pred		
1	15/M	176	0	FVC (L) FEV ₁ (L)	4.18 3.23	88 80	4.29 3.48	91 87	20.2 (71)	
				FEV ₁ /FVC TLC (L)	0.77 5.93	101	0.81			
			21	FVC (L) FEV ₁ (L)	4.81 3.64	102 91	4.88 3.86	103 96	26.6 (94)	
				FEV ₁ /FVC TLC (L)	0.75 6.6	112	0.79			
2	16/M	164	0	FVC (L) FEV ₁ (L)	2.70 2.62	66 74	ND		15.6 (62)	
				FEV ₁ /FVC TLC (L)	0.97 4.38	89				
			52	FVC (L) FEV ₁ (L)	3.85 3.36	94 95	ND		22.6 (90)	
				FEV ₁ /FVC TLC (L)	0.87 4.82	98				
3	17/M	185	0	FVC (L) FEV ₁ (L)	4.61 3.57	83 76	ND		23.3 (70)	
				FEV ₁ /FVC TLC (L)	0.77 6.08	92 91				

FVC, Forced vital capacity; FEV1, Forced expiratory volume in 1 s; %Pred, Percent predicted; DLCO, Adjusted diffusing capacity of lung for carbon monoxide when corrected for hemoglobin in ml/min/mmHg; TLC, Total vital capacity

ND, Not done

tachypnea and hypoxemia that required escalation to HFNC, and admission to our PICU.

His respiratory status continued to deteriorate, and he was intubated on day 2 of hospitalization (Table 1). Methylprednisolone (80 mg every 12 hours) and antibiotics (7 days of ceftriaxone and vancomycin) were continued. He had a negative respiratory pathogen panel (same as patient 1), urinalysis, urine culture, respiratory culture, and blood cultures. His clinical status and CXR findings improved, and he was extubated on day 8 of hospitalization. He was discharged on hospital day 12 with steroid taper. PFTs were relatively normal (Table 2).

Patient 3

A 17-year-old male with no past medical history was admitted to our PICU for progressive respiratory distress. The patient reported vaping daily, using a variety of products and devices, for almost 2 years with the majority of his use being with a THC oil vaporizer. Eight days prior to admission, he reported taking numerous extra puffs from his THC vape device and immediately felt unwell. He described a slight burning of his lungs, followed by 2 days of vomiting. As these symptoms improved, he developed a cough and dyspnea. He was evaluated by his PCP and started on azithromycin for bronchitis. His symptoms progressed, and he reported to a local ED where he was subsequently admitted for pneumonia. His respiratory status worsened despite treatment with ceftazidime, and he was transferred to our PICU on continuous positive airway pressure (CPAP) on day 1 of admission at the local hospital.

Upon arrival, he was afebrile, tachypneic (37/min) with SpO₂ 96% on HFNC 1.0 FiO₂ (20 L/min), and tachycardic (104/min). A CXR obtained immediately after transfer showed diffuse ground-glass lung opacities more prominent in bilateral lower lobes (Fig. 1). His support was escalated to 30 L/min HFNC within 12 hours of admission. He was started on intravenous methylprednisolone 80 mg (0.6 mg/kg) every 12 hours on the day of admission and prior to transfer. His clinical status significantly improved over the next 48 hours along with improvement in CXR findings, and he did not require intubation. His respiratory support was weaned to room air by day 3 of hospitalization. He had a negative respiratory pathogen panel (same as patient 1) and respiratory culture, and his antibiotics were discontinued on day 4. He was discharged home on hospital day 4 with oral steroid taper. PFTs were relatively normal (Table 2).

Laboratory Analysis of Vaping Device

Patient 1 presented their used THC-vaping product for analysis. The testing was limited due to the quantity of remaining product. As such, we prioritized the analysis to pesticides while also evaluating for the vitamin E which had been found in recent cases [10]. Using previously validated methods at the Iowa State Hygienic Laboratory, bifenazate (13 ppm), boscalid (0.14 ppm), and tebuconazole (0.73 ppm) were detected quantitatively (via liquid chromatography-tandem mass spectrometry [LC-MS/MS]), and cannabinoids and vitamin E acetate were detected qualitatively (via gas chromatographymass spectrometry). We will defer discussion of aflatoxin and cannabinoids as these are not known to cause acute tissue damage and their effects are well described. Furthermore, we will defer the complex discussion on vitamin E acetate because it was discussed in other publications and is under investigation by the United States Food and Drug Administration [8, 10]. The following pesticides were not detected at the level of quantification (LOQ) of 0.065 ppm via LC-MS/MS: acetamiprid, aldicarb, azoxystrobin, carbaryl, carbofuran, chlorantraniliprole, fipronil, flonicamid, imidacloprid, metalaxyl, methiocarb, methomyl, thiacloprid, and thiamethoxam. Myclobutanil was not detected at the LOQ of 0.13 ppm.

Discussion

The recent epidemic of EVALI has become a public health concern. This manuscript is the first to provide a detailed report of the clinical course of adolescent patients with EVALI, their PFT results, and laboratory analysis of a vaping product. We believe the descriptions and analyses provided are helpful for healthcare providers, including medical toxicologists, and public health officials.

We present this case series as a representative presentation of the case series reported by Layden et al. [2], and the radiographic findings described by Henry et al. [9]. All three of our patients are considered a "confirmed case" as defined by Layden et al.; and all three were treated with glucocorticoids because an infectious source was not found [2]. We were unable to find in the published literature an EVALI case series in previously healthy adolescents with associated PFTs and product analysis. We were able to provide an in-depth and relevant description of the cases in this report because our team consisted of multiple specialists, and it was involved throughout the evolving clinical timelines for these patients. Our patients were all healthy adolescents without a prior history of known lung pathology, which demonstrates the progressive nature of this EVALI in healthy patients. We attempted to illustrate the progression of disease from the time of presentation to our institution to discharge using objective measures listed in Table 1. As oxygen saturation/fraction of inspired oxygen (S/F ratio) has been shown to correlate with partial pressure arterial oxygen/fraction of inspired oxygen (PaO₂/FIO₂) in the evaluation for acute respiratory distress syndrome (ARDS), we present the S/F ratio (Table 1, Fig. 2) to illustrate the level of pulmonary injury in these patients [11]. We also found an improvement of the S/F ratio (illustrated in Fig. 2) after initiation of high-dose methylprednisolone; though, it is impossible to prove that this improvement was not due to natural disease course.

Discussion on Pesticide Components

There were three unfamiliar pesticides found on laboratory analysis which we believe are worth discussion: bifenazate, boscalid, and tebuconazole. Bifenazate is a carbazate miticide with a low likelihood of acute toxicity by any route of exposure [12]. The mechanism of action is still under investigation, but it appears it specifically inhibits the mitochondria of mites [13]. Boscalid is a commonly used fungicide that is considered nontoxic to terrestrial animals [12]; though, a basic science investigation suggested it can contribute to neurodevelopmental toxicity via oxidative stress [14].

Tebuconazole is an antifungal agent which might be relevant to the above cases. During the registered use of this product, it does not behave as a pulmonary toxicant. When heated to over 150 °C, tebuconazole decomposes to hydrogen chloride and multiple nitrogen oxide products (including nitrogen dioxide) [15–18]. Hydrogen chloride in this setting can produce chlorine gas which should not have delayed pulmonary effects but may explain a fleeting "burning" sensation our patient described; though, the product fluid was found to have a lower concentration than is considered a harmful hydrogen chloride concentration in the occupational setting. Nitrogen dioxide is a classic pulmonary toxicant known to produce delayed pulmonary effects including non-cardiac pulmonary edema and ARDS. In acute exposure, it is known to cause fever, anorexia, and lipid peroxidation seen on bronchoalveolar lavage [17]. This can contribute to lipoid pneumonia which has been reported by others [1]. Another nitrogen oxide is nitric oxide which plays an important role in gastrointestinal motility and dysmotility [19]. We propose that pyrolysis and inhalation of tebuconazole might have contributed to the initial burning sensation from chlorine gas, early gastrointestinal symptoms from nitric oxide, and delayed ARDS from nitrogen dioxide. The contribution of tebuconazole to EVALI remains to be determined through further work.

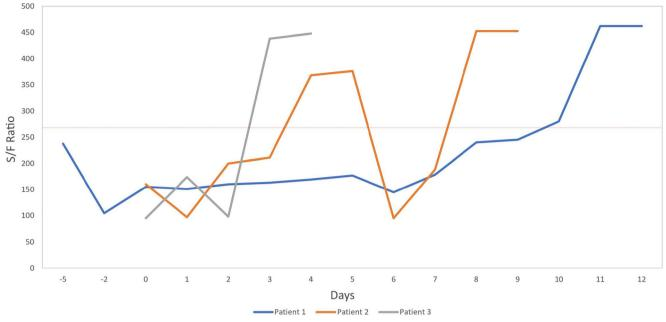

Fig. 2 Oxygen saturation/FiO2 (S/F) ratio trend across hospitalization. Trends illustrate time to improvement improved with earlier commencement of corticosteroids. Red-dotted line represents cut off for diagnosis for ARDS. Day 0, Day of methylprednisolone treatment initiation. Saturations were documented at 07:00 each day.

The above analysis should not be considered exhaustive due to the volume of sample which limited the number of possible analyses. Some states require regular testing for tebuconazole, and forbid the presence of tebuconazole, in regulated THC products [20, 21]. However, the manufacture source of the product we tested is unconfirmed. We provide these results as empiric data from a singular case and recognize that additional coordinated investigation into these products and the associated illnesses are needed to determine an etiology.

At this point, no one can definitively state whether EVALI will cause chronic, or delayed, lung pathology. All three patients had PFTs performed acutely, and two had repeat PFTs 1–2 months after injury. These results did not reveal clinically significant pathology in our three EVALI cases. Though we cannot speculate what may happen in the future, we hope the youth and prior healthy state of our patients is protective against delayed pulmonary effects.

Importantly, all three of our patients were regular users of THC-vaping devices and initially presented to an outpatient clinic. At each visit, influenza testing was negative, and the patient was given a prescription for antibiotics. It is unclear if these patients were asked about risk behaviors, specifically vaping, during those encounters. It is also unknown if these patients were evaluated in the presence of their caregivers or alone. Given the popularity among adolescents and adults for these products, along with the increasing incidence of EVALI, we feel it is imperative for all providers to consider vaping as part of the differential diagnosis for any patient who presents

with malaise, cough, and dyspnea, particularly if gastrointestinal symptomatology and hypoxemia is also associated with acute illness.

Conclusion

We hope this case series increases the awareness of healthcare providers to the initial clinical presentation, uncommon radiographic findings of the chest, and clinical course of patients with EVALI who survive to discharge from the hospital. We also hope this report can be used as a cautionary tale for providers while they (a) counsel their patients regarding these products, and (b) evaluate adolescents with vague respiratory symptoms more carefully until further understanding of their illnesses can be ascertained.

Acknowledgments We would like to thank Dustin May and Matthew Mainprize from the Iowa State Hygienic Lab for performing laboratory analysis on the provided product.

Authors' Contributions Drs. Billa, Vijayakumar, Tigges, and McCabe coordinated and supervised the collection of clinical data, drafted the initial manuscript, and reviewed and revised the manuscript.Drs. Radke, Pedati, and McCabe performed clinical interpretation, reviewed and conceptualized the analysis results, and reviewed and revised the manuscript.

Dr. Weiner provided initial and follow-up clinical data, reviewed and revised the manuscript.

All authors approved the final manuscript as submitted and agree to be accountable for all aspects of the work.

Funding Information No funding was secured for this report.

Compliance with Ethical Standards

Conflict of Interest The authors report no conflicts of interest.

Consent of Patients Consent for publication of these cases was obtained from the patients and parents and provided to the journal in accordance with JMT policy.

References

- Schier JG, Meiman JG, Layden J, et al. Severe pulmonary disease associated with electronic-cigarette-product use — interim guidance. MMWR Morb Mortal Wkly Rep 2019;68:787–790.
- Layden JE, Ghinai I, Pray I, Kimball A, Layer M, Tenforde M, et al. Pulmonary illness related to E-cigarette use in Illinois and Wisconsin-preliminary report. N Engl J Med. 2019. https://doi. org/10.1056/NEJMoa1911614.
- Maddock SD, Cirulis MM, Callahan SJ, Keenan LM, Pirozzi CS, Raman SM, et al. Pulmonary lipid-laden macrophages and vaping. N Engl J Med. 2019;381(15):1488–9.
- Davidson K, Brancato A, Heetderks P, Mansour W, Matheis E, Nario M, et al. Outbreak of electronic-cigarette-associated acute lipid pneumonia-North Carolina, July-August 2019. Morb Mortal Wkly Rep. 2019;68(36):784–6.
- Viswam D, Trotter S, Burge PS, Walters GI. Respiratory failure caused by lipoid pneumonia from vaping e-cigarettes. BMJ Case Rep. 2018;2018:bcr-2018–224350.
- Perrine CG, Pickens CM, Boehmer TK, et al. Characteristics of a multistate outbreak of lung injury associated with E-cigarette use, or vaping — United States, 2019. MMWR Morb Mortal Wkly Rep 2019;68:860–864.
- Ghinai I, Pray IW, Navon L, et al. E-cigarette product use, or vaping, among persons with associated lung injury — Illinois and Wisconsin, April–September 2019. MMWR Morb Mortal Wkly Rep 2019;68:865–869.
- Young K. FDA cautions people to avoid vaping products with THC oil, vitamin E acetate. NEJM Journal Watch. 2019. https://www. jwatch.org/fw115806/2019/09/10/fda-cautions-people-avoidvaping-products-with-thc-oil?query=pfw&jwd= 000020105456&jspc=EM
- Henry TS, Kanne JP, Kligerman SJ. Imaging of vaping-associated lung disease. N Engl J Med. https://doi.org/10.1056/ NEJMc1911995.

- Blount BC, Karwowski MP, Shields PG, Morel-Espinosa M, Valentin-Blasini L, Gardner M, et al. Vitamin E acetate in bronchoalveolar-lavage fluid associated with EVALI. N Engl J Med. 2020;382(8):697–705.
- Rice TW, Wheeler AP, Bernard GR, Hayden DL, Schoenfeld DA, Ware LB. National Institutes of Health, National Heart, Lung, and Blood Institute ARDS Network. Comparison of the SpO2/FIO2 ratio and the PaO2/FIO2 ratio in patients with acute lung injury or ARDS. Chest. 2007 Aug;132(2):410–7.
- United States Environmental Protection Agency. https://www.epa. gov/pesticides. Boscalid: July 2003. Bifenazate: June 1999.
- Nieuwenhuyse PV, Demaeght P, Dermauw W, Khalighi M, Stevens CV, Vanholme B, et al. On the mode of action of bifenazate: New evidence for a mitochondrial target site. Pestic Biochem Physiol. 2012;104(2):88–95.
- Wang H, Meng Z, Liu F, Zhou L, Su M, Meng Y, et al. Characterization of boscalid-induced oxidative stress in the neurodevelopmental toxicity in zebrafish embryos. Chemosphere. 2020;238:123753.
- Lewis RJ Sr, editor. Sax's Dangerous Properties of Industrial Materials. 11th ed. Hoboken: Wiley-Interscience, Wiley & Sons, Inc; 2004. p. 3358.
- Pohanish RP. Sittig's Handbook of Pesticides and Agricultural Chemicals. 2nd ed. Norwich: William Andrew Publishing, Elsevier; 2014. p. 478–80.
- National Center for Biotechnology Information. PubChem Database. National Institutes of Health PubChem. Tebuconazole, CID=86102, https://pubchem.ncbi.nlm.nih.gov/compound/ Tebuconazole. Accessed 17 Feb 2020).
- Assessment of Exposure-Response Functions for Rocket-Emission Toxicants, National Academy Press. Washington 1998. 97–99 & 172–197. http://www.nap.edu/catalog/6205.html
- Farrow SC, Farrow A. Diarrhoea and nitrogen oxides. Med Hypotheses. 1991;53(3):224–31.
- Medical Marijuana Rules. Marijuana Enforcement Division. Department of Revenue. Code of Colorado Regulations. Secretary of State. State of Colorado. 2018. https://www.colorado. gov/pacific/sites/default/files/Amalgamated%20Medical% 20Marijuana%20Rules%2001012018.pdf
- 21. California Department of Pesticide Regulation. California Environmental Protection Agency. 2019. https://www.cdpr.ca. gov/docs/cannabis/index.htm

Publisher's Note Springer Nature remains neutral with regard to jurisdictional claims in published maps and institutional affiliations.