Indian J Med Res 155, May & June 2022, pp 582–586 DOI: 10.4103/ijmr.ijmr_1115_21

Correspondence



Concurrence of COVID-19 infection & dengue in pregnancy at a tertiary care centre in northern India

Sir,

Dengue has spread globally in a rapid manner and it is estimated that over half of the world's population lives in dengue endemic areas¹. The WHO has reported that about 400 million people get infected annually, of which around 100 million people show clinical manifestations and about 40,000 of them die of severe dengue². Most of the Indian States are dengue endemic with the presence of multiple serotypes and have a higher case fatality rate of 3-5 per cent as compared to Southeast Asian countries which is one per cent³. Wong *et al*⁴ have stated that early detection and treatment reduces fatality from 20 to <1 per cent. Complications of dengue in pregnancy have not been extensively studied. Literature on its co-infection with COVID-19 during pregnancy is meagre. An increased risk of oligohydramnios, pre-term labour and maternal haemorrhage has been observed⁵.

This is a descriptive, retrospective study of three pregnant women who were co-infected with dengue and COVID-19 during its first wave, between October to November 2020. They were admitted at the Postgraduate Institute of Medical Education & Research, Chandigarh, a tertiary care centre. It was an attempt to study the foeto-maternal outcome of this co-infection. The comparison of the foeto-maternal outcomes was done with respect to a study by Brar *et al*⁶. The details of the three patients are depicted in the Table.

Case 1, a 22 yr old primipara following spontaneous vaginal delivery at 36 wk at a primary health centre was referred to us on post-natal day zero with post-partum haemorrhage in shock. She delivered a stillborn baby. Maternal resuscitation and cervical exploration with repair of a cervical tear of about 2 cm was done. Severe thrombocytopaenia and grossly deranged liver function

were detected (Table). She was screened and tested for COVID-19 by RT-PCR (BGI and Target – ORF gene, India) as per the existing ICMR guidelines at that point in time and found to be COVID positive⁷.

In addition, she was subjected to dengue testing in view of unexplained thrombocytopenia, severe transaminitis and deranged renal function. She turned out NS1 antigen positive. Supportive management and evaluation continued; she required invasive ventilation in view of acute respiratory distress syndrome (ARDS). Unfortunately, she succumbed on postnatal day 14 due to multi-organ dysfunction leading to intracranial haemorrhage and hepatic encephalopathy.

Case 2, a 34 yr old multiparous woman presented at 37 wk with a diagnosis of dengue with high-grade fever and petechial rashes. She tested positive for dengue NS1 antigen and IgM antibody. Her COVID-19 report also came positive along with severe thrombocytopenia and deranged liver function (Table). She required administration of intravenous immunoglobulin in view of refractory thrombocytopaenia (Figure). Further evaluation ruled out secondary haemophagocytic lymphohistiocytosis. She went into spontaneous labour and delivered vaginally. She had post-partum haemorrhage which was managed with uterotonics and uterine tamponade by Bakri balloon catheter. An improvement was noted in the platelet count postdelivery. Both mother and neonate were discharged after one week.

Case 3, a 29 yr old multiparous woman was referred at 36 wk with dengue NS1 antigen-positive status. She had a history of fever and headache for a week. Her evaluation showed COVID-19-positive status and thrombocytopaenia (Table). Over a period of time, she became dyspnoeic and her chest radiograph showed left pleural effusion. Broad-spectrum antibiotics were

^{© 2022} Indian Journal of Medical Research, published by Wolters Kluwer - Medknow for Director-General, Indian Council of Medical Research

Table. Socio-demographic, clinical characteristics, and managment of the three pregnant women co-infected with COVID-19 and				
dengue				
Parameters	Case 1	Case 2	Case 3	
Age (yr)	22	34	29	
Parity	P1L0	G3P2L1	G3P2L1	
Gestation (wk)	36	37	36	
Presenting complaint	Post-natal day 0	High-grade fever and petechial	Fever since one week, headache	
	with PPH	rashes since one week	and vomiting since two days	
Condition at admission	Drowsy	Conscious and oriented	Conscious and oriented	
PR (bpm)	110	100	96	
BP (mmHg)	80/40	100/70	100/70	
SpO ₂ (room air; %)	80	95	97	
Temperature (°F)	98	101	102	
COVID report	Positive	Positive	Positive	
Nature of RT-PCR sample	Nasopharyngeal	Nasopharyngeal	Nasopharyngeal	
C _T value	17	15	20	
Dengue report	Positive	Positive	Positive	
Type of test (ELISA based)	NS1 antigen positive	NS1 antigen and IgM antibody positive	NS1 antigen positive	
Number of days after onset of fever when	No history of	Five days	Six days	
dengue testing was done	fever			
Comorbidities				
Pre-eclampsia/hepatitis	None	None	None	
Others (diabetes/autoimmune disease/heart	None	None	None	
disease)				
Laboratory parameters				
Hb (g/dl)	10.9	8.3	9.9	
PCV (%)	32	24	27	
TLC (ul)	61,000	4310	7800	
Platelet count (ul)	18,000	5000	86,000	
LFT				
Total bilirubin/unconjugated bilirubin (g/dl)	6.1/5	22/19	0.4/0.2	
AST/ALT (U/l)	7241/1989	92/74	81/48	
Urea (mg/dl)/creatinine (g/dl)	37/1.2	11/0.8	10/0.3	
aPTT/prothrombin index (%)	28/72	30/85	32/100	
Procalcitonin	2	8.3	0.47	
Hepatitis A/hepatitis E virus	Negative	Negative	Negative	
Serum ammonia (umol/l)	161	Not done	Not done	
Blood/urine culture	sterile	sterile	sterile	
Chest X-ray changes	None	None	Left pleural effusion	
Treatment			1	
Hydration	Yes	Yes	Yes	
Multiple blood transfusions	Yes	Yes	No	
Steroid	No	No	No	
-			Contd	
			conta	

INDIAN J MED RES, MAY & JUNE 2022

Parameters	Case 1	Case 2	Case 3
IVIG	No	Yes	No
Antibiotics	Yes	Yes	Yes
Mechanical ventilation	Yes	No	No
Mode of delivery	Vaginal	Vaginal	Vaginal
Status of neonate	Still born, 2.4 kg	Live born, 3 kg	Live born, 2.2 kg
Neonatal dengue	Not tested	Negative	Negative
Platelet count at discharge (ul)	69,000	130,000	110,000
Maternal status at discharge	Expired on	Stable on post-natal day 6	Stable on post-natal day 5
	post-natal day 14		

PR, pulse rate; BP, blood pressure; SpO_2 , oxygen saturation; RT-PCR, reverse transcriptase-polymerase chain reaction; C_T value, cycle threshold value; NS1 antigen, non-structural protein 1 antigen; Hb, haemoglobin; PCV, packed cell volume; TLC, total leucocyte count; LFT, liver function test; AST, aspartate transaminase; ALT, alanine aminotransferase; aPTT, activated partial thromboplastin clotting time; IVIG, intravenous immunoglobulin; IgM, immunoglobulin M

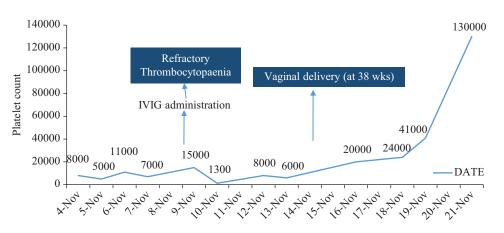

Figure. Platelet count trend in case 2, co-infected with COVID-19 and dengue showing refractory thrombocytopaenia despite multiple platelet transfusions as well as intravenous immunoglobulin administration. Improvement in platelet count was noted post-delivery.

administered along with supportive care. She delivered spontaneously at 37 wk, and there was gradual improvement of her respiratory symptoms within a week following which she was discharged.

From the analysis of these three patients, it was observed that the presence of dual infection had adverse foeto-maternal outcomes in the form of abnormal laboratory parameters, i.e. thrombocytopenia, transaminitis and deranged renal functions. In case profile 1, the presentation of shock was not well explained with only traumatic postpartum haemorrhage caused by the small cervical tear which was not bleeding profusely. She had associated multi-organ dysfunction, particularly acute liver and kidney injury, leading to third space loss as a result of which she succumbed. Case profile 2 had refractory thrombocytopenia requiring multiple transfusions along

with intravenous immunoglobulins. With supportive care, she responded and was discharged in a stable condition. Case 3 patient also had the third space loss in the form of pleural effusion requiring supplemental oxygen. The obstetrical complication encountered in all three cases was post-partum haemorrhage.

There are pathophysiological similarities between severe dengue and COVID-19 such as plasma leakage, thrombocytopenia and coagulopathy. Both dengue virus (DENV) and SARS-CoV-2 activate immune cells releasing inflammatory cytokines such as interleukin-6 and tumour necrosis factor⁸⁻¹⁰. The cross-reactivity of immune responses is an emerging problem as the coronavirus may be affected by pre-existing DENV antibodies via antibody-dependent enhancement^{11,12}.

According to a prospective, observational study of 44 isolated dengue-infected pregnant women by Brar et al⁶, the severity of thrombocytopenia was not as much as seen in our patients. None of them had refractory thrombocytopenia as was seen in case 2. Our findings were in alignment with other limited studies which have been published on this co-infection. Irwinda et al⁵ reported a pregnant woman with this coinfection. Haemorrhagic manifestations were seen, and she succumbed to death due to multi organ failure, similar to what we had observed in our case 1 patient. Mahajan et al¹³ have reported that patients who have mild-to-moderate symptoms of COVID-19 infection create a diagnostic dilemma because coinfections can be easily misdiagnosed in such cases as late-onset SARS-CoV-2 infection while they actually may be symptoms of endemic illnesses such as dengue requiring a different management approach. This misdiagnosis can lead to life threatening foetomaternal complications. Verduyn et al14 have reported a non-pregnant woman with this co-infection and hypothesized that the symptoms are likely to be more severe and clinical diagnosis becomes difficult in endemic countries where the viruses may coexist.

Overlapping features of both infections create management challenges and highlight the importance of prognostication as dual infection seems to cause higher foeto-maternal morbidity and mortality. Fluid resuscitation, replacement of blood components, antibiotics and steroids in the form of dexamethasone in patients with severe respiratory symptoms are advocated¹⁵.

Studies have also reported on the implications for the newborn. According to a case report of a pregnant woman with dengue by Morgan-Ortiz *et al*¹⁶, one should be alert to the possibility of dengue infection in an endemic area. Rarely, vertical transmission can occur resulting in primary congenital dengue of severe haemorrhagic form.

Basurko *et al*¹⁷ studied a cohort of 54 dengue infected pregnant women during the epidemic in French Guinea. The mother-to-child transmission rate was 18.5-22.7 per cent which occurred in early as well as late gestation. Of the 52 births, three neonates presented with warning signs needing platelet transfusions. Hence, vertical transmission of dengue is not negligible. It is more frequent when mother gets infected later during pregnancy, nearing delivery. In our study, the two surviving infants were tested negative for neonatal dengue.

The major limitation of this study was that the observations were made based on the analysis of only three co-infected pregnant women. Analysis of higher number of co-infected patients is needed for substantial evidence. More large-scale, prospective studies are required to confirm the foeto-maternal implications of this co-infection.

To conclude, clinical diagnosis of COVID-19 and dengue co-infection during pregnancy is difficult. High degree of clinical suspicion is required to proactively investigate the presence of this co-infection if a pregnant woman presents with acute febrile illness, thrombocytopenia with bleeding manifestations and other organ dysfunction. Timely diagnosis and management can help in mitigating complications and salvaging the mother and foetus.

Financial support & sponsorship: None.

Conflicts of Interest: None.

Vandana Agarwal¹, Bharti Joshi^{1,*}, Pooja Sikka¹, Aruna Singh¹, Aashima Arora¹, Bharti Sharma¹, Ashish Bhalla² & Kamal Kajal³

Departments of ¹Obstetrics & Gynaecology, ²Internal Medicine & ³Anaesthesia, Postgraduate Institute of Medical Education & Research, Chandigarh 160 012, India **For correspondence:* drbhartijoshi09@gmail.com

Received April 16, 2021

References

- Messina JP, Brady OJ, Golding N, Kraemer MUG, Wint W, Ray SE, *et al.* The current and future global distribution and population at risk of dengue. *Nat Microbiol* 2019; *4*:1508-15.
- Centers for Disease Control and Prevention. About dengue: What you need to know. Available from: https://www.cdc.gov/ dengue/about/index.html, accessed on September 23, 2021.
- World Health Organization. DHF guidelines cover World Health Organization. In: *Dengue guidelines for diagnosis, treatment, prevention and control: New edition.* Geneva: WHO; 2009.
- Wong PF, Wong LP, AbuBakar S. Diagnosis of severe dengue: Challenges, needs and opportunities. J Infect Public Health 2020; 13: 193-8.
- Irwinda R, Wibowo N, Prameswari N. Cytokines storm in COVID-19 with dengue co-infection in pregnancy: Fatal maternal and fetal outcome. *IDCases* 2021; 26: e01284.
- Brar R, Sikka P, Suri V, Singh MP, Suri V, Mohindra R, *et al.* Maternal and fetal outcomes of dengue fever in pregnancy: A large prospective and descriptive observational study. *Arch Gynecol Obstet* 2021; 304 : 91-100.

- Indian Council of Medial Research. ICMR-National Institute of Virology. Standard operating procedure for detection of 2019 novel coronavirus (2019-nCoV) in suspected human cases by rRT-PCR: confirmation assay. Available from: https://www.icmr.gov.in/pdf/covid/labs/2_SOP_for_ Confirmatory_Assay_for_2019_nCoV.pdf, accessed on August 17, 2021.
- Ferreira RA, de Oliveira SA, Gandini M, Ferreira Lda C, Correa G, Abiraude FM, *et al.* Circulating cytokines and chemokines associated with plasma leakage and hepatic dysfunction in Brazilian children with dengue fever. *Acta Trop* 2015; *149* : 138-47.
- 9. Vervaeke P, Vermeire K, Liekens S. Endothelial dysfunction in dengue virus pathology. *Rev Med Virol* 2015; *25* : 50-67.
- Michels M, Alisjahbana B, De Groot PG, Indrati AR, Fijnheer R, Puspita M, *et al.* Platelet function alterations in dengue are associated with plasma leakage. *Thromb Haemost* 2014; *112*: 352-62.
- Harapan H, Ryan M, Yohan B, Abidin RS, Nainu F, Rakib A, *et al.* COVID-19 and dengue: Double punches for dengue-endemic countries in Asia. *Rev Med Virol* 2021; *31*: e2161.

- Lustig Y, Keler S, Kolodny R, Ben-Tal N, Atias-Varon D, Shlush E, *et al.* Potential antigenic cross-reactivity between severe acute respiratory syndrome coronavirus 2 (SARS-CoV-2) and dengue viruses. *Clin Infect Dis* 2021; 73: e2444-9.
- Mahajan NN, Kesarwani SN, Shinde SS, Nayak A, Modi DN, Mahale SD, *et al.* Co-infection of malaria and dengue in pregnant women with SARS-CoV-2. *Int J Gynaecol* Obstet 2020; 151: 459-62.
- Verduyn M, Allou N, Gazaille V, Andre M, Desroche T, Jaffar MC, *et al.* Co-infection of dengue and COVID-19: A case report. *PLoS Negl Trop Dis* 2020; *14* : e0008476.
- Koçak Tufan Z, Kayaaslan B, Mer M. COVID-19 and Sepsis. *Turk J Med Sci* 2021; 51 (SI-1): 3301-11.
- Morgan-Ortiz F, Rodríguez-Lugo SM, León-Gil Mdel S, Gaxiola-Villa M, Martínez-Félix NS, Lara-Avila L. Hemorrhagic dengue and vertical transmission to the newborn: A case report and literature review. *Ginecol Obstet Mex* 2014; 82: 401-9.
- Basurko C, Matheus S, Hildéral H, Everhard S, Restrepo M, Cuadro-Alvarez E, *et al.* Estimating the risk of vertical transmission of dengue: A prospective study. *Am J Trop Med Hyg* 2018; 98 : 1826-32.

586