

Nephrology 23 (2018) 904-911

Review Article

Nephronophthisis: A review of genotype–phenotype correlation

FENGLAN LUO^{1,2} and YU-HONG TAO¹

¹Department of Pediatrics, and ²Key Laboratory of Obstetric & Gynecologic and Pediatric Diseases and Birth Defects of Ministry Education, West China Second University Hospital, Sichuan University, Sichuan, Chengdu, China

KEY WORDS:

cystic kidney disease, nephronophthisis, renal ciliopathy.

Correspondence

Dr Yu-Hong Tao, Department of Pediatrics, West China Second University Hospital, Sichuan University, No. 20, Section 3, Renmin Nan Lu, Chengdu, Sichuan Province 610041, China. Tel: +86-28-85501350. Email: hxtyh@sina.com

Accepted for publication 13 April 2018. Accepted manuscript online 2 May 2018.

doi: 10.1111/nep.13393

SUMMARY AT A GLANCE

Nephronophthisis (NPHP) is a renal ciliopathy affecting children and young adults. This review gives an update on the recent advances in the clinical features and related gene mutations of NPHP.

Nephronophthisis (NPHP), the most common monogenic cause of end-stage renal disease (ESRD) during the first three decades of life, is responsible for 2.4%–15% of ESRD in this population. The estimated incidence varies from 1:50 000 live births in Finland to 1:1 000 000 in the United States.¹ It is caused by mutations in many genes that encode nephrocystin protein, which is involved in the function of primary cilia, basal bodies, and centrosomes. These mutations result in renal disease and extra-renal manifestations.² This review provides an update about the recent advances in the field of NPHP.

CLINICAL MANIFESTATIONS OF NPHP

Nephronophthisis is characterized by reduced ability of the kidneys to concentrate solutes, chronic tubulointerstitial nephritis, cystic renal disease, and progression to ESRD before age 30. The typical clinical symptoms of NPHP

ABSTRACT:

Nephronophthisis is an autosomal recessive cystic kidney disease and one of the most common genetic disorders causing end-stage renal disease in children. Nephronophthisis is a genetically heterogenous disorder with more than 25 identified genes. In 10%–20% of cases, there are additional features of a ciliopathy syndrome, such as retinal defects, liver fibrosis, skeletal abnormalities, and brain developmental disorders. This review provides an update of the recent advances in the clinical features and related gene mutations of nephronophthisis, and novel approaches for therapy in nephronophthisis patients may be needed.

> include polyuria, polydipsia with regular fluid intake at night, secondary enuresis, anaemia, and growth retardation. Patients with NPHP typically have a "bland" urinalysis without evidence of proteinuria, hematuria, or cellular elements until the late stage, when proteinuria may develop into secondary glomerulosclerosis.

> Clinically, three clinical subtypes of NPHP have been recognized based on the median age of onset of ESRD: infantile, juvenile, and adolescent/adult.³ The main characteristics of these three subtypes of NPHP are summarized in Table 1. However, there have been several case reports of patients with NPHP who progressed to ESRD between the ages of 27 and 56 years.^{4–6} These cases of NPHP extend the age of ESRD from birth to the sixth decade of life.

> Extra-renal manifestations occur in approximately 10%–20% of patients, including retinitis pigmentosa,⁷ skeletal defects,⁸ hepatic fibrosis,⁹ neurologic abnormalities,¹⁰ and

© 2018 The Authors Nephrology published by John Wiley & Sons Australia, Ltd on behalf of Asian Pacific Society of Nephrology This is an open access article under the terms of the Creative Commons Attribution-NonCommercial License, which permits use, distribution and reproduction in any medium,

provided the original work is properly cited and is not used for commercial purposes.

Table 1	Main	features	of three	clinical	subtypes	of nephro	nophthisis	(NPHP)
---------	------	----------	----------	----------	----------	-----------	------------	--------

Item	Infantile NPHP	Juvenile NPHP	Adolescent/ adult NPHP
Onset of ESRD (median in years)	1 year	13 years	19 years
Clinical manifestations	Oligohydramnios sequence in utero (limb contractures, pulmonary hypoplasia, and facial dysmorphisms), severe renal failure in the first years of life, severe hypertension	Impaired urinary concentrating ability (polyuria and polydipsia), impaired sodium reabsorption (hypovolaemia, hyponatraemia, chronic kidney disease (severe anaemia, growth retardation), proteinuria (late stage), normal blood pressure	Similar to juvenile NPHP
Renal ultrasound	Enlarged kidneys, large cortical microcysts, absent medullary cysts	Normal-sized or smaller hyperechogenic kidneys with corticomedullary cysts and poor corticomedullary differentiation	Similar to juvenile NPHP
Renal histology	Tubular atrophy, usually lack tubular basement membrane change, interstitial fibrosis, collecting tubule cystic dilatation, enlarged kidneys	Tubular atrophy, tubular basement membrane disruption, cysts at the corticomedullary border, diffuse interstitial fibrosis with chronic inflammation	Similar to juvenile NPHP
Extra-renal association	Liver fibrosis, severe cardiac valve or septal defects, recurrent bronchial infections	Retinal degeneration, cerebellar vermis aplasia, gaze palsy, liver fibrosis, skeletal defects	Similar to juvenile NPHP
Typical gene	NPHP2/INVS, NPHP3, NPHP12/ TTC21B/JBTS11, NPHP14 /ZNF423, NPHP18 /CEP83	All NPHP genes except NPHP2/ INVS	NPHP3, NPHP4, NPHP9/ NEK8

cardiac defects.¹¹ NPHP is also a major clinical finding in several syndromes, including Senior-Loken, Joubert, Meckel-Gruber, Cogan, and Sensenbrenner syndromes, and asphyxiating thoracic dystrophy (ATD, also known as Jeune syndrome). A summary of the main extra-renal manifestations associated with NPHP is described in Table 2.

GENOTYPE-PHENOTYPE CORRELATION OF NPHP

To date, more than 25 different genes have been found to be associated with NPHP (Table 3).^{2,12–51} Mutations in the *NPHP1* gene are the most common, being reported in approximately 20% of cases. Each of the remaining *NPHP* genes probably account for 1% or fewer of all cases of NPHP, and around two-thirds of cases remain genetically unknown.⁴¹

Most nephrocystins are located in the transition zone, inversin compartment, or subunits of intraflagellar transport (IFT) complexes.⁶ However, genome-wide homozygosity mapping identified pathogenic mutations in NPHP1L and NPHP2L of which the protein product localizes to mitochondria.⁵² Currently, at least four distinct nephrocystin modules been found: the NPHP1-4-8 have module. NPHP2-3-9-ANKS6 module, NPHP5-6 module, and MKS module (Fig. 1). These nephrocystin modules are related to different signalling pathways, including the Wnt pathway, Hedgehog pathway, DNA damage response (DDR) pathway, Hippo pathway, intracellular calcium signalling pathway, cAMP signalling pathway, and mTOR pathway.

NPHP shows genetic and phenotypic heterogeneity. Mutations in single ciliary genes are often associated with multiple phenotypes (Table 1 and Table 3). Single locus allelism is insufficient to explain the variability in phenotypic heterogeneity in NPHP. Digenic and triallelic inheritance may provide an explanation. Triallelic inheritance was first demonstrated for BBS.⁵³To date, oligogenic inheritance has been noted in some patients with mutations in *NPHP1*, *NPHP5*, *NPHP6*, *NPHP8*, *NPHP9*, *NPHP11*, and *TTC21B* genes.^{12,54–56}

APPROACH TO CLINICAL DIAGNOSIS OF NPHP

The diagnosis of NPHP is suggested by clinical features and confirmed by a positive genetic test (Fig. 2). The role of renal biopsy in diagnosis is controversial. Renal biopsy should be limited to cases in which tissue diagnosis can be used to distinguish it from other differential diagnoses. Molecular genetic analysis is currently the only method available to diagnose NPHP and thus provide patients and families with an unequivocal diagnosis. Due to an increasing number of potentially causative monogenic genes and to advances in next-generation sequencing, whole-exome sequencing has mostly replaced targeted-sequencing panels in the diagnosis of NPHP.⁵⁷ Using this method, a causative single-gene mutation can be detected in up to 60% of cases depending on the composition of the cohort. However, the absence of mutation is not sufficient to exclude the diagnosis of NPHP. Most importantly, genetic testing should always be combined with thorough phenotyping and genetic counseling.

	Table 2 Extra-rena	I manifestations associate	ed with nephronophthisis (NPHP)
--	--------------------	----------------------------	----------------------------	-------

Involved organ	Manifestations	Associated syndrome
Eye	Retinitis pigmentosa	Senior-Løken syndrome (retinitis pigmentosa)
	Alstrom	Arima syndrome (cerebro-oculo-hepato-renal syndrome)
		Alstrom syndrome (early cone-rod retinal dystrophy and blindness, hearing loss, childhood
		obesity, type 2 diabetes mellitus, cardiomyopathy, fibrosis, and multiple organ failure)
		RHYNS (retinitis pigmentosa, hypopituitarism, skeletal dysplasia)
		Joubert syndrome (cerebellar vermis hypoplasia)
	Oculomotor apraxia	Cogan syndrome (congenital oculomotor apraxia (absence or impairment of controlled,
		voluntary, and retinitis pigmentosa horizontal eye movement)
		Joubert syndrome
	Nystagmus	Joubert syndrome
	Coloboma	Joubert syndrome
		COACH (cerebellar vermis hypo/aplasia, oligophrenia, ataxia, ocular coloboma and hepatic
		fibrosis)
Central nervous system	Encephalocele	Meckel-Gruber syndrome (central nervous system malformation, bilateral renal cystic dysplasia
		cleft palate, polydactyly, ductal proliferation in the portal area of the liver, pulmonary
		hypoplasia, and situs inversus)
	Vermis aplasia	Joubert syndrome
		COACH
	Hypopituitarism	RHYNS
Liver	Liver fibrosis	Boichis syndrome (progressive kidney dysfunction, liver fibrosis, excessive urination, excessive
		thirst, failure to thrive, retarded growth, progressive kidney insufficiency, anaemia, metabolic
		acidosis, weakness)
		Meckel-Gruber syndrome
		Arima syndrome
		Joubert syndrome
		COACH
Bone	Cone-shaped epiphysis	Mainzer-Saldino syndrome (phalangeal cone-shaped epiphyses, chronic renal failure, and
		early-onset, severe retinal dystrophy)
	Polydactyly	Joubert syndrome
		Meckel-Gruber syndrome
		Bardet-Biedl syndrome (retinitis pigmentosa, obesity, deafness)
		Ellis van Creveld syndrome (short limbs, short ribs, postaxial polydactyly, dysplastic nails and
		teeth)
		Jeune syndrome (asphyxiating thoracic dystrophy)
		Sensenbrenner syndrome (craniosynostosis, short limbs, brachydactyly, narrow thorax, and
		facial anomalies)
	Skeletal abnormalities	Sensenbrenner syndrome
		Ellis van Creveld syndrome
Heart	Cardiac malformation	
	Situs inversus	Meckel-Gruber syndrome
Lung	Bronchiectasis	
Other	Ulcerative colitis	

Early onset autosomal dominant polycystic kidney disease and autosomal recessive polycystic kidney disease are often in the main differential diagnosis for patients with NPHP. Renal imaging may be useful in differential diagnosis. But genetic testing is required to make a definite diagnosis.

TREATMENT OF NPHP

There is no specific therapy for NPHP. Management is supportive, focusing on slowing the progression of CKD, controlling complications, and maintaining the promotion of growth. This disease does not recur after transplantation, so renal transplantation is the preferred renal replacement therapy.

Some potential therapeutic interventions have arisen from several lines of investigation into the pathogenesis of NPHP. Various personalized drugs include isosorbide dinitrate and tolvaptan (vasopressin V2 receptor antagonist),⁵⁸ dimethyl fumarate,⁵⁹ rapamycin (mTOR inhibitor),⁶⁰ roscovitine and its analog S-CR8 (cyclin-dependent kinases inhibitor),⁶¹ purmorphamine (Shh signalling pathway agonist),⁶² paclitaxel,⁶³ regulation of transcription factor Glis2/NPHP7 by SUMOylation,⁶⁴ and FR167653 (p38 MAPK pathway inhibitor).⁶⁵ Despite the many promising interventions that have arisen from preclinical studies, no clinical trials have

Table 3 Genes mutated in isolated nephronophthisis (NPHP)- and NPHP-associated syndromes

Gene	Chromosome	Protein	Location	Interaction partners	Functionary mechanism	Disorders associated with mutations	Reference
NPHP1	2q12.3	Nephrocystin-1	Adherens junction, focal adhesion, transition zone	Inversin, nephrocystin-3, nephrocystin-4, filamin A and B, tensin, β-tubulin, PTK2B, p130 Cas, focal adhesion kinase 2	Maintains the cellular scaffolding or cytoskeleton, role in cell–cell adhesion and cell signalling	NPHP, SLSN, JBTS	12
NPHP2/ INVS	9q21-22	Inversin	Inversin compartment	Nephrocystin-1, nephrocystin-3, calmodulin, catenins, β-tubulin, APC2	Acts in Wnt pathway and planar cell polarity	Infantile NPHP, SLSN, <i>Situs inversus</i> , congenital heart defects	13
NPHP3	3q22.1	Nephrocystin-3	Inversin compartment, axoneme	Nephrocystin-1, inversin, NEK8, ANKS6, PTK2B, BCAR1	Inhibits Wnt pathway	NPHP, liver fibrosis, RP, <i>Situs inversus</i> , MKS, SLSN, congenital heart defects	14–16
NPHP4	1p36.31	Nephrocystin-4	Transition zone	Nephrocystin-1, BCAR1, PTK2B, p130Cas, filamin, tensin	Inhibits Wnt and Hippo pathways	Juvenile NPHP, RP, OMA, SLSN, liver fibrosis	17
NPHP5/ IQCB1	3q13.33	Nephrocystin-5/IQ motif containing B1	Transition zone, basal body	Calmodulin, RPGR, nephrocystin-1, nehrocystin-4, nephrocystin-6	Forms complexes with RPGR	Juvenile NPHP, early-onset RP, LCA	18
NPHP6/ CEP290	12q21.32	Nephrocystin-6/ centrosomal protein 290	Transition zone, centrosome	ATF4, nephrocystin-5, CC2D2A, TMEM67	Regulates activity of transcription factor ATF4/CREB2, role in cAMP-dependent renal cyst formation, cell signalling, DNA damage response (DDR), and renal cystogenesis	NPHP, RP, LCA, JBTS, MKS	19–23
NPHP7/ GLIS2	16p13.3	Nephrocystin-7/ GLI similar 2	Nucleus	N/A	Regulates Hedgehog signalling	NPHP	24,25
NPHP8/ RPGRIP1L/ MKS5	16q12.2	Nephrocystin-8/ RPGRIP1-like	Transition zone	Nephrocystin-1, nephrocystin-4	Involved in Shh signalling	Juvenile NPHP, JBTS, MKS, RP, LCA, COACH	26
NPHP9/ NEK8	17q11.2	Nephrocystin-9/ NIMA-related kinase 8	Inversin compartment	ANKS6	Regulates cell cycle, involved in Hippo and DDR signalling	Infantile NPHP	27,28
NPHP10/ SDCCAG8/ SLSN7	1q43-q44	Nephrocystin-10/ Serologically defined colon cancer antigen 8	Basal body	Nephrocystin-5, OFD1	Involved in DDR signalling	Juvenile NPHP, RP, SLSN, BBS	29,30
NPHP11/ TMEM67/ MKS3	8q22.1	Nephrocystin-11/ Transmembrane protein 67	Transition zone	Nephrocystin-1, nephrocystin-4, nephrocystin-6, CEP290, MKS1, TMEM216, nesprin-2	Maintains cellular structure and mitigates centrosome migration	NPHP, JBTS, MKS, liver fibrosis, COACH	31,32
NPHP12/ TTC21B/ JBTS11	2q24.3	Nephrocystin-12/ Intraflagellar transport protein 139	IFT-A	Ciliopathy modifier	Regulates retrograde trafficking in the primary cilium,	Juvenile NPHP, JS, MKS, JBTS	33

(Continues)

F Luo and Y-H Tao

Table 3 (Continued)

Gene	Chromosome	Protein	Location	Interaction partners	Functionary mechanism	Disorders associated with mutations	Reference
					regulates Hedgehog signalling		
NPHP13/ WDR19	4p14	Nephrocystin-13/ WD repeat domain 19/IFT protein 144	IFT-A	N/A	Participates in retrograde IFT; acts in ciliogenesis	NPHP, JS, RP, Caroli, Sensenbrenner syndrome	34,35
NPHP14 /ZNF423	16q12.1	Nephrocystin-14/ Zinc finger protein 423	Nucleus	DDR protein PARP1, nephrocystin-6	Involved in DDR signalling	Infantile NPHP, JBTS, Situs inversus	36
NPHP15/ CEP164	11q23.3	Nephrocystin-15 centrosomal protein 164	Basal body	Nephrocystin-3, nephrocystin-4, TTBK2, ATRIP, CCDC92, CEP83, Dvl3	Involved in DDR signalling, regulates ciliogenesis	NPHP, liver fibrosis, RP, JBTS	37
NPHP16/ ANKS6	9q22.33	Nephrocystin-16/ ANKS6	Axoneme, inversin compartment	INVS, nephrocystin-3, NEK8, ANKS3, NEK7, BICC1, HIF1AN	Connects key components of NEK8, INVS, and NPHP3	NPHP, liver fibrosis, Situs inversus	38–40
NPHP17/ IFT172	2p23.3	Nephrocystin-17/ IFT protein 172	IFT-B	IFT80, IFT140	Involved in intraflagellar transport	NPHP, JS, JBTS, MZSDS	41
NPHP18 /CEP83	12q22	Nephrocystin-18/ centrosomal protein 83	Basal body	IFT20, CEP164	N/A	NPHP, liver fibrosis, mental retardation, hydrocephalus	42
NPHP19/ DCDC2	6p22.3	Doublecortin domain-containing protein 2	Axoneme	DVL	Involved in Wnt signalling	NPHP, renal-hepatic ciliopathy	43
NPHP20/ MAPKBP1	15q15.1	Mitogen-activated protein kinase binding protein 1	Cytoplasm	N/A	Involved in DDR signalling and JNK signalling	NPHP	2
NPHP1L /XPNPEP3	22q13	X-prolyl aminopeptidase 3	Mitochondria	Cleaves LRRC50, ALMS1, nephrocystin-6	Interferes with cilia function by cleaving certain cilial proteins	NPHP, myocardiosis, epilepsy	44,45
NPHP2L /SLC41A1	1q32.1	Solute carrier family 41 member 1	Tubules at the borders of the cortex and medulla	N/A	Affects Mg ²⁺ transport	NPHP, bronchiectasia	46
TRAF3IP1	2q37.3	TRAF3 interacting protein 1	Axonemes, basal bodies	N/A	Affects microtubule stabilization by IFT54	NPHP, SLSN, RP	47
AH11/ JBTS3	6q23.3	Jouberin	Basal bodies	N/A	Affects cerebellar and cortical development	JBTS, RP	48,49
CC2D2A/ MKS6	4p15.32	Coiled coil and C2 domain containing 2A	Basal bodies	CEP290	Acts in ciliogenesis	MKS, COACH, JBST	50,51

ALMS1, Alstrom Syndrome 1; APC2, anaphase-promoting complex 2; ATF4, activating transcription factor 4; ATRIP, ATR interacting protein; BBS, Bardet-Biedl syndrome; BCAR1, breast cancer anti-estrogen resistance 1; BICC1, Bicaudal-C1; CAD, cranioectodermal dysplasia; CCDC92, coiled-coil domain containing 92; CC2D2A, coiled-coil and C2 domain containing 2A; CEP290, centrosomal protein 290; CHD, congenital heart disease; COACH, cerebellar vermis hypo/aplasia, oligophrenia, congenital ataxia, ocular coloboma and hepatic fibrosis; DVL3, dishevelled 3; HIF1AN, hypoxia inducible factor 1 alpha subunit inhibitor; IFT, intra-flagellar transport; JATD, Jeune asphyxiating thoracic dysplasia; JBTS, Joubert syndrome; JS, Jeune syndrome; OFD1, oral-facial-digital protein1; OMA, oculomo-tor apraxia; PTK2B, protein tyrosine kinase 2B; RP, retinitis pigmentosa; RPGR, retinitis pigmentosa GTPase regulator; SBS, Sensenbrenner syndrome; SLSN, Senior-Loken syndrome; TMEM67,transmembrane protein 67; TTBK2, Tau-tubulin kinase 2.

yet been conducted in NPHP patients. Furthermore, large numbers of compounds which may be potential therapies are being screened in the zebrafish models of NPHP.⁶⁶

The lack of a clear-cut genotype–phenotype correlation remains a major challenge for physicians treating children with NPHP, even though the development of a single

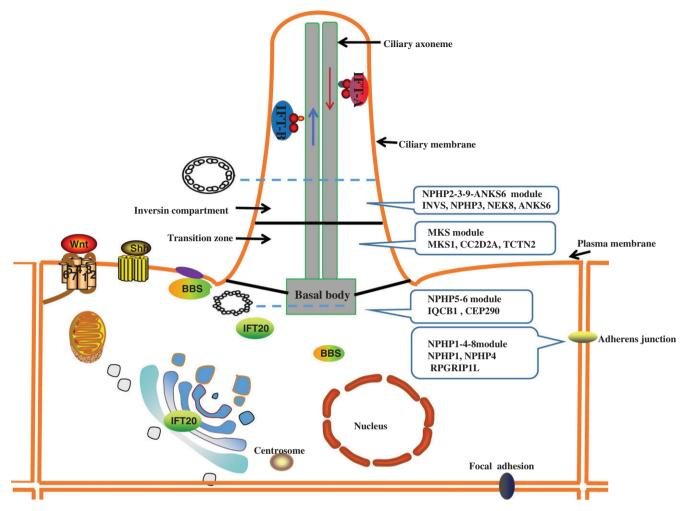

Fig. 1 Subcellular localization of different nephrocystin module.

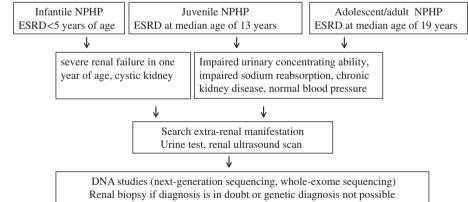

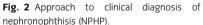

comprehensive histopathology and the discovery of specific disease genes and molecular mechanisms have significantly improved our understanding of NPHP. Only about 30% of NPHP patients have clear genetic mutations, suggesting that more NPHP genes have yet to be discovered. Novel genes will enable us to better understand the pathogenesis and relationship between cilia and cystic diseases. It is necessary to find new therapeutic strategies and develop alternative

treatments other than conservative approaches and renal replacement therapy.

CONFLICTS OF INTEREST

There authors declare that they have no potential or actual competing interests.

ACKNOWLEDGEMENT

No.

REFERENCES

- Ala-Mello S, Koskimies O, Rapola J, Kääriäinen H. Nephronophthisis in Finland: Epidemiology and comparison of genetically classified subgroups. *Eur. J. Hum. Genet.* 1999; 7(2): 205–11.
- Macia MS, Halbritter J, Delous M *et al.* Mutations in MAPKBP1 cause juvenile or late-onset cilia-independent Nephronophthisis. *Am. J. Hum. Genet.* 2017; **100**(2): 323–33.
- Hildebrandt F, Attanasio M, Otto E. Nephronophthisis: Disease mechanisms of a ciliopathy. J. Am. Soc. Nephrol. 2009; 20(1): 23–35.
- Georges B, Cosyns JP, Dahan K *et al*. Late-onset renal failure in Senior-Loken syndrome. *Am. J. Kidney Dis.* 2000; 36(6): 1271–5.
- Hoefele J, Nayir A, Chaki M *et al.* Pseudodominant inheritance of nephronophthisis caused by a homozygous NPHP1 deletion. *Pediatr. Nephrol.* 2011; 26(6): 967–71.
- Srivastava S, Sayer JA. Nephronophthisis. J. Pediatr Genet. 2014; 3 (2): 103–14.
- 7. Kang HG, Ahn YH, Kim JH *et al.* Atypical retinopathy in patients with nephronophthisis type 1: An uncommon ophthalmological finding. *Clin. Experiment. Ophthalmol.* 2015; **43**(5): 437–42.
- Baujat G, Huber C, El HJ *et al*. Asphyxiating thoracic dysplasia: Clinical and molecular review of 39 families. *J. Med. Genet.* 2013; **50** (2): 91–8.
- Gunay-Aygun M. Liver and kidney disease in ciliopathies. Am. J. Med. Genet. C Semin. Med. Genet. 2009; 151C(4): 296–306.
- Barker AR, Thomas R, Dawe HR. Meckel-Gruber syndrome and the role of primary cilia in kidney, skeleton, and central nervous system development. *Organogenesis* 2014; 10(1): 96–107.
- Otto EA, Schermer B, Obara T *et al.* Mutations in INVS encoding inversin cause nephronophthisis type 2, linking renal cystic disease to the function of primary cilia and left-right axis determination. *Nat. Genet.* 2003; **34**(4): 413–20.
- 12. Tory K, Lacoste T, Burglen L *et al.* High NPHP1 and NPHP6 mutation rate in patients with Joubert syndrome and nephronophthisis: Potential epistatic effect of NPHP6 and AHI1 mutations in patients with NPHP1 mutations. *J. Am. Soc. Nephrol.* 2007; **18**(5): 1566–75.
- O'Toole JF, Otto EA, Frishberg Y, Hildebrandt F. Retinitis pigmentosa and renal failure in a patient with mutations in INVS. *Nephrol. Dial. Transplant.* 2006; 21(7): 1989–91.
- Olbrich H, Fliegauf M, Hoefele J *et al.* Mutations in a novel gene, NPHP3, cause adolescent nephronophthisis, tapeto-retinal degeneration and hepatic fibrosis. *Nat. Genet.* 2003; 34(4): 455–9.
- Sun L, Tong H, Wang H *et al.* High mutation rate of NPHP3 in 18 Chinese infantile nephronophthisis patients. *Nephrology (Carlton)* 2016; **21**(3): 209–16.
- Tory K, Rousset-Rouvière C, Gubler MC *et al.* Mutations of NPHP2 and NPHP3 in infantile nephronophthisis. *Kidney Int.* 2009; **75**(8): 839–47.
- Bakkaloğlu SA, Kandur Y, Bedir-Demirdağ T, Işık-Gönül Ø, Hildebrandt F. Diverse phenotypic expression of NPHP4 mutations in four siblings. *Turk. J. Pediatr.* 2014; **56**(4): 423–6.
- Otto EA, Loeys B, Khanna H et al. Nephrocystin-5, a ciliary IQ domain protein, is mutated in Senior-Loken syndrome and interacts with RPGR and calmodulin. *Nat. Genet.* 2005; 37(3): 282–8.
- Frank V, den Hollander AI, Brüchle NO *et al.* Mutations of the CEP290 gene encoding a centrosomal protein cause Meckel-Gruber syndrome. *Hum. Mutat.* 2008; **29**(1): 45–52.

- Helou J, Otto EA, Attanasio M *et al.* Mutation analysis of NPHP6/ CEP290 in patients with Joubert syndrome and Senior-Løken syndrome. *J. Med. Genet.* 2007; 44(10): 657–63.
- 21. Leitch CC, Zaghloul NA, Davis EE *et al*. Hypomorphic mutations in syndromic encephalocele genes are associated with Bardet-Biedl syndrome. *Nat. Genet.* 2008; **40**(4): 443–8.
- Valente EM, Silhavy JL, Brancati F *et al*. Mutations in CEP290, which encodes a centrosomal protein, cause pleiotropic forms of Joubert syndrome. *Nat. Genet.* 2006; **38**(6): 623–5.
- den Hollander AI, Koenekoop RK, Yzer S *et al.* Mutations in the CEP290 (NPHP6) gene are a frequent cause of Leber congenital amaurosis. *Am. J. Hum. Genet.* 2006; **79**(3): 556–61.
- 24. Attanasio M, Uhlenhaut NH, Sousa VH *et al.* Loss of GLIS2 causes nephronophthisis in humans and mice by increased apoptosis and fibrosis. *Nat. Genet.* 2007; **39**(8): 1018–24.
- 25. Ramachandran H, Yakulov TA, Engel C, Müller B, Walz G. The C175R mutation alters nuclear localization and transcriptional activity of the nephronophthisis NPHP7 gene product. *Eur. J. Hum. Genet.* 2016; **24**(5): 774–8.
- Wolf MT, Saunier S, O'Toole JF *et al.* Mutational analysis of the RPGRIP1L gene in patients with Joubert syndrome and nephronophthisis. *Kidney Int.* 2007; **72**(12): 1520–6.
- Otto EA, Trapp ML, Schultheiss UT, Helou J, Quarmby LM, Hildebrandt F. NEK8 mutations affect ciliary and centrosomal localization and may cause nephronophthisis. J. Am. Soc. Nephrol. 2008; 19(3): 587–92.
- Rajagopalan R, Grochowski CM, Gilbert MA *et al.* Compound heterozygous mutations in NEK8 in siblings with end-stage renal disease with hepatic and cardiac anomalies. *Am. J. Med. Genet. A* 2016; **170**(3): 750–3.
- 29. Airik R, Slaats GG, Guo Z *et al.* Renal-retinal ciliopathy gene Sdccag8 regulates DNA damage response signaling. *J. Am. Soc. Nephrol.* 2014; **25**(11): 2573–83.
- Otto EA, Hurd TW, Airik R *et al*. Candidate exome capture identifies mutation of SDCCAG8 as the cause of a retinal-renal ciliopathy. *Nat. Genet.* 2010; **42**(10): 840–50.
- Doherty D, Parisi MA, Finn LS *et al*. Mutations in 3 genes (MKS3, CC2D2A and RPGRIP1L) cause COACH syndrome (Joubert syndrome with congenital hepatic fibrosis). *J. Med. Genet.* 2010; **47** (1): 8–21.
- Otto EA, Tory K, Attanasio M *et al*. Hypomorphic mutations in meckelin (MKS3/TMEM67) cause nephronophthisis with liver fibrosis (NPHP11). *J. Med. Genet.* 2009; **46**(10): 663–70.
- Davis EE, Zhang Q, Liu Q *et al*. TTC21B contributes both causal and modifying alleles across the ciliopathy spectrum. *Nat. Genet.* 2011; 43(3): 189–96.
- Fehrenbach H, Decker C, Eisenberger T *et al.* Mutations in WDR19 encoding the intraflagellar transport component IFT144 cause a broad spectrum of ciliopathies. *Pediatr. Nephrol.* 2014; 29(8): 1451–6.
- 35. Park E, Lee JM, Ahn YH, Kang HG, Ha IIS, Lee JH, Park YS, Kim NKD, Park WY, Cheong HII Hepatorenal fibrocystic diseases in children. *Pediatr. Nephrol.* 2016; **31**(1): 113–19.
- 36. Chaki M, Airik R, Ghosh AK *et al*. Exome capture reveals ZNF423 and CEP164 mutations, linking renal ciliopathies to DNA damage response signaling. *Cell* 2012; **150**(3): 533–48.
- Slaats GG, Ghosh AK, Falke LL *et al.* Nephronophthisisassociated CEP164 regulates cell cycle progression, apoptosis and epithelial-to-mesenchymal transition. *PLoS Genet.* 2014; 10(10): e1004594.
- Hoff S, Halbritter J, Epting D *et al*. ANKS6 is a central component of a nephronophthisis module linking NEK8 to INVS and NPHP3. *Nat. Genet*. 2013; 45(8): 951–6.
- Ramachandran H, Engel C, Müller B, Dengjel J, Walz G, Yakulov TA. Anks3 alters the sub-cellular localization of the Nek7 kinase. *Biochem. Biophys. Res. Commun.* 2015; **464**(3): 901–7.

- Taskiran EZ, Korkmaz E, Gucer S *et al*. Mutations in ANKS6 cause a nephronophthisis-like phenotype with ESRD. *J. Am. Soc. Nephrol.* 2014; 25(8): 1653–61.
- 41. Halbritter J, Bizet AA, Schmidts M *et al.* Defects in the IFT-B component IFT172 cause Jeune and Mainzer-Saldino syndromes in humans. *Am. J. Hum. Genet.* 2013; **93**(5): 915–25.
- Failler M, Gee HY, Krug P *et al.* Mutations of CEP83 cause infantile nephronophthisis and intellectual disability. *Am. J. Hum. Genet.* 2014; **94**(6): 905–14.
- Schueler M, Braun DA, Chandrasekar G *et al.* DCDC2 mutations cause a renal-hepatic ciliopathy by disrupting WNT signaling. *Am. J. Hum. Genet.* 2015; **96**(1): 81–92.
- Böttinger EP. Lights on for aminopeptidases in cystic kidney disease. J. Clin. Invest. 2010; 120(3): 660–3.
- 45. O'Toole JF, Liu Y, Davis EE *et al.* Individuals with mutations in XPNPEP3, which encodes a mitochondrial protein, develop a nephronophthisis-like nephropathy. *J. Clin. Invest.* 2010; **120**(3): 791–802.
- 46. Hurd TW, Otto EA, Mishima E *et al.* Mutation of the Mg2+ transporter SLC41A1 results in a nephronophthisis-like phenotype. *J. Am. Soc. Nephrol.* 2013; 24(6): 967–77.
- Bizet AA, Becker-Heck A, Ryan R *et al.* Mutations in TRAF3IP1/ IFT54 reveal a new role for IFT proteins in microtubule stabilization. *Nat. Commun.* 2015; 6: 8666.
- Ferland RJ, Eyaid W, Collura RV *et al.* Abnormal cerebellar development and axonal decussation due to mutations in AHI1 in Joubert syndrome. *Nat. Genet.* 2004; **36**(9): 1008–13.
- Fleming LR, Doherty DA, Parisi MA *et al.* Prospective evaluation of kidney disease in Joubert Syndrome. *Clin. J. Am. Soc. Nephrol.* 2017; 12(12): 1962–73.
- Al-Hamed MH, Kurdi W, Alsahan N *et al*. Genetic spectrum of Saudi Arabian patients with antenatal cystic kidney disease and ciliopathy phenotypes using a targeted renal gene panel. *J. Med. Genet.* 2016; 53(5): 338–47.
- Gorden NT, Arts HH, Parisi MA *et al.* CC2D2A is mutated in Joubert syndrome and interacts with the ciliopathy-associated basal body protein CEP290. *Am. J. Hum. Genet.* 2008; **83**(5): 559–71.
- 52. Simms RJ, Eley L, Sayer JA. Nephronophthisis. *Eur. J. Hum. Genet.* 2009; **17**(4): 406–16.
- Katsanis N, Ansley SJ, Badano JL *et al*. Triallelic inheritance in Bardet-Biedl syndrome, a Mendelian recessive disorder. *Science* 2001; 293(5538): 2256–9.

- Hoefele J, Wolf MT, O'Toole JF *et al.* Evidence of oligogenic inheritance in nephronophthisis. *J. Am. Soc. Nephrol.* 2007; 18(10): 2789–95.
- Penchev V, Boueva A, Kamenarova K *et al*. A familial case of severe infantile nephronophthisis explained by oligogenic inheritance. *Eur. J. Med. Genet.* 2017; 60(6): 321–5.
- Louie CM, Caridi G, Lopes VS *et al.* AHI1 is required for photoreceptor outer segment development and is a modifier for retinal degeneration in nephronophthisis. *Nat. Genet.* 2010; **42**(2): 175–80.
- Gee HY, Otto EA, Hurd TW *et al*. Whole-exome resequencing distinguishes cystic kidney diseases from phenocopies in renal ciliopathies. *Kidney Int.* 2014; 85(4): 880–7.
- Strong A, Muneeruddin S, Parrish R, Lui D, Conley SB. Isosorbide dinitrate in nephronophthisis treatment. *Am. J. Med. Genet. A* 2018; 176(4): 1023–6.
- Oey O, Rao P, Luciuk M *et al.* Effect of dimethyl fumarate on renal disease progression in a genetic ortholog of nephronophthisis. *Exp. Biol. Med. (Maywood)* 2018; **243**(5): 428–36.
- Tobin JL, Beales PL. Restoration of renal function in zebrafish models of ciliopathies. *Pediatr. Nephrol.* 2008; 23(11): 2095–9.
- Bukanov NO, Smith LA, Klinger KW, Ledbetter SR, Ibraghimov-Beskrovnaya O. Long-lasting arrest of murine polycystic kidney disease with CDK inhibitor roscovitine. *Nature* 2006; 444(7121): 949–52.
- 62. Srivastava S, Ramsbottom SA, Molinari E *et al.* A human patientderived cellular model of Joubert syndrome reveals ciliary defects which can be rescued with targeted therapies. *Hum. Mol. Genet.* 2017; 26(23): 4657–67.
- 63. Slaats GG, Lilien MR, Giles RH. Nephronophthisis: Should we target cysts or fibrosis. *Pediatr. Nephrol.* 2016; **31**(4): 545–54.
- 64. Ramachandran H, Herfurth K, Grosschedl R, Schäfer T, Walz G. SUMOylation blocks the ubiquitin-mediated degradation of the Nephronophthisis gene product Glis2/NPHP7. *PLoS One* 2015; **10**(6): e0130275.
- 65. Sugiyama N, Kohno M, Yokoyama T. Inhibition of the p38 MAPK pathway ameliorates renal fibrosis in an NPHP2 mouse model. *Nephrol. Dial. Transplant.* 2012; 27(4): 1351–8.
- 66. Westhoff JH, Giselbrecht S, Schmidts M *et al*. Development of an automated imaging pipeline for the analysis of the zebrafish larval kidney. *PLoS One* 2013; **8**(12): e82137.