

POSTER PRESENTATION

Open Access

Growth of the inferior cavopulmonary pathway in patients with a lateral tunnel fontan connection: quantification from serial magnetic resonance images

Maria Restrepo^{1*}, Lucia Mirabella¹, Elaine Tang², Christopher M Haggerty¹, Mark A Fogel³, Anne Marie Valente⁴, Doff B McElhinney⁴, Ajit P Yoganathan¹

From 15th Annual SCMR Scientific Sessions
Orlando, FL, USA. 2-5 February 2012

Background

Single ventricle heart defects affect 2 per 1000 live births in the US and are lethal if left untreated. The Fontan procedure used to treat these defects consists of a series of palliative surgeries to create the total cavopulmonary connection (TCPC) which bypasses the right heart. In the last stage, the inferior vena cava (IVC) is connected to the pulmonary arteries (PAs) using one of two main approaches: an extracardiac conduit (EC), where a synthetic graft is used as the conduit; and the lateral tunnel (LT), where the atrial wall is used along with a synthetic patch to create the pathway. The LT pathway is anticipated to grow in the long term because it is formed partially with native atrial tissue, as opposed to the EC that retains its original size (contains only synthetic material); however, growth of LT pathways has not been systematically quantified. The objective of this work is to quantify cavopulmonary pathway growth from serial MR images of LT patients.

Methods

Cardiac magnetic resonance (CMR) steady-state free precession cine axial image stacks ($N \sim 45$; pixel size $\sim 1\text{mm} \times 1\text{mm}$; slice thickness $\sim 5\text{mm}$) were analyzed. The anatomy was reconstructed using state of the art techniques developed in our research group; the inferior cavopulmonary pathway was isolated by cutting above the inferior venous confluence and before the

PAs (figure). A geometrical analysis to quantify growth was performed using the Vascular Modeling Toolkit (VMTK). Results were normalized to changes in body surface area ($\Delta\text{BSA} = 0.43 \pm 0.14\text{m}^2$) in order to compare changes occurring in different patients over different time spans. The metrics were compared to an EC conduit ($n=1$) as a control.

Results

Imaging data from 6 patients with a completed TCPC were analyzed. The time interval between subsequent CMR scans was 4.71 ± 1.79 years. For the LT conduits considerable changes were observed between scans in the diameter, cross sectional area and length (measured along centerline), while small changes were observed in the EC (Table 1). Geometrical relationships such as shape factor (ratio between minimum and maximum diameter) and tortuosity (ratio of the length of the vessel to the shortest distance between its ends) presented small changes for both cases.

Conclusions

Serial CMR images were used to non-invasively compute the geometrical parameters in patients with LT, where changes were observed in the transverse and longitudinal direction. These results show the growth potential of the LT conduit in the long term, which will be important to consider when choosing the IVC connection type.

¹Department of Biomedical Engineering, Georgia Institute of Technology and Emory University, Atlanta, GA, USA
Full list of author information is available at the end of the article

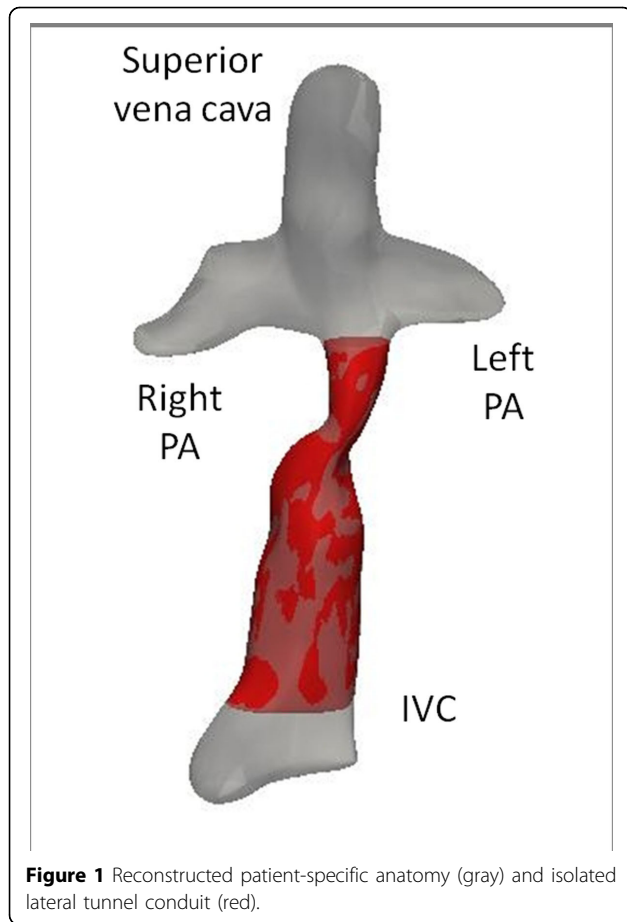

Figure 1 Reconstructed patient-specific anatomy (gray) and isolated lateral tunnel conduit (red).

Author details

¹Department of Biomedical Engineering, Georgia Institute of Technology and Emory University, Atlanta, GA, USA. ²School of Chemical and Biomolecular Engineering, Georgia Institute of Technology, Atlanta, GA, USA. ³Division of Cardiology, Children's Hospital of Philadelphia, Philadelphia, PA, USA. ⁴Department of Cardiology, Children's Hospital Boston, Boston, MA, USA.

Published: 1 February 2012

doi:10.1186/1532-429X-14-S1-P114

Cite this article as: Restrepo et al.: Growth of the inferior cavopulmonary pathway in patients with a lateral tunnel fontan connection: quantification from serial magnetic resonance images. *Journal of Cardiovascular Magnetic Resonance* 2012 **14**(Suppl 1):P114.

Funding

National Heart, Lung, and Blood Institute Grants #HL67622 and #HL098252.

Table 1 Patient information and geometrical analysis summary

	LT (n=6)	EC (n=1)
Age (years) at 1st CMR	8.72±3.74	8
BSA (mm ²) at 1st CMR	0.93±0.24	0.69
Age (years) at 2nd CMR	12.75±2.26	13
BSA (mm ²) at 2nd CMR	1.36±0.19	1.72
Δ Mean Diameter (mm/m ²)	10.56±2.31	1.98
Δ Minimum Diameter (mm/m ²)	6.84±7.27	0.31
Δ Maximum Diameter (mm/m ²)	17.36±5.89	3.31
Δ Area (mm ² /m ²)	330.97±146.99	56.61
Δ Length (mm/m ²)	9.04±17.45	4.20
Δ Shape factor (m-2)	-0.13±0.33	-0.07
Δ Tortuosity (m-2)	0.01±0.06	-0.01

All variables from the geometrical analysis are normalized by BSA

Submit your next manuscript to BioMed Central and take full advantage of:

- Convenient online submission
- Thorough peer review
- No space constraints or color figure charges
- Immediate publication on acceptance
- Inclusion in PubMed, CAS, Scopus and Google Scholar
- Research which is freely available for redistribution

Submit your manuscript at www.biomedcentral.com/submit

