

Case Report

Extensive Aplasia Cutis Congenita Encircling the Trunk Associated with Fetus Papyraceus

Alexander K. C. Leung ^{1,2}, Kin Fon Leong,³ and Joseph M. Lam^{4,5}

¹The University of Calgary, Calgary, AB T2N 1N4, Canada

²The Alberta Children's Hospital, Calgary, Alberta, T2M 0H5, Canada

³Pediatric Institute, Kuala Lumpur General Hospital, Kuala Lumpur, Malaysia

⁴Department of Dermatology and Skin Sciences, University of British Columbia, Vancouver, V6T 1Z4, Canada

⁵BC Children's Hospital Vancouver, Vancouver, BC V6H 3V4, Canada

Correspondence should be addressed to Alexander K. C. Leung; aleung@ucalgary.ca

Received 6 May 2020; Revised 7 August 2020; Accepted 21 August 2020; Published 28 August 2020

Academic Editor: Neerja Bharti

Copyright © 2020 Alexander K. C. Leung et al. This is an open access article distributed under the Creative Commons Attribution License, which permits unrestricted use, distribution, and reproduction in any medium, provided the original work is properly cited.

Aplasia cutis congenita associated with fetus papyraceus, though rare, is well known. On the other hand, aplasia cutis congenita associated with fetus papyraceus presenting with symmetrical circumferential scarring encircling the trunk has not been previously reported. Herein, we report a 2-month-old girl with symmetrical circumferential scarring encircling the trunk associated with fetus papyraceus.

1. Introduction

Aplasia cutis congenita associated with fetus papyraceus (vanishing twin or mummified dead fetus), though rare, is a well-known phenomenon. To our knowledge, aplasia cutis congenita with symmetrical circumferential scarring encircling the trunk associated with fetus papyraceus has not been previously reported. Herein, we report a 2-month-old girl with extensive aplasia cutis congenita encircling the trunk. She was a survivor of a twin pregnancy; the co-twin died at a gestational age of 11 weeks.

2. Case Report

A 2-month-old girl presented to us with a history of a skin defect encircling her trunk since birth. The 28-year-old primigravida mother was healthy with no history exposure to drugs, infectious diseases, or trauma during pregnancy. Antenatal ultrasonography at 11 weeks of gestational age showed demise of one of the two monochorionic fetuses. The

rest of the pregnancy was uncomplicated. The infant was delivered at 36 weeks of gestation following a normal spontaneous vaginal delivery. The Apgar scores were 6 and 9 at 1 minute and 5 minutes, respectively. Her birth weight was 2.5 kg, length 49.5 cm, and head circumference 34.7 cm. Parents denied any history of consanguinity, similar skin conditions, or blistering disorders.

Examination revealed well-demarcated, symmetrical, circumferential scarring encircling the trunk (Figures 1 and 2). The vital signs (temperature 36.8°C, heart rate 115 beats per minute, and respiratory rate 35 breaths per minute) were normal. The rest of the examination was unremarkable. In particular, there was no evidence of other congenital abnormalities.

Given the history of spontaneous intrauterine demise of the co-twin at 11 weeks' gestational age and the finding of symmetrical truncal aplasia cutis congenita, a diagnosis of aplasia cutis congenita associated with fetus papyraceus was made. The patient was referred to a plastic surgeon for scar revision. The parents were happy with the esthetic outcome. There was no functional impairment.



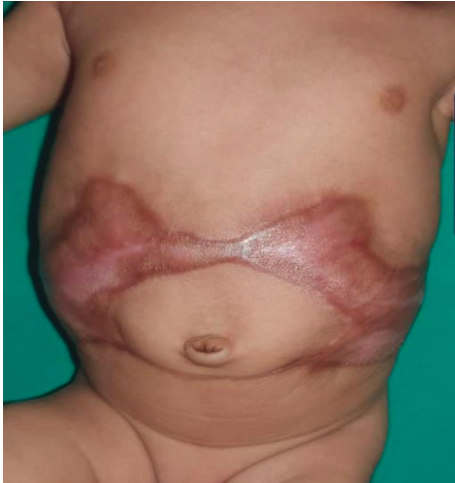

FIGURE 1: Aplasia cutis congenita presenting as a bilateral symmetrical well-demarcated butterfly-shaped (or stellate) pattern on the abdomen extending to the back.



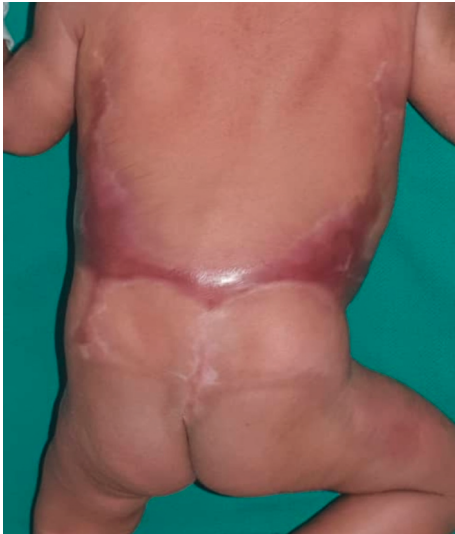

FIGURE 2: Aplasia cutis congenita in an H-shaped distribution on the back.

3. Discussion

Aplasia cutis congenita is a heterogeneous group of rare disorders characterized by a localized or widespread, complete or partial absence of different layers of the skin at birth, occasionally extending to the bone [1, 2]. This phenomenon was first described by Cordon in 1767 [3]. The condition can present at birth with scarring which represents lesions that have already healed *in utero* or with glistening absence of the skin which manifests as well-demarcated, translucent, ulcerated membranes through which the underlying structures can be visualized [4]. In the latter case, the lesions will eventually heal with scarring. The diagnosis of aplasia cutis congenita is mainly clinical. In 1986, Ilona Frieden classified aplasia cutis congenita into 9 groups, depending on the site of the skin defect, associated

anomalies, associated syndromes, underlying causes, and teratogens as causative agents as follows [1]:

- (i) Group 1: aplasia cutis congenita of the scalp without multiple anomalies
- (ii) Group 2: aplasia cutis congenita of the scalp associated with limb anomalies
- (iii) Group 3: aplasia cutis congenita of the scalp associated with epidermal and organoid nevi
- (iv) Group 4: aplasia cutis congenita overlying embryologic malformations
- (v) Group 5: aplasia cutis congenita associated with fetus papyraceus or placental infarcts
- (vi) Group 6: aplasia cutis congenita associated with epidermolysis bullosa
- (vii) Group 7: aplasia cutis congenita of the extremities without blistering
- (viii) Group 8: aplasia cutis congenita caused by specific teratogens
- (ix) Group 9: aplasia cutis congenita associated with malformation syndromes

Our patient had aplasia cutis congenita associated with fetus papyraceus and fits into group 5 of Frieden's classification. While 70 to 85% of individuals with aplasia cutis congenita have lesions localized to the vertex of the scalp, truncal aplasia cutis congenita, especially linear, bilateral, and symmetrical lesions with a stellate pattern, butterfly pattern, or "H" configuration, is typically associated with fetus papyraceus [5–8]. Truncal aplasia cutis congenita associated with fetus papyraceus is most common in mono-chorionic pregnancies, with loss of a sibling fetus at around the 12th to 14th week of gestation [6, 9]. While death of the co-twin in the late first or early second trimester leads to complete resorption of fetus papyraceus (vanishing twin) as is in the present case, later death results in mummification of the dead fetus [7].

In 2015, Meena et al. reported a newborn infant, a survivor of twin pregnancy, who had aplasia cutis congenita with symmetrical, stellate pattern involvement on the back, radiating laterally to both arms till elbow joints, both thighs till knee joints, and anteriorly to involve the trunk but sparing the subcostal angle [7]. Our case is unique in that the aplasia cutis congenita presented with symmetrical circumferential scarring encircling both the back and anterior trunk. To our knowledge, this has not been previously reported.

Presumably, aplasia cutis congenita results from disrupted development or degeneration of the skin *in utero*, leading to scarring or absence of the skin at birth [4, 10, 11]. The vascular theory suggests that the death of one twin *in utero* allows passage of thrombogenic materials to the living twin through placental vascular anastomoses, activating the coagulation cascade in the living twin and resulting in disseminated intravascular coagulation with ischemia and infraction of the developing skin [5–7]. This theory is not supported by the fact that fetal blood sampling immediately

before and within 24 hours of death in monochorionic twin pregnancies complicated by single intrauterine death did not reveal abnormal coagulation profiles [12, 13]. Intrauterine trauma is also a possibility although majority of cases do not have a history of intrauterine trauma. More likely, decreased or falling blood pressure of the dying twin leads to exsanguination and acute hypovolemia of the surviving twin with resultant ischemia of the skin and consequent aplasia cutis congenita [4, 10, 13, 14]. The characteristic involvement of the trunk and extremities is thought to represent watershed areas that are farthest from the vascular supply and therefore most susceptible to ischemic insults in the setting of hypovolemia [8, 15]. In this regard, Doppler ultrasound has demonstrated acute transfusion from the surviving to the dying twin [16].

4. Conclusion

We report a 2-month-old girl with an extensive aplasia cutis congenita encircling the trunk. She was a survivor of a twin pregnancy; the co-twin died at a gestational age of 11 weeks. To our knowledge, aplasia cutis congenita associated with fetus papyraceus presenting with symmetrical circumferential scarring encircling the trunk has not been previously reported.

Consent

Permission has been obtained from the parents of this child to have the photos of the child published.

Conflicts of Interest

Professor Alexander K. C. Leung is an academic editor of *Case Report in Pediatrics*. The manuscript was sent out for independent peer review. The authors declare that there are no additional conflicts of interest regarding the publication of this paper.

References

- [1] I. J. Frieden, "Aplasia cutis congenita: a clinical review and proposal for classification," *Journal of the American Academy of Dermatology*, vol. 14, no. 4, pp. 646–660, 1986.
- [2] A. K. C. Leung, K. F. Leong, and J. M. Lam, "Aplasia cutis congenita as a sole manifestation of congenital varicella syndrome," *Case Reports in Pediatrics*, vol. 2020, Article ID 6147250, 4 pages, 2020.
- [3] M. Cordon, "Extrait d'une lettre au sujet de trois enfants de la meme mere nes avec partie des extremities denuee de peau," *Journal of Medical and Pharmaceutical Innovation*, vol. 26, pp. 556–557, 1767.
- [4] X. Duan, G. Yang, D. Yu, C. Yu, B. Wang, and Y. Guo, "Aplasia cutis congenita: a case report and literature review," *Experimental and Therapeutic Medicine*, vol. 10, no. 5, pp. 1893–1895, 2015.
- [5] M.-M. Blouin, J. Bernard, F. Caron, and I. Auger, "Aplasia cutis congenita of the trunk and scalp associated with fetus papyraceus," *International Journal of Dermatology*, vol. 50, no. 6, pp. 733–735, 2011.
- [6] S. Kaur, A. Sangwan, S. Dayal, I. Dua, and V. Jain, "Aplasia cutis congenita, group 5 without fetus papyraceus in two newborns," *Indian Journal of Dermatology, Venereology, and Leprology*, vol. 82, no. 6, pp. 695–697, 2016.
- [7] N. Meena, A. Saxena, S. Sinha, and N. Dixit, "Aplasia cutis congenita with fetus papyraceus," *Indian Journal of Paediatric Dermatology*, vol. 16, no. 1, pp. 48–49, 2015.
- [8] M. L. Snyder and H. Ilyas, "Type V aplasia cutis congenita with fetus papyraceus," *JAAD Case Reports*, vol. 5, no. 4, pp. 303–305, 2019.
- [9] C. Uzuner, S. K. M. Seeho, and C. J. Smith, "Aplasia cutis congenita with foetus papyraceus: case report and review of the literature," *Journal of Obstetrics and Gynaecology*, vol. 37, no. 6, pp. 811–812, 2017.
- [10] R. Q. Klein, D. M. Robinson, C. D. Lieber, and R. J. Antaya, "Symmetric aplasia cutis congenita associated with fetus papyraceus: report of two cases," *Pediatric Dermatology*, vol. 28, no. 4, pp. 467–469, 2011.
- [11] L. Louise, M. Annabel, L. Hubert, G. Isabelle, and L. Gerard, "Fetus papyraceus: congenital pulmonary anomalies associated with congenital aplasia cutis on the surviving twin," *Pediatric Dermatology*, vol. 30, no. 6, pp. e143–e145, 2013.
- [12] U. Nicolini, M. P. Pisoni, E. Cela, and A. Roberts, "Fetal blood sampling immediately before and within 24 hours of death in monochorionic twin pregnancies complicated by single intrauterine death," *American Journal of Obstetrics and Gynecology*, vol. 179, no. 3, pp. 800–803, 1998.
- [13] T. Tempark and T. A. Shwayder, "Aplasia cutis congenita with fetus papyraceus: report and review of the literature," *International Journal of Dermatology*, vol. 51, no. 12, pp. 1419–1426, 2012.
- [14] M. L. Pieretti, R. Alcalá, P. Boggio et al., "Aplasia cutis congenita associated with fetus papyraceus," *Pediatric Dermatology*, vol. 32, no. 6, pp. 858–861, 2015.
- [15] J. M. Mazza, J. F. Klein, K. Christopher, and N. B. Silverberg, "Aplasia cutis congenita in a setting of fetus papyraceus associated with small fetal abdominal circumference and high alpha-fetoprotein and amniotic acetylcholinesterase," *Pediatric Dermatology*, vol. 32, no. 1, pp. 138–140, 2015.
- [16] U. Gembruch, S. Viski, K. Bagamery, C. Berg, and U. Germer, "Twin reversed arterial perfusion sequence in twin-to-twin transfusion syndrome after the death of the donor co-twin in the second trimester," *Ultrasound in Obstetrics and Gynecology*, vol. 17, no. 2, pp. 153–166, 2001.