Case Letters

"St. Peregrine tumor" with synchronous primary renal cell carcinoma

Sir,

We present a very rare case of squamous cell lung cancer having spontaneous regression (St. Peregrine tumor) with a synchronous primary renal cancer.

A 74-year-old male, chronic smoker with smoking index of more than 20 pack year, Stage III chronic obstructive pulmonary disease, presented with worsening exertional dyspnea and productive cough of 2-month duration. His chest radiograph showed a right parahilar opacity [Figure 1a]. The high-resolution computed tomography (CT) of chest showed a solid lesion in the right upper lobe with spiculated margin, internal hypoenhancing area, and positive bronchus sign [Figure 1b]. An incidental note was also made of a heterogeneously enhancing lesion in the mid pole of the right kidney. The sputum examination was negative for acid-fast bacilli, pyogenic culture, and GeneXpert. A fiberoptic bronchoscopy with transbronchial lung biopsy (TBLB) was performed. The TBLB was inconclusive. A CT-guided lung biopsy was performed. The chest radiograph and CT scan performed at the time of CT-guided biopsy showed that the lesion had significantly increased in size [Figure 1c and d]. It showed mixed inflammatory infiltrate, pigmented macrophages, and dense bronchoalveolar and interstitial fibrosis. The immunohistochemistry of the specimen was positive for CD8+ cells and natural killer cell, but there was no evidence of pyogenic infection or tuberculosis. A repeat biopsy was planned. However, the patient was lost to follow-up and reported back after 1 month. The chest radiograph and CT scan showed that the lesion

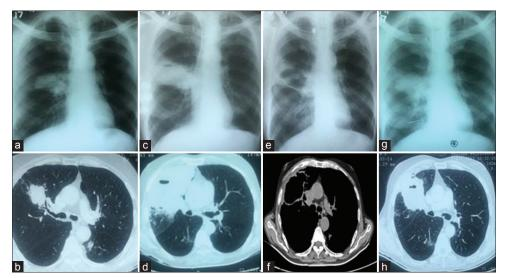

Figure 1: (a) Chest radiograph at presentation to us showing increase in the size of the right hilar region compared to previous radiograph shown in Figure 1. (b) Chest computed tomography scan lung window, transverse cut at the level of carina, corresponding to the chest radiograph in Figure 1a showing mass with tumor bronchus sign. (c) Chest radiograph after 1 month of Figure 1a showing further increase in the size of the right hilar lesion. (d) Chest computed tomography scan lung window transverse cut at the level of carina, at the time of first computed tomography-guided biopsy corresponding with radiograph of Figure 1c showing mass in the right upper lobe extending up to the pleura. (e) Chest radiograph after 1 month of Figure 1c showing a cystic opacity at the site where initially solid lesion was seen. (f) Corresponding computed tomography scan to the chest radiograph shown in Figure 1e, mediastinal window at the level of carina showing cystic opacity and regression of lesion. (g) Chest radiograph almost 3 months after nephrectomy showing re appearance of the lesion at the same site. (h) Corresponding computed tomography scan to the chest radiograph in Figure 1g, lung window at the level of carina showing solid mass in right upper lobe

Authors	Histologic type	Smoking status		Involvement of other organ	Possible cause of SR	Year of publication	Place of study
Sperduto et al.[4]	Squamous cell	Yes	T1N2M1	Adrenals	Not specified	1988	England
Liang et al. ^[5]	Squamous cell	N/A	T2N2M0	None	Herbs	2004	China
Pujol et al.[6]	Squamous cell	Yes	N/A	Brain	Anti Hu Ab	2007	France
Gladwish et al.[7]	Squamous cell	Yes	T2N3M0	Breast carcinoma	Herbal remedy Essiac	2010	Canada
Furukawa et al.[8]	Squamous cell	Yes	T1N0M0	None	Not specified	2011	Japan
Choi et al. ^[9]	Squamous cell	N/A	N/A	None	Immune system alteration secondary to infection (TB)	2013	South Korea
Park et al.[10]	Squamous cell	N/A	T4N2M1	Breast metastasis	Korean ginseng	2016	South Korea
Esplin et al.[11]	Squamous cell	Yes	T1N0M0	None	Not specified	2018	USA
Ariza-Prota et al.[12]	Squamous cell	Yes	T3N3M1	Skin	Not specified	2018	Spain

N/A: Not available, TB: Tuberculosis, SR: Spontaneous regression, TNM: Tumor-nodes-metastasis

became cystic [Figure 1e and f]. Hence, ultrasound-guided needle aspiration from the right kidney was done, which came positive for malignant cells. The patient underwent nephrectomy. Histopathological examination of the kidney mass revealed clear-cell carcinoma. The follow-up chest radiograph and CT after nephrectomy [Figure 1g and h] showed increase in size again. CT-guided lung biopsy now showed squamous cell carcinoma of lung, positive for P63 and P40 and negative for transcription termination factor 1. The first lung biopsy, immunohistochemistry, kidney biopsy, and second lung biopsy are shown in Figure 2a-d. The final diagnosis made was – spontaneously regressing squamous cell carcinoma lung – "St. Peregrine tumor" – with "synchronous primary" clear-cell carcinoma right kidney.

Everson and Cole defined spontaneous regression (SR) as the partial or complete disappearance of a malignant tumor.^[1] Kumar *et al.*^[2] presented "modified Everson and Cole criterion" which defines SR as: (1) the partial or complete disappearance of the tumor in the absence of all systemic or local treatment of the primary or metastatic lesion, (2) the patient has not received any systemic therapy (chemotherapy, radio-ablative techniques, and chemoembolization), and (3) primary malignancy is histologically diagnosed or the lesion appears malignant

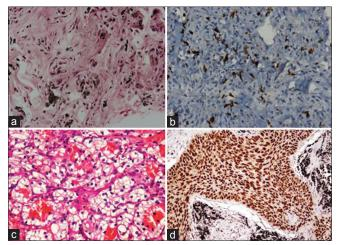

Figure 2: (a) The first histopathology sample which showed infiltration of lung parenchyma by inflammatory cells. (b) ×40 view of immunohistochemistry of first biopsy positive for CD8 cells. (c) ×40 view of histopathology of kidney mass showing clear cell carcinoma. (d) ×40 view of histopathology of second biopsy from lung mass with hematoxylin and eosin staining showing squamous cell carcinoma

radiographically or clinically. This phenomenon of SR is known for several hundred years and is also termed as St. Peregrine tumor.^[1] In our patient, the lesion had almost completely disappeared, he did not receive any specific treatment, the lesion appeared malignant radiologically, and it was proven malignant subsequently. Since he satisfied all the criteria, he was diagnosed to have "St. Peregrine tumor."

The incidence of SR is reported to be 1 in 60,000–100,000.^[3] Kumar *et al.*^[2] reported only two cases of SR due to primary lung cancers from 71 cases between 1951 and 2008. We could find only nine cases of squamous cell carcinoma having SR in MeSH database of PubMed. In majority of the reported cases, the possible cause of SR was not known [Table 1].^[4-12]

The possible mechanisms that are associated with SR are apoptosis, immune mediated, microenvironment changes, and DNA oncogenic suppression.^[13] Coley had proposed a role of infection in regression of tumors.^[14] Studies conducted by Scheider et al. and Iwakami et al. showed regulatory T-cells and CD8-positive lymphocytes, respectively, in lung malignancies with SR.^[15] The biopsy specimen of our patient showed CD8+ cells and natural killer cell, suggesting that T-cell-mediated reaction around the tumor leads to regression. The immunological reaction leading to SR in our case was possibly due to synchronous primary because lung cancer regressed in the presence of renal cancer and the removal of renal cancer led to reappearance of lung cancer. The presence of two malignancies in our patient, i.e., multiple primary malignancies, were synchronous primary tumors because they were diagnosed within a 6-month interval.

To conclude, there have been case reports of synchronous primary lung and renal cancer, but squamous cell carcinoma of lung and clear cell carcinoma of kidney have not been reported so far. The synchronous primary possibly led to immunological regression of lung cancer.

Declaration of patient consent

The authors certify that they have obtained all appropriate patient consent forms. In the form the patient(s) has/have given his/her/their consent for his/her/their images and other clinical information to be reported in the journal. The patients understand that their names and initials will not be published and due efforts will be made to conceal their identity, but anonymity cannot be guaranteed.

Acknowledgments

We sincerely thank the department of pathology for providing us the histopathology photomicrographs.

Financial support and sponsorship Nil.

Conflicts of interest

There are no conflicts of interest.

Sameer Vaidya, Dipti Gothi, Mahismita Patro, Ram Babu Sah, Ritu Kulshreshtha¹

Department of Pulmonary Medicine, ESI-PGIMSR, Delhi, ¹Department of Pathology, VPCI, New Delhi, India E-mail: diptigothi@gmail.com

REFERENCES

- 1. Everson TC, Cole WH. Spontaneous regression of malignant disease. J Am Med Assoc 1959;169:1758-9.
- Kumar T, Patel N, Talwar A. Spontaneous regression of thoracic malignancies. Respir Med 2010;104:1543-50.
- Cole WH. Efforts to explain spontaneous regression of cancer. J Surg Oncol 1981;17:201-9.
- Sperduto P, Vaezy A, Bridgman A, Wilkie L. Spontaneous regression of squamous cell lung carcinoma with adrenal metastasis. Chest 1988;94:887-9.
- Liang HL, Xue CC, Li CG. Regression of squamous cell carcinoma of the lung by Chinese herbal medicine: A case with an 8-year follow-up. Lung Cancer 2004;43:355-60.
- 6. Pujol JL, Godard AL, Jacot W, Labauge P. Spontaneous complete remission of a non-small cell lung cancer associated with anti-Hu antibody syndrome. J Thorac Oncol 2007;2:168-70.
- Gladwish A, Clarke K, Bezjak A. Spontaneous regression in advanced non-small cell lung cancer. BMJ Case Rep 2010;2010. pii: bcr0720103147.
- Furukawa M, Oto T, Yamane M, Toyooka S, Kiura K, Miyoshi S, et al. Spontaneous regression of primary lung cancer arising from an emphysematous bulla. Ann Thorac Cardiovasc Surg 2011;17:577-9.
- 9. Choi SM, Go H, Chung DH, Yim JJ. Spontaneous regression of squamous cell lung cancer. Am J Respir Crit Care Med 2013;188:e5-6.
- Park YH, Park BM, Park SY, Choi JW, Kim SY, Kim JO, et al. Spontaneous regression in advanced squamous cell lung carcinoma. J Thorac Dis 2016;8:E235-9.
- Esplin N, Fergiani K, Legare TB, Stelzer JW, Bhatti H, Ali SK, et al. Spontaneous regression of a primary squamous cell lung cancer following biopsy: A case report. J Med Case Rep 2018;12:65.

- 12. Ariza-Prota M, Martínez C, Casan P. Spontaneous regression of metastatic squamous cell lung cancer. Clin Case Rep 2018;6:995-8.
- 13. Salman T. Spontaneous tumor regression. J Oncol Sci 2016;2:1-4.
- 14. Jessy T. Immunity over inability: The spontaneous regression of cancer. J Nat Sci Biol Med 2011;2:43-9.
- Lopez-Pastorini A, Plönes T, Brockmann M, Ludwig C, Beckers F, Stoelben E, et al. Spontaneous regression of non-small cell lung cancer after biopsy of a mediastinal lymph node metastasis: A case report. J Med Case Rep 2015;9:217.

This is an open access journal, and articles are distributed under the terms of the Creative Commons Attribution-NonCommercial-ShareAlike 4.0 License, which allows others to remix, tweak, and build upon the work non-commercially, as long as appropriate credit is given and the new creations are licensed under the identical terms.

Access this article online				
Quick Response Code:	Website: www.lungindia.com			
	DOI: 10.4103/lungindia.lungindia_413_18			

How to cite this article: Vaidya S, Gothi D, Patro M, Sah RB, Kulshreshtha R. "St. Peregrine tumor" with synchronous primary renal cell carcinoma. Lung India 2019;36:256-9.

© 2019 Indian Chest Society | Published by Wolters Kluwer - Medknow