CASE REPORT

Early Onset Cerebral Infarction in Schimke Immuno-Osseous Dysplasia

How to Cite This Article: Babaei AH, Inaloo S, Basiratnia M, Derakhshan A. Early Onset Cerebral Infarction in Schimke Immuno-Osseous Dysplasia. Iran J Neurol. Summer 2018; 12(3):126-132

Amir HOSSEIN BABAEI MD¹, Soroor INALOO MD², Mitra BASIRATNIA MD³, Ali DERAKHSHAN MD³

 Medical Student, Student Research Committee, Shiraz University of Medical Sciences, Shiraz, Iran
Department of Pediatric Neurology, Neonatal Research Center, Shiraz University of Medical Sciences, Shiraz, Iran

3. Department of Pediatrics Nephrology, Shiraz Nephrology-Urology Research Center, Shiraz University of Medical Sciences, Shiraz, Iran

Corresponding Author: Basiratnia M. MD Email: m_basiratnia@yahoo.com Nephrology Urology Research Center, Shiraz University of Medical Sciences, Shiraz, Iran. Tell: +98-9177875341 Fax: 071-36474298

Received: 04- Feb -2017 Last Revised: 28- May -2017 Accepted: 04- July -2017

Abstract

Schimke Immuno-osseous Dysplasia (SIOD) is a rare autosomal recessive disease caused by a biallelic mutation in SMARCAL1 gene. Typical findings in SIOD include spondylo-epiphyseal dysplasia, steroid resistance nephrotic syndrome, progressive renal failure, T-cell immunodeficiency, bone marrow failure, and cerebral infarction. In this case report, we describe a 9-yr-old girl who presented with failure to thrive in infancy. Nephrotic syndrome was diagnosed at the age of four years. She had three episodes of admission with cerebral stroke due to moyamoya syndrome. In the last admission at Namazi Hospital, Shiraz, southern Iran, in October 2016, she had new cerebral ischemia, developed seizure, and finally died.

Keywords: Schimke immuno-osseous dysplasia; Cerebrovascular disorders; Renal insufficiency; Nephrotic syndrome

Introduction

Schimke Immuno-Osseous Dysplasia (SIOD) (OMIM: 242900) is a rare autosomal recessive disease caused by a biallelic mutation in *SMARCAL1* gene (Gene ID: 50485; NG_009771.1; OMIM: 606622). The incidence of SIOD is not clear, but it has been estimated to be 1 in every 1000000 to 3000000 live births in the United States (1).

Common findings in SIOD include spondylo-epiphyseal dysplasia (SED), Steroid Resistance Nephrotic Syndrome (SRNS), progressive renal failure, and T-cell immunodeficiency. Atherosclerosis, cerebral infarction, Transient Neurologic Attacks (TNAs), hypothyroidism, and corneal opacity are also associated with SIOD. Bone marrow failure, autoimmune disease, non-Hodgkin lymphoma, and osteosarcoma has also been reported in these patients previously (1-3).

Up to now, only two patients with SIOD have been reported in Iran (2, 3).

Herein, we describe a 9-yr-old girl with SIOD who presented initially with failure to thrive in infancy. Nephrotic syndrome was diagnosed when she

was 4 yr old.

Case report

In October 2016, a 9-yr-old girl with chief complaint of nausea, vomiting, lethargy, and decreased level of consciousness referred to the Neurology Department of Namazi Hospital, Shiraz, southern Iran.

The proband was the third offspring of healthy consanguineous parents (cousins). She had a healthy brother and sister. She was delivered through cesarean section due to oligohydramnios (birth weight = 2700 gr, body length = 48 cm). She had a short neck and trunk, pectus carinatum, and kyphosis. The first problem of the patient occurred at five months of age when growth retardation was detected in routine workup. Dental age was also delayed compared to chronological age. Indeed, bone survey showed delayed bone age, J-shaped sella, periarticular and diffused osteopenia, and flattening of thoracic vertebrae. She developed urinary tract infection when she was 11 months old. In voiding cystourethrogram, bilateral vesicoureteral reflux was diagnosed. Kidneys, ureters, and urinary bladder ultrasonography and renal scintigraphy were normal.

At the age of 4 yr, urine analysis showed proteinuria for the first time and after more workups, nephrotic syndrome was confirmed.

She had no new problems up to the age of 6 yr when she developed sudden onset right upper extremity paresthesia and weakness. Brain MRI was performed and showed ischemic and hemorrhagic infarct in the left parieto-occipital and left caudate lobe. Brain Magnetic Resonance Angiography (MRA) also revealed significant wall irregularity of both internal carotid arteries, left Middle Cerebral Artery (MCA), basilar artery, and left Posterior Cerebral Artery (PCA). MRI of the cervical spine was normal.

Two years later, she developed slurred speech and paresthesia, and weakness was progressed to her lower extremities. Brain MRI was performed again revealing new acute ischemic infarction in the right temporoparietal lobe. Encephalomalacia with surrounding gliosis was also noted involving the left parieto-occipital lobe because of the old infarction. Complete obstruction of the right MCA from the proximal part was seen in brain MRA. There was also evidence of significant wall irregularity and stenosis in basilar artery, PCA, Anterior Cerebral Artery (ACA), internal carotid arteries, and vertebral arteries. These findings were in favour of moyamoya syndrome (Figure 1). Brain Magnetic Resonance Venography (MRV) was normal. (Figure1).

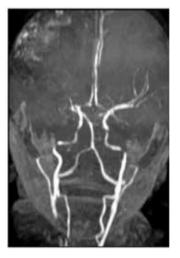

Figure 1. Patient's brain Magnetic Resonance Angiography (MRA) on the second admission

Analysis of *SMARCAL1* gene was performed for detection of mutations (1), which revealed a homozygous nonsynonymous homozygous mutation c. (2459G>A). This mutation was found by direct sequencing of both sense and antisense strands of the 16 coding and 2 noncoding exons of SMARCAL1 (Figure 2).

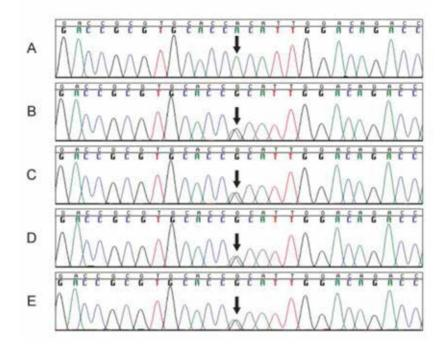

Figure 2. The chromatogram indicates the homozygous mutation of SMARCAL1 gene in the proband. Panel (A), from the proband illustrating AA sequence (c.2459) leading to the substitution of Arginine (CGC) at position 820 in the protein by histidine (CAC). Panels (B, C, D, and E) show heterozygote (G/A) pattern of the same section from the patient's parents and siblings.

Her last admission was at the age of 9 yr due to nausea, vomiting, lethargy, and decreased level of consciousness (Glasgow Coma Scale 7/15) at the Namazi Hospital, Shiraz, southern Iran, in October 2016. In the emergency room, she had four episodes of Generalized Tonic-Clonic (GTC) seizure, controlled by phenytoin and diazepam. The Electroencephalogram (EEG) was in favor of diffused brain suppression. Indeed, brain MRI noted encephalomalacia in the territory of right and left MCA with involvement of the whole right parietal lobe due to previous infractions. (Figure3). Besides, laminar necrosis was detected in the right parietal lobe. There was also evidence of a hematoma in the right parietal lobe. Ventricular dilatation was observed due to brain parenchymal atrophy and volume loss (Figure 3). She also had hyperkalemia, metabolic acidosis and anuria, and high creatinine level due to End-Stage Renal Disease (ESRD). Hemodialysis was not done owing to her parents' dissatisfaction with insertion of central veins catheter, and she just received conservative therapy. Finally, she expired because of cardiopulmonary arrest following pulmonary

hemorrhage. The laboratory findings of the patient have been presented in Table 1.

Laboratory tests	Measured level	Normal values
Hemoglobin (gr/dl)	8.5	12-14.5
White blood cells $(10^3 / \mu l)$	6300	3400-10800
Polymorph (10 ³ /µl)	5008 (79.5%)	1500-8500
Lymphocyte (10 ³ /µl)	1071 (17%)	1500-6500
Monocyte $(10^3 / \mu l)$	220 (3.5%)	0-800
Platelet (10 ³ /µl)	95000	150000-450000
BUN (mg/dl)	40	6-21
Creatinine (mg/dl)	6	0.6-1.2
Ca (mg/dl)	8.9	8.8-10.2
P (mg/dl)	7.1	2.7-4.5
ALT (U/L)	19	7-45
AST (U/L)	35	8-50
Alk Phosphatase (U/L)	465	183-402
Total Bilirubin	0.3	0.2-1.2
Direct Bilirubin	0.1	Under 0.4
Na (meq/l)	149	136-145
K (meq/l)	6.1	3.5-5.5
TG (mg/dl)	149	Under 150
Cholesterol (mg/dl)	153	Under 200
Albumin (mg/dl)	1.6	3.5-5.2
Total protein (mg/dl)	4.6	6.6-8.8
TSH (mIu/ml)	3.24	0.35-4.94
T4 (ng/dl)	5.68	4.78-11.72
T3 (ng/dl)	0.75	0.58-1.59
24-hour urine protein (mg)	1100	Under 140
T cell (CD+3) (%)	32	55-78
T cell (CD+4) (%)	6	27-53
T cell (CD+8) (%)	21	19-34
T cell (CD+16) (%)	10	9.2-19.7
T cell (CD+19) (%)	58	10-31
(CD4/ CD8)	0.29	0.9-2.6
ESR (mm/hr)	95	3-13

Table 1. The laboratory data of the patient on admission

CRP	13	Under 6
	pH: 1.013 pro: 4+	
	blood: 3+ glucose: 3+	
	ketone: 1+ RBC: 4-6	
Urine analysis	WBC: 3-4	
	Bacteria: moderate	
	Nitrite: negative	
	Leukocyte esterase: negative	

BUN, blood urea nitrogen; Ca, calcium; AST, aspartate transaminase; ALT, alanine transaminase; Alk phosphatase, alkaline phosphatase; Na, sodium; K, potassium; TG, triglyceride; TSH, thyroid stimulating hormone; T4, thyroxine; T3, triiodothyronine; ESR, erythrocyte sedimentation rate; CRP, C-reactive protein.

Informed consent form was obtained from parents before participation in the study in accordance. Ethics Committee of Shiraz University of Medical Sciences approved the study.

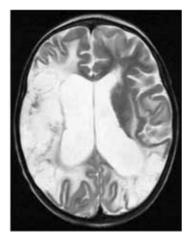

Figure 3. Patient's brain MRI on the last admission

Discussion

We presented a 9-yr-old girl with failure to thrive and SRNS who developed cerebral infarction at the age of 6 yr as a complication of SIOD.

The exact etiology of SIOD has not been clearly recognized. Although about 55 different mutations in *SMARCAL1* gene have been identified in association with SIOD; only 50%-60% of

individuals with SIOD have detectable mutations in this gene (1). Mutations in other unidentified genes can also cause SIOD. The SMARCAL1 gene is located on chromosome 2q35 and encodes the HepArelated protein (HARP), a member of the Sucrose Non-Fermentable (SNF2) family of ATPase that acts as a chromatin remodeler within multi-protein complexes. This protein is an ATPdriven annealing helicase involved in a wide range of biological functions; including transcription, DNA replication, and DNA repair (1).

The mean lifespan of individuals with SIOD is 11 yr. The most important causes of death include infection (23%), stroke (13%), pulmonary hypertension and congestive heart failure (13%), renal failure (11%), complications of organ transplantation (9%), lymphoproliferative disease (4%), gastrointestinal complications (4%), respiratory failure (4%), bone marrow failure (2%), non-Hodgkin lymphoma (2%), pancreatitis (2%), and other unreported cases (13%) (4).

The first laboratory abnormality in our patient was proteinuria in nephrotic range and SRNS; however, kidney biopsy was not done due to her parents' dissatisfaction. Angiotensin-Converting Enzyme Inhibitors (ACE-I) and prednisolone were prescribed for the patient but the patient didn't go to remission.

Nowadays, SIOD children's life expectancy has increased due to recent advances in transplantation and dialysis. Yet, cerebrovascular disease has become an important cause of morbidity and mortality.

SMARCAL1 gene mutation can result in a broad range of neurological manifestations in SIOD ranging from severe migraine-like headaches and TNAs to ischemic events. TNAs are frequently focal and do not have an ischemic origin (4). On the other hand, cerebral ischemic events are precipitated by hypertension occurring due to administration of high doses of steroids or even disease progression. Patients with TNAs or strokes usually have diffuse progressive cerebral arteriosclerosis, while those with isolated migrainelike headaches do not.

"Cerebrovascular pathology in SIOD could result from several factors. Atherosclerosis could result from the combination of hypertension and hyperlipidemia secondary to renal disease with immune dysfunction" (5). "Additionally, vascular changes include focal intimal lipid deposition, focal myointimal proliferation, macrophage invasion, foam cells, fibrous transformation, and calcium deposits" (6). Another possible mechanism of microscopic vascular pathology is decreased elastin expression, which leads to disorganized internal elastic lamina and medial and intimal hyperplasia (7).

Seizure is another neurological manifestation of SIOD. These patients had EEG abnormalities, such as excessive background slowing and foci of

rhythmic and arrhythmic slowing. Nonetheless, a small number of them experienced clinical seizure before occurrence of cerebral ischemia. The particular pathophysiology of seizure in these patients is not clear, but cortical microgenesis has been associated with primary generalized epilepsy and partial epilepsy (8). One of the suspicious causes of early-onset seizure after acute ischemia with cortical and subcortical involvement is increased extracellular concentrations of glutamate that leads to recurrent epileptiform-type neuronal discharges. Late-onset seizures can occur owing to gliosis and development of a meningocerebral cicatrix. Hyperexcitability of neurons subsequent to changes in membrane properties, selective neuronal loss, deafferentation, and collateral sprouting may be other causes of seizures (9).

In conclusion, SIOD should be considered in children with growth retardation, SRNS, skeletal abnormalities, and neurological symptoms. Patients suspected to have SIOD, even before development of the full picture, should be carefully monitored for neurological symptoms, such as migraine-like headaches, mood and memory problems, seizure, and cerebrovascular accident. Moreover, evaluation of cerebral vasculature and preventive vascular intervention in patients with cerebrovascular abnormality may be helpful in preventing early-onset cerebral infarction.

Acknowledgment

The authors wish to thank Dr. Karmela Kamali for assistance with x-ray review, Dr. Majid Fardaei for assistance with DNA extraction, and Dr. Marie Morimoto for performing gene analysis. Thanks also goes to Ms. A. Keivanshekouh at the Research Improvement Center of Shiraz University of Medical Sciences for improving the use of English in the manuscript.

This article was supported by the Vice Chancellor for Research of Shiraz University of Medical Sciences (grant number: 94-01-18-10110).

Author`s contribution

Amir Hossein Babaei: Acquisition and interpretation of data for the work; and Drafting the manuscript.

Soroor Inaloo: Acquisition and interpretation of data for the work; and revising the manuscript critically.

Mitra Basiratnia: Substantial contributions to the conception or design of the work; acquisition and interpretation of data for the work; and revising the manuscript critically.

Ali Derakhshan: Substantial contributions to the conception or design of the work; and revising the manuscript critically.

All authors read and approved the final manuscript and are agree to be accountable for all aspects of the work.

Conflict of Interest

The authors declare that there is no conflict of interest.

References

- Santangelo L, Gigante M, Netti GS, Diella S, Puteo F, Carbone V, et al. Anovel SMARCAL1 mutation associated with a mild phenotype of Schimke immuno-osseous dysplasia (SIOD). BMC Nephrol 2014; 15: 41.
- 2. Basiratnia M, Baradaran-Heravi A, Yavarian M, Geramizadeh B, Karimi M. Non-hodgkin

lymphoma in a child with schimke immunoosseous dysplasia. Iran J Med Sci 2011; 36(3): 222-5.

- Basiratnia M, Fallahzadeh MH. Schimke immuno-osseous dysplasia. Saudi Med J 2007; 28(3):457-60.
- Morimoto M et al. Schimke Immunoosseous Dysplasia. In: GeneReviews(R), R.A. Pagon, et al., Editors. 1993-2016, University of Washington, Seattle University of Washington, Seattle. All rights reserved.: Seattle (WA).
- Zieg J, Krepelova A, Baradaran-Heravi A, Levtchenko E, Guillén-Navarro E, Balascakova M, et al. Rituximab resistant evans syndrome and autoimmunity in Schimke immunoosseous dysplasia. Pediatr Rheumatol Online J 2011; 9(1): 27.
- Clewing JM, Antalfy BC, Lücke T, Najafian B, Marwedel KM, Hori A, et al. Schimke immuno-osseous dysplasia: a clinicopathological correlation. J Med Genet 2007; 44(2): 122-30.
- Morimoto M, Yu Z, Stenzel P, Clewing JM, Najafian B, Mayfield C, et al. Reduced elastogenesis: a clue to the arteriosclerosis and emphysematous changes in Schimke immuno-osseous dysplasia? Orphanet J Rare Dis 2012; 7: 70.
- Deguchi K, Clewing JM, Elizondo LI, Hirano R, Huang C, Choi K, et al. Neurologic phenotype of Schimke immunoosseous dysplasia and neurodevelopmental expression of SMARCAL1. J Neuropathol Exp Neurol 2008. 67(6): 565-77.
- Camilo O and Goldstein LB. Seizures and epilepsy after ischemic stroke. Stroke 2004; 35(7): 1769-75.