# A Case of Coexisting Behcet's Disease and Ankylosing Spondylitis

Hyun Kyu Chang, M.D., Eun Hee Cho, M.D.\*

Jeong Uk Kim, M.D.\*, Hwan Herr, M.D.\*

Department of Internal Medicine, Department of Ophthalmology\*, Department of Clinical Pathology\*, Department of Dermatology\*, Asan-Foundation Kangnung Hospital, Kangnung, Korea

Behcet's disease (BD) is a chronic inflammatory condition involving several organs, such as skin, mucous membrane, eye, joint, intestine, lung and central nervous system. Ankylosing spondylitis (AS) is a prototype of seronegative spondyloarthropathy, and a chronic systemic inflammatory disorder of the axial skeleton, mainly affecting the sacroiliac joint and spine. In the latter, systemic complications may develop in addition to joint involvement. The coexistence of BD and AS has been rarely reported in the literature. The inclusion of BD among seronegative spondyloarthropathy and whether sacroilitis (SI) develops in BD are still being debated. We describe a 28-year-old man who has fulfilled the diagnostic criteria for BD and AS as well.

Key Words: Behcet's disease, Ankylosing spondylitis, Sacroiliitis

## INTRODUCTION

It is debatable that BD could be included among seronegative spondyloarthropathy<sup>1,2)</sup>. Some investigators have reported an increased prevalence of SI and AS in patients with BD, but others have found a prevalence that does not differ from that of the general population. The case described here was first diagnosed as ankylosing spondylitis. At that time, he had had recurrent oral uker. Several years later, painful scrotal uker, and panuve its that is a different clinical finding in AS, had developed.

### CASE

A 28-year-old man presented with painful swelling of the right knee. He had been having recurrent oral ulter for the past ten years. Seven years ago, he had pain in the right heel, buttocks and lower back. The pain and

Address reprint requests to: Hyun Kyu Chang, Asan Kangnung Hospital, Department of Internal Medicine, 415 Bangdongri, Sachummyun, Kangnung-City, Kangwondo, Korea, 210-711 stiffness in the lower lumbar region and buttock was worse in the early morning and improved with activity. Subsequently, painful swelling of the right knee developed. He was diagnosed to have AS at the University Medical Center. He had been treated with indomethacin, low-dose methotrexate and sulfasalazine during three years. After that, he withheld the medications by himself. Painful scrotal ulcer occurred and painful swelling of right knee developed again two years ago.

Physical examination revealed multiple aphthous ulcers on the buccal mucosa, papulopustular eruptions on the anterior chest and scrotal ulcer. There were tenderness and swelling on the right knee. The chest expansion was 5 cm and the modified Shobber test was 15 cm. The pathergy test was negative. Hematological and biochemical tests were as follows: WBC 9200/mm3, hematocrit 40.1%, platelet 32 1000/mm3, total protein 7.2 g/dl, albumin 4.4 g/dl, AST 26 IU/L, ALT 35 IU/L, creatine kinase 76 IU/L. Erythrocyte sedimentation rate was 30 mm/hr and C-reactive protein was negative. Urinalysis and coagulation tests were normal Rheumatoid factor, antinuclear antibody and antineutrophil cytoplasmic antibody were negative. Both HLA-B27 and B51 antigens

were positive. Bilateral SI (right: grade 4, left: grade 3) was noted on plain pelvis radiograph (Figure 1) and T2-weighted magnetic resonance imaging (Figure 2).

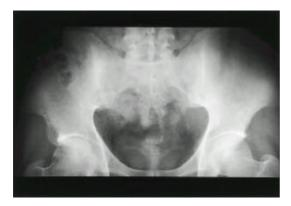

Fig.1. Plain pelvis radiograph shows the obliteration of joint space in both sacroiliac joints (right>left) and the juxta-articular bony sclerosis.

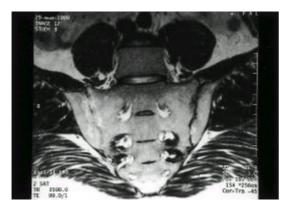

Fig. 2. T2-weighted magnetic resonance imaging shows the increased signal intensity of subchondral marrow, and the obliteration of joint space in both sacroiliac joints (right>left).

Initially he was treated with indomethacin 50 mg/day, sulfasalazine 2g/day, methotrexate 7.5 mg/week and colchicine 1.2 mg/day. Because of persisting, painful swelling of the right knee, methotrexate was increased to 15 mg/week, and intra-articular injection of triamcinolone acetonide 40 mg was done. While being treated, recurrent acute iritis with hypopyon, posterior uve it is and papillitis in both eyes (figure 3 & 4) were developed. Prednisolone 40 mg/day and cyclosporine 5 mg/kg/day were prescribed.

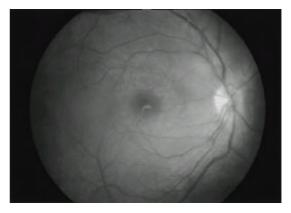

Fig. 3. Fundus photograph of the right eye shows haziness due to posterior vitritis. There are elevation and blurring of the optic disc suggesting papillitis.

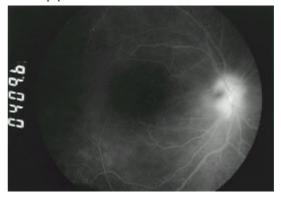

Fig. 4. Fluorescein angiogram of the right eye reveals prominent leaking of optic disc and diffuse hyperfluorescence due to posterior vitritis.

### DISCUSSION

There are no specific diagnostic or laboratory tests for BD. The diagnosis of BD mainly depends upon the thorough history taking and clinical manifestations. The diagnosis of AS is also based on the clinical findings and the radiographic SI Our case fulfilled the diagnostic criteria of BD by the International Study Group for Behcet's Disease<sup>3)</sup> and modified New York criteria for AS<sup>4)</sup>. Although there are some reports for a coexisting BD and AS<sup>5-8)</sup>, it is unclear whether that occurs incidentally or overlaps like other connective tissue diseases.

Some investigators report a high prevalence of SI in patients with BD and, therefore, suggested that BD should be included in seronegative spondyloarthritides,

whereas recent reports suggests no association between the two conditions. Dilsen and co-workers reported the highest values, 33 (10%) patients with AS and 112 (34%) with SI in 331 Turkish patients with BD<sup>9</sup>. Kahan et al. found AS in 2 (6.2%) of 32 patients with BD in France 10. In Britain, Caporn et al reported erosive SI in 7 (50%) of 14 patients with BD<sup>11</sup>. However, other authors found no association between SI or AS and BD in Japan 12, North America<sup>13)</sup>, Iraq<sup>14)</sup>, Britain<sup>15)</sup> and Turkey<sup>16)</sup>. Yazici et al. reported only a single patient among 184 BD patients in Turkey<sup>17)</sup>. It remains unclear why there are differences in prevalence between AS or SI and BD. Yazici and co-workers suggested that there was high observer variability in reading the anteroposterior radiographs of the sacroiliac joints 18). Olivieri et al. suggested that computed tomography may reduce differences due to error in the radiological evaluation of the sacroiliac joints2). So far, there are no reports about association of SI or AS in patients with BD in Korea.

The course of eye involvement in BD and AS is so different. The HLA-B27 asssociated uve its like AS usually involves the anterior uveal track and follows a benign course. However, the uve it in BD involves both anterior and posterior uveal tracts and causes the loss of sight in 25 % of patients <sup>19)</sup>. Whereas most patients with AS have HLA-B27 antigen, the relationship between HLA-B51 and BD appears to be in some racial populations. Both HLA-B27 and B51 (B5) antigens were more frequent in patients with coexisting BD and AS than in healthy controk<sup>9)</sup>. The eye involvement in our case was anterior uve its, posterior uve its and retinal papillitis that are similar to the features in BD. He had both HLA-B27 and B51 antigens.

Until now the problem has been mainly limited to whether the frequency of SI and AS is greater in BD. In order to define the relationship between AS and BD, more reports and experience will be needed. Furthermore, case control studies should be done in different countries.

### REFERENCES

- Lee SK, Lee J. Behcet's disease: A rheumatologic perspective. Yonsei Med J 1997; 38:395-400.
- Olivieri I, Salvarani C, Cantini F. Is Behcet's disease part of the spondyloarthritis complex? J Rheumatol 1997; 24:1870-1872.
- 3. International Study Group for Behcet's disease. Criteria for diagnosis of Behcet's disease. Lancet 1990;

- 335:1078-1080.
- Van der Linden SM, Valkenburg HA, Cats A. Evaluation of diagnostic criteria for ankylosing spondylitis: A proposal for modification of the New York criteria. Arthritis Rheum 1984; 27:361-368.
- Tosun M, Uslu T, Ibrahim Imamoglu H, Bahadir S, Erdolu S, Guler M. Coexisting ankylosing spondylitis and Behcet's disease. Clin Rheumatol 1996; 15:619-620.
- Olivieri I, Gemignani G, Busoni F, Pecori F, Camerini E, Trippi D, Pasero G. Ankylosing spondylitis with predominant involvement of the cervical spine in a woman with Behcet's syndrome. Ann rheum Dis 1988; 47:780-783
- Beiran I, Schaff J, Dori D, Miller B. A change in ocular involvement in a patient suffering from ankylosing spondylitis and Behcet's disease. Eur J Ophthalmol 1995; 5:192-194.
- Olivieri I, Cantini F, Napoli V, Braccini G, Padula A, Pasero G. Seronegative spondyloarthropathy without spine involvement in Behcet's syndrome. Clin Rheumatol 1993: 12:396-400.
- Disen N, Konice M, Aral O. Why Behcet's disease should be accepted as a seronegative arthritis. In: Lehner T, Barnes CG, eds. Recent Advances in Behcet's disease. London:Royal Society of Medicine Services, 1986: 281-284.
- Kahan A, Amor B, Benhamou CL, Saporta L. Association du syndrome de Behcet et de la spondylarthrite ankylosante [Association of Behcet's disease and ankylosing spondylitis]. Ann Med Interne 1982: 133:573-575.
- Capom N, Higgs ER, Dieppe PA, Watt I Arthritis in Behcet's syndrome. Br J Radiol 1983; 56:87-91.
- Shimizu T, Ehrlich GE, Hayashi K. Behcet's disease.
   Semin Arthritis Rheum 1979; 8:223-260.
- O'Duffy JD. Behcet's disease. In: Kelley WN, Harris ED, Ruddy S, Sledge CB, eds. Textbook of Rheumatology.
   3rd ed. Philadelphia:WB Saunders, 1989:1209-1214.
- Al-Rawi ZS, Sharquie KE, Shalifa SJ, Al-Hadithi FM, Munir JJ. Behcet's disease in Iraqi patients Ann Rheum Dis. 1986; 45:987-990.
- Chamberlain MA. Behcet's syndrome in 32 patients in Yorkshire. Ann Rheum Dis 1977; 36:491-499.
- Yurdakul S, Yazici H, Tzn Y, et al. The arthrits of Behcet's disease: A prospective study. Ann Rheum Dis 1983; 42:505-515.
- Yazici H, Tuzlaci M, Yurdakul S. A controlled study of sacroiliitis in Behcet's disease. Ann Rheum Dis 1981; 40:558-559
- Yazici H, Turun M, zdogan H, Yurdakul S, Akinci A, Barnes CG. Observer variation in grading sacroiliac radiographs might be a cause of sacroilitis reported in certain disease states. Ann Rheum Dis. 1987; 46:139-145
- Hazleman BL. Rheumatic disorders of the eye and the various structures involved. Br J Rheumatol 1996; 35:258-268.