Photo Clinic

A Large Congenital Ventricular Outpouching

Tahereh Davarpasand, MD*, Mohammad Sahebjam, MD, Mohammad Alidoosti, MD

Tehran Heart Center, Tehran University of Medical Sciences, Tehran, Iran.

A 64-year-old diabetic man with the complaint of an atypical chest pain of many years' duration and a mildly positive myocardial perfusion scan was referred for coronary artery angiography. The patient's electrocardiography showed a J-point elevation in the precordial leads. Transthoracic echocardiography (two-dimensional and three-dimensional) revealed localized thinning and an outpouching that extended from the mid inferoseptal and anteroseptal wall of the left ventricle (LV) to the mid inferior wall with a mild LV systolic dysfunction (Figure 1, Figure 2, Video 1, & Video 2).

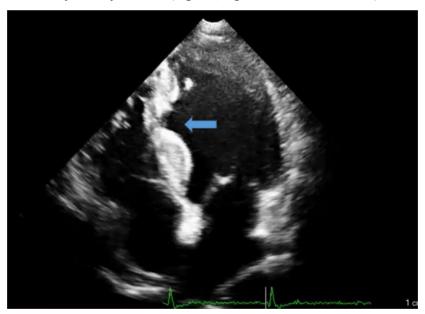

Figure 1. Four-chamber view of two-dimensional transthoracic echocardiography, showing a diverticulum in the mid inferoseptal wall (arrow)

J Teh Univ Heart Ctr 2019;14(1):42-43

This paper should be cited as: Davarpasand T, Sahebjam M, Alidoosti M. A Large Congenital Ventricular Outpouching. J Teh Univ Heart Ctr 2019;14(1):42-43.

Keywords: Heart defect, congenital; Echocardiography; Echocardiography, three-dimensional; Heart ventricles

*Corresponding Author: Tahereh Davarpasand, Assistant Professor of Cardiology, Department of Cardiology, Tehran Heart Center, North Kargar Street, Tehran, Iran. 1411713138. Tel: +98 21 88029731. Fax: +98 21 88029731. E-mail: tahereh.davarpasand@yahoo.com.

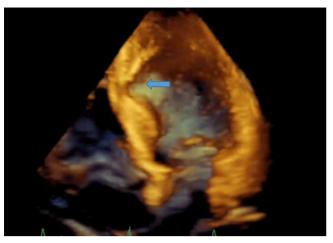

Figure 2. Four-chamber view of three-dimensional transthoracic echocardiography, showing a diverticulum in the mid inferoseptal wall (arrow)

Coronary artery angiography showed normal coronary arteries, and ventriculography revealed a narrow-necked outpouching in the posterobasal LV wall with systolic contractions, suggestive of an asymptomatic huge ventricular diverticulum (Figure 3). The patient refused to undergo cardiac magnetic resonance imaging despite our recommendation.

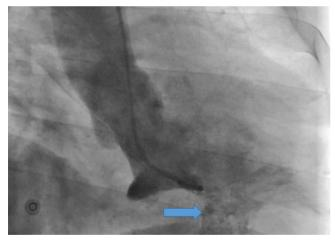

Figure 3. Right anterior oblique view of left ventricular angiography, showing a diverticulum in the posterobasal wall (arrow)

Congenital LV diverticula constitute a rare congenital disorder, especially in adulthood.¹ Although most of these diverticula are congenital in etiology, one can never be sure. Diverticula are more prevalent in Asia than are primary LV aneurysms and are associated with other cardiac and extracardiac anomalies in more than 30% of cases. The most common differential diagnosis is a ventricular aneurysm, which can be differentiated according to the morphology of the defect and the associated coronary artery disease in secondary type aneurysms.¹, ² Arrhythmias, emboli and

strokes, ruptures, and even sudden cardiac deaths are the rare complications of diverticula. The management is done individually according to the patient's symptoms and associated complications; however, there is not a documented outcome and a valuable long-term follow-up.²

To watch the following videos, please refer to the relevant URLs:

http://jthc.tums.ac.ir/index.php/jthc/article/view/934/821

Video 1. Left ventricular diverticulum in 2chamber view of transthoracic echocardiography

http://jthc.tums.ac.ir/index.php/jthc/article/view/934/822

Video 2. Enface view of left ventricular diverticulum in 3D transthoracic echocardiography.

References

- Cresti A, Cannarile P, Aldi E, Solari M, Sposato B, Franci L, Limbruno U. Multimodality imaging and clinical significance of congenital ventricular outpouchings: recesses, diverticula, aneurysms, clefts, and crypts. J Cardiovasc Echogr 2018;28:9-17.
- Ohlow MA. Congenital left ventricular aneurysms and diverticula: an entity in search of an identity. J Geriatr Cardiol 2017;14:750-762.