Case Report

Pneumatosis Intestinalis as the Initial Presentation of Systemic Sclerosis: A Case Report and Review of the Literature

Farshid Ejtehadi,¹ Nikolaos A. Chatzizacharias,¹ and Hugh Kennedy²

¹ Department of Surgery, Addenbrooke's University Hospital, Hills Road, Cambridge CB2 0QQ, UK ² Department of Gastrenterology, Norfolk and Norwich University Hospital, Colney Lane, Norfolk Norwich NR4 7UY, UK

Correspondence should be addressed to Farshid Ejtehadi, farshid.e@doctors.org.uk

Received 17 August 2012; Accepted 31 August 2012

Academic Editor: Robert Peter Gale

Copyright © 2012 Farshid Ejtehadi et al. This is an open access article distributed under the Creative Commons Attribution License, which permits unrestricted use, distribution, and reproduction in any medium, provided the original work is properly cited.

Introduction. Pneumatosis intestinalis (PI) is an uncommon pathology characterised by the presence of gas within the intestinal wall. It has been associated with various conditions, including connective tissue diseases. This is the first report of PI being the initial presentation of systemic sclerosis. *Case Presentation.* The patient, a 75-year-old female, presented with an 8-month history of worsening dysphagia and epigastric pain, as well as other nonspecific symptoms. Initial investigations with an oesophagogastroduodenoscopy diagnosed *Candida* oesophagitis and also identified an extrinsic compression of the gastric antrum. Subsequently a CT scan of the abdomen and pelvis showed moderately dilated small bowel loops and PI. Due to the patient's stability, non-critical clinical condition, conservative management was instituted. More detailed investigations confirmed the diagnosis of systemic sclerosis with positive anticentromeric and antinuclear antibodies. The patient improved on methotrexate and was discharged with appropriate outpatient follow-up. *Discussion*. PI is a rare but well-documented pathology associated with connective tissue diseases, such as systemic sclerosis. In most cases, conservative management is preferable to surgical intervention, depending on the patient's clinical presentation and progress. This is the first report of PI being the initial presentation of a patient with systemic sclerosis responsive to conservative management.

1. Introduction

Pneumatosis intestinalis (PI) is an uncommon pathology, first described in 1730 [1], characterised by the presence of gas within the intestinal wall, usually in the mucosa and submucosal layers of the antimesenteric border [2]. Primary PI is a benign idiopathic condition [3], while secondary PI can be associated with various underlying conditions, including necrotising enterocolitis, obstructive lung disease, inflammatory bowel disease, and connective tissue diseases [4–6]. Even though the association between PI and connective tissue diseases is well known [2, 7], antiphospholipid syndrome is the only mixed connective tissue disorder in which, it has been reported as the initial presentation [8]. To our knowledge, this is the first report of PI being the initial presentation of systemic sclerosis.

2. Case Presentation

The patient was a 75-year-old female with an 8-month history of worsening dysphagia, to both solids and liquids and epigastric pain, burning in nature, radiating to the chest, costal margin, and back. Just before presentation, she experienced nausea and frequent (10–30 minutes) episodes of projectile vomiting, not related to oral intake. The patient had suffered from diarrhoea for a week prior to presentation, with no reports of blood or mucous in her stool. Generalised weakness, lethargy, reduced appetite, and a weight loss of 16 Kgs in 6 months were also reported. Past medical history was significant for hypertension and chronic obstructive pulmonary disease (COPD) under medical control.

During the clinical examination, the patient was found to have a distended, but soft abdomen. Generalised tenderness,

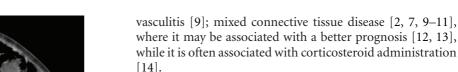

Although the pathophysiology of PI is uncertain, two main theories have been proposed. The mechanical theory advocates that increased luminal pressure caused by intestinal obstruction allows gas to penetrate into the submucosal space through a mucosal breach [15]. The bacterial theory supports that gas-producing bacteria, such as Clostridium difficile or Clostridium perfringens, invade the submucosal layer through mucosal rents and produce gas within the intestinal wall [16]. Finally, it has been suggested that long-term administration of corticosteroids possibly induces atrophy of the intestinal mucosa, sometimes resulting in a mucosal defect and the subsequent translocation of gas into the submucosal layer [17, 18]. This could be the explanation also in our case, where the patient was on long-term use of corticosteroids for her COPD.

The clinical importance of PI is that it may be misdiagnosed or, if identified correctly, its significance may be misinterpreted, leading to unnecessary surgical intervention [19]. Many cases of colonic gas cysts present with symptoms of large bowel dysfunction, (usually diarrhoea, colicky abdominal pain, and excessive flatulence) and, occasionally, rectal bleeding. Resection of the affected segment of the colon usually, but not always, relieves the symptoms, but in many cases spontaneous relief of symptoms can also occur [20, 21]. On the contrary, PI can also be found in cases where the viability of the bowel is threatened [6]. In these cases, it is considered to be a manifestation of a form of intestinal gas gangrene [22], and it usually indicates the need of emergency laparotomy, depending on the patient's clinical signs. In our case, the patient did not exhibit any signs of peritonism or bowel ischaemia and therefore conservative management was preferred.

In conclusion, PI is a rare but well-documented pathology associated with connective tissue diseases, such as systemic sclerosis. In most cases, conservative management is preferable to surgical intervention, however, this decision depends on the patient's clinical presentation and progress. This is the first report of PI being the initial presentation of a patient with systemic sclerosis responsive to conservative management.

References

- [1] L. G. Koss, "Abdominal gas cysts (pneumatosis cystoides intestinorum hominis), an analysis with a report of a case and a critical review of the literature," A.M.A. Archives of Pathology, vol. 53, no. 6, pp. 523-549, 1952.
- [2] C. Braumann, C. Menenakos, and C. A. Jacobi, "Pneumatosis intestinalis-a pitfall for surgeons?" Scandinavian Journal of Surgery, vol. 94, no. 1, pp. 47-50, 2005.
- [3] J. Theisen, P. Juhnke, H. J. Stein, and J. R. Siewert, "Pneumatosis cystoides intestinalis coli," Surgical Endoscopy, vol. 17, no. 1, pp. 157-158, 2003.
- [4] Y. Heng, M. D. Schuffler, R. C. Haggitt, and C. A. Rohrmann, "Pneumatosis intestinalis: a review," American Journal of Gastroenterology, vol. 90, no. 10, pp. 1747-1758, 1995.

FIGURE 1: CT abdomen and pelvis showing moderately dilated small bowel loops and pneumatosis intestinalis.

mainly to the right side and particularly during deep palpation, was noted. No organomegaly or masses were detected. Bowel sounds were present and active. Rectal examination was unremarkable. The rest of the clinical examination only revealed bilateral pitting oedema of the ankles and swollen hands with "sausage-like" digits.

The patient was initially investigated with an oesophagogastroduodenoscopy (OGD), which diagnosed Candida oesophagitis (possibly due to the inhaled steroids for the COPD) and mild chronic non-active inflammation of the gastric mucosa on biopsy. However, it also identified an extrinsic compression of the gastric antrum and therefore a computer tomography (CT) of the abdomen and pelvis was performed. The CT showed moderately dilated small bowel loops with gas within the intestinal wall (Figure 1). Since the patient's clinical condition was stable and did not demonstrate signs of peritonism, a decision for conservative management was made. After excluding life-threatening and acute causes of PI, such as infection or ischemia, further investigations were performed guided towards the more uncommon pathologies. A screen for autoimmune diseases showed positive results for the anticentromeric and antinuclear antibodies and the diagnosis of systemic sclerosis was made. With the diagnosis confirmed, a more detailed medical history was obtained, specifically guided to reveal any symptoms of systemic sclerosis, with no success. Similarly, no signs related to the disease, such as skin thickening, calcinosis, or telangiectasia, were identified. The patient improved on methotrexate and was discharged after a total of 4 weeks hospital stay with appropriate outpatient follow-up.

3. Discussion

Pneumatosis intestinalis (PI) is an uncommon pathology characterised by the presence of gas within the intestinal wall, associated with a variety of clinical disorders [2, 4, 5], including connective tissue diseases [6]. Among the latter, PI has been described in progressive systemic sclerosis, also reported as a late complication and a poor prognostic indicator [8]; systemic lupus erythematosus, where it is suggested to reflect ischemic necrosis of the bowel due to

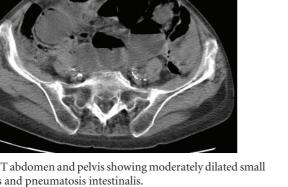

- [5] S. Galandiuk and V. W. Fazio, "Pneumatosis cystoides intestinalis: a review of the literature," *Diseases of the Colon and Rectum*, vol. 29, no. 5, pp. 358–363, 1986.
- [6] W. O. Thomson, G. Gillespie, and L. H. Blumgart, "The clinical significance of pneumatosis cystoides intestinalis: a report of 5 cases," *British Journal of Surgery*, vol. 64, no. 8, pp. 590– 592, 1977.
- [7] R. M. Boerner, D. B. Fried, D. M. Warshauer, and K. Isaacs, "Pneumatosis intestinalis. Two case reports and a retrospective review of the literature from 1985 to 1995," *Digestive Diseases* and Sciences, vol. 41, no. 11, pp. 2272–2285, 1996.
- [8] C. Fernandes, P. Bungay, B. R. O'Driscoll, and A. L. Herrick, "Mixed connective tissue disease presenting with pneumonitis and pneumatosis intestinalis," *Arthritis & Rheumatism*, vol. 43, no. 3, pp. 704–707, 2000.
- [9] Y. L. W. Pun, D. M. Russell, G. J. Taggart, and D. R. E. Barraclough, "Pneumatosis intestinalis and pneumoperitoneum complicating mixed connective tissue disease," *British Journal* of Rheumatology, vol. 30, no. 2, pp. 146–149, 1991.
- [10] J. T. Lynn, G. Gossen, A. Miller, and I. J. Russell, "Pneumatosis intestinalis in mixed connective tissue disease: two case reports and literature review," *Arthritis & Rheumatism*, vol. 27, no. 10, pp. 1186–1189, 1984.
- [11] M. Wakamatsu, K. Inada, and Y. Tsutsumi, "Mixed connective tissue disease complicated by pneumatosis cystoides intestinalis and malabsorption syndrome: case report and literature review," *Pathology International*, vol. 45, no. 11, pp. 875–878, 1995.
- [12] J. C. J. Van Leeuwen and J. C. Nossent, "Pneumatosis intestinalis in mixed connective tissue disease," *Netherlands Journal* of *Medicine*, vol. 40, no. 5-6, pp. 299–304, 1992.
- [13] E. S. Quiroz, M. T. Flannery, E. J. Martinez, and E. A. Warner, "Pneumatosis cystoides intestinalis in progressive systemic sclerosis: a case report and literature review," *American Journal* of the Medical Sciences, vol. 310, no. 6, pp. 252–255, 1995.
- [14] F. Vincent, A. Duboust, and D. Glotz, "Pneumatosis cystoides intestinalis and immunosuppression," *American Journal of Gastroenterology*, vol. 90, no. 3, pp. 522–523, 1995.
- [15] W. S. Keyting, R. R. McCarver, J. L. Kovarik, and A. L. Daywitt, "Pneumatosis intestinalis: a new concept," *Radiology*, vol. 76, pp. 733–741, 1961.
- [16] C. E. Yale, E. Balish, and J. P. Wu, "The bacterial etiology of pneumatosis cystoides intestinalis," *Archives of Surgery*, vol. 109, no. 1, pp. 89–94, 1974.
- [17] B. H. Smith and L. H. Welter, "Pneumatosis intestinalis," *American Journal of Clinical Pathology*, vol. 48, no. 5, pp. 455– 465, 1967.
- [18] R. R. Hall, A. Anagnostou, M. Kanojia, and A. Zander, "Pneumatosis intestinalis associated with graft-versus-host disease of the intestinal tract," *Transplantation Proceedings*, vol. 16, no. 6, pp. 1666–1668, 1984.
- [19] R. Y. Calne, "Gas cysts of the large bowel simulating multiple polyposis," *British Journal of Surgery*, vol. 47, pp. 212–215, 1959.
- [20] J. A. Shallal, J. A. Van Heerden, L. G. Bartholomew, and J. C. Cain, "Pneumatosis cystoides intestinalis," *Mayo Clinic Proceedings*, vol. 49, no. 3, pp. 180–184, 1974.
- [21] C. P. Sames, "Pneumatosis cystoides intestinalis," *Proceedings* of the Royal Society of Medicine, vol. 57, article 400, 1964.
- [22] P. V. Pedersen, F. H. Hansen, and A. B. Halveg, "Necrotising enterocolitis of the newborn: is it gas gangrene of the bowel?" *The Lancet*, vol. 2, no. 7988, pp. 715–716, 1976.