DEBATE



Open Access

Potential involvement of the extracranial venous system in central nervous system disorders and aging

Robert Zivadinov^{1,2*} and Chih-Ping Chung^{3,4}

Abstract

Background: The role of the extracranial venous system in the pathology of central nervous system (CNS) disorders and aging is largely unknown. It is acknowledged that the development of the venous system is subject to many variations and that these variations do not necessarily represent pathological findings. The idea has been changing with regards to the extracranial venous system.

Discussion: A range of extracranial venous abnormalities have recently been reported, which could be classified as structural/morphological, hemodynamic/functional and those determined only by the composite criteria and use of multimodal imaging. The presence of these abnormalities usually disrupts normal blood flow and is associated with the development of prominent collateral circulation. The etiology of these abnormalities may be related to embryologic developmental arrest, aging or other comorbidities. Several CNS disorders have been linked to the presence and severity of jugular venous reflux. Another composite criteria-based vascular condition named chronic cerebrospinal venous insufficiency (CCSVI) was recently introduced. CCSVI is characterized by abnormalities of the main extracranial cerebrospinal venous outflow routes that may interfere with normal venous outflow.

Summary: Additional research is needed to better define the role of the extracranial venous system in relation to CNS disorders and aging. The use of endovascular treatment for the correction of these extracranial venous abnormalities should be discouraged, until potential benefit is demonstrated in properly-designed, blinded, randomized and controlled clinical trials.

Please see related editorial: http://www.biomedcentral.com/1741-7015/11/259.

Keywords: Jugular vein reflux, CCSVI, Anatomy, Etiology, Pathophysiology, Classification, Diagnosis, CNS disorders, Aging, Multiple sclerosis, Compensatory mechanism

Background

Mounting evidence suggests that a number of inflammatory and neurodegenerative central nervous system (CNS) disorders may be related to vascular factors [1]. While the role of arterial supply abnormalities in relation to the pathology of CNS disorders is well-defined, the role of venous drainage impairment, for example, extracranial

Full list of author information is available at the end of the article

venous abnormalities, is largely unknown [2-7]. The complexity, inter-individual variability and frequent asymmetry of the extracranial venous system, compared to the peripheral venous and arterial systems make exploration of the link between intracranial and extracranial pathology extremely difficult [2,8]. Moreover, additional factors, including postural change, cardiac function, respiration, frequent change in lumen diameter, hydration status, hypovolemia and the presence of nearby structures, may influence correct assessments of the veins in regards to the presence of structural or hemodynamic extracranial venous abnormalities [2-7].

Compared with the arterial system, the development of the extracranial venous system is subject to many



© 2013 Zivadinov and Chung; licensee BioMed Central Ltd. This is an open access article distributed under the terms of the Creative Commons Attribution License (http://creativecommons.org/licenses/by/2.0), which permits unrestricted use, distribution, and reproduction in any medium, provided the original work is properly cited.

^{*} Correspondence: rzivadinov@bnac.net

¹Buffalo Neuroimaging Analysis Center, Department of Neurology, School of Medicine and Biomedical Sciences, University at Buffalo, State University of New York, Buffalo, NY, USA

²MR Imaging Clinical Translational Research Center, School of Medicine and Biomedical Sciences, University at Buffalo, State University of New York, 100 High St., Buffalo, NY 14203, USA

variations. Therefore, in the past, these variations were acknowledged as non-pathological findings [9-12]. A variety of congenital extracranial venous abnormalities/ developmental variants has been described [10,11]. How-ever, investigations aimed to define the nature of these venous abnormalities/developmental variants and their clinical significances are lacking [13,14].

Several CNS disorders, such as transient global amnesia, transient monocular blindness, cough headache and primary exertional headache, have been linked to the presence and severity of uni- or bi-lateral jugular venous reflux (JVR) in the last two decades [15-20]. More recently, an intense interest in better understanding the role of the extracranial venous system in the pathophysiology of CNS disorders has been generated by the introduction of a composite criteria-based vascular condition named chronic cerebrospinal venous insufficiency (CCSVI). CCSVI is characterized by abnormalities of the main extracranial cerebrospinal venous outflow routes that interfere with normal venous drainage, as evidenced by Doppler sonography (DS) [21-23]. It was originally hypothesized that CCSVI implies a pathological condition that leads to abnormal venous drainage of the brain parenchyma and increased susceptibility to multiple sclerosis (MS) [22]. While, the condition was originally described in MS patients, it became immediately clear from the independent results of the first controlled studies that patients with other CNS disorders and healthy individuals may also show a high prevalence of this condition [2,24-27]. However, because healthy individuals do not suffer from CNS disorders, its clinical relevance as a nosological entity was immediately questioned [26,28]. Indeed, as more research studies have become available, the very concept of CCSVI, its diagnostic utility and clinical impact for MS have all been questioned, as no causal relationship between CCSVI and MS has been confirmed [24-27,29-49]. In addition, the controversy and debate around CCSVI has been fueled by the postulated therapeutic effect of venous insufficiency correction using endovascular procedures [21], without first determining a real need for the procedure itself and testing its safety and efficacy in properly designed randomized, controlled and blinded trials [28,50,51].

Given that substantial resources by various governments and funding agencies have been devoted to studying the concept of CCSVI, it was recently proposed that funding of CCSVI research should be immediately abandoned because it is a waste of valuable time, money and intellectual energy [52-56]. Nevertheless, the concept of CCSVI has triggered an intense and rapid accumulation of knowledge over the past four years and has stimulated the need for further research to better understand the function and potential role of the extracranial venous system in CNS disorders and aging [57]. This review article highlights the need for better classification of extracranial venous abnormalities/developmental variants that is independent of any single diagnostic imaging modality. It also examines the anatomy, etiology and pathophysiology associated with venous abnormalities, as well as the clinical correlates in relation to various CNS disorders and aging.

Anatomy of the extracranial venous system

In order to understand the potential role of the extracranial venous system in diseases of the CNS and aging, it is important to first appreciate the structure and function of the cerebral venous drainage system. Because this system is complex and poorly understood, in this section, a brief overview of the relevant anatomy is presented to assist the reader.

Cerebral circulation encompasses both the arterial and venous systems. The venous system contains approximately 70% of the blood volume, with approximately three-quarters of it within small veins and venules [58-64]. It is a system that is often asymmetric and conside-rably represents a more variable pattern than the arterial system [5].

Cerebral venous system; superficial and deep veins

The venous drainage from cerebral hemispheres consists of two systems; the superficial and the deep venous system (Figure 1) [60-64]. The superficial system drains blood from the cortex and superficial white matter (WM) by cortical veins, collected by dural sinuses. There are two important dural sinuses: the superior sagittal sinus (SSS) draining dorso-laterally and the cavernous sinus draining anteroventrally. The transverse sinus then drains the SSS equally on both sides in only 20% of cases and asymmetrically in more than 50% of cases, depending on the configuration of torcular Herophili [60,63]. In 20% of cases, one transverse sinus drains the SSS in total (most often on the right side) and the other one drains the straight sinus, which collects blood from the deep venous system [63]. The cavernous sinus extends from the superior orbital fissure to the petrous apex, which receives orbital venous and middle cranial fossa drainage. From the cavernous sinus, blood drains posterolaterally along the superior petrosal sinus into the transverse sinus and inferior-laterally along the inferior petrosal sinus into the sigmoid sinus.

The deep cerebral venous system drains the deep WM and the regions surrounding the lateral and third ventricles or the basal cistern [60-62,65]. Three veins unite just behind the interventricular foramen of the Monro to form the internal cerebral vein(s). These include the choroid vein, septal vein and thalamostriate vein. The vein of Galen is a short (1 to 2 cm long), thick vein that passes posterosuperiorly behind the splenium of corpus callosum in the quadrigeminal cistern. The vein of Galen

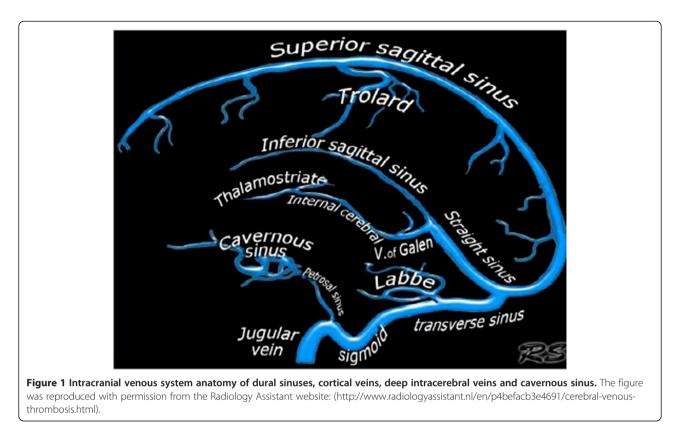

receives the internal cerebral vein, the basal veins of Rosenthal and the posterior fossa veins and then drains to the anterior end of the straight sinus where this unites with the inferior sagittal sinus. The main collecting vein for the deep venous system is the straight sinus, which receives the venous blood from the vein of Galen and flows into the transverse sinus (most often into the left side). The basal vein of Rosenthal is an important collateral pathway for the internal cerebral veins and the vein of Galen. By connecting with the superficial Sylvian vein via the deep Sylvian vein, venous blood flow can bypass the straight sinus.

Venous drainage of the posterior fossa mainly depends on the galenic system and the petrosal system and to a lesser extent, the tentorial veins and the transverse sinuses [60-63]. Therefore, factors influencing galenic system drainage would lead to venous congestion in both posterior fossa and brain regions drained by the deep venous system.

Extracranial cerebral venous drainage pathway - neck veins

Most of the cerebral venous drainage is via neck veins; mainly the internal jugular vein (IJV), vertebral venous system and deep cervical veins (veins in cervical soft tissue) (Figure 2) [66-70]. Consequently, there is a good reason to believe that impaired extracranial venous drainage functions or structures might cause cerebral venous drainage insufficiency and consequent neurological deficits.

The IJVs are the largest veins in the neck and are generally considered to be the most important cerebral venous outflow pathways. Venous drainage of the superficial and deep cerebral venous system is via the transverse sinuses to the sigmoid sinuses, which then drain into the IJV. The inferior petrosal sinus, a major drainage route collecting blood from the cavernous sinus, communicates with the basilar plexus, anterior and lateral condylar veins, anterior condylar confluence and vertebral venous plexus before draining into the IJVs [68,71,72]. The IJVs then join with the subclavian veins to form the brachiocephalic vein (BV). The confluence of the bilateral BV is the superior vena cava, which ultimately drains venous blood into the heart. Several tributaries in the neck also drain into the IJVs [73-75]. These bilateral IJV branches will interconnect with each other at the midline to form anastomosing plexi that can serve as collateral channels to maintain adequate venous drainage when the principal pathways are obstructed [73,74].

The vertebral venous system consists of two components; one is the vertebral venous plexus and the other is the vertebral vein (VV) [8,68,76,77]. The vertebral venous plexus can be subdivided as internal (posterior and anterior internal vertebral plexus) and external (posterior and anterior external vertebral plexus) [8,68,76,77].

Complex connections of cerebral venous outflow with the vertebral venous system over the craniocervical junction have been displayed by several human cadavers and

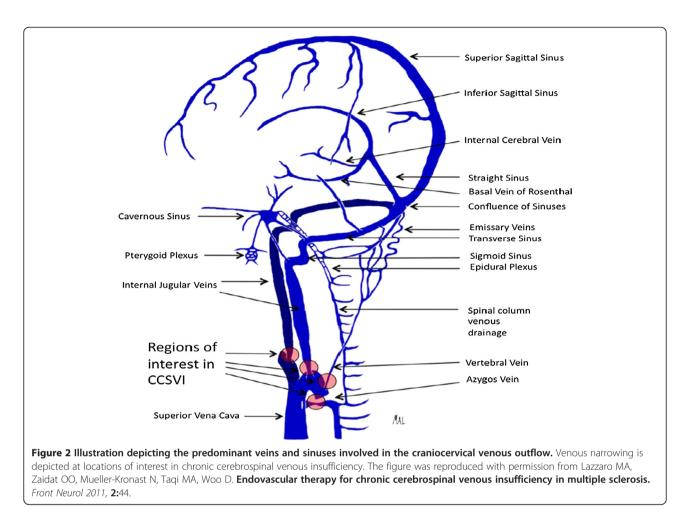

angiographic studies [66,68,71,78-80]. The IJVs can also exhibit anastomosis with the other extracranial venous drainage system within the craniocervical junction region, which includes the anterior condylar confluent (ACC) and its tributes. Numerous anastomoses of the ACC make it a crossroad between the cavernous sinus, dural sinuses of the posterior fossa, IJVs and posterior cervical outflow tract (vertebral venous system and deep cervical veins).

IJV valves

The IJV valves make IJV a buffer zone between large central veins and the cerebral venous system. Although there are anatomical variations, the valves are generally located about 0.5 cm above the union of the subclavian vein and IJVs at the lower limit of the jugular bulb [81-85], which are shown in 96.8% of the general population [82,84]. The IJV valves are generally thought to prevent the backflow of venous blood and backward venous pressure into the cerebral venous system during conditions where the central venous pressure or intra-thoracic pressure is increased, such as chest compression during external cardiopulmonary resuscitation, severe or

repetitive cough and straining [81,83-86]. The pressure gradient across competent IJV valves can be as high as 100 mmHg [86]. Without competent IJV valves, a sustained or prolonged retrograde-transmitted venous pressure via IJVs might impair cerebral venous drainage and lead to neurological deficits. For example, IJV valve incompetence has been associated with encephalopathy after cardiopulmonary resuscitation [81,83-85].

Other neck veins serving as collaterals for cerebral venous drainage

Collateral veins probably represent physiological variations of the venous system that may play a compensatory role when there is narrowing of the principal pathways of the extracranial venous system [2,5]. The extra-jugular cerebral venous drainage system for cerebral venous drainage mainly consists of the vertebral venous system and deep cervical veins [22,36,66-70,87-91]. The external jugular vein (EJV) and anterior jugular vein (AJV), compared with the IJV, are located superficially in the neck. They serve as collaterals and become prominent (enlarged lumen) when the main cerebral venous drainage pathways (IJV and VV) are compromised [92,93]. EJV is formed by the confluence of the posterior branch of the posterior facial vein and the posterior auricular vein. It usually terminates into the confluence of the subclavian and IJV [94]. The AJV receives blood from superficial veins, such as EJVs, facial veins or IJVs. They usually end in the subclavian vein or EJV [94]. Bilateral AJVs may communicate via the jugular venous arch (JVA), which is located just above the sternum. The JVA receives tributaries from the thyroid gland via inferior thyroid veins [95,96]. In summary, venous collaterals in the neck include the anterior (jugular venous system) and the posterior (vertebral and other deep neck venous system) and different patterns of collateral establishment may reflect the location and severity of venous outflow obstruction.

Extracranial cerebral venous drainage pathway - abdominal and thoracic veins

The vertebral venous system, which is a rich plexus, communicates with the deep thoracic and lumbar veins, intercostal veins as well as the hemiazygos and azygos veins [10]. Abnormalities in these abdominal and thoracic veins may impair venous drainage from the vertebral venous system, which serves as an important collateral for cerebral venous drainage. The hemiazygos arch is connected with the left renal vein that represents a major outflow route for shunting blood into the inferior vena cava [10]. Ultimately, the azygos vein serves as the final venous blood collector and drains into the superior vena cava. The anatomy and developmental stages of the abdominal/thoracic blood vessels can be quite variable (Figure 3). For example, in some rare variations, the azygos vein also drains thoracic veins, bronchial veins and even gonadal veins. The vein is so named because it has no symmetrically equivalent vein on the left side of the body.

Extracranial venous abnormalities and their etiology

A range of abnormalities have been reported in the extracranial veins that drain cerebral venous blood flow. These can be classified as structural/morphological, hemodynamic/functional and those determined only by the composite criteria and use of multimodal imaging. For example, structural/morphological venous abnormalities can be divided into those creating narrowing or occlusion and those causing abnormal distensibility. On the other hand, hemodynamic functional venous abnormalities represent an abnormal cerebral venous outflow in the presence or absence of a structural venous anomaly in the extracranial veins. Finally, because it is almost impossible to determine the relevance of a single structural/morphologic or hemodynamic/functional venous abnormality, regardless of the imaging modality or methodology utilized, the need for use of composite criteria by uni- or multi-modal imaging modalities of the extracranial venous system is emerging [2].

The etiology of these extracranial venous abnormalities is not well-defined. However, it has been hypothesized that these abnormalities may be related to embryologic developmental arrest, aging or other comorbidities [4].

Structural/morphological venous abnormalities

The reason for the narrowing of extracranial veins can be intra-luminal or extra-luminal [10,11,37].

The venous system develops through stages that may be associated with a number of developmental variants that do not necessarily represent pathological findings [9-12]. Lee et al. [11] recently published a consensus document in which they proposed that most of the extracranial venous abnormalities are a result of congenital truncular venous malformations, which represent an embryologically defective vein where developmental arrest has occurred during the vascular trunk formation period in the 'later stage' of embryonic development [10]. For example, a truncular venous malformation lesion, such as a venous web at the hepatic venous outlet, causes portal hypertension, giving a profound damage/ impact to the liver [10]. Similar truncular venous malformations involving the abdominal, thoracic and neck venous system may cause venous drainage impairment of the CNS. These truncular malformations are mostly represented by intra-luminal abnormalities.

Different extra-luminal etiologies lead to IJV narrowing/ occlusion at different levels [2-4,22,26,37,48,90,91,97-102]. The sigmoid sinus exits the skull and becomes the upper jugular bulb, where it is directed anteriorly to sweep over the lateral arch of the first cervical vertebra. IJV narrowing at this level is commonly associated with displacement and compression of the vein as it courses over the anterior aspect of the lateral mass of the C1 vertebral body. At the mid-cervical level, IJV has been observed to be compressed by adjacent tissues, including carotid arteries and the sternocleidomastoid muscle group. The severity of these compressions could be dynamic, depending on the individual's posture, neck flexion or extension and ipsilateral or contralateral rotation of the head position [3,103-105]. Most recently, the omohyoid muscle anatomic variants were reported as a possible reversible cause of IJV extrinsic compression [106].

It has also been proposed that the origin of these extracranial intra- and extra-luminal venous structural abnormalities could be acquired, due to inflammatory, viral, bacterial, cardiovascular, degenerative and aging processes [4,107-109]. In particular, it can be hypothesized that a lack of exercise, which is associated with higher disability present in numerous CNS diseases as well as in aging, may further contribute to the impairment

Pathological studies aimed to define the nature of these venous abnormalities or developmental variants are lacking [13,14]. Most recently, Diaconu *et al.* examined the IJVs, the BV and the azygos vein from 20 cadavers (10 controls and 10 MS patients) and concluded that the anatomy of the extracranial venous system has significant variability, including a differing number of valves in different regions and variable characteristics of the valves [14].

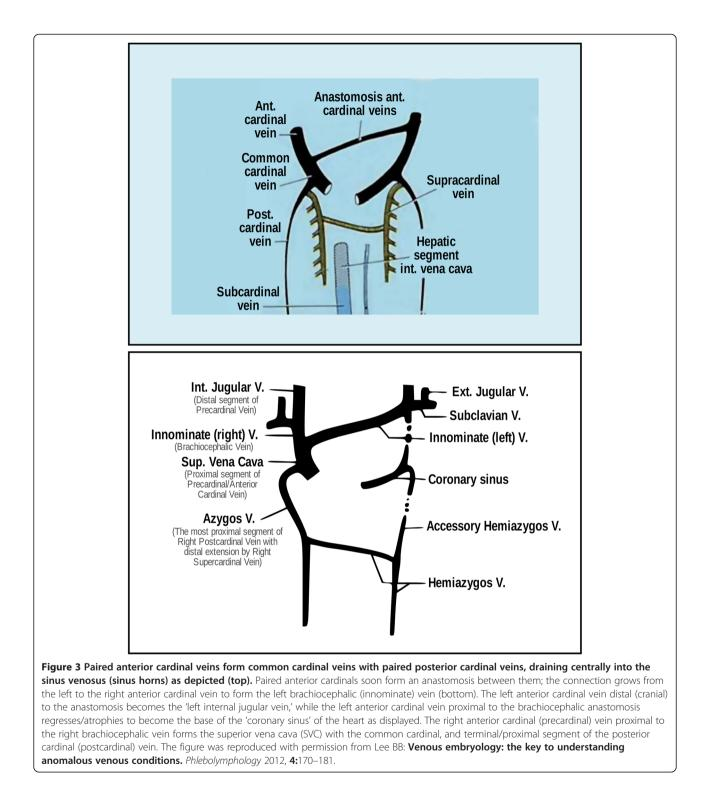

Coen *et al.* examined specimens from the IJVs of MS patients who underwent surgical reconstruction of the IJV, specimens of the great saphenous vein used for surgical reconstruction and specimens from patients without MS [13]. Focal thickenings of the wall associated with a higher expression of type III collagen in the adventitia was detected in specimens of MS patients. It could be hypothesized that this focal thickening of the venous wall is associated with the vein wall not reacting to a given change in transmural pressure. This phenomenon can be detected with various imaging modalities, as reduced distensibility/pulsatility/paradox.

Narrowing or occlusion of the venous drainage pathways

Restriction of the extracranial venous lumen may lead to abnormal narrowing, which represents a stenosis or even complete occlusion. The definition of "significant narrowing leading to stenosis of the major extracranial veins" is still arbitrary as no consensus guidelines are available at this time [2]. The lumen of the extracranial veins is not constant and may exhibit considerable variability, depending on anatomical location. Usually, the presence of significant narrowing or stenosis is defined as venous lumen reduction \geq 50% respect to the proximal adjacent vein segment, on magnetic resonance venography (MRV), catheter venography (CV) and intravascular ultrasound (IVUS) [2,4,22,27,37,90,101,110-113]. However, the concept of a significant obstruction being when the vessel has been reduced to 50% of its diameter (which corresponds to a 75% reduction in cross-sectional area (CSA)) is derived mainly from observations in the arterial system [2]. Therefore, these criteria may not be applicable to the venous system as there are some fundamental differences between the two. In addition, the diameter of the veins varies with the anatomical level of the vein, particularly in the IJVs. Therefore, more sophisticated qualitative and quantitative criteria are needed to adequately assess the significant narrowing of the extracranial veins. Finally, further research is needed to determine whether the concept of significant narrowing corresponds to the hemodynamic consequences for the intra-cranial venous drainage, as recently reported [27,98,114]. For example, Traboloulsee et al. [27] recently proposed that a hemodynamically significant narrowing of the extracranial vein on CV is present, if at least one of the following criteria is recorded: 1) reflux (persistent retrograde flow of most of the contrast bolus after injection is completed); 2) stasis (contrast present 4 s after the injection); or 3) abnormal collaterals (one or more vessels >50% the size of the adjacent primary vessel or two or more collateral vessels present at <50% the size of the adjacent primary vessel).

Narrowing or occlusion of the extracranial veins can be observed at any level and the presence of multiple stenotic lesions is frequently observed [22,26,37,48,90,91,97-102]. By far, the most frequently identified site of IJV venous structural/morphological abnormalities is at the region of the jugular valve just cephalad to the internal jugular confluence with the BV [3,22,26,37,48,90,91,97-102]. In the azygos vein, the most common location of narrowing is at the level of the azygos arch [22,110].

Extracranial cerebral venous drainage pathway narrowing or occlusion is most frequently detected by single imaging modalities, including DS, MRV, CV or IVUS [2,4,97,113,115,116], although other non-invasive diagnostic techniques such as computed tomography venography and plethysmoghy are emerging as useful tools to study these abnormalities in a research setting [2,117-119].

Intra-luminal abnormalities A intra-luminal structural/morphological abnormality is defined on DS as an echogenic structure extending from the endothelial lining of the vein wall with or without associated hemodynamic changes (reflux, decreased/no flow and so on) (Table 1) [5,22,37]. These include abnormal valves, web, multiple septa and/or flaps located in a cluster. Flaps can be defined as thin linear echogenic structures extending from the endothelial lining of a vein wall, while septum is a thin linear echogenic structure extending from the endothelial lining of a vein wall and attached to it at both ends. The septum may extend across a vein to attach on opposing sides or attach on the same side and the membrane shows as membranous structure almost occluding the entire diameter of the vein [37]. Webs represent multiple septae and/or flaps located in a cluster. In addition, Karmon et al. [110] described these on IVUS as intra-luminal hyperechoic filling defects and double parallel lumen of the veins. Various subtypes of malformed IJV valves have been reported, including fused leaflets, transverse leaflets, long leaflet, ectopic leaflet, accessory leaflet, inverted valves, sigmoid valves and double valves [14,27,37,102].

Intra-luminal venous abnormalities are found at proximal IJV just cephalad to the junction with BV by B mode of DS and IVUS [3,22,26,37,48,90,91,97,99-102], while IVUS emerges as the most useful technique to detect intra-luminal abnormalities in the azygos vein [110-112,121]. There are no consensus guidelines with respect to the usefulness of CV for the detection of intra-luminal abnormalities. The recent position statement of The International Society for Neurovascular Disease (ISNVD) on the use of CV did not provide clear guidelines on this issue [115]. However, it has been reported that the use of diluted angiographic contrast may allow a better visualization of these intra-luminal structures (valve leaflets, webs and so on), while the nondiluted contrast allows a better opacification of epidural

Types [10,11,22,27,37,110,111,115,120]	Definition	
Intra-luminal:	Web: multiple septae and/or flaps located in a cluster.	
This is an echogenic structure detected by DS or by IVUS extending from the endothelial lining of the vein wall with/without the presence of functional abnormality. Use of a diluted angiographic contrast may help identification of these abnormalities on CV. These abnormalities include web, flap, septum, membrane, hyperechoic filling defect, double parallel lumen and malformed valve.	 Flap: thin linear echogenic structure extending from the endothelial lining of a vein wall. 	
	• Septum: thin linear echogenic structure extending from the endothelial lining of a vein wall and attached to it at both ends. The septum may extend across a vein to attach on opposing sides or attach on the same side.	
	• <i>Membrane</i> : membranous structure almost occluding the entire diameter of the vein.	
	Hyperechoic filling defect: an eccentric hyperechoic crescent with a distinct sonographic signal, reminiscent of chronic organized thrombus.	
	• Double parallel lumen: multiple small channels in the venous wall.	
	Malformed valve: dysdynamic or fibrous valve.	
Extra-luminal:	 Narrowing: presence of significant narrowing (defined as venous lumen reduction ≥50% respect to the proximal adjacent vein segment on CV or CSA measurement of proximal IJV ≤0.3 cm² on DS. 	
This is a restriction of the venous wall or narrowing detected on DS, CV, IVUS or MRV. These abnormalities include narrowing and annulus.	 Annulus: circumferential thickened vein wall that is restricting the vein from fully expanding with respiratory or positional changes. 	
	• Vein wall not reacting to a given change in transmural pressure on CV,	

Table 1 Classification of the venous drainage pathways due to the extracranial structural/morphological, venous abnormalities

Abnormal IJV distensibility/pulsatility/paradox:

Legend: CSA, cross sectional area; CV, catheter venography; DS, Doppler sonography; IJV, internal jugular vein; IVUS, intravascular ultrasound; MRV, magnetic resonance venography.

IVUS or DS: non-compliant.

and other collaterals, as well as a better estimation of overall features of the veins.

In addition, it is very difficult to estimate the real contribution of intra-luminal abnormalities to significant narrowing, as they can be easily displaced by the catheter or by an inflated balloon and upon deflation, fall right back in to their original position and continue to obstruct flow. It is also unknown at this time what the variations of these abnormalities are with respiratory, positional and activity changes.

The role of intra-luminal abnormalities in venous drainage impairment has to be defined according to the temporal evidence of altered brain drainage due to these abnormalities. For example, Dolic *et al.* reported that the presence and number of intra-luminal IJV malformations were related to a higher number of collateral veins and functional abnormalities [37]. Of all intra-luminal abnormalities examined, the malformed valve (impaired mobility or thickened fibrotic valve), the septum and flap occurred most frequently in MS patients, as well as in healthy subjects [37].

The prevalence of intra-luminal abnormalities is not firmly established in the general population. Dolic *et al.* reported that a substantial number of MS patients (68%) and healthy subjects (49.2%) presented with at least one intra-luminal venous abnormality in their IJVs, as evidenced by DS [37]. In the Prospective Randomized Endovascular therapy in Multiple Sclerosis (PREMiSe) study, Karmon *et al.* found that intra-luminal abnormalities can be even more frequent in the azygos vein of MS patients (85%), as evidenced by IVUS. Further invasive studies are, therefore, required to investigate the prevalence of intra-luminal abnormalities in a variety of CNS diseases and the general population as well as their impact on the hemodynamic consequences of intra-cranial venous drainage.

Extra-luminal abnormalities The extra-luminal structural/morphological abnormalities include narrowing and annulus (Table 1) [5,22,37]. As previously stated, the significant extra-luminal narrowing is considered a vessel that has been reduced to 50% of its diameter and that corresponds to a <0.3 cm² of CSA proximal IJV measurement on DS in the supine position [22,37]. Annulus, a circumferential thickened vein wall that is restricting the vein from fully expanding with respiratory or positional changes, is another extra-luminal type of narrowing [22,37,102].

The prevalence of extra-luminal abnormalities has only been anecdotally investigated. Dolic *et al.* reported that 22% of MS patients and 11.1% of healthy subjects presented with narrowing $\leq 0.3 \text{ cm}^2$ of CSA proximal IJV on DS in the supine position [37]. In another recent invasive study, Traboulsee *et al.* performed a CV in 79 MS patients and 98 healthy controls in which they investigated >50% narrowing of the IJVs (valvular or non-valvular vein segment) in comparison with a normal reference segment (widest vein segment below the mandible) in the supine position, and >50% narrowing of the azygos vein relative to the largest normal segment in the supine position [27]. Therefore, the >50% narrowing on the CV was not assessed respect to the proximal adjacent vein segment measurement. Using these criteria, they found that 74% of MS patients, 70% of healthy controls and 66% of unaffected siblings of MS patients had >50% narrowing on the CV in at least one of these three extracranial veins. In addition, they reported that 51%, 54% and 45% of these narrowing, respectively, created hemodynamically abnormal flow, as defined by the CV criteria [27]. Although this high rate of narrowing was described for the first time in healthy controls and while the authors concluded that venous narrowing is a common anatomical variant in healthy subjects, these data have to be interpreted with caution because of the narrowing criteria definition applied. Only longitudinal studies will be able to discern the real prevalence of extra-luminal abnormalities based on the demographic characteristics in different populations.

Abnormal IJV distensibility/pulsatility/paradox

Vessel compliance describes the extent to which volume changes in response to a given change in transmural pressure [122,123]. A venous wall not reacting to a given change in transmural pressure on CV, IVUS or DS is considered to be non-compliant (Table 1). Venous compliance was studied *in vitro* and *in vivo* by plethysmography [124], DS [26,37,125-130] and IVUS [110-112,116]. Those studies showed that large veins, compared with arteries, have a greater volume increment in response to increased transmural pressure, for example, a greater distensibility, within a wide-range of physiologic pressures.

Chung [120] used DS to measure the change in the vessel-lumen area of IJV during different grades of Valsalva maneuver (VM), which increases transmural pressure in IJV [131] in patients with migraine and in healthy individuals. The venodilatation of IJV in response to each level of VM pressure in patients with migraine was significantly less than that in healthy individuals. The reproducibility of this method appears acceptable [120]. Dolic *et al.* measured frequency and the number of paradox (vein wall not reacting to respiratory phase, non-compliant) using DS between healthy individuals and MS patients and found a relatively low prevalence (<1%) of these venous abnormalities in both groups [37].

Karmon *et al.* [110] used IVUS to examine reduced respiratory pulsatility or normal pulsatility (presence or absence of expansion movements of the vein wall according to respiratory frequency (10 to 20/minute during deep inspiration and during VM)) to confirm the pathologic versus the physiologic nature of the vein narrowing. They found reduced pulsatility in 35% of right IJVs, 55% of left IJVs and 35% of the azygos vein in MS patients.

Hemodynamic/functional venous abnormalities

The hemodynamic/functional abnormalities include venous reflux/bidirectional flow, abnormal flow, no flow and abnormal posture control of IJV flow (Table 2).

The etiologies of continuous JVR include central venous obstruction, such as mediastinal goiter, mediastinal masses, aortic aneurysm or venous thrombosis (SVC syndrome) [133-136] and one special anatomic factor occurring on the left side. Left BV has a more obtuse angle and a longer length before joining the superior vena cava than the right BV. Additionally, the left BV goes through the narrow space between the sternum and the thoracic outlet arteries before entering the superior vena cava. It may be that this narrow space can compress the left BV, causing narrowing of the lumen or even occlusion, resulting in left spontaneous JVR [137-139]. A higher frequency of JVR in the elderly may be due to the more-frequent engorged thoracic outlet arteries in this population [138].

VM-induced JVR, for example, IJV valve incompetence, is frequently seen in situations which have an elevated central venous pressure, such as congestive heart disease, tricuspid valve regurgitation, primary pulmonary hypertension and chronic obstructive pulmonary disease [86,140,141]. These conditions with chronic elevated venous pressure may damage the IJV valve gradually and make them incompetent. As with spontaneous JVR, VM-induced JVR is found more frequently at an older age [85,142].

Venous reflux/bidirectional flow

Venous reflux has been observed in the IJV, JV branches, VV, the azygos vein and in the intracerebral veins (basal veins of Rosenthal, superior and inferior petrosal sinus, and cavernous sinus, superior ophthalmic vein) by use of DS [19,20,24,26,33,40,64,97,143,144].

Valsalva maneuver induced jugular venous reflux Venous reflux in IJV (JVR) is the most commonly found venous hemodynamic abnormality which has been associated with certain CNS disorders. The pressure gradient determines the direction of flow in the veins [60]; therefore, JVR indicates an abnormal (reversed) pressure gradient resulting from increased venous pressure proximally [64]. When JVR results from elevated venous pressure proximal to the IJV valve, it is also known as IJV valve incompetence [86]. In physiological situations, the most frequently encountered reversed pressure gradient is due to VM-like activities which increase intrathoracic pressure. These activities include coughing, defecating, sexual intercourse and heavy lifting, and so

Types [22,24,25,27,29,40,47,48,64,90,91,98,101,110-112,114,116,118,119]	Definition
Venous reflux/bidirectional flow:	
Valsalva maneuver induced jugular venous reflux:	 Valsalva maneuver-like activities which increase intrathoracic pressure may lead to JJV incompetence, known as jugular vein reflux and measured on DS or IVUS.
*Spontaneous venous reflux:	 Present on DS examination in the IJV and vertebral veins and for more than 0.88 seconds with the head at 90° and 0°; delayed emptying time on CV.
*Venous reflux in the intracerebral veins:	 Reflux/bidirectional flow on DS in the deep cerebral veins is defined as reverse flow for a duration of 0.5 s in one of the intra-cranial veins.
Abnormal venous flow distribution in extracranial veins:	 Measurement of blood flow, blood volume and blood velocity by using DS, MR phase contrast imaging, CV or IVUS.
No flow in extracranial veins:	 No flow on DS or IVUS or contrast noted in the vein on CV and MRV, despite deep breaths.
Abnormal posture control of IJV flow:	 A negative ΔCSA on DS represents the loss of the normal postura control; altered estimation of changes in venous capacitance and venous resistance by posture change on plethysmography.

Legend: CSA. cross sectional area; CV, catheter venography; DS, Doppler sonography; IJV, internal jugular vein; IVUS, intravascular ultrasound; MRV, magnetic resonance venography.

*The controversy regarding the methodological validity of these quantitative definitions for spontaneous and intracerebral venous reflux included recent position statements from the ISNVD [97], the European Society of Neurosonology and Cerebral Hemodynamics (ESNCH) [132] and review studies [7] that expressed considerable concerns regarding the accuracy of the proposed criterion.

on. During these activities, JVR will happen if the IJV valve is incompetent. This kind of JVR could be detected by DS and IVUS during VM [64,110]. Generally, VMinduced JVR is found more in the right IJV than in the left one [85,120]. In a large IJV hemodynamic registry with a wide age range from a healthy population, the mean prevalence of VM-induced JVR is 26% and 12% in the right and left IJV, respectively [120]. There is a higher frequency of VM-induced JVR in the elderly [85,142]. In people younger than 40 and older than 70 years old, the prevalence of VM-induced JVR is 18% and 30%, respectively, in the right IJV, and 6% and 26%, respectively, in the left IJV [120]. Patients with a chronic elevated central venous pressure, such as congestive heart disease [86,140], tricuspid valve regurgitation [86,139], primary pulmonary hypertension [140] and chronic obstructive pulmonary disease [141], also have higher frequency of VM-induced JVR.

Spontaneous venous reflux Besides VM-induced JVR, there is another kind of JVR, spontaneous JVR, which is detected spontaneously at rest. Central venous obstruction and dural arterio-venous fistula (AVF) should be considered in individuals with a continuous JVR. The causes of central venous obstruction producing continuous JVR include goiter, mediastinal masses, aortic aneurysm and venous thrombosis (superior vena cava syndrome) [133-136]. Furthermore, continuous JVR is mostly reported on the left side because of the anatomic characteristics of the left BV that drains the left IJV [137,138,143]. This phenomenon is reported in normal

individuals with a frequency of 0.2 to 0.4% [137,139]. Left JVR caused by this anatomic factor could reflux into the cerebral venous system as high as the level of basilar plexus via sigmoid sinus, transverse sinus and inferior petrosal sinus [143]. If there is another etiology for spontaneous, continuous JVR and for spontaneous intermittent JVR, it would need further evaluation.

Recently, Zamboni et al. introduced a quantitative definition of spontaneous venous reflux/bidirectional flow in the IJVs and/or in the VVs in sitting and in supine positions, as flow directed towards the brain for a duration of >0.88 s and incorporated it as one of the five venous hemodynamic (VH) criteria for the diagnosis of CCSVI. Using these criteria, Zamboni et al. investigated 65 MS patients and 235 controls composed, respectively, of healthy subjects, healthy subjects older than MS patients, patients affected by other neurological diseases and older controls not affected by neurological diseases but scheduled for CV by means of DS. They reported that 77% of MS patients and 0% of healthy controls (odds ratio 1,123) presented with spontaneous venous reflux/bidirectional flow in the IJVs [22]. Using the same DS criteria, Zivadinov et al. reported that out of 289 MS patients and 163 healthy controls, 45% of MS patients and 20.2% of healthy controls presented with spontaneous venous reflux/bidirectional flow in the IJVs [26]. However, Doeep et al., using the same DS criteria in a study involving 56 MS patients and 20 healthy controls, found that nobody presented with spontaneous venous reflux/bidirectional flow in the IJVs. The controversy regarding the methodological validity of the quantitative definition of

spontaneous venous reflux has resulted in position statements from the ISNVD [97], the European Society of Neurosonology and Cerebral Hemodynamics (ESNCH) [132] and review studies [7]; all of which expressed considerable concerns regarding the accuracy of the proposed criterion. Zamboni et al. argued that the value of >0.88 s allows operators to differentiate between a physiologic and pathologic reflux, adopting this threshold value from a study that examined IJV valve insufficiency during a VM [145]. Valdueza et al. [7] questioned the validity of this approach because the reference values gained during a VM do likely not apply to situations where the flow measurements take place in resting conditions. Nevertheless, this criterion has been widely-applied in recent studies aimed at determining the prevalence of CCSVI in patients with MS (Table 2) [24-27,30-36,40-45,100,146].

One of the important limits of DS for the detection of venous hemodynamic functional abnormalities is that the azygos vein cannot be directly imaged. While the specificity for detecting VV reflux on DS is high, the sensitivity is relatively low [36]. In our opinion, there are currently no available noninvasive imaging methods that can depict venous reflux in the azygos vein. Therefore, further development of imaging techniques is needed in relation to the accurate detection of venous reflux in the azygos vein [2].

In addition, using CV, Trabolusee *et al.* showed that >50% of MS patients and healthy controls showed hemodynamically abnormal flow in their IJVs and azygos vein, although they did not specify what was the exact prevalence of spontaneous reflux [27]. Based on this conflicting information from invasive and non-invasive studies, there is a need to further investigate the real prevalence of spontaneous reflux according to the demographic characteristics in different populations, using both invasive and non-invasive imaging methods.

Venous reflux in the intracerebral veins Zamboni *et al.* defined reflux/bidirectional flow in the deep intracerebral veins as reverse flow for a duration of 0.5 s in one of the veins and reported a prevalence of 54% in MS patients and 0% in healthy controls (Table 2) [22]. Zivadinov *et al.* reported a prevalence of 46.8% in MS patients and 12.7% in healthy controls [26], while Doepp *et al.* showed that no healthy controls and only one of 56 MS patients presented with this DS criterion.

The assessment of this criterion is particularly controversial because the quantification and direction of the blood flow in veins connecting the cortical veins with deep veins may vary considerably as a consequence of the physiologic inter-individual variation of the cerebral venous anatomy and methodological issues related to the use of DS [7,25,36,97,132]. To avoid this issue, more sophisticated imaging techniques like fusion imaging technology [147] and quality Doppler profiles (QDP) were recently proposed; however, validation and applicability of those approaches remain unclear at this time.

Abnormal venous flow distribution in the extracranial veins

The measurement of blood flow, as well as velocity and blood volume, could be potentially more reliable in assessing the degree of venous outflow obstruction in the extracranial venous system.

IJV drains most of the cerebral venous blood flow during supine position [8,60,67,69]. A DS study showed that a total jugular flow volume of more than two-thirds of the global cerebral arterial inflow volume is present in 72% of healthy individuals and that less than one-third of the global cerebral arterial inflow volume is found in only 6% of healthy individuals [70]. Mancini et al. used contrast-enhanced DS to assess cerebral circulation times (CCT) in MS patients and healthy subjects which showed that MS patients had a significantly prolonged CCT and more frequent retrograde flow in IJVs [40]. Doepp et al. [25] reported that the decrease of total jugular blood volume flow on switching to the upright position was significantly less pronounced in MS patients, leading to significantly higher blood volume flow in the latter position. The meaning of these findings needs to be further explored but they were interpreted as an important sign of cerebral venous abnormality [148].

Another way to determine abnormal flow in the extracranial veins is to use phase-contrast MR angiography (PC-MRI) in order to measure blood flow and velocity [98,114,149]. Haacke *et al.* reported an abnormal flow distribution of IJV in patients with MS [98]. A total jugular flow volume of less than two-thirds of the global cerebral arterial inflow (arterial/venous flow mismatch) was found more frequently than in the healthy individuals. Furthermore, in these MS patients, the arterial/ venous flow mismatch in the IJV stenotic group was significantly greater than the nonstenotic group. Therefore, this phenomenon of arterial/venous flow mismatch could be indicative of structural abnormalities in the main extracranial venous drainage pathway.

Karmon *et al.* used CV to estimate emptying time in MS patients [110]. They found prolonged emptying time in MS patients with stenotic IJVs.

No flow in the extracranial veins

The absence of flow in the IJV or/and VV in both the supine and sitting positions is mostly demonstrated by DS studies [26,97,99,100]. For example, Zamboni *et al.* reported that 63% of examined MS patients and 3% of healthy controls fulfilled this criterion on DS [22], while Zivadinov *et al.* by using the same methodology found that only 10.4% of MS patients and 7.4% showed abnormal flow in the IJVs. A similar prevalence was found by

Doepp *et al.*, who reported 8.9% of abnormal flow in MS patients and 5% in healthy controls [25]. MRV, IVUS and CV also have played an increasingly important role in diagnosing a lack of flow in the IJVs, VVs and azygos vein [21,30,35-37,47,48,90,91,101,102,110,113,114,150].

Abnormal posture control of IJV flow

Extracranial venous drainage is position-dependent [8,60,67,69]. Extra-jugular venous pathways are responsible for cerebral venous outflow in the upright position when an IJV is collapsed due to both increased external pressure and decreased IJV venous pressure when upright [60,151]. A negative Δ CSA represents the loss of the normal postural control, denoting a positive finding. Zamboni et al. proposed an assessment of reverted postural control of the main cerebral venous outflow pathway by measuring the difference in the CSA of the IJVs in the supine and upright positions and reported a prevalence of 51% in MS patients and 11% in healthy controls [22]. A number of other studies showed a substantially lower prevalence of this phenomenon in MS patients and healthy controls [22,24-26,31,43,44]. Other techniques, like plethysmography have been proposed as methods for the assessment of venous obstruction based on an estimation of changes in venous capacitance and venous resistance by posture change [118,119].

Venous abnormalities determined by composite criteria and multimodal imaging modalities

The venous system is a complex, low-pressure, freely communicating network of vessels that is often asymmetric and represents significantly more variability than extracranial arterial anatomy. Because of this, it is almost impossible to determine the relevance of any single reported finding or imaging modality criteria, when considered in isolation, regardless of the imaging modality or methodology utilized. Therefore, the use of composite criteria using uni-modal and multi-modal imaging modalities are emerging as potentially useful tools to identify and evaluate possible pathologies of the extracranial venous system (Table 3) [2,121].

Chronic cerebrospinal venous insufficiency

In 2009, Zamboni *et al.* coined the term CCSVI introducing four extracranial and one intracranial VH criteria [21-23]. The VH DS criteria include: (1) reflux present in an outflow pathway (IJV and/or VV) with the head at 0° and 90°; (2) reflux in the intracranial veins/deep cerebral veins; (3) high resolution B-mode evidence of proximal IJV narrowing and/or other B-mode anomalies; (4) flow not detectable in the IJVs and/or VVs despite numerous deep inspirations; and (5) abnormal posture control of IJV flow. CCSVI was described as a vascular condition characterized by anomalies of the main extracranial

veins, mainly in IJVs and azygos veins that interfere with normal venous outflow from the brain to the periphery, being specifically associated with MS [21-23].

CCSVI implies a pathological condition or disorder which is diagnosed using color DS of the extracranial (neck) - and intracerebral (deep cerebral) veins. A cutoff for CCSVI diagnosis classification consists of two or more abnormal DS VH criteria [22,23]. The construct of the CCSVI cut-off is based on an arbitrary decision biased toward characteristics of the originally studied population and on the obtained results without further testing and validation of the datasets [22,23]. The categorical variable construct of the CCSVI diagnosis may contribute to explaining major inconsistencies in the prevalence of findings of CCSVI between different studies [22-26,29-34,40-42,45,49,100,146,153]. Zamboni et al. originally reported that of 109 MS patients studied, 100% presented with DS diagnosis of CCSVI, while of 177 healthy controls, 0% met the CCSVI DS criteria [23]. Zivadinov et al. used the same DS criteria and showed that 56.1% of MS patients and 22.7% of healthy controls met DS criteria for a diagnosis of CCSVI [26], while Doepp et al. found no MS patients and healthy controls fulfilled these criteria [25]. Most recently, Comi et al. performed a multicenter CoSMo study that involved 35 centers in Italy and evaluated 1,767 subjects, including 1,165 MS patients, 226 patients with other neurologic diseases and 376 healthy controls [153]. The prevalence of central CCSVI reading by three DS experts was 3.26% in MS patients, 3.1% in other neurological diseases and 2.13% in healthy controls. The overall CCSVI prevalence in the local readings was significantly higher, as compared to the first centralized reading (14.9% versus 3.2%; P<0.001) but there was no difference in the prevalence among the three study groups. Therefore, it can be concluded from these and other DS CCSVI studies [2] that given that multiple VH criteria are acquired, the reproducibility of the categorical CCSVI diagnosis depends on the training level, skills of the operator and reading criteria. Also to note, it is not easy to be blinded and standardized in either a research or clinical setting [36,153,154]. Because of this, usefulness and applicability of these criteria in clinical research and practice is limited.

While the CCSVI diagnosis construct is based only on the DS criteria, Zamboni *et al.* performed CV in their original study and confirmed their DS findings in 65 MS patients and 48 healthy controls [22]. They created the four patterns of venous obstruction, highly indicative of CCSVI, including narrowing of the proximal azygos vein and complete occlusion of one IJV (type A), narrowing of both IJVs and the proximal azygos vein (type B), bilateral narrowing IJVs only (type C) and azygos vein narrowing (type D). By using these CV patterns indicative of CCSVI, they were able to classify all MS patients into

Types [2,27,36,37,48,91,98,110,152]	Definition
Venous abnormalities determined by composite criteria and multimodal imaging modalities:	
CCSVI:	• A cutoff for CCSVI diagnosis classification consists of two or more abnormal DS VH criteria.
VHISS:	• VHISS is based on the sum of extracranial venous abnormality VH criteria based parameters measured for each of the five CCSVI criteria examined and is ranging from 0 to 16.
Multimodal imaging application for detection of extracranial venous abnormalities	 Use of multimodal imaging criteria on DS, MRV, CV and IVUS to determine a significant narrowing of extracranial venous system with hemodynamic consequences for the intracranial venous drainage.
Compensatory mechanisms for venous abnormalities:	
Collateral veins:	 The presence of two or more extracranial collateral veins and of epidural collateral veins may serve as an indirect sign of impaired venous outflow.

Table 3 Classification for the extracranial venous abnormalities determined by composite criteria or use of multimodal imaging with relative compensatory mechanisms

Legend: CCSVI, chronic cerebrospinal venous insufficiency; CV, catheter venography; DS, Doppler sonography; IVUS, intravascular ultrasound; MRV, magnetic resonance venography; VH, venous hemodynamic criteria; VHISS, venous hemodynamic insufficiency score.

the particular CV patterns and none of the healthy controls [22]. Most recently, Traboulsee *et al.* performed a study that investigated the same CV patterns in 79 MS patients and 98 healthy controls and found that only 2% of MS patients, 2% of unaffected siblings and 3% of unrelated healthy controls presented with these CV CCSVI patterns [27].

Based on this and other evidence [2], the DS composite criteria-based diagnosis of CCSVI should be used with caution and cannot imply a pathological condition that requires an endovascular intervention. Screening and monitoring of the extracranial venous abnormalities using a combined non-invasive and invasive imaging approach should help establish the actual incidences and prevalence of this condition in various populations.

Venous hemodynamic insufficiency severity score

To create a more comprehensive quantitative measure indicative of the severity of extracranial venous system drainage impairment that is not biased by categorical construct, Zamboni et al. introduced the venous hemodynamic insufficiency severity score (VHISS). VHISS is based on the sum of extracranial structural and hemodynamic venous abnormality VH criteria based parameters measured for each of the five CCSVI DS criteria examined [152]. VHISS ranges from 0 to 16. In a number of recent studies, VHISS showed a better relationship with other clinical and MRI outcomes, than did the diagnosis of CCSVI [152,155-159]. For example, Weinstock-Guttman et al. showed that a CCSVI DS diagnosis was not associated with disability, as measured by the Expanded Disability Status Scale (EDSS) in MS patients, while the VHISS was related to the EDSS subscores [155]. Therefore, quantitative composite criteria which reflect the total amount of extracranial venous abnormalities may be more useful in predicting clinical and other imaging outcomes in CNS disorders and aging than the categorical ones.

Multimodal imaging application for detection of venous abnormalities

The discrepancy in the prevalence of extracranial venous abnormalities between different studies using non-invasive and invasive imaging techniques [22-26,29-34, 40-42,45,49,100,146] emphasizes the urgent need for the use of a multimodal imaging approach for better understanding of these venous abnormalities and developmental variants [2]. The prevalence of venous abnormalities of the extracranial venous system is even higher, when investigated with sophisticated invasive imaging techniques [27,110-112,116]. A multi-modal imaging approach is recommended to determine the range of venous abnormalities and anatomic variants and to what extent they are present in various healthy and disease groups as well as disease conditions [2]. Creation of multimodal imaging quantitative criteria that will incorporate structural and hemodynamic findings to describe extracranial abnormalities is the most important step toward understanding what is physiological and what is pathological.

Compensatory mechanisms for venous abnormalities

From a biomechanical point of view, the presence of collateral flows is the strongest evidence for constricted principal venous pathways and venous hypertension. This is because increased up-stream blood pressure is required to open up (inflate) the collateral veins, by overcoming the elastic forces in the endothelia which would normally mean that the lumen of these vessels remains narrow. In subjects with IJV narrowing, prominent extra-jugular veins serving as collaterals have been demonstrated in many studies [22,27,37,87-91,121]. While healthy individuals regularly present with extracranial venous collateral circulation, the presence of two or more collateral neck veins most likely represents a compensatory mechanism for impaired venous outflow because it bypasses blocked veins and thereby reduces resistance to drainage [27,36,37]. The use of CV and MRV represents an excellent way for the assessment of the possible prominence or collateralization of the extracranial neck veins [2].

Thoracic epidural collateralization was observed in MS patients with a narrowing (detected by IVUS or CV) [22,110,121]. The existence of collaterals in cases with no observed azygos vein narrowing may stem from the presence of intra-luminal abnormalities that are evident on IVUS but not on CV [110,121]. The presence of venous abnormalities may disrupt anterograde flow long enough that collaterals are recruited to compensate. Moreover, the presence of these extensive epidural collaterals may reflect venous hypertension in the cervical and thoracic spinal cord, a hallmark of the CCSVI hypothesis [110,121].

Pathophysiology of extracranial venous abnormalities (theories and current evidence)

Studies and observations of diseases with inadequate cerebral arterial supply are extensive compared with those related to cerebral venous drainage disorders. The poor understanding of the pathophysiology may consequently underestimate the impact of cerebral venous drainage abnormalities in a variety of CNS disorders [7,60,156]. Consequently, there is a need for more basic science and clinical studies to increase our knowledge and understanding of the clinical association and pathophysiologies of cerebral venous drainage abnormalities. Here below, we report some of the presumed theories and current available evidence regarding the pathophysioogies of extracranial venous abnormalities.

Decreased cerebral perfusion by increased cerebral venous pressure

An obstruction of the extracranial venous drainage pathways may reduce the supply of brain nutrients and potentially result in hypoxia. A hypoxia-like condition has been evidenced in patients with many neurodegenerative diseases, including MS. Therefore, local blood congestion and secondary hyperemia of the brain parenchyma may be related to extracranial venous hemodynamic abnormalities that result in increased cerebral venous pressure [157]. Nevertheless, it is not clear at this time whether reduced perfusion of the brain parenchyma in MS patients is a sign of vascular pathology, decreased metabolic demand [158] or precipitated hemodynamic changes in the extracranial venous pathways [159,160].

Jugular venous reflux

Retrograde flow detected in IJV, for example, JVR, might cause cerebral venous drainage impairment. Without a competent IJV valve or with venous pressure higher than IJV valve's competence, JVR will occur [64,157]. The elevated venous pressure would cause retrograde transmission through IJVs into the cerebral venous system, which may increase cerebral venous pressure and then decrease cerebral perfusion pressure and cerebral blood flow (CBF), leading to cerebral venous ischemia [38,64,86,157, 161,162]. The exact magnitude of increased cerebral venous pressure that would lead to altered CBF is unknown at this time. For example, Meyer-Schwickerath et al. investigated intracranial venous pressure by using ophthalmodynamometry in 29 MS patients, 28 healthy subjects and 19 cases with elevated intracranial pressure and found no evidence of increased intracranial pressure in MS patients or healthy controls [163]. On the other hand, Beggs et al. reported that rapid discharging of the contents of the cortical veins might lead to a transient increase in pressure in the SSS of patients with MS [118]. More research is needed to elucidate whether extracranial venous abnormalities may lead to increased venous pressure in the SSS.

After several clinical observations concerning JVR, Chung and Hu [17,18,20,64,120,142-144,162,164,165] have made efforts to provide more evidence supporting the theory that retrograde transmission of venous pressure by JVR has an impact on cerebral circulation. They studied healthy individuals and found that subjects with VMinduced JVR have wider retinal venular diameters and higher CBF decrement during VM compared to subjects without JVR [164,165]. These results imply that retrograde transmission of venous pressure by JVR could reach the cerebral venous system and decrease CBF respectively. They have also established an animal model of JVR to elucidate a more detailed pathophysiology of JVR [166].

There is other evidence supporting the theory that JVR can cause harm to cerebral structures, especially to the WM [18,167-169]. Clinical reports of unilateral dural AVF with venous reflux from sigmoid sinus could produce bilateral diffuse cerebral WM abnormalities on MRI and hypoperfusion in these WM abnormalities on single-photon emission computed tomography [167-169]. Another clinical study of aged people also showed that the severity of age-related WM abnormalities (leukoraiosis) is associated with the severity of JVR which is not caused by AVF [18].

Even in dural AVF, an additional precipitating factor, such as contralateral venous outflow obstruction, would be needed to exacerbate the severity of cerebral venous congestion and neurological deficits [170-172]. For example, JVR needs other precipitating factors, which would cause cerebral vascular abnormalities, to be able to correlate with the severity of age-related WM abnormalities [18]. The association between the presence of JVR and cough syncope is strengthened when there is an elevated level of circulatory endothelin 1, on which a strong

vasoconstrictor may synergistically act on cerebral vessels and perfusion [16].

Extracranial venous drainage obstruction

There are only a few clinical studies to evaluate the impact of extracranial venous drainage obstruction on cerebral circulation. Bilateral occlusion of IJV in infants has shown a decrease of extracranial artery inflow, most likely due to increased cerebral venous pressure and decreased perfusion pressure [171]. Rat models with bilateral jugular vein occlusion showed a reversible decrease of CBF and no histopathological changes in the brain; however, this study only observed the effects within one week [172]. A recent study used SJL mice with bilateral jugular vein ligation and the mice were observed for up to six months after ligation [170]. Sham-operated mice and mice induced with experimental autoimmune encephalomyelitis were used as negative and positive controls, respectively. The authors did not identify changes in the brain-blood barrier (BBB) permeability, neuroinflammation, demyelination or clinical signs in the jugular vein ligation group compared to the sham group. Whether or not it does and how cerebral extracranial venous drainage pathway obstructions, such as narrowing/occlusion, influent cerebral circulation and structures contribute to the problem need more study.

Since prominent venous collaterals appear after occlusion of the principal venous drainage pathways in human and animal studies [22,27,37,69,76,77,87-91,98], it is reasonable to postulate that the capacity for the establishment of collaterals might play an important role in determining the impacts of extracranial venous drainage obstruction on cerebral circulation and structures.

As in JVR, additional precipitating factors may be needed in addition to extracranial venous drainage obstruction, in order for pathological effects to occur. For example, IJV compression by the lateral arch of C1 vertebra would cause cerebellar venous congestion and hemorrhage only under a long-term posture (head rotation to contralateral side with neck extension) for unilateral supratentorial craniotomy [103].

Cerebral microvascular damage by cerebral venous hypertension

Cerebral venous hypertension would cause microvascular abnormalities, such as impaired arteriolar autoregulation and endothelial function, BBB damage, venular wall thickening, hyalinosis and possibly iron deposition [169,173-179]. To demonstrate whether extracranial venous drainage obstruction may elevate cerebral venous hypertension and lead to these microvascular abnormalities would need further studies. However, Beggs [157] and Dake *et al.* [3] postulated that extracranial venous drainage abnormalities may increase cerebral venous pressure and consequently cause microvascular endothelial activation as well as BBB damage, which might favor autoimmune leukocyte accumulation in cerebral vasculatures and invasion into the brain. This presumption would support that extracranial venous abnormalities may play a potential role in the pathophysiology of CNS disorders.

Altered cerebrospinal fluid flow dynamics, as consequence of impaired extracranial venous drainage

Normal cerebrospinal fluid (CSF) circulation, in which homeostasis is maintained between the ultra-filtration of CSF (in the veins of the lateral ventricles) and clearance into the venous system at the level of the dural sinuses, depends on efficient extracranial venous drainage. Any occlusion of the extracranial venous drainage pathways is likely to induce hypertension in the venous sinuses [40]. Increased pressure in the SSS can inhibit the absorption of CSF through the arachnoid villi, decrease CSF brain parenchyma drainage and induce hypoxic stress in the endothelia [180]. Moreover, after reopening of the extracranial veins drainage pathways by means of venous angioplasty in MS patients, significant improvement in the CSF flow were detected [181].

A recent hydrodynamic analysis by Beggs summarizes the relationship between extracranial venous abnormalities and increased CSF pulsatility dynamics and decreased CBF changes intracranially, which are commonly observed in conditions like leukoraiosis, normal-pressure hydrocephalus (NPH) and MS [157]. Given that NPH is associated with venous hypertension in the dural sinuses [182], it may be that impaired cerebral venous outflow alters the dynamics of the intracranial CSF system, irrespective of any pathology. In order to evaluate whether or not CCSVI is associated with changes in the dynamics of the intracranial CSF system, Beggs et al. undertook a study involving 51 age-matched healthy individuals (32 CCSVI negative and 19 CCSVI positive subjects) with no family history of MS [183]. They found that net positive CSF flow was 32% greater in the CCSVI positive group compared with the CCSVI negative group indicating that CSF dynamics are altered in CCSVI positive healthy individuals, as demonstrated by increased pulsatility. This finding was accompanied by enlargement of the CSF spaces, suggesting that structural changes may be occurring in the brain parenchyma of CCSVI positive healthy individuals.

A recent article reported that natural sleep or anesthesia is associated with an increased flushing of the toxic material from the CNS, suggesting a new biological purpose for sleep [184]. The authors found a 60% increase in the interstitial space during sleep, resulting in a striking increase in convective exchange of CSF with interstitial fluid. Alzheimer's disease (AD), the most common form of dementia in the elderly, is thought to be caused by an imbalance between amyloid- β (A β) production and clearance leading to A β accumulation in the CNS, which then causes neuronal damage and death manifesting as progressive clinical dementia [185]. Patients with AD have a 30% slower clearance of A β [18]. One of the possible etiologies of decreased A β clearance may be related to decreased CSF flow due to narrowing of the extracranial venous system pathways, as recently suggested [183,186].

Because the venous drainage of the CNS is mostly driven by the IJVs in the supine position, the relationship between CSF flow clearance and the presence of extracranial venous abnormalities should be further explored in aging and neurodegenerative disorders.

The role of precipitating risk factors for the extracranial venous abnormalities

Exploring the role of precipitating risk factors for extracranial venous abnormalities may help elucidate their pathophysiology [4,108,109]. Dolic et al. studied 240 healthy individuals and found that the presence of heart disease, especially heart murmurs, obesity and cigarette smoking were associated with an increased prevalence of extracranial venous abnormalities. In another study, including 252 healthy individuals, they reported that a history of infectious mononucleosis and irritable bowel syndrome was associated with a diagnosis of CCSVI [108]. While, these results may imply that acquired cardiac valvular disease-related hemodynamic changes and inflammation (autoimmune or infection) may be involved in the pathophysiology of venous structural and hemodynamic venous abnormalities; no causality can be established without conducting prospective longitudinal observational studies [4].

Evidence is mounting that the prevalence of extracranial venous abnormalities increases with aging [2,4]. However, at this time, it is not clear whether an incidence of these abnormalities may differ over the lifetime or in relation to the disease states. For example, Dolic et al. used DS and MRV to study extracranial venous abnormalities in the IJVs of 150 MS patients and 63 healthy individuals. They reported that different structural and hemodynamic venous abnormalities were observed at different stages of MS disease [37]. Based on these findings, they proposed a chronological development of venous abnormalities in which intra-luminal structure abnormalities develop first, followed by hemodynamic functional abnormalities and the development of venous compensatory response mechanisms (collaterals establishment). When this compensatory ability is overcome, extra-luminal abnormalities begin to form [37]. This theory is supported by a number of recent studies which found that extra-luminal venous abnormalities are very rare at MS disease onset but become more frequent in subjects with a longer MS duration [24,26,31,35,36,47]. However, longitudinal observational studies will need to be conducted in order to prove or disprove the dynamic of extracranial venous system changes over time.

Decreased IJV distensibility in migraine

Large veins have a great distensibility in response to increased transmural pressure, which helps keep venous pressure within a normal physiologic pressure [125-130]. When IJV loses this compensation ability, it becomes prone to IJV venous hypertension, which might impair cerebral venous drainage or retrogradely transmit venous hypertension into cerebral circulation.

A decreased IJV distensibility in subjects with migraine was found compared to healthy individuals [120]. Trigger factors, such as stress, sleep deprivation and menstrual cycle, are frequently found in patients with migraine [187-189]. Certain triggering factors of migraine would increase the sympathetic tone which could increase the venous tone and pressure [190-192]. It has been postulated that less compliant IJVs in subjects with migraine have less ability to compensate and alleviate increased IJV pressure by these triggering factors and, therefore, increased IJV pressure might transmit into cerebral venous structures and lead to a headache attack [120].

Associated central nervous system disorders and aging

A link between the presence and severity of extracranial venous abnormalities and several CNS disorders as well as aging are emerging. The described associations are mainly reported with JVR, CCSVI and abnormal distensibility vein conditions.

The central issue to be determined is whether structural/functional abnormalities and their developmental variations may play a potential role, as precipitating factors, in increased susceptibility for a number of CNS diseases.

Associations with jugular venous reflux

Studies finding clinical associations between JVR and neurological disorders are emerging [64].

Inducible central nervous system disorders

CNS disorders induced by VM-like activities (for example, cough, straining and certain physical exercises, and so on) are found to be associated with VM-induced JVR (for example, IJV valve incompetence). These CNS disorders include transient global amnesia [17,143,193-196], transient monocular blindness [20], cough, headache [15], exertional headache [19] and cough syncope [16,197]. JVR during VM-like activities causes retrograde transmission of pressure into cerebral venous circulation and causes transient

cerebral venous hypertension and decreased CBF in certain brain regions and relevant neurological deficits.

Age-related central nervous system disorders

Compared with inducible JVR, sustained JVR may cause sustained, elevated cerebral venous pressure and CBF decrement. Besides chronic hypoperfusion, chronic venous hypertension would cause venular wall thickening and activate inflammation in venular walls and perivenular tissues [178,198]. In image and autopsy studies of chronic cerebral venous hypertension, diffuse WM changes, BBB damage and perivenular demyelinating were noted [165-169,199-201].

Recently, it has been found that the severity of agerelated WM changes (leukoraiosis) is related to the severity of JVR, especially lesions in caudal brain regions (the occipital, basal ganglia and infratentorial regions) [18]. As mentioned above, the frequencies of both spontaneous and VM-induced JVR does increase with age [85,138,142]. JVR with a sustained (in spontaneous JVR) or long-term repetitive (in VM-induced JVR) retrogradetransmitted venous pressure into cerebral venous system would cause harm to cerebral vasculatures and tissues, which may accumulate with aging and lead to agerelated chronic cerebral hypoperfusion and consequently WM abnormalities [162,164,165]. Most recently, Chung et al. investigated whether JVR is associated with cerebral WM changes in 12 individuals with AD, 24 with mild cognitive impairment (MCI) and in 17 elderly ageand sex-matched controls [186]. The results of this study suggested that there may be an association between JVR and WM in AD patients, implying that cerebral venous outflow impairment may play a role in the dynamics of WM changes/formation in AD patients, particularly in the periventricular regions. Whether or not JVR plays a role in other neurological diseases associated with agerelated cerebral circulatory insufficiency, is a question to be answered in future longitudinal studies.

Associations with chronic cerebrospinal venous insufficiency (CCSVI)

CCSVI was initially described in the context of MS [22,23]. It gained quick popularity among MS patients because of the postulated possibility of venous insufficiency correction using endovascular procedures [119]. However, it became clear with the first controlled studies that CCSVI is not the cause of MS and can be present in healthy individuals and patients with other neurologic diseases [24,25,33,41,42,159]. The major amount of knowledge regarding MS points toward immune etiopathogenesis [202]. A number of recent studies examined a cause-and-effect relationship between MS and CCSVI by applying the so-called Bradford Hill criteria [4,52,203]. The Bradford Hill criteria examines the strength of the

association, the consistency, the specificity, the temporality, the biological gradient and plausibility, the coherence, the experiment and the analogy between the two phenomena [204]. In the case of MS and CCSVI, all of these criteria are partially or not fulfilled [4,52,203]. However, the precipitating role of extracranial venous abnormalities in facilitating immune attack, mediated by host-viruses in genetically predetermined individuals, cannot be excluded, in our opinion at this time completely, and should be further investigated. However, it could also be that reduced perfusion in MS patients may exert a precipitating role in inducing structural/functional changes of the extracranial venous system.

The CCSVI hypothesis has provoked great controversy and debate in the MS research community since it was first presented [28,50,52-57]. Whether CCSVI is a syndrome or condition that is primarily characterized by symptoms, such as headache, fatigue, sleep disturbances, autonomic dysfunctions and so on, that can be improved using endovascular treatment and possibly independent from the other underlying disease process is unclear at this time [51].

Many MS patients have undergone endovascular treatment for CCSVI procedures in either an open-label or private care setting [51]. The most important driver of this momentum has been a tremendous patient advocacybased response in support of the widespread availability of venous angioplasty. Many patients with a desire to achieve a cure for this chronic, severely disabling malady have traveled far and wide to receive treatments from surgeons specializing in the venous angioplasty procedure. As with many yet unproven therapies, safety and efficacy concerns have been raised [54-56,205-214] without properly designed clinical trials [51,213,214]. An unknown number of MS patients have reportedly suffered serious adverse events, including stroke and death. For example, Ghezzi et al. reported in a retrospective study severe adverse events after endovascular treatment in 15 of 462 subjects (3.3%) at a variable interval after the procedure [211]. These included jugular thrombosis in seven patients, and tetraventricular hydrocephalus, stroke, paroxysmal atrial fibrillation, status epilepticus, aspiration pneumonia, hypertension with tachycardia or bleeding of bedsores in the remaining seven cases. One patient died because of myocardial infarction 10 weeks after the procedure. Therefore, the risk of severe adverse events related to endovascular treatment for CCSVI must be carefully considered.

A number of uncontrolled endovascular studies reported subjective physical and quality of life improvements in MS patients after endovascular treatment for CCSVI [213-216]. However, no objective evidence of improvement is available at this time [56]. It is our view that the association between CCSVI and MS can only be studied in blinded, randomized, controlled clinical trials

that will assess the benefits of endovascular interventions according to established clinical (annualized relapse rate, sustained disability progression), MRI (lesion activity and brain atrophy) and quality-of-life treatment outcomes. However, only safe and ethical approaches should be encouraged in designing new clinical trials.

Associations with abnormal extracranial vein distensibility

Chung and Hu [120] found that patients with common migraine have decreased venodilatation of IJV in response to each level of VM pressure compared with healthy individuals, which may play a role in the pathophysiology of migraine [120].

Conclusions and perspectives

The classification of the presence and severity of extracranial venous abnormalities/developmental variants by imaging and pathology findings should be the first step in the determination of their role in the pathology of CNS disorders and aging. The extracranial venous abnormalities could be classified as structural/morphological, hemodynamic/functional and those determined only by the composite criteria and use of multimodal imaging.

One of the central issues to be further investigated is the definition of significant narrowing leading to stenosis of the major extracranial veins. The current definition (narrowing of >50%) respect to the proximal adjacent vein segment is mainly derived from observations in the arterial system. Even more important is to establish what constitutes a significant narrowing of extracranial venous system with hemodynamic consequences for the intracranial venous drainage. More sophisticated and validated quantitative single or composite multimodal imaging criteria are needed to adequately assess the clinical impact of significant narrowing with hemodynamic consequences of the extracranial veins for the CNS pathology. Because disruption of normal flow is associated with prominent collateral circulation as the main compensatory mechanism, this has to be taken into account when determining the impact of significant narrowing.

The etiology and pathophysiology of extracranial venous abnormalities in relation to aging or the development of other CNS comorbidities should be further investigated. Pathological and imaging approaches need to investigate the origin of extracranial venous abnormalities. It is necessary to determine the incidence and prevalence of extracranial venous abnormalities in relation to embryologic/developmental arrest factors, demographic factors (such as age, sex, race), cardiovascular risk factors (smoking, obesity, hypertension, diabetes, hyperlipidemia), inflammatory comorbidities and other possible precipitating risk factors, such as one's level of exercise and diet. Only properly designed, safe and ethical studies should be encouraged in collecting this longitudinal observational information.

While some CNS disorders have been linked to the presence and severity of JVR and CCSVI, the ultimate cause-consequence relationship has not been firmly established. CCSVI triggered great interest and debate, highlighting the need for a better understanding of the role of extracranial venous abnormalities but many questions remain unanswered at this time. The use of endovascular treatment for the correction of these extracranial venous abnormalities should be discouraged until the potential benefit is demonstrated in properly-designed blinded, randomized and controlled clinical trials.

Abbreviations

ACC: Anterior condylar confluent; AD: Alzheimer's disease; AJV: Anterior jugular vein; AVF: Arterio-venous fistula; BBB: Brain–blood barrier; BV: Brachiocephalic vein; CCSVI: Chronic cerebrospinal venous insufficiency; CNS: Central nervous system; CSA: Cross-sectional area; CSF: Cerebrospinal fluid; CV: Catheter venography; DS: Doppler sonography; EDSS: Expanded disability status scale; EJV: External jugular vein; ESNCH: European Society of Neurosonology and Cerebral Hemodynamics; IJV: Internal jugular vein; ISNVD: International Society for Neurovascular Diseases; IVUS: Intravascular ultrasound; JVA: Jugular venous arch; JVR: Jugular venous reflux; MRV: Magnetic resonance venography; MS: Multiple sclerosis; NPH: Normal-pressure hydrocephalus; PC-MRI: Phase-contrast MR angiography; QDP: Quality Doppler profiles; SSS: Superior sagittal sinus; VH: Venous hemodynamic; VHISS: Venous hemodynamic insufficiency severity score; VM: Valsalva maneuver; W: Vertebral vein; WM: White matter.

Competing interest

Robert Zivadinov received personal compensation from Teva Neuroscience, Biogen Idec, EMD Serono, Bayer, Genzyme-Sanofi, Novartis, Claret and General Electric for speaking and consultant fees. He received financial support for research activities from Biogen Idec, Teva Neuroscience, Genzyme-Sanofi, Novartis and EMD Serono. Chih-Ping Chung has no conflict of interest to report.

Authors' contributions

RZ and C-PC conceptualized and designed the study, performed literature research, drafted the manuscript and revised it critically. They approved the final version of the manuscript and both serve as guarantors of the study.

Acknowledgments

We thank Clive B. Beggs and Kresimir Dolic for their critical review of the manuscript and Kelly Denz for technical assistance in the manuscript preparation.

Author details

¹Buffalo Neuroimaging Analysis Center, Department of Neurology, School of Medicine and Biomedical Sciences, University at Buffalo, State University of New York, Buffalo, NY, USA. ²MR Imaging Clinical Translational Research Center, School of Medicine and Biomedical Sciences, University at Buffalo, State University of New York, 100 High St., Buffalo, NY 14203, USA. ³Department of Neurology, Taipei Veterans General Hospital, Taipei, Taiwan. ⁴Department of Neurology, National Yang Ming University of Medicine, Taipei, Taiwan.

Received: 5 July 2013 Accepted: 22 November 2013 Published: 17 Dec 2013

References

- Zlokovic BV: The blood-brain barrier in health and chronic neurodegenerative disorders. *Neuron* 2008, 57:178–201.
- 2. Dolic K, Siddiqui A, Karmon Y, Marr K, Zivadinov R: The role of noninvasive and invasive diagnostic imaging techniques for detection of

extra-cranial venous system anomalies and their development variants. BMC Med 2013, 11:155.

- Dake MD, Zivadinov R, Haacke EM: Chronic cerebrospinal venous insufficiency in multiple sclerosis: a historical perspective. *Funct Neurol* 2011, 26:181–195.
- Zivadinov R, Ramanathan M, Dolic K, Marr K, Karmon Y, Siddiqui AH, Benedict RH, Weinstock-Guttman B: Chronic cerebrospinal venous insufficiency in multiple sclerosis: diagnostic, pathogenetic, clinical and treatment perspectives. Expert Rev Neurother 2011, 11:1277–1294.
- Zamboni P, Galeotti R: The chronic cerebrospinal venous insufficiency syndrome. *Phlebology* 2010, 25:269–279.
- Haacke EM: Chronic cerebral spinal venous insufficiency in multiple sclerosis. Expert Rev Neurother 2011, 11:5–9.
- Valdueza JM, Doepp F, Schreiber SJ, van Oosten BW, Schmierer K, Paul F, Wattjes MP: What went wrong? The flawed concept of cerebrospinal venous insufficiency. J Cereb Blood Flow Metab 2013, 33:657–668.
- Epstein HM, Linde HW, Crampton AR, Ciric IS, Eckenhoff JE: The vertebral venous plexus as a major cerebral venous outflow tract. *Anesthesiology* 1970, 32:332–337.
- Biceroglu H, Albayram S, Ogullar S, Hasiloglu ZI, Selcuk H, Yuksel O, Karaaslan B, Yildiz C, Kiris A: Direct venous spinal reabsorption of cerebrospinal fluid: a new concept with serial magnetic resonance cisternography in rabbits. J Neurosurg Spine 2012, 16:394–401.
- Lee AB, Laredo J, Neville R: Embryological background of truncular venous malformation in the extracranial venous pathways as the cause of chronic cerebro spinal venous insufficiency. *Int Angiol* 2010, 29:95–108.
- Lee BB, Bergan J, Gloviczki P, Laredo J, Loose DA, Mattassi R, Parsi K, Villavicencio JL, Zamboni P: Diagnosis and treatment of venous malformations Consensus Document of the International Union of Phlebology (IUP)-2009. Int Angiol 2009, 28:434–451.
- 12. Pascual-Castroviejo I: The association of extracranial and intracranial vascular malformations in children. Can J Neurol Sci 1985, 12:139–148.
- Coen M, Menegatti E, Salvi F, Mascoli F, Zamboni P, Gabbiani G, Bochaton-Piallat ML: Altered collagen expression in jugular veins in multiple sclerosis. *Cardiovasc Pathol* 2013, 22:33–38.
- Diaconu CI, Staugaitis SM, Fox RJ, Rae-Grant A, Schwanger C, McBride JM: A technical approach to dissecting and assessing cadaveric veins pertinent to chronic cerebrospinal venous insufficiency in multiple sclerosis. *Neurol Res* 2012, 34:810–818.
- Chuang YM, Hu HH: Cough headache and thoracic inlet valvular competence in uremia. Eur Neurol 2005, 53:78–80.
- Chung CP, Cheng CY, Zivadinov R, Chen WC, Sheng WY, Lee YC, Hu HH, Hsu HY, Yang KY: Jugular venous reflux and plasma endothelin-1 are associated with cough syncope: a case control pilot study. *BMC Neurol* 2013, 13:9.
- Chung CP, Hsu HY, Chao AC, Sheng WY, Soong BW, Hu HH: Transient global amnesia: cerebral venous outflow impairment-insight from the abnormal flow patterns of the internal jugular vein. Ultrasound Med Biol 2007, 33:1727–1735.
- Chung CP, Wang PN, Wu YH, Tsao YC, Sheng WY, Lin KN, Lin SJ, Hu HH: More severe white matter changes in the elderly with jugular venous reflux. Ann Neurol 2011, 69:553–559.
- Doepp F, Valdueza JM, Schreiber SJ: Incompetence of internal jugular valve in patients with primary exertional headache: a risk factor? *Cephalalgia* 2008, 28:182–185.
- Hsu HY, Chao AC, Chen YY, Yang FY, Chung CP, Sheng WY, Yen MY, Hu HH: Reflux of jugular and retrobulbar venous flow in transient monocular blindness. Ann Neurol 2008, 63:247–253.
- Zamboni P, Galeotti R, Menegatti E, Malagoni AM, Gianesini S, Bartolomei I, Mascoli F, Salvi F: A prospective open-label study of endovascular treatment of chronic cerebrospinal venous insufficiency. J Vasc Surg 2009, 50:1348–1358. e1-3. Erratum in: J Vasc Surg 2010, 51:1079.
- Zamboni P, Galeotti R, Menegatti E, Malagoni AM, Tacconi G, Dall'Ara S, Bartolomei I, Salvi F: Chronic cerebrospinal venous insufficiency in patients with multiple sclerosis. J Neurol Neurosurg Psychiatry 2009, 80:392–399.
- Zamboni P, Menegatti E, Galeotti R, Malagoni AM, Tacconi G, Dall'Ara S, Bartolomei I, Salvi F: The value of cerebral Doppler venous haemodynamics in the assessment of multiple sclerosis. J Neurol Sci 2009, 282:21–27.

- 24. Baracchini C, Perini P, Calabrese M, Causin F, Rinaldi F, Gallo P: No evidence of chronic cerebrospinal venous insufficiency at multiple sclerosis onset. *Ann Neurol* 2011, 69:90–99.
- Doepp F, Paul F, Valdueza JM, Schmierer K, Schreiber SJ: No cerebrocervical venous congestion in patients with multiple sclerosis. *Ann Neurol* 2010, 68:173–183.
- Zivadinov R, Marr K, Cutter G, Ramanathan M, Benedict RH, Kennedy C, Elfadil M, Yeh AE, Reuther J, Brooks C, Hunt K, Andrews M, Carl E, Dwyer MG, Hojnacki D, Weinstock-Guttman B: Prevalence, sensitivity, and specificity of chronic cerebrospinal venous insufficiency in MS. *Neurology* 2011, 77:138–144.
- 27. Traboulsee A, Knox K, Machan L, Zhao Y, Yee I, Rauscher A, Klass D, Szkup P, Robert O, Kopriva D, Lala S, Li DK, Sadovnick D: Prevalence of extracranial venous narrowing on catheter venography in people with multiple sclerosis, their siblings, and unrelated healthy controls: a blinded, case-control study. Lancet 2013. Epub ahead of print.
- Khan O, Filippi M, Freedman MS, Barkhof F, Dore-Duffy P, Lassmann H, Trapp B, Bar-Or A, Zak I, Siegel MJ, Lisak R: Chronic cerebrospinal venous insufficiency and multiple sclerosis. Ann Neurol 2010, 67:286–290.
- Al-Omari MH, Rousan LA: Internal jugular vein morphology and hemodynamics in patients with multiple sclerosis. Int Angiol 2010, 29:115–120.
- Baracchini C, Perini P, Causin F, Calabrese M, Rinaldi F, Gallo P: Progressive multiple sclerosis is not associated with chronic cerebrospinal venous insufficiency. *Neurology* 2011, 77:844–850.
- Bastianello S, Romani A, Viselner G, Tibaldi EC, Giugni E, Altieri M, Cecconi P, Mendozzi L, Farina M, Mariani D, Bresciamorra V, Lagace A, McDonald S, Bono G, Bergamaschi R: Chronic cerebrospinal venous insufficiency in multiple sclerosis: clinical correlates from a multicentre study. *BMC Neurol* 2011, 11:132.
- Blinkenberg M, Akeson P, Sillesen H, Lovgaard S, Sellebjerg F, Paulson OB, Siebner HR, Sorensen PS: Chronic cerebrospinal venous insufficiency and venous stenoses in multiple sclerosis. Acta Neurol Scand 2012, 126:421–427.
- Centonze D, Floris R, Stefanini M, Rossi S, Fabiano S, Castelli M, Marziali S, Spinelli A, Motta C, Garaci FG, Bernardi G, Simonetti G: Proposed chronic cerebrospinal venous insufficiency criteria do not predict multiple sclerosis risk or severity. Ann Neurol 2011, 70:51–58.
- Chambers B, Chambers J, Cameron H, Macdonell R: Chronic cerebrospinal venous insufficiency is not more prevalent in patients with mild multiple sclerosis: a sonographer-blinded, case–control ultrasound study. *Mult Scler* 2013, 19:749–756.
- Doepp F, Wurfel JT, Pfueller CF, Valdueza JM, Petersen D, Paul F, Schreiber SJ: Venous drainage in multiple sclerosis: a combined MRI and ultrasound study. *Neurology* 2011, 77:1745–1751.
- Dolic K, Marr K, Valnarov V, Dwyer MG, Carl E, Hagemeier J, Kennedy C, Brooks C, Kilanowski C, Hunt K, Hojnacki D, Weinstock-Guttman B, Zivadinov R: Sensitivity and specificity for screening of chronic cerebrospinal venous insufficiency using a multimodal non-invasive imaging approach in patients with multiple sclerosis. *Funct Neurol* 2011, 26:205–214.
- 37. Dolic K, Marr K, Valnarov V, Dwyer MG, Carl E, Karmon Y, Kennedy C, Brooks C, Kilanowski C, Hunt K, Siddiqui AH, Hojnacki D, Weinstock-Guttman B, Zivadinov R: Intra- and extraluminal structural and functional venous anomalies in multiple sclerosis, as evidenced by 2 noninvasive imaging techniques. AJNR Am J Neuroradiol 2012, 33:16–23.
- Garaci FG, Marziali S, Meschini A, Fornari M, Rossi S, Melis M, Fabiano S, Stefanini M, Simonetti G, Centonze D, Floris R: Brain hemodynamic changes associated with chronic cerebrospinal venous insufficiency are not specific to multiple sclerosis and do not increase its severity. *Radiology* 2012, 265:233–239.
- Krogias C, Schroder A, Wiendl H, Hohlfeld R, Gold R: "Chronic cerebrospinal venous insufficiency" and multiple sclerosis: critical analysis and first observation in an unselected cohort of MS patients. *Nervenarzt* 2010, 81:740–746.
- Mancini M, Morra VB, Di Donato O, Maglio V, Lanzillo R, Liuzzi R, Salvatore E, Brunetti A, laccarino V, Salvatore M: Multiple sclerosis: cerebral circulation time. *Radiology* 2012, 262:947–955.
- Marder E, Gupta P, Greenberg BM, Frohman EM, Awad AM, Bagert B, Stuve O: No cerebral or cervical venous insufficiency in US veterans with multiple sclerosis. Arch Neurol 2011, 68:1521–1525.

- Mayer CA, Pfeilschifter W, Lorenz MW, Nedelmann M, Bechmann I, Steinmetz H, Ziemann U: The perfect crime? CCSVI not leaving a trace in MS. J Neurol Neurosurg Psychiatry 2011, 82:436–440.
- Monti L, Menci E, Ulivelli M, Cerase A, Bartalini S, Piu P, Marotti N, Leonini S, Galluzzi P, Romano DG, Casasco AE, Venturi C: Quantitative ColourDopplerSonography evaluation of cerebral venous outflow: a comparative study between patients with multiple sclerosis and controls. *PLoS One* 2011, 6:e25012.
- Patti F, Nicoletti A, Leone C, Messina S, D'Amico E, Lo Fermo S, Paradisi V, Bruno E, Quattrocchi G, Veroux P, Di Pino L, Costanzo L, Zappia M: Multiple sclerosis and CCSVI: a population-based case control study. *PLoS One* 2012, 7:e41227.
- Radak D, Kolar J, Tanaskovic S, Sagic D, Antonic Z, Mitrasinovic A, Babic S, Nenezic D, Ilijevski N: Morphological and haemodynamic abnormalities in the jugular veins of patients with multiple sclerosis. *Phlebology* 2012, 27:168–172.
- Simka M, Ludyga T, Latacz P, Kazibudzki M: Diagnostic accuracy of current sonographic criteria for the detection of outflow abnormalities in the internal jugular veins. *Phlebology* 2013, 28:285–292.
- Yamout B, Herlopian A, Issa Z, Habib RH, Fawaz A, Salame J, Wadih A, Awdeh H, Muallem N, Raad R, Al-Kutoubi A: Extracranial venous stenosis is an unlikely cause of multiple sclerosis. *Mult Scler* 2010, 16:1341–1348.
- Zaharchuk G, Fischbein NJ, Rosenberg J, Herfkens RJ, Dake MD: Comparison of MR and contrast venography of the cervical venous system in multiple sclerosis. AJNR Am J Neuroradiol 2011, 32:1482–1489.
- Zaniewski M, Kostecki J, Kuczmik W, Ziaja D, Opala G, Swiat M, Korzeniowski T, Majewski E, Urbanek T, Pawlicki K: Neck duplex Doppler ultrasound evaluation for assessing chronic cerebrospinal venous insufficiency in multiple sclerosis patients. *Phlebology* 2013, 28:24–31.
- Baracchini C, Atzori M, Gallo P: CCSVI and MS: no meaning, no fact. Neurol Sci 2013, 34:269–279.
- Zivadinov R, Weinstock-Guttman B: Role of venoplasty for treatment of multiple sclerosis: value of open-label studies and surrogate treatment outcomes. J Vasc Interv Radiol 2012, 23:1308–1310.
- 52. Ghezzi A: Funding CCSVI research is/was a waste of valuable time, money and intellectual energy: yes. *Mult Scler* 2013, **19**:855–857.
- Hutchinson M: Funding CCSVI research is/was a waste of valuable time, money and intellectual energy: commentary. *Mult Scler* 2013, 19:861–862.
- 54. Pullman D, Zarzeczny A, Picard A: Media, politics and science policy: MS and evidence from the CCSVI trenches. *BMC Med Ethics* 2013, 14:6.
- Paul F, Wattjes MP: Chronic cerebrospinal venous insufficiency in multiple sclerosis: the final curtain. Lancet 2013. Epub ahead of print.
- 56. Barkhof F, Wattjes MP: Multiple sclerosis: CCSVI deconstructed and discarded. *Nat Rev Neurol* 2013. Epub ahead of print.
- Zivadinov R, Weinstock-Guttman B: Funding CCSVI research is/was a waste of valuable time, money and intellectual energy: no. *Mult Scler* 2013, 19:858–860.
- 58. Pang CC: Autonomic control of the venous system in health and disease: effects of drugs. *Pharmacol Ther* 2001, **90:**179–230.
- Marmarou A, Shulman K, LaMorgese J: Compartmental analysis of compliance and outflow resistance of the cerebrospinal fluid system. *J Neurosurg* 1975, 43:523–534.
- Schaller B: Physiology of cerebral venous blood flow: from experimental data in animals to normal function in humans. *Brain Res Brain Res Rev* 2004, 46:243–260.
- Meder JF, Chiras J, Roland J, Guinet P, Bracard S, Bargy F: Venous territories of the brain. J Neuroradiol 1994, 21:118–133.
- Schmidek HH, Auer LM, Kapp JP: The cerebral venous system. Neurosurgery 1985, 17:663–678.
- Suzuki Y, Ikeda H, Shimadu M, Ikeda Y, Matsumoto K: Variations of the basal vein: identification using three-dimensional CT angiography. *AJNR Arn J Neuroradiol* 2001, 22:670–676.
- 64. Chung C, Hu H: Jugular venous reflux. J Med Ultrasound 2008, 16:210-222.
- 65. Ono M, Rhoton AL Jr, Peace D, Rodriguez RJ: Microsurgical anatomy of the deep venous system of the brain. *Neurosurgery* 1984, **15**:621–657.
- Caruso RD, Rosenbaum AE, Chang JK, Joy SE: Craniocervical junction venous anatomy on enhanced MR images: the suboccipital cavernous sinus. AJNR Am J Neuroradiol 1999, 20:1127–1131.
- 67. Valdueza JM, von Munster T, Hoffman O, Schreiber S, Einhaupl KM: **Postural** dependency of the cerebral venous outflow. *Lancet* 2000, **355:**200–201.

- San Millan Ruiz D, Gailloud P, Rufenacht DA, Delavelle J, Henry F, Fasel JH: The craniocervical venous system in relation to cerebral venous drainage. AJNR Am J Neuroradiol 2002, 23:1500–1508.
- Schreiber SJ, Lurtzing F, Gotze R, Doepp F, Klingebiel R, Valdueza JM: Extrajugular pathways of human cerebral venous blood drainage assessed by duplex ultrasound. J Appl Physiol 2003, 94:1802–1805.
- Doepp F, Schreiber SJ, von Munster T, Rademacher J, Klingebiel R, Valdueza JM: How does the blood leave the brain? A systematic ultrasound analysis of cerebral venous drainage patterns. *Neuroradiology* 2004, 46:565–570.
- Tanoue S, Kiyosue H, Sagara Y, Hori Y, Okahara M, Kashiwagi J, Mori H: Venous structures at the craniocervical junction: anatomical variations evaluated by multidetector row CT. Br J Radiol 2010, 83:831–840.
- Zhang W, Ye Y, Chen J, Wang Y, Chen R, Xiong K, Li X, Zhang S: Study on inferior petrosal sinus and its confluence pattern with relevant veins by MSCT. Surg Radiol Anat 2010, 32:563–572.
- 73. Cummings C: Otolaryngology Head and Neck Surgery. Philadelphia, PA: Mosby Books; 1935.
- 74. Doppman JL, Melson GL, Evens RG, Hammond WG: Selective superior and inferior thyroid vein catheterization. *Invest Radiol* 1969, **4**:97–99.
- 75. Shima H, von Luedinghausen M, Ohno K, Michi K: Anatomy of microvascular anastomosis in the neck. *Plast Reconstr Surg* 1998, **101**:33–41.
- Andeweg J: The anatomy of collateral venous flow from the brain and its value in aetiological interpretation of intracranial pathology. *Neuroradiology* 1996, 38:621–628.
- 77. Eckenhoff JE: The physiologic significance of the vertebral venous plexus. Surg Gynecol Obstet 1970, 131:72–78.
- Arnautovic KI, al-Mefty O, Pait TG, Krisht AF, Husain MM: The suboccipital cavernous sinus. J Neurosurg 1997, 86:252–262.
- Ginsberg LE: The posterior condylar canal. AJNR Am J Neuroradiol 1994, 15:969–972.
- 80. Weissman JL: Condylar canal vein: unfamiliar normal structure as seen at CT and MR imaging. *Radiology* 1994, **190**:81–84.
- 81. Harvey W: Cardiac Classics. St. Louis, MO: CV Mosby; 1941.
- Pucheu A, Evans J, Thomas D, Scheuble C, Pucheu M: Doppler ultrasonography of normal neck veins. J Clin Ultrasound 1994, 22:367–373.
- Silva MA, Deen KI, Fernando DJ, Sheriffdeen AH: The internal jugular vein valve may have a significant role in the prevention of venous reflux: evidence from live and cadaveric human subjects. *Clin Physiol Funct Imaging* 2002, 22:202–205.
- 84. Brownlow RL Jr, McKinney WM: Ultrasonic evaluation of jugular venous valve competence. J Ultrasound Med 1985, 4:169–172.
- Akkawi NM, Agosti C, Borroni B, Rozzini L, Magoni M, Vignolo LA, Padovani A: Jugular valve incompetence: a study using air contrast ultrasonography on a general population. J Ultrasound Med 2002, 21:747–751.
- Fisher J, Vaghaiwalla F, Tsitlik J, Levin H, Brinker J, Weisfeldt M, Yin F: Determinants and clinical significance of jugular venous valve competence. *Circulation* 1982, 65:188–196.
- Gius JA, Grier DH: Venous adaptation following bilateral radical neck dissection with excision of the jugular veins. Surgery 1950, 28:305–321.
- Sugarbaker ED, Wiley HM: Intracranial-pressure studies incident to resection of the internal jugular veins. *Cancer* 1951, 4:242–250.
- Doepp F, Hoffmann O, Schreiber S, Lammert I, Einhaupl KM, Valdueza JM: Venous collateral blood flow assessed by Doppler ultrasound after unilateral radical neck dissection. Ann Otol Rhinol Laryngol 2001, 110:1055–1058.
- Zivadinov R, Lopez-Soriano A, Weinstock-Guttman B, Schirda CV, Magnano CR, Dolic K, Kennedy CL, Brooks CL, Reuther JA, Hunt K, Andrews M, Dwyer MG, Hojnacki DW: Use of MR venography for characterization of the extracranial venous system in patients with multiple sclerosis and healthy control subjects. *Radiology* 2011, 258:562–570.
- McTaggart RA, Fischbein NJ, Elkins CJ, Hsiao A, Cutalo MJ, Rosenberg J, Dake MD, Zaharchuk G: Extracranial venous drainage patterns in patients with multiple sclerosis and healthy controls. *AJNR Am J Neuroradiol* 2012, 33:1615–1620.
- Escott EJ, Branstetter BF: It's not a cervical lymph node, it's a vein: CT and MR imaging findings in the veins of the head and neck. *Radiographics* 2006, 26:1501–1515.
- 93. Stickle BR, McFarlane H: Prediction of a small internal jugular vein by external jugular vein diameter. *Anaesthesia* 1997, **52**:220–222.

- Deslaugiers B, Vaysse P, Combes JM, Guitard J, Moscovici J, Visentin M, Vardon D, Becue J: Contribution to the study of the tributaries and the termination of the external jugular vein. *Surg Radiol Anat* 1994, 16:173–177.
- Schummer W, Schummer C, Bredle D, Frober R: The anterior jugular venous system: variability and clinical impact. *Anesth Analg* 2004, 99:1625–1629.
- 96. Chasen MH, Charnsangavej C: Venous chest anatomy: clinical implications. Eur J Radiol 1998, 27:2–14.
- Nicolaides AN, Morovic S, Menegatti E, Viselner G, Zamboni P: Screening for chronic cerebrospinal venous insufficiency (CCSVI) using ultrasound: recommendations for a protocol. *Funct Neurol* 2011, 26:229–248.
- Haacke EM, Feng W, Utriainen D, Trifan G, Wu Z, Latif Z, Katkuri Y, Hewett J, Hubbard D: Patients with multiple sclerosis with structural venous abnormalities on MR imaging exhibit an abnormal flow distribution of the internal jugular veins. J Vasc Interv Radiol 2012, 23:60–68. e1-3.
- Kantarci F, Albayram S, Mihmanli I, Siva A: Internal jugular vein morphology and hemodynamics in patients with multiple sclerosis. Int Angiol 2010, 29:471. author reply 472.
- Simka M, Kostecki J, Zaniewski M, Majewski E, Hartel M: Extracranial Doppler sonographic criteria of chronic cerebrospinal venous insufficiency in the patients with multiple sclerosis. *Int Angiol* 2010, 29:109–114.
- 101. Zivadinov R, Galeotti R, Hojnacki D, Menegatti E, Dwyer MG, Schirda C, Malagoni AM, Marr K, Kennedy C, Bartolomei I, Magnano C, Salvi F, Weinstock-Guttman B, Zamboni P: Value of MR venography for detection of internal jugular vein anomalies in multiple sclerosis: a pilot longitudinal study. AJNR Am J Neuroradiol 2011, 32:938–946.
- 102. Al-Omari MH, Al-Bashir A: Internal jugular vein valve morphology in the patients with chronic cerebrospinal venous insufficiency (CCSVI); angiographic findings and schematic demonstrations. *Rev Recent Clin Trials* 2012, 7:83–87.
- 103. Seoane E, Rhoton AL Jr: Compression of the internal jugular vein by the transverse process of the atlas as the cause of cerebellar hemorrhage after supratentorial craniotomy. Surg Neurol 1999, 51:500–505.
- Caplan L, Ringlestein E: Color-Coded-Duplex Ultrasonography of the Cerebral Vessels. New York: Schattauer; 1999.
- Turba UC, Uflacker R, Hannegan C, Selby JB: Anatomic relationship of the internal jugular vein and the common carotid artery applied to percutaneous transjugular procedures. *Cardiovasc Intervent Radiol* 2005, 28:303–306.
- 106. Gianesini S, Menegatti E, Mascoli F, Salvi F, Bastianello S, Zamboni P: The omohyoid muscle entrapment of the internal jugular vein. A still unclear pathogenetic mechanism. *Phlebology* 2013. Epub ahead of print.
- Thibault PK: Multiple sclerosis: a chronic infective cerebrospinal venulitis? *Phlebology* 2012, 27:207–218.
- Dolic K, Weinstock-Guttman B, Marr K, Valnarov V, Carl E, Hagemeier J, Brooks C, Kilanowski C, Hojnacki D, Ramanathan M, Zivadinov R: Risk factors for chronic cerebrospinal venous insufficiency (CCSVI) in a large cohort of volunteers. *PLoS One* 2011, 6:e28062.
- 109. Dolic K, Weinstock-Guttman B, Marr K, Valnarov V, Carl E, Hagemeier J, Kennedy C, Kilanowski C, Hojnacki D, Ramanathan M, Zivadinov R: Heart disease, overweight, and cigarette smoking are associated with increased prevalence of extra-cranial venous abnormalities. *Neurol Res* 2012, 34:819–827.
- 110. Karmon Y, Zivadinov R, Weinstock-Guttman B, Marr K, Valnarov V, Dolic K, Kennedy CL, Hojnacki D, Carl EM, Hagemeier J, Hopkins LN, Levy El, Siddiqui AH: Comparison of intravascular ultrasound with conventional venography for detection of extracranial venous abnormalities indicative of chronic cerebrospinal venous insufficiency. J Vasc Interv Radiol 2013, 24:1487–1498. e1.
- 111. Scalise F, Farina M, Manfredi M, Auguadro C, Novelli E: Assessment of jugular endovascular malformations in chronic cerebrospinal venous insufficiency: colour-Doppler scanning and catheter venography compared with intravascular ultrasound. *Phlebology* 2013, 28:409–417.
- 112. Lugli M, Morelli M, Guerzoni S, Maleti O: The hypothesis of patho-physiological correlation between chronic cerebrospinal venous insufficiency and multiple sclerosis: rationale of treatment. *Phlebology* 2012, 27:178–186.
- 113. Utriainen D, Feng W, Elias S, Latif Z, Hubbard D, Haacke EM: Using magnetic resonance imaging as a means to study chronic cerebral

spinal venous insufficiency in multiple sclerosis patients. *Tech Vasc Interv Radiol* 2012, **15**:101–112.

- Utriainen D, Trifan G, Sethi S, Elias S, Hewett J, Feng W, Haacke EM: Magnetic resonance imaging signatures of vascular pathology in multiple sclerosis. *Neurol Res* 2012, 34:780–792.
- 115. Simka M, Hubbard D, Siddiqui AH, Dake MD, Sclafani SJ, Al-Omari M, Eisele CG, Haskal ZJ, Ludyga T, Miloševič ZV, Sievert H, Stehling MK, Zapf S, Zorc M, International Society for Neurovascular Disease: Catheter venography for the assessment of internal jugular veins and azygous vein: position statement by expert panel of the International Society for Neurovascular Disease. Vasa 2013, 42:168–176.
- Sclafani SJ: Intravascular ultrasound in the diagnosis and treatment of chronic cerebrospinal venous insufficiency. *Tech Vasc Interv Radiol* 2012, 15:131–143.
- 117. Wetzel SG, Kirsch E, Stock KW, Kolbe M, Kaim A, Radue EW: Cerebral veins: comparative study of CT venography with intraarterial digital subtraction angiography. *AJNR Am J Neuroradiol* 1999, **20:**249–255.
- 118. Beggs C, Shepherd S, Zamboni P: Cerebral venous outflow resistance and interpretation of cervical plethysmography data with respect to the diagnosis of chronic cerebrospinal venous insufficiency. *Phlebology* 2012. Epub ahead of print.
- Zamboni P, Menegatti E, Conforti P, Shepherd S, Tessari M, Beggs C: Assessment of cerebral venous return by a novel plethysmography method. J Vasc Surg 2012, 56:677–685. e1.
- 120. Chung CP, Chao AC, Hsu HY, Lin SJ, Hu HH: Decreased jugular venous distensibility in migraine. Ultrasound Med Biol 2010, 36:11–16.
- 121. Zivadinov R, Karmon Y, Dolic K, Hagemeier J, Marr K, Valnarov V, Kennedy CL, Hojnacki D, Carl EM, Hopkins LN, Levy El, Weinstock-Guttman B, Siddiqui AH: Multimodal noninvasive and invasive imaging of extracranial venous abnormalities indicative of CCSVI: results of the PREMiSe pilot study. *BMC Neurol* 2013, 13:151.
- 122. Hirakawa S, Rothe C, Shoukas A, Tyberg J: Veins: Their Functional Role in the Circulation. Tokyo: Springer-Verlag; 1993.
- Klabunde R: Cardiovascular Physiology Concepts. Philadelphia: Lippincott Williams and Wilkins; 2004.
- Neglen P, Raju S: The pressure/volume relationship of the calf: a measurement of vein compliance? J Cardiovasc Surg (Torino) 1995, 36:219–224.
- Armstrong PJ, Sutherland R, Scott DH: The effect of position and different manoeuvres on internal jugular vein diameter size. Acta Anaesthesiol Scand 1994, 38:229–231.
- Berczi V, Greene AS, Dornyei G, Csengody J, Hodi G, Kadar A, Monos E: Venous myogenic tone: studies in human and canine vessels. *Am J Physiol* 1992, 263:H315–H320.
- 127. Berczi V, Molnar AA, Apor A, Kovacs V, Ruzics C, Varallyay C, Huttl K, Monos E, Nadasy GL: Non-invasive assessment of human large vein diameter, capacity, distensibility and ellipticity *in situ*: dependence on anatomical location, age, body position and pressure. *Eur J Appl Physiol* 2005, 95:283–289.
- Botero M, White SE, Younginer JG, Lobato EB: Effects of trendelenburg position and positive intrathoracic pressure on internal jugular vein cross-sectional area in anesthetized children. J Clin Anesth 2001, 13:90–93.
- 129. Duvekot JJ, Cheriex EC, Tan WD, Heidendal GA, Peeters LL: Measurement of anterior-posterior diameter of inferior vena cava by ultrasonography: a new non-invasive method to assess acute changes in vascular filling state. *Cardiovasc Res* 1994, 28:1269–1272.
- 130. Lobato EB, Florete OG Jr, Paige GB, Morey TE: Cross-sectional area and intravascular pressure of the right internal jugular vein during anesthesia: effects of Trendelenburg position, positive intrathoracic pressure, and hepatic compression. J Clin Anesth 1998, 10:1–5.
- 131. Attubato MJ, Katz ES, Feit F, Bernstein N, Schwartzman D, Kronzon I: Venous changes occurring during the Valsalva maneuver: evaluation by intravascular ultrasound. Am J Cardiol 1994, 74:408–410.
- 132. Baracchini C, Valdueza JM, Del Sette M, Baltgaile G, Bartels E, Bornstein NM, Klingelhoefer J, Molina C, Niederkorn K, Siebler M, Sturzenegger M, Ringelstein BE, Russell D, Csiba L: CCSVI and MS: a statement from the European Society of neurosonology and cerebral hemodynamics. J Neurol 2012, 259:2585–2589.
- 133. Silverstein GE, Burke G, Goldberg D, Halko A: Superior vena caval system obstruction caused by benign endothoracic goiter. *Dis Chest* 1969, 56:519–523.

- 134. Peart RA, Driedger AA: Effect of obstructed mediastinal venous return on dynamic brain blood flow studies: Case report. J Nucl Med 1975, 16:622–625.
- 135. Fred HL, Wukasch DC, Petrany Z: Transient compression of the left innominate vein. *Circulation* 1964, **29**:758–761.
- 136. Miyamae T: Interpretation of 99 m Tc superior vena cavograms and results of studies in 92 patients. *Radiology* 1973, 108:339–352.
- Steinbach JJ, Mattar AG, Mahin DT: Alteration of the cerebral bloodflow study due to reflux in internal jugular veins. J Nucl Med 1976, 17:61–64.
- 138. Tanaka T, Uemura K, Takahashi M, Takehara S, Fukaya T, Tokuyama T, Satoh A, Ryu H: Compression of the left brachiocephalic vein: cause of high signal intensity of the left sigmoid sinus and internal jugular vein on MR images. *Radiology* 1993, **188**:355–361.
- Lamoureux J: Cervical venous reflux: a normal variant of radionuclide cerebral blood flow study in nuclear medicine. Am J Roentgenol Radium Ther Nucl Med 1975, 124:276–280.
- 140. Dresser LP, McKinney WM: Anatomic and pathophysiologic studies of the human internal jugular valve. Am J Surg 1987, 154:220–224.
- Doepp F, Bahr D, John M, Hoernig S, Valdueza JM, Schreiber SJ: Internal jugular vein valve incompetence in COPD and primary pulmonary hypertension. J Clin Ultrasound 2008, 36:480–484.
- 142. Chung CP, Lin YJ, Chao AC, Lin SJ, Chen YY, Wang YJ, Hu HH: Jugular venous hemodynamic changes with aging. Ultrasound Med Biol 2010, 36:1776–1782.
- Chung CP, Hsu HY, Chao AC, Chang FC, Sheng WY, Hu HH: Detection of intracranial venous reflux in patients of transient global amnesia. *Neurology* 2006, 66:1873–1877.
- 144. Chung CP, Hsu HY, Chao AC, Wong WJ, Sheng WY, Hu HH: Flow volume in the jugular vein and related hemodynamics in the branches of the jugular vein. Ultrasound Med Biol 2007, 33:500–505.
- Nedelmann M, Eicke BM, Dieterich M: Functional and morphological criteria of internal jugular valve insufficiency as assessed by ultrasound. J Neuroimaging 2005, 15:70–75.
- 146. Van den Berg PJ, Van den Berg GB, Westerhuis LW, Visser LH: Occurrence of CCSVI in patients with MS and its relationship with iron metabolism and varicose veins. Eur J Neurol 2013, 20:519–526.
- Zamboni P, Menegatti E, Viselner G, Morovic S, Bastianello S: Fusion imaging technology of the intracranial veins. *Phlebology* 2012, 27:360–367.
- 148. Beggs C: Multiple sclerosis appears to be associated with cerebral venous abnormalities. Ann Neurol 2010, 68:560–561. author reply 561–562.
- 149. Sundstrom P, Wahlin A, Ambarki K, Birgander R, Eklund A, Malm J: Venous and cerebrospinal fluid flow in multiple sclerosis: a case–control study. *Ann Neurol* 2010, **68:**255–259.
- 150. Mandato K, Englander M, Keating L, Vachon J, Siskin GP: Catheter venography and endovascular treatment of chronic cerebrospinal venous insufficiency. *Tech Vasc Interv Radiol* 2012, 15:121–130.
- 151. Tankisi A, Rolighed Larsen J, Rasmussen M, Dahl B, Cold GE: The effects of 10 degrees reverse trendelenburg position on ICP and CPP in prone positioned patients subjected to craniotomy for occipital or cerebellar tumours. *Acta Neurochir (Wien)* 2002, 144:665–670.
- 152. Zamboni P, Menegatti E, Weinstock-Guttman B, Schirda C, Cox JL, Malagoni AM, Hojanacki D, Kennedy C, Carl E, Dwyer MG, Bergsland N, Galeotti R, Hussein S, Bartolomei I, Salvi F, Zivadinov R: The severity of chronic cerebrospinal venous insufficiency in patients with multiple sclerosis is related to altered cerebrospinal fluid dynamics. *Funct Neurol* 2009, 24:133–138.
- 153. Comi G, Battaglia M, Bertolotto A, Sette MD, Ghezzi A, Malferrari G, Salvetti M, Sormani M, Tesio L, Stolz E, Zaratin P, Mancardi G, CoSMo Collaborative Study Group: Observational case–control study of the prevalence of chronic cerebrospinal venous insufficiency in multiple sclerosis: results from the CoSMo study. *Mult Scler* 2013, 19:1508–1517.
- 154. Menegatti E, Genova V, Tessari M, Malagoni AM, Bartolomei I, Zuolo M, Galeotti R, Salvi F, Zamboni P: The reproducibility of colour Doppler in chronic cerebrospinal venous insufficiency associated with multiple sclerosis. Int Angiol 2010, 29:121–126.
- 155. Weinstock-Guttman B, Ramanathan M, Marr K, Hojnack D, Benedict RH, Morgan C, Yeh EA, Carl E, Kennedy C, Reuther J, Brooks C, Hunt K, Elfadil M, Andrews M, Zivadinov R: Clinical correlates of chronic cerebrospinal venous insufficiency in multiple sclerosis. *BMC Neurol* 2012, 12:26.
- D'Haeseleer M, Cambron M, Vanopdenbosch L, De Keyser J: Vascular aspects of multiple sclerosis. *Lancet Neurol* 2011, 10:657–666.

- 157. Beggs CB: Venous hemodynamics in neurological disorders: an analytical review with hydrodynamic analysis. *BMC Med* 2013, **11**:142.
- 158. Wuerfel J, Paul F, Zipp F: Cerebral blood perfusion changes in multiple sclerosis. J Neurol Sci 2007, 259:16–20.
- 159. Zivadinov R, Poloni GU, Marr K, Schirda CV, Magnano CR, Carl E, Bergsland N, Hojnacki D, Kennedy C, Beggs CB, Dwyer MG, Weinstock-Guttman B: Decreased brain venous vasculature visibility on susceptibility-weighted imaging venography in patients with multiple sclerosis is related to chronic cerebrospinal venous insufficiency. *BMC Neurol* 2011, 11:128.
- 160. Sinnecker T, Bozin I, Dorr J, Pfueller CF, Harms L, Niendorf T, Brandt AU, Paul F, Wuerfel J: Periventricular venous density in multiple sclerosis is inversely associated with T2 lesion count: a 7 Tesla MRI study. *Mult Scler* 2013, 19:316–325.
- 161. Zamboni P, Menegatti E, Weinstock-Guttman B, Dwyer MG, Schirda CV, Malagoni AM, Hojnacki D, Kennedy C, Carl E, Bergsland N, Magnano C, Bartolomei I, Salvi F, Zivadinov R: Hypoperfusion of brain parenchyma is associated with the severity of chronic cerebrospinal venous insufficiency in patients with multiple sclerosis: a cross-sectional preliminary report. BMC Med 2011, 9:22.
- Chung CP, Hu HH: Pathogenesis of leukoaraiosis: role of jugular venous reflux. Med Hypotheses 2010, 75:85–90.
- Meyer-Schwickerath R, Haug C, Hacker A, Fink F, Seidel D, Hartung HP, Haupts MR: Intracranial venous pressure is normal in patients with multiple sclerosis. *Mult Scler* 2011, 17:637–638.
- 164. Chung CP, Hsu HY, Chao AC, Cheng CY, Lin SJ, Hu HH: Jugular venous reflux affects ocular venous system in transient monocular blindness. *Cerebrovasc Dis* 2010, 29:122–129.
- 165. Wu IH, Sheng WY, Hu HH, Chung CP: Jugular venous reflux could influence cerebral blood flow: a transcranial Doppler study. Acta Neurol Taiwan 2011, 20:15–21.
- 166. Shieh CC, Hu HH, Yang ST, Lee TH, Hsu JC, Wai YY, Wong HF, Chung CP: Validation of the jugular venous reflux animal model by threedimensional time-of-flight MRA with a clinical scanner. *Cerebrovasc Dis* 2010, **30**:167–171.
- 167. Waragai M, Takeuchi H, Fukushima T, Haisa T, Yonemitsu T: MRI and SPECT studies of dural arteriovenous fistulas presenting as pure progressive dementia with leukoencephalopathy: a cause of treatable dementia. *Eur J Neurol* 2006, 13:754–759.
- Yamakami I, Kobayashi E, Yamaura A: Diffuse white matter changes caused by dural arteriovenous fistula. J Clin Neurosci 2001, 8:471–475.
- 169. Hurst RW, Bagley LJ, Galetta S, Glosser G, Lieberman AP, Trojanowski J, Sinson G, Stecker M, Zager E, Raps EC, Flamm ES: Dementia resulting from dural arteriovenous fistulas: the pathologic findings of venous hypertensive encephalopathy. AJNR Am J Neuroradiol 1998, 19:1267–1273.
- 170. Atkinson W, Forghani R, Wojtkiewicz GR, Pulli B, Iwamoto Y, Ueno T, Waterman P, Truelove J, Oklu R, Chen JW: Ligation of the jugular veins does not result in brain inflammation or demyelination in mice. *PLoS* One 2012, 7:e33671.
- 171. Cowan F, Thoresen M: Ultrasound study of the cranial venous system in the human new-born infant and the adult. *Acta Physiol Scand* 1983, 117:131–137.
- 172. Sakata K, Endo Y, Kimura F, Yamamoto I: Effects of bilateral jugular vein ligation on local cerebral blood flow. *Skull Base Surg* 1999, **9**:207–210.
- 173. Nakase H, Kempski OS, Heimann A, Takeshima T, Tintera J: Microcirculation after cerebral venous occlusions as assessed by laser Doppler scanning. *J Neurosurg* 1997, 87:307–314.
- Nakase H, Nagata K, Otsuka H, Sakaki T, Kempski O: Local cerebral blood flow autoregulation following "asymptomatic" cerebral venous occlusion in the rat. J Neurosurg 1998, 89:118–124.
- 175. Morgan MK, Johnston I, Besser M, Baines D: Cerebral arteriovenous malformations, steal, and the hypertensive breakthrough threshold. An experimental study in rats. *J Neurosurg* 1987, **66**:563–567.
- 176. Schaller B, Graf R: Cerebral venous infarction: the pathophysiological concept. Cerebrovasc Dis 2004, 18:179–188.
- 177. Garcia J, Budka H, Mckeever PE, Sarnat HB, Sima AAF: *Neuropathology: the Diagnostic Approach*. Philadelphia, PA: Mosby; 1997.
- 178. Shintaku M, Yasui N: Chronic superior sagittal sinus thrombosis with phlebosclerotic changes of the subarachnoid and intracerebral veins. *Neuropathology* 2006, **26**:323–328.
- 179. Zivadinov R, Schirda C, Dwyer MG, Haacke ME, Weinstock-Guttman B, Menegatti E, Heininen-Brown M, Magnano C, Malagoni AM, Wack DS,

Hojnacki D, Kennedy C, Carl E, Bergsland N, Hussein S, Poloni G, Bartolomei I, Salvi F, Zamboni P: Chronic cerebrospinal venous insufficiency and iron deposition on susceptibility-weighted imaging in patients with multiple sclerosis: a pilot case–control study. *Int Angiol* 2010, **29**:158–175.

- 180. Magnano C, Schirda C, Weinstock-Guttman B, Wack DS, Lindzen E, Hojnacki D, Bergsland N, Kennedy C, Belov P, Dwyer MG, Poloni GU, Beggs CB, Zivadinov R: Cine cerebrospinal fluid imaging in multiple sclerosis. J Magn Reson Imaging 2012, 36:825–834.
- 181. Zivadinov R, Magnano C, Galeotti R, Schirda C, Menegatti E, Weinstock-Guttman B, Marr K, Bartolomei I, Hagemeier J, Malagoni AM, Hojnacki D, Kennedy C, Carl E, Beggs C, Salvi F, Zamboni P: Changes of cine cerebrospinal fluid dynamics in patients with multiple sclerosis treated with percutaneous transluminal angioplasty: a case–control study. J Vasc Interv Radiol 2013, 24:829–838.
- Bateman G: Vascular compliance in normal pressure hydrocephalus. Am J Neuroradiol 2000, 21:1574–1585.
- 183. Beggs CB, Magnano C, Shepherd SJ, Marr K, Valnarov V, Hojnacki D, Bergsland N, Belov P, Grisafi S, Dwyer MG, Carl E, Weinstock-Guttman B, Zivadinov R: Aqueductal cerebrospinal fluid pulsatility in healthy individuals is affected by impaired cerebral venous outflow. J Magn Reson Imaging 2013. Epub ahead of print.
- 184. Xie L, Kang H, Xu Q, Chen MJ, Liao Y, Thiyagarajan M, O'Donnell J, Christensen DJ, Nicholson C, Iliff JJ, Takano T, Deane R, Nedergaard M: Sleep drives metabolite clearance from the adult brain. *Science* 2013, 342:373–377.
- 185. Mawuenyega KG, Sigurdson W, Ovod V, Munsell L, Kasten T, Morris JC, Yarasheski KE, Bateman RJ: Decreased clearance of CNS beta-amyloid in Alzheimer's disease. *Science* 2010, 330:1774.
- 186. Chung CP, Beggs C, Wang PN, Bergsland N, Shepherd S, Cheng CY, Ramasamy DP, Dwyer MG, Hu HH, Zivadinov R: Jugular venous reflux and white matter abnormalities in Alzheimer's disease: a pilot study. *J Alzheimers Dis* 2013. Epub ahead of print.
- 187. Rasmussen BK: Migraine and tension-type headache in a general population: precipitating factors, female hormones, sleep pattern and relation to lifestyle. *Pain* 1993, **53**:65–72.
- Spierings EL, Ranke AH, Honkoop PC: Precipitating and aggravating factors of migraine versus tension-type headache. *Headache* 2001, 41:554–558.
- 189. Wöber C, Holzhammer J, Zeitlhofer J, Wessely P, Wöber-Bingöl C: Trigger factors of migraine and tension-type headache: experience and knowledge of the patients. J Headache Pain 2006, 7:188–195.
- Minson CT, Halliwill JR, Young TM, Joyner MJ: Influence of the menstrual cycle on sympathetic activity, baroreflex sensitivity, and vascular transduction in young women. *Circulation* 2000, 101:862–868.
- 191. Rozanski A, Blumenthal JA, Kaplan J: Impact of psychological factors on the pathogenesis of cardiovascular disease and implications for therapy. *Circulation* 1999, 99:2192–2217.
- 192. Zhong X, Hilton HJ, Gates GJ, Jelic S, Stern Y, Bartels MN, Demeersman RE, Basner RC: Increased sympathetic and decreased parasympathetic cardiovascular modulation in normal humans with acute sleep deprivation. J Appl Physiol 2005, 98:2024–2032.
- 193. Lewis SL: Aetiology of transient global amnesia. Lancet 1998, 352:397-399.
- 194. Sander D, Winbeck K, Etgen T, Knapp R, Klingelhofer J, Conrad B: Disturbance of venous flow patterns in patients with transient global amnesia. *Lancet* 2000, 356:1982–1984.
- 195. Maalikiy Akkawi N, Agosti C, Anzola GP, Borroni B, Magoni M, Pezzini A, Rozzini L, Vignolo LA, Padovani A: Transient global amnesia: a clinical and sonographic study. *Eur Neurol* 2003, 49:67–71.
- Schreiber SJ, Doepp F, Klingebiel R, Valdueza JM: Internal jugular vein valve incompetence and intracranial venous anatomy in transient global amnesia. J Neurol Neurosurg Psychiatry 2005, 76:509–513.
- Styczynski G, Dobosiewicz A, Abramczyk P, Styczynska M: Internal jugular vein valve insufficiency in cough syncope. *Neurology* 2008, 70:812–813.
- Schmid-Schonbein G: Molecular basis of venous insufficiency. In *The Vein Book*. 2nd edition. Edited by Bergan J, Bunke N. Oxford, UK: Oxford University Press; 2013:67–78.
- 199. Lasjaunias P, Chiu M, ter Brugge K, Tolia A, Hurth M, Bernstein M: Neurological manifestations of intracranial dural arteriovenous malformations. J Neurosurg 1986, 64:724–730.

- 200. Bederson JB, Wiestler OD, Brustle O, Roth P, Frick R, Yasargil MG: Intracranial venous hypertension and the effects of venous outflow obstruction in a rat model of arteriovenous fistula. *Neurosurgery* 1991, **29**:341–350.
- 201. Nornes H, Grip A: Hemodynamic aspects of cerebral arteriovenous malformations. J Neurosurg 1980, 53:456–464.
- Frohman EM, Racke MK, Raine CS: Multiple sclerosis-the plaque and its pathogenesis. N Engl J Med 2006, 354:942–955.
- 203. Bagert BA, Marder E, Stuve O: Chronic cerebrospinal venous insufficiency and multiple sclerosis. Arch Neurol 2011, 68:1379–1384.
- 204. Hill A: The environment and disease: association or causation. Proc R Soc Med 1965, 58:295–300.
- Burton JM, Alikhani K, Goyal M, Costello F, White C, Patry D, Bell R, Hill MD: Complications in MS patients after CCSVI procedures abroad (Calgary, AB). Can J Neurol Sci 2011, 38:741–746.
- Dolezal O, Horakova D, Gdovinova Z, Szilasiova J: Serious complication of percutaneous angioplasty with stent implantation in so called "chronic cerebrospinal venous insufficiency" in multiple sclerosis patient. *Prague Med Rep* 2012, 113:289–293.
- Ludyga T, Kazibudzki M, Simka M, Hartel M, Swierad M, Piegza J, Latacz P, Sedlak L, Tochowicz M: Endovascular treatment for chronic cerebrospinal venous insufficiency: is the procedure safe? *Phlebology* 2010, 25:286–295.
- Mandato KD, Hegener PF, Siskin GP, Haskal ZJ, Englander MJ, Garla S, Mitchell N, Reutzel L, Doti C: Safety of endovascular treatment of chronic cerebrospinal venous insufficiency: a report of 240 patients with multiple sclerosis. J Vasc Interv Radiol 2012, 23:55–59.
- Petrov I, Grozdinski L, Kaninski G, Iliev N, Iloska M, Radev A: Safety profile of endovascular treatment for chronic cerebrospinal venous insufficiency in patients with multiple sclerosis. J Endovasc Ther 2011, 18:314–323.
- Alroughani R, Lamdhade S, Thussu A: Endovascular treatment of chronic cerebrospinal venous insufficiency in multiple sclerosis: a retrospective study. Int J Neurosci 2013, 123:324–328.
- 211. Ghezzi A, Annovazzi P, Amato M, Capello E, Cavalla P, Cocco E, Falcini M, Gallo A, Patti F, Perini P, Rodegher ME, Rovaris M, Rottoli MR, Comi G, MS Study Group-Italian Society of Neurology: Adverse events after endovascular treatment of chronic cerebro-spinal venous insufficiency (CCSVI) in patients with multiple sclerosis. *Mult Scler* 2013, **19**:961–963.
- 212. Ghezzi A, Annovazzi P, Cocco E, Coarelli G, Lugaresi A, Rovaris M, Patti F, Capello E, Rodegher ME, Moiola L, Malucchi S, Salemi G, De Rossi N, Provinciali L, Perini P, Bergamaschi R, Scarpini E, Lus G, Gallo A, Tola MR, Amato MP, Rottoli MR, Bianchi A, Comi G: MS Study Group-Italian Society of Neurology: Endovascular treatment of CCSVI in patients with multiple sclerosis: clinical outcome of 462 cases. *Neurol Sci* 2013, 34:1633–1637.
- Hubbard D, Ponec D, Gooding J, Saxon R, Sauder H, Haacke M: Clinical improvement after extracranial venoplasty in multiple sclerosis. J Vasc Interv Radiol 2012, 23:1302–1308.
- Denislic M, Milosevic Z, Zorc M, Ravnik IZ, Mendiz O: Disability caused by multiple sclerosis is associated with the number of extra cranial venous stenoses: possible improvement by venous angioplasty. Results of a prospective study. *Phlebology* 2013, 28:353–360.
- 215. Malagoni AM, Galeotti R, Menegatti E, Manfredini F, Basaglia N, Salvi F, Zamboni P: Is chronic fatigue the symptom of venous insufficiency associated with multiple sclerosis? A longitudinal pilot study. Int Angiol 2010, 29:176–182.
- 216. Radak D, Kolar J, Sagic D, Ilijevski N, Tanaskovic S, Aleksic N, Marinkovic J, Mitrasinovic A, Radak S, Babic S, Matic P, Vlajinac H: Percutaneous angioplasty of internal jugular and azygous veins in patients with chronic cerebrospinal venous insufficiency and multiple sclerosis: early and mid-term results. *Phlebology* 2013. Epub ahead of print.

10.1186/1741-7015-11-260

Cite this article as: Zivadinov and Chung: **Potential involvement of the** extracranial venous system in central nervous system disorders and aging. *BMC Medicine* **2013**, **11:260**