ORIGINAL ARTICLE



Gene-specific facial dysmorphism in Axenfeld-Rieger syndrome caused by FOXC1 and PITX2 variants

Emmanuelle Souzeau¹ | Owen M. Siggs¹ | Francesca Pasutto² | Lachlan S. W. Knight¹ | Luis A. Perez-Jurado^{3,4,5} | Lesley McGregor³ | Shannon Le Blanc³ | Christopher P. Barnett³ | Jan Liebelt³ | Jamie E. Craig¹

¹Department of Ophthalmology, Flinders University, Flinders Medical Centre, Adelaide, South Australia, Australia

²Institute of Human Genetics, Friedrich-Alexander-Universität Erlangen-Nürnberg, Erlangen, Germany

³Paediatric and Reproductive Genetics Unit, Women's and Children's Hospital, Adelaide, South Australia, Australia

⁴South Australia Health and Medical Research Institute, The University of Adelaide, Adelaide, South Australia, Australia

⁵Genetics Unit, Universitat Pompeu Fabra, Hospital del Mar Research Institute (IMIM) and CIBERER, Barcelona, Spain

Correspondence

Dr Emmanuelle Souzeau, Department of Ophthalmology, Flinders University, 1 Flinders Drive, Bedford Park, Adelaide, SA 5042, Australia.

Email: emmanuelle.souzeau@flinders.edu.au

Funding information

Flinders Medical Centre Foundation, Grant/ Award Number: Health Seed Research Grant; Hospital Research Foundation, Grant/Award Number: Early Career Fellowship (ES); National Health and Medical Research Council, Grant/ Award Numbers: Centres of Research Excellence Grant (APP1116360), Practitioner Fellowship (JEC, APP1154824)

1 | INTRODUCTION

Abstract

Axenfeld-Rieger syndrome is a genetic condition characterized by ocular and systemic features and is most commonly caused by variants in the FOXC1 or PITX2 genes. Facial dysmorphism is part of the syndrome but the differences between both genes have never been systematically assessed. Here, 11 facial traits commonly reported in Axenfeld-Rieger syndrome were assessed by five clinical geneticists blinded to the molecular diagnosis. Individuals were drawn from the Australian and New Zealand Registry of Advanced Glaucoma in Australia or recruited through the Genetic and Ophthalmology Unit of l'Azienda Socio-Sanitaria Territoriale Grande Ospedale Metropolitano Niguarda in Italy. Thirty-four individuals from 18 families were included. FOXC1 variants were present in 64.7% of individuals and PITX2 variants in 35.3% of individuals. A thin upper lip (55.9%) and a prominent forehead (41.2%) were common facial features shared between both genes. Hypertelorism/ telecanthus (81.8% vs 25.0%, p = 0.002) and low-set ears (31.8% vs 0.0%, p = 0.036) were significantly more prevalent in individuals with FOXC1 variants compared with PITX2 variants. These findings may assist clinicians in reaching correct clinical and molecular diagnoses, and providing appropriate genetic counseling.

KEYWORDS

Axenfeld-Rieger syndrome, facial dysmorphism, FOXC1, PITX2

Axenfeld-Rieger syndrome (ARS) is an autosomal dominant condition characterized by ocular and systemic features. Ocular features consist of the anterior segment dysgenesis spectrum characterized by developmental abnormalities of the anterior segment of the eye. They

The authors of this manuscript declare that they have no conflict(s) of interest.

include abnormal angle tissue contributing to a high risk of secondary glaucoma, hypoplastic iris, additional pupillary opening (pseudopolycoria), displaced pupil (corectopia), anteriorly displaced Schwalbe's line (posterior embryotoxon), and/or peripheral anterior synechiae (Alward, 2000; Shields et al., 1985). The most commonly reported systemic features include facial dysmorphism, dental and umbilical anomalies, cardiac defects, and hearing impairment (Alward, 2000; Fitch & Kaback, 1978). Deleterious sequence variants and copy number variation of the *FOXC1*

This is an open access article under the terms of the Creative Commons Attribution-NonCommercial License, which permits use, distribution and reproduction in any medium, provided the original work is properly cited and is not used for commercial purposes.

© 2020 The Authors. American Journal of Medical Genetics Part A published by Wiley Periodicals LLC.

(6p25.3, MIM 601090) (Mears et al., 1998; Nishimura et al., 1998) and *PITX2* (4q25, MIM 601542) (Semina et al., 1996) genes have been implicated in ARS, as well as another locus (RIEG2 at 13q14) (Phillips et al., 1996). *FOXC1* and *PITX2* variants explain ~40% of affected individuals (D'Haene et al., 2011; Reis et al., 2012).

Although the ocular manifestations of the condition associated with variation of both genes are similar, the systemic features often vary: individuals with FOXC1 variants are more likely to present with an isolated ocular phenotype or display a range of systemic features among which cardiac defects, hearing loss, and growth delay are the most common. In comparison, *PITX2* variants are strongly associated with the ocular phenotype in combination with dental anomalies (microdontia, hypodontia) and umbilical defects (periumbilical skin, umbilical hernia) (D'Haene et al., 2011; Reis et al., 2012; Souzeau et al., 2017; Strungaru et al., 2007). Minor facial dysmorphism has been identified as part of the ARS spectrum since the initial reports of affected individuals, with characteristic facial features including maxillary hypoplasia with flattening of the midface, hypertelorism, a broad flat nasal root, and a thin upper lip (Alkemade, 1969; Rieger, 1941).

Assessment of dysmorphic features, including facial dysmorphism, plays a major role in the evaluation of genetic syndromes to reach a clinical diagnosis. As such, a number of genetic syndromes have well characterized and recognizable facial features. Although previous studies have reported on some facial features in cohorts of individuals with ARS (Reis et al., 2012; Weisschuh et al., 2006), no study has systematically assessed the prevalence of different facial traits. In this study, we compared facial dysmorphism between individuals with ARS due to *FOXC1* or *PITX2* variants to assess gene-specific differences.

2 | METHODS

2.1 | Subjects

The study was conducted in accordance with the revised Declaration of Helsinki. Ethics approval was obtained from the Southern Adelaide Clinical Human Research Ethics Committee (Australia), l'Azienda Socio-Sanitaria Territoriale Grande Ospedale Metropolitano Niguarda (Italy) and the Friedrich-Alexander University of Erlangen-Nuremberg Ethics Committee (Germany). Individuals were drawn from the Australian and New Zealand Registry of Advanced Glaucoma (ANZRAG) (Souzeau et al., 2012) or recruited through the Genetic and Ophthalmology Unit of l'Azienda Socio-Sanitaria Territoriale Grande Ospedale Metropolitano Niguarda. Informed consent was obtained from all participants or their guardians. Ethnicity was self-reported. Individuals with ASD were tested for variants in the *FOXC1* and *PITX2* genes by sequencing and MLPA as previously described (Siggs et al., 2019; Souzeau et al., 2017).

2.2 | Facial dysmorphology

Clinical photographs (frontal and lateral views of the face) of individuals with ARS were obtained at the time of appointment or provided

TABLE 1Definition of the facial traits

Prominent supraorbital ridges	Greater than average forward and/or lateral protrusion of the supraorbital portion of the frontal bones
High arched eyebrows	Increased height of the central portion of the eyebrow, forming a crescent, semicircular, or inverted U shape
Prominent forehead	Forward prominence of the entire forehead, due to protrusion of the frontal bone
Hypertelorism	Increased distance between the orbits, where the inner canthal distance, the outer canthal distance and interpupillary distance are increased
Telecanthus	Increased distance between the inner canthi with normal interpupillary distance
Broad flat nasal bridge	Increased breadth of the nasal bridge (and with it, the nasal root)
Maxillary hypoplasia	Abnormally small dimension of the maxilla, usually creating a malocclusion or malalignment between the upper and lower teeth or resulting in a deficient amount of projection of the base of the nose and lower midface region
Protruding lower lip	Abnormal configuration of the lower lip such that it is turned outward (i.e., everted), with the inner aspect of the lower lip vermilion (normally opposing the teeth) being visible in a frontal view
Thin upper lip	Reduced width of the skin of the vermilion border region of the upper lip
Short philtrum	Apparently decreased distance between nasal base and midline upper lip vermilion border
Low-set ears	Upper insertion of the ear to the scalp below an imaginary horizontal line drawn between the inner canthi of the eye and extending posteriorly to the ear

directly by the participants. The clinical photographs were reviewed independently by a panel of 5 clinical geneticists experienced in dysmorphology, blinded to the molecular diagnosis of the participants. The assessment of the facial traits was subjective and therefore the presence of the facial traits was considered to be dependent on the consensus of at least 4 of the 5 geneticists. The presence or absence of 11 facial traits commonly reported in ARS were recorded for each participant including: prominent supraorbital ridges, high arched eyebrows, prominent forehead, hypertelorism, telecanthus, broad flat nasal bridge, maxillary hypoplasia, protruding lower lip, thin upper lip, short philtrum and low-set ears. The facial traits were defined according to the Human Phenotype Ontology (Köhler et al., 2019) and the Bedside Dysmorphologist (Reardon, 2015) (Table 1). Due to the subjective nature of the assessment, hypertelorism and telecanthus were combined together for analysis purposes.

2.3 | Face averaging

Images from individuals with FOXC1 or PITX2 variants were combined into a single consensus image using the dlib and OpenCV packages in WILEY-medical genetics

Python (https://github.com/leoneckert/facemash-workshop). Each image was subject to facial detection and landmark annotation, followed by scaling and alignment, with all images for each gene overlaid to create an "average" face image. Separate consensus images were generated for each gene for probands only (using the youngest photograph in each family) and for all individuals.

2.4 | Statistics

PASW Statistics, Rel. 18.0.1.2009 (SPSS Inc., Chicago, IL) was used for statistical analyses. Data are presented as mean \pm *SD*. Fisher's exact test was used to assess differences in categorical data. Mann-Whitney *U* test and Median test were used to assess differences in mean and median respectively.

3 | RESULTS

Thirty-four individuals from 18 families were included. The mean age at recruitment was 29.6 \pm 19.5 years and all individuals were Caucasian, apart from one who had a mixed Caucasian/Asian ethnicity (Individual 5). FOXC1 variants were present in 64.7% (22/34) individuals or 72.2% (13/18) families and *PITX2* variants in 35.3% (12/34) individuals or 27.8% (5/18) families. There were no differences in sex or age between individuals with *FOXC1* vs *PITX2* variants (Table 2). The ocular and systemic features that support the findings of this study are available in Supplementary Table 1.

The prevalence of the different facial traits in individuals with *FOXC1* or *PITX2* variants is summarized in Table 3. The average number of facial traits for the whole cohort was 2.71 ± 1.40 (range 0–5). The most common features in the whole cohort seen in over a third of individuals were telecanthus/hypertelorism, (61.8%), a thin upper lip (55.9%), and a prominent forehead (41.2%).

Individuals with *FOXC1* variants had an average of 2.86 ± 1.52 facial features (range 0–5) compared with 2.42 ± 1.16 (range 0–4) for individuals with *PITX2* variants (p = 0.309). There was no differences in the number of facial features between individuals who had sequence variants ($n = 2.81 \pm 1.41$) and those with copy number variations ($n = 2.29 \pm 1.38$, p = 0.452). The most common traits in *FOXC1* were a telecanthus/hypertelorism (81.2%), a thin upper lip (45.5%)

and a prominent forehead (36.4%). In comparison, the most common traits in *PITX2* were a thin upper lip (75.0%), a prominent forehead (50.0%) and prominent supraorbital ridges (33.3%). Hypertelorism/ telecanthus and low-set ears were significantly more prevalent in individuals with *FOXC1* variants compared with *PITX2* variants. Although not significantly different, a thin upper lip was more common in individuals with *PITX2* (75.0%) compared to *FOXC1* (45.5%) and maxillary hypoplasia was only present among individuals with *FOXC1* variants (27.3%). Additionally, geneticists could comment on the presence of other potential facial traits and the presence of hooded eyelids or ptosis was suggested in some individuals. However, these traits cannot be formerly assessed on clinical photographs and would need to be assessed in person to investigate potential differences between both groups.

In order to reduce potential bias related to familial facial features unrelated to the *FOXC1* or *PITX2* variants, the assessed facial traits were further analyzed in probands only from 18 families, and was done using individuals with photographs taken at the youngest age within each family. The analysis included 13 individuals with *FOXC1* and 5 with *PITX2* variants. There were no differences in sex or age between individuals with *FOXC1* vs *PITX2* variants (Table 2). Hypertelorism/telecanthus was still significantly more prevalent in individuals with *FOXC1* variants compared with *PITX2* variants while low-set ears was not (Table 3).

In order to generate a consensus facial image for each genotype, face averaging was performed on photographs of individuals with *FOXC1* or *PITX2* variants (Figure 1). An increased distance between the medial orbital canthi (telecanthus) was subjectively apparent in average images of the *FOXC1* group, both using all individuals, and in probands alone.

Additionally, we assessed the prevalence of other systemic features in individuals with *FOXC1* or *PITX2* variants (Supplementary Table 2). Individuals with *FOXC1* variants were more likely to have no other systemic features compared with individuals with *PITX2* variants (p = 0.013). Dental and umbilical anomalies were more prevalent in individuals with *PITX2* variants compared with *FOXC1* variants (p < 0.001) whereas hearing loss was more prevalent in individuals with *FOXC1* variants compared with *PITX2* variants (p = 0.036).

4 | DISCUSSION

Facial dysmorphology, as part of a systematic medical examination and in combination with a complete family history, can assist clinicians

TABLE 2Demographic details of the entire cohort and probands only

	All individuals	All individuals				Probands			
	Total N (%)	FOXC1 N (%)	PITX2 N (%)	p value	Total N (%)	FOXC1 N (%)	PITX2 N (%)	p value	
Sex (male)	16/34 (47.1)	11/22 (50.0)	5/12 (41.7)	0.729	11/18 (61.1)	9/13 (69.2)	2/5 (40.0)	0.326	
Ethnicity (Caucasian)	33/34 (97.1)	21/22 (95.5)	12/12 (100.0)	1.000	17/18 (94.4)	12/13 (92.3)	5/5 (100.0)	1.000	
Age when photographed (years)									
Mean	29.6 ± 19.5	27.3 ± 21.6	33.8 ± 14.6	0.231	19.9 ± 18.1	18.3 ± 20.0	24.2 ± 12.4	0.289	
Median	32.0	24.5	36.0	0.720	11.5	7.0	22.0	0.294	
Range	1-70	1-70	7-56		1-60	1-60	7-39		

TABLE 3 Prevalence of facial traits in all individuals and probands only with FOXC1 or PITX2 variants

	All individuals			Probands				
Facial trait	Total N (%)	FOXC1 N (%)	PITX2 N (%)	p value	Total N (%)	FOXC1 N (%)	PITX2 N (%)	p value
Prominent supraorbital ridges	10/34 (29.4)	6/22 (27.3)	4/12 (33.3)	0.714	6/18 (33.3)	5/13 (38.5)	1/5 (20.0)	0.615
High arched eyebrows	4/34 (11.8)	1/22 (4.5)	3/12 (25.0)	0.115	1/18 (5.6)	1/13 (7.7)	0/5 (0.0)	1.000
Prominent forehead	14/34 (41.2)	8/22 (36.4)	6/12 (50.0)	0.487	8/18 (44.4)	5/13 (38.5)	3/5 (60.0)	0.608
Hypertelorism/Telecanthus	21/34 (61.8)	18/22 (81.8)	3/12 (25.0)	0.002	12/18 (66.7)	12/13 (92.3)	0/5 (0.0)	0.001
Broad flat nasal bridge	3/34 (8.8)	3/22 (13.6)	0/12 (0.0)	0.537	2/18 (11.1)	2/13 (15.4)	0/5 (0.0)	1.000
Maxillary hypoplasia	6/34 (17.6)	6/22 (27.3)	0/12 (0.0)	0.069	4/18 (22.2)	4/13 (30.8)	0/5 (0.0)	0.278
Protruding lower lip	3/34 (8.8)	1/22 (4.5)	2/12 (16.7)	0.279	3/18 (16.7)	1/13 (7.7)	2/5 (40.0)	0.172
Thin upper lip	19/34 (55.9)	10/22 (45.5)	9/12 (75.0)	0.152	10/18 (55.6)	6/13 (46.2)	4/5 (80.0)	0.314
Short philtrum	4/34 (11.8)	2/22 (9.1)	2/12 (16.7)	0.602	3/18 (16.7)	2/13 (15.4)	1/5 (20.0)	1.000
Low-set ears	7/34 (20.6)	7/22 (31.8)	0/12 (0.0)	0.036	3/18 (16.7)	3/13 (23.1)	0/5 (0.0)	0.522

Note: Fisher's exact test was used to assess differences between both genes.



n = 22 (11M, 11F) mean age 27.3y

probands only



n = 13 (9M, 4F) mean age 18.3y





n = 12 (5M, 7F) mean age 33.8y

probands only



n = 5 (2M, 3F) mean age 24.2y

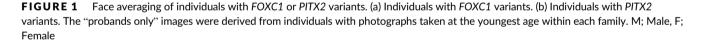

in reaching a proper clinical diagnosis. Although the presence of systemic features can facilitate differentiation between *FOXC1*- or *PITX2*-associated ARS (Souzeau et al., 2017), symptoms such as dental anomalies, hearing loss or growth delay may not manifest before an older age. Therefore, differences in facial dysmorphism may facilitate this differentiation prior to molecular testing. To the best of our knowledge, this is the first study to systematically assess the prevalence of facial features in individuals with *FOXC1* and *PITX2* variants, including whether there are any significant differences between both groups of individuals. Early descriptions of individuals with ARS have reported facial dysmorphism as a common feature (Alkemade, 1969; Rieger, 1941). However, studies following the identification of the *FOXC1* and *PITX2* genes have seldom reported on the facial appearance of affected individuals. Hypertelorism, maxillary hypoplasia and a broad nasal bridge seem to be the most commonly reported traits in

FOXC1-associated ARS across different populations (D'Haene et al., 2011; Kawase et al., 2001; Kim et al., 2013; Micheal et al., 2016; Weisschuh et al., 2006), whereas maxillary hypoplasia and a thin upper lip are often reported in *PITX2*-associated ARS (D'Haene et al., 2011; Reis et al., 2012; Weisschuh et al., 2006). No study has systematically assessed affected individuals for the presence or absence of facial traits. In this study, 11 facial traits were assessed by five clinical geneticists for their presence or absence in a cohort of 34 individuals with ARS and a molecular diagnosis. Individuals with *FOXC1*-associated ARS were more likely to have hypertelorism/telecanthus and low-set ears compared to individuals with *PITX2*-associated ARS. Although not significant, maxillary hypoplasia was more prevalent in individuals with *FOXC1* variants and a thin upper lip was more prevalent in individuals with *PITX2* variants. These findings are consistent with previous isolated reports of facial

438 WILEY medical genetics

dysmorphism in *FOXC1*- or *PITX2*-associated ARS (D'Haene et al., 2011; Kawase et al., 2001; Kim et al., 2013; Reis et al., 2012).

Additionally, we analyzed the data including only one individual per family to account for facial traits that may be common between members of the same family. This analysis was done using the youngest individual in each family to support clinical diagnosis at the youngest possible age. Hypertelorism/telecanthus remained significantly more prevalent in individuals with *FOXC1* variants compared with *PITX2* variants. The presence of low-set ears was still more common in individuals with *FOXC1* variants but was not significantly different, potentially due to the smaller size of the cohort.

We previously reported that individuals with *FOXC1* variants are more likely to have no other systemic features than individuals with *PITX2* variants (Souzeau et al., 2017). Dental and umbilical anomalies are more commonly seen with *PITX2* variants whereas hearing loss is more commonly reported with *FOXC1* variants. These findings were confirmed in this cohort. Although the prevalence of heart defects was not significantly different between individuals with *FOXC1* and *PITX2* variants, *FOXC1* variants were associated with congenital heart defects whereas *PITX2* variants were associated with arrhythmogenesis. Testing for both genes is often performed for patients with ARS.Nevertheless differences in facial dysmorphism or systemic features can guide the prioritization of gene testing and the analysis of genetic results in the context of a well-characterized phenotype.

The phenotypic differences in craniofacial morphology that we observed might be related to the underlying developmental mechanisms regulated by *PITX2* and *FOXC1*. PITX2 protein plays a critical role in early development of structures in the front part of the eye, as well as the pituitary cells, teeth, heart, and abdominal organs (Franco et al., 2014). FOXC1 protein is a transcriptional partner of GLI2 highly expressed in undifferentiated mesenchyme and is thought to play a regulator role in chondrogenesis, initiating the ossification of cranial base bones important for craniofacial morphogenesis (Mya et al., 2018; Yoshida et al., 2015).

Limitations of this study included a small sample size with the majority of individuals of European ancestry. Additional studies will be needed to reproduce these findings in individuals of non-European ancestry. A subjective assessment of the facial traits was conducted to mimic the assessment that would be performed by geneticists in a real life clinic. Each trait was assessed by five experienced geneticists with consensus to be reached among four of them to address the subjective approach. ARS being a rare condition, we used clinical photographs to increase the cohort size. However, clinical photographs are not all to scale, therefore specific measurements for the different traits were not practicable. Additionally, skull X-rays would be needed to confirm the presence of hypertelorism which corresponds to an increased distance between the orbital cavities. Finally, facial traits change with age in some genetic syndromes and can become more or less characteristic as the individual grows. Our cohort was too small to analyze age-related changes and it remains to be seen whether the facial traits in FOXC1- or PITX2-associated ARS change with age.

In summary, our findings reveal a genotype-phenotype correlation within the spectrum of ARS-associated facial dysmorphism. These findings have implications for assessing affected individuals to reach clinical and molecular diagnoses, and for genetic counseling.

ACKNOWLEDGMENTS

This project was supported by the Australian National Health and Medical Research Council (NHMRC) Centres of Research Excellence Grant (APP1116360) and the Flinders Foundation Health Seed Research Grant. Jamie E Craig is an NHMRC Practitioner Fellow (APP1154824) and Emmanuelle Souzeau has an Early Career Fellowship from the Hospital Research Foundation.

AUTHOR CONTRIBUTIONS

Emmanuelle Souzeau: Conception and design, acquisition of data, analysis and interpretation of data, drafting the manuscript.

Owen M Siggs: Conception and design, analysis and interpretation of data, critically revised the manuscript.

Francesca Pasutto: Acquisition of data, critically revised the manuscript.

Lachlan SW Knight: Acquisition of data, analysis and interpretation of data, critically revised the manuscript.

Luis A Perez-Jurado: Analysis and interpretation of data, critically revised the manuscript.

Lesley McGregor: Analysis and interpretation of data, critically revised the manuscript.

Shannon Le Blanc: Analysis and interpretation of data, critically revised the manuscript.

Christopher P Barnett: Analysis and interpretation of data, critically revised the manuscript.

Jan Liebelt: Conception and design, analysis and interpretation of data, critically revised the manuscript.

Jamie E Craig: Conception and design, critically revised the manuscript.

DATA AVAILABILITY STATEMENT

The ocular and systemic features that support the findings of this study are available in Supplementary Table 1.

ORCID

Emmanuelle Souzeau D https://orcid.org/0000-0002-2015-6577 Francesca Pasutto D https://orcid.org/0000-0002-0026-5362

REFERENCES

- Alkemade, P. (1969). Dysgenesis mesodermalis of the iris and the cornea. Assen, The Netherlands: Van Gorcum.
- Alward, W. L. (2000). Axenfeld-Rieger syndrome in the age of molecular genetics. American Journal of Ophthalmology, 130(1), 107–115.

D'Haene, B., Meire, F., Claerhout, I., Kroes, H. Y., Plomp, A., Arens, Y. H., ... De Baere, E. (2011). Expanding the spectrum of FOXC1 and PITX2 mutations and copy number changes in patients with anterior segment malformations. *Investigative Ophthalmology & Visual Science*, 52(1), 324–333.

- Fitch, N., & Kaback, M. (1978). The Axenfeld syndrome and the Rieger syndrome. Journal of Medical Genetics, 15(1), 30–34.
- Franco, D., Christoffels, V. M., & Campione, M. (2014). Homeobox transcription factor Pitx2: The rise of an asymmetry gene in cardiogenesis and arrhythmogenesis. *Trends in Cardiovascular Medicine*, 24(1), 23–31.

- Kawase, C., Kawase, K., Taniguchi, T., Sugiyama, K., Yamamoto, T., Kitazawa, Y., ... Sheffield, V. C. (2001). Screening for mutations of Axenfeld-Rieger syndrome caused by FOXC1 gene in Japanese patients. *Journal of Glaucoma*, 10(6), 477–482.
- Kim, G. N., Ki, C. S., Seo, S. W., Yoo, J. M., Han, Y. S., Chung, I. Y., ... Kim, S. J. (2013). A novel forkhead box C1 gene mutation in a Korean family with Axenfeld-Rieger syndrome. *Molecular Vision*, 19, 935–943.
- Köhler, S., Carmody, L., Vasilevsky, N., Jacobsen, J. O. B., Danis, D., Gourdine, J. P., ... Robinson, P. N. (2019). Expansion of the human phenotype ontology (HPO) knowledge base and resources. *Nucleic Acids Research*, 47(D1), D1018–d27.
- Mears, A. J., Jordan, T., Mirzayans, F., Dubois, S., Kume, T., Parlee, M., ... Walter, M. A. (1998). Mutations of the forkhead/winged-helix gene, FKHL7, in patients with Axenfeld-Rieger anomaly. *American Journal of Human Genetics*, 63(5), 1316–1328.
- Micheal, S., Siddiqui, S. N., Zafar, S. N., Villanueva-Mendoza, C., Cortes-Gonzalez, V., Khan, M. I., & den Hollander, A. I. (2016). A novel homozygous mutation in FOXC1 causes Axenfeld Rieger syndrome with congenital glaucoma. *PLoS One*, 11(7), e0160016.
- Mya, N., Furutera, T., Okuhara, S., Kume, T., Takechi, M., & Iseki, S. (2018). Transcription factor Foxc1 is involved in anterior part of cranial base formation. *Congenital Anomalies*, 58(5), 158–166.
- Nishimura, D. Y., Swiderski, R. E., Alward, W. L., Searby, C. C., Patil, S. R., Bennet, S. R., ... Sheffield, V. C. (1998). The forkhead transcription factor gene FKHL7 is responsible for glaucoma phenotypes which map to 6p25. *Nature Genetics*, 19(2), 140–147.
- Phillips, J. C., del Bono, E. A., Haines, J. L., Pralea, A. M., Cohen, J. S., Greff, L. J., & Wiggs, J. L. (1996). A second locus for Rieger syndrome maps to chromosome 13q14. *American Journal of Human Genetics*, 59 (3), 613–619.
- Reardon, W. (2015). *The bedside dysmorphologist* (2nd ed.). Oxford, England: Oxford University Press.
- Reis, L. M., Tyler, R. C., Volkmann Kloss, B. A., Schilter, K. F., Levin, A. V., Lowry, R. B., ... Semina, E. V. (2012). PITX2 and FOXC1 spectrum of mutations in ocular syndromes. *European Journal of Human Genetics*, 20(12), 1224–1233.
- Rieger, H. (1941). Erhfragen in der Augenheilkunde. Albrecht von Graefes Archive for Clinical and Experimental Ophthalmology, 143, 277–299.
- Semina, E. V., Reiter, R., Leysens, N. J., Alward, W. L., Small, K. W., Datson, N. A., ... Murray, J. C. (1996). Cloning and characterization of a novel bicoid-related homeobox transcription factor gene, RIEG, involved in Rieger syndrome. *Nature Genetics*, 14(4), 392–399.

- Shields, M. B., Buckley, E., Klintworth, G. K., & Thresher, R. (1985). Axenfeld-Rieger syndrome. A spectrum of developmental disorders. Survey of Ophthalmology, 29(6), 387–409.
- Siggs, O. M., Souzeau, E., Pasutto, F., Dubowsky, A., Smith, J. E. H., Taranath, D., ... Craig, J. E. (2019). Prevalence of FOXC1 variants in individuals with a suspected diagnosis of primary congenital glaucoma. *JAMA Ophthalmology*, 137(4), 348–355.
- Souzeau, E., Goldberg, I., Healey, P. R., Mills, R. A., Landers, J., Graham, S. L., ... Craig, J. E. (2012). Australian and New Zealand registry of advanced glaucoma: Methodology and recruitment. *Clinical & Experimental Ophthalmology*, 40(6), 569–575.
- Souzeau, E., Siggs, O. M., Zhou, T., Galanopoulos, A., Hodson, T., Taranath, D., ... Craig, J. E. (2017). Glaucoma spectrum and age-related prevalence of individuals with FOXC1 and PITX2 variants. *European Journal of Human Genetics*, 25(7), 839–847.
- Strungaru, M. H., Dinu, I., & Walter, M. A. (2007). Genotype-phenotype correlations in Axenfeld-Rieger malformation and glaucoma patients with FOXC1 and PITX2 mutations. *Investigative Ophthalmology & Visual Science*, 48(1), 228–237.
- Weisschuh, N., Dressler, P., Schuettauf, F., Wolf, C., Wissinger, B., & Gramer, E. (2006). Novel mutations of FOXC1 and PITX2 in patients with Axenfeld-Rieger malformations. *Investigative Ophthalmology & Visual Science*, 47(9), 3846–3852.
- Yoshida, M., Hata, K., Takashima, R., Ono, K., Nakamura, E., Takahata, Y., ... Yoneda, T. (2015). The transcription factor Foxc1 is necessary for Ihh-Gli2-regulated endochondral ossification. *Nature Communications*, *6*, 6653.

SUPPORTING INFORMATION

Additional supporting information may be found online in the Supporting Information section at the end of this article.

How to cite this article: Souzeau E, Siggs OM, Pasutto F, et al. Gene-specific facial dysmorphism in Axenfeld-Rieger syndrome caused by FOXC1 and PITX2 variants. Am J Med Genet Part A. 2021;185A:434–439. <u>https://doi.org/10.1002/</u> ajmg.a.61982