



Case Report Chimeric Anterolateral Thigh Flap in Skull Base Reconstruction: A Case-Based Update and Literature Review

Anna Maria Auricchio ¹, Edoardo Mazzucchi ^{1,2,*}, Alessandro Rapisarda ¹, Giovanni Sabatino ^{1,2}, Giuseppe Maria Della Pepa ¹, Giuseppe Visconti ³, Marzia Salgarello ³, Alessandro Olivi ¹ and Giuseppe La Rocca ^{1,2}

- ¹ Institute of Neurosurgery, Fondazione Policlinico Universitario A. Gemelli IRCCS, Catholic University, 00168 Rome, Italy; anna.maria90a@libero.it (A.M.A.); alerapi91@gmail.com (A.R.); giovanni.sabatino@materolbia.com (G.S.); gdellapepa@hotmail.com (G.M.D.P.); alessandro.olivi@unicatt.it (A.O.); giuseppe.larocca@materolbia.com (G.L.R.)
- ² Department of Neurosurgery, Mater Olbia Hospital, 07026 Olbia, Italy
- ³ UOC Chirurgia Plastica, Dipartimento Salute della Donna, del Bambino e di Sanità Pubblica, Fondazione Policlinico Universitario A. Gemelli IRCCS, 00168 Rome, Italy; giuseppe.visconti@policlinicogemelli.it (G.V.); marzia.salgarello@unicatt.it (M.S.)
- Correspondence: edoardo.mazzucchi@gmail.com



Citation: Auricchio, A.M.; Mazzucchi, E.; Rapisarda, A.; Sabatino, G.; Della Pepa, G.M.; Visconti, G.; Salgarello, M.; Olivi, A.; La Rocca, G. Chimeric Anterolateral Thigh Flap in Skull Base Reconstruction: A Case-Based Update and Literature Review. *Brain Sci.* 2021, *11*, 1076. https://doi.org/ 10.3390/brainsci11081076

Academic Editor: Christopher Nimsky

Received: 5 July 2021 Accepted: 16 August 2021 Published: 17 August 2021

Publisher's Note: MDPI stays neutral with regard to jurisdictional claims in published maps and institutional affiliations.



Copyright: © 2021 by the authors. Licensee MDPI, Basel, Switzerland. This article is an open access article distributed under the terms and conditions of the Creative Commons Attribution (CC BY) license (https:// creativecommons.org/licenses/by/ 4.0/). Abstract: Oncologic and traumatic neurosurgery may have to cope with the issue of skull base defects, which are associated with increased risk of meningitis, epidural abscess and cerebro-spinal fluid (CSF) leak. The aim of skull base reconstruction is to repair the dural exposure and to separate the intracranial contents from the nonsterile sino-nasal cavities and extracranial space. Currently, many different surgical techniques have been described, and one of the most performed is the use free flap. In the present paper we performed a case-based update and literature review of the use of chimeric anterolateral thigh free flap harvested from rectus femoris, reporting the case of a 68-year-old man with recurrent spheno-ethmoidalis plane meningioma.

Keywords: skull base reconstruction; chimeric free flap; anterolateral thigh flap; skull defects

1. Introduction

Skull base defects are frequent in oncologic and traumatic neurosurgery. The main goal of reconstructive techniques is to avoid complications such as epidural abscess, meningitis and cerebro-spinal fluid (CSF) leak. Various reconstructive options are available. The entity of soft tissue loss and complexity of defect may influence the versatility and availability of free tissue transfer to optimize reconstruction. Hence, there are several reconstructive choices including local cutaneous flaps, pedicled fasciocutaneous flaps and microsurgical free flaps, such as the anterolateral thigh (ALT), radial forearm (RF), fibula, latissimus dorsi and the fascia lata free flap [1–11]. In the case of large and complex defects, the use of local and pedicled flap could be inapplicable because of limited soft tissue availability and scarcely versatile design. Moreover, repairs of skin defects commonly involve craniofacial district and superficial tissues of the head and the neck [6,12,13]. We report a case of a planum spheno-ethmoidalis reconstruction with chimeric musculocutaneous rectus femoris ALT free flap.

2. Case Report

A 68-year-old man came to our attention in September 2017 for epidural empyema after skull base meningioma removal.

His clinical history started in 2012 with headaches, visual disturbances and behavior's changes. MRI documented a spheno-ethmoidal lesion with a homogeneous contrast enhancement and with involvement of right anterior skull base (Figure 1). The patient underwent right subfrontal craniotomy with tumor resection. A post-operative MRI showed the apparently complete excision of lesion (Figure 2). Histopathology confirmed the radiological suspicion of meningioma (WHO I). The patient was discharged without complications.

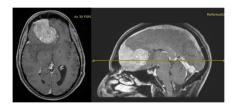

Figure 1. Pre-operative brain MRI showing the anterior cranial fossa meningioma with perilesional oedema.

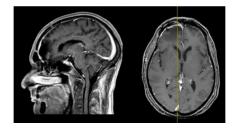

Figure 2. Post-operative brain MRI T1-weighted with contrast images showing the complete removal of the anterior cranial fossa meningioma.

In 2016 the mass recurred (Figure 3), and a subtotal resection was obtained with removal of superior and middle nasal turbinates and spheno-ethmoidalis planum that was replaced with a titanium mesh. Histopathological exam revealed an atypical meningioma (grade II, WHO 2016). The patient then underwent hypofractionated radiotherapy (30 Gy) for the residual tumor.

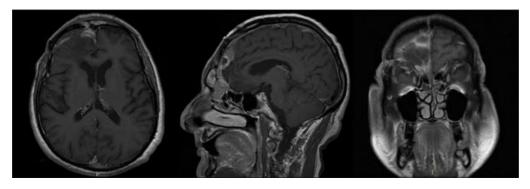

Figure 3. First recurrence of the lesion involving the cribriform plate (T1-weighted with contrast).

In September 2017, the patient came to our attention with frontal headache, pyorrhea, right eye swelling, fever and general weakness. The MRI documented the recurrence of the tumor and an evident epidural empyema (Figure 4). We performed tumor resection and revision of the surgical cavity; the titanium mesh was replaced with autologous fascia lata. Frontal operculum was definitively removed.

The CT scan showed removal of tumor and empyema and the appearance of pneumocephalus (Figure 5). A few days later and after antibiotic therapy, we performed a combined right frontal craniotomic and transsphenoidal endoscopic rescue procedure with fascia lata to seal off the cranial base from nose cavity. The post-operative CT scan showed the persistence of pneumocephalus with mass effect. Six days later, we performed a new intervention in collaboration with plastic surgeons: a chimeric perforator anterolateral thigh (ALT) free flap including a superficial monitor skin paddle and a portion of rectus femoris muscle was used to close the spheno-ethmoidalis defect (Figures 6 and 7). The post-operative MRI showed the resolution of the pneumocephalus, and the patient was discharged with no neurological symptoms.

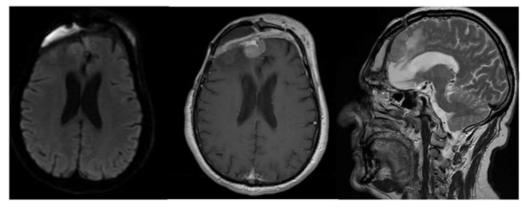

Figure 4. Brain MRI with evidence of a right frontal epidural empyema and meningioma recurrence (left, DWI; center, T1-weighted with contrast; right, T2-weighted).

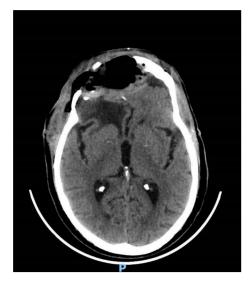

Figure 5. CT head scan showing evacuation of the empyema and post-operative pneumocephalus.

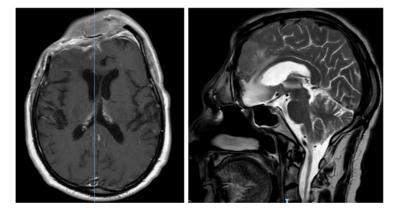

Figure 6. Post-operative brain MRI after evacuation of the epidural empyema, cranial bone flap removal and reconstruction by means of anterolateral thigh flap.

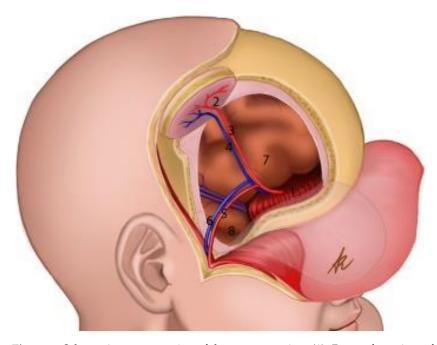

Figure 7. Schematic representation of the reconstruction. (1): Rectus femoris graft reconstructing the anterior cranial fossa; (2): adipocutaneous thigh paddle as the "skin island" of the chimeric flap; (3,4): arterial db-LCFA musculocutaneous (vastus lateralis muscle) perforator of the chimeric flap; (5,6): parietal branch of Superficial Temporal Artery (STA) and its comitantes veins; (7): frontal lobe; (8): temporal lobe.

3. Surgical Technique

Neurosurgical team reopened the bicoronal incision and removed the fascia lata graft in order to prepare the recipient site. Parietal branches of superficial temporal vessels were dissected free to be used as recipients for microvascular end-to-end arterial anastomosis and venous anastomosis, taking care to spare the frontal branches in order to avoid the risk of devascularization of the frontal radiated scalp flap. The plastic surgeon contemporarily performed an incision along the lateral portion of rectus femoris muscle, and the descending branch of the lateral circumflex femoral artery (db-LCFA) perforators was explored in the suprafascial plane. In order to avoid donor-site complication due to previous fascia lata graft harvest, two muscular branches of db-LCFA distally and supplying the middle third of rectus femoris muscle were traced. The adipocutaneous flap was harvested with a 0.7 mm db-LCFA musculocutaneous perforator, 1 cm laterally to the explorative incision and downstream to two muscular branches for rectus femoris: a 5–12 cm rectus femoris muscle chimeric component was harvested.

The pedicle was placed on right frontal bone and dura, and the muscle chimeric component was used to fill the nasocranial communication by means of bone and dural anchoring stiches. The monitor skin island was located at the right emicoronal suture, allowing a tension-free scalp closure and reducing compression on the flap pedicle. Between superficial temporal vessels and vessels of the flap pedicle, we found only a minor discrepancy of caliber, which was not a significant hindrance for micro-anastomosis. The skin paddle size was 4–8 cm, and the pedicle length after the muscle branch to the rectus femoris muscle was 13 cm. The donor site was then closed primarily without undermining. The reconstruction with the chimeric ALT perforator flap with skin paddle and muscle component allowed the separation of the anterior skull base and the nasal fossa with muscle, using the skin paddle as an external on sight area for monitoring the vitality of the graft.

The patient was discharged without new complications. No functional limitation nor significant discomfort was related to sacrifice of rectus femoris muscle. The resolution of the pneumocephalus was confirmed by post-operative MRI (Figure 6). The patient was

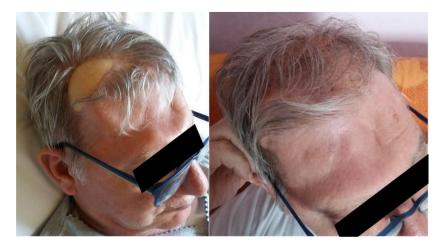

satisfied with the functional outcome, and he accepted the aesthetical facial appearance (Figure 8).

Figure 8. Facial appearance of the patient after surgery. The skin paddle is still recognizable, although easily covered by the hair of the patient.

4. Discussion and Literature Review

Skull base reconstruction after demolitive surgery may be the most delicate phase of the surgical workflow. Many technical options are available. We found chimeric ALT free flap a good solution for a very complicated case of recurrent meningioma. Here, we provide a summary of strengths and weaknesses of this technique to help neurosurgeons that will have to cope with similar clinical situation.

A chimeric flap consists of multiple otherwise independent flaps that each have an independent vascular supply, with all pedicles linked to a common source vessel [14]. In our case, the chimeric ALT free flap chosen was based on the db-LCFA musculocutaneous perforator with a portion of the rectus femoris muscle flap receiving vascular supply from two muscle branches of the db-LCFA. A CT angiography of the lower limb was not performed before this surgical intervention. This radiological exam could be useful for anticipating the vascular anatomy of the donor site. The vastus lateralis muscle was compromised for previous surgeries with fascia lata harvesting. Moreover, scars in both legs represented a source of complexity in obtaining a vital flap; the same difficulty was found in dissecting the reopened surgical cavity and in performing effective anastomosis. However, the result was aesthetically and functionally accepted by the patient. The skin paddle allowed the surgeon to monitor flap viability and reduce tension at closure.

The chimeric ALT free flap is a strategical solution with low risk of necrosis, infection and flap failure [15] in delicate cases of injured skin with circumstances where other type of flaps can fail: history of infection, radiation therapy, multiple prior surgeries or loss of soft tissue and bone.

In 1984, Song described the ALT flap, more appropriately named lateral femoral circumflex artery perforator flap, as the more applicable flap for head and neck reconstruction [16,17]. Usually the pedicled flap and other free flaps such as the free omentum flap with skin graft [18], groin flap, latissimus dorsi muscle or musculocutaneous flap/rib perforator [19], radial forearm flap [8,10] and rectus abdominis flap are suitable for small and medium skull defects [20]. However, there are some examples of chimeric ALT free flap of vastus lateralis, such as in craniofacial and plastic surgery for huge maxillary defects, for the reconstruction of oral cavity and neck [6,12,13,21–23]. Zaretski in 2006 [24] described a case series of neck and head defects reconstruction with a chimeric ALT, without mentioning the use of this technique in skull base defects. The classification of chimeric ALT free flap considers different femoral anterolateral double island flaps divided into three types: trunk type (type I), in which the perforators of two flaps originated in the descending branch and the transverse branch of the lateral femoral circumflex artery; branch type (type II), in

which both the perforators originated in the descending branch or the transverse branch of the lateral femoral circumflex artery; and bifurcation type (type III), in which two perforators originated in the bifurcation of one perforator that originated in the descending branch or the transverse branch of the lateral femoral circumflex artery [17]. Furthermore, concerning the proper neurocranial defects, a good differentiation of regions to be reconstructed can predict the complexity and the risks of postprocedural complications. Herein, most authors classify skull base defects on which of the three cranial fossae are involved [25,26], distinguishing the defects for the anterior (Region I), middle (Region II) and posterior (Region III) fossa. In oncological neurosurgery, when less invasive approaches are not possible [27], the most common flaps used in skull base reconstruction are pedicled ones, while the pericranial and temporoparietal fascia flaps are commonly applied as dural reinforcements [2,28]. Some authors proposed a reconstruction of composite defect of bone and soft tissues with a combined latissimus dorsi and serratus anterior and rib free flap [8,19]. Recent data demonstrate high complication rates for regional pedicled flaps such as the pectoralis major, trapezius and latissimus dorsi muscle and myocutaneous flaps [8,10,29]. Hence, they are infrequently used, although they may still be necessary in patients who are not good candidates for a free flap procedure [2]. The microvascular free flap is mostly applied for large areas of defects since it guarantees more abundant skin substitute than local and regional flap [30]. Hence, the ALT flap has an added advantage of including the fascia lata as a robust and vascularized dural replacement that is effective in preventing leakage of cerebrospinal fluid [31]. Present literature reports few similar neurosurgical cases (Table 1). Cherubino et al. [32] analyzed seven cases with an ALT reconstruction by septocutaneous flap in two cases and musculocutaneous flap in five cases. Only one case of flap failure was described with venous congestion and complete necrosis. Parkes et al. [33] described orbital lesions involving either anterior skull base and maxillofacial district. We only extrapolated orbital lesions and considered the chimeric ALT flap and rectus femoris flap, observing a very low rate of complications. Lo et al. [34] discussed the case of ALT free flap reconstruction with a de-epithelialized skin paddle in a patients affected from meningioma, with no atrophy of tissue at ten months of survival. Posch et al. [35] report 11 cases, 4 of which were skull base tumors. The rate of complication was very low, with a hematoma and an artery occlusion that occurred within three hours from surgery, with uneventful outcome. Hanasono et al. [30] was one of the first authors describing ALT free flap reconstruction in the head and neck district. We selected 31 cases of neurocranial regions and found some complications such as CSF leak, infection and wound dehiscence and seroma. Yano et al. [36] described three cases treated with chimeric ALT flap without complications. On the other hand, Zhao et al. [37] documented the flap failure in a traumatic scalp injury 6 weeks after surgery and performed a rescue procedure based on retrograde blood flow of contralateral superficial temporal artery. Park et al. [38] considered reconstruction of the cranial profile after traumatic injury with a chimeric ALT flap with no complications by using facial artery and vein in anastomosis. Llorente et al. [39] described the use of different free flaps in skull base, including the chimeric ALT flap; the rate of complication for each type of flap and which kind of defect was repaired with chimeric ALT flap was not reported.

Pros

- High rate of good results, with relatively low risk of complications as necrosis and infection;
- Adaptable to large cranial defects;
- Additional skin is not necessary;
- Adequate thickness;
- Good microvascular anastomosis;
- Low risk of donor site morbidity [5,15,40,41];
- The well-vascularized fascia components of ALT flaps can be used to seal dural defects and avoid refractory infections in the donor site;

- The plasticity of the flap: it can be harvested as thinned skin and as a fasciocutaneous, myocutaneous or chimeric flap in order to provide the necessary volume in restoring the natural scalp edge [24].

Cons

- The difficulty in harvesting represents the most important limitation in its choice [4].

Table 1. Literature review of chimeric ALT free flap in neurosurgical procedures.	
--	--

Author	Type of Chimeric ALT Flap (Number of Cases)	Cause of Cranial Defect (Number of Cases)	Neurocranial Defect (Number of Cases)	Complication (Number of Cases)
Present case	Rectus femoris and fascia lata (1)	Atypical meningioma (1)	Sphenoidal planum (1)	-
Cherubino et al. (2017) [32]	Vastus lateralis and rectus femoris (7), with septocutaneous vessels (2) and muscolocutaneous vessels (5)	Squamocellar Carcinoma (2) Adenocarcinoma (1) Melanoma (3) Neuroblastoma (1)	Ethmoid (3) sphenoid (1) frontal sinus (1) orbit (2)	Venous congestion and failure (1)
Parkes et al. (2011) [33]	Vastus lateralis and rectus femoris (1)	Meningioma (4) Squamocellar carcinoma (12) Basal Cell carcinoma (6) Esthesioneuroblastoma (1) Frontal bone osteomyelitis (1) Hemangiopericytoma (1) Basosquamous carcinoma (1) Melanoma (3)	Orbital (29)	Wound infection (2) Hematoma (1) CSF leak (3) Failure (3)
Lo et al. (2011) [34]	Vastus lateralis and de-epithelialized skin paddle (1)	Meningioma (1)	Anterior skull base (1)	-
Posch et al. (2005) [35]	Partial Vastus lateralis (4)	Squamous cell carcinoma (2) Basal cell carcinoma (2)	Parietal frontal orbital (4)	Hematoma (1) Arterial occlusion (1)
	Vastus lateralis (31)	Squamous cell carcinoma (19) Sarcoma (5) Basal cell carcinoma (5) Sebaceous cell carcinoma (1) Acinic cell carcinoma (1)	Anterior fossa (2) Middle fossa (5) Posterior fossa (17) Middle posterior fossa (4) Anterior middle fossa (6)	CSF leakage (3) Infection (3) Wound dehiscence (2) Sieroma (2)
Yano et al. (2016) [36]	Vastus lateralis (3)	Olfactory neuroblastoma (1) Hemangiopericytoma (1) Meningioma (1)	Anterior skull base (2) Middle skull base (1)	-
Zhao et al. (2016) [37]	Vastus lateralis (1)	Trauma (1)	Frontal (1)	Atrophy and failure (1)
Park et al. (2012) [38]	Vastus lateralis and latissimus dorsi (1)	Trauma (1)	Fronto-parietal (1)	-

5. Conclusions

The chimeric anterolateral thigh flap could be a valuable option in the case of skull base reconstruction. It is effective, safe and aesthetically acceptable for the patient.

Author Contributions: Conceptualization, G.S., G.M.D.P., M.S. and G.L.R.; methodology, G.V., M.S. and A.O.; formal analysis, A.M.A. and E.M.; investigation, A.M.A. and A.R.; data curation, E.M.; writing—original draft preparation, A.M.A., E.M. and G.L.R.; writing—review and editing, G.S.; supervision, M.S. and A.O. All authors have read and agreed to the published version of the manuscript.

Funding: This research received no external funding.

Institutional Review Board Statement: The study was conducted according to the guidelines of the Declaration of Helsinki. Ethical review and approval were waived for this study due to the retrospective nature of the study.

Informed Consent Statement: Written informed consent has been obtained from the patient.

Conflicts of Interest: The authors declare no conflict of interest.

References

- 1. Adler, N.; Dorafshar, A.; Agarwal, J.P.; Gottlieb, L.J. Harvesting the lateral femoral circumflex chimera free flap: Guidelines for elevation. *Plast. Reconstr. Surg.* 2009, 123, 918–925. [CrossRef]
- 2. Hanasono, M.M. Reconstruction after open surgery for skull-base malignancies. J. Neuro-Oncol. 2020, 150, 469–475. [CrossRef]
- Koshima, I.; Yamamoto, H.; Hosoda, M.; Moriguchi, T.; Orita, Y.; Nagayama, H. Free combined composite flaps using the lateral circumflex femoral system for repair of massive defects of the head and neck regions. *Plast. Reconstr. Surg.* 1993, 92, 411–420. [CrossRef]
- 4. Lin, P.-Y.; Miguel, R.; Chew, K.-Y.; Kuo, Y.-R.; Yang, J.C.-S. The role of the anterolateral thigh flap in complex defects of the scalp and cranium. *Microsurgery* **2013**, *34*, 14–19. [CrossRef] [PubMed]
- Patel, U.A.; Hernandez, D.; Shnayder, Y.; Wax, M.K.; Hanasono, M.M.; Hornig, J.; Ghanem, T.A.; Old, M.; Jackson, R.; Ledgerwood, L.G.; et al. Free flap reconstruction monitoring techniques and frequency in the era of restricted resident work hours. *JAMA Otolaryngol. Neck Surg.* 2017, 143, 803–809. [CrossRef] [PubMed]
- 6. Shaw, R.J.; Batstone, M.D.; Blackburn, T.K.; Brown, J.S. The anterolateral thigh flap in head and neck reconstruction: "Pearls and pitfalls". *Br. J. Oral Maxillofac. Surg.* **2010**, *48*, 5–10. [CrossRef] [PubMed]
- Sokoya, M.; Misch, E.; Vincent, A.; Wang, W.; Kadakia, S.; Ducic, Y.; Smith, J. Free tissue reconstruction of the scalp. *Semin. Plast. Surg.* 2019, 33, 067–071. [CrossRef] [PubMed]
- 8. Trignano, E.; Fallico, N.; Nitto, A.; Chen, H.-C. The treatment of composite defect of bone and soft tissues with a combined latissimus dorsi and serratus anterior and RIB free flap. *Microsurgery* **2012**, *33*, 173–183. [CrossRef]
- 9. Visconti, G.; Pagliara, D.; Bianchi, A.; La Rocca, G.; Olivi, A.; Salgarello, M. Successful treatment of pneumocephalus using a free-style chimeric free flap from a scarred thigh. *J. Craniofacial Surg.* **2018**, *29*, e658–e660. [CrossRef]
- 10. Yoshioka, N. Versatility of the latissimus dorsi free flap during the treatment of complex postcraniotomy surgical site infections. *Plast. Reconstr. Surg. Glob. Open* **2017**, *5*, e1355. [CrossRef]
- 11. Neligan, P.C.; Mulholland, S.; Irish, J.; Gullane, P.J.; Boyd, J.B.; Gentili, F.; Brown, D.; Freeman, J. Flap selection in cranial base reconstruction. *Plast. Reconstr. Surg.* **1996**, *98*, 1159–1166. [CrossRef]
- 12. Chiu, W.-K.; Lin, W.-C.; Chen, S.-Y.; Tzeng, W.-D.; Liu, S.-C.; Lee, T.-P.; Chen, S.-G. Computed tomography angiography imaging for the chimeric anterolateral thigh flap in reconstruction of full thickness buccal defect. *ANZ J. Surg.* 2010, *81*, 142–147. [CrossRef]
- Gong, Z.-J.; Zhang, S.; Ren, Z.-H.; Zhu, Z.-F.; Liu, J.-B.; Wu, H.-J. Application of anteromedial thigh flap for the reconstruction of oral and maxillofacial defects. J. Oral Maxillofac. Surg. 2014, 72, 1212–1225. [CrossRef]
- 14. Hallock, G.G. Further clarification of the nomenclature for compound flaps. *Plast. Reconstr. Surg.* **2006**, *117*, 151e–160e. [CrossRef] [PubMed]
- 15. Chen, C.L.; Zenga, J.; Roland, L.T.; Pipkorn, P. Complications of double free flap and free flap combined with locoregional flap in head and neck reconstruction: A systematic review. *Head Neck* **2017**, *40*, 632–646. [CrossRef] [PubMed]
- 16. Song, Y.-G.; Chen, G.-Z. The free thigh flap: A new free flap concept based on the septocutaneous artery. *Br. J. Plast. Surg.* **1984**, 37, 149–159. [CrossRef]
- 17. Wu, K.; Ji, T.; Cao, W.; Wu, H.-J.; Ren, Z.-H. Application of a new classification of chimeric anterolateral thigh free flaps. *J. Cranio-Maxillofac. Surg.* **2019**, *47*, 1198–1202. [CrossRef] [PubMed]
- 18. Costantino, P.D.; Shamouelian, D.; Tham, T.; Andrews, R.; Dec, W. The laparoscopically harvested omental free flap: A compelling option for craniofacial and cranial base reconstruction. *J. Neurol. Surg. B Skull Base* **2016**, *78*, 191–196. [CrossRef] [PubMed]
- 19. Lee, J.C.; Kleiber, G.M.; Pelletier, A.T.; Reid, R.R.; Gottlieb, L.J. Autologous immediate cranioplasty with vascularized bone in high-risk composite cranial defects. *Plast. Reconstr. Surg.* **2013**, *132*, 967–975. [CrossRef]
- 20. Chana, J.S.; Odili, J. Perforator flaps in head and neck reconstruction. Semin. Plast. Surg. 2010, 24, 237-254. [CrossRef] [PubMed]
- Khadakban, D.; Kudpaje, A.; Thankappan, K.; Jayaprasad, K.; Gorasia, T.; Vidhyadharan, S.; Mathew, J.; Sharma, M.; Iyer, S. Reconstructive indications of anterolateral thigh free flaps in head and neck reconstruction. *Cranio-Maxillofac. Trauma Reconstr.* 2016, 9, 040–045. [CrossRef] [PubMed]
- 22. Numajiri, T.; Sowa, Y.; Nishino, K.; Sugimoto, K.; Iwashina, Y.; Ikebuchi, K.; Nakano, H.; Shimada, T.; Hisa, Y. Successful retrograde arterial inflow through a muscular branch in a free anterolateral thigh chimeric flap transfer. *Microsurgery* **2012**, *32*, 318–321. [CrossRef]
- 23. Xu, Z.-F.; Duan, W.-Y.; Tan, X.-X.; Sun, C.-F. Reconstruction of complex total parotidectomy defect with a chimeric anterolateral thigh perforator flap and vascularized motor branch of femoral nerve grafting. *J. Oral Maxillofac. Surg.* **2015**, *73*, 2448.e1–2448.e7. [CrossRef]
- 24. Zaretski, A.; Wei, F.-C.; Lin, C.-H.; Cheng, M.-H.; Tsao, C.-K.; Wallace, C.G. Anterolateral thigh perforator flaps in head and neck reconstruction. *Semin. Plast. Surg.* **2006**, *20*, 064–072. [CrossRef]
- 25. Irish, J.C.; Gullane, P.J.; Gentili, F.; Freeman, J.; Boyd, J.B.; Brown, D.; Rutka, J. Tumors of the skull base: Outcome and survival analysis of 77 cases. *Head Neck* **1994**, *16*, 3–10. [CrossRef]
- 26. Jones, N.F.; Schramm, V.L.; Sekhar, L.N. Reconstruction of the cranial base following tumour resection. *Br. J. Plast. Surg.* **1987**, *40*, 155–162. [CrossRef]

- 27. Sturiale, C.L.; La Rocca, G.; Puca, A.; Fernandez, E.; Visocchi, M.; Marchese, E.; Sabatino, G.; Albanese, A. Minipterional craniotomy for treatment of unruptured middle cerebral artery aneurysms. A single-center comparative analysis with standard pterional approach as regard to safety and efficacy of aneurysm clipping and the advantages of reconstruction. *Acta Neurochir. Suppl.* **2017**, *124*, 93–100. [CrossRef]
- 28. Giovanni, S.; Della Pepa, G.M.; La Rocca, G.; Lofrese, G.; Albanese, A.; Maria, G.; Marchese, E. Galea-pericranium dural closure: Can we safely avoid sealants? *Clin. Neuros.* **2014**, *123*, 50–54. [CrossRef] [PubMed]
- 29. Acartürk, T.O. Femur-vastus intermedius-anterolateral thigh osteomyocutaneous composite chimeric free flap: A new free flap for the reconstruction of complex wounds. *J. Reconstr. Microsurg.* **2010**, *27*, 187–194. [CrossRef] [PubMed]
- Hanasono, M.M.; Sacks, J.M.; Goel, N.; Ayad, M.; Skoracki, R.J. The anterolateral thigh free flap for skull base reconstruction. Otolaryngol. Neck Surg. 2009, 140, 855–860. [CrossRef] [PubMed]
- 31. Heller, F.; Hsu, C.-M.; Chuang, C.-C.; Wei, K.-C.; Wei, F.-C. Anterolateral thigh fasciocutaneous flap for simultaneous reconstruction of refractory scalp and dural defects. *J. Neurosurg.* **2004**, *100*, 1094–1097. [CrossRef]
- Cherubino, M.; Turri-Zanoni, M.; Battaglia, P.; Giudice, M.; Pellegatta, I.; Tamborini, F.; Maggiulli, F.; Guzzetti, L.; Di Giovanna, D.; Bignami, M.; et al. Chimeric anterolateral thigh free flap for reconstruction of complex cranio-orbito-facial defects after skull base cancers resection. *J. Cranio-Maxillofac. Surg.* 2016, 45, 87–92. [CrossRef]
- 33. Parkes, W.J.; Krein, H.; Heffelfinger, R.; Curry, J. Use of the anterolateral thigh in cranio-orbitofacial reconstruction. *Plast. Surg. Int.* **2011**, 2011, 1–6. [CrossRef]
- Lo, K.-C.; Jeng, C.-H.; Lin, H.-C.; Hsieh, C.-H.; Chen, C.-L. A free composite de-epithelialized anterolateral thigh and the vastus lateralis muscle flap for the reconstruction of a large defect of the anterior skull base: A case report. *Microsurgery* 2011, *31*, 568–571. [CrossRef] [PubMed]
- 35. Posch, N.; Mureau, M.; Flood, S.; Hofer, S. The combined free partial vastus lateralis with anterolateral thigh perforator flap reconstruction of extensive composite defects. *Br. J. Plast. Surg.* **2005**, *58*, 1095–1103. [CrossRef] [PubMed]
- Yano, T.; Okazaki, M.; Tanaka, K.; Iida, H. The flap sandwich technique for a safe and aesthetic skull base reconstruction. *Ann. Plast. Surg.* 2016, *76*, 193–197. [CrossRef] [PubMed]
- 37. Zhao, J.; Chan, F.C.; Yang, X.; Zong, X.; Sun, H.; Qi, Z.; Jin, X. Salvage free anterolateral thigh composite flap transfer based on the musculocutaneous perforator retrograde blood flow principle. *J. Craniofacial Surg.* **2016**, 27, e178–e181. [CrossRef] [PubMed]
- Park, J.H.; Min, K.H.; Eun, S.C.; Lee, J.H.; Hong, S.H.; Kim, C.W. Scalp free flap reconstruction using anterolateral thigh flap pedicle for interposition artery and vein grafts. *Arch. Plast. Surg.* 2012, *39*, 55–58. [CrossRef]
- Llorente, J.L.; Camporro, D.; Fueyo, A.; Rial, J.C.; de Leon, R.F.; Suarez, C.; Lopez, F. Outcomes following microvascular free tissue transfer in reconstructing skull base defects. J. Neurol. Surg. B Skull Base 2013, 74, 324–330. [CrossRef]
- 40. Wong, C.-H.; Wei, F.-C.; Fu, B.; Chen, Y.-A.; Lin, J.-Y. Alternative vascular pedicle of the anterolateral thigh flap: The oblique branch of the lateral circumflex femoral artery. *Plast. Reconstr. Surg.* **2009**, *123*, 571–577. [CrossRef]
- 41. Yu, P. Characteristics of the anterolateral thigh flap in a Western population and its application in head and neck reconstruction. *Head Neck* **2004**, *26*, 759–769. [CrossRef] [PubMed]