## Bilateral giant cell arteritis with skin necrosis following SARS-CoV-2 vaccination

DOI: 10.1111/bjd.20824

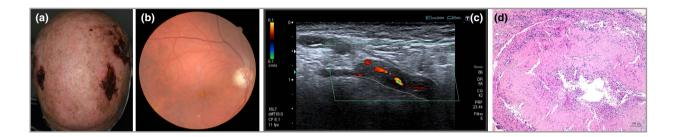

Dear Editor, An 82-year-old man presented with a 4-month history of headaches, jaw claudication, weight loss, bilateral temporoparietal skin necrosis and almost complete vision loss, which had developed about 10 days after his second SARS-CoV-2 vaccination (BTN162b2). Cutaneous findings (a), fundoscopy (b), ultrasound (c), C-reactive protein of 63 mg L<sup>-1</sup> (normal range < 5) and biopsy of temporal arteries (d) confirmed bilateral late-stage giant cell arteritis (GCA). Other vasculitides, as well as polymyalgia rheumatica, have been reported in association with SARS-CoV-2 vaccination. Just like influenza and herpes zoster vaccines, SARS-CoV-2 vaccines may also trigger GCA. Clinicians must be aware of this rare but severe complication. <sup>1,2</sup>

T. Gambichler (D, 1 C. Krogias, 2 I. Tischoff, 3 A. Tannapfel, 3 R. Gold 2 and L. Susok 1

<sup>1</sup>Skin Cancer Center, Department of Dermatology, <sup>2</sup>Department of Neurology and <sup>3</sup>Institute of Pathology, Ruhr-University Bochum, Bochum, Germany Email: t.gambichler@klinikum-bochum.de

## References

- 1 Gillion V, Jadoul M, Demoulin N et\_al. Granulomatous vasculitis after the AstraZeneca anti-SARS-CoV-2 vaccine. Kidney Int 2021; 100:706-7.
- 2 Manzo C, Natale M, Castagna A. Polymyalgia rheumatica as uncommon adverse event following immunization with COVID-19 vaccine: a case report and review of literature. Aging Med (Milton) 2021; 4:234–8.

Funding sources: none.

Conflicts of interest: the authors declare they have no conflicts of interest.