#### Check for updates

### **OPEN ACCESS**

EDITED AND REVIEWED BY Nilufar Mamadalieva, Academy of Sciences Republic of Uzbekistan (UzAS), Uzbekistan

\*CORRESPONDENCE Anna Nowak, anowak@pum.edu.pl

SPECIALTY SECTION This article was submitted to Ethnopharmacology, a section of the journal Frontiers in Pharmacology

RECEIVED 11 July 2022 ACCEPTED 15 July 2022 PUBLISHED 12 August 2022

#### CITATION

Nowak A, Zagórska-Dziok M, Perużyńska M, Cybulska K, Kucharska E, Ossowicz-Rupniewska P, Piotrowska K, Duchnik W, Kucharski Ł, Sulikowski T, Droździk M and Klimowicz A (2022), Corrigendum: Assessment of the antiinflammatory, antibacterial and antiaging properties and possible use on the skin of hydrogels containing Epilobium angustifolium L. extracts. *Front. Pharmacol.* 13:991766. doi: 10.3389/fphar.2022.991766

#### COPYRIGHT

© 2022 Nowak, Zagórska-Dziok, Perużyńska, Cybulska, Kucharska, Ossowicz-Rupniewska, Piotrowska, Duchnik, Kucharski, Sulikowski, Droździk and Klimowicz. This is an open-access article distributed under the terms of the Creative Commons Attribution License (CC BY). The use, distribution or reproduction in other forums is permitted, provided the original author(s) and the copyright owner(s) are credited and that the original publication in this journal is cited, in accordance with accepted academic practice. No use, distribution or reproduction is permitted which does not comply with these terms.

# Corrigendum: Assessment of the anti-inflammatory, antibacterial and anti-aging properties and possible use on the skin of hydrogels containing *Epilobium angustifolium* L. extracts

Anna Nowak<sup>1</sup>\*, Martyna Zagórska-Dziok<sup>2</sup>, Magdalena Perużyńska<sup>3</sup>, Krystyna Cybulska<sup>4</sup>, Edyta Kucharska<sup>5</sup>, Paula Ossowicz-Rupniewska<sup>5</sup>, Katarzyna Piotrowska<sup>6</sup>, Wiktoria Duchnik<sup>7</sup>, Łukasz Kucharski<sup>1</sup>, Tadeusz Sulikowski<sup>8</sup>, Marek Droździk<sup>3</sup> and Adam Klimowicz<sup>1</sup>

<sup>1</sup>Department of Cosmetic and Pharmaceutical Chemistry, Pomeranian Medical University in Szczecin, Szczecin, Poland, <sup>2</sup>Department of Technology of Cosmetic and Pharmaceutical Products, Medical College, University of Information Technology and Management in Rzeszow, Rzeszów, Poland, <sup>3</sup>Department of Experimental and Clinical Pharmacology, Pomeranian Medical University in Szczecin, Szczecin, Poland, <sup>4</sup>Department of Microbiology and Environmental Chemistry, Faculty of Environmental Management and Agriculture, West Pomeranian University of Technology, Szczecin, Poland, <sup>5</sup>Department of Chemical Organic Technology and Polymeric Materials, Faculty of Chemical Technology and Engineering, West Pomeranian University of Technology, Szczecin, Poland, <sup>6</sup>Department of Physiology, Pomeranian Medical University in Szczecin, Szczecin, Poland, <sup>7</sup>Department of Pharmaceutical Chemistry, Pomeranian Medical University, Szczecin, Poland, <sup>8</sup>Clinic of General Surgery, Minimally Invasive and Gastrointestinal, Pomeranian Medical University in Szczecin, Poland

#### KEYWORDS

*E. angustifolium*, hydrogels, antioxidant, skin penetration, anti-aging, wound healing, anti-infammatory

## A Corrigendum on

Assessment of the anti-inflammatory, antibacterial and anti-aging properties and possible use on the skin of hydrogels containing*Epilobium angustifolium*L. extracts

by Nowak A, Zagórska-Dziok M, Perużyńska M, Cybulska K, Kucharska E, Ossowicz-Rupniewska P, Piotrowska K, Duchnik W, Kucharski Ł, Sulikowski T, Droździk M and Klimowicz A (2022). Front. Pharmacol. 13:896706. doi: 10.3389/fphar.2022.896706

In the published article, there was an error in Figure 7B as published. During the preparation of the final version of the manuscript, the bottom row of photos in Figure 7B were mistakenly not removed. These images may be misleading because they are only for one hydrogel (HEa-EtOH). The deleted images are not discussed in the main text and do

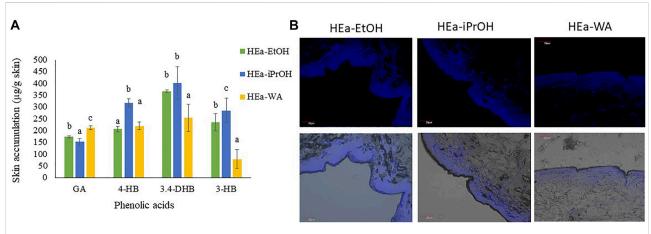

#### FIGURE 7

Accumulation in the skin of phenolic acids after 24-penetration; different letters indicate significant differences between the HEas,  $\alpha = 0.05$  (A). The microscopic photos of vertical slicing of porcine pig skin sections 24 h after applying the HEas. The polyphenols are visible in the upper layer of the skin, along the SC. Visible are the polyphenols blue under a fluorescence effect (blue color) (B). HEa-EtOH-hydrogel containing dry ethanolic extract of *E. angustifolium*; HEa-iPrOH-hydrogel containing dry isopropanol extract of *E. angustifolium*, HEa-WA-hydrogel containing dry water extract of *E. angustifolium*.

not add anything new to the manuscript. The corrected Figure 7 and its caption appear below.

Furthermore, there was an error in **Supplementary Material**. The captions are missing for the Supplementary Videos. The correct captions appear below.

The authors apologize for this error and state that this does not change the scientific conclusions of the article in any way. The original article has been updated.

# Publisher's note

All claims expressed in this article are solely those of the authors and do not necessarily represent those of their affiliated organizations, or those of the publisher, the editors and the reviewers. Any product that may be evaluated in this article, or claim that may be made by its manufacturer, is not guaranteed or endorsed by the publisher.

## Supplementary material

The Supplementary Material for this article can be found online at: https://www.frontiersin.org/articles/10.3389/fphar. 2022.896706/full#supplementary-material

SUPPLEMENTARY VIDEO S1 CTRL.

SUPPLEMENTARY VIDEO S2 HEa-iPrOH.

SUPPLEMENTARY VIDEO S3 HEa-EtOH.

SUPPLEMENTARY VIDEO S4 HEa-WA.