CASE REPORT



Severe congenital *RYR1*-associated myopathy complicated with atrial tachycardia and sinus node dysfunction: a case report



Itaru Hayakawa^{1*}, Yuichi Abe¹, Hiroshi Ono² and Masaya Kubota¹

Abstract

Background: Cardiac arrhythmias are sometimes encountered in patients with hereditary myopathies and muscular dystrophies. Description of arrhythmias in myopathies and muscular dystrophies is very important, because arrhythmias have a strong impact on the outcomes for these patients and are potentially treatable.

Case presentation: A girl with severe congenital *RYR1*-related myopathy exhibited atrial tachycardia and sinus node dysfunction during infancy. She was born after uncomplicated caesarian delivery. She showed no breathing, complete ophthalmoplegia, complete bulbar paralysis, complete facial muscle paralysis, and extreme floppiness. At 5 months old, she developed persistent tachycardia around 200–210 beats per minutes. Holter monitoring revealed ectopic atrial tachycardia during tachyarrhythmia and occasional sinus pauses with junctional escape beats. Propranolol effectively alleviated tachyarrhythmia but was discontinued due to increased frequency and duration of the sinus pauses that led to bradyarrhythmia. There was no evidence of structural heart diseases or heart failure. The arrhythmia gradually resolved spontaneously and at 11 months old, she showed complete sinus rhythm.

Conclusions: Although supraventricular arrhythmia is sometimes encountered in congenital myopathies, this is the first report of cardiac arrhythmia requiring drug intervention in *RYR1*-associated myopathy.

Keywords: RYR1, Sinus node dysfunction, Atrial tachycardia, Congenital myopathy

Introduction

Cardiac arrhythmias are sometimes encountered in patients with hereditary myopathies and muscular dystrophies. Because of the increasing lifespan of these patients, prevalence of cardiac involvement is also increasing. Because arrhythmias have a strong impact on the outcomes for these patients and are potentially treatable, description of arrhythmias in myopathies and muscular dystrophies is very important [1, 2]. To date, arrhythmia has never been reported in cases of congenital *RYR1*-related myopathy.

Here we report a girl with severe congenital *RYR1*-related myopathy [2–4] who exhibited atrial tachycardia

* Correspondence: itaruhayakawa@gmail.com

¹Division of Neurology, National Center for Child Health and Development, 2-10-1 Okura, Setagaya-ku, Tokyo 157-8535, Japan

Full list of author information is available at the end of the article



and sinus node dysfunction without cardiomyopathy during infancy.

Case presentation

The female patient was born to non-consanguineous healthy parents by caesarian delivery due to breech presentation at 36 weeks 3 days of gestational age. Polyhydramnios and decreased fetal movements were pointed out during pregnancy. After delivery, she showed neither spontaneous breathing nor spontaneous limb movements. She received standard resuscitative measures. On examination, no spontaneous breathing, complete ophthalmoplegia, complete bulbar paralysis, complete facial muscle paralysis, and extreme floppiness with diminished tendon reflexes were noted. Height, weight, and head circumference were within normal limits. No dysmorphic features were present. Severe congenital

© The Author(s). 2019 **Open Access** This article is distributed under the terms of the Creative Commons Attribution 4.0 International License (http://creativecommons.org/licenses/by/4.0/), which permits unrestricted use, distribution, and reproduction in any medium, provided you give appropriate credit to the original author(s) and the source, provide a link to the Creative Commons license, and indicate if changes were made. The Creative Commons Public Domain Dedication waiver (http://creativecommons.org/publicdomain/zero/1.0/) applies to the data made available in this article, unless otherwise stated.



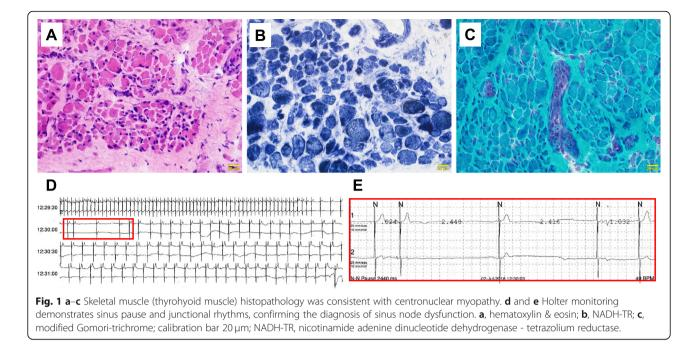

myopathy was suspected. She underwent muscle biopsy and genetic analysis that resulted in a diagnosis of severe congenital *RYR1*-associated centronuclear myopathy (Fig. 1a–c). She inherited compound heterozygous pathogenic or likelypathogenic rare variants in the *RYR1* gene (*RYR1* NM_ 000540, p.D2529N from her father, p.L2155P and p.R682P in *cis* from her mother). The other genes in the congenital myopathy and myasthenia panel were negative.

At the age of 5 months old, she developed persistent tachycardia around 200-210 beats per minutes (bpm). She did not show fever, hypotension, abnormal urination, stool abnormality, diaphoresis, or mydriasis during the tachycardia. Routine laboratory investigation failed to show any extra-cardiac cause of tachycardia including infection, hyperthyroid status, or anemia. Holter monitoring revealed ectopic atrial tachycardia during tachyarrhythmia up to 200-210 bpm, junctional escape beats with sinus pauses after cessation of atrial tachycardia, and occasional sinus bradycardia around 50 bpm. Cardiac ultrasonography showed no evidence of structural heart disease or cardiomyopathy. The tachycardia was refractory to intravenous adenosine triphosphate trial and to intravenous procainamide. Atrial tachycardia and sinus node dysfunction, due presumably to her underlying severe congenital RYR1-associated centronuclear myopathy, were diagnosed.

Administration of propranolol (0.5–1.0 mg/kg/day) was initiated and was effective. Her heart rate lowered from 200-210 bpm to 130–150 bpm. Unfortunately, paroxysmal bradycardia around 30 bpm for several seconds began to occur almost daily after propranolol treatment. Repeated Holter monitoring revealed alleviation of atrial tachycardia, but increased frequency and duration of the sinus pauses with junctional rhythms that led to bradyarrhythmia (maximum R-R interval of 2.44 s) (Fig. 1d, e). As the patient had complete ophthalmoplegia and limb weakness, we could not determine whether the bradycardia was associated with any other signs or symptoms. Propranolol was discontinued at the age of 6 months. Fortunately, severe tachyarrhythmia did not recur after propranolol discontinuation. Her heart rates were mostly around 170-180 bpm, with occasional episodic drops down to 50-60 bpm. She was discharged home when she was 10 months old, with a tracheostomy, home respirator support, and a gastric tube. At planned follow-up (11 months old), Holter monitoring revealed complete sinus rhythm with occasional sinus bradycardia down to 50 bpm. She was still completely ophthalmoplegic, but her weakness improved slightly, and she and her family could communicate with each other by her subtle hand gestures and very slight facial muscle movements.

Discussion and conclusions

This is to our knowledge the first report of arrhythmia requiring drug intervention in *RYR1*-associated myopathy [3, 4]. Although supraventricular arrhythmia is sometimes encountered in congenital myopathies [5], the reason why *RYR1* mutation led to atrial tachycardia and sinus node dysfunction in our patient remains unclear. *RYR1* is expressed predominantly in skeletal muscles and to a lesser extent in vascular smooth muscles, but does not exert any effects on cardiac muscles [6, 7].

Because arrhythmias have a strong impact on the outcomes for myopathy patients and are potentially treatable,

early recognition and treatment of primary cardiac arrhythmia in myopathy patients is vitally important. We identified our patient's atrial tachycardia with sinus node dysfunction through bedside observation and Holter monitoring. Prompt treatment with low-dose propranolol effectively alleviated the atrial tachycardia. The heart rate abnormality in congenital myopathy patients is usually a result of some respiratory or gastrointestinal infection. The otherwise unexplained tachycardia in severely affected myopathy patients may easily be overlooked to the point where tachycardia-induced heart failure becomes evident. We suggest that neurologists should be aware of the possibility of primary cardiac arrhythmias and perform Holter monitoring in severely affected congenital myopathy patients with an otherwise unexplained heart rate abnormality.

Acknowledgements

We thank Drs. Masashi Ogasawara and Ichizo Nishino at the National Center for Neurology and Psychiatry for histopathology and genetic analysis; Drs. Mei Ikenori, Hiro Nakao, Yosuke Ogawa, and Noriko Morimoto at the National Center for Child Health and Development for patient care; and the medical editors from the Division of Education for Clinical Research at the National Center for Child Health and Development for editing this manuscript.

Authors' contributions

IH took care of the patient, designed the study, and drafted the initial manuscript. YA, HO, and MK supervised the care and extensively revised the manuscript.

Funding

This research received no specific grant from any funding agency in the public, commercial, or not-for-profit sectors.

Availability of data and materials

All the data presented in this article is stored in our Unit.

Ethics approval and consent to participate

This study has been approved by the institutional review board at the National Center for Child Health and Development [trial number 2018–2011].

Consent for publication

The guardians consented for publication.

Competing interests

The authors declare that they do not have any potential conflicts of interest to disclose.

Author details

¹Division of Neurology, National Center for Child Health and Development, 2-10-1 Okura, Setagaya-ku, Tokyo 157-8535, Japan. ²Division of Cardiology, National Center for Child Health and Development, 2-10-1 Okura, Setagaya-ku, Tokyo 157-8535, Japan.

Received: 13 May 2019 Accepted: 3 December 2019 Published online: 19 December 2019

References

- Finsterer J, Stöllberger C, Keller H. Arrhythmia-related workup in hereditary myopathies. J Electrocardiol. 2012;45:376–84. https://doi.org/10.1016/j. jelectrocard.2012.02.003.
- Arbustini E, Toro A, Giuliani L, Favalli V, Narula N, Grasso M. Cardiac phenotypes in hereditary muscle disorders. J Am Coll Cardiol. 2018;72:2485– 506. https://doi.org/10.1016/j.jacc.2018.08.2182.

- Bharucha-Goebel D, Santi M, Medne L, Zukosky K, Zukosky K, Dastgir J, et al. Severe congenital RYR1-associated myopathy: the expanding clinicopathologic and genetic spectrum. Neurology. 2013;80:1584–9. https:// doi.org/10.1212/wnl.0b013e3182900380.
- Neto O, de Moreno C, Malfatti E, Donkervoort S, Böhm J, Guimarães J, et al. Common and variable clinical, histological, and imaging findings of recessive RYR1-related centronuclear myopathy patients. Neuromuscul Disord. 2017;27:975–85. https://doi.org/10.1016/j.nmd.2017.05.016.
- Steele HE, Harris E, Barresi R, Marsh J, Beattie A, Bourke JP, et al. Cardiac involvement in hereditary myopathy with early respiratory failure: A cohort study. Neurology. 2016;87:1031–5. https://doi.org/10.1212/wnl. 000000000003064.
- Greiser M, Kerfant B-G, Williams GS, Voigt N, Harks E, Dibb KM, et al. Tachycardia-induced silencing of subcellular Ca2+ signaling in atrial myocytes. J Clin Investigation. 2014;124:4759–72. https://doi.org/10.1172/ jci70102.
- Petegem F. Ryanodine receptors: structure and function. J Biol Chem. 2012; 287:31624–32. https://doi.org/10.1074/jbc.r112.349068.

Publisher's Note

Springer Nature remains neutral with regard to jurisdictional claims in published maps and institutional affiliations.

Ready to submit your research? Choose BMC and benefit from:

- fast, convenient online submission
- · thorough peer review by experienced researchers in your field
- rapid publication on acceptance
- support for research data, including large and complex data types
- gold Open Access which fosters wider collaboration and increased citations
- maximum visibility for your research: over 100M website views per year

At BMC, research is always in progress.

Learn more biomedcentral.com/submissions

