

### **Original Article**

## Endovascular Coil Embolization After Clipping: Endovascular Treatment of Incompletely Clipped or Recurred Cerebral Aneurysms

Jaehwan Chung<sup>1</sup>, In Sung Park<sup>1,2</sup>, Hyun Park<sup>1</sup>, Soo-Hyun Hwang<sup>1</sup>, Jin-Myung Jung<sup>1</sup>, Jong-Woo Han<sup>1</sup>

Department of Neurosurgery, Gyeongsang National University School of Medicine, Jinju, Korea

Gyeongsang Institute of Health Science, Jinju, Korea

**Objective:** The presence of a cerebral aneurysm remnant after surgical clipping is associated with a risk of regrowth or rupture. For these recurred aneurysms, coil embolization can be considered as a treatment option. We retrospectively reviewed cases of ruptured or regrown aneurysms after clipping treated by endovascular coil embolization.

**Materials and Methods**: We conducted a retrospective review of patients with ruptured or recurred aneurysm after clipping, who underwent coil embolization between January 1995 and December 2013. We evaluated clinical information and the outcomes of these cases.

**Results:** Eight patients were treated by endovascular coil embolization after surgical clipping. Six aneurysms were located in the anterior communicating artery, one in the posterior communicating artery, and one in the middle cerebral artery bifurcation. All patients were initially treated by surgical clipping because of a ruptured aneurysm. Aneurysm recurrence at the initial clipping site was detected in all cases. The median interval from initial to second presentation was 42 months. In four patients, aneurysms were detected before rupture and the four remaining patients presented with recurrent subarachnoid hemorrhage. All patients were treated by coil embolization and showed successful occlusion of aneurysms without complications.

**Conclusion :** Endovascular coil embolization can be a safe and successful treatment option for recurred aneurysms after clipping.

**Keywords** Intracranial aneurysm, Recurrence, Coil embolization, Clipping

## J Cerebrovasc Endovasc Neurosurg. 2014 September;16(3):262-267

Received: 23 August 2014 Revised: 11 September 2014 Accepted: 18 September 2014

#### Correspondence to In Sung Park

Department of Neurosurgery, Gyeongsang National University School of Medicine, 90 Chilam-dong, Jinju 660-702, Korea

Tel: 82-55-750-8112 Fax: 82-55-759-0817 E-mail: gnuhpis@gnu.ac.kr

ORCID: http://orcid.org/0000-0003-1773-4687

This is an Open Access article distributed under the terms of the Creative Commons Attribution Non-Commercial License (http://creativecommons.org/licenses/by-nc/3.0) which permits unrestricted non-commercial use, distribution, and reproduction in any medium, provided the original work is properly cited.

### INTRODUCTION

The main goal in treatment of cerebral aneurysms is complete obliteration of the aneurysmal sac and neck. Surgical clipping is a successful treatment option for achievement of this goal. However, remnant aneurysm is observed on follow-up angiography after surgical clipping in 1.6 to 14.9% of cases, and the risk of

rebleeding from these remnant aneurysms is 4 to 14.7%.<sup>1-6)10-12)</sup> These lesions can result in regrowth or rupture after months or years, with potential for serious and fatal consequences. Thus, treatment should be considered when recurred or regrown aneurysms are identified. Until now, endovascular coil embolization, surgical clipping, or their combination was performed for treatment of these lesions.<sup>7)9)</sup> However,

second surgical clipping is technically difficult and a burden for neurosurgeons because of surgical site adhesions or risk of failure.<sup>5)</sup> In addition, patients may not be medically stable enough to undergo a second craniotomy or may refuse the procedure. Thus, endovascular coil embolization has been considered as a treatment option for postoperative aneurysm remnant or recurrence.<sup>4-6)11-13)</sup>

Here, we report on our experience using endovascular coil embolization for treatment of aneurysm remnant or recurrence after surgical clipping.

### **MATERIALS AND METHODS**

### **Patients**

We collected information on patients who underwent endovascular coil embolization for aneurysm remnant or recurrence after surgical clipping at our institution between 1995 and 2013. We collected data regarding age at the time of second treatment, sex, initial clinical presentation at the time of clipping, initial aneurysm size, aneurysm location, reason for second treatment, size of the aneurysm at second treatment, degree of occlusion after coil embolization, procedural-related complications, follow-up angiography and follow-up clinical status using the Glasgow outcome scale (GOS).

### Follow-up protocol after clipping

We performed postoperative angiography using computed tomographic (CT) angiography two weeks after clipping. If the patient showed symptoms related to rebleeding, immediate evaluation was performed. After discharge, if evidence of aneurysm remnant was observed on postoperative angiography, annual follow-up using CT angiography was performed. For the patient without aneurysm remnant, we performed follow-up CT angiography five years after initial treatment.

# Second treatment indication for aneurysm remnant or recurrence and endovascular procedure

The second treatment was administered for the recurrent aneurysm leading to subarachnoid hemorrhage (SAH) and the aneurysm remnant showing gradual growth on follow-up angiogram. In addition, treatment was also administered for considerable aneurysm remnant after incomplete clipping on post-operative angiogram. All patients were treated with an endovascular procedure by experienced neuro-surgeons or neuroradiologists.

Coil embolization was performed under general anesthesia using a biplane C-arm angiographic system. For unruptured aneurysms, antiplatelet drugs were administered for one week before the procedure. A bolus of 3,000 U heparin was administered after femoral arterial sheath placement. Intermittent boluses of 1,000 U/hr heparin were then administered. Antiplatelet preparation and intra-procedural anticoagulation were not used in cases of ruptured aneurysms. Immediate post-embolization angiography was performed in all patients and the angiographic results were reported using the Raymond scale.

### **RESULTS**

Eight patients, five females and three males, were treated by endovascular coil embolization after surgical clipping. The median age at the time of coiling was 61.5 years (range, 39-69). All patients were all initially treated by surgical clipping due to ruptured cerebral aneurysms. A summary of the clinical and radiological data is shown in Table 1. Six aneurysms were located in the anterior communicating artery (ACoA, 75%), one in the posterior communicating artery (PCoA), and one in the middle cerebral artery bifurcation (MCAB). The median aneurysm size at the first presentation was 7.2 mm (range, 3-11.5 mm). All cases initially resulted in complete clipping of the aneurysmal neck, except one patient (case 8, intended remnant due to technical difficulty). The interval between the initial and second treatment was from two weeks to 19 years. Of eight patients, three patients underwent additional endovascular coil embolization within one month after clipping.

The reasons for the second treatment were recurrent

Table 1. Summary of clinical and angiographic data of the patients

Case	Age /Sex	Initial presentation	Initial size, mm	Location	Result of initial clipping	Interval	Reason for 2 <sup>nd</sup> treatment	Size on 2 <sup>nd</sup> presenta- tion, mm	Result of second coiling	Angiographic follow-up period & result	Clinical follow-up period	GOS on last follow-up
1	63/F	SAH	7	ACoA	Complete occlusion	4 wks	Recurrent SAH	7	Residual neck	7 years, no recurrence (MRA)	8 years	5
2	68/F	SAH	9.8	PCoA	Complete occlusion	6 yrs	Regrowth on angiogram	3.5	Residual neck	3 years, no recurrence (MRA)	4 years	5
3	49/M	SAH	3	ACoA	Complete occlusion	17 yrs	Recurrent SAH	5.6	Complete occlusion	18 months, no recurrence (TFCA)	3 years	5
4	69/F	SAH	7	MCAB	Complete occlusion	10 yrs	Regrowth on angiogram	7	Residual neck	-	8 months	5
5	68/F	SAH	7	ACoA	Complete occlusion	19 yrs	Regrowth on angiogram	8.3	Complete occlusion	-	6 months	4
6	60/F	SAH	5	ACoA	Complete occlusion	3 yrs	Recurrent SAH	4	Complete occlusion	-	8 months	5
7	39/M	SAH	7.5	ACoA	Complete occlusion	2 wks	Postoperative angiogram	3.5	Complete occlusion	4 years, no recurrence (CTA)	4 years	5
8	52/M	SAH	11.5	ACoA	Incomplete occlusion	2 wks	Recurrent SAH	8	Complete occlusion	4 years, no recurrence (MRA)	4 years	5

SAH = subarachnoid hemorrhage; ACoA = anterior communicating artery; PCoA = posterior communicating artery; MCAB = middle cerebral artery bifurcation; MRA = magnetic resonance angiography; TFCA = trans-femoral cerebral angiography; CTA = computed tomography angiography; GOS = Glasgow outcome scale

SAH from recurred aneurysm in four cases and aneurysm recurrence was detected on a follow-up angiogram in four cases. The median size of the aneurysms at the time of coiling was 6.3 mm (range, 3.5-8.3 mm). In coil embolization for the second treatment, complete occlusion was achieved in five patients and minimal residual neck was observed in the three remaining patients. No procedural-related complications occurred during or after coil embolization.

A follow-up angiogram was performed in five patients and no additional aneurysm recurrences were found (median follow-up time, 48 months). Three patients had no data due to a short follow-up period. We obtained clinical follow-up data on all patients (median follow-up period, 42 months). Seven patients showed no functional impairment (GOS 5) during the follow-up period. One patient showed slight functional impairment (GOS 4) due to a thalamic hemorrhage during the follow-up period (case 5).

### Case illustrations

### Case 1: 63-year-old woman, ACoA aneurysm

A 63-year-old woman visited the emergency room with a sudden severe headache. She was diagnosed

with Hunt-Hess grade II SAH. Digital subtraction cerebral angiography was performed and showed an aneurysm measuring 7.0×4.0 mm in size on the ACoA (Fig. 1A). Surgery was performed and resulted in complete clipping of the aneurysmal neck. After the surgical clipping, she was alert and recovered without any neurological deficit. However, she complained of a sudden recurrence of severe headache four weeks after clipping, and brain CT showed recurrent SAH. We immediately performed cerebral angiography, and contrast filling in the aneurysmal sac was detected (Fig. 1B). Endovascular coil embolization was performed using the single catheter technique without occurrence of procedural-related complications (Fig. 1C).

### Case 4: 69-year-old woman, MCAB aneurysm

A 69-year-old woman visited the outpatient clinic with a mild headache. She had a history of SAH due to a ruptured middle cerebral artery bifurcation (MCAB) aneurysm and had undergone surgical clipping in our institution 10 years before this visit. She was lost to follow-up three years after clipping. Recurrence of the aneurysm at the same site was detected on cerebral angiography CT. Regrowth of the aneurysm was de-

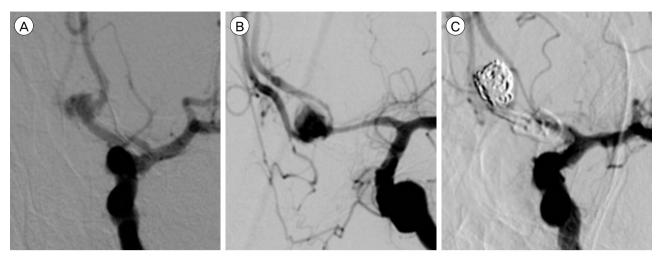

Fig. 1. (A) Left carotid angiogram showing a 7 mm sized ruptured anterior communicating artery aneurysm. (B) Postoperative follow-up angiogram shows 7 mm sized recurred aneurysm due to incomplete clipping. (C) Coil embolization for recurred aneurysm.

tected on digital subtraction cerebral angiography (Fig. 2A). Endovascular coil embolization using the double catheter technique was performed successfully without complication, although a minimal residual sac was noted (Fig. 2B).

### **DISCUSSION**

In treatment of cerebral aneurysm, the main goal is to occlude the aneurysmal neck in order to reduce the possibility of bleeding. Successful occlusion can be achieved by surgical clipping or endovascular coil embolization. However, even after complete occlusion of an aneurysm, a recurrent aneurysm, a residual neck, de novo aneurysm formation, and a slipped clip can be detected on follow-up angiographic studies.<sup>3-5)</sup> According to the International subarachnoid aneurysm trial (ISAT) reported in 2002,<sup>7)</sup> the risk of rebleeding from the ruptured aneurysm after one year was zero per 1081 patient-years for patients who underwent neurosurgical clipping. However, in longer follow-up of ISAT patients, Campi et al.<sup>1)</sup> reported that after surgical clipping, among 1012 patients, retreatment ws performed in 39 patients (3.8%) and the

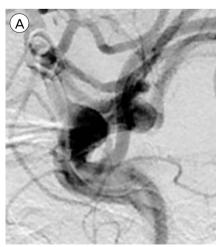

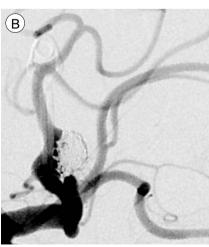

**Fig. 2.** (A) Aneurysm regrowth in the middle cerebral artery bifurcation. (B) Coil embolization for aneurysm regrowth.

Table 2. Summary of previously reported studies

Author, Year	Numbers of cases	Size of recurred aneurysm, mm	Interval to second treatment	Occlusion	Complications	
Forsting et al, 1996	2	NA	10 days, 12 months	2 complete	None	
Cekirge et al, 2000	4	NA	2 months to 14 years	3 complete, 1 near-complete	None	
Rabinstein et al, 2002	21	9.9 (mean)	1 day to 26 years	17 complete, 4 near-complete	None	
Moon et al, 2007	6	4.0 (mean)	NA	3 complete, 3 near-complete	None	
Takeda et al, 2013	3	NA	10 years to 30 years	3 complete	None	
Current study	8	5.8	2 weeks to 19 years	5 complete, 3 near-complete	None	

NA = data not available

mean time to retreatment was 5.7 months. Tsutsumi et al.<sup>14)</sup> reported that the cumulative recurrence rate of SAH after complete obliteration of an aneurysm is 2.2% at 10 yrs and 9.0% at 20 yrs after the original treatment. These recurred SAH can be serious and sometimes fatal.<sup>2-6)</sup> Drake et al.<sup>4)</sup> reported that if a remnant cerebral aneurysm is detected, there is a high probability of hemorrhage and second treatment is required. Recurrence of aneurysms 20 vrs after the first treatment has been reported and similarly, in our study, three cases were detected within one month and the other three cases were detected 10 yrs after the first treatment (10, 17, and 19 yrs). 13) For this reason, all neurosurgeons recognize the necessity of periodic angiographic follow-up. However, there are no approved guidelines. Tsutsumi et al. 14) reported that more frequent follow-up angiography (e.g., every 3 yrs) may be indicated for patients with incompletely clipped aneurysms. Wermer et al. 15) recommended follow-up every five years, particularly in young women with SAH. Accordingly, continuous long-term follow-up would be necessary even in aneurysms treated with clipping.

Before development of coil embolization, re-operation for a recurred or regrown aneurysm was the only option for treatment. However, the second clipping is usually more difficult due to changes in the anatomical structure or adhesions in the operated area and this increases morbidity and mortality. Thus, it was natural that endovascular coil embolization became the alternative treatment modality for remnant or recurred aneurysms. Studies considering endovas-

cular treatment of recurred aneurysms after surgical clipping (Table 2) have reported favorable outcomes and suggest that endovascular coil embolization is a safe and reliable treatment option. <sup>2)6)11-13)</sup> In particular, none of the studies reported procedural-related complications regardless of whether the aneurysm was ruptured or not. Despite these initial promising results, no large-scale study has been conducted, and no long-term follow-up data are available. As some cases are treated for near-complete occlusions, the possibility of recurrence remains. Thus, more reliable studies with a much longer follow-up period and more cases are required.

### CONCLUSION

There are risks of aneurysm recurrence or remnant growth after surgical clipping. In our experience, endovascular coil embolization for the treatment of aneurysm recurrence or remnant was safe and favorable. We observed no procedural-related complications and successful angiographic results were achieved in all cases. Although studies with a longer follow-up period and more cases are required in order to confirm long-term effectiveness, endovascular coil embolization may be a good option for treatment of aneurysm recurrence after surgical clipping.

### **REFERENCES**

1. Campi A, Ramzi N, Molyneux AJ, Summers PE, Kerr RSC, Sneade M, et al. Retreatment of ruptured cerebral

- aneurysms in patients randomized by coiling or clipping in the international subarachnoid aneurysm trial (ISAT). Stroke. 2007 May;38(5):1538-44.
- 2. Cekirge HS, Islak C, Firat MM, Kocer N, Saatci I. Endovascular coil embolization of residual or recurrent aneurysms after surgical clipping. Acta Radiol. 2000 Mar;41(2):111-5.
- 3. David CA, Vishteh AG, Spetzler RF, Lemole M, Lawton MT, Partovi S. Late angiographic follow-up review of surgically treated aneurysms. J Neurosurg. 1999 Sep;91(3):396-401.
- 4. Drake CG, Friedman AH, Peerless SJ. Failed aneurysm surgery. Reoperation in 115 cases. J Neurosurg. 1984 Nov;61(5):848-56.
- 5. Drake CG, Allcock JM. Postoperative angiography and the "slipped" clip. J Neurosurg. 1973 Dec;39(6):683-9.
- 6. Forsting M, Albert FK, Jansen O, von Kummer R, Aschoff AA, Kunze S, et al. Coil placement after clipping: endovascular treatment of incompletely clipped cerebral aneurysms. Report of two cases. J Neurosurg. 1996 Nov;85(5):966-9.
- 7. Molyneux A, Kerr R, Stratton I, Sandercock P, Clarke M, Shrimpton J, et al.; International subarachnoid aneurysm trial (ISAT) collaborative group. International Subarachnoid Aneurysm Trial (ISAT) of neurosurgical clipping versus endovascular coiling in 2143 patients with ruptured intracranial aneurysms: a randomized trial. Lancet.2002 Oct;360(9342):1267-74.
- 8. Kwon OK, Kim SH, Kwon BJ, Kang HS, Kim JH, Oh CW, et al. Endovascular treatment of wide-necked aneurysms

- by using two microcatheters: techniques and outcomes in 25 patients. AJNR Am J Neuroradiol. 2005 Apr;26(4):894-900.
- 9. Lanzino G, Murad MH, d'Urso PI, Rabinstein AA. Coil embolization versus clipping for ruptured intracranial aneurysms: a meta-analysis of prospective controlled published studies. AJNR Am J Neuroradiol. 2013 Sep;34(9):1764-8.
- 10. Lin T, Fox AJ, Drake CG. Regrowth of aneurysm sacs from residual neck following aneurysm clipping. J Neurosurg. 1989 Apr;70(4):556-60.
- 11. Moon JU, Koh JS, Kim TS, Kim GK, Rhee BA, Lim YJ. Treatment of remnant aneurysms previously treated with endovascular coiling or surgical clipping. J Korean Soc Intravasc Neurosurg. 2007 Jun;2(2):41-7.
- 12. Rabinstein AA, Nichols DA. Endovascular coil embolization of cerebral aneurysm remnants after incomplete surgical obliteration. Stroke. 2002 Jul;33(7):1809-15.
- 13. Takeda N, Kidoguchi K, Matsuo K, Nishihara M. Endovascular coil embolization for recurrence of intracranial aneurysms more than 10 years after clipping. Indian J Neurosurg. 2013;2(3):271-4.
- 14. Tsutsumi K, Ueki K, Usui M, Kwak S, Kirino T. Risk of recurrent subarachnoid hemorrhage after complete obliteration of cerebral aneurysms. Stroke. 1998 Dec;29(12):2511-3.
- 15. Wermer MJ, Greebe P, Algra A, Rinkel GJ. Incidence of recurrent subarachnoid hemorrhage after clipping for ruptured intracranial aneurysms. Stroke.2005 Nov;36(11):2394-9.