



Case Report: Phloroglucinol-Induced Kounis Syndrome

Hao-Yu Wu¹, Tian-Jiao Gao², Yi-Wei Cao^{3*} and Peng-Hua You¹

¹ Department of Cardiology, Shaanxi Provincial People's Hospital, Xi'an, China, ² Department of Gastroenterology, Xi'an Children's Hospital, Xi'an, China, ³ Department of Electrocardiology, Shaanxi Provincial People's Hospital, Xi'an, China

Background: Kounis syndrome is an allergy-related acute coronary syndrome that is induced by various pharmacological and environmental factors. Given that many clinicians are not aware of this condition, many cases may be underdiagnosed. We report a case of type II Kounis syndrome induced by phloroglucinol.

Case Summary: A 52-year-old man with pre-existing coronary artery stenosis presented with a 30-min history of chest pain and erythematous rash after intramuscular administration of phloroglucinol. An electrocardiogram demonstrated ST-segment elevation in leads II, III and aVF. Emergency coronary angiography revealed severe stenosis in the distal right coronary artery. Intravascular ultrasound showed plaque rupture and thrombosis, and the minimum lumen area was 3.0 mm². A 3.5 × 38 mm stent was implanted in the distal right coronary artery. Troponin I levels were elevated. A diagnosis of type II Kounis syndrome induced by phloroglucinol was made, and the condition manifested as acute ST-segment elevation myocardial infarction.

OPEN ACCESS

Edited by:

Marat V. Ezhov, Ministry of Health of the Russian Federation, Russia

Reviewed by:

Servet Altay, Trakya University, Turkey Grigorios Tsigkas, University of Patras, Greece

> *Correspondence: Yi-Wei Cao cyw0810@163.com

Specialty section:

This article was submitted to Atherosclerosis and Vascular Medicine, a section of the journal Frontiers in Cardiovascular Medicine

> Received: 16 February 2021 Accepted: 01 April 2021 Published: 03 May 2021

Citation:

Wu H-Y, Gao T-J, Cao Y-W and You P-H (2021) Case Report: Phloroglucinol-Induced Kounis Syndrome. Front. Cardiovasc. Med. 8:668318. doi: 10.3389/fcvm.2021.668318 **Conclusions:** Clinicians should be aware of Kounis syndrome as a possible diagnosis in a patient who presents with chest pain and allergic manifestations given that an increasing number of triggers are being reported.

Keywords: Kounis syndrome, allergy, phloroglucinol, chest pain, intravascular ultrasound

INTRODUCTION

Kounis syndrome is an acute coronary syndrome caused by mast cell and platelet activation induced by allergic reactions. At present, the diagnosis of Kounis syndrome is still based on the clinical manifestations and medical history of patients, and many cases may be missed or underdiagnosed. Although Kounis syndrome is rare, some triggers have been gradually reported, including drugs, medical conditions, and environmental exposures (1). Here, we report a case of Kounis syndrome induced by phloroglucinol.

CASE PRESENTATION

A 52-year-old man presented to the emergency department with a 30-min history of chest pain. Prior to presentation, the patient had severe chest pain with transient loss of consciousness after intramuscular administration of 80 mg phloroglucinol to treat abdominal pain caused by right ureteral calculi. The patient's risk factors and past medical history included active tobacco use, diabetes mellitus for 6 years and treatment with insulin,

1

and a known history of coronary artery disease. Two months earlier, the patient received stent implantation in the proximal right coronary artery (RCA), and the distal RCA showed 75% stenosis without percutaneous coronary intervention. He was taking aspirin, ticagrelor, and atorvastatin.

Vital signs on arrival showed a blood pressure of 82/46 mmHg. Notably, erythematous rash was found throughout the chest, abdomen and limbs of the patient (Figure 1). The patient was first diagnosed with a systemic allergic reaction. We administered intravenous fluids and norepinephrine to maintain a blood pressure >90/60 mmHg. Dexamethasone (10 mg) and promethazine (25 mg) were administered to treat his allergic reaction. An initial twelve-lead electrocardiogram (ECG) immediately after admission showed ST-segment elevation in leads II, III and aVF (Figure 2). Acute inferior myocardial infarction due to RCA occlusion was also considered. Emergency coronary angiography was performed (the right coronary angiography results after stent implantation 2 months earlier was shown in Figure 3A), and the results revealed severe stenosis in the distal RCA (Figure 3B). Intravascular ultrasound showed plaque rupture and thrombosis (Figure 3B). The minimum lumen area at the stenosis was 3.0 mm², and the plaque burden was 80.7%. Percutaneous coronary intervention was performed in the distal RCA with a $3.5 \text{ mm} \times 38 \text{ mm}$ stent. Coronary angiography after stent implantation showed an acceptable angiographic result with a thrombolysis in myocardial infarction (TIMI) flow grade of 3 (Figure 3C). The procedure was successful, and the patient's symptoms were relieved completely. Postoperative ECG indicated ST-segment elevation in leads II, III and aVF disappeared (Figure 4). Laboratory evaluation revealed a troponin I level of 0.448 ng/ml (normal range <0.03), an eosinophil count of 0.51 \times 10⁹/L (0.05–0.5), and an immunoglobulin E level of 405 IU/ml (0–100). Echocardiography revealed no obvious abnormality. The diagnosis of type II Kounis syndrome induced by phloroglucinol was made, and the condition manifested as acute ST-segment elevation myocardial infarction caused by allergic plaque rupture and thrombosis.

The patient received 100 mg/d aspirin, 180 mg/d ticagrelor, and 40 mg/d atorvastatin orally for myocardial infarction after percutaneous coronary intervention. The patient had an uneventful hospitalization and was discharged with a suggestion of avoiding phloroglucinol. During the 6-month follow-up, the patient did not experience chest pain. A detailed timeline from the onset of symptoms in the patient to his discharge is provided (**Table 1**).

DISCUSSION

Phloroglucinol is a spasmolytic that is mainly used for gastrointestinal and urinary colic. It can inhibit the contraction of smooth muscle and relieve pain without anticholinergic side effects (2). In our case, the patient presented with chest pain and erythematous rash after intramuscular administration of phloroglucinol. Based on the clinical history, ECG, coronary angiography and intravascular ultrasound findings, and troponin I and immunoglobulin E levels, the diagnosis of type II Kounis syndrome induced by phloroglucinol was made. To our knowledge, this is the first report of type II Kounis syndrome induced by phloroglucinol.

Kounis syndrome is an acute coronary syndrome characterized by coronary artery spasm induced by allergic reactions, accompanied or not accompanied by erosion or rupture of atherosclerotic plaque. Patients who present with angina-equivalent symptoms (such as chest pain and dyspnea)

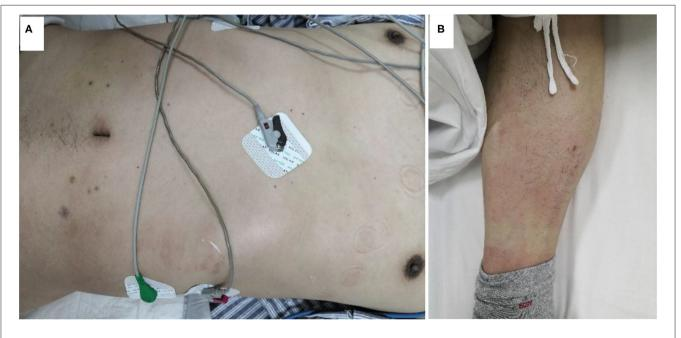

FIGURE 1 | Erythematous rash over the chest, abdomen (A) and lower limb (B).

and systemic allergic reaction (such as erythematous rash

and wheezing) with or without a history of coronary heart

disease should be suspected of Kounis syndrome (3). Clinical

manifestations and medical history are the main diagnostic basis

for Kounis syndrome. Blood biochemical tests (serum histamine,

immunoglobulin E, eosinophils, tryptase and myocardial

enzymes), echocardiography, ECG and coronary angiography

results support the diagnosis of Kounis syndrome (4-6). The

half-life of serum histamine is approximately 8 min. Therefore, a

negative level of serum histamine does not exclude the diagnosis

of Kounis syndrome. The application of immunoglobulin E

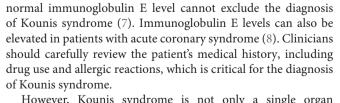

levels in the diagnosis of Kounis syndrome is unclear, and a

С

However, Kounis syndrome is not only a single organ disease but also a complex multisystemic and multiorgan arterial system involvement disorder affecting the coronary, mesenteric and cerebral arteries and is accompanied by



FIGURE 3 | Coronary angiography and intravascular ultrasound findings. (A) The right coronary angiography results 2 months earlier. (B) Coronary angiography revealed severe stenosis in the distal right coronary artery, and intravascular ultrasound demonstrated plaque rupture and thrombosis (red arrow indicated thrombosis). (C) Coronary angiography after stent implantation showed good results.

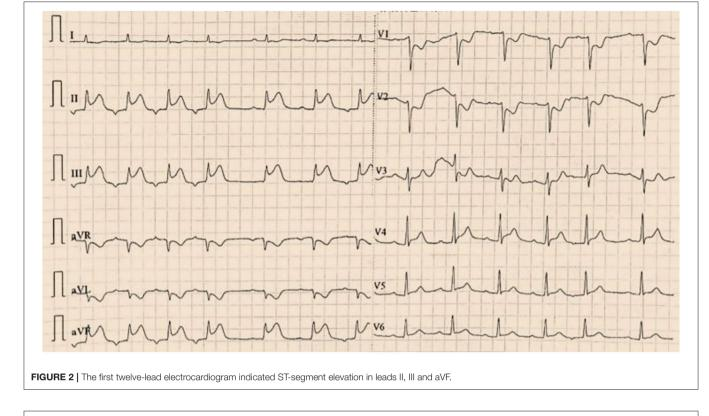

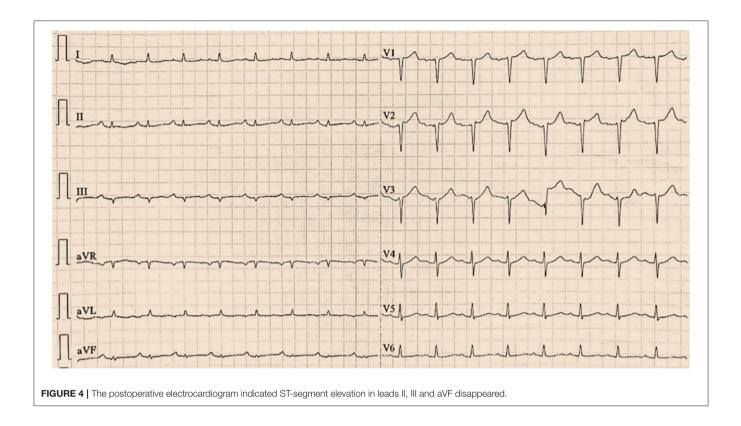

 $\ensuremath{\mathsf{TABLE 1}}\xspace$] Timeline from the onset of symptoms in the patient to discharge is provided.

Timeline	Symptom onset to discharge
18 March 2020, 08:25	Developed abdominal pain
18 March 2020, 08:42	Intramuscular administration of phloroglucinol
18 March 2020, 08:51	Developed severe chest pain
18 March 2020, 09:22	Presented to the emergency department of our hospital
18 March 2020, 09:24	Initial twelve-lead ECG
18 March 2020, 09:55	Emergency coronary angiography
18 March 2020, 11:29	Postoperative ECG
24 March 2020, 15:10	Discharged

allergy-hypersensitivity-anaphylaxis with involvement of the skin, respiratory and vascular systems. Kounis syndrome causes a wide range of clinical signs and symptoms in patients of any age through the release of inflammatory mediators during the interaction of allergic injury, postinflammatory cell activation and multidirectional stimuli (9).

According to the coronary angiography results, Kounis syndrome was divided into three variants. Type I, accounting for 72.6% of patients with Kounis syndrome, involves patients without obvious stenosis and coronary artery spasm caused by inflammatory factors. Type II, accounting for 22.3% of Kounis syndrome patients, involves patients with pre-existing coronary artery stenosis, and inflammatory factors cause coronary artery spasm together with atherosclerotic plaque rupture. Type III, accounting for 5.1% of Kounis syndrome patients, involves patients with coronary stent thrombosis (type III-a) or stent restenosis (type III-b) after stent implantation (10, 11). Our case was diagnosed with type II Kounis syndrome.

In 2015, Domínguez et al. first reported type III Kounis syndrome with intravascular ultrasound (12). Since then, the use of intracoronary imaging techniques (intravascular ultrasound or optical coherence tomography) in the diagnosis of Kounis syndrome are rarely reported. We believe that intracoronary imaging techniques should be an option in cases such as type II Kounis syndrome, where plaque rupture and thrombosis are expected to be found. Intracoronary imaging techniques can help us better understand Kounis syndrome and guide its treatment.

Presently, consensus guidelines on the treatment of Kounis syndrome are lacking. Many effective treatments are derived from case reports. H1 antihistamines, H2 antihistamines and corticosteroids are widely used to inhibit allergic reactions (13). Although epinephrine is a commonly used first-line drug to treat allergic reactions, it may aggravate coronary artery spasm and should be used with caution (14). Vasodilators, such as nitrates and calcium channel blockers, can relieve allergic vasospasms. The treatment of Kounis types II and III should also follow the latest guidelines for acute coronary syndrome (15, 16).

CONCLUSIONS

Kounis syndrome is a rare and easily underdiagnosed disease that should be considered in some special clinical situations, such as angina-equivalent symptoms and systemic allergic reactions. Intracoronary imaging techniques can help us better understand Kounis syndrome.

DATA AVAILABILITY STATEMENT

The raw data supporting the conclusions of this article will be made available by the authors, without undue reservation.

ETHICS STATEMENT

Written informed consent was obtained from the individual(s) for the publication of any potentially identifiable images or data included in this article.

REFERENCES

- Kounis NG, Koniari I, Soufras GD, Patsouras N, Hahalis G. Kounis syndrome: a review article on epidemiology, diagnostic findings, management and complications of allergic acute coronary syndrome: Mastocytosis and post-mortem diagnosis. *Int J Cardiol.* (2017) 242:38. doi: 10.1016/j.ijcard.2017.02.144
- Xu D, Zhang X, He J. A prospective, randomized comparison of intramuscular phloroglucinol versus oral misoprostol for cervix pretreatment before diagnostic hysteroscopy. *Int Surg.* (2015) 100:1207–11. doi: 10.9738/INTSURG-D-15-00073.1
- Rajha E, Didi A, Dakik H, Mufarrij A. Acute ST elevation myocardial infarction due to allergic reaction, Kounis syndrome. *Am J Emerg Med.* (2020) 38:409.e5–7. doi: 10.1016/j.ajem.2019.10.006
- Abdelghany M, Subedi R, Shah S, Kozman H. Kounis syndrome: a review article on epidemiology, diagnostic findings, management and complications of allergic acute coronary syndrome. *Int J Cardiol.* (2017) 232:1–4. doi: 10.1016/j.ijcard.2017.01.124
- Kounis NG. Kounis syndrome (allergic angina and allergic myocardial infarction): a natural paradigm? *Int J Cardiol.* (2006) 110:7–14. doi: 10.1016/j.ijcard.2005.08.007
- Soufras GD, Kounis GN, Kounis NG. Serum IgE antibody concentrations and the risk of Kounis syndrome. *Int J Cardiol.* (2013) 168:1705– 6. doi: 10.1016/j.ijcard.2013.03.052
- Biteker M, Duran NE, Biteker FS, Civan HA, Kaya H, Gökdeniz T, et al. Allergic myocardial infarction in childhood: Kounis syndrome. *Eur J Pediatr.* (2010) 169:27–9. doi: 10.1007/s00431-009-0965-5
- Korkmaz ME, Oto A, Saraçlar Y, Oram E, Oram A, Ugurlu S, et al. Levels of IgE in the serum of patients with coronary arterial disease. *Int J Cardiol.* (1991) 31:199–204. doi: 10.1016/0167-5273(91)90216-C
- Kounis NG, Koniari I, Velissaris D, Tzanis G, Hahalis G. Kounis syndrome—not a single-organ arterial disorder but a multisystem and multidisciplinary disease. *Balkan Med J.* (2019) 36:212–21. doi: 10.4274/balkanmedj.galenos.2019.2019.5.62

AUTHOR CONTRIBUTIONS

All authors listed have made a substantial, direct and intellectual contribution to the work, and approved it for publication.

FUNDING

Natural Science Basic Research Program of Shaanxi Province: No.2020JQ-939; Science and Technology Development Incubation Fund Project of Shaanxi Provincial People's Hospital: No.2019YXQ-08.

ACKNOWLEDGMENTS

The authors would like to acknowledge all who contributed in this case diagnosis, therapy, and decision-making.

- Tsigkas G, Chouchoulis K, Theodoropoulos K, Kounis NG, Alexopoulos D. Allergic reaction reveals a non-lethal late stent thrombosis. A new subtype of Kounis syndrome? *Int J Cardiol.* (2011) 149:281–2. doi: 10.1016/j.ijcard.2011.02.060
- Kounis NG. Kounis syndrome: an update on epidemiology, pathogenesis, diagnosis and therapeutic management. *Clin Chem Lab Med.* (2016) 54:1545– 59. doi: 10.1515/cclm-2016-0010
- Domínguez F, García-Touchard A, Santos SM, Escudier-Villa JM, Jiménez-Sánchez D, Artaza JG, et al. Intravascular imaging in Kounis syndrome: role of IVUS and OCT in achieving an etiopathogenic diagnosis. *Cardiovasc Diagn Ther.* (2015) 5:54–7. doi: 10.3978/j.issn.2223-3652.2015.01.01
- Liu Y, Lu C, Guo Q. Recurrent type III Kounis syndrome: will antiimmunoglobulin E drug 1 another option? *Can J Cardiol.* (2020) 36:966.e5-6. doi: 10.1016/j.cjca.2019.12.007
- Leibee C, Getachew B, Ehmann MR. Vancomycin-induced Kounis syndrome. Am J Emerg Med. (2019) 37:1806.e3–5. doi: 10.1016/j.ajem.2019. 06.004
- Baroni M, Todd S, Pattarino F, Doni F. Carboplatin-induced Kounis syndrome. J Cardiol Cases. (2011) 4:e58–61. doi: 10.1016/j.jccase.2011. 04.004
- Wu H, Cao Y, Chang F, Zhang C, Hu Y, Liang L. Kounis syndrome induced by anisodamine: a case report. *Int J Gen Med.* (2020) 13:1523–7. doi: 10.2147/IJGM.S289015

Conflict of Interest: The authors declare that the research was conducted in the absence of any commercial or financial relationships that could be construed as a potential conflict of interest.

Copyright © 2021 Wu, Gao, Cao and You. This is an open-access article distributed under the terms of the Creative Commons Attribution License (CC BY). The use, distribution or reproduction in other forums is permitted, provided the original author(s) and the copyright owner(s) are credited and that the original publication in this journal is cited, in accordance with accepted academic practice. No use, distribution or reproduction is permitted which does not comply with these terms.