

Concurrent chemoradiotherapy for cervical cancer: background including evidence-based data, pitfalls of the data, limitation of treatment in certain groups

Yukiharu Todo¹, Hidemichi Watari²

¹Division of Gynecologic Oncology, National Hospital Organization, Hokkaido Cancer Center, Sapporo 003-0804, Japan; ²Department of Obstetrics and Gynecology, Hokkaido University School of Medicine, Sapporo 060-8648, Japan

Correspondence to: Yukiharu Todo, MD. Division of Gynecologic Oncology, National Hospital Organization, Hokkaido Cancer Center, 4-2 Kikusui, Shiroishi-ku, Sapporo 003-0804, Japan. Email: yukiharu@sap-cc.go.jp.

Abstract

Concurrent chemoradiotherapy (CCRT) is regarded as the standard treatment for locally advanced uterine cervical cancer (LACC), including stage Ib2-IVa disease [International Federation of Gynecology and Obstetrics (FIGO) staging]. However, approximately a third of eligible patients in previous studies died of LACC despite receiving CCRT. The therapeutic significance of CCRT alone in stage III-IVa disease has not yet been confirmed. Effective treatment of some LACC is beyond the scope of CCRT. The objective of the present review is to highlight some challenging work aimed at overcoming this seemingly intractable disease. CCRT with increased peak concentrations of cisplatin (CDDP), surgery following CCRT, adjuvant chemotherapy (CT) following CCRT, and neoadjuvant CT followed by CCRT are strategies expected to enhance the therapeutic efficacy of CCRT. If patients with LACC were divided into those with low-risk or high-risk systemic disease or prognoses, novel strategies should be assessed in the group with high-risk disease.

Keywords: Concurrent chemoradiotherapy (CCRT); locally advanced cervical cancer (LACC); adjuvant chemotherapy (CT)

Submitted Dec 23, 2014. Accepted for publication May 20, 2015.

doi: 10.21147/j.issn.1000-9604.2016.02.10

View this article at: <http://dx.doi.org/10.21147/j.issn.1000-9604.2016.02.10>

Introduction

Among women worldwide, cervical cancer is the third most commonly diagnosed cancer and the fourth leading cause of cancer death, accounting for 8% [275,100] of total cancer deaths among women in 2008 (1). In China, cervical cancer is the seventh most commonly diagnosed cancer and the eighth leading cause of cancer death in women, accounting for 2.6% of total cancer deaths among women in 2010 (2). More than a decade ago, several randomized controlled trials (RCTs) reported significant survival advantages for patients who received concurrent chemoradiotherapy (CCRT) compared with those who received radiation therapy (RT) alone (3-6). CCRT has also become a standard treatment for locally advanced cervical cancer (LACC) in Japan. However, CCRT was introduced differently in Japan than in Western countries. Because of the nationwide use

of Okabayashi radical hysterectomy (corresponding to class IV hysterectomy in Piver's classification), patients who present with International Federation of Gynecology and Obstetrics (FIGO) stage Ib disease rarely receive CCRT; surgery is the treatment of choice for stage Ib disease in Japan (7). Whereas previous RCT populations mainly had stage I-II disease (3-6,8), Japanese patients who undergo CCRT often have stage III-IVa disease. Therefore, Japanese studies may offer useful findings regarding the therapeutic limit of CCRT. In this manuscript, there are two issues to be discussed: (I) the therapeutic limit of CCRT; and (II) a new treatment strategy for high-risk LACC.

Indications for CCRT according to the clinical guidelines

CCRT is the standard treatment for stage III-IVa cervical

Table 1 Literature review of prognostic factors for patients treated with CCRT

| Author | Year of publication | Patient number | Stage III/IV rate (%) | Prognostic factors |
|---------------------------|---------------------|----------------|-----------------------|---|
| Parker <i>et al.</i> (17) | 2009 | 92 | 29 | Tumor size (>4 cm), pretreatment hemoglobin |
| Lim <i>et al.</i> (18) | 2009 | 69 | 26 | Nodal involvement, pretreatment hemoglobin, completion of BRT |
| Kim <i>et al.</i> (20) | 2012 | 174 | 32 | Stage, tumor size (>4 cm), clinical response |
| Kudaka <i>et al.</i> (21) | 2012 | 99 | 100 | Tumor size (>5.5 cm), pretreatment hemoglobin |
| Endo <i>et al.</i> (19) | 2014 | 85 | 81 | Tumor size (>6 cm), pelvic lymph node enlargement, distant metastasis |

CCRT, concurrent chemoradiotherapy; BRT, brachytherapy.

cancer in various guidelines including: the National Comprehensive Cancer Network (NCCN) (9); the National Cancer Institute (10); the European Society of Medical Oncology (11); the Arbeitsgemeinschaft für Gynäkologische Onkologie (12); and the Japan Society of Gynecologic Oncology (7). Among them, the description in the NCCN clinical guidelines is noteworthy; surgical staging, namely extraperitoneal or laparoscopic lymph node dissection is listed as an alternative for stage IB2-IVA patients. Unless surgical staging is performed, the guideline instructs physicians to consider resection of radiologically enlarged lymph nodes. In a nutshell, the NCCN clinical guidelines imply that some LACC with lymph node metastasis cannot be cured by CCRT alone.

Pitfalls of clinical evidence regarding CCRT

Systematic reviews have reported that CCRT is therapeutically superior to RT alone in treating LACC (13,14). However, most positive trials of CCRT had small percentages of patients with stage III-IV disease. In contrast, fewer than 16% of Japanese institutions offer CCRT to patients with stage IB2/IIA bulky disease (15). As for stage IIB disease, 32% and 17% of Japanese institutions offer CCRT to patients with squamous and non-squamous cell carcinoma; respectively (15). Large percentages of patients in Japan with stage IB2-IIB LACC had radical hysterectomies with regional lymphadenectomies. As a result, a higher percentage of patients treated with CCRT in Japan have stage III-IV disease than in other countries.

In western countries, patients with involved para-aortic lymph nodes have been excluded from some relevant RCTs. On the other hand, surgical staging, namely resection of para-aortic lymph nodes before CCRT, is rarely performed in Japan. Some negative trials of CCRT did not require eligible patients to undergo surgical staging for para-aortic

lymph nodes (8,16). Therefore, both the smaller percentage of patients with stage III-IV disease and elimination of those with para-aortic node involvement may have led to more positive results for CCRT in previous meta-analyses. No evidence has supported therapeutic superiority for CCRT over RT alone in Japanese women. One of the findings reported by systematic reviews is noteworthy; it implied that there was a smaller beneficial effect in trials involving a high proportion of stage III/IV patients (13,14). The relative effect of CCRT on survival has been suggested to decrease as stage increases, with estimated absolute 5-year survival benefits of 10% at stages Ia-IIa, 7% at stage IIB, and 3% at stages III-IVa (14). CCRT may have room for improvement as standard treatment for stage III-IV patients.

Therapeutic limit of CCRT

Lymph node enlargement (17-19), tumor diameter (17,19-21), pretreatment hemoglobin level (17,18,21) and clinical stage (20) have been confirmed as prognostic factors for patients with cervical cancer who are treated with CCRT (Table 1). Overall treatment period (22) was confirmed as a prognostic factor for patients who are treated with RT.

As described above, CCRT is therapeutically limited by high clinical stage, as is tumor size. Kim *et al.* showed that tumor size was a prognostic factor independent of clinical stage (20); and Kudaka *et al.* showed that tumor size was a prognostic factor in patients with stage III/IV disease (21). Also, larger tumors usually destroy the normal structure of the cervical canal, which may complicate implementation of intracavitary brachytherapy (BRT). What is a reasonable cut-off value for tumor size as a therapeutic limit of CCRT? According to patients with mostly advanced disease, tumors of 5.5-6.0 cm in size are a plausible therapeutic limit for CCRT (19,21).

Lymph node enlargement may also be a therapeutic limit

Table 2 Literature review of outcomes of surgery after CCRT

| Author | Year of publication | Patient number | Radical surgery | Stage III/IV rate (%) | Pathological CR rate (%) | Recurrence rate (%) | Morbidity rate (%) [severe (%)] | Intraoperative complication rate (%) |
|---------------------------------|---------------------|----------------|-----------------|-----------------------|--------------------------|---------------------|---------------------------------|--------------------------------------|
| Azria <i>et al.</i> (26) | 2005 | 10 | 7 | 0 | 0 | 70 | 70 [40] | NA |
| Houvenaeghel <i>et al.</i> (27) | 2005 | 35 | 34 | 54 | 46 | 37 | 14 | NA |
| Distefano <i>et al.</i> (28) | 2005 | 100 | 95 | 24 | 45 | 18 | 13 | 6 |
| Classe <i>et al.</i> (29) | 2006 | 175 | 175 | 22 | 38 | 29 | 26 [7] | NA |
| Ferrandina <i>et al.</i> (30) | 2007 | 161 | 152 | 21 | 44 | 21 | 33 [10] | 9 |
| Delpech <i>et al.</i> (31) | 2007 | 73 | 24 | 0 | 51 | 33 | 38 [11] | NA |
| Huguet <i>et al.</i> (32) | 2008 | 92 | 92 | 0 | 55 | 12 | 23 [4] | NA |
| Motton <i>et al.</i> (33) | 2010 | 171 | 43 | 17 | 50 | 32 | 17 | NA |
| Legge <i>et al.</i> (34) | 2013 | 268 | 268 | 16 | 70* | 20 | 25 [8] | NA |
| Sun <i>et al.</i> (35) | 2014 | 192 | 81 | 100 | 86 | 17 | 20 | NA |

*, complete response+microscopic disease; NA, not available. CCRT, concurrent chemoradiotherapy.

of CCRT, as lymph node enlargement adversely affects prognosis independent of cervical tumor size because of differences in maximal radiation doses to lymph node areas and cervical tumor areas. In cases with enlarged lymph nodes, relevant areas will receive varying radiation doses, some of which will be considerably less than optimal.

LACC might be divided into two categories by prognosis: low-risk and high-risk. Novel tactics are needed to improve outcomes for high-risk disease.

Novel treatment strategies for high-risk locally advanced disease

What can be done besides CCRT for patients with large tumors and radiologically enlarged lymph nodes? Potential strategies include (I) increased peak concentration of cisplatin (CDDP); (II) surgery following CCRT; (III) adjuvant chemotherapy (CT) following CCRT; and (IV) neoadjuvant CT before CCRT.

First, concomitant use of definitive RT and CDDP using a higher dose of one medication than standard might be a promising approach. Tumor response to CDDP has been shown to depend on its peak concentration up to 100 mg/m² (23,24). However, deterioration in prognosis was observed when treatment was temporarily suspended during CCRT. Side effects that lead to treatment delay are the greatest concern of this strategy. A RCT in which two CCRT regimens were compared in patients with stage IIB-IVA cervical cancer showed a significant survival advantage for patients who had received triweekly CDDP CT (75 mg/m² in 3 cycles)

concurrent with RT compared with those who received weekly CDDP CT (40 mg/m² in 6 cycles) concurrent with RT (5-year overall survival: 89% vs. 67%; hazard ratio: 0.375; 95%CI, 0.154-0.914) (25). Higher peak concentrations may be more critical in enhancing the synergy of CCRT than weekly CDDP exposure. The percentage of distant failure in the higher peak group was less than in the lower peak group (17% vs. 26%) (25). Higher peak concentrations may also be more effective in eliminating metastatic tumor cells. Compliance between the two groups did not significantly differ (higher peak group: 93%; lower peak group: 86%) (25). Grade 3/4 neutropenia was rather frequent in the lower peak group (39% vs. 23%, P=0.03) (25). CCRT with increased peak CDDP concentration might be useful and feasible in LACC, although further study is needed to validate its efficacy.

Second, surgery following CCRT has been evaluated with varying results (Table 2) (26-35). Surgical morbidity is the greatest concern of this strategy. Acceptable morbidity was observed in extrafascial hysterectomy (33,35), type II radical hysterectomy (32,33), and type ≥III radical hysterectomy (28,30,34). However, further study is needed to confirm feasibility of type ≥III radical hysterectomy following CCRT. Some studies failed to show a survival advantage for radical hysterectomy over extrafascial hysterectomy (33,35). Sun *et al.* showed that survival in patients who underwent extrafascial hysterectomy was better than that in patients who underwent radical hysterectomy (35). They identified extrafascial hysterectomy with pelvic lymph node dissection as the most feasible surgical approach, even in a population consisting exclusively of

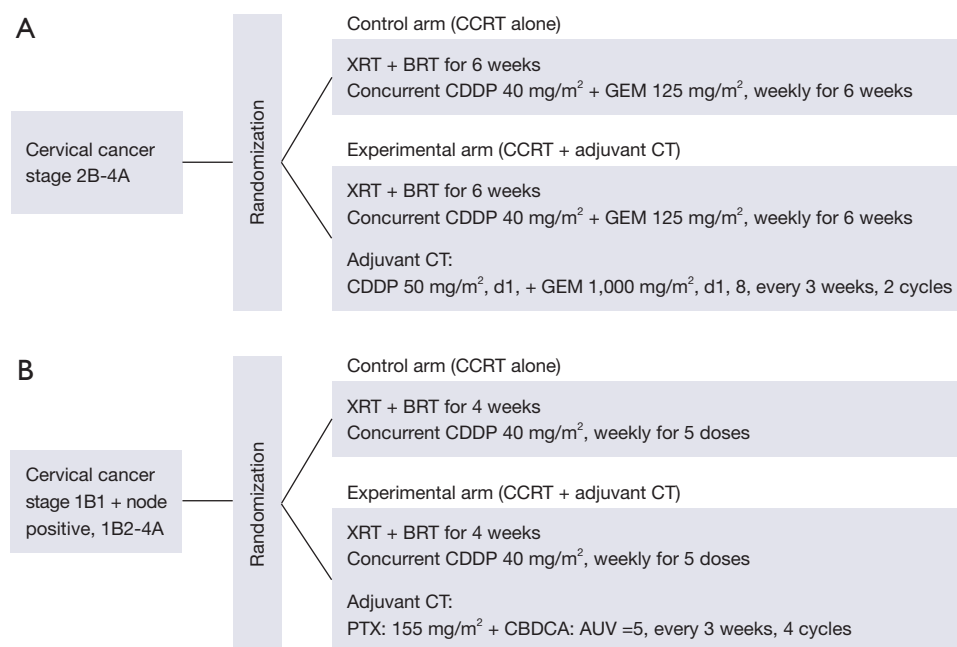

Figure 1 Protocol designs of two randomized controlled studies that CCRT alone with CCRT followed by adjuvant CT. (A) Multinational B9E-MC-JHQS, (B) OUTBACK trial. CCRT, compare concurrent chemoradiotherapy; CT, chemotherapy; XRT, external-beam radiation; BRT, brachytherapy; CDDP, cisplatin; GEM, gemcitabine; PTX, paclitaxel; CBDCA, carboplatin.

stage III/IV patients. Patient selection may also be critical to implement this strategy. Huguet *et al.* reported that type II radical hysterectomy after CCRT for operable bulky stage I/II cervical cancer and negative lymph node metastasis on imaging can be used with acceptable toxicity and good tumor control (32). Residual tumor in resected specimen was seen in 14-100% of patients who underwent surgery after CCRT. Surgery following CCRT undoubtedly leads to improved local control rates. However, distant failure often occurs in LACC. A prospective randomized study should be conducted to assess the survival benefit of this strategy.

Third, adjuvant CT following CCRT appears to be the most promising treatment for advanced cervical cancer. A RCT in which CCRT, with and without adjuvant chemotherapy, was compared in patients with stage IIB-IVA cervical cancer showed a significant survival advantage for patients who underwent CCRT in combination with adjuvant chemotherapy (3-year progression-free survival rates, 74% *vs.* 65%; $P=0.029$; *Figure 1A*) (36). A meta-analysis suggested a survival advantage for patients who received adjuvant chemotherapy following CCRT compared with those who were treated with CCRT alone (14). However, these data were based on only two trials, one of which investigated totally different CCRT regimens (intravenous mitomycin C and oral 5-fluorouracil) and different CT (oral 5-fluorouracil

from the standard at present. Therefore, the most recent systematic review concluded that no sufficient evidence supports use of adjuvant CT after CCRT (37). Taking these results into consideration, a RCT (the OUTBACK trial) in which CCRT with and without adjuvant CT is compared in LACC is now ongoing (*Figure 1B*).

Fourth, another novel strategy involving the metachronous CT at a sufficient level to control distant metastasis has recently attracted attention. In 2013, a group from the UK published results of a phase II study of neoadjuvant CT before CCRT for LACC (CxII trial) (38). In this trial, 46 patients received dose-dense carboplatin (CBDCA) (AUC2) and paclitaxel (PTX) (80 mg/m²) weekly for 6 cycles before standard CCRT and achieved good response rates (70% at the end of neoadjuvant CT and 85%, 12 weeks after completing CCRT). In view of the CxII trial results, a RCT (the INTERLACE trial) that compares CCRT in LACC with and without prior neoadjuvant CT is now ongoing (*Figure 2*). Neoadjuvant CT before CCRT is a novel strategy for potentially systemic (i.e., high-risk) LACC. However, patients with FIGO stage IB2-IIA disease are eligible for the INTERLACE trial, although those with radiologically enlarged lymph nodes above the aortic bifurcation are ineligible. We are concerned that so few patients with high-risk systemic disease are represented in

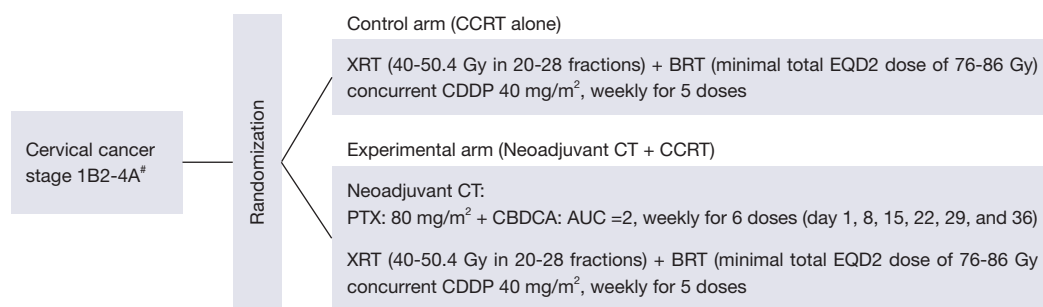

Figure 2 Protocol designs of INTERLACE trial studies, which compared CCRT alone with neoadjuvant CT followed by CCRT. #, Exclusion criteria includes FIGO IIIA disease and positive lymph nodes (imaging or histological) above the aortic bifurcation. CCRT, compare concurrent chemoradiotherapy; XRT, external-beam radiation; BRT, brachytherapy; CT, chemotherapy; CDDP, cisplatin; PTX, paclitaxel; CBDCA, carboplatin.

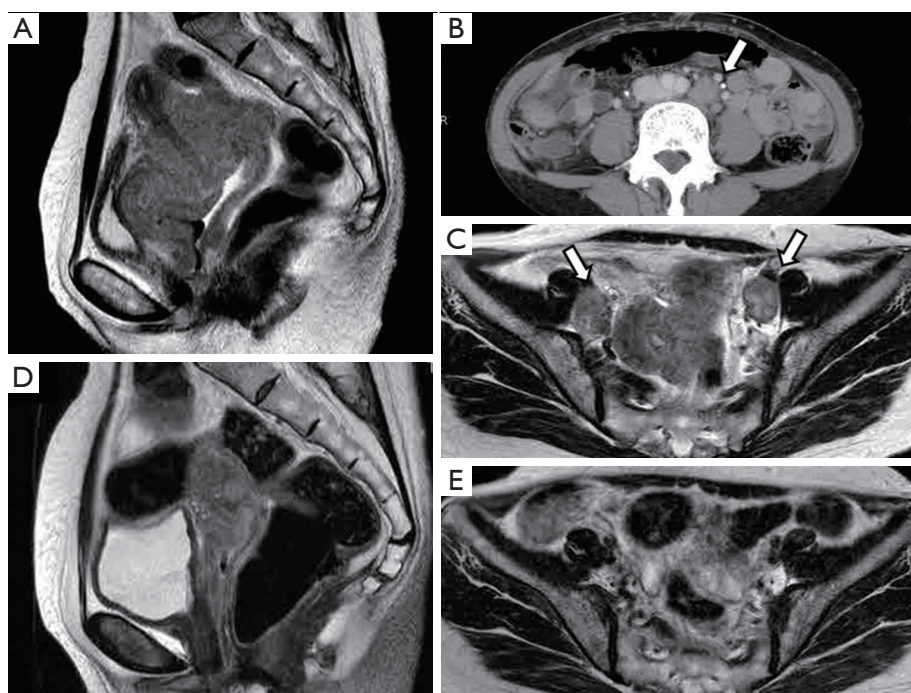

Figure 3 Neoadjuvant CT was remarkably efficacious in a patient who had a large-sized cervical tumor (A), para-aortic lymph node enlargement (B: arrow) and multiple pelvic lymph node enlargement (C: arrow). After one course of combined CT (PTX 180 mg/m² and cisplatin 60 mg/m²), the size of local disease was extremely reduced (D) and multiple lymph node enlargement disappeared (E). The patient received CCRT after two cycles of neoadjuvant CT and achieved a long-term disease-free survival period of 72 months. CT, chemotherapy; PTX, paclitaxel; CCRT, compare concurrent chemoradiotherapy.

the INTERLACE trial. If most INTERLACE patients are low-risk, the results will mainly reflect the responses of low-risk patients and may imply that less invasive treatments should be the standard of treatment. Therefore, RCTs carried out in Western countries may reach conclusions disadvantageous to high-risk patients, although high-risk patients require more effective treatments, regardless of

invasiveness. For example, we present a case of high-risk LACC: our patient had a large tumor that involved the lower third of her vagina, with pelvic and para-aortic lymph node metastasis (Figure 3A-C). It responded remarkably well to neoadjuvant CT (Figure 3D,E). The patient then received modified CCRT with extended-field irradiation and achieved a long-term disease-free survival period. Such a

case cannot be entered in the INTERLACE trial, although chemo-sensitive cervical cancer is not unusual. Neoadjuvant CT before CCRT for high-risk cases of LACC certainly merits wider testing.

Acknowledgements

The authors gratefully acknowledge the assistance of Michiko Ichii.

Footnote

Conflicts of Interest: The authors declare no conflict of interest.

References

- Jemal A, Bray F, Center MM, et al. Global cancer statistics. *CA Cancer J Clin* 2011;61:69-90.
- Chen W, Zheng R, Zhang S, et al. Annual report on status of cancer in China, 2010. *Chin J Cancer Res* 2014;26:48-58.
- Whitney CW, Sause W, Bundy BN, et al. Randomized comparison of fluorouracil plus cisplatin versus hydroxyurea as an adjunct to radiation therapy in stage IIB-IVA carcinoma of the cervix with negative para-aortic lymph nodes: a Gynecologic Oncology Group and Southwest Oncology Group study. *J Clin Oncol* 1999;17:1339-48.
- Rose PG, Bundy BN, Watkins EB, et al. Concurrent cisplatin-based radiotherapy and chemotherapy for locally advanced cervical cancer. *N Engl J Med* 1999;340:1144-53.
- Morris M, Eifel PJ, Lu J, et al. Pelvic radiation with concurrent chemotherapy compared with pelvic and para-aortic radiation for high-risk cervical cancer. *N Engl J Med* 1999;340:1137-43.
- Eifel PJ, Winter K, Morris M, et al. Pelvic irradiation with concurrent chemotherapy versus pelvic and para-aortic irradiation for high-risk cervical cancer: an update of radiation therapy oncology group trial (RTOG) 90-01. *J Clin Oncol* 2004;22:872-80.
- Nagase S, Inoue Y, Umesaki N, et al. Evidence-based guidelines for treatment of cervical cancer in Japan: Japan Society of Gynecologic Oncology (JSGO) 2007 edition. *Int J Clin Oncol* 2010;15:117-24.
- Pearcey R, Brundage M, Drouin P, et al. Phase III trial comparing radical radiotherapy with and without cisplatin chemotherapy in patients with advanced squamous cell cancer of the cervix. *J Clin Oncol* 2002;20:966-72.
- NCCN Clinical Guideline in Oncology. Cervical Cancer Version 2. 2015. Available online: http://www.nccn.org/professionals/physician_gls/pdf/cervical.pdf
- Cervical Cancer Treatment(PDQ®). Available online: <http://www.cancer.gov/cancertopics/pdq/treatment/cervical/Patient/page5>
- Colombo N, Carinelli S, Colombo A, et al. Cervical cancer: ESMO Clinical Practice Guidelines for diagnosis, treatment and follow-up. *Ann Oncol* 2012;23:vii27-32.
- Cervical carcinoma. Available online: <http://www.ago-online.de/de/infotehk-fuer-aerzte/leitlinienempfehlungen/uterus/>
- Green JA, Kirwan JM, Tierney JF, et al. Survival and recurrence after concomitant chemotherapy and radiotherapy for cancer of the uterine cervix: a systematic review and meta-analysis. *Lancet* 2001;358:781-6.
- Chemoradiotherapy for Cervical Cancer Meta-Analysis Collaboration. Reducing uncertainties about the effects of chemoradiotherapy for cervical cancer: a systematic review and meta-analysis of individual patient data from 18 randomized trials. *J Clin Oncol* 2008;26:5802-12.
- Mikami M, Aoki Y, Sakamoto M, et al. Surgical principles for managing stage IB2, IIA2, and IIB uterine cervical cancer (Bulky Tumors) in Japan: a survey of the Japanese Gynecologic Oncology Group. *Int J Gynecol Cancer* 2014;24:1333-40.
- Cikaric S, Petrovic-Stupar S, Marjanov I, et al. Radiotherapy vs. radiotherapy + chemotherapy of advanced cervical cancer: regression of tumour, early and late sequelae, relapses of disease and 3 years survival (the third phase). *European Journal of Cancer Supplements* 2005;3:266.
- Parker K, Gallop-Evans E, Hanna L, et al. Five years' experience treating locally advanced cervical cancer with concurrent chemoradiotherapy and high-dose-rate brachytherapy: results from a single institution. *Int J Radiat Oncol Biol Phys* 2009;74:140-6.
- Lim A, Sia S. Outcomes of chemoradiotherapy in cervical cancer--the Western Australian experience. *Int J Radiat Oncol Biol Phys* 2012;82:1431-8.
- Endo D, Todo Y, Okamoto K, et al. Prognostic factors for patients with cervical cancer treated with concurrent chemoradiotherapy: a retrospective analysis in a Japanese cohort. *J Gynecol Oncol* 2015;26:12-8.
- Kim TE, Park BJ, Kwack HS, et al. Outcomes and prognostic factors of cervical cancer after concurrent chemoradiation. *J Obstet Gynaecol Res* 2012;38:1315-20.
- Kudaka W, Nagai Y, Toita T, et al. Long-term results and

- prognostic factors in patients with stage III-IVA squamous cell carcinoma of the cervix treated with concurrent chemoradiotherapy from a single institution study. *Int J Clin Oncol* 2013;18:916-21.
22. Perez CA, Grigsby PW, Castro-Vita H, et al. Carcinoma of the uterine cervix. I. Impact of prolongation of overall treatment time and timing of brachytherapy on outcome of radiation therapy. *Int J Radiat Oncol Biol Phys* 1995;32:1275-88.
 23. Bonomi P, Blessing JA, Stehman FB, et al. Randomized trial of three cisplatin dose schedules in squamous-cell carcinoma of the cervix: a Gynecologic Oncology Group study. *J Clin Oncol* 1985;3:1079-85.
 24. Thigpen T, Shingleton H, Homesley H, et al. cis-Dichlorodiammineplatinum(II) in the treatment of gynecologic malignancies: phase II trials by the Gynecologic Oncology Group. *Cancer Treat Rep* 1979;63:1549-55.
 25. Ryu SY, Lee WM, Kim K, et al. Randomized clinical trial of weekly vs. triweekly cisplatin-based chemotherapy concurrent with radiotherapy in the treatment of locally advanced cervical cancer. *Int J Radiat Oncol Biol Phys* 2011;81:e577-81.
 26. Azria E, Morice P, Haie-Meder C, et al. Results of hysterectomy in patients with bulky residual disease at the end of chemoradiotherapy for stage IB2/II cervical carcinoma. *Ann Surg Oncol* 2005;12:332-7.
 27. Houvenaeghel G, Lelievre L, Gonzague-Casabianca L, et al. Long-term survival after concomitant chemoradiotherapy prior to surgery in advanced cervical carcinoma. *Gynecol Oncol* 2006;100:338-43.
 28. Mariagrazia D, Anna F, Gabriella F, et al. Preoperative chemoradiotherapy in locally advanced cervical cancer: long-term outcome and complications. *Gynecol Oncol* 2005;99:S166-70.
 29. Classe JM, Rauch P, Rodier JF, et al. Surgery after concurrent chemoradiotherapy and brachytherapy for the treatment of advanced cervical cancer: morbidity and outcome: results of a multicenter study of the GCCLCC (Groupe des Chirurgiens de Centre de Lutte Contre le Cancer). *Gynecol Oncol* 2006;102:523-9.
 30. Ferrandina G, Legge F, Fagotti A, et al. Preoperative concomitant chemoradiotherapy in locally advanced cervical cancer: safety, outcome, and prognostic measures. *Gynecol Oncol* 2007;107:S127-32.
 31. Delpech Y, Haie-Meder C, Rey A, et al. Para-aortic involvement and interest of para-aortic lymphadenectomy after chemoradiation therapy in patients with stage IB2 and II cervical carcinoma radiologically confined to the pelvic cavity. *Ann Surg Oncol* 2007;14:3223-31.
 32. Huguet F, Cojocariu OM, Levy P, et al. Preoperative concurrent radiation therapy and chemotherapy for bulky stage IB2, IIA, and IIB carcinoma of the uterine cervix with proximal parametrial invasion. *Int J Radiat Oncol Biol Phys* 2008;72:1508-15.
 33. Motton S, Houvenaeghel G, Delannes M, et al. Results of surgery after concurrent chemoradiotherapy in advanced cervical cancer: comparison of extended hysterectomy and extrafascial hysterectomy. *Int J Gynecol Cancer* 2010;20:268-75.
 34. Legge F, Margariti PA, Lucidi A, et al. Completion surgery after concomitant chemoradiation in obese women with locally advanced cervical cancer: Evaluation of toxicity and outcome measures. *Acta Oncol* 2013;52:166-73.
 35. Sun L, Sheng X, Jiang J, et al. Surgical morbidity and oncologic results after concurrent chemoradiation therapy for advanced cervical cancer. *Int J Gynaecol Obstet* 2014;125:111-5.
 36. Dueñas-González A, Zarbá JJ, et al. Phase III, open-label, randomized study comparing concurrent gemcitabine plus cisplatin and radiation followed by adjuvant gemcitabine and cisplatin versus concurrent cisplatin and radiation in patients with stage IIB to IVA carcinoma of the cervix. *J Clin Oncol* 2011;29:1678-85.
 37. Tangjitgamol S, Katanyoo K, Laopaiboon M, et al. Adjuvant chemotherapy after concurrent chemoradiation for locally advanced cervical cancer. *Cochrane Database Syst Rev* 2014;12:CD010401.
 38. McCormack M, Kadalayil L, Hackshaw A, et al. A phase II study of weekly neoadjuvant chemotherapy followed by radical chemoradiation for locally advanced cervical cancer. *Br J Cancer* 2013;108:2464-9.

Cite this article as: Todo Y, Watari H. Concurrent chemoradiotherapy for cervical cancer: background including evidence-based data, pitfalls of the data, limitation of treatment in certain groups. *Chin J Cancer Res* 2016;28(2):221-227. doi: 10.21147/j.issn.1000-9604.2016.02.10