

## Case Rep Oncol 2015;8:153-158

DOI: 10.1159/000380943 Published online: March 7, 2015 © 2015 S. Karger AG, Basel 1662–6575/15/0081–0153\$39.50/0 www.karger.com/cro



This is an Open Access article licensed under the terms of the Creative Commons Attribution-NonCommercial 3.0 Unported license (CC BY-NC) (www.karger.com/OA-license), applicable to the online version of the article only. Distribution permitted for non-commercial purposes only.

# Large Cell Neuroendocrine Carcinoma of the Lung with Cancer-Associated Retinopathy

Takahiko Nakamura<sup>a</sup> Yasuhito Fujisaka<sup>c, d</sup> Yosuke Tamura<sup>a</sup> Hiroyuki Tsuji<sup>a</sup> Ninso Matsunaga<sup>a</sup> Shuhei Yoshida<sup>a</sup> Masafumi Imanishi<sup>a</sup> Kazuhiko Fujita<sup>a</sup> Soichiro Ikeda<sup>a</sup> Hidehiro Oku<sup>b</sup> Isao Goto<sup>a</sup> Tsunehiko Ikeda<sup>b</sup> Toshiaki Hanafusa<sup>a</sup>

Departments of <sup>a</sup>Internal Medicine (I) and <sup>b</sup>Ophthalmology, Osaka Medical College, <sup>c</sup>Clinical Research Center, and <sup>d</sup>Cancer Center, Osaka Medical College Hospital, Osaka, Japan

## **Key Words**

 $Large\ cell\ neuroendocrine\ carcinoma\cdot Cancer-associated\ retinopathy\cdot Anti-recoverin\ antibodies$ 

## **Abstract**

We report a rare case of large cell neuroendocrine carcinoma (LCNEC) of the lung with cancer-associated retinopathy (CAR). To our knowledge, only two cases of LCNEC with CAR have been reported, one in 1995 and another in 2013. CAR, typically associated with small cell lung cancer (SCLC), is one of the paraneoplastic syndromes with deterioration of visual acuity, visual field constriction, and photophobia. CAR is caused by an autoimmune system reaction against the same antigen in the tumor and retinal photoreceptor cells. To diagnose CAR, genetic retinal dystrophies or any other medical causes of retinopathy should be excluded, but there are no standard diagnostic criteria. Anti-retinal antibodies are known to be positive in CAR patients, and anti-recoverin antibodies are thought to be sensitive and specific to CAR. In our case, anti-recoverin antibodies were not detected by serum tests, but CAR could be diagnosed on the basis of ophthalmological findings including clinical symptoms, electro-retinographic findings, and visual field tests. CAR with clinical features of rapid visual disorder should be considered in LCNEC patients as well as in SCLC patients.





Case F	Rep Oncol	2015;8:153	3–158

DOI: 10.1159/000380943

© 2015 S. Karger AG, Basel www.karger.com/cro

Nakamura et al.: Large Cell Neuroendocrine Carcinoma of the Lung with Cancer-Associated Retinopathy

#### Introduction

Cancer-associated retinopathy (CAR) is one of the paraneoplastic syndromes caused by the autoimmune reactions against the retinal photoreceptor cells. Sawyer et al. [1] reported the first case of CAR in 1976. The exact incidence of CAR with lung cancer has not been reported. According to some papers, CAR was mainly complicated with small cell lung cancer (SCLC). This is the third case of CAR complicated with large cell neuroendocrine carcinoma (LCNEC).

## **Case Presentation**

A previously healthy 59-year-old man was referred to our hospital complaining of a rapid visual disorder in the dark, photophobia, and impaired visual field appearing within 1 week in August 2013. He had smoked 20 cigarettes per day for 42 years. His visual field test showed marked constriction of visual field in both eyes (fig. 1). Visual acuities measured in the light were 20/20 in both eyes. On funduscopic examination, no remarkable abnormalities were recognized either in the optic nerves or the macular regions. However, narrowing of the retinal arteries was observed (fig. 2a). Electroretinography (ERG) was performed following the International Society for Clinical Electrophysiology of Vision (ISCEV) standard protocol [2], which demonstrated that photoreceptors, especially rods, were massively damaged. The dark-adapted ERG showed that the amplitudes of a- and b-waves were almost extinguished (fig. 2b). Rapid progression of visual disorder and characteristic ophthalmological findings led us to consider a possibility of CAR.

A roentgenogram of the chest and a CT scan showed swelling of the right hilar lymph nodes and pleural thickening in the right middle lobe (fig. 3a). LCNEC was detected in a tissue sample from thickening pleura. From histological and imaging results LCNEC of the lung with CAR was diagnosed. Clinical stage was cT2aN1M1a, stage IV.

First-line chemotherapy with cisplatin (CDDP) and irinotecan (CPT-11) was performed from September 30, 2013 to March 12, 2014. After 1 cycle of chemotherapy, the patient experienced remarkable tumor shrinkage (fig. 3b). After 2 cycles of chemotherapy, he showed complete response. The visual field test on December 11, 2013, showed improvement of the visual field defect, but photophobia still remained. When regression of the primary lesion was revealed by a follow-up CT scan after 5 cycles of chemotherapy on June 20, 2014, visual disorder had not worsened. Second-line chemotherapy with amrubicin, which is a topoisomerase II inhibitor, was performed from June 25 to January 26, 2015. The best response of amrubicin was stable disease, and the therapy was continued. During this second-line chemotherapy, visual function has been stable.

#### Discussion

Since the WHO Classification of Tumors 3rd Edition (2004) [3], LCNEC has been added as a subtype of large cell carcinoma. Biological characteristics of LCNEC resemble those of small cell carcinoma [4]. LCNEC produces common antigen to the nervous system and is most likely to cause paraneoplastic neurological disease as well as SCLC.

CAR is one of the paraneoplastic syndromes, which is characterized by the degeneration of retinal photoreceptor cells and caused by an autoimmune reaction against the same antigen in tumor and retinal photoreceptor cells. CAR is typically associated with SCLC rather







Case	Rep	Oncol	2015;8:1	53-158
Cusc	1 (CP	Oncor	2010,0.1.	JJ <u>1</u> JU

DOI: 10.1159/000380943

© 2015 S. Karger AG, Basel www.karger.com/cro

Nakamura et al.: Large Cell Neuroendocrine Carcinoma of the Lung with Cancer-Associated Retinopathy

than non-small SCLC [5]. Only two cases of LCNEC with CAR have been reported so far, one by Stanford et al. in 1995 [6] and another by Isaka et al. in 2013 [7].

There are no standard diagnostic criteria for CAR. To diagnose CAR on physical examination, especially ophthalmological findings are very important, and visual disorder typically occurs before the diagnosis of carcinoma. Progression of visual disturbance (night blindness, photophobia, and constriction of visual field) and deterioration of ERG were identified in this case. The fundus appeared unremarkable with vascular attenuation. Visual disturbance, visual field loss, and attenuated retinal arteriole caliber have been suggested the major triad to consider CAR [8]. Although anti-recoverin antibodies are a useful marker to diagnose CAR [9], a positive rate of anti-recoverin antibodies in the first test is about 60% [10]. In the present case, we could diagnose CAR from characteristic ophthalmologic findings and clinical course, even without the detection of anti-recoverin antibody.

There is no established treatment protocol for CAR. An immunosuppressant, a plasmapheresis, or a combination therapy of these has shown efficacy in some case reports. These reports suggested that the improvement of visual function does not necessarily correlate with the response to chemotherapy [11]. In our case, combination chemotherapy with CDDP and irinotecan as a first-line therapy was performed. As a result, the patient experienced complete response for LCNEC and improvement of visual function, especially of visual field defect.

#### Conclusion

CAR should be considered in LCNEC patients as well as SCLC patients with clinical features of rapid visual disorder.

## **Disclosure Statement**

The authors have no conflicts of interest to disclose.

#### References

- 1 Sawyer RA, Selhorst JB, Zimmerman LE, Hoyt WF: Blindness caused by photoreceptor degeneration as a remote effect of cancer. Am J Ophthalmol 1976;81:606–613.
- 2 Marmor MF, Fulton AB, Holder GE, Miyake Y, Brigell M, Bach M: ISCEV Standard for full-field clinical electroretinography (2008 update). Doc Ophthalmol 2009;118:69–77.
- 3 Travis WD, Brambilla E, Muller-Hermelink HK, Harris CC (eds): Pathology and Genetics of Tumours of the Lung, Pleura, Thymus and Heart. IARC Press, 2004.
- 4 den Bakker MA, Willemsen S, Grunberg K, Noorduijin LA, van Oosterhout MF, van Suylen RJ, Timens W, Vrugt B, Wiersma-van Tilburg A, Thunnissen FB: Small cell carcinoma of the lung and large cell neuroendocrine carcinoma interobserver variability. Histopathology 2010;56:356–363.
- 5 Darnell RB, Posner JB: Paraneoplastic syndromes involving the nervous system. N Engl J Med 2003;349:1543–1554.
- 6 Stanford MR, Edelsten CE, Hughes JD, Sanders MD, Brooks CI, Mitchell D, Sheppard MN: Paraneoplastic retinopathy in association with large cell neuroendocrine bronchial carcinoma. Br J Ophthalmol 1995;79:617–620.
- 7 Isaka M, Kubota T, Sakai M, Yamane T, Ohnishi H, Yokoyama A: Cancer-associated retinopathy in a patient with large-cell neuroendocrine carcinoma of the lung. Kokyuukigakkaizasshi 2013;2:39–43.
- 8 Jacobson DM, Thirkill CE, Tipping SJ: A clinical triad to diagnose paraneoplastic retinopathy. Ann Neurol 1990;28:162–167.





Case Rep Oncol 2015;8:153–158				
DOI: 10.1159/000380943	© 2015 S. Karger AG, Basel www.karger.com/cro			

Nakamura et al.: Large Cell Neuroendocrine Carcinoma of the Lung with Cancer-Associated Retinopathy

- 9 Thirkill CE, FitzGerald P, Sergott RC, Roth AM, Tyler NK, Keltner JL: Cancer-associated retinopathy (CAR syndrome) with antibodies reacting with retinal, optic-nerve, and cancer cells. N Engl J Med 1989;321:1589–1594.
- 10 Ohguro H, Yokoi Y, Ohguro I, Mamiya K, Ishikawa F, Yamazaki H, Metoki T, Takano Y, Ito T, Nakazawa M: Clinical and immunologic aspects of cancer-associated retinopathy. Am J Ophthalmol 2004;137:1117–1119.
- 11 Kosuke K, Hiroyuki N, Koji K, Hisanaga Y, Gen S, Katsuyuki K, Takeshi M: Cancer-associated retinopathy during treatment for small-cell lung carcinoma. Internal Med 1999;38:597–601.

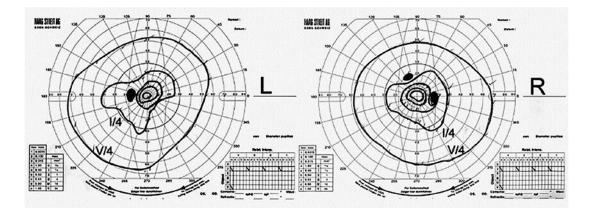

Fig. 1. The Goldman visual field test showed constriction of visual fields in both eyes.



_	_			
(ase	Ren	()ncol	2015:8:1	53-158

DOI: 10.1159/000380943

© 2015 S. Karger AG, Basel www.karger.com/cro

Nakamura et al.: Large Cell Neuroendocrine Carcinoma of the Lung with Cancer-Associated Retinopathy

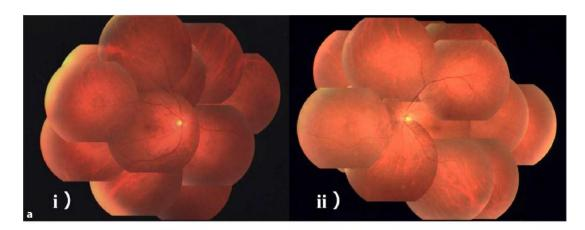

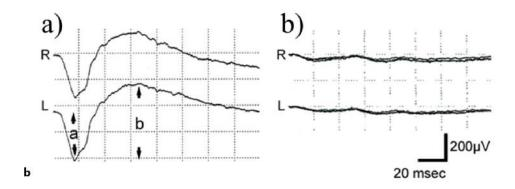

**Fig. 2.** Fundus pictures (a) and dark-adapted ERG (b). a Fundus pictures [(i) right eye, (ii) left eye] appear nearly normal with vascular attenuation. b Dark-adapted ERG from a healthy subject (a) and from this case (b). ERG of our patient showed an extinguished pattern.



Case Rep Oncol 2015;8:153-158

DOI: 10.1159/000380943

© 2015 S. Karger AG, Basel www.karger.com/cro

Nakamura et al.: Large Cell Neuroendocrine Carcinoma of the Lung with Cancer-Associated Retinopathy

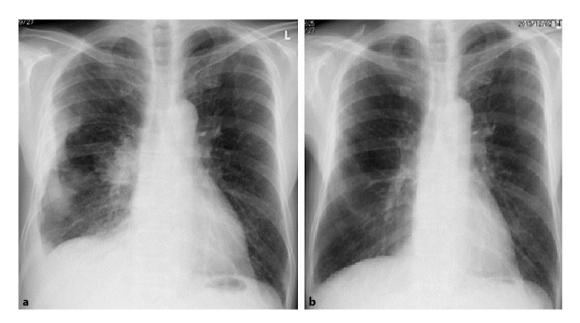

**Fig. 3.** Roentgenogram of the chest. **a** Pretreatment and **b** after 2 cycles of first-line chemotherapy (CDDP and irinotecan). A pretreatment roentgenogram revealed swelling of the right hilum and pleural thickening in the right middle lobe. After chemotherapy, the tumors markedly shrank.