

Clinical value of diascopy and other non-invasive techniques on differential diagnosis algorithms of oral pigmentations: A systematic review

Daniel Pérez-López ¹, Maite Pena-Cristóbal ², Eva-María Otero-Rey ³, Inmaculada Tomás ⁴, Andrés Blanco-Carrión ⁵

¹ PhD Student, Facultade de Medicina e Odontoloxía, Departamento de Estomatoloxía, Universidade de Santiago de Compostela, Spain

² Postgraduate Student, Facultade de Medicina e Odontoloxía, Departamento de Estomatoloxía, Universidade de Santiago de Compostela, Spain

³ PhD, Facultade de Medicina e Odontoloxía, Departamento de Estomatoloxía, Universidade de Santiago de Compostela, Spain

⁴ Senior Lecturer, Oral Sciences Research Group, Facultade de Medicina e Odontoloxía, Departamento de Estomatoloxía, Universidade de Santiago de Compostela, Spain

⁵ Senior Lecturer, GI-1319, Facultade de Medicina e Odontoloxía, Departamento de Estomatoloxía, Universidade de Santiago de Compostela, Spain

Correspondence:

Facultade de Odontoloxía, rúa Entrerrios s/n,
15782, Santiago de Compostela, Galicia, Spain
daniel.perez.lopez@rai.usc.es

Pérez-López D, Pena-Cristóbal M, Otero-Rey EM, Tomás I, Blanco-Carrión A. Clinical value of diascopy and other non-invasive techniques on differential diagnosis algorithms of oral pigmentations: A systematic review. J Clin Exp Dent. 2016;8(4):e448-58.
<http://www.medicinaoral.com/odo/volumenes/v8i4/jcedv8i4p448.pdf>

Received: 28/01/2016
Accepted: 10/02/2016

Article Number: 53005 <http://www.medicinaoral.com/odo/indice.htm>
© Medicina Oral S. L. C.I.F. B 96689336 - eISSN: 1989-5488
eMail: jced@jced.es
Indexed in:
PubMed
PubMed Central® (PMC)
Scopus
DOI® System

Abstract

Objectives: To determine the diagnostic value of diascopy and other non-invasive clinical aids on recent differential diagnosis algorithms of oral mucosal pigmentations affecting subjects of any age.

Material and Methods: Data Sources: this systematic review was conducted by searching PubMed, Scopus, Dentistry & Oral Sciences Source and the Cochrane Library (2000-2015); Study Selection: two reviewers independently selected all types of English articles describing differential diagnosis algorithms of oral pigmentations and checked the references of finally included papers; Data Extraction: one reviewer performed the data extraction and quality assessment based on previously defined fields while the other reviewer checked their validity.

Results: Data Synthesis: eight narrative reviews and one single case report met the inclusion criteria. Diascopy was used on six algorithms (66.67%) and X-ray was included once (11.11%; 44.44% with text mentions); these were considered helpful tools in the diagnosis of intravascular and exogenous pigmentations, respectively. Surface rubbing was described once in the text (11.11%).

Conclusions: Diascopy was the most applied method followed by X-ray and surface rubbing. The limited scope of these procedures only makes them useful when a positive result is obtained, turning biopsy into the most recommended technique when diagnosis cannot be established on clinical grounds alone.

Key words: Algorithm, differential diagnosis, flow chart, oral mucosa, oral pigmentation, systematic review.

Introduction

Oral mucosal pigmentations are relatively common in daily dental practice and usually mean a diagnostic challenge for clinicians (1-3).

In this sense, diascopy has been proposed as a possible diagnostic tool for this type of conditions, being defined as a procedure of removing the camouflaging effect of congested blood to reveal the true colour of underlying lesions (4). This is done by means of a glass or plastic diascope, usually a microscopic slide, pressed against a cutaneous or mucous lesion (4-6). Its characteristic blanching effect is due to the phenomenon of blood dissipating intravascularly under compression, giving the tissue a pale appearance (4,7,8). Even though dermatologists regularly use epiluminescence microscopy in the early diagnosis of malignant melanoma and pigmented skin lesions, magnified or unmagnified diascopy is sometimes applied on large cutaneous pigmentations (5,6,9-12). In dentistry, its most common application consists of obtaining a positive result for blanchability to potentially identify the intravascular nature of oral pigmented lesions; however, not all intravascular conditions seem to comply with this rule (4). This is of utmost importance for an accurate diagnosis and the appropriate management of oral pigmentations. In view of the lack of any study that has methodologically assessed the current clinical value of diascopy and other non-invasive clinical aids on this kind of lesions, this new systematic review has been conducted to provide scientific evidence on this field.

-The following objectives were addressed:

- Primary: to determine the current diagnostic value of diascopy on the differential diagnosis of oral mucosal pigmentations, all types of recently published articles that described a differential diagnosis algorithm about such lesions in which this diagnostic technique was present were reviewed, against those that did not use it, aimed at subjects of any age affected by these oral conditions.

- Secondary: to determine the diagnostic value of other non-invasive clinical aids on the previously mentioned differential diagnosis flow charts, as well as the most recommended method to reach a definitive diagnosis.

Material and Methods

- Protocol

This systematic review was conducted according to a previously established protocol. Likewise, the PRISMA Statement recommended items were addressed whenever possible (13).

- Eligibility criteria

Types of studies: all kind of recently published articles describing differential diagnosis flow charts of oral mucosal pigmentations, including diascopy or not as a diagnostic step were considered. Only the most mentioned

lesions in several related review articles were taken into account (2,3,14,15), to which haemangiolympangioma, peripheral giant cell granuloma and thrombus were added based on the authors' experience (Table 1). Furthermore, non-English papers were excluded (16) and a 15-year period was established to conduct the review.

Table 1. Oral pigmentations considered on study screening.

Endogenous pigmentations	<u>Non-melanin-related lesions</u>
<u>Melanin-related lesions</u>	<i>Vascular</i>
<i>Melanotic</i>	Extravascular conditions
Physiologic pigmentation	Petechia
Post-inflammatory	Ecchymosis
Smoker's melanosis	Hematoma
Oral melanotic macule	Peripheral giant cell granuloma
Endocrine disorders	Kaposi's sarcoma
Addison's disease	Intravascular conditions
Addisonian pigmentation	Haemangioma
Melasma	Vascular malformation ¹
Hyperthyroidism	Telangiectasia ²
Syndromes	Varix/thrombus
Peutz-Jeghers syndrome	
Multiple	<i>Lymphatic or lymphatic/vascular</i>
neurofibromatosis	Lymphangioma
Albright syndrome	Haemangiolympangioma
Laugier-Hunziker syndrome	<i>Salivary</i>
HIV melanosis	Mucocele
<i>Melanocytic</i>	Ranula
Melanoacanthoma	<u>Systemic-related pigmentations</u>
Nevi	<u>(vascular/melanotic)</u>
Lentigo	Hemochromatosis
Melanoma	
Exogenous pigmentations	
Amalgam tattoo	Heavy metal pigmentation
Other foreign bodies	Drug-induced pigmentation
tattoos	

¹ Considering Sturge-Weber syndrome; ² Considering Rendu-Osler-Weber and CREST syndromes.

Types of participants: subjects of any age affected by oral mucosal pigmentations.

Types of intervention: application of diascopy or other non-invasive clinical aids on oral mucosal pigmentations.

Types of comparator: no application of diascopy or other non-invasive clinical aids on such lesions.

Types of outcome measures: 1. Primary: the diagnostic value of diascopy on current differential diagnosis protocols of oral mucosal pigmentations; 2. Secondary: the diagnostic value of other non-invasive clinical techniques on these protocols and the most recommended method to achieve a definitive diagnosis.

- Information sources

Four electronic databases were searched: PubMed (National Center for Biotechnology Information, U.S. Natio-

nal Library of Medicine, National Institutes of Health), Dentistry & Oral Sciences Source, DOSS (EBSCO Host), and the Cochrane Library (Wiley Online Library) and Scopus (Elsevier). A time filter was imposed from 1 January 2000 to 25 May 2015 and all the databases were researched up to 1 June 2015 (a total period of 15 years and five months). No language filter was imposed in this phase. Reference checking of finally included articles was also performed. Additionally, authors of these finally selected papers were contacted to clarify doubtful information, absent data and confirm the extracted evidence. The search protocol was developed and conducted by one of the reviewers (DPL), once it was validated by the group.

- Search

The following search terms were used to search the four databases: oral cavity, oral mucosa, pigmented, pigmentation, pigmentations, vascular, discoloration, discolorations, discolouration, discolourations, hyperpigmentation, hyperpigmentations, lesion, lesions, diagnosis, flow chart, protocol, differential diagnosis, algorithm, and guide. The search strategy for each database was previously specified in the systematic review protocol.

- Study selection

Once the articles were retrieved from each of the four databases and the duplicates were dismissed by one of the reviewers (DPL), the eligibility assessment of all the references was independently carried out by two reviewers (DPL and MPC). As a first step, the titles and abstracts were screened by language and inclusion criteria. Then, the full texts of potentially relevant studies were examined for inclusion criteria compliance. Reference checking of finally included studies was first performed by title; if the corresponding abstracts were considered suitable, the full texts were examined. When titles and abstracts did not provide enough information to make a decision or the abstracts were not available but the titles were considered suspicious of being related to the purposes of the review, the respective full articles were assessed. Reasons for exclusion were stated at each stage, except for title selection during reference checking. Disagreements between reviewers were solved by consensus at each step. If the two reviewers did not agree, a third investigator (IT) was contacted.

- Data collection process

A data extraction sheet based on *a priori* established data items was developed and accordingly modified after pilot-testing it on three of the finally included studies. On this occasion, only one of the reviewers (DPL) extracted the data from the corresponding studies while the other reviewer (MPC) checked its validity. Again, disagreements were solved by consensus. If no agreement could be reached, a third investigator (IT) was consulted.

As stated, authors of the finally included articles were contacted to obtain ambiguous or absent data, as well as to confirm the performed data extraction.

- Data items

Information was extracted from each included study on: 1) Study design: justification, aims, type of study according to previously reported classification (17), type and language of cited documents, and funding.

2) Participants: features of the population for which the differential diagnosis protocol was developed, type of included lesions, and features of case reports, if present.

3) Intervention/comparator: main aspect that determines the first step on the differential diagnosis protocol; presence of diascopy, at which level and type of lesions; and presence of other clinical diagnostic techniques, at which level and type of lesions.

4) Outcomes: diagnostic value of diascopy and other non-invasive clinical techniques applied on the included protocols, as well as the most recommended method for reaching a definitive diagnosis, and other conclusions.

As already reported, the data extraction sheet was developed *a priori*, but three additional items were added after reading the finally included articles. It was decided to include the type and language of the documents cited on finally included papers to provide information about what kind of data they were based on. Likewise, the assessment of the main aspect or procedure that determined the first step on each of the differential diagnosis protocols was introduced since it was considered to be a very useful contribution to daily dental practice.

- Quality assessment

Since the finally included studies were expected to mainly consist of narrative reviews, risk of bias assessment was not considered. For this reason, their "quality" was assessed through a self-designed checklist based on six parameters that were considered important for their clinical application. Based on the authors' clinical experience, three features related to the algorithm *per se* and another one focused on the article text were initially proposed for the quality appraisal: one classificatory aspect per step (to allow establishing a hierarchical diagnostic process), self-explanation of each step (clearly described clinical aspects or techniques to ease its implementation), presence of distinctly specified lesions (to clarify which types of lesions clinicians should mainly consider with each protocol) and description of outstanding malignancies in text (to alert clinicians to base the differential diagnosis on their exclusion). This checklist was modified after completely reading the articles selected by screening titles and abstracts, with two more text parameters added: thorough explanation of the algorithm (to reinforce its understanding and solve any doubt from its isolated assessment) and clearly stated algorithm limitations (to become aware of its scope).

As in the data collection process, the quality assessment was performed by one of the reviewers (DPL), while the other reviewer (MPC) checked its validity. In the case of several flow charts, only algorithms based on oral pig-

mentations were considered. Disagreements were solved by consensus. If no agreement could be reached, a third investigator (IT) took part.

- Summary measures and synthesis of results

A descriptive data analysis was performed. The following aspects were considered: the percentage of studies applying diascopy or other non-invasive clinical techniques (either in protocols or in protocol/text combination), the most recommended method for a definitive diagnosis and its percentage of use (regardless of its place of mention), and the different main aspects or procedures that determined the first step in the several algorithms and their prevalence (either individually or coupled with others) (Table 2).

Results

- Study selection

A total of nine studies were finally included in the review. The searches of PubMed, Scopus, DOSS and the Cochrane Library databases provided a total of 172 studies. After adjusting for duplicates, 155 remained. Of these,

137 studies were discarded after reviewing their titles and abstracts since it was considered that they did not meet the inclusion criteria. The exclusion criteria in this phase were classified into four groups: group 1 (n= 41), involving studies that mentioned the previously reported included lesions without evidence of a differential diagnosis flow chart; group 2 (n= 26), in relation to studies that described other oral lesions (distinct from caries); group 3 (n= 60), comprising studies of other medical disciplines, congress abstracts, articles related to caries or not focused on differential diagnosis (regardless of the type of lesions assessed), lesions beyond the limits of the oral cavity, and miscellaneous; and group 4 (n= 10), concerning non-English studies. Thus, 18 studies were selected for the full texts to be read. It appeared that ten studies did not meet the inclusion criteria and another one could not be retrieved, so seven articles were included in the systematic review from the database electronic search. Additionally, seven studies were also considered for full text reading by checking the references of the seven studies mentioned above; five of them were

Table 2. Results of individual studies and synthesis, in chronological order.

Included studies	Diascopy	Other clinical aids	Definitive diagnosis	1 st aspect/procedure
Flaitz, 2000 (18)	Yes	No	Biopsy	Colouration
Carpenter and Rudd, 2000 (19)	Yes	X-ray ¹	Biopsy	Colouration
Rudd <i>et al.</i> , 2001 (4)	Yes	No	Biopsy	Colouration ²
Coleman <i>et al.</i> , 2002 (20)	Yes	No	Biopsy	Colouration/distribution
Kauzman <i>et al.</i> , 2004 (21)	Yes	X-ray	Biopsy	Distribution
Meleti <i>et al.</i> , 2008 (22)	No	X-ray	Biopsy	Medical history/colouration ³
Müller, 2010 (1)	No	X-ray	Biopsy	Distribution
Vachiramon and McMichael, 2012 (23)	Yes ⁴	No	Biopsy	Colouration/diascopy ⁴
Pai <i>et al.</i> , 2012 (24)	No	Surface rubbing	Biopsy	Medical history
TOTAL	Yes: 6/9 (66.67%)	X-ray ¹ : 1/9 (11.11%), and combined: 4/9 (44.44%) Surface rubbing: 1/9 (11.11%)	Biopsy: 9/9 (100%)	Colouration alone: 3/9 (33.33%), and combined: 6/9 (66.67%) Distribution alone: 2/9 (22.22%), and combined: 3/9 (33.33%) Medical history alone: 1/9 (11.11%), and combined: 2/9 (22.22%) Combined diascopy: 1/9 (11.11%)

Combined: sum of times a specific procedure or clinical aspect is considered, either alone or together with others.

¹ The unique “X-ray” mentioned in an algorithm. The remaining “X-ray” and surface rubbing were included in the respective texts.

² Information assumed from the text, but not confirmed.

³ Information provided by the authors, who were contacted by email.

⁴ Information provided by Dr Vasanop Vachiramon, who was contacted by email.

excluded for not providing a differential diagnosis flow chart. Therefore, a total of nine studies were finally included in our review (Fig. 1).

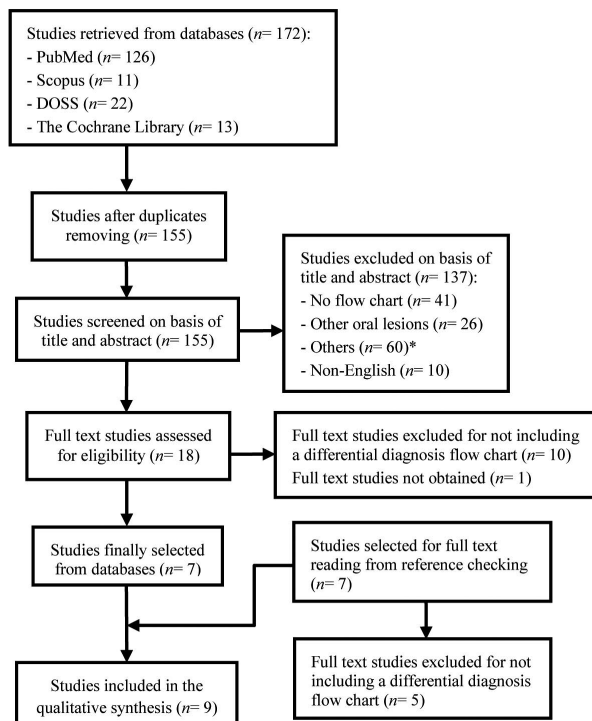

Fig. 1. Flow of information through the different phases of the systematic review. *Comprising studies of other medical disciplines, congress abstracts, articles related to caries or not focused on differential diagnosis (regardless of the type of lesions assessed), lesions beyond the limits of the oral cavity, and miscellaneous.

Eight authors of the included articles were contacted by email for further information, mainly related to the funding source, population features and the main aspect or procedure that determined the first step in the differential diagnosis algorithms. Likewise, the same authors were contacted to verify the accuracy of the extracted data by sending them a copy of the respective draft chart by email. All authors responded, with one exception that provided the first-stage information without subsequently confirming the data extraction. The whole process was performed by one of the reviewers (DPL).

- Study characteristics (Table 3, Table 3 continue, Table 3 continue-1)

•Study design

The nine studies finally selected for the qualitative assessment consisted of eight narrative reviews (1,4,18-23) and one single case report (24). One narrative review was followed by a case series of three melanin-related oral pigmentations (21) and the oral melanoma case report was followed by a narrative review mainly based on this entity (24). Almost all of the included studies arose from the large variety of mucosal pigmentations

that may appear in the oral cavity and their challenging differential diagnosis, with the main purpose of helping clinicians identify and manage them. Within these studies, the greatest part of the cited documents was in English and mainly comprised of published articles on the global calculation; nonetheless, some papers individually showed the same or greater number of book citations than published articles (4,18-20). Only one study had a funding source (20).

•Participants

With the exception of two articles (18,22) that were respectively focused on children and adolescents and on subjects from an outpatient clinic of Oral and Maxillofacial Surgery, the remaining papers (1,4,19-21,23,24) did not specify the features of the population beneficiary of the differential diagnosis protocols beyond subjects affected by the corresponding included oral lesions.

Lesions included in the algorithms varied from just oral pigmentations, either focal or multifocal/diffuse, melanin or non-melanin related (1,4,19,21-24), to oral pigmentations coupled with white lesions, ulcerative conditions and tissue enlargements (18,20).

As already mentioned, one article reported three cases of oral pigmentations histopathologically diagnosed as compound nevus, melanoacanthoma and melanoma, in a 28-year-old East Indian man, a 13-year-old East Indian male and a 77-year-old Asian man, respectively (21). Additionally, another article reported a case of malignant melanoma in a 58-year-old man diagnosed through its clinical appearance, fine needle aspiration cytology of the left submandibular lymph node, orthopantomograph, computed tomography and a complete haemogram (24).

•Intervention/comparator

Diascopy was used in six protocols (4,18-21,23), while only one algorithm reported the use of X-ray as a non-invasive clinical aid (19); nonetheless, the use of X-ray was mentioned more in text (1,21,22). Likewise, surface rubbing was mentioned once in the text in the diagnosis of oral malignant melanoma (24). Colour determination was the most frequently described first step amongst algorithms, either alone or combined (4,18-20,22,23).

•Outcomes

•Primary

Three articles stated briefly the diagnostic value of diascopy (4,19,21), while the other three studies that included this technique in their algorithms did not state its value anywhere (18,20,23).

•Secondary

Two articles briefly described the clinical value of X-ray (19,21), while the other two that mentioned its use did not state its value (1,22). Biopsy was recommended everywhere to reach a definitive diagnosis (1,4,18-24).

- Quality assessment (Table 4)

Only one study met all of the parameters assessed (21). One study met five of them (19) and the other two fulfil-

Table 3 . Characteristics of the included studies, in chronological order.

Source	Study design	Participants	Intervention/Comparator	Outcomes
Flaitz, 2000 (18)	<p><i>Justification:</i> extensive DD of OML, best summarised with the use of flow charts.</p> <p><i>Aims:</i> to draw attention to both common and unusual diseases with a paediatric onset.</p> <p><i>Type of study:</i> narrative review.</p> <p><i>Cited documents:</i> 7 (6 B, 1 PA).</p> <p><i>Cited documents language:</i> English.</p> <p><i>Funding:</i> none¹.</p>	<p><i>Population features:</i> children and adolescents with included lesions.</p> <p><i>Included lesions:</i> white, dark and ulcerative OML.</p> <p><i>Dark OML:</i> flat or elevated, focal (vascular, epithelial thinning, malignancies, reactive, cystic, melanin-related and exogenous) and multifocal/diffuse (vascular, infectious, immunologic, reactive, malignancies, syndromes, melanin-related and exogenous) (different algorithms).</p> <p><i>Case reports:</i> none. Illustrative images shown.</p>	<p><i>Main aspect or procedure in dark lesions:</i> the exact colouration (red or blue vs. pigmented² brown, grey or black).</p> <p><i>Diascopy:</i> 1st step on focal and multifocal or diffuse, red or blue lesions (intra vs. extravascular and other type of lesions).</p> <p><i>Other clinical aids:</i> not reported.</p>	<p><i>Diascopy:</i> although any explicit assessment is reported, in this study this technique is used as a diagnostic procedure for distinguishing between intravascular and other non-blanchable conditions, on focal and multifocal or diffuse, red or blue lesions.</p> <p><i>Biopsy</i> for a definitive diagnosis.</p> <p><i>Other:</i> erythroplakia does not blanch.</p>
Carpenter and Rudd, 2000 (19)	<p><i>Justification:</i> risk of malignancy, and importance of identification and proper management of focal, flat POM.</p> <p><i>Aims:</i> to assist the clinician in establishing a clinical approach to the diagnosis of focal, flat POM.</p> <p><i>Type of study:</i> narrative review.</p> <p><i>Cited documents:</i> 15 (7 B, 7 PA, 1 submitted).</p> <p><i>Cited documents language:</i> English.</p> <p><i>Funding:</i> none³.</p>	<p><i>Population features:</i> not directly specified. All people with the included lesions.</p> <p><i>Included lesions:</i> flat POM, mainly focal (vascular, epithelial thinning or dysplasia, endogenous² and exogenous) (in the algorithm).</p> <p><i>Case reports:</i> none. Illustrative images shown.</p>	<p><i>Main clinical aspect:</i> the exact colouration (red, blue or purple vs. brown or black).</p> <p><i>Diascopy:</i> 1st step on red, blue or purple focal, flat POM (intra vs. extravascular, epithelial thinning or dysplasia).</p> <p><i>Other clinical aids:</i> X-ray: 1st step on brown or black focal, flat POM (endogenous vs. exogenous pigmentations).</p>	<p><i>Diascopy</i> may often be helpful to distinguish intra from extravascular lesions, but the former may not blanch -large number of feeder vessels or small vascular lumens- (haemangioma or Kaposi's sarcoma).</p> <p>X-ray may be useful for differentiating endogenous from exogenous pigmentations, but the latter may not be detected -small particles-.</p> <p><i>Biopsy</i> for a definitive diagnosis.</p> <p><i>Other:</i> erythroplakia does not blanch.</p>
Rudd <i>et al.</i> , 2001 (4)	<p><i>Justification:</i> dentists can quickly determine the vascular nature of many OML by applying diascopy.</p> <p><i>Aims:</i> to describe the circumstances in which diascopy can be used in dental practice and what useful information it provides.</p> <p><i>Type of study:</i> narrative review.</p> <p><i>Cited documents:</i> 5 (3 B, 2 PA).</p> <p><i>Cited documents language:</i> English.</p> <p><i>Funding:</i> none³.</p>	<p><i>Population features:</i> not directly specified. All people with the included lesions.</p> <p><i>Included lesions:</i> focal POM of a vascular nature (in the algorithm).</p> <p><i>Case reports:</i> none. Illustrative images shown.</p>	<p><i>Main clinical aspect:</i> the exact colouration (red, bluish or purple vs. non-vascular⁵).</p> <p><i>Diascopy:</i> 1st step on POM of a vascular nature (intravascular vs. extravascular blood).</p> <p><i>Other clinical aids:</i> not reported.</p>	<p><i>Diascopy</i> can be a valuable adjunct to distinguish between erythema and purpura, although the former may not blanch -large number of small channels- (haemangioma) and to screen lesions for malignancy (Kaposi's sarcoma, melanoma and erythroplakia do not blanch). Limited scope.</p> <p><i>Biopsy</i> for a definitive diagnosis.</p>

Table 3 continue. Characteristics of the included studies, in chronological order.

<p>Coleman <i>et al.</i>, 2002 (20)</p>	<p><i>Justification:</i> the diagnosis of OSTL is a daily challenge for dentists and DD is the most effective approach. <i>Aims:</i> to provide a conceptual framework for understanding the DD strategy of OSTL, that is the basis of a designed DD computer program. <i>Type of study:</i> narrative review. <i>Cited documents:</i> 6 (5 B, 1 PA). <i>Cited documents language:</i> English. <i>Funding:</i> the Texas Cancer Council, the Dental Oncology Education Program and the Texas Dental Foundation.</p>	<p><i>Population features:</i> not directly specified. All people with the included lesions. <i>Included lesions:</i> white and dark OML, loss of mucosal integrity, and soft tissue enlargements. Dark OML: focal (vascular, epithelial thinning or dysplasia, melanin-related and exogenous) and multiple or diffuse (vascular, epithelial thinning, infectious, immunologic, nutritional, melanin-related and exogenous) (different algorithms). <i>Case reports:</i> none.</p>	<p><i>Main clinical aspect in dark lesions:</i> the combination of colour and distribution (isolated and multiple or diffuse red vs. isolated and multiple or diffuse pigmented⁷ brown, bluish or black). <i>Diascopy:</i> 1st step on isolated and multiple red OML (intra vs. extravascular, epithelial thinning or dysplasia, and malignancy). <i>Other clinical aids:</i> not reported.</p>	<p><i>Diascopy:</i> although any explicit assessment is reported, in this study diascopy is used as a diagnostic technique for distinguishing between intravascular and other type of non-blanchable OML. <i>Biopsy:</i> for a definitive diagnosis. <i>Other:</i> Kaposi's sarcoma and erythroplakia do not blanch.</p>
<p>Kauzman <i>et al.</i>, 2004 (21)</p>	<p><i>Justification:</i> POM are common, and the understanding of their causes and the appropriate evaluation of the patient are essential. <i>Aims:</i> to present an algorithm to guide the assessment of POM. <i>Type of study:</i> narrative review/case series. <i>Cited documents:</i> 33 (2 B, 31 PA). <i>Cited documents language:</i> English, 1 French. <i>Funding:</i> none⁶.</p>	<p><i>Population features:</i> not directly specified. All people with the included lesions. <i>Included lesions:</i> focal POM (vascular, melanin-related and exogenous) and diffuse or bilateral (melanin-related, vascular and exogenous) (in the algorithm). <i>Case reports</i> (3). Subjects referred to an Oral Pathology practice for consultation of a pigmented lesion⁷. A: 28-year-old East Indian man, focal dark brown lesion on right buccal mucosa. HD as compound nevus. B: 13-year-old East Indian male, multiple brown-black macules on both labial and buccal mucosae, and on the anterior tonsillar pillars, HD as melanocanthoma. C: 77-year-old Asian man, irregular greyish-black patch on the buccal and distal maxillary gingiva, HD as melanoma. Illustrative images shown.</p>	<p><i>Main clinical aspect:</i> distribution (focal vs. diffuse or bilateral). <i>Diascopy:</i> 1st step on focal red, blue or purple OML (intra vs. extravascular). <i>Other clinical aids:</i> X-ray on focal blue or grey lesions (amalgam tattoo) (in the text).</p>	<p><i>Diascopy</i> and <i>X-ray</i> are clinical tests that can be used to confirm a clinical impression and occasionally reach a definitive diagnosis, but neither all intravascular lesions blanch (thrombus, haemangioma) nor amalgam tattoos are radiopaque in X-ray -small particles-. <i>Biopsy:</i> for a definitive diagnosis.</p>
<p>Meleti <i>et al.</i>, 2008 (22)</p>	<p><i>Justification:</i> wide range of lesions featuring a change of colour of oral tissues. <i>Aims:</i> to discuss two groups of POM (melanin-related and caused by other pigments), and present a diagnostic flow chart to help the clinician. <i>Type of study:</i> narrative review. <i>Cited documents:</i> 89 (4 B, 1 letter, 84 PA). <i>Cited documents language:</i> mainly English, 1 German, 1 Dutch, 1 French, 1 Spanish. <i>Funding:</i> none⁷.</p>	<p><i>Population features:</i> population from an outpatient clinic of Oral and Maxillofacial Surgery in the Netherlands. <i>Included lesions:</i> melanocytic and non-melanocytic POM (non-specified in the algorithm). Focal and diffuse or multifocal POM (melanin-related, vascular and exogenous) (in the text). <i>Case reports:</i> none. Illustrative images shown.</p>	<p><i>Main aspect or procedure:</i> medical history and colouration⁶ (melanocytic blue, brown or black vs. non-melanocytic). <i>Diascopy:</i> not reported. <i>Other clinical aids:</i> X-ray on focal blue, grey or black (amalgam tattoo) (in the text).</p>	<p><i>Biopsy</i> or referring to a specialist is indicated when: -History does not allow distinguishing between melanocytic and non-melanocytic lesions. - A malignant melanocytic lesion is suspected. - A melanocytic lesion with no or low suspicion of malignancy or a non-melanocytic lesion cannot be diagnose on clinical grounds alone.</p>

Table 3 continue-1. Characteristics of the included studies, in chronological order.

<p>Müller, 2010 (1)</p>	<p><i>Justification:</i> POM are common and the DD is broad, so developing a DD is imperative for a clinician faced with these lesions. <i>Aims:</i> to develop a DD for the most common melanin-pigmented lesions of the OM and present an algorithm to help clinicians manage the various POM. <i>Type of study:</i> narrative review. <i>Cited documents:</i> 26 (1 B, 25 PA). <i>Cited documents language:</i> English. <i>Funding:</i> none⁸.</p>	<p><i>Population features:</i> not directly specified. All people with the included lesions. <i>Included lesions:</i> focal POM (melanin-related, vascular and exogenous) and diffuse (melanin-related, exogenous and vascular) (in the algorithm). <i>Case reports:</i> none. Illustrative images shown.</p>	<p><i>Main aspect or procedure:</i> the distribution (focal vs. diffuse). <i>Diascopy:</i> not reported. <i>Other clinical aids:</i> X-ray on focal blue or grey lesions (amalgam tattoo) (in the text).</p>	<p><i>Biopsy</i> or referring to specialist, if diagnosis cannot be made on clinical findings alone.</p>
<p>Vachiramon and McMichael, 2012 (23)</p>	<p><i>Justification:</i> lip hyperpigmentation is common and it is associated with a wide variety of situations. <i>Aims:</i> to provide a clinical approach to lip hyperpigmentations. <i>Type of study:</i> narrative review. <i>Cited documents:</i> 48 PA. <i>Cited documents language:</i> mainly English, 1 French, 1 Italian, 2 Japanese. <i>Funding:</i> none.</p>	<p><i>Population features:</i> not directly specified. All people with the included lesions. <i>Included lesions:</i> focal (melanin-related and vascular) and multiple or diffuse (vascular, melanin-related and exogenous) lip hyperpigmentations. <i>Case reports:</i> not reported. Illustrative images shown.</p>	<p><i>Main clinical aspect:</i> the exact colouration and diascopy (red, blue or purple blanchable vs. non-vascular)⁹. <i>Diascopy:</i> 1st step together with colour on focal POM (vascular vs. non-vascular)⁹. <i>Other clinical aids:</i> not reported.</p>	<p><i>Biopsy</i> for a definitive diagnosis. <i>Other:</i> - Focal lesions: colour and morphology. - Multiple or diffuse lesions: age of onset and associated findings.</p>
<p>Pai <i>et al.</i>, 2012 (24)</p>	<p><i>Justification:</i> not specified. <i>Aims:</i> to present a case of oral MM and flow charts for diagnosis and treatment of POM. <i>Type of study:</i> single case report/narrative review. <i>Cited documents:</i> 23 PA. <i>Cited documents language:</i> English. <i>Funding:</i> none¹⁰.</p>	<p><i>Population features:</i> not directly specified. All people with the included lesions. <i>Included lesions:</i> focal and multiple or diffuse POM (vascular, melanin-related and exogenous) (in the algorithm). Oral MM (in the text). <i>Case reports:</i> 1. A 58-year-old man, greyish black exophytic growth in the anterior maxilla, enlarged left submandibular lymph node (FNAC: suggested metastatic MM), HIV (-). Final diagnosis of primary oral MM.</p>	<p><i>Main aspect or procedure:</i> medical history (focal melanin-related vs. multifocal or diffuse melanin-related, vascular or exogenous). <i>Diascopy:</i> not reported. <i>Other clinical aids:</i> rubbing the surface of the lesion to help diagnose MM (in the text).</p>	<p><i>Biopsy</i> if diagnosis is not justified on history.</p>

POM: pigmentations of the oral mucosa (including lips); B: books; PA: published articles; DD: differential diagnosis; OML: oral mucosal lesions; OSTL: oral soft tissue lesions; HD: histopathologically diagnosed; MM: malignant melanoma; FNAC: fine needle aspiration cytology.

¹ Information provided by Dr Catherine Flaitz, who was contacted by email.

² Pigmented mucosal lesions = melanin-related or exogenous.

³ Information provided by Dr William Carpenter, who was contacted by email.

⁴ Endogenous pigmentations = melanin-related.

⁵ Information assumed from the text, but not confirmed.

⁶ Information provided by Dr Kauzman, who was contacted by email.

⁷ Information provided by the authors, who were contacted by email.

⁸ Information provided by Dr Susan Müller, who was contacted by email.

⁹ Information provided by Dr Vasanop Vachiramon, who was contacted by email.

¹⁰ Information provided by the authors, who were contacted by email.

Table 4. Quality assessment of included studies, in chronological order.

INCLUDED STUDIES	Flaitz, 2000 (18)	Carpenter and Rudd, 2000 (19)	Rudd <i>et al.</i> , 2001 (4)	Coleman <i>et al.</i> , 2002 (20)	Kauzman <i>et al.</i> , 2004 (21)	Meleti <i>et al.</i> , 2008 (22)	Müller, 2010 (1)	Vachiramon and McMichael, 2012 (23)	Pai <i>et al.</i> , 2012 (24)	TOTAL advantages/limitations
CHARACTERISTICS										
One classificatory aspect per step in the algorithm	✓	✓	✓	✗	✓	✗	✗	✗	✗	4/9
Self-explanatory steps in the algorithm	✓	✓	✗	✓	✓	✗	✗	✗	✗	4/9
Distinctly specified lesions in the algorithm	✓	✓	✓	✓	✓	✗	✓	✓	✓	8/9
Algorithm thoroughly explained in the text	✗	✓	✗	✗	✓	✓	✗	✓	✗	4/9
Clearly stated algorithm limitations	✗	✗	✗	✗	✓	✗	✗	✓	✗	2/9
Described outstanding malignancies	✓	✓	✓	✓	✓	✓	✓	✓	✓	9/9
TOTAL advantages/limitations	4/6	5/6	3/6	3/6	6/6	2/6	2/6	4/6	1/6	

lled four (18,23). The remaining articles complied with three (4,20), two (1,22) or one aspect (24). All of the studies reported outstanding malignancies (1,4,18-24) and almost all of them included distinctly specified lesions in their algorithms (1,4,18-21,23,24). The less incorporated parameter was the statement of algorithm limitations (21,23).

- Results of individual studies and synthesis (Table 2)

As has already been commented upon, the main aspect or procedure that determined the first step in the differential diagnosis protocols was added to the results related to the already known review outcomes.

Diascopy was used on six of the nine included protocols (66.67%), being mainly applied to red, blue or purple, focal and multifocal/diffuse oral pigmentations, to distinguish between intravascular conditions and other type of lesions (4,18-21,23). Of these, only three studies briefly stated the clinical value of diascopy, considering it a helpful and valuable tool for the previously reported objective and to screen lesions for malignancy, confirming a clinical impression and sometimes reaching a definitive diagnosis. However, it was stated that not all intravascular conditions blanch under pressure (4,19,21).

Only one of the nine algorithms (11.11%) reported the use of X-ray on brown or black focal lesions (19). Nonetheless, in the text of the other three articles (44.44% with the previous one), the use of this technique was described in the diagnosis of isolated blue or grey lesions with the same purpose (1,21,22). Similar to before, only two articles punctually assessed the clinical value of X-ray, considering it a helpful tool for differentiating melanin-related conditions from exogenous pigmentations, confirming a clinical impression and sometimes reaching a definitive diagnosis. Nevertheless, it was re-

ported that exogenous pigmentations may not be detected by X-ray (19,21).

Likewise, one article (11.11%) described in its text the procedure of surface rubbing in the diagnosis of oral malignant melanoma, without evaluating its diagnostic value (24).

Biopsy was recommended without exception to reach a definitive diagnosis when this cannot be made on clinical grounds alone (100%) (1,4,18-24).

Colour determination was the main clinical aspect that determined the first step in three of the nine (33.33%) included differential diagnosis protocols (4,18,19). The distribution of lesions was the main clinical aspect in two of them (22.22%) (1,21), the combination of colour and distribution in one (11.11%) (20), colour and medical history in another (11.11%) (22) and colour and diascopy in the other (11.11%) (23). The remaining protocol seemed to be based on medical history alone, without mentioning any specific clinical aspect (24). Results from combined data (sum of times in which a clinical aspect or procedure was applied as a first step, either alone or together with other aspects or techniques) were: colouration (6/9, 66.67%), distribution (3/9, 33.33%), medical history (2/9, 22.22%) and diascopy (1/9, 11.11%).

Discussion

Many narrative reviews have been published describing large sets of oral pigmented lesions without providing a differential diagnosis flow chart (2,3,14,15,25-31). Only some of them have considered vascular lesions to be true oral pigmentations (3,14,25,27,30,31) and the use of diascopy has been proposed in these cases with the same aforementioned purposes (3,14,25,27). Likewise,

this technique has been coupled with the so-called “head lowering manoeuvre with abdominal compression” in the diagnosis of eight oral capillary haemangiomas, considering clinical appearance combined with a positive result in at least one of the previous procedures a sufficiently reliable method for their identification and treatment (32). Despite the lack of evidence in this regard, the reported positive result for blanchability in Kaposi’s sarcoma in one of our included studies (19) seems not to be supported by histological data since red blood cells extravasation is an almost constant feature in all stages of the lesion and in almost all of its microscopic variants, although it may not be as evident in early patches (33-37); nonetheless, a negative blanching result even in these initial lesions has been stated (38). Colour interpretation is a subjective procedure; small differences may be difficult to notice and the final colouration is conditioned by the amount and location of the pigment within the mucosa (1,21). In spite of the frequent use of this visual sign, there is some heterogeneity amongst algorithms and texts in this regard; for instance, blue may be considered to represent either a vascular lesion, a foreign-body tattoo or a melanin-related condition (19-21,23). Although clinicians should know that some colours are more related to vascular or melanin conditions, based on the frequent colour superimposition, we recommend using diascopy on all dark oral pigmentations, mainly focal and regardless of colour, when the possibility of a vascular lesion is being considered and the technique can be applied due to location. Only a complete or significant positive result for blanchability will be useful in clinical practice, since a semi- or non-blanchable result will make the clinician feel unsure of the diagnosis and a biopsy should be considered.

In relation to X-ray, amalgam tattoo is more present on oral pigmentation-related reviews and the application of this technique has been well-mentioned on its differential diagnosis (3,14,15,26,30,31); nonetheless, it has been reported that fewer than 25% of these entities will be seen as radiopaque on radiographs (26). For the same reported reasons, we recommend using X-ray on all focal flat or slightly raised blue, brown, grey or black oral mucosal lesions, trying to rule out an exogenous pigmentation. If a negative result is obtained, a biopsy should be performed if the possibility of an oral malignant melanoma cannot be dismissed on clinical findings alone.

Despite the frequent presence of oral melanoma in many narrative reviews, surface rubbing is not described as a clinical tool on its diagnosis (2,3,14,15,25-31). This procedure was first applied on 13 subjects with a clinical suspicion of oral primary melanoma and a positive result was achieved on 11 of the finally 13 histopathologically diagnosed melanomas (39). Since then, some authors have reported its use (40-44); nevertheless, it seems that this technique has not been broadly implemented in the

literature and its value has been questioned (45).

As expected, histopathology assessment has elsewhere been considered the gold standard method for reaching a definitive diagnosis in oral pigmented lesions (2,3,14,15,25-28,30,31).

Our study has several limitations. Regarding the study and review level, the search retrieved results were screened for just including English-language publications and only studies published in the last 15 years were considered. Additionally, the set of included lesions may have obviated some conditions that could have led us to other diagnostic flow diagrams. Likewise, the performed title/abstract search restriction was applied to best focus on potentially eligible papers since it was assumed that articles without including any of those words would not be selected. In relation to the quality assessment, the evaluated parameters were based more on the applicability of the diagnostic flows than on their quality, so the punctuations are not directly associated with the latter. Finally, the Oxford Centre for Evidence-Based Medicine does not currently consider narrative reviews or single case reports on its Levels of Evidence Table (46). In this sense, the articles included in this review would probably be classified into Level 5 regarding the rather well-recognised evidence weakness of these study types. Moreover, the high presence of case reports, case series and narrative reviews cited in them and not directly related to the previously assessed diagnostic techniques makes establishing a definitive evidence level demanding. Nonetheless, in this particular case, better evidence about the previously addressed topics is not expected to appear. Taking this into account, as well as the corresponding benefits and harms of the reported procedures, the recommendations stated in this review are considered to be evidence-supported enough for their implementation in daily dental practice.

Based on this evidence, it was finally concluded that diascopy was the most applied diagnostic technique on the recent differential diagnosis algorithms of oral pigmented lesions, followed by X-ray and surface rubbing. The limited scope of these techniques only makes them useful when a positive result is obtained and turns biopsy into the most recommended procedure when a diagnosis cannot be made on clinical grounds alone.

Interested authors are encouraged to clearly state all of the clinical techniques applied on their case report and case series studies, as well as the respective obtained results, also providing a histopathological diagnosis. Such information will allow investigators and clinicians to accurately assess the diagnostic value and limits of those applied procedures and their relation to different types of lesions and their variants.

References

1. Müller S. Melanin-associated pigmented lesions of the oral mucosa: presentation, differential diagnosis, and treatment. *Dermatol Ther*. 2010;23:220-9.

2. Alawi F. Pigmented lesions of the oral cavity: an update. *Dent Clin North Am.* 2013;57:699-710.
3. Tarakji B, Umair A, Prasad D, Alsakran Altamimi M. Diagnosis of oral pigmentations and malignant transformations. *Singapore Dent J.* 2014;35C:39-46.
4. Rudd M, Eversole R, Carpenter W. Diascopy: a clinical technique for the diagnosis of vascular lesions. *Gen Dent.* 2001;49:206-9.
5. Goldman L, Plotnick H, Balinkin I. Investigative and clinical studies with diascopy in dermatology. *AMA Arch Derm.* 1957;75:699-705.
6. Chuh AA, Wong WC, Wong SY, Lee A. Procedures in primary care dermatology. *Aust Fam Physician.* 2005;34:347-51.
7. Nadeau C, Stoopler ET. The clinical value of diascopy. *J Can Dent Assoc.* 2013;79:d11.
8. Battisti MP, Tinoco De Araújo JE, Feitosa Leitão De Oliveira T, Bonifácio Da Silva Sampieri M, Damante JH, Da Silva Santos PS. Ultrasonography as a complementary exam in the diagnosis of oral arteriovenous malformation. *Minerva Stomatol.* 2015;64:47-52.
9. Dahl MV. Clinical pearl: diascopy helps diagnose urticarial vasculitis. *J Am Acad Dermatol.* 1994;30:481-2.
10. Tolat SN, Gharpuray MB. Diascopy, the lips, and vitiligo. *Arch Dermatol.* 1995;131:228-9.
11. Braun RP, Saurat JH, Krischer J. Diagnostic pearl: unmagnified diascopy for large pigmented lesions reveals features similar to those of epiluminescence microscopy. *J Am Acad Dermatol.* 1999;41:765-6.
12. Weismann K, Lorentzen HF, Larsen FG. Diagnostic pearl: bright field globe magnifier diascopy for large pigmented skin lesions: a practical approach to epiluminescence microscopy. *J Am Acad Dermatol.* 2002;47:304-6.
13. Liberati A, Altman DG, Tetzlaff J, Mulrow C, Gøtzsche PC, Ioannidis JP, et al. The PRISMA statement for reporting systematic reviews and meta-analyses of studies that evaluate health care interventions: explanation and elaboration. *PLoS Med.* 2009;6:e1000100.
14. Hatch CL. Pigmented lesions of the oral cavity. *Dent Clin North Am.* 2005;49:185-201.
15. Gondak RO, da Silva-Jorge R, Jorge J, Lopes MA, Vargas PA. Oral pigmented lesions: clinicopathologic features and review of the literature. *Med Oral Patol Oral Cir Bucal.* 2012;17:e919-24.
16. Moher D, Pham B, Klassen TP, Schulz KF, Berlin JA, Jadad AR, et al. What contributions do languages other than English make on the results of meta-analyses? *J Clin Epidemiol.* 2000;53:964-72.
17. Röhrig B, du Prel JB, Wachlin D, Blettner M. Types of study in medical research: part 3 of a series on evaluation of scientific publications. *Dtsch Arztebl Int.* 2009;106:262-8.
18. Flaitz CM. Differential diagnosis of oral mucosal lesions in children and adolescents. *Adv Dermatol.* 2000;16:39-78.
19. Carpenter WM, Rudd M. Focal, flat pigmentations of the oral mucosa: a clinical approach to the differential diagnosis. *J Calif Dent Assoc.* 2000;28:949-54.
20. Coleman GC, Flaitz CM, Vincent SD. Differential diagnosis of oral soft tissue lesions. *Tex Dent J.* 2002;119:484-8,490-2,494-503.
21. Kuzman A, Pavone M, Blanas N, Bradley G. Pigmented lesions of the oral cavity: review, differential diagnosis, and case presentations. *J Can Dent Assoc.* 2004;70:682-3.
22. Meleti M, Vescovi P, Mooi WJ, van der Waal I. Pigmented lesions of the oral mucosa and perioral tissues: a flow-chart for the diagnosis and some recommendations for the management. *Oral Surg Oral Med Oral Pathol Oral Radiol Endod.* 2008;105:606-16.
23. Vachiramon V, McMichael AJ. Approaches to the evaluation of lip hyperpigmentation. *Int J Dermatol.* 2012;51:761-70.
24. Pai A, Prasad S, Patil BA, Dyasanoor S, Hedge S. Oral pigmentation: case report and review of malignant melanoma with flow charts for diagnosis and treatment. *Gen Dent.* 2012;60:410-6.
25. Scully C, Porter S. ABC of oral health. Swellings and red, white, and pigmented lesions. *BMJ.* 2000;321:225-8.
26. Eisen D. Disorders of pigmentation in the oral cavity. *Clin Dermatol.* 2000;18:579-87.
27. Lenane P, Powell FC. Oral pigmentation. *J Eur Acad Dermatol Venereol.* 2000;14:448-65.
28. Gaeta GM, Satriano RA, Baroni A. Oral pigmented lesions. *Clin Dermatol.* 2002;20:286-8.
29. Çiçek Y, Ertaş U. The normal and pathological pigmentation of oral mucous membrane: a review. *J Contemp Dent Pract.* 2003;4:76-86.
30. Scully C, Felix DH. Oral medicine--update for the dental practitioner: red and pigmented lesions. *Br Dent J.* 2005;199:639-45.
31. Felix DH, Luker J, Scully C. Oral medicine: 7. Red and pigmented lesions. *Dent Update.* 2013;40:231-4,236-8.
32. Da Silva WB, Ribeiro AL, de Menezes SA, de Jesus Viana Pinheiro J, de Melo Alves-Junior S. Oral capillary hemangioma: A clinical protocol of diagnosis and treatment in adults. *Oral Maxillofac Surg.* 2014;18:431-7.
33. Regezi JA, MacPhail LA, Daniels TE, Greenspan JS, Greenspan D, Dodd CL, et al. Oral Kaposi's sarcoma: a 10-year retrospective histopathologic study. *J Oral Pathol Med.* 1993;22:292-7.
34. Patrikidou A, Vahntsevanos K, Charalambidou M, Valeri RM, Xirou P, Antoniadou K. Non-AIDS Kaposi's sarcoma in the head and neck area. *Head Neck.* 2009;31:260-8.
35. Ramírez-Amador V, Anaya-Saavedra G, Martínez-Mata G. Kaposi's sarcoma of the head and neck: a review. *Oral Oncol.* 2010;46:135-45.
36. Bunn BK, Carvalho Mde V, Louw M, Vargas PA, van Heerden WF. Microscopic diversity in oral Kaposi sarcoma. *Oral Surg Oral Med Oral Pathol Oral Radiol.* 2013;115:241-8.
37. Fatahzadeh M, Schwartz RA. Oral Kaposi's sarcoma: a review and update. *Int J Dermatol.* 2013;52:666-72.
38. Kalpidis CD, Lysitsa SN, Lombardi T, Kolokotronis AE, Antoniadou DZ, Samson J. Gingival involvement in a case series of patients with acquired immunodeficiency syndrome-related Kaposi sarcoma. *J Periodontol.* 2006;77:523-33.
39. Delgado-Azañero WA, Mosqueda-Taylor A. A practical method for clinical diagnosis of oral mucosal melanomas. *Med Oral.* 2003;8:348-52.
40. Meleti M, Leemans CR, Mooi WJ, Vescovi P, van der Waal I. Oral malignant melanoma: a review of the literature. *Oral Oncol.* 2007;43:116-21.
41. Meleti M, Leemans CR, Mooi WJ, van der Waal I. Oral malignant melanoma: the Amsterdam experience. *J Oral Maxillofac Surg.* 2007;65:2181-6.
42. Aguas SC, Quarracino MC, Lence AN, Lanfranchi-Tizeira HE. Primary melanoma of the oral cavity: ten cases and review of 177 cases from literature. *Med Oral Patol Oral Cir Bucal.* 2009;14:E265-71.
43. Luna-Ortiz K, Campos-Ramos E, Pasche P, Mosqueda-Taylor A. Oral mucosal melanoma: conservative treatment including laser surgery. *Med Oral Patol Oral Cir Bucal.* 2011;16:e381-5.
44. Kumar A, Bindal R, Shetty DC, Singh HP. Primary oral malignant melanoma: clinicopathological series of four cases. *Dent Res J.* 2012;9:338-44.
45. González-García R, Naval-Gías L, Martos PL, Nam-Cha SH, Rodríguez-Campo FJ, Muñoz-Guerra MF, et al. Melanoma of the oral mucosa. Clinical cases and review of the literature. *Med Oral Patol Oral Cir Bucal.* 2005;10:264-71.
46. Howick J, Chalmers I, Glasziou P, Greenhalgh T, Heneghan C, Liberati A, et al. (OCEBM Levels of Evidence Working Group). The Oxford 2011 Levels of Evidence. Oxford Centre for Evidence-Based Medicine. Available at: <http://www.cebm.net/index.aspx?o=5653> [accessed 15 December 2015].

Conflict of Interest

The authors declare no conflicts of interests.