

Original paper

Comparative analysis of diagnostic performance of automatic breast ultrasound and spectral mammography as complementary methods to mammography examination

Marta Pawlak^{1,A,B,C,D,E,F}, Wojciech Rudnicki^{2,A,D,E,F}, Tadeusz Popiela^{3,E}, Lukasz Brandt^{2,F},
Malgorzata Dobrowolska^{2,F}, Milena Lipinska^{1,E}, Elżbieta Łuczynska^{2,A,E,F}

¹Department of Radiology, University Hospital in Cracow, Cracow, Poland

²Department of Electroradiology, Jagiellonian University Medical College, Cracow, Poland

³Chair of Radiology, Jagiellonian University Medical College, Cracow, Poland

Abstract

Purpose: This single-centre study includes a comparative analysis of the diagnostic performance of contrast-enhanced mammography (CEM) and automatic breast ultrasound (ABUS). The study involved 81 patients with focal breast lesions, who underwent ABUS, full-field digital mammography (FFDM), and CEM.

Material and methods: A total of 169 focal lesions were found in 81 patients, of which 110 lesions were histopathologically verified, 92 were malignant, 5 were B3 lesions, and 13 were benign. On CEM 19 additional lesions not visible on other imaging examinations were found, and as many as 36 new lesions were detected on ABUS. The number of lesions detected in patients with multiple lesions were 106 from 169 on ABUS, 65 on FFDM, and 88 on CEM. The highest correlation between the lesion's margin and its histopathological character was found in FFDM ($p < 0.00$), then ABUS ($p = 0.038$), and the lowest in CEM ($p = 0.043$). Compliance in determining the lesions' size comparing to histopathology as a gold standard was the highest for ABUS ($p = 0.258$) and lower for CEM ($p = 0.012$).

Results: The sensitivity of ABUS, FFDM, and CEM was, respectively: 80.43, 90.22, and 93.48; specificity: 27.78, 11.11, and 11.11; positive predictive value (PPV): 85.06, 83.84, and 84.31; negative predictive value (NPV): 21.74, 18.18, and 25; and accuracy: 71.82, 77.27, and 80. The sensitivity and accuracy of the combination of FFDM and ABUS were, respectively, 100 ($p = 0.02$) and 84.55 (AUC = 0.947) and for the combination of FFDM + CEM 93.48 ($p = 0.25$) and 79.09 (AUC = 0.855).

Conclusions: The study confirms that both ABUS and CEM may serve as a valuable complementary method for FFDM.

Key words: mammography, breast cancer, CEM, ABUS.

Introduction

Traditional 2D mammography (full-field digital mammography – FFDM) is the only diagnostic method with a proven impact on the reduction of breast cancer mortality [1-4]. Since the introduction of screening with FFDM, a significant level of cancer detection in asymptomatic

women has been observed; nevertheless, there is still a group of women who remain underdiagnosed. It pertains mainly to the patients with dense glandular breast composition (ACR type D), where FFDM sensitivity is much lower than in other groups, interval cancer detection is unsatisfactory, and, moreover, detected cancers are diagnosed at higher stage [5,6], and considering the fact

Correspondence address:

Dr. Wojciech Rudnicki, Department of Electroradiology, Jagiellonian University Medical College, 2 Jakubowskiego St., 30-688 Cracow, Poland,
e-mail: wrudnicki@gmail.com

Authors' contribution:

A Study design · B Data collection · C Statistical analysis · D Data interpretation · E Manuscript preparation · F Literature search · G Funds collection

that breast D type is an independent risk factor in the development of breast cancer, researchers carry out numerous tests that could be a complementary tool for screening within this group of patients.

Contrast-enhanced mammography (CEM) is a diagnostic method with contrast agent application, allowing for low-energy image acquisition (which are FFDM equivalent) and subtraction images with fat tissue attenuation and visible post-contrast pathological enhancement foci [7-9].

This examination uses neoangiogenesis phenomenon occurring in focal, mainly malignant lesions [10-13]. Contrast enhancement is visible in subtraction images and shows the true extent of malignant lesions, enabling visualisation of the lesion's components and additional foci, which might be overlapped by fat tissue on FFDM [14,15].

According to conducted research, CEM shows significantly higher sensitivity and accuracy than FFDM and facilitates detection of more focal lesions [16-18]. Studies performed so far have shown that CEM has comparable and frequently higher diagnostic efficiency as breast magnetic resonance imaging (BMRI), which is considered to be the most accurate method [19-22].

Consequently, the indications for CEM performance are similar to those for BMRI, i.e. inconclusive results of basic imaging examinations (FFDM or hand-held ultrasound – HHUS), staging before treatment implementation, treatment response monitoring in the course of neoadjuvant chemotherapy, and patient check-up after breast cancer surgery [23].

CEM poses an alternative for patients suffering from claustrophobia or with contraindications to BMRI. The examination is quicker than BMRI and is usually well tolerated by patients. Its drawbacks are the necessity of ionising radiation application in a small dose, administration of intravenous iodine contrast agent, which may cause potential allergic reactions and renal damage, and breast compression, being a source of discomfort for patients and a generator of movement artefacts. Biopsies under CEM guidance are not widely available.

Automatic breast ultrasound (ABUS) is a new diagnostic method based on ultrasound. Contrary to HHUS this examination is performed by electro-radiologists. The patient is positioned supine and the ultrasound head is placed in 4 basic localisations moving along the breast. A typical examination consists of 3 automated scans of each breast in the anterior-posterior, lateral, and medial views. The acquired images are sent to workstations where they may be repeatedly reviewed, or multiplanar reconstructions may be created [24-27]. The examination does not require any special preparation and is well tolerated by patients. Studies conducted so far confirmed that using ABUS as an additional tool to FFDM allows the detection of more focal lesions, mainly in the case of glandular breasts [28-31]. The main indication to perform ABUS is complementary screening among asymptomatic patients, especially those with dense breast composition. The advantages of ABUS include decreased operator dependence, image storage on a dedicated

station, which allows multiplanar reconstructions, high reproducibility, and the possibility of multiple reading. On the other hand, the disadvantages include inability to assess the axilla and the artifacts related to poor positioning or lack of contact or motion.

Both the above methods – CEM and ABUS – have the potential to be used as a complementary method to FFDM in screening, which has already been a subject of research [32-34]. The aim of our study is to compare diagnostic efficiency of ABUS and CEM.

Material and methods

This retrospective analysis including 81 women was performed within our study. The women presented at the Breast Imaging Diagnostics Unit of the University Hospital in Cracow between 2020 and 2022 to undergo further, deepened diagnosis of breast focal lesions. In all cases FFDM, CEM, and ABUS were performed, and all lesions detected on the above examinations were evaluated according to Breast Imaging Reporting and Data System (BI-RADS) classification. All examinations were conducted in concordance with a standard protocol.

ABUS examinations were performed by adequately trained electro-radiology technicians. Each breast was examined in 3 standard projections: anteroposterior, lateral, and medial, and if necessary, additional projections covering the upper inner and lower outer quadrants were performed. The following features were assessed on ABUS: number of focal lesions, their localisation, size, and margin: well-defined circumscribed, indistinct (ill-defined, spiculated), echo pattern, retraction, or acoustic shadow presence. FFDM was performed in craniocaudal (CC) and mediolateral oblique (MLO) projections, and the features evaluated included localisation, and margin: well-defined circumscribed, indistinct (ill-defined, spiculated), and microcalcifications presence. CEM was performed according to the indications and protocol described in the literature, after previously administering contrast medium at a dose of 1.5 ml/kg [35-37].

The examination was started 2 minutes after contrast medium administration with the breast suspicious of focal lesion presence in the CC projection, then the second breast was examined in the CC projection; subsequently, MLO projections were performed in the same order as for CC projections. The apparatus automatically acquired low-energy (equivalent to FFDM) and high-energy images. In high-energy images the presence and number of visible focal lesions were assessed, as well as their localisation (quadrant), contrast enhancement type within the lesion, qualitative level of enhancement (weak, medium, moderate, strong), and quantitative enhancement values and sigma in 2 projections using the ROI (region of interest) of ellipsoid shape within the focal lesion in CC and MLO projections. Mean values were designated for every lesion, enhancement shape (well circumscribed, poorly circumscribed, oval, microlobulated, irregular, segmental, spiculated, rim), en-

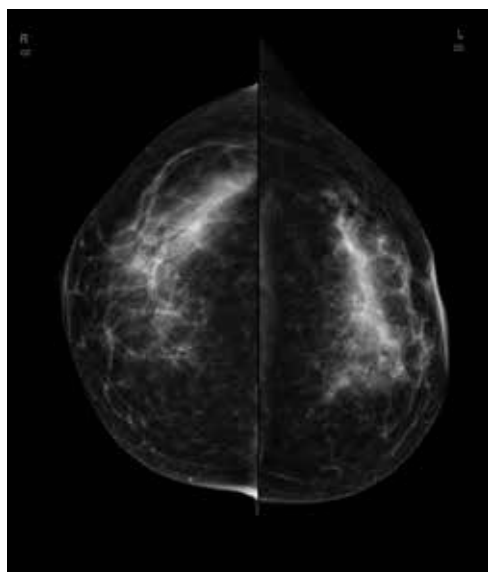

Figure 1. Full-field digital mammography of both breasts in craniocaudal view; no abnormalities are to be seen

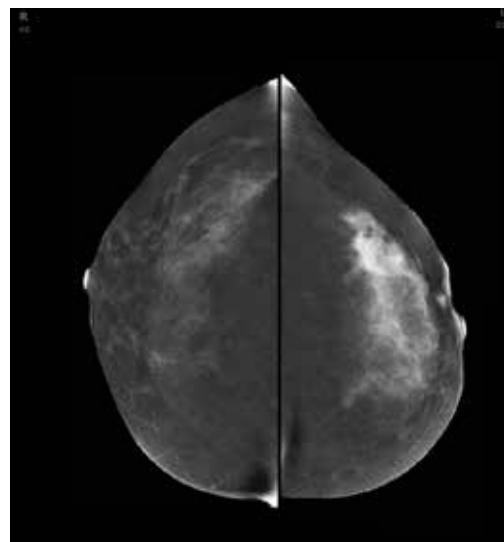

Figure 2. Contrast-enhanced mammography of both breasts in craniocaudal view of the patient from Figure 1. A strong and amorphous non-mass enhancement is seen in the outer quadrant

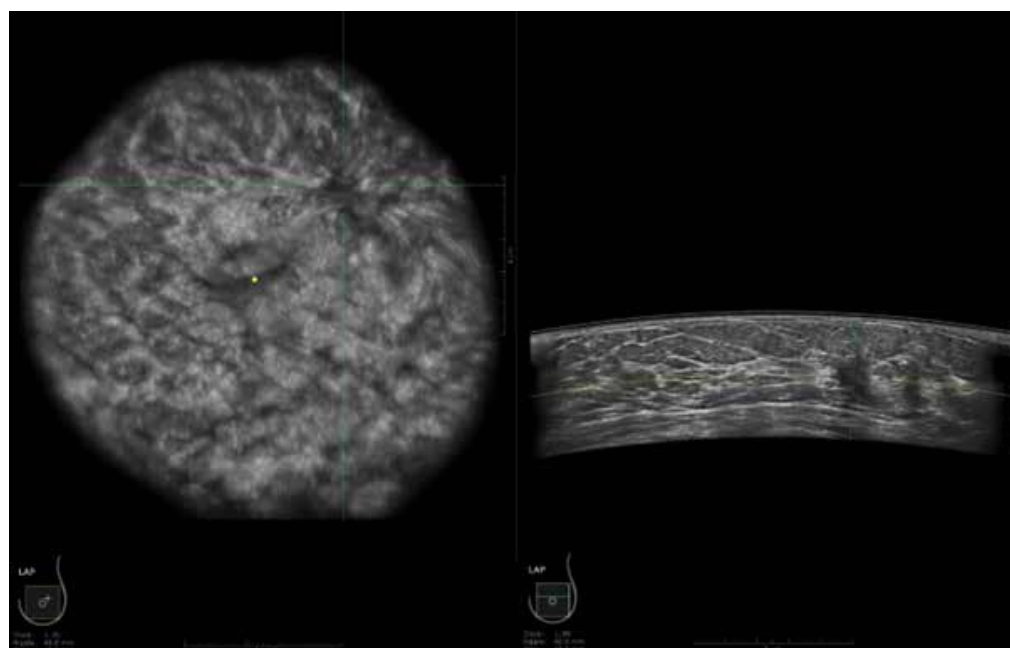

Figure 3. Automatic breast ultrasound of the left breast of the same patient as in Figure 1 and Figure 2, coronal and axial view. An irregular mass with architectural distortion around is seen in the upper outer quadrant

hancement type (homogenous, heterogenous), focal lesion margin (circumscribed, not circumscribed), and parenchymal enhancement type BPE – qualitatively (minimal, mild, moderate, marked) and quantitatively using an ROI of 2 cm² area, of ellipsoid shape, in 2 projections, designating mean values for each breast. Each lesion received an appropriate code according to the BI-RADS classification.

An analysis of the number of focal lesions visible on every examination, including their characteristics, size, and localisation was performed. Focal lesions classified as BI-RADS 4 and 5 in any method were subjected to histopathology verification using core needle biopsy (CNB) and vacuum assisted biopsy

(VAAB). Lesion assessment and their verification were performed by radiologists specialising in breast diagnostics, having experience ranging from 5 to 30 years. Figures 1, 2 and 3 show CEM and ABUS images of the same patient.

The diagnostics and treatment of the patients involved in the study was conducted entirely in the University Hospital in Cracow.

Histopathology examination

After obtaining tissue samples at Pathomorphology Unit of the University Hospital in Cracow pathomorphology

gists specialising in breast cancer diagnostics performed histopathology examinations. The sections were fixed in 10% buffered formalin and subjected to routine paraffin embedding and staining with haematoxylin and eosin, followed by microscopic image analysis. The lesions were further classified as benign or malignant using B scale 1-5. If a malignant lesion was determined, ER, PgR, HER2 receptors and Ki67 indexes well as stage, and histological type were evaluated.

Statistical methods

The obtained data were statistically analysed. To compare the results of the diagnostic tests the McNemar's test was applied for independent samples, and the Z-test for 2 independent proportions. Kappa coefficients were used to determine BI-RADS codes compliance. The non-parametric Mann-Whitney *U* test was employed to compare the size of focal lesions. To describe focal lesion morphology the χ^2 test of independence was applied, and to analyse margins compliance the kappa coefficient was used. Moreover, receiver operating characteristics (ROC) analysis was used and the curves drawn.

Results

A total of 169 lesions were detected in 81 examined patients. Among the lesions 110 were histologically verified, including 92 lesions that appeared to be malignant (B5), 5 were B3 lesions, and 13 were benign. The youngest examined patient was 29 years old and the oldest 77, and the mean age was 49 years old. The largest group among the histologically verified was invasive cancer with a ductal carcinoma in situ (DCIS) component (42 lesions, 38% of the lesions).

Among the detected lesions, 85 were found on FFDM, including 70 that were histologically verified; 108 lesions were visible as enhancement in the subtraction images on CEM, including 95 that were histologically verified; 129 were found on ABUS, including 93 that were histologically verified. Among the lesions detected on FFDM 60% were confirmed with CNB, 10% with VABB, and 32% were not subjected to verification. On CEM 57% were confirmed with CNB, 10% with VABB, and 32% were not

subjected to verification. On ABUS 47% of lesions were confirmed in CNB, 12% in VABB, and 40% were not subjected to verification.

Among lesions detected on FFDM (85), only 5 (5.9%) were not visible on any other diagnostic methods. Among 108 lesions found on CEM 19 (17.6%) were not visible by any other method, and there were 54 lesions detected on ABUS that were not found on FFDM. However, ABUS detected as many as 36 additional lesions that were not visible on CEM nor on FFDM (including 10 lesions verified as malignant in histopathology). Thirty-seven lesions visible on CEM were not shown on FFDM.

In the next step the number of lesions detected on different modalities in patients with multiple foci was compared. The analysis comprised the patients with more than one lesion detected on any imaging method used in the study, comparing their efficiency in the detection of small lesions.

The results are presented in Table 1.

The aim of the next stage was to assess the relationship between focal lesion margin and malignancy grade and histopathological type of the lesion. It has been shown that the margin type in every examination method depends on the benign or malignant character of the lesion ($p < 0.05$ χ^2 test of independence). A well-defined circumscribed margin was more common in benign lesions, whereas a spiculated margin was associated with malignant lesions. On FFDM a well-defined circumscribed margin was present in 33% of benign lesions but was not found in any malignant lesion; an indistinct margin was present in 67% of benign lesions and 78% of malignant lesions; and a spiculated margin was present in 22% of malignant lesions ($p < 0.00$). Dividing the lesion margin types more precisely, the following distribution of lesion margins was determined on ABUS: benign lesions – well-defined circumscribed: 27%, indistinct: 53%, speculated: 7%, microlobulated: 13%; malignant lesions – well-defined circumscribed: 8%, indistinct: 37%, speculated: 21%, microlobulated: 10%, blurred: 24% ($p = 0.038$). On CEM circumscribed margin was present in 25% of benign lesions and 6% of malignant lesions, not circumscribed in 75% of benign lesions and 78% of malignant lesions, and spiculated in 16% of malignant lesions ($p = 0.043$).

Table 1. The number of focal lesions in patients with multiple lesions found on full-field digital mammography (FFDM), automatic breast ultrasound (ABUS), and contrast-enhanced mammography (CEM)

No. of lesions in a patient	Total no. of lesions	No. of patients	Lesions visible on FFDM	Lesions visible on ABUS	Lesions visible on CEM
2	38	19	23 lesions in 16 patients	35 lesions in 19 patients	29 lesions in 20 patients
3	39	13	22 lesions in 11 patients	31 lesions in 13 patients	25 lesions in 12 patients
4	28	7	9 lesions in 6 patients	19 lesions in 7 patients	20 lesions in 7 patients
5	15	3	5 lesions in 3 patients	13 lesions in 3 patients	9 lesions in 3 patients
6	12	2	6 lesions in 2 patients	8 lesions in 2 patients	5 lesions in 1 patient
Total	169	81	65 lesions in 38 patients	106 lesions in 44 patients	88 lesions in 43 patients

Further analysis pertained to the relation between margin type in all used imaging methods and histopathological types of lesion. Histopathological findings were divided into invasive cancers (NST) with possible DCIS component, lobular carcinomas and lobular carcinoma in situ (LCIS), and DCIS. We found it impossible to determine the correlation between the margin type described on FFDM and CEM and the lesion type (lobular + LCIS, NST + DCIS, DCIS) ($p > 0.05$ χ^2 test of independence). However, there is a correlation between lesion margin described on ABUS examination and lesion type ($p = 0.014$ χ^2 test of independence).

It was also shown that the lesion's margin type on ABUS depends on the lesion's grade – benign lesions, DCIS, invasive lesions ($p < 0.05$ χ^2 test of independence). On ABUS, the higher the malignancy grade of the lesion, the lower the incidence of well-defined circumscribed lesion. On ABUS a well-defined circumscribed margin was present in 28% of benign lesions, in 17% of DCIS, and in 6% of invasive lesions, while an indistinct (ill-defined) margin was seen in 94% of malignant lesions, 83% of DCIS, and 72% of benign lesions ($p = 0.029$). This correlation was not determined for FFDM or CEM examinations.

The study aimed to establish whether the lesion's margin described using each method depends on the histopathological type – NST and other cancers. Such a correlation was not encountered in the case of FFDM or CEM, but only in ABUS ($p < 0.00$ χ^2 test of independence). Among NST lesions an indistinct margin was present in 98% and well-defined circumscribed in 2%, whereas in other malignant cancers an indistinct margin was present in 82% and well-defined circumscribed in 18% of the lesions ($p = 0.036$).

The compliance of focal lesions' margin assessment on FFDM, ABUS, and CEM was also compared and was found to be 80% for FFDM and CEM, with a κ conformity coefficient of 52% [32%, 72%]. Margin assessments

obtained on ABUS and CEM were identical in 59% of cases. The κ conformity coefficient for them was only 4% [–12%, 20%], and it is not possible to state if it significantly differs from 0 ($p = 0.67$) – we concluded that the margins described using ABUS and CEM are not consistent. Margin assessment consistency on ABUS and FFDM was 73%. The κ conformity coefficient for them was 48% [31%, 65%], showing that margin assessments on these examinations were consistent ($p < 0.00$).

No correlations were found between focal lesion margins and receptor status – the presence and expression level of oestrogen, progesterone, HER, or Ki67.

By analysing the lesions' margins (being part of the BI-RADS classification assessment), the compliance of their categories allocated on FFDM, ABUS, and CEM according to the BI-RADS lexicon was confirmed. The highest compliance was found for the categories allocated on FFDM and CEM – 93%, for ABUS and CEM – 65%, and the lowest for ABUS and FFDM – 63%.

Among lesions detected on FFDM, 84% (71 lesions) showed contrast enhancement on CEM, among lesions detected on ABUS this figure was 50% (84 lesions).

The numeral values of contrast enhancement on CEM were subjected to analysis and referred to the lesion's margin described on ABUS. The correlation is shown in Table 2.

The contrast enhancement on CEM was characterised. All focal lesions visible both on ABUS and CEM were divided into malignant and benign, and their enhancement pattern was determined. In the group of malignant lesions the most frequent was non-circumscribed enhancement – 51%, microlobulated – 22%, spiculated – 18%, oval and irregular – 3% separately, circumscribed and rim – 1% separately. In the group of benign lesions 58% were characterised by non-circumscribed enhancement and 42% by microlobulated enhancement.

Table 2. The correlation between the focal lesions' margins on automatic breast ultrasound (ABUS) and numeric parameters of their contrast enhancement on contrast-enhanced mammography (CEM)

Quantitative parameters of contrast enhancement on CEM	Lesion margin on ABUS				
	Well-defined circumscribed	Indistinct (ill-defined)	Spiculated	Microlobulated	Blurred
Enhancement CC	2359.71	2428.20	2464.53	2852.20	2624.88
Enhancement MLO	2430.00	2501.00	2585.80	2723.40	2629.00
Mean enhancement	2394.86	2464.60	2525.17	2787.80	2626.94
CC sigma	63.50	84.25	83.00	108.30	82.94
MLO sigma	69.86	89.50	84.80	89.20	91.24
Background enhancement CC	2341.89	2182.54	2197.40	2234.60	2318.41
Background enhancement MLO	2337.56	2212.34	2322.27	2491.90	2284.76
Mean background enhancement	2339.72	2197.44	2259.83	2363.25	2301.59
CC sigma background	90.67	83.77	81.07	101.70	79.18
MLO sigma background	95.00	92.42	90.33	109.00	83.82

CC – craniocaudal projection, MLO – mediolateral oblique projection

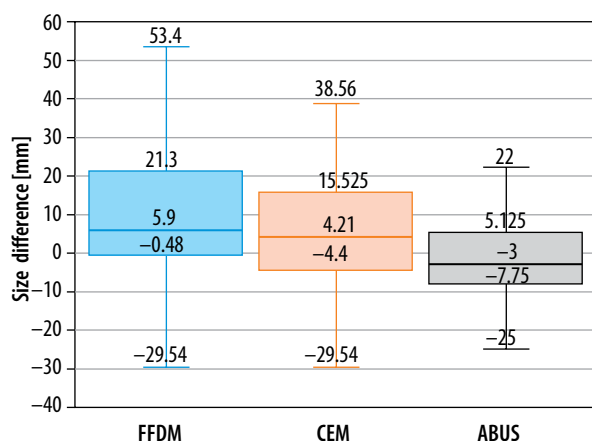

Figure 4. Focal lesion sizes on full-field digital mammography (FFDM), automatic breast ultrasound (ABUS), and contrast-enhanced mammography (CEM)

Further studies compared focal lesions' size measured on each examination with post-operative histopathological examinations, as a gold standard. The sizes of pairs of lesions were analysed by evaluating the difference between the size obtained in a certain diagnostic examination and the result of histopathological examination (lesion sizes on FFDM and CEM had been corrected with compression coefficient – 0.94). The best result was obtained for ABUS because a statistic test did not confirm significance of the difference between lesions' sizes – not different from 0

($p = 0.258$). Lower compliance was found for CEM ($p = 0.012$). For lesion sizes measured on FFDM the values were statistically significantly greater than those obtained in histopathological examination. This relationship is shown in Figure 4.

Sensitivity, specificity, positive predictive value (PPV), negative predictive value (NPV), accuracy for ABUS, CEM, FFDM, as well as combinations of methods: FFDM with ABUS and FFDM with CEM, were compared – the results are presented in Table 3.

ROC analysis and curve delineation as well as area under the curve (AUC) were performed and are presented in Figures 5A and 5B. AUC values are shown in Table 4.

Discussion

Due to the low efficiency of FFDM, particularly in patients with mostly glandular breast composition, scientific research has been conducted for many years to choose the most effective imaging method, improving cancer detection rates and having the potential to be used as a complementary screening method [38]. Despite the introduction and common application of screening with FFDM, which has brought a significant decrease in breast cancer-induced mortality, the problem of low detection rate of new cancers and interval cancers, especially among women with glandular breast composition, still exists [39]. The denser

Table 3. Values of sensitivity, specificity, positive predictive value (PPV), negative predictive value (NPV), accuracy for automatic breast ultrasound (ABUS), full-field digital mammography (FFDM), contrast-enhanced mammography (CEM), ABUS + FFDM and FFDM + CEM

Diagnostic method	Sensitivity	Specificity	PPV	NPV	Accuracy
ABUS	80.43 [72.33; 88.54]	27.78 [7.09; 48.47]	85.06 [77.57; 92.55]	21.74 [4.88; 38.6]	71.82 [63.41; 80.23]
FFDM	90.22 [84.15; 96.29]	11.11 [0; 25.63]	83.84 [76.59; 91.09]	18.18 [0; 40.97]	77.27 [69.44; 85.1]
CEM	93.48 [88.43; 98.52]	11.11 [0; 25.63]	84.31 [77.26; 91.37]	25 [0; 55.01]	80 [72.52; 87.48]
ABUS+FFDM	100 [100; 100]	5.56 [0; 16.14]	84.4 [77.59; 91.22]	100 [100; 100]	84.55 [77.79; 91.3]
FFDM+CEM	93.48 [88.43; 98.52]	5.56 [0; 16.14]	83.5 [76.33; 90.66]	14.29 [0; 40.21]	79.09 [71.49; 86.69]
P (ABUS vs. FFDM)	0.12	0.37	0.82	0.81	0.35
P (ABUS vs. CEM)	0.02	0.45	0.89	0.85	0.16
P (FFDM vs. CEM)	0.25	0.48	0.93	0.72	0.62
P (ABUS+FFDM vs. CEM)	–	1	0.99	0.32	0.38
P (FFDM+CEM vs. ABUS)	0.03	0.22	0.89	0.67	0.21

Table 4. Area under the curve (AUC) values for automatic breast ultrasound (ABUS), full-field digital mammography (FFDM), contrast-enhanced mammography (CEM), ABUS + FFDM, and FFDM + CEM

Method	AUC	p-value	Optimal cut-off point
ABUS	0.803	0.000	4
FFDM	0.858	0.000	4
CEM	0.890	0.000	4
ABUS+FFDG	0.947	0.000	5
FFDM+CEM	0.855	0.000	5



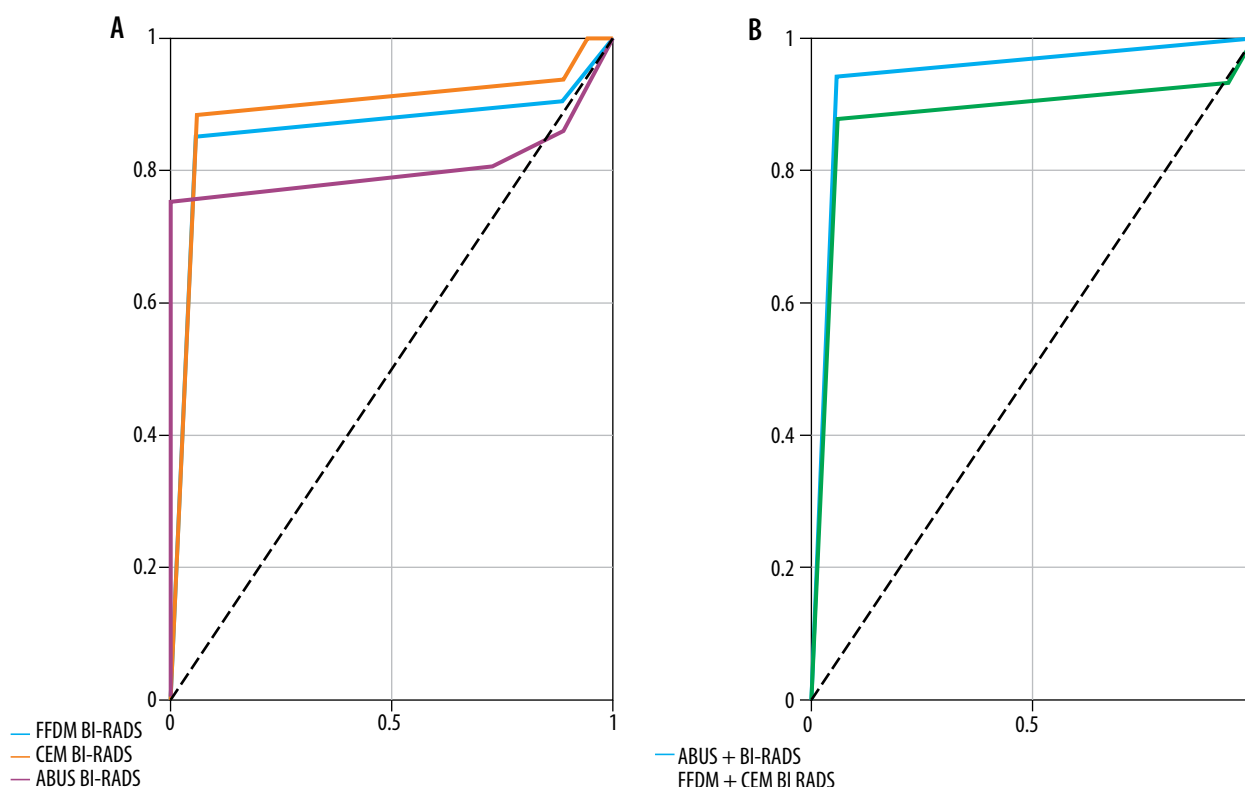

Figures 5. Receiver operating characteristics (ROC) curves for full-field digital mammography (FFDM), contrast-enhanced mammography (CEM), automatic breast ultrasound (ABUS), ABUS + FFDM, and CEM + FFDM

the breast, the lower the sensitivity of mammography [40]. Sensitivity of FFDM is low both in patients with dense breast compositions and in patients with genetic predispositions to developing breast cancer [41–45]. Because summation images are created on FFDM, its efficiency is significantly decreased in the case of the glandular breast composition, due to comparable radiation attenuation coefficient for glandular tissue and tumours [46]. ABUS and CEM potentially improve cancer detection within this diagnostically problematic group of patients.

Although the greatest number of lesions among the examined patients was detected on ABUS, the smallest percentage of them (72%) was verified in histopathological examination in comparison to the other analysed methods. On the other hand, 82% of lesions detected on FFDM and 88% on CEM were subjected to verification. On CEM 19 additional lesions not visible on other imaging examinations were found, and as many as 36 new lesions were detected on ABUS. Moreover, in the case of the patients with more than one focal lesion in the breast ABUS enabled detection of the largest number of focal lesions (106) in comparison to other methods – 88 lesions on CEM and only 65 on FFDM; lesions were detected in more patients – on ABUS in 44%, CEM – 43%, and FFDM – 38%.

The above data are suggestive of the statement that ABUS allows the detection of the greatest number of focal lesions, although to a large extent they do not require histopathological verification. CEM also shows a greater number of focal lesions, but their verification is often necessary.

These lesions are clinically more significant, and they more frequently change the patient's treatment path. The smallest number of focal lesions was detected on FFDM, and 82% of them required verification. ABUS, similarly to CEM, enables visualisation of much more additional focal lesions in patients with multiple lesions (usually small lesions), which may be invaluable in the evaluation of the primary process extent and qualification for treatment.

According to the studies performed so far, CEM significantly improves breast cancer detection in women with dense breasts and patients with moderate risk of breast cancer development; Sorin *et al.* [47] in their study including 611 women showed CEM sensitivity to be approximately 38.1% higher than FFDM; however, the specificity of CEM was about 14.4% lower than FFDM. Sung *et al.* [48] in their study comprising 904 patients with elevated risk of breast cancer development stated that the sensitivity of subtraction images on CEM was about 37.5% higher in comparison with low-energy images. Recent studies also proved ABUS to be able to detect more breast cancers as a complementary method used in screening. In a study on a group of 112 women, Brem *et al.* [30] showed that complementing FFDM with ABUS enabled the detection of 1.9 more cancers per 1000 patients. Another study on a group of 1668 patients with dense breasts performed by Wilczek *et al.* [31] confirmed that ABUS allowed the detection of 2.4 more cancers per 1000 patients in comparison to FFDM.

Our study confirmed the correlation between the lesion's margin and its histopathological character in all

analysed methods. The highest correlation was found in FFDM ($p < 0.00$), then ABUS ($p = 0.038$), and the lowest in CEM ($p = 0.043$). In all the analysed methods, well-defined circumscribed margins were more frequently present in benign lesions, while indistinct (ill-defined) were more frequently present in the case of malignant lesions. However, most benign lesions found on all modalities were characterised with indistinct margins, and the minority with well-defined circumscribed, with such a margin present in 33% of lesions visible on FFDM, 27% on ABUS, and 25% on CEM.

ABUS analysis showed a correlation between the lesion's margin type and the histopathological type of malignant lesion, which was an advantage of ABUS over other methods. Summation may be the reason for the distortion of the focal lesion margin in CEM and FFDM, resulting from overlapping the peripheral parts of the lesion with glandular tissue, which has a similar ability of radiation attenuation as the lesion itself. What is more, the possibility to perform multi-dimensional reconstructions on ABUS facilitates margin analysis in all projections, contrary to FFDM and CEM, where it is limited to only 2 projections. In CEM and FFDM short irregularities in lesion margins would only be visible if their localisation was tangential to the radiation. Focal lesions' margins on ABUS depend also on their malignancy grade. It was shown that a well-defined circumscribed margin was most frequently present in the case of benign lesions, less frequently in the case of DCIS, and the least in the case of NST – such a correlation featuring gradation of lesion margins proportion was not found in other analysed methods.

The highest compliance of lesion margins was achieved for FFDM and CEM – 80%, because they are summation methods using roentgen radiation. The second-best compliance was shown between ABUS and FFDM – 73%, while the lowest was between ABUS and CEM.

Subsequently, the study compared compliance between BI-RADS categories allocated in different examinations. The highest compliance was determined between CEM and FFDM – 93%, slightly lower between ABUS and CEM, and the lowest between ABUS and FFDM – 63%.

On CEM as much as 84% of lesions detected on FFDM showed post-contrast enhancement, but only 50% of lesions detected on ABUS. According to previously conducted studies, focal lesions showing post-contrast enhancement; particularly, lesions of mass-like type on subtraction images on CEM (mainly when accompanied by a focal lesion on low-energy images) are much more frequently malignant in comparison to lesions not showing such enhancement [49].

Due to the above statement, we may conclude that focal lesions detected on FFDM may be malignant with a higher frequency. A great percentage of lesions detected on ABUS did not require verification – in our study 40% did not require verification (32% on CEM and 24%

on FFDM). As a result, these lesions were classified as BI-RADS 2 – mostly cysts, less frequently lipomas.

Contrast enhancement value measurement on CEM is the only quantitative form of evaluation of a focal lesion's potential malignancy. According to previous studies, malignant lesions demonstrate significantly higher contrast enhancement values in comparison to benign lesions. What is more, a correlation between histopathological types of cancers and enhancement values on CEM was established [50-54]. In our study, the focal lesion margin on ABUS was compared to mean numeric values of focal lesion contrast enhancement on CEM, which may be also used as a tool for determining the probability of the lesion's malignancy.

Mean values of focal lesion contrast enhancement were combined with the lesion margin determined on ABUS to find compliance between these 2 important characteristics of focal lesions using these 2 diagnostic methods. It appeared that lesions having well-defined circumscribed margins on ABUS showed lower mean post-contrast enhancement on CEM than lesions having other types of margins. The highest enhancement values were found in lesions with microlobulated margin type on ABUS, slightly lower values were found in the case of blurred margins, then spiculated and ill-defined. For all the described groups, post-contrast enhancement values on CEM were higher in MLO than in CC projections. Sigma values also appeared to be the lowest for lesions that were well-defined circumscribed on ABUS and the highest for those with microlobulated margins.

ABUS allows us to determine the size of a focal lesion with the greatest accuracy in comparison to the gold standard – post-operative histopathological examination. This indicates an invaluable role of ABUS in determining the extent of primary disease. CEM shows lower compliance, although still higher than for FFDM, which may result from the fact that the extent of post-contrast enhancement on subtraction images on CEM is much greater than the mass visible on FFDM, which shows the process spread beyond the macroscopically visible mass of the tumour on FFDM in a functional way. Both CEM and ABUS have an advantage over FFDM in the evaluation of the local stage of cancer.

Among all separately analysed methods CEM showed the highest sensitivity – 93.48, and the lowest was for ABUS – 80.43; the specificity was the highest for ABUS, and similarly lower for FFDM and CEM (11.11). The highest accuracy was shown for CEM – 80, the lowest ABUS – 71.82. The sensitivity of CEM was significantly statistically higher than for ABUS ($p < 0.02$).

Because our study focuses on finding a complementary method to FFDM as the only method with proven reduction in mortality due to breast cancer development, combinations of methods (FFDM and ABUS, FFDM and CEM) were also analysed. Better results were obtained for the first combination, where sensitivity increased to 100% and accuracy to 84.55%; for the second combination the values were as follows: 93.48% and 79.09%. More-

over, sensitivity of FFDM + CEM is significantly higher than ABUS sensitivity ($p = 0.03$). ABUS values indicate that the ability to recognise malignant lesions is varied – the most effective appeared to be the combination of ABUS and FFDM (AUC = 0.947), while the combination of ABUS and CEM showed a lower AUC value of 0.855. CEM showed the highest AUC value for a single method.

Our study showed that both ABUS and CEM may serve as a valuable complementary method for FFDM – both methods combined with FFDM cause accuracy improvement; moreover, ABUS increases sensitivity. However, it comes at the expense of decreased specificity. ABUS as an ultrasound method does not pose a burden for the patient; it may be performed fast by an experienced electro-radiologist and interpreted by a radiologist at the workstation. To achieve subtraction images on CEM an intravenous iodine contrast agent must be administered, which may be a contraindication for the examination in the case of patients with a history of allergic reactions, renal failure, or hyperthyroidism or it may be, in rare cases, life threatening due to the possibility of allergy to contrast agent. CEM applying intravenous contrast agent injection requires the patient's preparation including restraining from food, and measuring TSH values and renal parameters before the procedure. These requirements might generate further contraindications. ABUS, however, does not require any patient preparation, and there are practically no contraindications to its performance – ABUS detects more lesions than CEM, but their clinical importance is lower than for CEM. ABUS more precisely describes focal lesions' margins, which are

dependent on the malignancy grade. ABUS is a multidimensional ultrasound method that enables focal lesion assessment on different planes by creating reconstructions at the workstations. Additionally, performance of CEM is connected with patient discomfort due to the necessary intravenous administration and potential negative sensations after contrast administration. However, ABUS is not a functional imaging in comparison to CEM, with post-contrast enhancement and its quantitative and qualitative assessment. ABUS allows us to assess a lesion's size more accurately than CEM. The above study shows that both ABUS and CEM may pose a valuable additive tool for FFDM in screening. Concluding from the performed analysis, ABUS may be more suitable for introduction in screening than CEM due to its better accuracy parameters for the combinations ABUS + FFDM than ABUS + CEM, and due to the possibility of detecting more lesions, their characteristics, simplicity of performance, less burden for the patient, and no need for patient preparation.

Disclosures

1. Institutional review board statement: The study received approval from the Ethics Committee of the Regional Medical Chamber in Krakow, with the approval number: 293/KBL/OIL/2020.
2. Assistance with the article: None.
3. Financial support and sponsorship: None.
4. Conflicts of interest: None.

References

1. Swedish Organised Service Screening Evaluation Group. Reduction in breast cancer mortality from organized service screening with mammography: 1. Further confirmation with extended data. *Cancer Epidemiol Biomarkers Prev* 2006; 15: 45-51.
2. Hendrick RE, Smith RA, Rutledge JH, Smart CR. Benefit of screening mammography in women aged 40-49: a new meta-analysis of randomized controlled trials. *J Natl Cancer Inst Monogr* 1997; 22: 87-92.
3. Tabár L, Vitak B, Chen HH, Yen MF, Duffy SW, Smith RA. Beyond randomized controlled trials: organized mammographic screening substantially reduces breast carcinoma mortality. *Cancer* 2001; 91: 1724-1731.
4. Duffy SW, Tabár L, Chen HH, Holmqvist M, Yen MF, Abdsalahet S, et al. The impact of organized mammography service screening on breast carcinoma mortality in seven Swedish counties. *Cancer* 2002; 95: 458-469.
5. McCormack VA, dos Santos Silva I. Breast density and parenchymal patterns as markers of breast cancer risk: a meta-analysis. *Cancer Epidemiol Biomarkers Prev* 2006; 15: 1159-1169.
6. Chiu SY, Duffy S, Yen AM, Tabár L, Smith RA, Chen HH. Effect of baseline breast density on breast cancer incidence, stage, mortality, and screening parameters: 25-year follow-up of a Swedish mammographic screening. *Cancer Epidemiol Biomarkers Prev* 2010; 19: 1219-1228.
7. Fallenberg EM, Dromain C, Diekmann F, Renz DM, Amer H, Ingold-Heppner B, et al. Contrast-enhanced spectral mammography: does mammography provide additional clinical benefits or can some radiation exposure be avoided? *Breast Cancer Res Treat* 2014; 146: 371-381.
8. Lalji UC, Jeukens CR, Houben I, Nelemans PJ, van Engen RE, van Wylick E, et al. Evaluation of low-energy contrast-enhanced spectral mammography images by comparing them to full-field digital mammography using EUREF image quality criteria. *Eur Radiol* 2015; 25: 2813-2820.
9. Francescone MA, Jochelson MS, Dershaw DD, Sung JS, Hughes MC, Zheng J, et al. Low energy mammogram obtained in contrast-enhanced digital mammography (CEDM) is comparable to routine full-field digital mammography (FFDM). *Eur J Radiol* 2014; 83: 1350-1355.
10. Folkman J, Klagsbrun M. Angiogenic factors. *Science* 1987; 235: 442-447.
11. Folkman J, Watson K, Ingbr D, Hanahan D. Induction of angiogenesis during the transition from hyperplasia to neoplasia. *Nature* 1989; 339: 58-61.
12. Schneider BP, Miller KD. Angiogenesis of breast cancer. *J Clin Oncol* 2005; 23: 1782-1790.

13. Pham CD, Roberts TP, van Bruggen N, et al. Magnetic resonance imaging detects suppression of tumor vascular permeability after administration of antibody to vascular endothelial growth factor. *Cancer Invest* 1998; 16: 225-230.
14. Cheung YC, Lin YC, Wan YL, Huang PC, Lo YF, Tsai HP, et al. Diagnostic performance of dual-energy contrast-enhanced subtraced mammography in dense breasts compared to mammography alone: interobserver blind-reading analysis. *Eur Radiol* 2014; 24: 2394-2403.
15. Patel B, Garza SA, Eversman S, López-Álvarez YM, Kosiorsek HE, Pockaj BA. Assessing tumor extent on contrast-enhanced spectral mammography versus full-field digital mammography and ultrasound. *Clin Imaging* 2017; 46: 78-84.
16. Mori M, Akashi-Tanaka S, Suzuki S, Daniels MI, Watanabe C, Hirose M, Nakamura S. Diagnostic accuracy of contrast-enhanced spectral mammography in comparison to conventional full-field digital mammography in a population of women with dense breasts. *Breast Cancer* 2017; 24: 104-110.
17. Lobbes MB, Lalji U, Houwers J, Nijssen EC, Nelemans PJ, van Roozendaal L, et al. Contrast-enhanced spectral mammography in patients referred from the breast cancer screening programme. *Eur Radiol* 2014; 24: 1668-1676.
18. Łuczyńska E, Heinze S, Dyczek S, Blecharz P, Ryś J, Reinfuss M. Contrast-enhanced spectral mammography: comparison with conventional mammography and histopathology in 152 women. *Korean J Radiol* 2014; 15: 689. DOI: 10.3348/kjr.2014.15.6.689.
19. Feng L, Lei S, Zhang L, Li N, Xie Y. Comparison of contrast-enhanced spectral mammography and contrast-enhanced MRI in screening multifocal and multicentric lesions in breast cancer patients. *Contrast Media Mol Imaging* 2022; 2022: 4224701. DOI: 10.1155/2022/4224701.
20. Lee-Felker S, Tekchandani L, Thomas M, Gupta E, Andrews-Tang D, Roth A, et al. Newly diagnosed breast cancer: Comparison of contrast-enhanced spectral mammography and breast MR imaging in the evaluation of extent of disease. *Radiology* 2017; 285: 389-400.
21. Fallenberg EM, Schmitzberger FF, Amer H, Ingold-Heppner B, Balleuquier C, Diekmann F, et al. Contrast-enhanced spectral mammography vs. mammography and MRI – clinical performance in a multi-reader evaluation. *Eur Radiol* 2016; 27: 2752-2764.
22. Daniaux M, Grüber L, De Zordo T, Geiger-Gritsch S, Amort B, Santner W, et al. Preoperative staging by multimodal imaging in newly diagnosed breast cancer: Diagnostic performance of contrast-enhanced spectral mammography compared to conventional mammography, ultrasound, and MRI. *Eur J Radiol* 2023; 163: 110838. DOI:10.1016/j.ejrad.2023.110838.
23. Kuhl C. The current status of breast MR imaging. Part I. Choice of technique, image interpretation, diagnostic accuracy, and transfer to clinical practice. *Radiology* 2007; 244: 356-378.
24. Vourtsis A. Three-dimensional automated breast ultrasound: technical aspects and first results. *Diagn Interv Imaging* 2019; 100: 579-592.
25. Karst I, Henley C, Gottschalk N, Floyd S, Mendelson E. Three-dimensional automated breast US: facts and artifacts. *Radiographics* 2019; 39: 913-931.
26. Nicosia L, Ferrari F, Bozzini A, Latronico A, Trentin C, Meneghetti L, et al. Automatic breast ultrasound: state of the art and future perspectives. *Ecancermedicalscience* 2020; 14: 1062. DOI: 10.3332/ecancer.2020.1062.
27. Van Zelst J, Platel B, Karssemeijer N, Mann R. Multiplanar reconstructions of 3D automated breast ultrasound improve lesion differentiation by radiologists. *Acad Radiol* 2015; 22: 1489-1496.
28. Vourtsis A, Berg W. Breast density implications and supplemental screening. *Eur Radiol* 2019; 29: 1762-1777.
29. Yuan W, Hsu H, Chen Y, Wu C. Supplemental breast cancer-screening ultrasonography in women with dense breasts: a systematic review and meta-analysis. *Br J Cancer* 2020; 123: 673-688.
30. Brem RF, Tabár L, Duffy SW, Inciardi MF, Guingrich JA, Hashimoto BE, et al. Assessing improvement in detection of breast cancer with three-dimensional automated breast US in women with dense breast tissue: the SomoInsight Study. *Radiology* 2015; 274: 663-673.
31. Wilczek B, Wilczek H, Rasouliyan L, Leifland K. Adding 3D automated breast ultrasound to mammography screening in women with heterogeneously and extremely dense breasts: report from a hospital-based, high-volume, single-center breast cancer screening program. *Eur J Radiol* 2016; 85: 1554-1563.
32. Covington MF. Contrast-enhanced mammography implementation, performance, and use for supplemental breast cancer screening. *Radiol Clin North Am* 2021; 59: 113-128.
33. Gatta G, Cappabianca S, La Forgia D, Massafra R, Fanizzi A, Cucurullo V, et al. Second-generation 3D automated breast ultrasonography (prone ABUS) for dense breast cancer screening integrated to mammography: effectiveness, performance and detection rates affiliations. *J Pers Med* 2021; 11: 875. DOI: 10.3390/jpm11090875.
34. Covington MF, Salmon S, Weaver BD, Fajardo LL. State-of-the-art for contrast-enhanced mammography. *Br J Radiol* 2024; 97: 695-704.
35. Patel BK, Lobbes MBI, Lewin J. Contrast enhanced spectral mammography: a review. *Semin Ultrasound CT MRI* 2018; 39: 70-79.
36. Lobbes MBI, Smidt ML, Houwers J, Tjan-Heijnen VC, Wildberger JE. Contrast enhanced mammography: techniques, current results and potential indications. *Clin Radiol* 2013; 68: 935-944.
37. Drukteinis JS, Mooney B, Flowers CI, Gatenby RA. Beyond mammography: new frontiers in breast cancer screening. *Am J Med* 2013; 126: 472-479.
38. Kolb TM, Lichy J, Newhouse JH. Comparison of the performance of screening mammography, physical examination, and breast US and evaluation of factors that influence them: an analysis of 27,825 patient evaluations. *Radiology* 2002; 225: 165-175.
39. Carney PA, Miglioretti DL, Yankaskas BC, Kerlikowske K, Rosenberg R, Rutter CM, et al. Individual and combined effects of age, breast density, and hormone replacement therapy use on the accuracy of screening mammography. *Ann Intern Med* 2003; 138: 168-175.
40. Berg WA. Tailored supplemental screening for breast cancer: what now and what next. *AJR Am J Roentgenol* 2009; 192: 390-399.
41. Brekelmans CT, Seynaeve C, Bartels CC, Tilanus-Linthorst MM, Meijers-Heijboer EJ, Crepin CM, et al. Effectiveness of breast cancer surveillance in BRCA1/2 gene mutation carriers and women with high familial risk. *J Clin Oncol* 2001; 19: 924-930.

42. Chart PL, Franssen E. Management of women at increased risk for breast cancer: preliminary results from a new program. *CMAJ* 1997; 157: 1235-1242.
43. Macmillan RD. Screening women with a family history of breast cancer – results from the British Familial Breast Cancer Group. *Eur J Surg Oncol* 2000; 26: 149-152.
44. Scheuer L, Kauff N, Robson M, Kelly B, Barakat R, Satagopan J, et al. Outcome of preventive surgery and screening for breast and ovarian cancer in BRCA mutation carriers. *J Clin Oncol* 2002; 20: 1260-1268.
45. Warner E, Plewes DB, Shumak RS, Catzavelos GC, Di Prospero LS, Yaffe MJ, et al. Comparison of breast magnetic resonance imaging, mammography, and ultrasound for surveillance of women at high risk for hereditary breast cancer. *J Clin Oncol* 2001; 19: 3524-3531.
46. Boyd NF, Guo H, Martin LJ, Sun L, Stone J, Fishell E, et al. Mammographic density and the risk and detection of breast cancer. *N Engl J Med* 2007; 356: 227-236.
47. Sorin V, Yagil Y, Yosepovich A, Shalmon A, Gotlieb M, Neiman OH, Sklair-Levy M. Contrast enhanced spectral mammography in women with intermediate breast cancer risk and dense breasts. *AJR Am J Roentgenol* 2018; 211: W267-W274. DOI: 10.2214/AJR.17.19355.
48. Sung JS, Lebron L, Keating D, D'Alessio D, Comstock CE, Lee CH, et al. Performance of dual-energy contrast-enhanced digital mammography for screening women at increased risk of breast cancer. *Radiology* 2019; 293: 81-88.
49. Kim G, Mehta TS, Brook A, Du L, Legare K, Phillips J. Enhancement type at contrast-enhanced mammography and association with malignancy. *Radiology* 2022; 305: 299-306.
50. Rudnicki W, Heinze S, Niemiec J, Kojas Z, Sas-Korczyńska B, Hendrick EB. Correlation between quantitative assessment of contrast enhancement in contrast-enhanced spectral mammography (CESM) and histopathology – preliminary results. *Eur Radiol* 2019; 29: 6220-6226.
51. Cain N, Rahbar G, Park E, Tang M, Andrews-Tang D, Gupta E, et al. Quantitative analysis of contrast-enhanced mammography for risk stratification of benign versus malignant disease and molecular subtype. *J Breast Imaging* 2022; 4: 496-505.
52. Xu W, Zheng B, Chen W, Wen C, Zeng H, He Z, et al. Can the delayed phase of quantitative contrast-enhanced mammography improve the diagnostic performance on breast masses? *Quant Imaging Med Surg* 2021; 11: 3684-3697.
53. Wang S, Wang Z, Li R, You C, Mao N, Jiang T, et al. Association between quantitative and qualitative image features of contrast-enhanced mammography and molecular subtypes of breast cancer. *Quant Imaging Med Surg* 2022; 12: 1270-1280.
54. Miller MM, Rubaiyat AHM, Rohde GK. Predicting malignancy of breast imaging findings using quantitative analysis of contrast-enhanced mammography (CEM). *Diagnostics (Basel)* 2023; 13: 1129. DOI: 10.3390/diagnostics13061129.