RESEARCH

Open Access



Analysis of the sagittal root angle and its correlation with hard and soft tissue indices in anterior teeth for immediate implant evaluation: a retrospective study

Mengru Shi^{1,2†}, Xiaoshuang Wang^{1,2†}, Peisheng Zeng^{1,2†}, Haiwen Liu^{1,2}, Zhuohong Gong¹, Yixiong Lin^{1,2}, Zhipeng Li^{1*}, Zetao Chen^{1,2*} and Zhuofan Chen¹

Abstract

Background: To assess the root angle characteristics of maxillary incisors, and to analyze the relationship between the root angle and other implant-related anatomical indices to use the sagittal root angle as an index for immediate implant evaluation and design.

Methods: A random sample consisting of 400 cone-beam computed tomography (CBCT) images and 65 maxillary plaster models were selected for the present study. CBCT and stereolithography (STL) scan images were imported as DICOM files into coDiagnostiX software for matching the hard and soft tissue. The angle between the long axis of the anterior tooth and the corresponding alveolar bone and implant-related hard and soft tissue indices were measured in the sagittal section. Descriptive statistics, frequency analysis, multi-level comparisons, and correlation analyses were performed.

Results: The average sagittal root angles were 15° at the central incisor and 19° at the lateral incisor. The root angle in males was significantly larger than that in females, and increased with age. The largest angle, 22.35°, was found in the lateral incisors of the oldest (> 50 years old) male group. The root angle was found to correlate with coronal buccal bone thickness, coronal palatal bone thickness, apical buccal bone thickness, palatal bone thickness, and the below apex bone thickness.

Conclusions: The sagittal root angle could reflect the distribution of other implant-related anatomical indices, which may provide additional reference for the evaluation of immediate implant placement.

Keywords: Immediate implant placement, Sagittal angle, Root inclination, Alveolar bone, Maxillary anterior tooth

*Correspondence: lizhp25@mail.sysu.edu.cn; chenzet3@mail.sysu.edu.cn [†]Mengru Shi, Xiaoshuang Wang and Peisheng Zeng have contributed equally to this work

¹ Hospital of Stomatology, Guanghua School of Stomatology, Sun Yat-sen University and Guangdong Provincial Key Laboratory of Stomatology, Guangzhou, China

Full list of author information is available at the end of the article



Background

Immediate implant placement, especially in the anterior region of the maxilla, is a delicate decision, and some factors need to be taken into consideration, such as anatomical characteristics, surgical techniques, and prosthodontics design [1]. It is important to conduct thorough assessments before making implant treatment plans to obtain ideal and predictable outcomes. The anatomical factors that have gained the most attention

© The Author(s) 2021. **Open Access** This article is licensed under a Creative Commons Attribution 4.0 International License, which permits use, sharing, adaptation, distribution and reproduction in any medium or format, as long as you give appropriate credit to the original author(s) and the source, provide a link to the Creative Commons licence, and indicate if changes were made. The images or other third party material in this article are included in the article's Creative Commons licence, unless indicated otherwise in a credit line to the material. If material is not included in the article's Creative Commons licence and your intended use is not permitted by statutory regulation or exceeds the permitted use, you will need to obtain permission directly from the copyright holder. To view a copy of this licence, visit http://creativecommons.org/ficenses/by/4.0/. The Creative Commons Public Domain Dedication waiver (http://creativecommons.org/publicdomain/zero/1.0/) applies to the data made available in this article, unless otherwise stated in a credit line to the data.

include alveolar bone wall thickness and gingiva phenotype, which are critical for determining implant position design and for ensuring long-term esthetic outcomes [2, 3]. The sagittal root angle, which corresponds to the alveolar bone characteristics, plays a key role in determining implant position [3–5].

The sagittal root angle, which measures the long axis as an immediate index for implant placement, is mainly used as the concept of restoration-orientation [4, 6, 7]. The ideal implant axis is proposed to correspond to the axis of the contralateral and adjacent tooth inside the alveolar bone, and the implant is inclined to palatal [8, 9]. Limited by insufficient bone dimensions around the tooth root, especially on the labial side, the root apex, and a thin gingiva phenotype, it is hard to place an implant following the axis of the contralateral corresponding tooth, as bone fenestration and dehiscence may occur [10–12]. Thus, a pre-implantation evaluation of the root angle, accounting for the characteristics of the surrounding implant-related hard and soft tissues, is crucial for planning an immediate implant placement.

Previous studies have reported that the sagittal root angle is also closely related to the surrounding implantrelated hard and soft tissues [13–15], which implies that the root angle is not simply an implant inclination indicator, but may have many more uses. However, insufficient understanding of the relationship between the root angle and other anatomical indices limits its clinical applications. Sagittal root angle has not been used routinely as a vital anatomical index for pre-implantation evaluation and design. It is of great clinical significance to elucidate the relationship between the sagittal root angle and other immediate implant-related hard and soft tissue indices, so that we can use the root angle as an index to optimize the evaluation and design of the immediate implant process. Therefore, in this manuscript, we explored the root angle characteristics of maxillary incisors, and analyzed the relationship between the sagittal root angle and other implant-related alveolar bone, tooth, and gingiva indices around the root.

Methods

Data collection and study design

The protocol for the present study was approved by the Ethics Committee of the Sun Yat-sen University Hospital. Being a retrospective study, the need of informed consent was waived by the Ethics Committee of the Sun Yat-sen University Hospital (KQEC-2020-29). The cone beam computed tomography (CBCT) data and plaster models used for scanning were obtained from databases at the Departments of Oral Radiology and Oral Implantology, Hospital of Stomatology, Guanghua School of Stomatology, Sun Yat-sen University from October 1, 2019 to

July 10, 2010. For the analysis of the sagittal root angle characteristics in different teeth, age, and gender groups in the study population. The data were taken from a representative sample of patients who underwent CBCT imaging and had plaster models for various indications. Data including age and gender were also collected with the CBCT scans selected for measurements.

Sample size

In the present study, we calculated the minimum sample size [16] with 95% confidence level (α =0.05) and 80% power of test (β =0.2) using the website https://sample-size.net/. The total group size required was 196 subjects, calculated using the formula N=AB / (E / S).

Inclusion criteria

(1) CBCT images of subjects aged 18 years or older; (2) CBCT images including four natural teeth in the region of interest (from the right lateral to the left lateral incisors) that were of acceptable quality for performing the measurements; (3) CBCT images were obtained using the same machine and general technical settings; (4) Maxillary plaster models with intact labial gingiva in the region of interest (from right lateral to left lateral incisors) were of acceptable quality for performing the measurements [17].

Exclusion criteria

(1) CBCT images indicating severe alveolar bone resorption, severe periodontitis or crowding, and infectious pathology; (2) CBCT images with distorted or scatter artifact; (3) CBCT images showing orthodontic treatments or restorations; (4) CBCT images indicating evident root resorption, root fracture apical resection, and/ or periapical lesions [18]; (5) Maxillary plaster models with damage and/or evident bubbles in the region of interest (from the right lateral to the left lateral incisors).

Acquisition of CBCT images and stereolithography (STL) images

CBCT images (NewTom VG; QR s.r.l., Verona, Italy) were acquired with a voxel size of 0.3 mm, exported in DICOM multi-file format, and imported into coDiagnostiX(version 9.12; Dentalwings, Montreal, Canada) to evaluate the central sagittal section of the anterior teeth.

Plaster molds were imaged using an intraoral scanner (CS3600, Carestream Dental, Rochester, NY, USA), following the manufacturer's instructions. The scan images were exported in STL format, and imported into coDiagnostiX for matching with the CBCT images from the same individual and evaluation of the central sagittal section of the anterior teeth [19].

Data measurement

Standardized protocols were used to obtain the sagittal sections to be used for measurement (Additional file 1: Fig. S1). Sagittal sections of four anterior teeth were saved as TIFF files to be used for hard and soft tissue measurements (Fig. 1a, b). STL formatted scan images were imported into coDiagnostiXTM and matched with the CBCT images from the same individual, after which the central sagittal sections of the anterior teeth were captured. This experiment has developed a standardized measurement process to obtain pictures and measurement data, and try to avoid measurement bias in the measurement process [19, 20].

All sagittal section images were processed using Adobe Illustrator software (version 4.0, Adobe Systems Inc, California, USA). The sagittal root angle was defined as the angle between the long axis of the anterior tooth and the long axis of the corresponding alveolar bone in the sagittal plane (Fig. 1c). Other implant-related hard and soft anatomical indices were divided into five parts, based on their clinical significance (Fig. 1d).

Part 1. Buccal bone and gingiva dimensions are presented in the red region, and are related to possible bone fenestration or perforation at the labial side, as well as esthetic outcomes. The thickness of the labial gingiva and

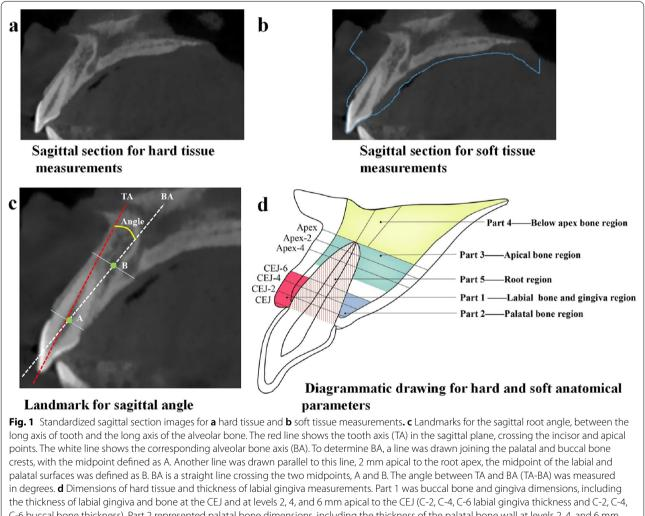

C-6 buccal bone thickness). Part 2 represented palatal bone dimensions, including the thickness of the palatal bone wall at levels 2, 4, and 6 mm apical to the CEJ (C-2, C-4, C-6 palatal bone thickness). Part 3 represented apical bone dimensions, including the thickness of the labial and palatal bone walls around the apex, measured at the apex and at levels 2 and 4 mm coronal to the apex, respectively (R-0, R-2, R-4 buccal bone thickness). Part 4 represented bone dimensions below the apex, including the length of the root apex to the alveolar palatal plane, measured along the long axis of the anterior tooth (TA-Apex to Palate) and the corresponding alveolar bone axis (BA-Apex to Palate). Part 5 represented root dimensions, including the root diameters measured at levels 2, 4, and 6 mm apical to the CEJ, 2, 4 mm coronal to the apex (C-0, C-2, C-4, C-6, R-2, R-4 root diameter)

bone at the cemento-enamel junction (CEJ) and at levels 2, 4, and 6 mm apical to the CEJ levels were measured.

Part 2. Palatal bone dimensions are presented in the blue region, and may provide an alternative bone for implant placement. The thickness of the palatal bone wall at levels 2, 4, and 6 mm apical to the CEJ were measured.

Part 3. Apical bone dimensions are presented in the green region, and are closely related to the primary stability of the implants. The thickness of the labial and palatal bone wall around the apex was measured at the apex and at levels 2 mm and 4 mm coronal to the apex, respectively.

Part 4. The bone dimensions under the root apex are presented in the yellow region, and can be used to determine the embedding depth of the implant. The length from the root apex to the alveolar palatal plane was measured along the long axis of the anterior tooth and the corresponding alveolar bone.

Part 5. Root dimensions are presented in the brown region, and have a close relationship with the implant diameter and placement gap. The root diameters were measured at levels 2, 4, and 6 mm apical to the CEJ, and 2 mm and 4 mm coronal to the apex.

Refer to Additional file 2: Fig. S2 for detailed measurement steps.

Statistical analysis

Statistical analysis was performed using the SPSS (Version 20; Inc., Chicago, IL, USA) standard statistical package. Levene's test was used to evaluate the variance equality of the samples. For two independent samples with variance equality, Student's t-test was used. Otherwise, the non-parametric Mann-Whitney test was used. The parametric ANOVA test was used to compare three or more independent samples. Otherwise, the nonparametric Kruskal-Wallis test was used. Karl Pearson correlation coefficients (R) were used to assess the relationships between sagittal root angle and bone thickness, root width, and gingiva thickness. P < 0.05 was considered statistically significant. For the analysis of the correlation between root angle and other hard and soft tissue indices [21], the total group size required was 92 subjects, calculated using the formula $N = [(Z_{\alpha} + Z_{\beta})/C]^2 + 3$.

Results

Sagittal root angle characteristics in the study population

Imaging data from 400 patients, totaling 1600 teeth (4 teeth from each patient, including the right and left central and lateral incisors), and 65 maxillary plaster models, including 130 anterior teeth, were selected for the present study. The average age was 35.88 years (range,

19–80 years), and of the 400 patients, 172 (43%) were male and 228 (57%) were female.

The angle of the right central incisor was $15.24^{\circ} \pm 7.61^{\circ}$, $14.99^{\circ} \pm 7.08^{\circ}$ for the left central incisor, $19.15^{\circ} \pm 7.56^{\circ}$ for the right lateral incisor, and $19.24^{\circ} \pm 7.61^{\circ}$ for the left lateral incisor. The results indicated significant differences between the central and lateral incisors on both the right and left sides (P < 0.01). There was no significant difference between the two central incisors or the two lateral incisors (Table 1). Based on these results, only the right central and right lateral incisors were chosen for subsequent research. To better understand the distribution characteristics of the sagittal root angle, the frequency distribution was analyzed (Table 2; Fig. 2c). The angle was primarily distributed between 15 and 20° in both the central and lateral incisors.

Angle characteristics according to age group

The sample population was divided into three groups according to age: $\geq 18 < 30$ years, $\geq 30 < 50$ years, and ≥ 50 years. The average sagittal root angle for each group was as follows: $13.14^{\circ} \pm 7.30^{\circ}$, $16.41^{\circ} \pm 6.96^{\circ}$, and $17.45^{\circ} \pm 8.65^{\circ}$ for the central incisor, and $16.79^{\circ} \pm 6.81^{\circ}$, $20.16^{\circ} \pm 7.72^{\circ}$, and $22.35^{\circ} \pm 7.25^{\circ}$ for the lateral incisor, respectively (Table 3). Significant differences were found between the three age groups for both the central and lateral incisors (*P* < 0.01), as seen in Fig. 2b.

Angle characteristics according to gender

The sagittal root angles in males and females were $16.40^{\circ}\pm7.70^{\circ}$ and $14.37^{\circ}\pm7.46^{\circ}$ for the central incisor, $20.36^{\circ}\pm7.73^{\circ}$, and $18.25^{\circ}\pm7.33^{\circ}$ for the lateral incisor, respectively (Table 4). Significant differences were found between males and females for both the central and lateral incisors (*P* < 0.01), as seen in Fig. 2a.

Angle characteristics according to age and gender

The sagittal root angles for central and lateral incisors in males and females of different age groups are presented in Fig. 2d. Overall, the lateral incisor in males > 50 years of age had the largest angle, while the central incisor in females 18–30 years of age had the smallest angle.

Table 1 Angle characteristics according to teeth location and teeth type (mean \pm SD)

Teeth location	Angle		Statistic
	Central incisor	Lateral incisor	test (P value)
Right side	15.24±7.61	19.15 ± 7.56	P<0.01
Left side	14.99 ± 7.08	19.24 ± 7.61	P<0.01
Statistic test (P value)	P = 0.624	P = 0.881	

Angle group	Angle (n, %row)		
	Center incisor	Lateral incisor	Overall
<0°	- 3.87±2.90 (8, 2%)	- 0.12 (1, 0.25%)	- 3.45 ± 2.99 (9, 1.12%)
$\geq 0^{\circ} < 5^{\circ}$	3.33±1.20 (28, 7%)	2.73±1.33 (8, 2%)	3.20±1.24 (36, 4.5%)
\geq 5° < 10°	7.87±1.36 (61, 15.25%)	8.41±1.35 (28, 7%)	8.04±1.37 (89, 11.13%)
\geq 10° < 15°	12.66±1.41 (100, 25%)	13.03±1.46 (86, 21.5%)	12.83±1.44 (186, 23.25%
\geq 15° < 20°	17.66±1.38 (105, 26.25%)	17.30±1.44 (117, 29.25%)	17.47±1.42 (222, 27.75%
\geq 20° < 25°	22.28±1.43 (62, 15.5%)	22.53±1.41 (75, 18.75%)	22.42±1.42 (137, 17.13%
\geq 25° < 30°	27.03±1.22 (25, 6.25%)	27.24±1.36 (47, 11.75%)	27.17±1.31 (72, 9%)
\geq 30°	34.35±5.87 (11, 2.75%)	33.97±3.50 (38, 9.5%)	34.05±4.08 (49, 6.13%)
Overall	15.24 ± 7.62 (400, 100%)	19.16±7.56 (400, 100%)	17.20±7.84 (800, 100%)

Table 2 Angle characteristics according to angle group and teeth type (mean \pm SD)

n indicates no. of involved teeth

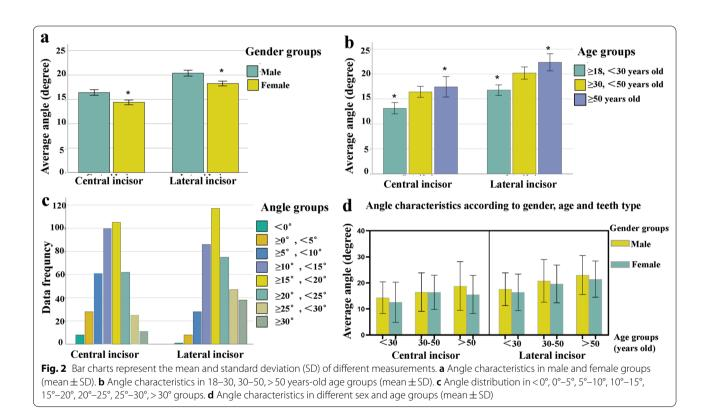

Table 3	Angle characteristics	according to age	group (mean \pm SD)
---------	-----------------------	------------------	-----------------------

Age group	N (%row)	Angle (n, %row)		
		Central incisor	Lateral incisor	Overall
≥18<30	330 (41.25)	13.14±7.30	16.79±6.81	14.96±7.28
≥ 30<50	328 (41)	16.41 ± 6.96	20.16 ± 7.72	18.28 ± 7.57
≥ 50	142 (17.75)	17.45 ± 8.65	22.35 ± 7.25	19.90 ± 8.32
Statistic test (P value)		P<0.01	P<0.01	P<0.01

N indicates no. of involved individuals

Gender	N (%row)	Angle (n, %row)		
		Central incisor	Lateral incisor	Overall
Male	344 (43%)	16.40±7.70	20.36±7.73	18.38±7.95
Female	456 (57%)	14.37 ± 7.46	18.25 ± 7.33	16.31 ± 7.63
Statistic test (P value)		P<0.01	P<0.01	P<0.01

Table 4 Angle characteristics according to gender (mean \pm SD)

N indicates no. of involved individuals

The correlation of sagittal root angle with other implant-related hard and soft tissue indices

The correlation analysis results are presented as *P*-values and coefficient of correlation *R*-values, as seen in Table 5.

Part 1. Buccal bone and gingiva dimension

The thickness of the labial gingiva at the CEJ and at levels 2, 4, and 6 mm apical to the CEJ had no correlation with the sagittal root angle (P>0.05), while the thickness of the buccal bone wall at levels 2 and 6 mm apical to the CEJ had a negative correlation.

Part 2. Palatal bone dimension

The thickness of the palatal bone wall at levels 4 and 6 mm apical to the CEJ have a significant positive correlation with the sagittal root angle.

Part 3. Apical bone dimension

800

800

800

800

800

800

800

< 0.01

< 0.01

0.892

0.632

0.111

0.295

0.883

0.192

-0.137

- 0.005

-0.017

-0.056

0.039

0.005

The thickness of the buccal bone wall at the apex and at levels 2 mm and 4 mm coronal to the apex have significant negative correlations with the sagittal root angle. The thickness of the palatal bone wall at the apex and at levels 2 mm and 4 mm coronal to the apex have a significant positive correlation with the angle.

Туре	Parameter	n	P value	<i>R</i> value
Buccal bone and gingival dimension	C-2 buccal bone thickness	800	0.01	-0.113
	C-4 buccal bone thickness	800	0.168	- 0.049
	C-6 buccal bone thickness	800	0.017	- 0.085
	C-2 Labial gingival thickness	130	.146	-0.128
	C-4 Labial gingival thickness	130	.353	- 0.082
	C-6 Labial gingival thickness	130	.447	- 0.067
Palatal bone dimension	C-2 Palatal bone thickness	800	0.533	0.022
	C-4 Palatal bone thickness	800	< 0.01	0.284
	C-6 Palatal bone thickness	800	< 0.01	0.476
Apical bone dimension	R-0 buccal bone thickness	800	< 0.01	- 0.501
	R-2 buccal bone thickness	800	< 0.01	- 0.247
	R-4 buccal bone thickness	800	< 0.01	-0.102
	R-0 Palatal bone thickness	800	< 0.01	0.604
	R-2 Palatal bone thickness	800	< 0.01	0.517
	R-4 Palatal bone thickness	800	< 0.01	0.422
Alveolar bone dimension	TA-Apex to Palate	800	< 0.01	- 0.467

Table 5 The correlation between angle and other implant-related bone, gingiva and teeth indicators in anterior teeth

BA-Apex to Palate

C-0 root diameter

C-2 Root diameter

C-4 Root diameter

C-6 Root diameter

R-2 Root diameter

R-4 Root diameter

n indicates no. of involved teeth

Root dimension

Part 4. Under root apex bone dimension

The length from the root apex to the alveolar palatal plane along the long axis of the anterior tooth had a significant negative correlation with the sagittal root angle. However, the length from the root apex to the alveolar palatal plane along the long axis of the bone has a significant positive correlation with the angle.

Part 5. Root dimension

The root diameter at levels 2, 4, and 6 mm apical to the CEJ, and at levels 2 mm and 4 mm coronal to the apex have no correlation with the sagittal root angle (P>0.05).

Scatter diagram and regression equations for sagittal root angle with correlated indices

A scatter diagram and regression equation were created for each pair of sagittal root angles and correlated indices, respectively (Fig. 3). From the regression analysis, only five indices had regression equations with goodness of fit values of $R^2 > 0.1$. For the thickness of the palatal bone 6 mm apical to the CEJ, $Y1=1.58+0.07 \times angle$ ($R^2=0.226$). For the thickness of the buccal bone at the apex, $Y2=3.73+0.19 \times angle$ ($R^2=0.364$). For the thickness of the buccal bone 2 mm coronal to the apex, $Y3=2.57+0.13 \times angle$ ($R^2=0.267$). For the buccal bone thickness 2 mm coronal to the apex, $Y4=2.1+0.08 \times angle$ ($R^2=0.178$). For the length from the apex to the palatal plane along the axis of the tooth, $Y5=12.1+0.25 \times angle$ ($R^2=0.231$).

Alveolar bone, tooth and gingiva distribution characteristics in different angle groups

To better understand how the sagittal root angle influenced the correlative index, the angle was divided into groups: $<0^{\circ}, \ge 0^{\circ} < 5^{\circ}, \ge 5^{\circ} < 10^{\circ}, \ge 10^{\circ} < 15^{\circ}, \ge 15^{\circ} < 20^{\circ}$, $\geq 20^{\circ} < 25^{\circ}$, and $\geq 30^{\circ}$, which were then used to create a line chart for the root angle and other related anatomical indices (Fig. 4). The average thickness of these angle-correlated bone indices for each angle group is displayed in Table 6. For coronal buccal bone and gingiva dimensions, as the root angle increased, the thickness of buccal bone decreased, without a regular trend. When the root angle was $> 25^\circ$, the coronal buccal bone thicknesses at levels 2, 4, and 6 mm apical to the CEJ were < 1 mm. For coronal palatal bone dimensions, as the root angle increased, the bone thickness increased, with an obvious trend. For all angle groups, the thickness of the coronal palatal bone was > 1 mm. When the root angle was $< 0^\circ$, the thickness of the palatal bone was < 2 mm. For the apical bone dimensions, as the root angle increased, the thickness of buccal bone decreased, with an obvious trend, while the palatal bone thickness at the corresponding levels increased steadily. When the root angle was > 10°, the buccal bone thickness was < 1 mm. For the bone dimensions under the root apex, as the root angle increased, the length from the apex to the palatal plane at the axis of the tooth decreased, with an obvious trend, while the length from the apex to the palatal plane at the axis of the bone increased, with an obvious trend. When the angle was > 25°, the length from the apex to the palatal plane at othe palatal plane at length plane at length from the apex to the palatal plane at length plane at length from the apex to the palatal plane at length p

Discussion

In the present study we explored the characteristics of the sagittal root angle of maxillary incisors in the study population, and analyzed the correlation between the angle and the dimensions of the alveolar bone, teeth, and gingiva around the root, in an effort to help clinicians better understand and utilize the angle as a clinical index for immediate implant placement design. In the study population, the angle was on average 15° at the central incisor and 19° at the lateral incisor, with the majority ranging 10°-25°. The angle was found to be larger in males than in females, and larger in the older than in the younger group. The sagittal root angle may reflect the distribution of other implant-related anatomical indices. For the correlation of the root angle with other immediate implantrelated hard and soft tissue anatomical indices, the smaller angle corresponded to thinner buccal bone and thicker palatal bone around both the CEJ and apex, and more available bone volume under the root apex along the tooth axis, which may provide further indications for immediate implant placement.

Sagittal root angle characteristics in the study population

There was no significant difference in the sagittal root angle between the right and left central incisors and the right and left lateral incisors, which was consistent with previous studies [10, 22]. The angle of the lateral incisor was found to be nearly 4° larger than that of the central incisor. The angle falls mostly in the range of 10° – 25° , and is rarely found in the extreme regions at either end, < 0° or > 30°, for both the central and lateral incisors. This suggests that most of the anterior teeth were inclined in the coronal direction relative to the alveolar bone.

The sagittal root angle revealed a tendency to increase with age, and significant differences were found between different age groups. Alveolar bone changes physiologically with age [23, 24]. The results of the present study show that outward and upward absorption of the alveolar bone caused the teeth to move palatal in relation to the alveolar bone, creating a gradual increase in angle. The angle in males was nearly 2° larger than in females. Combined with age and gender factors of the study population, the lateral incisor had the largest angle, 23.46°,

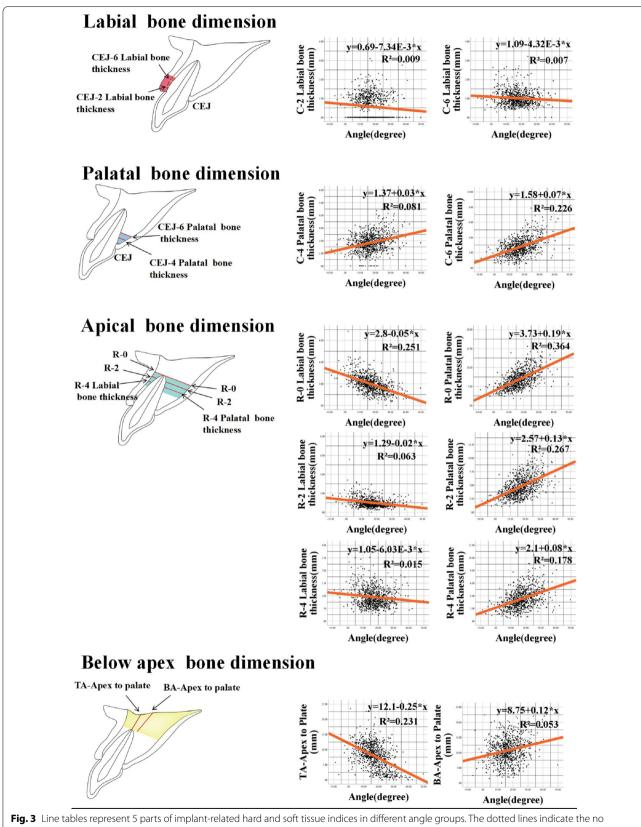

correlation parameter (P > 0.05), while the solid lines indicate the correlation parameter (P < 0.05)

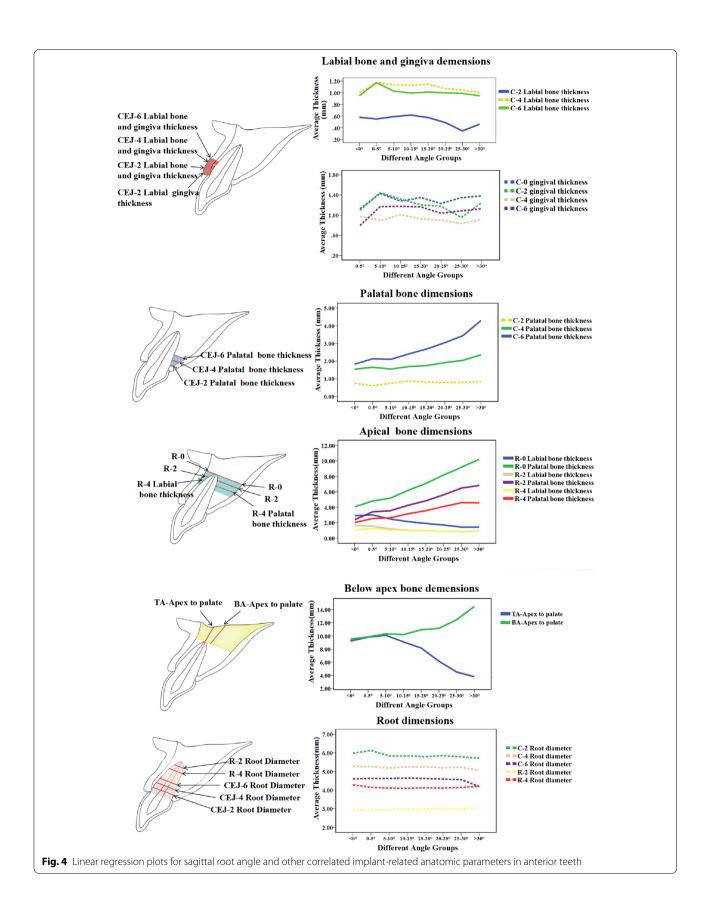

Angle groups	C-2 Buccal bone thickness	C-6 Buccal bone thickness	C-4 Palatal bone thickness	C-6 Palatal bone thickness	R-0 Buccal bone thickness	R-2 Buccal bone thickness
< 0°	0.86 ± 0.45	0.86±0.27	1.50 ± 0.54	1.70±0.64	3.02±0.71	1.53 ± 0.55
\geq 0° < 5°	0.51 ± 0.58	1.20 ± 0.54	1.61 ± 0.67	2.03 ± 0.91	2.98 ± 1.01	1.57 ± 0.95
\geq 5° < 10°	0.59 ± 0.58	1.00 ± 0.44	1.64 ± 0.62	2.25 ± 0.82	2.45 ± 0.76	1.19 ± 0.61
\geq 10° < 15°	0.65 ± 0.59	1.01 ± 0.36	1.68 ± 0.63	2.39 ± 0.82	2.12 ± 0.59	0.98 ± 0.38
\geq 15° < 20°	0.60 ± 0.67	1.03 ± 0.39	1.76 ± 0.69	2.66 ± 0.88	1.92 ± 0.66	0.94 ± 0.39
\geq 20° < 25°	0.50 ± 0.61	1.00 ± 0.39	2.02 ± 0.80	3.13 ± 1.15	1.70 ± 0.56	0.89 ± 0.34
\geq 25° < 30°	0.37 ± 0.54	0.95 ± 0.34	2.16 ± 0.75	3.46 ± 1.19	1.41 ± 0.54	0.81 ± 0.24
$\geq 30^{\circ}$	0.52 ± 0.69	0.94 ± 0.40	2.41 ± 1.04	4.29 ± 1.52	1.40 ± 0.65	0.97 ± 0.41
Overall	0.56 ± 0.62	1.01 ± 0.39	1.84 ± 0.75	2.77 ± 1.13	1.97 ± 0.76	0.99 ± 0.47
Angle groups	R-4 Buccal bone thickness	R-0 Palatal bone thickness	R-2 Palatal bone thickness	R-4 Palatal bone thickness	TA-Apex to Plate	BA-Apex to Plate
< 0°	1.00 ± 0.34	3.94±1.04	2.16±0.71	1.96±0.78	8.44±4.48	8.04 ± 4.39
\geq 0° < 5°	1.29 ± 0.56	4.43 ± 1.29	3.09 ± 1.03	2.32 ± 0.87	9.89 ± 4.22	9.58 ± 4.33
\geq 5° < 10°	1.02 ± 0.46	5.12 ± 1.46	3.55 ± 1.25	2.67 ± 1.15	10.13 ± 2.85	10.42 ± 3.43
\geq 10° < 15°	0.92 ± 0.34	6.05 ± 1.69	4.18 ± 1.46	3.10 ± 1.20	9.38 ± 3.14	10.09 ± 3.88
\geq 15° < 20°	0.93 ± 0.37	6.86 ± 1.85	4.72 ± 1.53	3.51 ± 1.26	8.31 ± 3.65	10.68±3.66
\geq 20° < 25°	0.89 ± 0.32	8.13 ± 2.30	5.58 ± 2.00	4.11 ± 1.68	6.40 ± 3.62	10.85 ± 4.30
\geq 25° < 30°	0.86 ± 0.30	8.77 ± 2.17	6.20 ± 1.97	4.43 ± 1.59	4.64 ± 3.99	12.17 ± 3.99
\geq 30°	1.01 ± 0.41	10.29 ± 2.74	6.93 ± 2.38	4.73 ± 1.84	2.90 ± 3.02	13.98 ± 4.35
Overall	0.95 ± 0.38	6.93 ± 2.42	4.78 ± 1.94	3.51 ± 1.52	7.85 ± 4.03	10.80 ± 4.04

 Table 6
 Angle correlated indicators in anterior teeth in different angle groups

in the oldest male group, and the central incisor had the smallest angle, 12.86°, in the youngest female group.

Correlation of sagittal root angle with immediate implant-related hard and soft tissue indices

The sagittal root angle was significantly correlated with apical bone wall thickness and bone thickness under the root apex and palatal bone wall (p < 0.01), and had a moderate correlation with coronal buccal bone thickness (p < 0.05). No correlation was found between labial gingiva thickness and root diameter at any position (p > 0.05). These results revealed that the sagittal root angle may reflect the characteristics of other implant-related anatomical indices, especially the bone distribution around the CEJ, root apex, and under the root apex.

For coronal buccal bone thickness, the thickness at levels 2 and 6 mm apical to the CEJ were negatively correlated with the root angle, but without a regular trend. In regards to esthetics, a minimum labial wall thickness of 2 mm was required to provide adequate soft tissue support and prevent further gingiva recession [25, 26]. A larger root angle corresponded to thinner buccal bone, which was accompanied by higher esthetic risks. The results of the present study indicated that the buccal bone thickness was always < 2 mm, which suggested that CBCT was indispensable to evaluate the buccal bone thickness when planning an immediate implant for possible bone

augmentation procedure due to concern for long-term esthetics (Table 6). When the angle was > 25°, the buccal bone thickness at levels 2, 4, and 6 mm apical to the CEJ was < 1 mm, which reflected the increased risk of buccal bone wall defect when placing an implant [27, 28].

For coronal palatal bone wall thickness, the thickness at levels 4 and 6 mm apical to the CEJ was positively correlated with the root angle, without a regular trend. For all angle groups, the thickness of the coronal palatal bone was > 1 mm (Table 6). When the root angle was < 0°, the thickness of the bone wall was < 2 mm, which was relatively thin. Increased root angles reflected thicker palatal bone, and demonstrated that more reserved bone volume could be used to adjust the implant to the proper position [14].

For the apical bone dimension, as the sagittal root angle increased, the thickness of the palatal bone at the apex and at levels 2 mm and 4 mm coronal to the apex increased gradually, while the corresponding labial wall thickness decreased slightly. The apical palatal bone had an average thickness of 3.51–6.93 mm (Table 6), which was typically sufficient for the primary stability of the implant. The apical buccal bone was thin, with an average thickness of 0.94–1.97 mm, which required more attention when placing an implant, in order to protect the intact buccal bone wall. Smaller sagittal root angels were related to thicker buccal bone around the apex, which indicated a better likelihood for sufficient primary stability for immediate implant placement. The results of the present study showed that when the root angle was > 10°, the buccal bone thickness at levels 2 mm and 4 mm coronal to the apex was > 1 mm (Table 6), indicating a higher risk of fenestration and perforation during implant placement.

For the bone dimension under the root apex, as the sagittal root angle increased, the length from the root apex to the alveolar palatal plane along the long axis of the tooth gradually decreased, while the length from the root apex to the alveolar palatal plane along the long axis of the anterior tooth gradually increased. It was thought that in order to ensure sufficient primary implant stability, the implant should be inserted into the socket 4 to 5 mm beyond the root apex [29]. In addition, an extra 1-2 mm thickness of the bone wall would be preferred, in order to avoid perforation and to protect any important adjacent anatomical structures. It is thought that the best three-dimensional position calls for the same long axis of the implant as the tooth inside the alveolar bone. When the angle was > 25° , the length from the apex to the palatal plane along the long axis of the tooth was < 6 mm (Table 6), indicating a higher likelihood of obtaining sufficient primary implant stability when placing the implant along the long axis of the tooth.

Implications and future prospects Implications for using the sagittal root angle as an index for immediate implant placement

From the results described above, we can see that a smaller sagittal root angle corresponded to thinner buccal and thicker palatal bone around both the CEJ and apex, and more available bone volume under the root apex along the tooth axis. A scatter diagram and regression equation of the sagittal root angle and these correlated indices have been created to quantitatively describe how the angle affects the alveolar bone distribution. This made it possible to use the root angle to predict the value of other implant-related anatomical indices, which further proved that the angle index should play a more important role in the immediate implant evaluation system as a whole. Based on the characteristics of these implant-related index values according to different angle groupings (Table 7), we attempted to divide the root angle into four types to better utilize the angle index for immediate implant placement.

For type I, the angle was <0°. The coronal buccal and palatal bone was thin, but the bone mass around and under the root apex along the long axis of the tooth were rather abundant. When planning an immediate implant, the implant could be inserted along the long axis of the tooth to achieve sufficient primary implant stability, and more attention should be paid to the coronal bone to

ensure intact palatal bone wall. For type II, the angle was $0^{\circ}-10^{\circ}$. The coronal labial and palatal bone were relatively thicker, and the bone mass around and under the root apex along the long axis of the tooth were rather abundant. It was a satisfactory anatomical situation for immediate implant placement along the tooth axis with sufficient primary implant stability and contact with the labial and palatal bone.

For type III, the angle was at $10^{\circ}-25^{\circ}$. The coronal labial and palatal bone were relatively thick, and the bone mass under the root apex was rather abundant, but the thickness of the buccal bone at levels 2 mm and 4 mm coronal to the apex was < 1 mm. This indicated a higher risk of fenestration and perforation at the apical labial side when placing an implant along the tooth extraction socket. To protect the labial wall, the implant should be placed along the palatal wall in the extraction socket without touching the facial bone wall.

For type IV, the angle was $> 25^{\circ}$. Although the coronal palatal and apical palatal bone were thick, the coronal labial bone and apical labial bone were <1 mm, and the bone thickness under the root apex along the long axis of the tooth was < 6 mm. This anatomical situation made it extremely difficult for the clinician to perform an immediate implant, as not only was there a high risk of fenestration and perforation at the buccal bone wall, but there was also poor primary implant stability when placing the implant along the axis of the tooth extraction socket. It would be recommended to translate and rotate the implant placement to the palatal side to reduce the angle between the implant and the alveolar bone, and to be more consistent with the long axis of tooth that has abundant bone under the root apex. An angled implant base would be used during the final restoration to ensure stability. Nevertheless, using another restoration method would be a more compromised, but sensible, option. It should be noted, that no matter what the angle was, the coronal buccal bone was thin (< 1.2 mm), which had high risk of bone absorbing after tooth extraction gradually. To obtain optimal esthetic outcome, buccal bone augmentation was always recommended when placing an implant in the presence of concerns for long-term esthetics of immediate implant.

Implications of using the sagittal root angle for immediate implant patient selection

The sagittal root angle as measured in the present study was primarily in a range of $10^{\circ}-25^{\circ}$ in the study population, and the average angle was also in the range of $10^{\circ}-25^{\circ}$, which indicted that for most patients, there was relatively high risk of fenestration and perforation

ē	
S	
tissue	
f	
SO	
σ	
a	
Q	
ar	
nding	
рG	
÷	
~	
rou	
Ó	
SU	
~	
÷.	
≥	
Ū	
~ `	
oot ar	
Ę	
0	
Ľ	
m	
tta	
. <u> </u>	
saç	
é	
금	
to	
Ę	
g	
ē	
Ы	
CCOL	
aČ	
Ę,	
Ē	
ola	
3.	
diate	
<u>v</u> i	
σ	
é	
nme	
Ē	
rimm	
Ē	
n for imm	
n for imm	
n for imm	
eth for imm	
n for imm	
ior teeth for imm	
ior teeth for imm	
nterior teeth for imm	
ior teeth for imm	
y anterior teeth for imm	
y anterior teeth for imm	
illary anterior teeth for imm	
axillary anterior teeth for imm	
xillary anterior teeth for imm	
f maxillary anterior teeth for imm	
of maxillary anterior teeth for imm	
of maxillary anterior teeth for imm	
cs of maxillary anterior teeth for imm	
istics of maxillary anterior teeth for imm	
istics of maxillary anterior teeth for imm	
istics of maxillary anterior teeth for imm	
cteristics of maxillary anterior teeth for imm	
aracteristics of maxillary anterior teeth for imm	
haracteristics of maxillary anterior teeth for imm	
characteristics of maxillary anterior teeth for imm	
characteristics of maxillary anterior teeth for imm	
characteristics of maxillary anterior teeth for imm	
nical characteristics of maxillary anterior teeth for imm	
nical characteristics of maxillary anterior teeth for imm	
nical characteristics of maxillary anterior teeth for imm	
natomical characteristics of maxillary anterior teeth for imm	
atomical characteristics of maxillary anterior teeth for imm	
f anatomical characteristics of maxillary anterior teeth for imm	
of anatomical characteristics of maxillary anterior teeth for imm	
es of anatomical characteristics of maxillary anterior teeth for imm	
s of anatomical characteristics of maxillary anterior teeth for imm	
es of anatomical characteristics of maxillary anterior teeth for imm	
types of anatomical characteristics of maxillary anterior teeth for imm	
ur types of anatomical characteristics of maxillary anterior teeth for imm	
our types of anatomical characteristics of maxillary anterior teeth for imm	
our types of anatomical characteristics of maxillary anterior teeth for imm	
our types of anatomical characteristics of maxillary anterior teeth for imm	
our types of anatomical characteristics of maxillary anterior teeth for imm	
our types of anatomical characteristics of maxillary anterior teeth for imm	
able 7 Four types of anatomical characteristics of maxillary anterior teeth for imm	
ble 7 Four types of anatomical characteristics of maxillary anterior teeth for imm	

Anatomical type	Angle	c	Index	Result	Significance	Implication for immediate implant design	Schematic map of implant(Bone level NC, Straumann; 3.3*12 mm)
Type I	°O V	σ	Coronary buccal bone and gingiva Bone	۳. ۳	High risk of buccal bone wall defect when placing the implant	The implant could be place along the axis of tooth, while the palatal bone Under the CEJ should be noted to keep contact (> 1 mm at least)	
			Gingiva	No correlation			
			Coronary palatal bone	1.5–1.7 mm	Relative thin for offering alternative bone		
			Apical bone Labial	1.0–3.0 mm	Ensuring sufficient primary stability for immediate implant		
			Palatal	2.0–4.0 mm	Relative thick for offering alterna- tive bone		
			Under apex bone along the tooth axis Root diameters	8.4 mm No correlation	To get enough primary stability /		
Type II	0°-10°	125		0.51–1.20 mm	High risk of buccal bone wall defect when placing the implant	The implant could be place along the axis of tooth, which was the best anatomic situation (not only the angle, but the surrounding bone) for immediate implantation	
			Gingiva	No correlation			
			Coronary palatal bone	1.6–2.2 mm	Relative thick that could be used to adjust implant to proper posi- tion		
			Apical bone Labial	1.0–3.0 mm	Ensuring sufficient primary stability for immediate implant		
			Palatal	2.3–5.1 mm	Thick for offering alternative bone		
			Under apex bone along the tooth axis	9.9–10.1 mm	To get enough primary stability		
			Root diameters	No correlation	/		

Anatomical type	Angle	۲	Index	Result	Significance	Implication for immediate implant design	Schematic map of implant(Bone level NC, Straumann; 3.3*12 mm)
Type II	10°–25°	545	Coronary buccal bone and gingiva Bone	0.50-1.03 mm	High risk of buccal bone wall defect when placing the implant	The implant was recommended to rotate palatally at the apical direc- tion to protect the buccal bone wall around the apex. Intro-mouth adhesive of the crown and even angled implant base might be used during final restoration	
			Gingiva	No correlation	/		7
			Coronary palatal bone	1.7–3.1 mm	Adequate bone dimension that could be used to adjust implant to proper position		
			Apical bone Labial	0.9–2.1 mm	<1 mm usually indicates high risk of fenestration and perforation during implant placement		
			Palatal	3.1–8.1 mm	/		
			Under apex bone along the tooth axis	6.4-9.4 mm	Abundant bone for getting enough primary stability		
			Root diameters	No correlation	/		
Type IV	> 25°	121	Coronary buccal bone and gingiva Bone	1 mm	High risk of buccal bone wall defect when placing the implant	The implant has to rotate palatally to protect the buccal bone wall. Angled implant base would be used during final restoration or immediate implant was not rec- ommended on the consideration of long-term success	
			Gingiva	No correlation			
			Coronary palatal bone	2.2-4.3 mm	Adequate bone dimension that could be used to adjust implant to proper position.Adequate bone dimension that could be used to adjust implant to proper position		
			Apical bone Labial	0.8–1.4 mm	< 1 mm usually indicates high risk of fenestration and perforation during implant placement		
			Palatal	4.4–10.3 mm	/		
			Under apex bone along the tooth axis	2.9–4.6 mm	High risk to get enough primary stability		
			Root diameters	No correlation	/		

at the buccal bone wall when performing immediate implant placement in the anterior teeth. As mentioned above, there was a significant difference in the root angle, nearly 4°, between the lateral and central incisors. The angle in males was nearly 2° larger than that in females, and there was a nearly 3° increase in the angle in the 18–30, 30–50, and > 50 years age groups. Based on the results found in the study population, younger females with complaints regarding the lateral incisor had the highest possibility of presenting with a minor root angle and other implant-related anatomical features of the alveolar bone sufficient for immediate implant placement in the anterior teeth. In contrast, older males with complaints regarding the central incisor have the highest possibility of presenting with an increased root angle and relatively poor anatomical features of the alveolar bone, which are inadequate for immediate implant placement in the anterior teeth, and require additional attention.

It should be noted that due to the limitations of the plaster models, only 130 teeth were included for gingiva measurement and analysis, which may have affected the accuracy of the conclusion that the gingiva has no correlation with the sagittal root angle. Although the scatter diagram and regression equation for the root angle and its correlated indices have been created based on the expectation of using the angle to directly calculate other related indices, the interpretability of the regression equation was not satisfactory, with a coefficient of determination < 0.4. The guantifiable relationship between the sagittal root angle and these correlated implant-related anatomical indices was complicated, and additional studies involving more professional statistical methods and larger sample sizes are needed to further evaluate the effects of the angle as an index for the evaluation of immediate implant placement.

With the development of digital technology [30, 31], the accuracy of computer-guided template-assisted implant surgery and computer-guided sleeve-designed template has been confirmed [32–34]. Via carefully pre-design, guided surgery can improve the treatment outcomes in patients with critical soft and hard tissue conditions. This makes guided surgery very helpful especially in patients with large sagittal root angles, which requires the high accuracy in execution of implants and were considered high technical sensitive. This study provided thorough understanding of sagittal root angle, which is helpful for clinician to assess the difficulties of immediate implant and determine the need of applying guided surgery in pre-operative design and implant placement.

Supplementary Information

The online version contains supplementary material available at https://doi.org/10.1186/s12903-021-01848-x.

Additional file 1. Fig. S1: Standardized protocols were used to obtain the sagittal sections to be used for measurement. (a) The red line shows the tooth axis (TA) in the sagittal plane, crossing the incisor and apical points. The white line shows the corresponding alveolar bone axis (BA). The angle between TA and BA (TA-BA) was measured in degrees. (b)The white dotted line is parallel to CEJ, and the number after C represents the vertical distance to CEJ. The red line segment represents the corresponding soft tissue thickness, and the green line segment represents the thickness of the labial bone. There is only soft tissue thickness information on C-0 line. (c)The white dotted line is parallel to CEJ, and the number after C represents the vertical distance to CEJ. The green line segment represents the corresponding thickness of the palatal bone. (d)The R-0 line is parallel to the CEJ and passes through the apical point, and the R-2 and R-4 lines are parallel to the R-0 line and are separated by 2mm and 4mm, respectively. The green part represents the thickness of the labial and palatal wall. (e)Green lines represent bone dimensions below the apex, including the length of the root apex to the alveolar palatal plane((TA-or-BA-Apex to Palate), measured along the long axis of the anterior tooth (CE line) and the corresponding alveolar bone axis(DF line). (f)The white dotted line represents the line parallel to CEJ. The yellow ones represent the root dimension

Additional file 2. Fig. S2. The process of entering DICOM and STL files into Adobe Illustrator Software to get standard screenshots with hard tissue and soft tissue information.

Acknowledgements

The authors gratefully acknowledge the grant support from National Natural Science Foundation of China (82071167), Guangdong Natural Science Foundation of China (2018B030306030), Guangdong Financial Fund for High-Caliber Hospital Construction, ITI Research Grant (1536_2020). Special Funds for the Cultivation of Guangdong College Students' Scientific and Technological Innovation ("Climbing Program" Special Funds, pdjh2021 b0013).

Authors' contributions

The manuscript was written through contributes of all authors. Zetao Chen and ZhiPeng Li convinced the ideas and supervised this work. Zhuofan Chen convinced the ideas. Mengru Shi and Xiaoshuang Wang analysed the data and led the writing. Peisheng Zeng collected the data and performed statistics analysis. Haiwen Liu made a supporting contribute on the investigation. Yixiong Lin and Zhuohong Gong collected and organized the data. All authors read and approved the final manuscript.

Funding

This work was financially supported by National Natural Science Foundation of China (82071167), Guangdong Natural Science Foundation of China (2018B030306030), Guangdong Financial Fund for High-Caliber Hospital Construction, ITI Research Grant (1536_2020). Special Funds for the Cultivation of Guangdong College Students' Scientific and Technological Innovation ("Climbing Program" Special Funds, pdjh2021b0013).

Availability of data and materials

The datasets generated and analysed during the current study are available from the corresponding author on reasonable request.

Declarations

Ethics approval and consent to participate

The protocol for the present study was approved by the Ethics Committee of the Sun Yat-sen University Hospital (KQEC-2020-29). Being a retrospective study, the need of informed consent was waived by the Ethics Committee of the Sun Yat-sen University Hospital.

Consent for publication

Not applicable.

Competing interests

The authors declare that they have no conflicts of interest in connection with this work.

Author details

¹Hospital of Stomatology, Guanghua School of Stomatology, Sun Yat-sen University and Guangdong Provincial Key Laboratory of Stomatology, Guangzhou, China. ²Guangdong Research Center for Dental and Cranial Rehabilitation and Material Engineering, Guangzhou, China.

Received: 8 April 2021 Accepted: 19 September 2021 Published online: 04 October 2021

References

- Blanco J, Carral C, Argibay O, et al. Implant placement in fresh extraction sockets. Periodontology 2000. 2019;79(1):151–67.
- Chappuis V, Araújo M, Buser DJP. Clinical relevance of dimensional bone and soft tissue alterations post-extraction in esthetic sites. Periodontology 2000. 2017;2017(1):73–83.
- Kan J, Rungcharassaeng K, Lozada JJP, et al. Immediate implant placement and provisionalization of maxillary anterior single implants. Periodontology 2000. 2014;18(1):119–31.
- Wang HM, Shen JW, Yu MF, et al. Analysis of facial bone wall dimensions and sagittal root position in the maxillary esthetic zone: a retrospective study using cone beam computed tomography. Int J Oral Maxillofac Implants. 2014;29(5):1123–9.
- Kan J, Roe P, Rungcharassaeng K, et al. Classification of sagittal root position in relation to the anterior maxillary osseous housing for immediate implant placement: a cone beam computed tomography study. Int J Oral Maxillofac Implants. 2011;26(4):873–6.
- Kim JH, Lee JG, Han DH, et al. Morphometric analysis of the anterior region of the maxillary bone for immediate implant placement using micro-CT. Clin Anat. 2011;24(4):66.
- Garber DAJCCED. Restoration-driven implant placement with restoration-generated site development. Compend Contin Educ Dent. 1995;16(8):796–8.
- Buser D, Belser MC, Dent PJ, et al. Optimizing esthetics for implant restorations in the anterior maxilla: anatomic and surgical considerations. Int J Oral Max Impl. 2003;19(Suppl(1)):43.
- Becker W, Sennerby L, Bedrossian E, et al. Implant stability measurements for implants placed at the time of extraction: a cohort, prospective clinical trial. J Periodontol. 2005;76(3):391–7.
- Santos J, Duro A, Felino A, et al. Analysis of the buccal bone plate, root inclination and alveolar bone dimensions in the Jawbone. A descriptive study using cone-beam computed tomography. J Oral Maxil Surg. 2019;10(2):66.
- 11. Nahass HE, Naiem SNJCOIR. Analysis of the dimensions of the labial bone wall in the anterior maxilla: a cone-beam computed tomography study. Clin Oral Implan Res. 2015;26(4):57–61.
- 12. Rojo-Sanchis J, Soto-Pealoza D, Pearrocha-Oltra D, et al. Facial alveolar bone thickness and modifying factors of anterior maxillary teeth: a systematic review and meta-analysis of cone-beam computed tomography studies. BMC Oral Health. 2020;21(1):66.
- Tian YL, Liu F, Sun HJ, et al. Alveolar bone thickness around maxillary central incisors of different inclination assessed with cone-beam computed tomography. Korean J Orthodont. 2015;45(5):245–55.
- Do TA, Shen Y, Fuh L, et al. Clinical assessment of the palatal alveolar bone thickness and its correlation with the buccolingual angulation of maxillary incisors for immediate implant placement. Clin Implant Dent Relat Res. 2019;21:66.

- Zhang S, Shi X, Liu HJID. Angulations of anterior teeth with reference to the alveolar bone measured by CBCT in a Chinese population. Implant Dent. 2015;24(4):397–401.
- 16. Joseph and Association C J J o t A S. Sample Size Calculations In Clinical Research (2nd Ed.). J Am Stat Assoc. 2009.
- López-Jarana P, Díaz-Castro C, Falcão A, et al. Thickness of the buccal bone wall and root angulation in the maxilla and mandible: an approach to cone beam computed tomography. BMC Oral Health. 2018;18(1):194.
- Braut V, Bornstein MM, Belser U, et al. Thickness of the anterior maxillary facial bone wall-a retrospective radiographic study using cone beam computed tomography. Int J Periodont Restorative Dent. 2011;31(2):125–31.
- Derksen W, Wismeijer D, Flügge T, et al. The accuracy of computer-guided implant surgery with tooth-supported, digitally designed drill guides based on CBCT and intraoral scanning. A prospective cohort study. Clin Implant Dent Relat Res. 2019;10(1):1005–15.
- Zhang W, Skrypczak A, Weltman RJ. Anterior maxilla alveolar ridge dimension and morphology measurement by cone beam computerized tomography (CBCT) for immediate implant treatment planning. BMC Oral Health. 2015;15(1):1–8.
- Retina MFJ. Designing clinical research: an epidemiologic approach. Retina. 1990;10(4):1532–43.
- 22. Zekry A, Wang R, Chau AC, Lang NP. Facial alveolar bone wall width–a cone-beam computed tomography study in Asians. Clin Oral Implants Res. 2013;25(2):194–206.
- Koh KK, Tan JS, Nambiar P, Ibrahim N, Mutalik S, Asif MK. Age estimation from structural changes of teeth and buccal alveolar bone level. J Forensic Legal Med. 2017;48:15–21.
- 24. Streckfus CF, Parsell DE, Streckfus JE, Pennington W, Johnson RB. Relationship between oral alveolar bone loss and aging among African–American and caucasian individuals. Gerontology. 1999;45(2):110–4.
- Borzabadi-Farahani A. Orthodontic considerations in restorative management of hypodontia patients with endosseous implants. J Oral Implantol. 2012;38(6):779–91.
- 26. Spray JR, Black CG, Morris HF, et al. The influence of bone thickness on facial marginal bone response: stage 1 placement through stage 2 uncovering. Ann Periodontol. 2000;5(1):66.
- Chappuis V, Engel O, Reyes M, et al. Ridge alterations post-extraction in the esthetic zone: a 3D analysis with CBCT. J Dent Res. 2013;92(12):66.
- Buser D, Chappuis V, Belser UC, et al. Implant placement post extraction in esthetic single tooth sites: when immediate, when early, when late? Periodontology 2000. 2017;73(1):84.
- Bhola M, Neely AL, Kolhatkar S. Immediate implant placement: clinical decisions, advantages, and disadvantages. J Prosthodont Implant Esthetic Reconstruct Dent. 2008;17(7):576–81.
- Leite AF, Gerven AV, Willems H, et al. Artificial intelligence-driven novel tool for tooth detection and segmentation on panoramic radiographs. Clin Oral Invest. 2021;25(9):1–11.
- Rawat W, Wang ZJNC. Deep convolutional neural networks for image classification: a comprehensive review. Neural Comput. 2017;7(1):56–68.
- Meloni SM, Tallarico M, Pisano M, Xhanari E, Canullo L. Immediate loading of fixed complete denture prosthesis supported by 4–8 implants placed using guided surgery: a 5-year prospective study on 66 patients with 356 implants. Clin Implant Dent Rel Res. 2016;19(1):195–206.
- Tallarico M, Kim YJ, Cocchi F, et al. Accuracy of newly developed sleevedesigned templates for insertion of dental implants: A prospective multicenters clinical trial. Clin Implant Dent Relat Res. 2018;21(1):108–13.
- 34. Schneider D, Marquardt P, Zwahlen M, et al. A systematic review on the accuracy and the clinical outcome of computer-guided template-based implant dentistry. Clin Oral Implan Res. 2010;20(Suppl 4):73–86.

Publisher's Note

Springer Nature remains neutral with regard to jurisdictional claims in published maps and institutional affiliations.