



Case reports

Torticaput versus Torticollis: Clinical Effects with Modified Classification and Muscle Selection

Wolfgang H. Jost^{1,2}

Parkinson-Klinik Ortenau, Wolfach, DE, 2Department of Neurology, University of Freiburg, Freiburg, DE

Abstract

Background: Several different subtypes are distinguished in cervical dystonia, depending on their different levels of movement. In simple rotation, classified as torticollis spasmodicus, we now differentiate between torticollis and torticaput dependent on whether only the head or the neck is turned. The new classification system permits for different injection schemes.

Case reports: In a retrospective study of 22 patients, we examined whether modifying the injected muscles leads to improvement in the results as evaluated in the Toronto Western Spasmodic Torticollis Rating Scale (TWSTRS). The results showed that both injection schemes do in fact lead to improvements while differentiating between caput and collum has significantly better effects.

Discussion: Due to our results we recommend the classification differentiating between torticollis and torticaput type.

Keywords: Torticaput, torticalis, cervical dystonia, botulinum toxin, TWSTRS, Obliquus capitis inferior, sonography

Citation: Jost WH. Torticaput versus Torticollis: Clinical effects with modified classification and muscle selection. Tremor Other Hyperkinet Mov. 2019; 9. doi: 10.7916/tohm.v0.647

*To whom correspondence should be addressed. E-mail: W.Jost@parkinson-klinik.de

Editor: Elan D. Louis, Yale University, USA

Received: February 3,2019 Accepted: June 14,2019 Published: July 12,2019

Copyright: © 2019 Jost. This is an open-access article distributed under the terms of the Creative Commons Attribution—Noncommercial—No Derivatives License, which permits the user to copy, distribute, and transmit the work provided that the original authors and source are credited; that no commercial use is made of the work; and that the work is not altered or transformed.

Funding: None.

Financial Disclosures: None

Conflicts of Interest: The authors report no conflict of interest.

Ethics Statement: This study was performed in accordance with the ethical standards detailed in the Declaration of Helsinki. The authors' institutional ethics committee has approved this study, and all patients have provided written informed consent.

Introduction

In the last few years, a distinction has been made in cases of cervical dystonia between the so-called head (caput) and neck (collum) types, for example, between torticaput and torticollis. ^{1,2} Relying on this classification, different muscles have been injected from what was previously the case. The obliquus capitis inferior muscle (Figure 1) in particular has gained attention, which had earlier been but rarely treated and which for understandable reasons called for injection under ultrasound control. ³ However, to date no data have been published on controlled studies supporting the claim that the new classification involving injections in different muscles is in fact superior.

That is why we asked if there is any advantage of the classification differentiating torticaput and torticollis (Figure 2), the consequent change in injection scheme, and the selection of different muscles.

Patients and methods

From 2013 to 2018, we consecutively examined patients at two centers (Freiburg and Wolfach) with a torticaput who had up to then been treated for torticollis and in whom the ipsilateral splenius capitis muscle and the contralateral sternocleidomastoideus muscle had been injected.

Patients were excluded if they had any other subtype of cervical dystonia or a dystonic tremor. After this change in classification, the previous dosage was adhered to, while the choice of target muscles was altered so as to inject the contralateral sternocleidomastoideus, the contralateral trapezius, and the ipsilateral obliquus capitis inferior muscles (Video 1). All injections were performed under ultrasound control.

Before injecting, all patients were given the Toronto Western Spasmodic Torticollis Rating Scale $(TWSTRS)^4$ according to the previous treatment

Jost WH Torticaput versus Torticollis

scheme, and again 4 weeks post-injection according to the same scheme and according to the modified one.

Results

During the study period, a total of 22 patients (13 women and 9 men, mean age 58.7 ± 11.85 years) with a typical torticaput (without any further subtype) were examined and treated (Table 1). Almost all subjects benefited from the injection, according to both the standard treatment

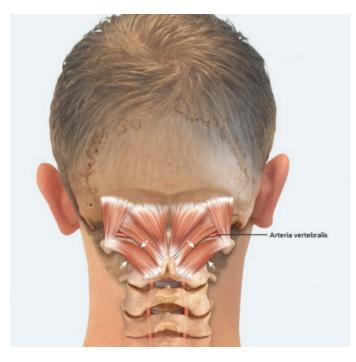

Figure 1. Anatomy of short neck muscles. Short Neck Muscles with Marked Obliquus Capitis Inferior Muscle³ (with Permission of the Author and Publisher).

scheme (-2.68 points) and the modified one (-4.77; p < 0.0001 each). Relevant undesired side effects were not reported in any one of the two groups. The injection under the modified injection scheme demonstrated a superiority to the standard scheme (-2.09; p < 0.0001).

Discussion

Since Reichel's publication in 2011 we have been discussing different subtypes of cervical dystonia.² This makes sense because different muscles are involved. We should take the two levels of movement into account: the upper one between the skull and C2 and the lower one between C2 and C7. The C2 vertebra can be regarded as a fixed point. When muscles that induce a rotation of the head are dystonic, the head rotates and the neck remains in the position, leading to a torticaput. If action takes place caudal to C2, a rotation of the neck occurs in relation to the trunk, termed torticollis. The position of the larynx offers help here in clinical orientation: in cases of torticaput, the larynx remains rather more in a medial position, and in torticollis it rotates laterally. Of course, in cases of torticollis, the head is also rotated due to the rotation of the neck (Figure 2).

The muscles traditionally injected in cases of torticollis are the contralateral sternocleidomastoideus and the ipsilateral splenius capitis⁵ whereby it is important to note that the contralateral sternocleidomastoideus has an effect on head rotation and not that of the neck.^{1,2}

Recently, an observational study was published, which compared torti- or laterocollis or –caput.⁶ In the present analysis, we have concentrated on the clinical findings before and after the introduction of the new concept, especially for patients with torticaput.

The results of the underlying study show, first, that the traditional way of treating torticollis does work, which is not surprising in as much as it confirms our clinical experience.⁵ They show, second, that interestingly the modification induces an improved effect, thus supporting a differentiated, flexible approach. It must be admitted that pure cases of torticaput are rare¹ and typically involve combinations.



Figure 2. Torticaput vs. Toricollis. In Cases of Torticaput (on the Left), the Larynx Remains Rather More in a Medial Position, and in Torticollis (on the Right) it Rotates Laterally.

Jost WH Torticaput versus Torticollis

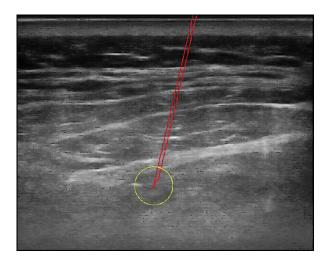

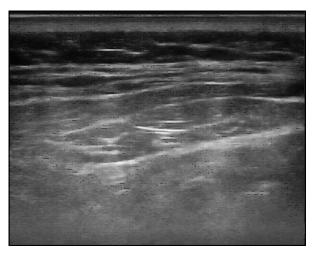

Video 1. Injection into the OCI under sonography control. Once with graphic element (red marked needle), once without additional orientation.

Table 1. Examined Patients with Torticaput

Pat. No	Sex	Age	TWSTRS - 0	TWSTRS – 1	TWSTRS – 2	TWSTRS - 3
1	F	52	17	15	18	12
2	F	48	16	14	16	11
3	F	59	20	16	21	14
4	M	62	11	9	11	7
5	F	69	22	20	21	17
6	M	38	16	12	16	9
7	F	42	19	16	18	14
8	M	55	10	8	11	7
9	F	72	14	9	14	9
10	M	69	4	3	4	2
11	M	51	13	13	14	11
12	F	47	14	12	14	10
13	M	58	17	13	17	12
14	F	51	18	16	17	13
15	M	78	16	13	16	12
16	F	47	6	5	6	4
17	F	66	16	11	15	9
18	F	73	17	15	17	11
19	M	81	9	7	9	6
20	F	56	12	9	11	7
21	F	62	21	15	21	11
22	\mathbf{M}	67	19	17	19	13
Mean		58.7	14.86	12.18	14.82	10.05
SD		11.85	4.68	4.19	4.60	3.53

Abbreviations: SD = standard deviation; TWSTRS - 0 = prior to conventional therapy; TWSTRS - 1 = 4 weeks after conventional therapy; TWSTRS - 2 = prior to reinjection; TWSTRS - 3 = 4 weeks after modified therapy.

Significance: 0 vs. 1: t(21) = 8.61; $p = 0.25*10^{-7}$ (p < 0.0001); 1 vs. 3: t(21) = 8.9; $p = 0.14*10^{-7}$ (p < 0.0001); 2 vs. 3: t(21) = 12.3; $p = 0.48*10^{-10}$ (p < 0.0001).

Jost WH Torticaput versus Torticollis

Baseline TWSTRS values were lower than in studies with cervical dystonia, likely because pure torticaput generally has a lower overall score, because of the structure of TWSTRS. The improvement in the TWSTRS was also slightly lower than, for example, in the comparative study on ona- versus incobotulinumtoxin A, probably for the same reason. This could be because it is mainly the rotation that is affected (not other parameters of the TWSTRS), and not the improvement of the symptoms is detected.

Furthermore, our study is retrospective and thus only considered therapy responders. The interval between the injections was 12–16 weeks so that even with a residual effect can be expected. Also, the use of ultrasound can influence the results, on the one hand, a placebo effect and, on the other hand, a more precise injection.

The next step should necessarily be conducted as a controlled, blinded, prospective study incorporating further subtypes, and de-novo patients. A cautionary caveat, however, must note that to date we still do not have a scale that takes the new classification into account according to head and neck type. In addition, the subjective improvements and the quality of life should be recorded.

References

I. Reichel G. Cervical dystonia: a new phenomenological classification for botulinumtoxin therapy. Basal Ganglia 2011;1:5–12. doi:10.1016/j.baga.2011. 01.001

- 2. Jost WH, Tatu L. Selection of muscles for botulinum toxin injections in cervical dystonia. Mov Disord Clin Pract 2015;2:224–226. doi: 10.1002/mdc3.12172
- **3.** Schramm A, Bäumer T, Fietzek U, Heitmann S, Walter U, Jost WH. Relevance of sonography for botulinum toxin treatment of cervical dystonia an expert recommendation. *J Neural Transm* 2015;122:1457–1463. doi: 10.1007/s00702-014-1356-2
- **4.** Consky ES, Basinki A, Belle L, Ranawaya R, Lang AE, et al. The Toronto Western Spasmodic Torticollis Rating Scale (TWSTRS): assessment of validity and inter-rater reliability. *Neurology* 1990;40(suppl 1):445.
- 5. Tsui JK, Eisen A, Mak E, Carruthers J, Scott A, Calne DB. A pilot study on the use of botulinum toxin in spasmodic torticollis. *Can J Neurol Sci* 1985;12: 314–316
- **6.** Jost WH, Schramm A, Müngersdorf M, Stenner A, Schwingenschuh P, Maisonobe P, et al. Effectiveness of botulinum neurotoxin type A injections in naïve and previously-treated patients suffering from torti- or laterocollis or -caput: results from a German-Austrian open-label prospective post-marketing surveillance. *J. Neurol Sci.* 2019;399:44–50. doi: 10.1016/j.jns.2019.02.017
- **7.** Benecke R, Jost WH, Kanovsky P, Ruzicka E, Comes G, Grafe S. A new botulinum toxin type A free of complexing proteins for treatment of cervical dystonia. *Neurology* 2005;64:1949–1951.
- **8.** Jost WH, Hefter H, Stenner A, Reichel G. Rating scales for cervical dystonia: a critical evaluation of tools for outcome assessment of botulinum toxin therapy. *J Neural Transm* 2013;120:487–496. doi: 10.1007/s00702-012-0887-7
 - 9. Jost WH (ed.). Atlas of botulinum toxin injection. Berlin: Quintessence; 2019.