

DOI: 10.7759/cureus.6353

Uterine Preservation after Vaginal Delivery with Manual Extraction of Focal Placenta Accreta

Mary K. Marquette ¹, Olga Sarkodie ¹, Anne T. Walker ², Emily Patterson ³

1. Obstetrics and Gynecology, East Tennessee State University Quillen College of Medicine, Johnson City, USA 2. Obstetric and Gynecology, East Tennessee State University Quillen College of Medicine, Johnson City, USA 3. Pathology, East Tennessee State University Quillen College of Medicine, Johnson City, USA

☑ Corresponding author: Mary K. Marquette, marquette@etsu.edu

Abstract

Placenta accreta spectrum disorder (PASD) is the adherence of the placenta caused by an abnormal trophoblast invasion into the myometrium. It is classified as placenta accreta, placenta increta, and placenta percreta depending on the extent of the invasion. Placenta accreta, defined as the superficial invasion of the placenta to the myometrium, accounts for 75% of PASD. Placenta increta is characterized by chorionic villi invasion deep into the myometrium. Placenta percreta involves placental invasion through the uterus and serosa and into the peritoneal cavity or surrounding viscera. Maternal morbidity and mortality can occur secondary to hemorrhage, disseminated intravascular coagulation, risks associated with blood transfusion, and pelvic and abdominal viscera injury. The standard of care in a known diagnosis of PASD is a cesarean delivery followed by hysterectomy with the placenta in situ. We report a case in which the diagnosis of focal PASD was not known antenatally but suspected after vaginal delivery. The patient subsequently underwent conservative management with uterine preservation and did not require laparotomy.

Categories: Pathology, Obstetrics/Gynecology

Keywords: placenta, accreta, increta, percreta, uterine, uterus, manual, extraction, trophoblast, vaginal

Introduction

Placenta accreta spectrum disorder (PASD) is a condition characterized by the abnormal attachment of the placenta to the uterus. It is caused by an abnormal trophoblast invasion into the myometrium [1]. There are three types of PASD, classified based on the extent of the invasion: placenta accreta, placenta increta, and placenta percreta. Placenta accreta is the most common among these, and it is defined as the superficial invasion of the placenta to the myometrium. It accounts for 75% of the PASD cases [1]. Placenta increta occurs when there is a chorionic villi invasion deep into the myometrium. Placenta percreta is characterized by placental invasion through the uterus and serosa and into the peritoneal cavity or surrounding viscera.

Case Presentation

A 34-year-old female patient, gravida two para zero, presented to the labor and delivery unit at Johnson City Medical Center, Johnson City, Tennessee for induction of labor at term. Her medical history was significant for a history of a first-trimester spontaneous abortion managed expectantly, herpes simplex-1, and cervical intraepithelial neoplasia 1. Her prenatal course was complicated by the White's classification A1 gestational diabetes, rubella non-immune status,

Received 09/04/2019 Review began 09/25/2019 **Review ended 11/13/2019** Published 12/11/2019

© Copyright 2019

Marquette et al. This is an open access article distributed under the terms of the Creative Commons Attribution License CC-BY 3.0., which permits unrestricted use, distribution, and reproduction in any medium. provided the original author and source are credited.

How to cite this article

and a urinary tract infection. The estimated fetal weight at 38 weeks and six days of gestation was 3,680 grams or eight pounds and two ounces, which is at the 73rd percentile for gestational age. Fetal abdominal circumference was at the 91st percentile, while head circumference was only at the 34th percentile.

At 39 weeks and two days of gestation, the patient was admitted for elective induction of labor. Laboratory evaluation at admission was significant for hemoglobin and hematocrit of 11.4 g/dL and 34.3%, respectively. Induction required cervical ripening with dinoprostone, misoprostol, mechanical dilation, oxytocin, and artificial rupture of membranes. The second stage of labor was complicated by vacuum assistance secondary to maternal exhaustion and resulted in an uncomplicated delivery of a vigorous infant. The infant was born appropriate weight for gestational age. Active management of the third stage of labor was initiated with oxytocin and downward traction on the umbilical cord.

After thirty minutes of delivery, the placenta failed to deliver and we made the diagnosis of retained placenta. The placenta was manually extracted under transabdominal ultrasound guidance with epidural and intravenous analgesia. After the extraction, an inspection of the placenta showed a thinning in a single area. Re-exploration of the uterine cavity under ultrasound guidance revealed a 2/3-cm placental remnant and a small blood clot, which were extracted manually. The third stage of labor lasted approximately 57 minutes. The total estimated blood loss was 700 ml. The patient had a second-degree perineal laceration, which contributed to total blood loss. After delivery, we palpated the fundus and found it to be firm. We administered broad-spectrum antibiotics as there was a concern about contamination during extraction secondary to semi-sterile conditions of a vaginal delivery.

The entire placenta, including non-intact pieces, was sent to pathology for examination (Figure 1). Histologic sections demonstrated decreased- to-focally-absent decidualized myometrium, supporting the clinical impression of placenta accreta.

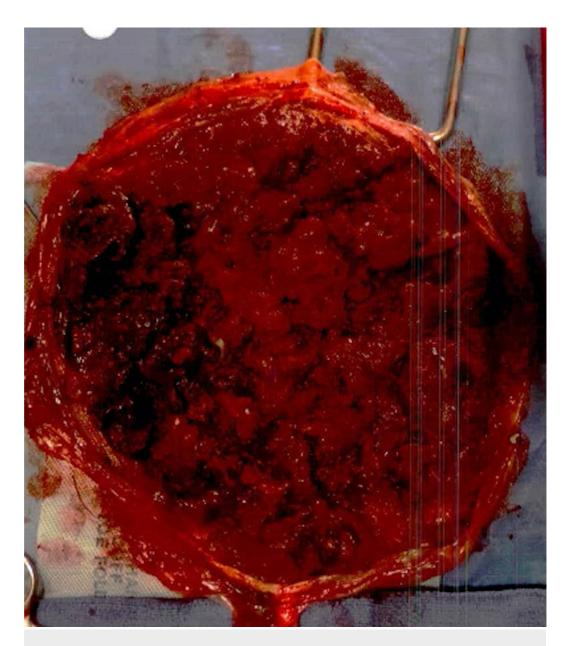

FIGURE 1: Gross pathology specimen of the maternal side of the placenta after manual extraction

In the immediate postpartum period, the patient received one unit of packed red blood cells for symptomatic anemia (hemoglobin and hematocrit: 6.7 g/dL and 22.3%, respectively). She was discharged on postpartum day two. Three days following delivery, the patient was evaluated in our outpatient clinic. She reported appropriate lochia. She received close postpartum follow-up with four postpartum visits within the first six weeks postpartum and one telephone call. She was asked about lochia at each visit. She breastfed without difficulties. The postpartum course was remarkable only for a urinary tract infection, which responded to antibiotics with a negative follow-up urine culture. At the time of preparation of this case report, the patient was still breastfeeding and had not had a return of menses.

Discussion

The most common risk factor for PASD is a history of cesarean delivery, with the risk for placenta accreta spectrum increasing as the number of cesarean deliveries increases. Other risk

factors include placenta previa, advanced maternal age, prior uterine surgery, prior intrauterine curettage or other intrauterine procedures, multiparity, multifetal gestation, smoking, chronic hypertension, and a history of Asherman syndrome [2-4]. PASD occurs in 2-3% of women diagnosed with placenta previa without a history of cesarean delivery, and placenta previa is present in up to 88% of cases of PASD [3,5-8]. Abnormal results from placental biomarkers are also known risk factors for placenta accreta, but these have not been found to be specific enough for clinical application.

The primary diagnostic modality for antenatal diagnosis is ultrasonography, which has a sensitivity of 77-90%, a positive predictive value of 65-93%, and a negative predictive value of 98% [9-11]. PASD in our patient was not observed on ultrasonography antenatally (Figure 2).

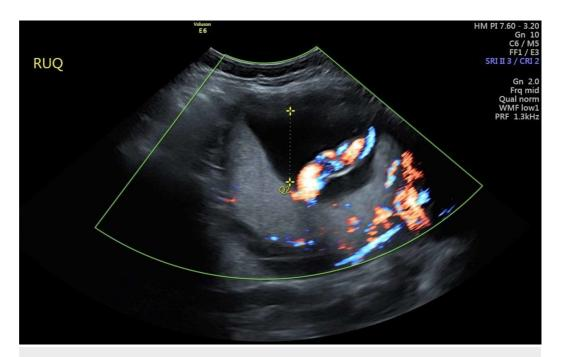

FIGURE 2: Ultrasound evaluation of the patient demonstrating a lack of evidence of PASD at the fundus

Though ultrasound features of PASD may be visible as early as the first trimester, most women are not diagnosed until the second or third trimester. Ultrasound features of PASD include multiple vascular lacunae within the placenta, which may be associated with turbulent blood flow, presence of bridging vessels, loss of the normal hypoechoic zone ("clear zone") between the placenta and the myometrium, subplacental hypervascularity, decreased retroplacental myometrial thickness (less than 1 mm), gaps in myometrial blood flow, and abnormalities of the uterine serosa-bladder interface [3,10-13]. Features that should raise suspicion for PASD are the presence of an anterior low-lying placenta or a placenta previa in a woman with a history of cesarean delivery or other uterine surgery [3,10]. Of note, abnormalities associated with PASD are common in pregnancies not complicated by PASD as well [1]. MRI is a useful adjunct used for diagnosis and perioperative planning. The optimal timing of ultrasound assessment is unclear [1].

Antenatal diagnosis of placenta accreta is preferable as outcomes are optimized with delivery at a level-III/IV maternal-care facility by a comprehensive multidisciplinary care team [6-8,14]. The gold standard for the management of placenta accreta is cesarean delivery followed by total or subtotal hysterectomy with the placenta left in situ after the delivery of the fetus. Attempts

at placenta removal have been associated with an increased risk of maternal morbidity and mortality secondary to hemorrhage [3,15]. Conservative management of placenta accreta is aimed at uterine preservation and should be considered on a case-by-case basis. Conservative management may be successful for patients with focal placental adherence [16]. This involves removal of the placenta by either manual extraction or surgical excision followed by the repair of the resulting defect or wedge resection of the uteroplacental defect followed by uterine closure, typically in two layers [1]. An alternative to placental removal is expectant management, in which the placenta is either partially or totally left in situ with the expectation of autolysis, or intrauterine tamponade [3,17-18]. Conservative or expectant management may be followed by methotrexate administration and/or pelvic devascularization [3]. In our review of the medical literature, there was a paucity of information on focal placenta accreta managed without laparotomy and hysterotomy.

Conclusions

The gold standard for the management of PASD is cesarean delivery followed by a hysterectomy, which is associated with lower maternal morbidity and mortality. However, in the case of a focal placenta accreta diagnosed at the time of delivery, there may be a role for conservative management in selected patients who desire uterine preservation and want to avoid laparotomy. A patient who has a vaginal delivery complicated by suspected focal placenta accreta may opt for a manual extraction or curettage to remove the adherent placenta. This preserves fertility and avoids the morbidity associated with laparotomy. Important considerations include a discussion of the risks involved, adequate anesthesia, the use of ultrasound guidance, blood product availability, and patient reliability for follow-up. Close postpartum follow-up with an evaluation of vaginal bleeding is essential, as an increase in vaginal bleeding may warrant repeat ultrasound assessment or quantitative beta-human chorionic gonadotropin measurement. If the patient is planning to breastfeed, this should be discussed at each visit as well, since retained placental tissue may cause delayed or absent lactogenesis. A case series on the conservative management of PASD would provide more information on risks and benefits in these patients, as well as complications that can occur.

Appendices

Declaration of Patient Consent

The authors have obtained all appropriate patient consent, including consent to use images and other clinical information. The patient understands that there is no guarantee of anonymity.

Additional Information

Disclosures

Human subjects: Consent was obtained by all participants in this study. Institutional Review Board - East Tennessee State University issued approval n/a. IRB approval not needed for retrospective case study. Consent was obtained from the patient for publishing. **. Conflicts of interest:** In compliance with the ICMJE uniform disclosure form, all authors declare the following: **Payment/services info:** All authors have declared that no financial support was received from any organization for the submitted work. **Financial relationships:** All authors have declared that they have no financial relationships at present or within the previous three years with any organizations that might have an interest in the submitted work. **Other relationships:** All authors have declared that there are no other relationships or activities that could appear to have influenced the submitted work.

References

- 1. Obstetric care consensus No. 7: placenta accreta spectrum. Obstet Gynecol. 2018, 132:e259-75. 10.1097/AOG.000000000002983
- 2. Eshkoli T, Weintraub AY, Sergienko R, Sheiner E: Placenta accreta: risk factors, perinatal outcomes, and consequences for subsequent births. Am J Obstet Gynecol. 2013, 208:e1-7. 10.1016/j.ajog.2012.12.037
- 3. Garmi G, Salim R: Epidemiology, etiology, diagnosis, and management of placenta accreta. Obstet Gynecol Int. 2012, 10.1155/2012/873929
- 4. Baldwin HJ, Patterson JA, Nippita TA, Torvaldsen S, Ibiebele I, Simpson JM, Ford JB: Antecedents of abnormally invasive placenta in primiparous women: risk associated with gynecologic procedures. Obstet Gynecol. 2018, 131:227-33. 10.1097/AOG.0000000000002434
- Silver RM, Landon MB, Rouse DJ, et al.: Maternal morbidity associated with multiple repeat cesarean deliveries. Obstet Gynecol. 2006, 107:1226-32. 10.1097/01.AOG.0000219750.79480.84
- Eller AG, Bennett MA, Sharshiner M, Masheter C, Soisson AP, Dodson M, Silver RM: Maternal morbidity in cases of placenta accreta managed by a multidisciplinary care team compared with standard obstetric care. Obstet Gynecol. 2011, 117:331-7. 10.1097/aog.0b013e3182051db2
- 7. Warshak CR, Ramos GA, Eskander R, et al.: Effect of predelivery diagnosis in 99 consecutive cases of placenta accreta. Obstet Gynecol. 2010, 115:65-9. 10.1097/AOG.0b013e3181c4f12a
- 8. Shamshirsaz AA, Fox KA, Salmanian B, et al.: Maternal morbidity in patients with morbidly adherent placenta treated with and without a standardized multidisciplinary approach. Am J Obstet Gynecol. 2015, 212:e1-9. 10.1016/j.ajog.2014.08.019
- Jauniaux E, Bhide A, Kennedy A, Woodward P, Hubinont C, Collins S; FIGO Placenta Accreta Diagnosis and Management Expert Consensus Panel: FIGO consensus guidelines on placenta accreta spectrum disorders: prenatal diagnosis and screening. Int J Gynaecol Obstet. 2018, 140:274-80. 10.1002/ijgo.12408
- 10. Berkley EM, Abuhamad AZ: Prenatal diagnosis of placenta accreta: is sonography all we need?. J Ultrasound Med. 2013, 32:1345-50. 10.7863/ultra.32.8.1345
- 11. Comstock CH, Bronsteen RA: The antenatal diagnosis of placenta accreta . BJOG. 2014, 121:171-81. 10.1111/1471-0528.12557
- 12. Jauniaux E, Collins S, Burton GJ: Placenta accreta spectrum: pathophysiology and evidence-based anatomy for prenatal ultrasound imaging. Am J Obstet Gynecol. 2018, 218:75-87. 10.1016/j.ajog.2017.05.067
- 13. Armstrong CA, Harding S, Dickinson JE: Clinical aspects and conservative management of placenta accreta. Obstet Gynecol. 2004, 6:132-7. 10.1576/toag.6.3.132.26994
- 14. Eller AG, Porter TF, Soisson P, Silver RM: Optimal management strategies for placenta accreta. BJOG. 2009, 116:648-54. 10.1111/j.1471-0528.2008.02037.x
- 15. Kayem G, Davy C, Goffinet F, Thomas C, Clément D, Cabrol D: Conservative versus extirpative management in cases of placenta accreta. Obstet Gynecol. 2004, 104:531-6. 10.1097/01.AOG.0000136086.78099.0f
- 16. Hatfield JLW, Brumsted JR, Cooper BC: Conservative treatment of placenta accreta. J Minim Invasive Gynecol. 2006, 13:510-3. 10.1016/j.jmig.2006.06.013
- 17. Pala S, Atilgan R, Baspinar M, Kavak EÇ, Yavuzkır Ş, Akyol A, Kavak B: Comparison of results of Bakri balloon tamponade and caesarean hysterectomy in management of placenta accreta and increta: a retrospective study. J Obstet Gynaecol. 2018, 38:194-9.

 10.1080/01443615.2017.1340440
- 18. Sentilhes L, Ambroselli C, Kayem G, et al.: Maternal outcome after conservative treatment of placenta accreta. Obstet Gynecol. 2010, 115:526-34. 10.1097/AOG.0b013e3181d066d4