Nonoperative Choice of Anterior Cruciate Ligament Partial Tear: Ultrasound-Guided Platelet-Rich Plasma Injection



Chi-Kai You^{1,2}, Chen-Liang Chou¹, Wei-Ting Wu³, Yu-Chun Hsu¹*

¹Department of Physical Medicine and Rehabilitation, Taipei Veterans General Hospital, Taipei, Taiwan, ²Elite Regenerative Injection Therapy Center, Taipei, Taiwan, ³Department of Physical Medicine and Rehabilitation, National Taiwan University Hospital, BeiHu Branch and National Taiwan University College of Medicine, Taipei, Taiwan

Abstract

Anterior cruciate ligament (ACL) injury is one of the common musculoskeletal injuries. The most serious condition shall be managed by surgery, while the partial tear prefers conservative treatment, rehabilitation, exercise training, or platelet-rich plasma (PRP) injection. We describe the case of a 25-year-old female started to have right knee pain for a long time and the ACL partial tear was diagnosed through the magnetic resonance imaging (MRI). After three times of PRP injection through ultrasound guidance, the pain, instability, and enhancements of ACL tear in the postintervention MRI were decreased. This case confirms the effect of PRP combined with conservative treatment under the accuracy procedure and may provide another choice for the treatment of the ACL tear.

Keywords: Anterior cruciate ligament, platelet-rich plasma injection, ultrasound

INTRODUCTION

Anterior cruciate ligament (ACL) injury is one of the common musculoskeletal injuries. Partial tear prefers conservative treatment, rehabilitation, exercise training, or platelet-rich plasma (PRP) injection. We introduced a case of a 25-yearold female with ACL partial tear diagnosed by the magnetic resonance imaging (MRI). After three times of PRP injection through ultrasound-guidance, the clinical symptoms and post-intervention MRI both demonstrated improvement. This case confirms the effect of PRP combined with conservative treatment under the ultrasound-guidance, and may provide another choice for the treatment of the ACL tear.

CASE REPORT

148

A 25-year-old female student started to have right knee pain while jumping and landing in flexed knee 3 months ago. Thermotherapy, electrotherapy, therapeutic ultrasound,

Received: 09-12-2018 Accep	ted: 21-02-2019 Available Online: 10-04-2019
Video ava	ailable on: www.jmuonline.org
A	ccess this article online
Quick Response Code:	Website: www.jmuonline.org
	DOI: 10.4103/JMU.JMU_121_18

therapeutic exercises, and medicine had been prescribed but not satisfactory. She still felt some pain, weakness, and give-away sensation while walking or climbing stairs at the time she came to our clinic. Physical examination demonstrated positive findings of Lachman test and anterior drawer test. Right knee magnetic resonance imaging (MRI) revealed anterior cruciate ligament (ACL) partial tear with poor collagen alignment but still consistent between femur and tibia insertion. Several small enhancements and irregular architecture over ACL tibial plateau insertion and its main trunk, which indicated partial ACL tear [Figure 1a and b].

Four months after the insult, three times of Regenlab platelet-rich plasma (PRP) (Regen Lab SA, Switzerland) injection through ultrasound guidance were applied over ACL torn region, including ACL insertion site and its main

Departm	Address for correspondence: Dr. Yu-Chun Hsu, nt of Physical Medicine and Rehabilitation, Taipei Veterans General Hospital, Taipei, Taiwan. E-mail: viph062@gmail.com
Commons A tweak, and the new cre	n access journal, and articles are distributed under the terms of the Creative ribution-NonCommercial-ShareAlike 4.0 License, which allows others to remix illd upon the work non-commercially, as long as appropriate credit is given and ions are licensed under the identical terms.
For reprints contact: reprints@medknow.com	
choice c	e this article: You CK, Chou CL, Wu WT, Hsu YC. Nonoperative anterior cruciate ligament partial tear: Ultrasound-guided ch plasma injection. J Med Ultrasound 2019;27:148-50.

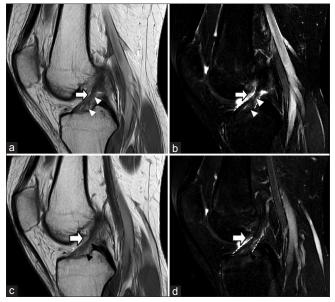

Figure 1: (a) T2 sagittal view: Anterior cruciate ligament showed poor collagen alignment, but still consistent between femur and tibia insertion. Several small enhancements and irregular architecture over anterior cruciate ligament tibial plateau insertion and its main trunk were observed. (b) T2 sagittal view with fat suppression view: Several small enhancements over anterior cruciate ligament tibial plateau insertion. The lesions were diagnosed as the anterior cruciate ligament tear were observed. (c) T2 sagittal view: Decreased enhancements of anterior cruciate ligament tear in tibial plateau area and its main trunk were observed. (d) T2 sagittal view with fat suppression view: Decreased enhancements of anterior cruciate ligament tear in tibial plateau area and its main trunk were observed. Less bony edema was noted. White arrow: Anterior cruciate ligament. White arrowhead: Anterior cruciate ligament tear. White small plots: Anterior cruciate ligament border

trunk [Figure 2]. In each course, 2.5 cc PRP (3400 rpm centrifugation, 3-4 times concentrated platelets without the red blood cells) was prepared. The patient lied in the supine position with right knee flexion at 90°. The 10 MHz linear transducer was placed parallel to patellar tendon with the proximal end rotated counterclockwise in 30° to clarify the insertion of both anteromedial and posterolateral bundles over tibial plateau. The three times of injections were performed by the same physician through out-of-plane approach with frequency of once per 3 weeks [Video 1]. During intervention, the patient kept thermotherapy, electrotherapy, and exercise training. Six months after finishing PRP injection, postintervention MRI revealed decreased enhancements of ACL tear in the tibial plateau area and its main trunk [Figure 1c and d]. The patient felt less pain with visual analog scale of pain decreased from 10 to 2, and the stability was improved while walking.

DISCUSSION

ACL is an intra-articular and extrasynovial structure. It has two separate bundles, anteromedial and posterolateral bundles, which maintain different tensions according to different degrees of knee flexion angle. People usually get ACL injury

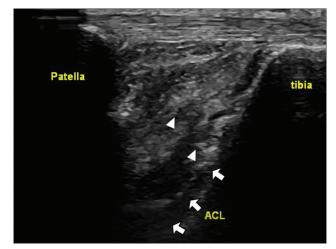

Figure 2: The transducer was located between the patella and tibia bone with proximal end of transducer pivoting to the lateral side of the knee joint. The needle tip reached anterior cruciate ligament tibial plateau insertion area under out-of-plane approach. White arrow: Anterior cruciate ligament; white arrowhead: needle tip

when weight-bearing and rotation with a slightly flexed knee. Owing to extrasynovial environment, impaired fibrin formation leads to poor healing process.^[11] Most serious conditions such as complete tear shall be managed by surgery, while partial tear prefers conservative treatment, rehabilitation, and exercise training. Recently, PRP is used for augmentation of ACL partial tear healing, and the PRP can be precisely applied to the ACL torn region under ultrasound guidance.

PRP is known to contain platelets and several growth factors, involving platelet-derived growth factor (PDGF) and transforming growth factor (TGF)-beta.^[2] Both PDGF and TGF-beta have been reported to be the most critical modulators in healing process by enhancing proliferation and collagen production. TGF-beta is a key regulator during embryologic tendon development and plays an important role in the early modulation of scar tissue during healing.^[2] Seijas et al. reported a high return rate to sport of patients with ACL partial tear who treated with intraligamentous application of PRP.^[3] In clinical practice, we inject PRP into torn region via needling technique. With the assistance of sonography, the architecture, quality, insertion, and origin of the soft tissue can be evaluated.^[4-6] Moreover, we gain more confidence of identifying ACL torn region. In this patient, we combine PRP injection with thermotherapy, electrotherapy, and exercise training. The symptoms of pain and functional limitation improve compared to previous conservative treatment only. PRP injection under ultrasound guidance along with conservative rehabilitation program might be a treatment choice for ACL partial tear.

CONCLUSION

This manuscript highlights the effect of PRP combined with conservative treatment for ACL partial tear under accuracy and efficiency of ultrasound-guided injection with both improving of the symptoms and images.

Declaration of patient consent

The authors certify that they have obtained all appropriate patient consent forms. In the form the patient(s) has/have given his/her/their consent for his/her/their images and other clinical information to be reported in the journal. The patients understand that their names and initials will not be published and due efforts will be made to conceal their identity, but anonymity cannot be guaranteed.

Financial support and sponsorship

Nil.

Conflicts of interest

There are no conflicts of interest.

REFERENCES

1. Rość D, Powierza W, Zastawna E, Drewniak W, Michalski A,

Kotschy M, *et al.* Post-traumatic plasminogenesis in intraarticular exudate in the knee joint. Med Sci Monit 2002;8:CR371-8.

- Meaney Murray M, Rice K, Wright RJ, Spector M. The effect of selected growth factors on human anterior cruciate ligament cell interactions with a three-dimensional collagen-GAG scaffold. J Orthop Res 2003;21:238-44.
- Seijas R, Ares O, Cuscó X, Alvarez P, Steinbacher G, Cugat R, *et al.* Partial anterior cruciate ligament tears treated with intraligamentary plasma rich in growth factors. World J Orthop 2014;5:373-8.
- Wu WT, Chang KV, Mezian K, Naňka O, Lin CP, Özçakar L, *et al.* Basis of shoulder nerve entrapment syndrome: An ultrasonographic study exploring factors influencing cross-sectional area of the suprascapular nerve. Front Neurol 2018;9:902.
- Chang KV, Wu WT, Huang KC, Jan WH, Han DS. Limb muscle quality and quantity in elderly adults with dynapenia but not sarcopenia: An ultrasound imaging study. Exp Gerontol 2018;108:54-61.
- Chang KV, Wu WT, Han DS, Özçakar L. Static and dynamic shoulder imaging to predict initial effectiveness and recurrence after ultrasound-guided subacromial corticosteroid injections. Arch Phys Med Rehabil 2017;98:1984-94.