

PD-1 and PD-L1 in pulmonary carcinoid tumors

PD-1 and PD-L1 expression in pulmonary carcinoid tumors and their association to tumor spread

Tiina Vesterinen^{1,2}, Teijo Kuopio³, Maarit Ahtiainen⁴, Aija Knuuttila⁵, Harri Mustonen⁶, Kaisa Salmenkivi¹, Johanna Arola¹ and Caj Haglund^{6,7}

¹HUSLAB, Department of Pathology, University of Helsinki and Helsinki University Hospital, Helsinki, Finland

²Institute for Molecular Medicine Finland (FIMM), Helsinki Institute of Life Science, University of Helsinki, Helsinki, Finland

³Department of Biological and Environmental Science, University of Jyväskylä and Department of Pathology, Central Finland Health Care District, Jyväskylä, Finland

⁴Department of Education and Research, Central Finland Central Hospital, Jyväskylä, Finland

⁵Department of Pulmonary Medicine, Heart and Lung Center, and Cancer Center, University of Helsinki and Helsinki University Hospital, Helsinki, Finland ⁶Department of Surgery, University of Helsinki and Helsinki University Hospital, Helsinki, Finland

⁷Translational Cancer Medicine Program, Faculty of Medicine, University of Helsinki, Helsinki, Finland

Correspondence should be addressed to T Vesterinen: tiina.vesterinen@helsinki.fi

Abstract

Pulmonary carcinoid (PC) tumors are rare tumors that account for approximately 1% of all lung cancers. The primary treatment option is surgery, while there is no standard treatment for metastatic disease. As the number of PCs diagnosed yearly is increasing, there is a need to establish novel therapeutic options. This study aimed to investigate programmed death protein 1 (PD-1) and programmed death ligand 1 (PD-L1) expression in PC tumors since blocking of the PD-1/PD-L1 pathway is a promising therapeutic option in various other malignancies. A total of 168 PC patients treated between 1990 and 2013 were collected from the Finnish biobanks. After re-evaluation of the tumors, 131 (78%) were classified as typical carcinoid (TC) and 37 (22%) as atypical carcinoid (AC) tumors. Primary tumor samples were immunohistochemically labeled for PD-1, PD-L1 and CD8. High PD-1 expression was detected in 16% of the tumors. PD-L1 expression was detected in 7% of TC tumors; all AC tumors were PD-L1 negative. PD-L1 expression was associated with mediastinal lymph-node metastasis at the time of diagnosis (P = 0.021) as well as overall metastatic potential of the tumor (P = 0.010). Neither PD-1 expression, PD-L1 expression nor CD8⁺ T cell density was associated with survival. In conclusion, PD-1 and PD-L1 were expressed in a small proportion of PC tumors and PD-L1 expression was associated with metastatic disease. Targeting of the PD-1/PD-L1 pathway with immune checkpoint inhibitors may thus offer a treatment option for a subset of PC patients.

Key Words

- neuroendocrine tumor
- pulmonary carcinoid tumor
- ▶ PD-1
- PD-L1
- ▶ immunohistochemistry

Endocrine Connections (2019) **8**, 1168–1175

Introduction

Pulmonary carcinoid (PC) tumors are low- and intermediate-grade neoplasms that are subdivided into typical carcinoid (TC) and atypical carcinoid (AC) based on the mitotic count and presence of necrosis (1). PCs belong to pulmonary neuroendocrine tumors together with high-grade large-cell neuroendocrine carcinoma (LCNEC) and small-cell lung cancer (SCLC). However, PCs constitute a totally different entity based on a low number of genetic mutations, low metastatic potential and a generally good prognosis, especially when resected (2, 3, 4).

https://ec.bioscientifica.com https://doi.org/10.1530/EC-19-0308





AC tumors tend to have more metastatic potential and thus a more aggressive disease course than TC tumors (2).

The main treatment for local PC tumors is resection while metastatic diseases are treated with cytotoxic agents, radiation therapy and somatostatin analogs, although there is no consensus on these treatments (5). From an epidemiological point of view, PCs are rare tumors accounting for approximately 1% of all lung cancers (6). Still, as the number of PC tumors diagnosed yearly is increasing, mainly due to the increased use of imaging techniques and general awareness of clinicians, there might be a need to establish novel therapeutic options for these patients (7).

Over recent decades, several studies have shown that the immune system plays a critical role in recognizing and eliminating malignant cells. In particular, elevated levels of cytotoxic CD8+ T cells in the tumor microenvironment have been linked to a good prognosis, for example in oral squamous cell carcinoma, triple-negative breast cancer and non-small-cell lung cancer (NSCLC) (8, 9, 10). Among other inflammatory cells, CD8+ T cells express membrane receptor programmed death protein 1 (PD-1), which interacts with programmed death ligand 1 (PD-L1) expressed for example on the surface of various tumor cells and antigen-presenting cells (11). This interaction of PD-1 and PD-L1 inhibits an antitumor immune response in the tumor microenvironment through downregulation of T cell cytokine production and proliferation (11, 12). Thus, blockading the PD-1/PD-L1 pathway has become a promising therapeutic option for several human malignancies (13). Monoclonal antibodies targeting PD-1 or PD-L1, so called checkpoint inhibitors, are widely used in clinical practice in treating, for example, patients with melanoma or NSCLC (14, 15). In addition, many clinical trials on various cancer types are on-going (13).

Several studies have investigated the expression of PD-1 and PD-L1 in SCLC but reports on PC tumors are rare and have involved only a limited number of patients (16, 17, 18, 19, 20, 21). In addition, in most studies PCs have been merged with high-grade LCNEC and SCLC which behave much more aggressively. As proposed in a recent paper, PCs should be studied independently of LCNEC and SCLC (22). Thus, we collected a large, retrospective, and clinically well-characterized series of surgically resected PC tumors to investigate the PD-1 and PD-L1 expression as well as the number of CD8⁺ intratumoral T cells and their possible relationship to clinicopathologic variables and patient outcome.

Materials and methods

Patients

A total of 168 patients operated between 1990 and 2013 were included in the study. Formalin-fixed and paraffinembedded (FFPE) primary tumor samples and 14 metastatic samples (12 mediastinal lymph-nodes, pleura and tumor tissue adjacent to the superior vena cava) together with patient data were retrieved from Helsinki Biobank (Helsinki, Finland), Auria Biobank (Turku, Finland) and Biobank of Eastern Finland (Kuopio, Finland). Survival data were obtained from the Finnish Population Register Centre and cause of death data from Statistics Finland. Each tumor was re-evaluated from diagnostic whole slides by an experienced pulmonary pathologist following the 2015 classification by the World Health Organization (WHO) of pulmonary neuroendocrine tumors (1). Neuroendocrine differentiation was confirmed by routine immunohistochemical labeling for chromogranin A, synaptophysin and pan-cytokeratin.

One hundred and thirty-one patients (78%) were diagnosed with TC and 37 (22%) with AC tumors. Surgery was the first-line treatment for all patients. Mediastinal lymph-node dissection was performed in 128 patients (76%). Eleven patients (9%) had histologically confirmed lymph-node metastasis at the time of diagnosis, and one of them also had a metastatic lesion in the liver and bones. In addition, 12 patients developed recurrent tumor or distant metastasis in the liver, brain, pleura, mediastinal lymph-nodes or bones during follow-up. Table 1 shows the clinicopathologic features of the patients.

As the Finnish Biobank Act provides a lawful basis for research use of patient samples, a project-specific consent was not retrieved. However, this study was approved by the Scientific and Ethical Committees of all three biobanks.

Next-generation tissue microarray construction

As presented by Zlobec *et al.*, next-generation tissue microarray (ngTMA) construction involves careful TMA planning, digital pathology and automated tissue microarraying (23). Briefly, fresh hematoxylin and eosin-stained slides were prepared from each FFPE tissue sample and digitized using a $20 \times$ objective. For primary tumors, two representative 1 mm cores from the middle of the tumor as well as two from the tumor border were selected. For metastatic samples, two 1 mm cores were marked. The TMAs were constructed using a TMA Grand





Table 1 Clinicopathologic features of the patients.

тс	AC A	11
34%) 18 ((49%) 62 (37%)
66%) 19 ((51%) 106 (63%)
53	55 5	3
55	57 5	6
9-84 23	3-77 19-	-84
26%) 10 ((28%) 44 (26%)
58%) 19 ((53%) 94 (57%)
16%) 7 ((19%) 28 (17%)
1	1	2
5%) 6 ((18%) 11 (9%)
95%) 27 ((82%) 117 (91%)
	4 4	0
0 1 ((3%) 1 (1%)
4%) 7 ((19%) 12 (7%)
40%) 9 ((24%) 60 (36%)
50%) 20 ((54%) 84 (51%)
10%) 8 ((22%) 21 (13%)
3		3
((50%) 20 ((10%) 8 ((50%)20 (54%)84 (2000)(10%)8 (22%)21 (2000)

AC, atypical carcinoid tumor; TC, typical carcinoid tumor.

Master (3DHISTECH, Budapest, Hungary) or Galileo TMA CK4500 microarrayer (Isenet, Milan, Italy).

Immunohistochemistry

Fresh 3.5 µm thick TMA sections were cut with a microtome onto positively charged slides. Slides were stained for PD-1 and PD-L1 at the Department of Pathology in the Central Finland Central Hospital and for CD8 at the Department of Pathology in the Helsinki University Hospital as part of a clinical daily routine. After deparaffinization and heat-induced antigen retrieval, sections were incubated with anti-PD-1 (1:50; clone SP269; Spring Bioscience, Pleasanton, CA, USA), anti-PD-L1 (1:100, clone E1L3N, #13684; Cell Signaling Technology) or anti-CD8 (1:50, clone 4B11, NCL-L-CD8-4B11; Novocastra/Leica Biosystems, Nussloch, Germany). Signal visualization for PD-1 and PD-L1 was performed with a Bond Polymer Refine Detection Kit (Leica Biosystems) and for CD8 with ultraView Universal DAB Detection Kit (Ventana Medical Systems, Tucson, AZ, USA). All sections were counterstained with hematoxylin. Fully automated IHC stainer BOND-III (Leica Biosystems) was used for PD-1 and PD-L1 and BenchMark Ultra (Ventana Medical Systems) for CD8. Tonsil served as a positive control for all antibodies.

Scoring of the staining results

PD-1- and PD-L1-stained slides were digitized with a NanoZoomer-XR scanner (Hamamatsu Photonics, Hamamatsu City, Japan) using a 20× objective. By utilizing NDP.view2 (Hamamatsu Photonics) software for viewing the slides, TK, MA and TV performed PD-1 and PD-L1 scoring manually. No image analysis software was used. A traditional light microscope was used if a digitized image was insufficient. For the assessment of PD-L1, any membranous staining in the tumor cells was evaluated and the proportion of the tumor cell number with PD-L1 staining was scored. As previously described, a score of <1% was considered PD-L1 negative, while a score \geq 1% was considered PD-L1 positive (Fig. 1A) (18). The number of PD-1-expressing intratumoral lymphocytes per mm² was manually calculated including both dim and bright expression (Fig. 1C). Expression was categorized into low (≤ 2 lymphocytes) and into high (>2 lymphocytes) expression based on the median number of PD-1-positive cells (24).

CD8 stained slides were digitized with Pannoramic scanner (3DHISTECH) using a 20× objective. The amount of intratumoral CD8⁺ T cells was assessed with QuPath software by utilizing simple tissue detection and fast cell count functions as previously described by Bankhead *et al.*





PD-1 and PD-L1 in pulmonary carcinoid tumors



8:8

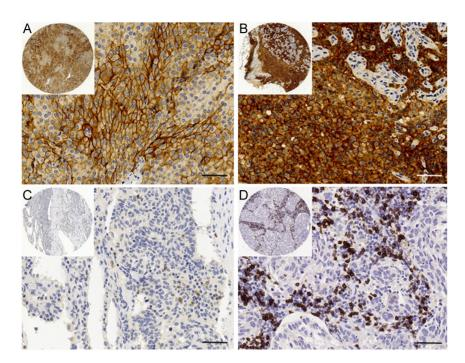

and Fumet et al. (Fig. 1D) (25, 26). Cell counts were measured in each replicate TMA spot and an average value of CD8⁺ T cells per mm² was calculated. Low expression of CD8 was defined as less or equal than the median value (24).

Statistical analysis

Differences in dichotomous variables between the groups were calculated with the Fisher's exact test, while the Kruskal–Wallis and the Mann–Whitney U tests were used for continuous variables. The Kaplan-Meier method with a log-rank test was used to estimate cumulative survival probabilities. Survival was calculated from the date of surgery to the last date of follow-up or death. A P value <0.05 was considered statistically significant. Two-tailed tests were used. Calculations were performed using IBM SPSS Statistics for Windows, Version 24.0 (IBM).

Results

PD-1 and PD-L1 expression in PC tumors

PD-1 expression was observed altogether in 68 (40%) tumors (median 2, mean 7, range 1-177 cells per mm²). expression (≤2 PD-1 positive intratumoral Low lymphocytes) of PD-1 was found in 41 (24%) tumors and high expression (>2 PD-1 positive intratumoral lymphocytes) in 27 (16%) tumors. High PD-1 expression was associated with younger age (median 51, mean 51, range 20-70 years versus median 60, mean 58, range



Immunohistochemical images of programmed death ligand 1 (PD-L1), programmed death protein 1 (PD-1) and CD8 staining in pulmonary carcinoid tumors. Positive membranous staining of PD-L1 in a primary typical carcinoid (TC) tumor (A) and in corresponding lymph-node metastasis (B). Intratumoral lymphocytes expressing PD-1 in a TC tumor (C). A TC tumor with an abundant number of intratumoral CD8⁺ T cells (D). Scale bar 50 µm, original magnification 40×. Images obtained from digitized slides with CaseViewer software (3D HISTECH, Budapest, Hungary).

29-82 years, P=0.024). PD-1 expression was not associated with histological subtype, gender, size of tumor or Ki-67 labeling index (data not shown).

With the 1% cut-off value, nine tumors (5%) were considered PD-L1 positive (Table 2). All AC tumors were negative. Of ten primary tumor-metastatic sample pairs, two primary tumors were positive for PD-L1. Of the corresponding metastatic samples, one was interpreted as positive and the other as negative (Fig. 1A and B). PD-L1 expression was not associated with histological subtype, gender, age, size of tumor, Ki-67 labeling index or PD-1 expression (data not shown).

CD8⁺ T cell density in PC tumors

The median CD8⁺ T cell density was 45 cells per mm² (mean 74, range 2-823) (Fig. 1D). TC tumors showed a slightly lower CD8+ T cell density compared with AC tumors (median 45, mean 74, range 2-823 vs median 51, mean 78, range 2-478). However, this difference was not statistically significant (P=0.940). CD8⁺ T cell density was not associated with gender, age, size of tumor or Ki-67 labeling index (data not shown).

Association of PD-1 and PD-L1 expression with tumor spread

To study the possible relationship between PD-1 expression and metastatic disease, we performed the statistical analysis on all PC patients as well as on TC and





Table 2Histological characteristics of typical carcinoidtumors with programmed death ligand 1 (PD-L1) expression.

			•
PD-L1 expression ^a	PD-1 expression ^b	Ki-67 (%)	Tumor size (cm)
95	0	1	1.0
37	0	<1	1.0
14	2	1	0.9
5	0	<1	2.0
4	177	2	3.0
4	3	4	1.3
4	1	2	2.0
2	1	<1	1.5
1	1	9	1.5

^a% of tumor cells expressing membranous PD-L1 staining; ^bnumber of intratumoral PD-1 labeled lymphocytes per mm². PD-1, programmed death protein 1.

AC patients separately. There was no difference in the PD-1 expression in tumors from patients with metastatic disease compared to tumors from patients with non-metastatic disease.

Next, we examined the PD-L1 expression in TC patients with histologically confirmed mediastinal lymphnode metastasis at the time of diagnosis (n=5). Altogether, mediastinal lymph-node dissection was performed in 95 (73%) TC patients, of which five had a PD-L1 positive tumor. We noticed that tumors expressing PD-L1 were accompanied by lymph-node involvements more often than PD-L1 negative tumors (n=89) (2/5, 40% vs 3/89, 3%, P=0.021) were. To further examine the association of PD-L1 expression with tumor spread, we also included the TC patients who developed metastatic disease later (n=4). We observed that tumors expressing PD-L1 were accompanied by lymph-node involvement or distant metastasis more often than PD-L1 negative tumors (3/9, 33 vs 3/88, 3%, P=0.010) were. These data suggest that PD-L1 expression is associated with metastatic potential in TC tumors.

Association of CD8⁺ T cell density with tumor spread

Furthermore, we studied the possible association of CD8⁺ T cell density with metastatic disease. The median CD8⁺ T cell density was higher in tumors that had metastasized into mediastinal lymph-nodes at the time of diagnosis compared to non-metastatic tumors (65 vs 43, range 21–227 and 2–823 cells per mm², respectively). However, this difference was not statistically significant (P=0.162). The same was true when including patients, who developed distant metastases during the follow-up (n=8): median CD8⁺ T cell density was 59 for these tumors and

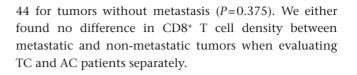

Association of PD-1, PD-L1 and CD8⁺ T cell density with survival

The median time for patient follow-up was 11.5 years (average 12.7 years, range 1.1–28.0 years). During the follow-up, 4 TC patients and 5 AC patients died from disease, and 23 patients died from unrelated causes. None of the patients whose tumor was expressing PD-L1 died from disease. Neither PD-1 or PD-L1 expression nor CD8⁺ T cell density was associated with disease-specific mortality (data not shown).

Discussion

PCs are uncommon neoplasms with a rising incidence and prevalence. This rise together with limited therapeutic options for metastatic disease has accentuated the need for new treatment strategies. In this regard, the immune checkpoint-based therapy targeting PD-1 or PD-L1, that has shown its efficacy in other malignancies, could be a feasible option for the treatment of metastatic or inoperable PC tumors. In the present study, involving the so far largest PC tumor cohort published, we evaluated immunohistochemically the PD-1 and PD-L1 expression together with the intratumoral CD8⁺T cell density in a set of clinically well-characterized, resected PC tumors.

First, we noticed that PCs, especially TCs, can express PD-L1. To the best of our knowledge, only four studies on PD-L1 expression in PCs have been published earlier (16, 18, 20, 21). In all studies, PCs were pooled with LCNEC and SCLC, and patient numbers were relatively low, ranging from 22 to 57. In particular, AC patients were underrepresented (2, 6, 11 and 18 patients). Three studies used whole tissue sections for PD-L1 analysis and one utilized TMAs. All studies used different primary antibodies (SP142 (ZSGB-BIO); E1L3N (Cell Signaling); ab205921 (Abcam) and 22C3 (Dako)). In contrast to our results, two of the studies observed no PD-L1 expression in PCs even if the same primary antibody was used as we did (18, 20). In line with our results, Wang et al. found PD-L1 expression in 9% of the TC tumors, while all AC tumors were PD-L1 negative (21). Fan et al. did not differentiate between TC and AC but reported that 59% of the PCs expressed PD-L1 (16). However, they also interpreted cytoplasmic staining,





while we focused on evaluating only membranous staining. The PD-1 expression in PC tumors is less studied but Fan *et al.* reported a 59% positivity for PD-1 in their PC tumors and an association between PD-1 expression and worse prognosis (16). We found PD-1 positivity in 16% of the tumors with no association to prognosis.

Secondly, we observed that the PD-L1 expression in TC tumors was associated with metastatic disease. Previous studies on PCs found no association between PD-L1 expression and lymph-node involvement or distant metastasis (16, 21). However, neither of the studies analyzed PCs separately but merged them with LCNEC and SCLC.

We found no association between the PD-L1 expression and survival, probably due to the low number of disease-specific deaths. In contrast, Wang *et al.* reported that the expression of PD-L1 in tumor cells showed a trend toward poorer overall survival and progression-free survival, although statistical significance was not reached in their study either (21). Fan *et al.* reported PD-L1 expression in cancer cells to be an independent favorable prognostic factor (16).

As discussed, there are controversial reports on the PD-1 and PD-L1 expression and their possible relations to tumor spread and disease outcome in PC tumors. However, studies indicate that there is a subset of patients whose tumors express PD-1 or PD-L1 and that the expression associates with patient outcome. Unfortunately, due to the lack of standardization of the immunohistochemical methods especially in PD-L1 analysis, there is a lot of variation in the primary antibodies, staining instruments and detection protocols as well as scoring criteria applied. The variation partly explains discordant results.

Cancer immunotherapy with monoclonal antibodies is a promising treatment especially for melanoma, NSCLC and Hodgkin's lymphoma (27, 28, 29). The U.S. Food and Drug Administration has approved two checkpoint inhibitors targeting PD-1 (pembrolizumab and nivolumab) as well as three PD-L1 targeting agents (atezolizumab, avelumab and durvalumab) (30). Of these, pembrolizumab has also been studied in patients with neuroendocrine tumor. The KEYNOTE-028 study (NCT02054806) enrolled patients with PD-L1 positive, well- or moderately differentiated pancreatic neuroendocrine tumor (n=16) or carcinoid tumor (n=25 of which nine were PCs) (31). It showed that pembrolizumab is generally well tolerated and that 10% of the patients had an objective response. The stable disease rate was 71%. The efficacy and safety of pembrolizumab was also studied in the KEYNOTE-158 study (NCT02628067)

of patients with well- and moderately differentiated neuroendocrine tumor of the lung, appendix, small intestine, colon, rectum or pancreas (n=107) (32). In this study, pembrolizumab showed antitumor activity with an overall response rate of 3.7% (4/107 patients, 95% confidence interval 1.0-9.3), all responders having a PD-L1-negative tumor. Sixty-one (57%) patients showed stable disease as the best response. Both studies show that anti-PD-1 monotherapy is beneficial for a subset of NET patients. However, as only a limited number of patients benefited from the treatment, for example combination therapies are needed to potentiate the efficacy of immune checkpoint inhibitors. At the moment, PD-L1 expression is the best known biomarker for selecting the patients for anti-PD1/PD-L1 therapy but for NET patients, it does not seem to be an optimal one. Thus, also new predictive biomarkers are urgently needed.

There are a couple of limitations in our study. Firstly, the number of disease-specific deaths is low, despite the relatively long follow-up time, resulting in the fact that we could not properly estimate the relation between PD-1, PD-L1, CD8⁺ T cell density and survival. Secondly, we used TMAs instead of whole sections and might thus have missed some PD-1-or PD-L1-positive areas or hot spots for CD8⁺ T cells despite comprehensive ngTMA approach. However, recently Elfving et al. showed that the proportion of PD-L1 expression is comparable between resection specimens and TMA sections (33). They observed that 9% of the TMA cases showed different PD-L1 status when compared to the resection specimen. In our opinion, the use of TMA slides does not influence scientific conclusions in studies on large patient series like ours. Thirdly, due to the retrospective nature of the study dating back to the 1990s, lymph-node dissection was not performed in all patients and thus we might have misclassified some locally advanced diseases. On the other hand, our study comprises a large number of clinically well-characterized patients. We also appropriately re-evaluated each tumor according to the latest WHO classification and utilized clinically validated protocols for immunohistochemical labeling of PD-1, PD-L1, and CD8.

In conclusion, our study shows that some PCs, especially TCs, express PD-L1, which is associated with lymph-node involvement at the time of diagnosis as well as overall metastatic potential of the tumor. High PD-1 expression was found in 16% of the tumors. As only a minority of the PC tumors expressed PD-L1 and there was only a limited number of intratumoral T cells positive for PD-1, monotherapy with PD-1/PD-L1 inhibitors might benefit a subset of PC patients.





Declaration of interest

The authors declare that there is no conflict of interest that could be perceived as prejudicing the impartiality of the research reported.

Funding

This work was supported by the Finnish Cancer Foundation (no grant number) and the Helsinki University Hospital Research Fund (grant number TYH2017204).

Author contribution statement

Tiina Vesterinen: conceptualization, formal analysis, project administration, investigation, writing – original draft, visualization. Teijo Kuopio: investigation, formal analysis, writing – review and editing. Maarit Ahtiainen: investigation, formal analysis, writing – review and editing. Aija Knuuttila: investigation, resources, writing – review and editing. Harri Mustonen: formal analysis, writing – review and editing. Kaisa Salmenkivi: investigation, formal analysis, writing – review and editing. Caj Haglund: resources, funding acquisition, writing – review and editing. Johanna Arola: conceptualization, resources, supervision, funding acquisition, writing – review and editing. J Arola and C Haglund: equal last authorship.

Acknowledgments

The authors acknowledge the Helsinki Biobank, the Auria Biobank and the Biobank of Eastern Finland as the origins of the patient material. They thank Jenni Niinimäki for excellent technical assistance.

References

- 1 Beasley MB, Brambilla E, Chirieac LR, Austin JHM, Devesa SS, Hasleton P, Jett J, Marchevsky AM, Nicholson S, Papotti M, *et al.* Carcinoid tumor. In *WHO Classification of Tumours of the Lung, Pleura, Thymus and Heart,* 4th ed., ch. 1, pp 73–77. Eds WD Travis, E Brambilla, AP Burke, A Marx & Nicholson AG. Lyon, France: International Agency for Research on Cancer, 2015.
- 2 Garcia-Yuste M, Matilla JM, Cueto A, Paniagua JM, Ramos G, Canizares MA, Muguruza I & Spanish Multi-centric Study of Neuroendocrine Tumours of the Lung for the Spanish Society of Pneumonology and Thoracic Surgery (EMETNE-SEPAR). Typical and atypical carcinoid tumours: analysis of the experience of the Spanish Multi-centric Study of Neuroendocrine Tumours of the Lung. *European Journal of Cardio-Thoracic Surgery* 2007 **31** 192–197. (https:// doi.org/10.1016/j.ejcts.2006.11.031)
- 3 Simbolo M, Mafficini A, Sikora KO, Fassan M, Barbi S, Corbo V, Mastracci L, Rusev B, Grillo F, Vicentini C, *et al.* Lung neuroendocrine tumours: deep sequencing of the four World Health Organization histotypes reveals chromatin-remodelling genes as major players and a prognostic role for tert, RB1, MEN1 and KMT2D. *Journal of Pathology* 2017 **241** 488–500. (https://doi.org/10.1002/ path.4853)
- 4 Vesterinen T, Mononen S, Salmenkivi K, Mustonen H, Räsänen J, Salo JA, Ilonen I, Knuuttila A, Haglund C & Arola J. Clinicopathological indicators of survival among patients with pulmonary carcinoid tumor. *Acta Oncologica* 2018 **57** 1109–1116. (https://doi.org/10.1080/0284186X.2018.1441543)
- 5 Gosain R, Mukherjee S, Yendamuri SS & Iyer R. Management of typical and atypical pulmonary carcinoids based on different established guidelines. *Cancers* 2018 **10** E510. (https://doi. org/10.3390/cancers10120510)
- 6 Huang Y, Yang X, Lu T, Li M, Zhao M, Yang X, Ma K, Wang S, Zhan C, Liu Y, *et al*. Assessment of the prognostic factors in patients

with pulmonary carcinoid tumor: a population-based study. *Cancer Medicine* 2018 **7** 2434–2441. (https://doi.org/10.1002/cam4.1515)

- 7 Dasari A, Shen C, Halperin D, Zhao B, Zhou S, Xu Y, Shih T & Yao JC. Trends in the incidence, prevalence, and survival outcomes in patients With neuroendocrine tumors in the United States. *JAMA Oncology* 2017 **3** 1335–1342. (https://doi.org/10.1001/jamaoncol.2017.0589)
- 8 Donnem T, Hald SM, Paulsen EE, Richardsen E, Al-Saad S, Kilvaer TK, Brustugun OT, Helland A, Lund-Iversen M, Poehl M, *et al.* Stromal CD8+ T-cell density-A promising supplement to TNM staging in nonsmall cell lung cancer. *Clinical Cancer Research* 2015 **21** 2635–2643. (https://doi.org/10.1158/1078-0432.CCR-14-1905)
- 9 Matsumoto H, Thike AA, Li H, Yeong J, Koo SL, Dent RA, Tan PH & Iqbal J. Increased CD4 and CD8-positive T cell infiltrate signifies good prognosis in a subset of triple-negative breast cancer. *Breast Cancer Research and Treatment* 2016 **156** 237–247. (https://doi. org/10.1007/s10549-016-3743-x)
- 10 Shimizu S, Hiratsuka H, Koike K, Tsuchihashi K, Sonoda T, Ogi K, Miyakawa A, Kobayashi J, Kaneko T, Igarashi T, *et al.* Tumorinfiltrating CD8(+) T-cell density is an independent prognostic marker for oral squamous cell carcinoma. *Cancer Medicine* 2019 **8** 80–93. (https://doi.org/10.1002/cam4.1889)
- 11 Alsaab HO, Sau S, Alzhrani R, Tatiparti K, Bhise K, Kashaw SK & Iyer AK. PD-1 and PD-L1 checkpoint signaling inhibition for cancer immunotherapy: mechanism, combinations, and clinical outcome. *Frontiers in Pharmacology* 2017 **8** 561. (https://doi.org/10.3389/ fphar.2017.00561)
- 12 Chikuma S. Basics of PD-1 in self-tolerance, infection, and cancer immunity. *International Journal of Clinical Oncology* 2016 **21** 448–455. (https://doi.org/10.1007/s10147-016-0958-0)
- 13 Hamanishi J, Mandai M, Matsumura N, Abiko K, Baba T & Konishi I. PD-1/PD-L1 blockade in cancer treatment: perspectives and issues. *International Journal of Clinical Oncology* 2016 **21** 462–473. (https:// doi.org/10.1007/s10147-016-0959-z)
- 14 Dummer R, Hauschild A, Lindenblatt N, Pentheroudakis G, Keilholz U & ESMO Guidelines Committee. Cutaneous melanoma: ESMO Clinical Practice Guidelines for diagnosis, treatment and follow-up. *Annals of Oncology* 2015 **26** (Supplement 5) v126–v132. (https://doi.org/10.1093/annonc/mdv297)
- 15 Planchard D, Popat S, Kerr K, Novello S, Smit EF, Faivre-Finn C, Mok TS, Reck M, Van Schil PE, Hellmann MD, *et al.* Metastatic non-small cell lung cancer: ESMO Clinical Practice Guidelines for diagnosis, treatment and follow-up. *Annals of Oncology* 2018 **29** (Supplement 4) iv192–iv237. (https://doi.org/10.1093/annonc/mdy275)
- 16 Fan Y, Ma K, Wang C, Ning J, Hu Y, Dong D, Dong X, Geng Q, Li E & Wu Y. Prognostic value of PD-L1 and PD-1 expression in pulmonary neuroendocrine tumors. *OncoTargets and Therapy* 2016 **9** 6075–6082. (https://doi.org/10.2147/OTT.S115054)
- 17 Inamura K, Yokouchi Y, Kobayashi M, Ninomiya H, Sakakibara R, Nishio M, Okumura S & Ishikawa Y. Relationship of tumor PD-L1 (CD274) expression with lower mortality in lung high-grade neuroendocrine tumor. *Cancer Medicine* 2017 **6** 2347–2356. (https:// doi.org/10.1002/cam4.1172)
- 18 Kasajima A, Ishikawa Y, Iwata A, Steiger K, Oka N, Ishida H, Sakurada A, Suzuki H, Kameya T, Konuklewitz B, et al. Inflammation and PD-L1 expression in pulmonary neuroendocrine tumors. Endocrine-Related Cancer 2018 25 339–350. (https://doi.org/10.1530/ ERC-17-0427)
- 19 Schultheis AM, Scheel AH, Ozretic L, George J, Thomas RK, Hagemann T, Zander T, Wolf J & Buettner R. PD-L1 expression in small cell neuroendocrine carcinomas. *European Journal of Cancer* 2015 **51** 421–426. (https://doi.org/10.1016/j.ejca.2014.12.006)
- 20 Tsuruoka K, Horinouchi H, Goto Y, Kanda S, Fujiwara Y, Nokihara H, Yamamato N, Asakura K, Nakagawa K, Sakurai H, *et al*. PD-L1 expression in neuroendocrine tumors of the lung. *Lung Cancer* 2017 **108** 115–120. (https://doi.org/10.1016/j.lungcan.2017.03.006)



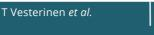



- 21 Wang H, Li Z, Dong B, Sun W, Yang X, Liu R, Zhou L, Huang X, Jia L & Lin D. Prognostic significance of PD-L1 expression and CD8+ T cell infiltration in pulmonary neuroendocrine tumors. *Diagnostic Pathology* 2018 **13** 30. (https://doi.org/10.1186/s13000-018-0712-1)
- 22 Rindi G, Klimstra DS, Abedi-Ardekani B, Asa SL, Bosman FT, Brambilla E, Busam KJ, de Krijger RR, Dietel M, El-Naggar AK, *et al.* A common classification framework for neuroendocrine neoplasms: an International Agency for Research on Cancer (IARC) and World Health Organization (WHO) expert consensus proposal. *Modern Pathology* 2018 **31** 1770–1786. (https://doi.org/10.1038/s41379-018-0110-y)
- 23 Zlobec I, Suter G, Perren A & Lugli A. A next-generation tissue microarray (ngTMA) protocol for biomarker studies. *Journal of Visualized Experiments* 2014 **91** 51893. (https://doi. org/10.3791/51893)
- 24 Yang MW, Fu XL, Jiang YS, Chen XJ, Tao LY, Yang JY, Huo YM, Liu W, Zhang JF, Liu PF, *et al.* Clinical significance of programmed death 1/programmed death ligand 1 pathway in gastric neuroendocrine carcinomas. *World Journal of Gastroenterology* 2019 **25** 1684–1696. (https://doi.org/10.3748/wjg.v25.i14.1684)
- 25 Bankhead P, Loughrey MB, Fernandez JA, Dombrowski Y, McArt DG, Dunne PD, McQuaid S, Gray RT, Murray LJ, Coleman HG, *et al.* QuPath: open source software for digital pathology image analysis. *Scientific Reports* 2017 **7** 16878. (https://doi.org/10.1038/s41598-017-17204-5)
- 26 Fumet JD, Richard C, Ledys F, Klopfenstein Q, Joubert P, Routy B, Truntzer C, Gagne A, Hamel MA, Figueiredo Guimaraes CF, et al. Prognostic and predictive role of CD8 and PD-L1 determination in lung tumor tissue of patients under anti-PD-1 therapy. *British Journal* of Cancer 2018 **119** 950–960. (https://doi.org/10.1038/s41416-018-0220-9)
- 27 Borghaei H, Paz-Ares L, Horn L, Spigel DR, Steins M, Ready NE, Chow LQ, Vokes EE, Felip E, Holgado E, *et al*. Nivolumab versus docetaxel in advanced nonsquamous non-small-cell lung cancer.

New England Journal of Medicine 2015 **373** 1627–1639. (https://doi. org/10.1056/NEJMoa1507643)

- 28 Chen R, Zinzani PL, Fanale MA, Armand P, Johnson NA, Brice P, Radford J, Ribrag V, Molin D, Vassilakopoulos TP, et al. Phase II study of the efficacy and safety of pembrolizumab for relapsed/refractory classic Hodgkin lymphoma. *Journal of Clinical Oncology* 2017 **35** 2125–2132. (https://doi.org/10.1200/JCO.2016.72.1316)
- 29 Larkin J, Chiarion-Sileni V, Gonzalez R, Grob JJ, Cowey CL, Lao CD, Schadendorf D, Dummer R, Smylie M, Rutkowski P, et al. Combined nivolumab and ipilimumab or monotherapy in untreated melanoma. *New England Journal of Medicine* 2015 **373** 23–34. (https://doi. org/10.1056/NEJMoa1504030)
- 30 Chang X, Lu X, Guo J & Teng GJ. Interventional therapy combined with immune checkpoint inhibitors: emerging opportunities for cancer treatment in the era of immunotherapy. *Cancer Treatment Reviews* 2019 **74** 49–60. (https://doi.org/10.1016/j. ctrv.2018.08.006)
- 31 Mehnert JM, Rugo HS, O'Neil BH, Santoro A, Schellens JHM, Cohen RB, Doi T, Ott PA, Pishvaian MJ, Puzanov I, *et al.* Pembrolizumab for patients with PD-L1–positive advanced carcinoid or pancreatic neuroendocrine tumors: results from the KEYNOTE-028 study. *Annals of Oncology* 2017 **28** (Supplement 5) v142–v157. (https://doi.org/10.1093/annonc/mdx368)
- 32 Strosberg NM, Mizuno N, Doi T, Grande E, Delord JP, Shapira-Frommer R, Bergsland EK, Shah MH, Fakih M, Takahashi S, *et al.* Pembrolizumab treatment of advanced neuroendocrine tumors: results from the phase II KEYNOTE-158 study. *Journal of Clinical Oncology* 2019 **37** (Supplement 4) 190. (https://doi.org/10.1200/ JCO.2019.37.4_suppl.190)
- 33 Elfving H, Mattsson JSM, Lindskog C, Backman M, Menzel U & Micke P. Programmed cell death ligand 1 immunohistochemistry: a concordance study between surgical specimen, biopsy, and tissue microarray. *Clinical Lung Cancer* 2019 **20** 258.e1–262.e1. (https://doi. org/10.1016/j.cllc.2019.02.012)

Received in final form 23 June 2019 Accepted 12 July 2019 Accepted Preprint published online 12 July 2019

