Cancer Res Treat. 2015;47(3):544-548

Case Report

http://dx.doi.org/10.4143/crt.2013.220

Open Access

Usefulness of Digital Tomosynthesis for the Detection of Airway Obstruction: A Case Report of Bronchial Carcinosarcoma

Je-Hyeong Kim, MD, PhD² Jung-Woo Choi, MD, PhD³ Suk Keu Yeom, MD, PhD¹ Baek Hyun Kim, MD, PhD¹

Sung-Joon Park, MD1

Ki Yeol Lee, MD, PhD1

Ji Yung Choo, MD, PhD1

Departments of ¹Radiology, ²Pulmonology, and ³Pathology, Korea University Ansan Hospital, Korea University of College of Medicine, Ansan, Korea

Correspondenc	e: Ji Yung Choo, MD, PhD
Department of	Radiology,
Korea Universi	ty Ansan Hospital,
Korea Universi	ty of College of Medicine,
123 Jeokgeum-r	o, Danwon-gu, ++++++
Ansan 425-707,	Korea++++++++++
Tel: 82-31-412-5	5228 + + + + + + + + + + + + + + + + + +
Fax: 82-31-412-5	5224+++++++++++++++++++++++++++++++++++
E-mail: quellqu	ell@naver.com
Received Octol	ber 28, 2013
Accepted Febr	uary 11, 2014
Published onlir	ne September 11, 2014

Introduction

Bronchopulmonary carcinosarcoma is a rare malignancy accounting for less than 0.2% to 0.3% of bronchopulmonary tumors. It has admixed components of both malignant epithelial and mesenchymal elements (carcinomatous parenchyma and sarcomatous stroma) [1]. Compared to conventional chest radiography, tomosynthesis is a more sensitive and accurate diagnostic method with a relatively lower radiation dose. Tomosynthesis can provide stereoscopic images and remove the shadows of bones and overlying structures, giving superior visibility of lesions that are difficult to be recognized on chest radiography. We present the first case in which digital tomosynthesis (DTS) was useful for the evaluation of airway obstruction by bronchial carcinosarcoma that was overlooked on initial chest radiography.

Key words

carcinosarcoma that was overlooked on initial chest radiography.

Bronchopulmonary, Carcinosarcoma, Digital tomosynthesis, Radiography, Radiation exposure, Computed tomography, Airway obstruction

Bronchial carcinosarcoma is a very rare malignant tumor that is composed of

carcinomatous and sarcomatous elements. We describe the first case in which

digital tomosynthesis was useful for the evaluation of airway obstruction by bronchial

SThis is an Open-Access article distributed under the terms of the Creative Commons Attribution Non-Commercial License (http://creativecommons.org/licenses/by-nc/3.0/) which permits unrestricted non-commercial use, distribution, and reproduction in any medium, provided the original work is properly cited.

Case Report

A 45-year-old male construction worker for a fire extinguishing facility was admitted to our hospital with a 3-month history of NYHA class II dyspnea. He had previously never been hospitalized and had no underlying disease.

The physician performing the physical examination noticed a wheezing sound on auscultation when the patient breathed. The patient underwent routine chest radiography (Fig. 1). However, we did not detect the airway obstruction on chest radiography at a glance. Suspicious of airway obstruction, we recognized the focally-narrowed left main bronchus. Thus, we recommended DTS for evaluation of the airways. The patient underwent DTS (VolumeRAD, GE Healthcare, Chalfont St. Giles, UK) with flat panel detector radiography (Definium 8000, GE Healthcare) as a follow-up (Fig. 2A).

DTS revealed that a lobulating contoured endobronchial lesion nearly obstructed the left main bronchus. Furthermore, we could examine the extent and margins of the endo-

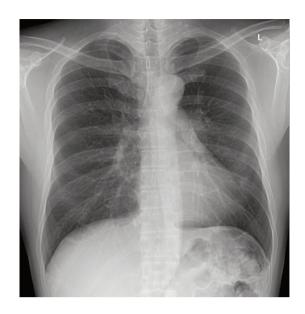

Fig. 1. Initial chest radiography. The endobronchial mass with left upper lobar bronchial narrowing was overlooked on the initial chest radiography.

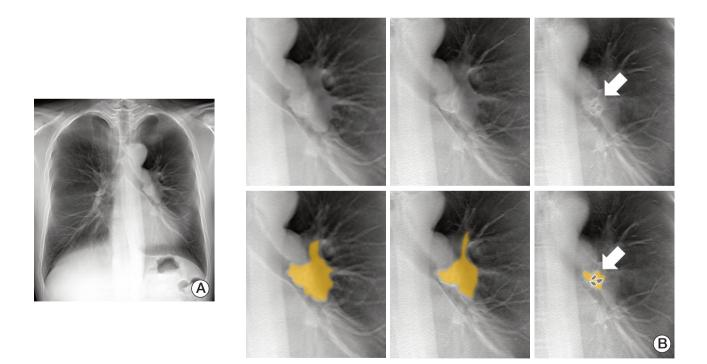

Fig. 2. Digital tomosynthesis (DTS). (A) DTS reveals a lobulating contoured endobronchial lesion nearly obstructing the left main bronchus. (B) The tumor extends to the left upper lobar bronchus and the left lower lobar bronchus. However, the superior segmental bronchus is not obliterated on the last image with patent three holes (arrows). The extent and margins of the endobronchial tumor are well demarcated on serial anterior-to-posterior coronal images from the DTS. The yellow overlay and gray patent bronchi are demonstrated in the lower images.

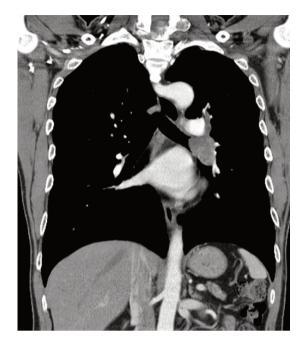

Fig. 3. On the computed tomography images, a mildly enhanced lesion with finger-like appearance was noted along the left main bronchus extending to the upper and lower lobar bronchi, as suspected on digital tomosynthesis.

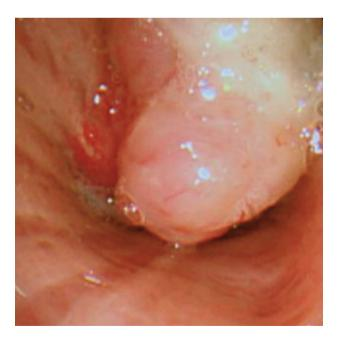

Fig. 4. Bronchoscopic finding. Subsequent bronchoscopy revealed a mass lesion almost completely occluding the left main bronchus at a site 4 cm below the carina and protruding to the endobronchial space. Bronchoscopic biopsy was performed.

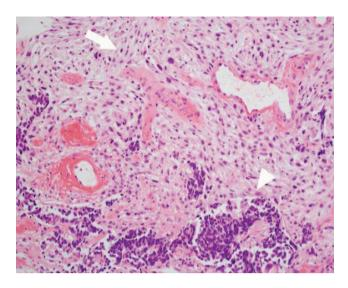

Fig. 5. Pathologic finding demonstrated sarcomatous (arrow) and carcinomatous (arrowhead) components (H&E staining, ×200).

bronchial tumor on anterior-to-posterior coronal images from the DTS (Fig. 2B). After the recognition of the endobronchial mass, the patient underwent computed tomography (CT) scanning for further evaluation. On the CT images, a mildly enhanced finger-like lesion was observed along the left main bronchus and upper lobar bronchus extending to the left lower lobar bronchus (Fig. 3), as suspected on DTS. Subsequent bronchoscopy revealed a mass lesion almost completely occluding the left main bronchus at a site 4 cm below the carina and protruding to the endobronchial space (Fig. 4). A biopsy of the tumor was performed during bronchoscopy and showed that the tumor was composed of epithelial carcinoma that was poorly differentiated, as well as a sarcomatoid component. Positron emission tomography-CT also showed the hypermetabolic status of the lesion and the hilar lymph node, suggesting a malignant process. Surgical procedures were determined based on the evidence presented above. In the surgical field, the main portion of the mass lesion was located in the left main bronchus and left upper lobar bronchus, and a partial portion was located in left lower lobar bronchus. The lesion extended toward the right opposite border of the superior segment of the left lower lobe, so the surgeon performed a left pneumonectomy and mediastinal lymph node dissection. The tumor was 2.5×2 cm and was composed of neuroendocrine carcinoma, adenocarcinoma, squamous cell carcinoma, and sarcoma (Fig. 5). Lymph node metastasis was also reported. The patient did not suffer from any major complications and was put on adjuvant chemotherapy with Genexol and cisplatin.

Discussion

Bronchopulmonary carcinosarcoma is a rare malignancy that presents as a peripheral solid mass or a central endobronchial lesion. The incidence of the tumor is not fully known due to its rarity, although a few studies have reported that a peripheral type of the carcinosarcoma was found in 62% to 85.7% of total bronchopulmonary carcinosarcomas [2].

Although conventional chest radiography remains in use for the initial imaging of diseases of the chest, it provides poor information for screening the tracheobronchial tree. In the evaluation of tracheobronchial disease, chest radiography is inferior to CT in terms of detection, localization, extent, characterization, and overall information [3]. DTS is a new X-ray application that provides multiple high-resolution slice images of human anatomy including the chest and tracheobronchial tree, while providing more information than radiography and lower radiation doses than CT [4,5]. Airway evaluation by DTS has not yet been reported.

DTS is a refinement of conventional geometric tomography that has been known since the 1930s. DTS acquisition lasts 10 seconds and is comprised of 60 low-dose projections using a tube voltage of 100 kVp, a 1:5 dose ratio, and a 0.3-mm additional Cu filter. The detector is fixed in the standard orthogonal posteroanterior position while the X-ray tube undergoes vertical continuous movement from -17.58° to 17.58°. The 60 projection images obtained are used for the reconstruction of approximately 54 coronal images with a nominal thickness of 4-mm without overlap [5]. The recently reported conversion factor of chest tomosynthesis is 0.26 mSy/Gy/cm², and dose-area product is 67.45 uGym² in our case, so the effective dose in our case is 0.18 mSv [6]. The usual effective dose of chest PA is 0.04 mSv, and that of chest CT

is 4 mSv [7]. Thus, the effective dose of DTS is three times more than that of chest X-ray, but 30 times less than that of chest CT scan.

Previous reports on bronchopulmonary carcinosarcoma have investigated its features on imaging or its pathologic findings [8-10]. This case is the first to demonstrate bronchial carcinosarcoma by chest tomosynthesis in the evaluation of an endobronchial lesion that was overlooked on the initial chest radiography in a patient presenting with wheezing. Based on this case, we suggest that endobronchial tumors can be assessed and evaluated by tomosynthesis when there is suspicion of a bronchial problem. Tomosynthesis for the evaluation of airway obstruction can achieve more sensitive detection of endobronchial lesions that may be overlooked on chest radiography, even with low radiation doses compared with CT. This can provide more accurate information than serial follow-up chest radiography for patients with airway obstructive lesions, such as central lung cancer, and can serve as a short-term follow-up modality between relatively long-term CT scans during chemotherapy. The continuous anterior-to-posterior coronal images obtained by DTS can also provide information on the 3-dimensional relationship between the lesion and the bronchial tree, which can give clinicians and surgeons insight into the status of the lesion with low dose radiation.

In conclusion, tomosynthesis can be a modality for the evaluation of airway lesions, providing spatial relationship information with lower radiation doses than ever before.

Conflicts of Interest

Conflict of interest relevant to this article was not reported.

References

- 1. Huwer H, Kalweit G, Straub U, Feindt P, Volkmer I, Gams E. Pulmonary carcinosarcoma: diagnostic problems and determinants of the prognosis. Eur J Cardiothorac Surg. 1996;10:403-7.
- Sokucu SN, Kocaturk C, Urer N, Sonmezoglu Y, Dalar L, Karasulu L, et al. Evaluation of six patients with pulmonary carcinosarcoma with a literature review. ScientificWorldJournal. 2012;2012:167317.
- Chen Q, Goo JM, Seo JB, Chung MJ, Lee YJ, Im JG. Evaluation of tracheobronchial diseases: comparison of different imaging techniques. Korean J Radiol. 2000;1:135-41.
- 4. Bath M, Svalkvist A, von Wrangel A, Rismyhr-Olsson H, Cederblad A. Effective dose to patients from chest examinations

with tomosynthesis. Radiat Prot Dosimetry. 2010;139:153-8.

- Kim EY, Chung MJ, Lee HY, Koh WJ, Jung HN, Lee KS. Pulmonary mycobacterial disease: diagnostic performance of low-dose digital tomosynthesis as compared with chest radiography. Radiology. 2010;257:269-77.
- Vult von Steyern K, Bjorkman-Burtscher IM, Weber L, Hoglund P, Geijer M. Effective dose from chest tomosynthesis in children. Radiat Prot Dosimetry. 2014;158:290-8.
- Vikgren J, Zachrisson S, Svalkvist A, Johnsson AA, Boijsen M, Flinck A, et al. Comparison of chest tomosynthesis and chest radiography for detection of pulmonary nodules: human observer study of clinical cases. Radiology. 2008;249:1034-41.

- 8. Kim KI, Flint JD, Muller NL. Pulmonary carcinosarcoma: radiologic and pathologic findings in three patients. AJR Am J Roentgenol. 1997;169:691-4.
- 9. Yoshino N, Kubokura H, Yamauchi S, Ohaki Y, Koizumi K, Shimizu K. A true pulmonary carcinosarcoma that required

diagnostic differentiation from a pleomorphic adenoma: a case report. Ann Thorac Cardiovasc Surg. 2009;15:42-5.

 Zehani A, Ayadi-Kaddour A, Mlika M, Hamrouni R, Fkih L, Marghli A, et al. Primary pulmonary carcinosarcoma. Tunis Med. 2013;91:287-9.