

IJC International Journal of Cancer

The impact of current treatment modalities on the outcomes of patients with melanoma brain metastases: A systematic review

Mark P. van Opijnen 1, Linda Dirven^{2,3,4}, Ida E.M. Coremans⁴, Martin J.B. Taphoorn^{2,3} and Ellen H.W. Kapiteijn⁵

¹Department of Medical Oncology, Leiden University Medical Center, Leiden, The Netherlands

²Department of Neurology, Leiden University Medical Center, Leiden, The Netherlands

³Department of Neurology, Haaglanden Medical Center, The Hague, The Netherlands

⁴Department of Radiation Oncology, Leiden University Medical Center, The Netherlands

⁵Leiden University Medical Center, Department of Clinical Oncology, Leiden, The Netherlands

Patients with melanoma brain metastases (MBM) still have a very poor prognosis. Several treatment modalities have been investigated in an attempt to improve the management of MBM. This review aimed to evaluate the impact of current treatments for MBM on patient- and tumor-related outcomes, and to provide treatment recommendations for this patient population. A literature search in the databases PubMed, Embase, Web of Science and Cochrane was conducted up to January 8, 2019. Original articles published since 2010 describing patient- and tumor-related outcomes of adult MBM patients treated with clearly defined systemic therapy were included. Information on basic trial demographics, treatment under investigation and outcomes (overall and progression-free survival, local and distant control and toxicity) were extracted. We identified 96 eligible articles, comprising 95 studies. A large variety of treatment options for MBM were investigated, either used alone or as combined modality therapy. Combined modality therapy was investigated in 71% of the studies and resulted in increased survival and better distant/local control than monotherapy, especially with targeted therapy or immunotherapy. However, neurotoxic side-effects also occurred more frequently. Timing appeared to be an important determinant, with the best results when radiotherapy was given before or during systemic therapy. Improved tumor control and prolonged survival can be achieved by combining radiotherapy with immunotherapy or targeted therapy. However, more randomized controlled trials or prospective studies are warranted to generate proper evidence that can be used to change the standard of care for patients with MBM.

Introduction

Melanoma is the most aggressive subtype of skin cancer, comprising <5% of all cases. Nevertheless, morbidity is relatively high with approximately 50 000 deaths annually worldwide, especially due to the occurrence of metastases.¹ After lung and breast cancer, melanoma is the third most common type of cancer likely to metastasize to the brain. An estimated 10–40% of melanoma patients will develop brain metastases.² Prognosis of patients with melanoma brain metastases (MBM) is poor, with an expected overall survival (OS) of only 4 months,^{3–5} depending on factors like mutation status.⁶

Conventional therapy for MBM consists of whole brain radiation therapy (WBRT) for multiple metastases and stereotactic radiosurgery (SRS) or radiotherapy (SRT) for limited

Additional Supporting Information may be found in the online version of this article.

Key words: brain metastases, melanoma, treatment, outcome

Abbreviations: ACT: adoptive cell therapy; anti-PD1: anti-programmed cell death protein 1; BRAFi: B-Raf inhibitor; DC: distant control; IPI: ipilimumab; LC: local control; MBM: melanoma brain metastases; MEKi: MEK inhibitor; OS: overall survival; PFS: progression-free survival; RT: radiotherapy; SRS: stereotactic radiosurgery; SRT: stereotactic radiotherapy; TMZ: temozolomide; WBRT: whole brain radiation therapy **Conflict of interest:** E.H.W.K. reports research funding from BMS and advisory board fees from Roche, Novartis, Bristol-Meyers Squibb, Pierre Fabre and Merck, outside the submitted work. All other authors declare that there is no conflict of interest.

This is an open access article under the terms of the Creative Commons Attribution License, which permits use, distribution and reproduction in any medium, provided the original work is properly cited.

DOI: 10.1002/ijc.32696

History: Received 16 Jul 2019; Accepted 11 Sep 2019; Online 3 Oct 2019

Correspondence to: Ellen H.W. Kapiteijn, Leiden University Medical Center, Department of Clinical Oncology, PO BOX 9600, 2300 RC Leiden, the Netherlands, Tel.: +31-71-526-6760, Fax: +31-71-526-3486, E-mail: h.w.kapiteijn@lumc.nl

Int. J. Cancer: 146, 1479–1489 (2020) © 2019 The Authors. International Journal of Cancer published by John Wiley & Sons Ltd on behalf of UICC

numbers of metastases. Despite these treatments, outcomes remain poor and the disease burden high. New therapies that could improve patient outcomes are therefore warranted.

The role of conventional chemotherapy and radiation is limited and even comparable to supportive care only in terms of progression-free survival (PFS).⁷ Since the last decade, several new systemic drugs have been introduced, such as immunotherapy with checkpoint inhibitors like anti-cytotoxic T-lymphocyte-associated protein 4 (ipilimumab [IPI]),^{8,9} antiprogrammed cell death protein 1 (anti-PD1) (nivolumab and pembrolizumab)^{10,11} or a combination,¹² and targeted therapy (BRAF, MEK inhibitors [BRAFi, MEKi]).^{13–16} These therapies can be combined with RT. Currently, the precise impact of available treatment modalities for MBM on tumor- and patient-related outcomes is unknown, as well as the impact of the timing of therapy (i.e., treatment can be given as neoadjuvant, adjuvant or concurrent with other treatment modalities).

This systematic review aimed to describe the impact of current treatment modalities on tumor- and patient-related outcomes of patients with MBM. Given the lack of up to date guidelines on how to treat MBM patients, particularly with the introduction of new therapies, we provide recommendations for the treatment of MBM.

Methods

Search strategy

A literature search in the databases PubMed, Embase, Web of Science and Cochrane Library was conducted up to January 8, 2019, using a combination of search terms and synonyms for "melanoma," brain metastases" and "systemic therapy" (Supplemental S1 for the PubMed search strategy).

All identified abstracts were screened independently by two reviewers (M.P.v.O. and L.D.), and full-texts of potentially relevant articles were evaluated according to predefined in- and exclusion criteria (Supplemental S2). Reference lists of relevant articles were screened for additional eligible articles. Disagreements were resolved in consensus. Preferred Reporting Items for Systematic Reviews and Meta-Analyses guidelines were followed.¹⁷

Data extraction

For each eligible article, information on study design, population characteristics, previously received treatment for MBM, treatment under investigation and outcomes (OS and PFS, local and distant control [LC and DC] and/or toxicity) were extracted. The results are summarized per treatment modality.

Statistics

Weighted medians or percentages for different outcomes were calculated based on the number of patients included in each study.

Results

Search results

The search strategy resulted in 1,172 unique abstracts. Of these, 148 abstracts were selected for full-text screening of which 96, comprising 95 studies, were classified eligible according to our predefined criteria. See Figure 1 for an overview of the selection process.

Study characteristics

Most included studies (79/95, 83%) had a retrospective study design, and the majority (71/95, 75%) was published in 2015 or later. The median number of MBM patients in the studies was 72 (range 10–3,219). Most commonly described treatments were chemotherapy (16/95, 17%), targeted therapy (45/95, 47%) and immunotherapy (60/95, 63%), either or not combined. Of the studies that included targeted therapy or checkpoint inhibitors, vemurafenib (16/45, 36%) and IPI (37/60, 62%) were mostly involved. Radiotherapy (SRS and/or WBRT) as (part of) treatment was investigated in 57/95 (60%) studies.

The most commonly described outcome was OS. Other outcomes that were reported were control rate (44/95, 46%) including LC (=no increase in volume of the treated lesions) and DC (=freedom from development of new active disease apart from the treated lesions), PFS (36/95, 38%) and diseaseand/or drug-related toxicity (47/95, 49%). See Supplemental S3 for a description of the study characteristics and outcomes of each study.

Outcomes

Overall survival

Median OS varies considerably between different treatment modalities, whether given as monotherapy or combined with other modalities, and is significantly shortened in symptomatic patients¹⁸ and those with higher number of lesions.^{19,20} The OS improved significantly in recent years, particularly with the introduction of targeted and immunotherapy (Figs. 2*a* and 2*b*).^{21,22} For some studies, results on OS could not be reported as no subgroup analyses were presented.^{18–20,23–26}

The weighted median OS for monotherapy chemotherapy was 5.6 months,^{27–32} while the addition of WBRT or SRS resulted in prolonged survival, 8.2^{33,34} and 11³⁵ months, respectively, and a 24-month OS rate of 15%. Similarly, median OS of 8.5 months was found for combined adoptive cell therapy (ACT) with chemotherapy followed by the infusion of autologous tumor-infiltrating lymphocytes.³⁶

Weighted median OS with immunotherapy alone was similar to treatment with chemoradiation, that is, 9.0 months,^{30,37-45} with weighted 12- and 24-month OS rates of 22.5%^{44,45} and 21.3%.⁴⁵ The addition of surgery was not effective in terms of OS: median OS of only 7 months.⁴⁶ Combining IPI with

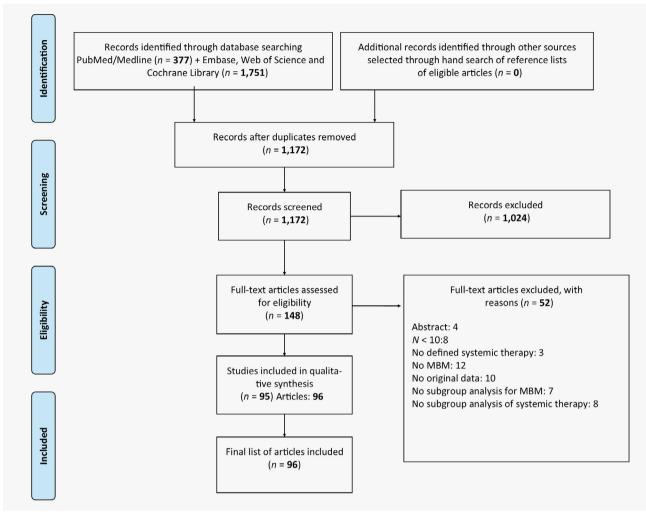

Figure 1. Schematic breakdown of literature search results. Abbreviation: MBM, melanoma brain metastases. [Color figure can be viewed at wileyonlinelibrary.com]

nitrosourea, or another immunotherapy (anti-CLA-4), did improve median OS to 13.147,48 and 14.138 months, but the combination of immunotherapy with SRS is most effective, with a weighted median OS of 17.4 months.35,49-65 Weighted 12- and 24-month survival rates were 52.8%^{49,51,52,57,58,63,66-71} and 40.7%^{56,57,63,67,68} with combined immunotherapy and SRS, and 12-month OS rate was 81.5% for combined IPI and nivolumab.⁷² However, the combination with WBRT resulted in median OS of only $7.4^{54,62,73,74}$ and with combined SRS/WBRT in a median OS of 10.175,76 months, with a 12-month OS rate of 15.4%⁷³ for combined WBRT+IPI. Timing of RT impacts OS, with higher median OS when RT was given before or during IPI compared to RT given after IPI.51,56,59,62,75 Also, the type of immunotherapy given has impact: SRS combined with an anti-PD1 drug resulted in better survival outcomes than combined with an anti-CTLA-4 drug.^{38,49,50,58,67}

Survival outcomes for targeted therapy are comparable to those of immunotherapy, with a weighted median OS of 7.6 months,^{30,38,77-87} and a 12-month OS rate of 56.8%.^{83,87,88}

Results on the impact of the presence of specific mutations on the effectiveness of targeted therapy are conflicting.^{53,84} Combining targeted therapy with SRS resulted in similar outcomes as the combination of dabrafenib with trametinib: weighted median OS of 11.7^{35,50,89-93} versus 11.5^{81,94,95} months, and 12-month OS rates of 38.7%^{67,89,91-93,96,97} versus 48.4%,⁹⁴ respectively. The 24-month OS rate for targeted therapy with SRS was 15.2%.^{91,93} Again, median OS was worse in patients also treated with WBRT, 4.6 months.⁹⁸ With respect to timing, SRS before BRAFi resulted in significantly prolonged survival compared to SRS after BRAFi or concurrently to SRS.⁹¹ Lastly, combining targeted therapy (BRAFi/MEKi) with immunotherapy resulted in a weighted median OS of 13.9 months,^{30,38} and the combination with SRS in a 12-month OS rate of 75%.⁶⁷

Progression-free survival

Treatment with temozolomide (TMZ) chemotherapy alone resulted in PFS of 1.9 months,²⁸ which improved to 4.7 months if combined with WBRT.³³ The 6- and 12-month

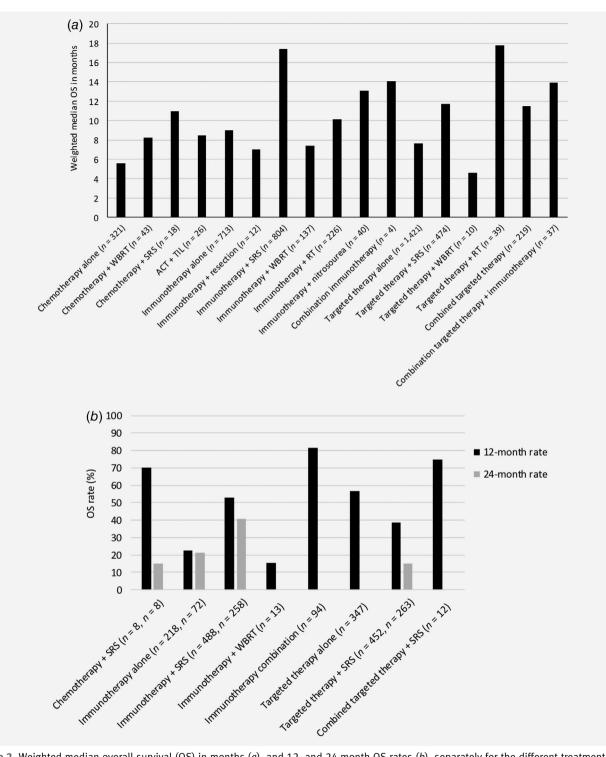

Figure 2. Weighted median overall survival (OS) in months (*a*), and 12- and 24-month OS rates (*b*), separately for the different treatment strategies.

PFS rates were 20% and 5% for combined chemotherapy with SRS, respectively (Fig. 3). 67

Treatment with immunotherapy monotherapy resulted in weighted median PFS of 3.1 months,^{39,41,43–45,99} and weighted

6-month and 12-month PFS rates of 22%^{41,44,67} and 21%,^{44,67} respectively. Patients who received previous treatment for their MBM had better median PFS (5.0 *vs.* 1.2 months) compared to previously untreated patients.⁹⁹ Combined treatment

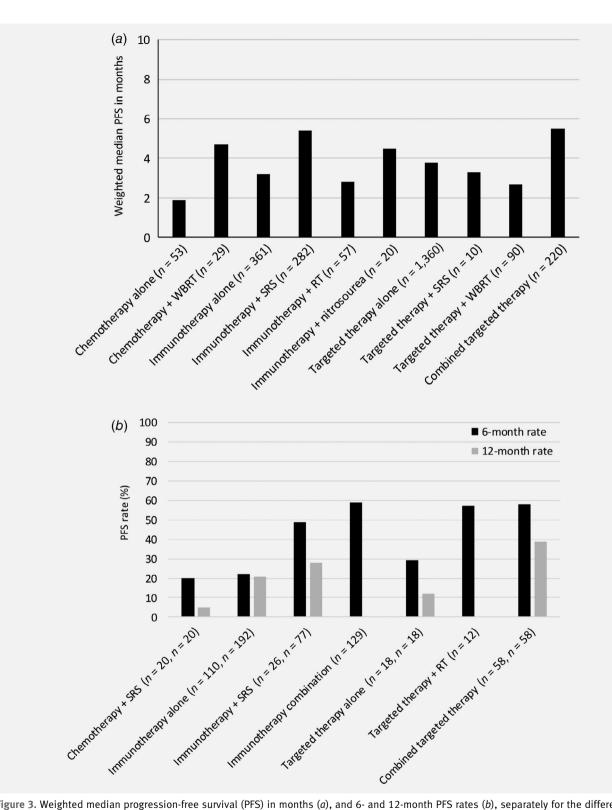

Figure 3. Weighted median progression-free survival (PFS) in months (*a*), and 6- and 12-month PFS rates (*b*), separately for the different treatment strategies.

Int. J. Cancer: 146, 1479–1489 (2020) © 2019 The Authors. International Journal of Cancer published by John Wiley & Sons Ltd on behalf of UICC

slightly improved PFS results. Immunotherapy with SRS or RT resulted in a weighted median PFS of 5.4^{55,57-59,61,100} and 2.8⁷⁵ months, respectively. The median immune-related PFS for combined immunotherapy with nitrosourea (i.e., IPI + fotemustine) was 4.5 months.^{47,74} Results regarding the optimal timing of combined immunotherapy and RT differed between studies, but the weighted median PFS was 9.2 months if SRS was given before or during immunotherapy *versus* 4.2 months when SRS was given nonconcurrently.^{43,57,59,75} Finally, combining immunotherapies (i.e., IPI and nivolumab) resulted in high 6-month intra- and extracranial PFS rates (64.2% and 75.9%, respectively).⁷²

The weighted median PFS for patients treated with targeted monotherapy was 3.8 months,^{77–85,87,101} which is similar to treatment with immunotherapy alone, but could be increased to 5.5 months by combining BRAFi+MEKi.^{81,94,95} Patients with a specific BRAF mutation (Val600Lys) who received previous local treatment and were treated with dabrafenib had a similar median PFS as chemotherapy alone (1.9 months⁸⁴), but was higher with a Val600Glu mutation and treatment with dabrafenib plus trametinib (7.2 months⁹⁴). Initiating targeted therapy (mitogen-activated protein kinase inhibitor) after the occurrence of MBM is more effective in preventing progression of metastases when compared to targeted treatment that was already initiated prior to the occurrence of MBM, 7.1 versus 2.1 months, respectively.87 Previous treatment for MBM did not change PFS in patients treated with targeted therapy.⁸⁵ Combination of targeted therapy with WBRT or SRT resulted in weighted median PFS of 3.3⁹⁸ and 2.7⁹² months, respectively, or 6-month freedomfrom-new-MBM rate of 57%.¹⁰² The 6- and 12-month PFS rates for patients treated with SRS plus targeted therapy (BRAFi) was 29% and 12%, respectively, which increased to 58% and 39% when BRAFi was combined with another targeted therapy (i.e., MEKi) as addition to SRS.⁶⁷ In BRAFmutated patients, combined SRS + BRAFi resulted in a median PFS of 3.9 versus 1.7 months in those without a mutation (p = 0.02).⁹²

Control rate

Mean 6- and 12-month LC rates were similar when RT combined with either immunotherapy $(79\%^{49,70,103}$ and $85.4\%,^{49,66,69,71}$ respectively) or targeted therapy $(86.3\%^{89,102}$ and $82.4\%,^{66,89,93,96,97}$ respectively) (Fig. 4a). MBM response rate was 22% with pembrolizumab only.¹⁰⁴ However, when immunotherapy (pembrolizumab or IPI) was combined with SRS, LC rates were higher, ranging between 68% and $94.8\%.^{55,58,63,105}$ Of note, tumor control with combined therapy was lower in hemorrhagic *versus* nonhemorrhagic metastases (43% *v*. 83%, respectively⁶⁸). Although not significant, local failure was lower when SRS was given concurrently with IPI *versus* noncurrent administration, 10% *versus* 19%.⁵² The overall response rate for vemurafenib monotherapy, defined as combined intra- and extracranial

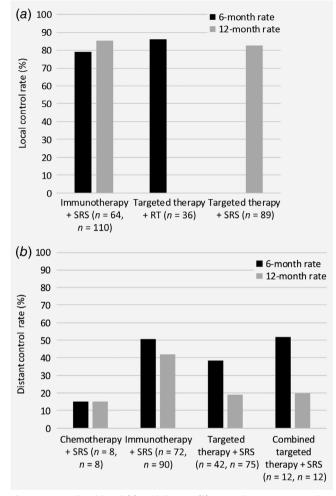

Figure 4. Weighted local (*a*) and distant (*b*) control rates, separately for the different treatment strategies.

response, was reached in 10/24 (42%) patients in an openlabel Phase I trial.⁷⁹ Targeted therapy with or without SRS resulted in a control rate of 92.5% in another study.⁹² Mean intracranial control rate was 37.8% and 55.8% for treatment with immunotherapy^{40,41,43} or targeted therapy^{81,88,106} alone, which increased to 52.5% when nivolumab and IPI were combined.^{41,72} and to 56.8% when dabrafenib and trametinib were combined.^{81,94} Combined SRS with immunotherapy resulted in intracranial disease response after a median of 5.4 months,⁵¹ and was higher when IPI was administered before RT instead of after (40% v. 16.7%), although this was not statistically significant.⁶² If SRS is given after IPI, significantly prolonged intracranial control rates are reached when this is done within 5.5 months: 8.4 versus 3.6 months.¹⁰⁷

Only one small study evaluated the DC rates (Fig. 4*b*) in MBM patients for chemotherapy combined with SRS, showing 6- and 12-month rates of 15% and 5%, respectively.⁶⁷ The overall DC rate was 34.2% with immunotherapy alone,⁴² and intracranial response rates ranged between 18.8% and 24%.⁴¹

DC rates increased when immunotherapy was combined with RT, with mean 6- and 12-month DC rates of 50.7%^{49,67} and 42%,49,66,67 respectively. One small study even found a 24-month DC rate of 95.4% after combined treatment of SRS with immunotherapy.⁵⁷ Similarly, intracranial response rate was 48.6% when IPI and nivolumab were combined.⁴¹ DC rates were lower for the combination of targeted therapy with RT, that is, mean 6- and 12-month DC rates of 38.6%^{67,89} and 18.9%. 66,67,89,96 Nevertheless, combining BRAFi + MEKi and SRS resulted in higher 6- and 12-month DC rates, 52% and 20%, respectively,⁶⁷ or intracranial response rates between 44% and 65% after a median of 8.5 months follow-up.94 The 12-month distant failure rate could be significantly reduced for BRAF-mutated patients treated with BRAFi, from 95% to 68%.²⁶ Control rate can also be expressed in the number of new MBM while under treatment. One study found a significantly higher percentage of patients with new MBM under BRAFi treatment compared to the control group without BRAFi (60% vs. 15%, respectively); however, mean size of new lesions was smaller.¹⁰⁸ The occurrence of new MBM appears to depend on the timing of treatment with vemurafenib: BRAF-mutated patients without MBM who were treated with vemurafenib had a significantly decreased chance of developing MBM (incidence ratio = 0.51) when compared to patients who did not receive upfront vemurafenib.¹⁰⁹

Toxicity

Treatment with chemotherapy obviously resulted in significantly more toxicity when compared to best supportive care alone,³¹ with moderate to severe toxicity in up to 30% of patients.^{28,31} Grade 4 toxicities were uncommon (<2%).²⁸ Grade 3 toxicity ranged from 3.4% for fatigue, neutropenia and lymphedema to 13.8% for thrombocytopenia when TMZ was combined with WBRT.³³ Hemorrhage occurred in 5.9% of patients treated with combined chemotherapy and ACT.³⁶

Mild to moderate toxicity was common with immunotherapy alone,45,110 but Grade 3/4 toxicity was relatively low (weighted mean percentage of 8.4%).41,44,104 Although two studies showed that the combination of immunotherapy, IPI^{55,111} or anti-PD1,⁵⁵ with RT resulted in significantly more brain toxicity than RT alone, the overall risk of Grade 3/4 toxicities was similar to that of immunotherapy alone, i.e. weighted mean of 8.1%. ^{51,64,68,69,73–75,112,113} However, combining immunotherapy with nitrosourea resulted in a treatment-related Grade 3/4 toxicity of 55%.47 Similarly, combining immunotherapies resulted in significant Grade 3/4 toxicity: weighted mean of 54.7%.41,72 Radiation necrosis was observed in 30.4% of patients treated with pembrolizumab in one small study³⁹ and in an average of 13.8% of patients receiving immunotherapy combined with RT,^{55,58,59,61,71,100} and 11.6% of lesions.^{63,65} Similarly, intracranial hemorrhage was observed in 23.3% of patients receiving combined treatment^{55,70,71} and intratumoral hemorrhage in all patients in one small study.⁷³

Patients treated with targeted therapy alone experience Grade 3/4 toxicity more often than with immunotherapy alone, that is, an average of 37.2% of patients,^{78,82,84,85} with skin lesions/rash being most common.⁸³ The combination of targeted therapies (dabrafenib and trametinib) resulted in increased Grade 3/4 toxicity (48%).⁹⁴ Combining vandetanib with WBRT resulted in Grade 3/4 toxicity rate of 50%, which was similar to WBRT with placebo.⁹⁸ The average hemorrhage rate was similar when treated with targeted therapy alone or when combined with RT (11.2%^{84,96} vs. 12.7%^{91–93,97}). Radiation necrosis occurred in an average of 16% of patients.^{97,102}

Discussion

In an attempt to improve the survival of MBM patients, several new systemic therapies have been introduced in the last decade, including targeted therapy and immunotherapy. This review showed that these new treatment modalities have been administered as monotherapy, but also in combination with conventional treatment modalities such as chemotherapy and RT. Not only the type of treatment was found to have an impact on treatment outcomes, also the timing of drug administration appears important. It should be noted that survival is not only determined by the presence and treatment of MBM, but also by the status of extracranial disease. A major limitation is that most studies included in this review are retrospective studies and that studies vary considerably in terms of the included patient population (e.g., performance status and extent of intra- and extracranial disease) and type of treatment used for these patients (e.g., previously SRT was only used for patients with a limited number of MBM and nowadays SRT is also used for patients with >10 MBM with limited total metastatic volume), hampering the conclusions that can be drawn. Nevertheless, we will provide recommendations for the treatment of MBM patients based on the available literature. These recommendations can be updated if better studies are published. It is important that the impact of treatment on all outcomes is considered. Although tumorrelated outcomes such as LC rate may be important to evaluate treatment effectiveness, this outcome may be less important for a patient. For example, the tumor may respond well, but if a patient is experiencing considerable treatment toxicity, this treatment may be less meaningful for that patient.

Treatment with immuno- and targeted therapy are preferred over treatment with chemotherapy alone as they improve both OS and PFS, particularly in combination with RT. A drawback is that significantly more radiation necrosis and Grade 3/4 toxicities were observed for combined treatment. However, it is difficult to discriminate between diseaseand drug-related toxicities. It is important to consider the timing of administrating the different treatment modalities. RT delivered before or during immune- or targeted therapy seems to result in longest OS^{51,56,59,62,75,91} and PFS.^{43,57,59,75}

Although the results of the included studies are variable and, in some cases, contradictory, the general consensus seems to be that combined treatment of RT with immune or targeted therapy resulted in the highest control rates. Particularly the combination with BRAFi and MEKi seems valuable, which was also correlated with higher OS and PFS.⁶⁷ Despite the fact that the safety of combining RT and targeted therapy has been established in several studies, 92,114 concerns have been raised with respect to possible increased toxicity, particularly with BRAF-inhibitors.¹¹⁵ Further studies addressing the toxicity of this combined treatment are therefore warranted, including assessment of the impact on radiation necrosis, cognition and HRQoL.¹¹⁶ The combination of RT and immunotherapy, however, has not only proven to be efficacious, but also safe in terms of neurotoxicity.^{61,103,113,117-119} Another issue is that targeted treatment with BRAFi and MEKi may result in resistance after long-term use, suggesting that the best long-term responses can be achieved by using immunotherapy after rapid tumor reduction with BRAFi/MEKi. The highest level of evidence for treatment of asymptomatic and untreated MBM patients with immunotherapy is provided by Long et al. and Tawbi et al., two relatively large (randomized) Phase II trials, showing that the combination of IPI and nivolumab resulted in relatively high intracranial control rates.41,72 Recently, a randomized Phase II

trial comparing IPI and nivolumab with concurrent intracranial SRT *versus* IPI and nivolumab alone in patients with asymptomatic, untreated MBM has opened for recruitment.¹²⁰ Results of this trial will contribute to further improvement of treatment recommendations for this patient population.

To conclude, MBM patients seem to benefit most from treatment with targeted and immunotherapy, preferably combined with RT to create a synergistic effect, although toxicity may be increased with this strategy. Nevertheless, based on the available data, it is difficult to recommend one specific treatment for MBM patients. The exact treatment should therefore be based on the characteristics of individual patients (e.g., genetic profile and other tumor- and patient-related characteristics), as well as their treatment preference. In order to achieve further improvements in the treatment of patients with MBM, it is essential to study the novel immunotherapies and targeted therapies, whether or not combined with RT (particularly SRS), in more (randomized controlled) trials to create more evidence-based guidance. Finally, future research may emerge new targets for treatment which can also contribute to more patient-specific treatments that can subsequently improve outcomes.

References

- Ferlay J, Shin HR, Bray F, et al. Estimates of worldwide burden of cancer in 2008: GLOBOCAN 2008. *Int J Cancer* 2010;127: 2893–917.
- Bafaloukos D, Gogas H. The treatment of brain metastases in melanoma patients. *Cancer Treat Rev* 2004;30:515–20.
- Fife KM, Colman MH, Stevens GN, et al. Determinants of outcome in melanoma patients with cerebral metastases. J Clin Oncol 2004;22: 1293–300.
- Raizer JJ, Hwu WJ, Panageas KS, et al. Brain and leptomeningeal metastases from cutaneous melanoma: survival outcomes based on clinical features. *Neuro Oncologia* 2008;10:199–207.
- Sampson JH, Carter JH Jr, Friedman AH, et al. Demographics, prognosis, and therapy in 702 patients with brain metastases from malignant melanoma. J Neurosurg 1998;88:11–20.
- Li Y, Umbach DM, Li L. Putative genomic characteristics of BRAF V600K versus V600E cutaneous melanoma. *Melanoma Res* 2017;27:527–35.
- Goyal S, Silk AW, Tian S, et al. Clinical management of multiple melanoma brain metastases: a systematic review. JAMA Oncol 2015;1:668–76.
- Hodi FS, O'Day SJ, McDermott DF, et al. Improved survival with ipilimumab in patients with metastatic melanoma. N Engl J Med 2010; 363:711–23.
- Robert C, Thomas L, Bondarenko I, et al. Ipilimumab plus dacarbazine for previously untreated metastatic melanoma. N Engl J Med 2011;364:2517–26.
- Robert C, Schachter J, Long GV, et al. Pembrolizumab versus ipilimumab in advanced melanoma. N Engl J Med 2015;372:2521–32.
- 11. Robert C, Long GV, Brady B, et al. Nivolumab in previously untreated melanoma

without BRAF mutation. *N Engl J Med* 2015; 372:320–30.

- Wolchok JD, Chiarion-Sileni V, Gonzalez R, et al. Overall survival with combined nivolumab and ipilimumab in advanced melanoma. N Engl J Med 2017;377:1345–56.
- Chapman PB, Hauschild A, Robert C, et al. Improved survival with vemurafenib in melanoma with BRAF V600E mutation. N Engl J Med 2011;364:2507–16.
- Larkin J, Ascierto PA, Dreno B, et al. Combined vemurafenib and cobimetinib in BRAF-mutated melanoma. N Engl J Med 2014;371:1867–76.
- Long GV, Flaherty KT, Stroyakovskiy D, et al. Dabrafenib plus trametinib versus dabrafenib monotherapy in patients with metastatic BRAF V600E/K-mutant melanoma: long-term survival and safety analysis of a phase 3 study. Ann Oncol 2017;28:1631–9.
- Dummer R, Ascierto PA, Gogas HJ, et al. Overall survival in patients with BRAF-mutant melanoma receiving encorafenib plus binimetinib versus vemurafenib or encorafenib (COLUMBUS): a multicentre, open-label, randomised phase 3 trial. *Lancet Oncol* 2018;19:1315–27.
- Moher D, Liberati A, Tetzlaff J, et al. Preferred reporting items for systematic reviews and metaanalyses: the PRISMA statement. J Clin Epidemiol 2009;62:1006–12.
- Tio M, Wang X, Carlino MS, et al. Survival and prognostic factors for patients with melanoma brain metastases in the era of modern systemic therapy. *Pigment Cell Melanoma Res* 2018;31: 509–15.
- Bordia R, Zhong H, Lee J, et al. Melanoma brain metastases: correlation of imaging features with genomic markers and patient survival. *J Neurooncol* 2017;131:341–8.

- Vosoughi E, Lee JM, Miller JR, et al. Survival and clinical outcomes of patients with melanoma brain metastasis in the era of checkpoint inhibitors and targeted therapies. *BMC Cancer* 2018; 18:490–6.
- Sloot S, Chen YA, Zhao XH, et al. Improved survival of patients with melanoma brain metastases in the era of targeted BRAF and immune checkpoint therapies. *Cancer* 2018;124:297–305.
- Iorgulescu JB, Harary M, Zogg CK, et al. Improved risk-adjusted survival for melanoma brain metastases in the era of checkpoint blockade immunotherapies: results from a national cohort. *Cancer Immunol Res* 2018:6:1039–45.
- Fang P, Boehling NS, Koay EJ, et al. Melanoma brain metastases harboring BRAF (V600K) or NRAS mutations are associated with an increased local failure rate following conventional therapy. J Neurooncol 2018;137:67–75.
- 24. Vecchio S, Spagnolo F, Merlo DF, et al. The treatment of melanoma brain metastases before the advent of targeted therapies: associations between therapeutic choice, clinical symptoms and outcome with survival. *Melanoma Res* 2014; 24:61–7.
- Wilkins A, Furness A, Corbett RW, et al. The melanoma-specific graded prognostic assessment does not adequately discriminate prognosis in a modern population with brain metastases from malignant melanoma. *Br J Cancer* 2015;113: 1275–81.
- Kotecha R, Miller JA, Venur VA, et al. Melanoma brain metastasis: the impact of stereotactic radiosurgery, BRAF mutational status, and targeted and/or immune-based therapies on treatment outcome. J Neurosurg 2018;129:50–9.
- 27. Staudt M, Lasithiotakis K, Leiter U, et al. Determinants of survival in patients with brain

metastases from cutaneous melanoma. Br J Cancer 2010;102:1213-8.

- Siena S, Crino L, Danova M, et al. Dose-dense temozolomide regimen for the treatment of brain metastases from melanoma, breast cancer, or lung cancer not amenable to surgery or radiosurgery: a multicenter phase II study. *Ann Oncol* 2010;21:655–61.
- Davies MA, Liu P, McIntyre S, et al. Prognostic factors for survival in melanoma patients with brain metastases. *Cancer* 2011;117:1687–96.
- Mangana J, Cheng PF, Kaufmann C, et al. Multicenter, real-life experience with checkpoint inhibitors and targeted therapy agents in advanced melanoma patients in Switzerland. *Melanoma Res* 2017;27:358–68.
- Hofmann MA, Hauschild A, Mohr P, et al. Prospective evaluation of supportive care with or without CVD chemotherapy as a second-line treatment in advanced melanoma by patient's choice: a multicentre dermatologic cooperative oncology group trial. *Melanoma Res* 2011;21: 516–23.
- Ostheimer C, Bormann C, Fiedler E, et al. Malignant melanoma brain metastases: treatment results and prognostic factors—a single-center retrospective study. Int J Oncol 2015;46:2439–48.
- Devito N, Yu M, Chen R, et al. Retrospective study of patients with brain metastases from melanoma receiving concurrent whole-brain radiation and temozolomide. *Anticancer Res* 2011;31:4537–43.
- Szyszka-Charewicz B. The effectiveness of brain metastases radiotherapy in patients with melanoma. Nowotwory 2016;66:367–74.
- Amaral T, Tampouri I, Eigentler T, et al. Immunotherapy plus surgery/radiosurgery is associated with favorable survival in patients with melanoma brain metastasis. *Immunotherapy* 2019;11: 297–309.
- Hong JJ, Rosenberg SA, Dudley ME, et al. Successful treatment of melanoma brain metastases with adoptive cell therapy. *Clin Cancer Res* 2010; 16:4892–8.
- Du Four S, Janssen Y, Michotte A, et al. Focal radiation necrosis of the brain in patients with melanoma brain metastases treated with pembrolizumab. *Cancer Med* 2018;7:4870–9.
- Gaudy-Marqueste C, Dussouil AS, Carron R, et al. Survival of melanoma patients treated with targeted therapy and immunotherapy after systematic upfront control of brain metastases by radiosurgery. *Eur J Cancer* 2017;84:44–54.
- Kluger HM, Chiang V, Mahajan A, et al. Longterm survival of patients with melanoma with active brain metastases treated with pembrolizumab on a phase II trial. *J Clin Oncol* 2019;37:52–60.
- Ladwa R, Atkinson V. The changing paradigm of management in melanoma brain metastases. *Asia Pac J Clin Oncol* 2018;14:453–8.
- Long GV, Atkinson V, Lo S, et al. Combination nivolumab and ipilimumab or nivolumab alone in melanoma brain metastases: a multicentre randomised phase 2 study. *Lancet Oncol* 2018; 19:672–81.
- Milsch L, Gesierich A, Kreft S, et al. Patterns of disease control and survival in patients with melanoma brain metastases undergoing immunecheckpoint blockade. *Eur J Cancer* 2018;99: 58–65.

- Parakh S, Park JJ, Mendis S, et al. Efficacy of anti-PD-1 therapy in patients with melanoma brain metastases. Br J Cancer 2017;116:1558–63.
- Queirolo P, Spagnolo F, Ascierto PA, et al. Efficacy and safety of ipilimumab in patients with advanced melanoma and brain metastases. *J Neurooncol* 2014;118:109–16.
- Margolin K, Ernstoff MS, Hamid O, et al. Ipilimumab in patients with melanoma and brain metastases: an open-label phase 2 trial. *Lancet Oncol* 2012;13:459–65.
- Jones PS, Cahill DP, Brastianos PK, et al. Ipilimumab and craniotomy in patients with melanoma and brain metastases: a case series. *Neurosurg Focus* 2015;38:E5.
- Di Giacomo AM, Ascierto PA, Pilla L, et al. Ipilimumab and fotemustine in patients with advanced melanoma (NIBIT-M1): an open-label, single-arm phase 2 trial. *Lancet Oncol* 2012;13: 879–86.
- Di Giacomo AM, Ascierto PA, Queirolo P, et al. Three-year follow-up of advanced melanoma patients who received ipilimumab plus fotemustine in the Italian network for tumor biotherapy (NIBIT)-M1 phase II study. *Ann Oncol* 2015;26:798–803.
- Ahmed KA, Stallworth DG, Kim Y, et al. Clinical outcomes of melanoma brain metastases treated with stereotactic radiation and anti-PD-1 therapy. *Ann Oncol* 2016;27:434–41.
- Choong ES, Lo S, Drummond M, et al. Survival of patients with melanoma brain metastasis treated with stereotactic radiosurgery and active systemic drug therapies. *Eur J Cancer* 2017;75: 169–78.
- Cohen-Inbar O, Shih HH, Xu Z, et al. The effect of timing of stereotactic radiosurgery treatment of melanoma brain metastases treated with ipilimumab. J Neurosurg 2017;127:1007–14.
- Diao K, Bian SX, Routman DM, et al. Combination ipilimumab and radiosurgery for brain metastases: tumor, edema, and adverse radiation effects. J Neurosurg 2018;129:1397–406.
- Fang P, Jiang W, Allen P, et al. Radiation necrosis with stereotactic radiosurgery combined with CTLA-4 blockade and PD-1 inhibition for treatment of intracranial disease in metastatic melanoma. *J Neurooncol* 2017;133: 595–602.
- Gabani P, Fischer-Valuck BW, Johanns TM, et al. Stereotactic radiosurgery and immunotherapy in melanoma brain metastases: patterns of care and treatment outcomes. *Radiother Oncol* 2018;128:266–73.
- Kaidar-Person O, Zagar TM, Deal A, et al. The incidence of radiation necrosis following stereotactic radiotherapy for melanoma brain metastases: the potential impact of immunotherapy. *Anticancer Drugs* 2017;28:669–75.
- Knisely JP, Yu JB, Flanigan J, et al. Radiosurgery for melanoma brain metastases in the ipilimumab era and the possibility of longer survival. J Neurosurg 2012;117:227–33.
- Murphy B, Walker J, Bassale S, et al. Concurrent radiosurgery and immune checkpoint inhibition: improving regional intracranial control for patients with metastatic melanoma. *Am J Clin Oncol* 2019;42:253–7.
- Nardin C, Mateus C, Texier M, et al. Tolerance and outcomes of stereotactic radiosurgery combined with anti-programmed cell death-1

(pembrolizumab) for melanoma brain metastases. *Melanoma Res* 2018;28:111–9.

- Olson AC, Thomas S, Qin R, et al. Outcomes and toxicity of stereotactic radiosurgery for melanoma brain metastases in patients receiving ipilimumab. *Melanoma Manag* 2016;3:177–86.
- Qian JM, Yu JB, Kluger HM, et al. Timing and type of immune checkpoint therapy affect the early radiographic response of melanoma brain metastases to stereotactic radiosurgery. *Cancer* 2016;122:3051–8.
- Rahman R, Cortes A, Niemierko A, et al. The impact of timing of immunotherapy with cranial irradiation in melanoma patients with brain metastases: intracranial progression, survival and toxicity. J Neurooncol 2018;138:299–306.
- Silk AW, Bassetti MF, West BT, et al. Ipilimumab and radiation therapy for melanoma brain metastases. *Cancer Med* 2013;2:899–906.
- 63. Skrepnik T, Sundararajan S, Cui H, et al. Improved time to disease progression in the brain in patients with melanoma brain metastases treated with concurrent delivery of radiosurgery and ipilimumab. Oncoimmunology 2017;6: e1283461.
- Tazi K, Hathaway A, Chiuzan C, et al. Survival of melanoma patients with brain metastases treated with ipilimumab and stereotactic radiosurgery. *Cancer Med* 2015;4:1–6.
- 65. Yusuf MB, Amsbaugh MJ, Burton E, et al. Peri-SRS administration of immune checkpoint therapy for melanoma metastatic to the brain: investigating efficacy and the effects of relative treatment timing on lesion response. *World Neurosurg* 2017;100:632–40.
- 66. Acharya S, Mahmood M, Mullen D, et al. Distant intracranial failure in melanoma brain metastases treated with stereotactic radiosurgery in the era of immunotherapy and targeted agents. Adv Radiat Oncol 2017;2:572–80.
- 67. Ahmed KA, Abuodeh YA, Echevarria MI, et al. Clinical outcomes of melanoma brain metastases treated with stereotactic radiosurgery and anti-PD-1 therapy, anti-CTLA-4 therapy, BRAF/MEK inhibitors, BRAF inhibitor, or conventional chemotherapy. Ann Oncol 2016;27:2288–94.
- Bauer-Nilsen K, Trifiletti DM, Chatrath A, et al. Stereotactic radiosurgery for brain metastases from malignant melanoma and the impact of hemorrhagic metastases. *J Neurooncol* 2018; 140:83–8.
- Kiess AP, Wolchok JD, Barker CA, et al. Stereotactic radiosurgery for melanoma brain metastases in patients receiving ipilimumab: safety profile and efficacy of combined treatment. Int J Radiat Oncol Biol Phys 2015;92:368–75.
- Mathew M, Tam M, Ott PA, et al. Ipilimumab in melanoma with limited brain metastases treated with stereotactic radiosurgery. *Melanoma Res* 2013;23:191–5.
- Patel KR, Shoukat S, Oliver DE, et al. Ipilimumab and stereotactic radiosurgery versus stereotactic radiosurgery alone for newly diagnosed melanoma brain metastases. *Am J Clin Oncol* 2017;40:444–50.
- Tawbi HA, Forsyth PA, Algazi A, et al. Combined nivolumab and ipilimumab in melanoma metastatic to the brain. *N Engl J Med* 2018;379: 722–30.
- 73. Gerber NK, Young RJ, Barker CA, et al. Ipilimumab and whole brain radiation therapy

for melanoma brain metastases. *J Neurooncol* 2015;121:159–65.

- Williams NL, Wuthrick EJ, Kim H, et al. Phase 1 study of ipilimumab combined with whole brain radiation therapy or radiosurgery for melanoma patients with brain metastases. *Int J Radiat* Oncol Biol Phys 2017;99:22–30.
- Schmidberger H, Rapp M, Ebersberger A, et al. Long-term survival of patients after ipilimumab and hypofractionated brain radiotherapy for brain metastases of malignant melanoma: sequence matters. *Strahlenther Onkol* 2018;194: 1144–51.
- Stokes WA, Binder DC, Jones BL, et al. Impact of immunotherapy among patients with melanoma brain metastases managed with radiotherapy. J Neuroimmunol 2017;313:118–22.
- Azer MW, Menzies AM, Haydu LE, et al. Patterns of response and progression in patients with BRAF-mutant melanoma metastatic to the brain who were treated with dabrafenib. *Cancer* 2014;120:530–6.
- Blank CU, Larkin J, Arance AM, et al. Openlabel, multicentre safety study of vemurafenib in 3219 patients with BRAFV600 mutation-positive metastatic melanoma: 2-year follow-up data and long-term responders' analysis. *Eur J Cancer* 2017;79:176–84.
- Dummer R, Goldinger SM, Turtschi CP, et al. Vemurafenib in patients with BRAF(V600) mutation-positive melanoma with symptomatic brain metastases: final results of an open-label pilot study. *Eur J Cancer* 2014;50:611–21.
- Dzienis MR, Atkinson VG. Response rate to vemurafenib in patients with B-RAF-positive melanoma brain metastases: a retrospective review. *Melanoma Res* 2014;24:349–53.
- Foppen MHG, Boogerd W, Blank CU, et al. Clinical and radiological response of BRAF inhibition and MEK inhibition in patients with brain metastases from BRAF-mutated melanoma. *Melanoma Res* 2018:28:126–33.
- Gorka E, Fabo D, Gezsi A, et al. Dabrafenib therapy in 30 patients with melanoma metastatic to the brain: a single-Centre controlled retrospective study in Hungary. *Pathol Oncol Res* 2017;24: 401–6.
- Harding JJ, Catalanotti F, Munhoz RR, et al. Retrospective evaluation of vemurafenib as treatment for BRAF-mutant melanoma brain metastases. *Oncologist* 2015;20:789–97.
- Long GV, Trefzer U, Davies MA, et al. Dabrafenib in patients with Val600Glu or Val600Lys BRAFmutant melanoma metastatic to the brain (BREAK-MB): a multicentre, open-label, phase 2 trial. *Lancet Oncol* 2012;13:1087–95.
- McArthur GA, Maio M, Arance A, et al. Vemurafenib in metastatic melanoma patients with brain metastases: an open-label, single-arm, phase 2, multicentre study. *Ann Oncol* 2017;28: 634–41.
- Seifert H, Hirata E, Gore M, et al. Extrinsic factors can mediate resistance to BRAF inhibition in central nervous system melanoma metastases. *Pigment Cell Melanoma Res* 2016;29:92–100.
- Wattson DA, Sullivan RJ, Niemierko A, et al. Survival patterns following brain metastases for patients with melanoma in the MAP-kinase inhibitor era. J Neurooncol 2015;123:75–84.
- 88. Gibney GT, Gauthier G, Ayas C, et al. Treatment patterns and outcomes in BRAF V600E-mutant

melanoma patients with brain metastases receiving vemurafenib in the real-world setting. *Cancer Med* 2015;4:1205–13.

- Ahmed KA, Freilich JM, Sloot S, et al. LINACbased stereotactic radiosurgery to the brain with concurrent vemurafenib for melanoma metastases. J Neurooncol 2015;122:121–6.
- Gaudy-Marqueste C, Carron R, Delsanti C, et al. On demand gamma-knife strategy can be safely combined with BRAF inhibitors for the treatment of melanoma brain metastases. *Ann Oncol* 2014;25:2086–91.
- Mastorakos P, Xu Z, Yu J, et al. BRAF V600 mutation and BRAF kinase inhibitors in conjunction with stereotactic radiosurgery for intracranial melanoma metastases: a multicenter retrospective study. *Neurosurgery* 2019;84: 868–80.
- Wolf A, Zia S, Verma R, et al. Impact on overall survival of the combination of BRAF inhibitors and stereotactic radiosurgery in patients with melanoma brain metastases. *J Neurooncol* 2016; 127:607–15.
- Xu Z, Lee CC, Ramesh A, et al. BRAF V600E mutation and BRAF kinase inhibitors in conjunction with stereotactic radiosurgery for intracranial melanoma metastases. *J Neurosurg* 2017; 126:726–34.
- Davies MA, Saiag P, Robert C, et al. Dabrafenib plus trametinib in patients with BRAF(V600)mutant melanoma brain metastases (COMBI-MB): a multicentre, multicohort, open-label, phase 2 trial. *Lancet Oncol* 2017;18:863–73.
- Drago JZ, Lawrence D, Livingstone E, et al. Clinical experience with combination BRAF/MEK inhibitors for melanoma with brain metastases: a real-life multicenter study. *Melanoma Res* 2019; 29:65–9.
- Ly D, Bagshaw HP, Anker CJ, et al. Local control after stereotactic radiosurgery for brain metastases in patients with melanoma with and without BRAF mutation and treatment. *J Neurosurg* 2015;123:395–401.
- Patel KR, Chowdhary M, Switchenko JM, et al. BRAF inhibitor and stereotactic radiosurgery is associated with an increased risk of radiation necrosis. *Melanoma Res* 2016;26:387–94.
- Gupta A, Roberts C, Tysoe F, et al. RADVAN: a randomised phase 2 trial of WBRT plus vandetanib for melanoma brain metastases results and lessons learnt. *Br J Cancer* 2016;115: 1193–200.
- Dagogo-Jack I, Lanfranchi M, Gainor JF, et al. A retrospective analysis of the efficacy of pembrolizumab in melanoma patients with brain metastasis. J Immunother 2017;40:108–13.
- Robin TP, Breeze RE, Smith DE, et al. Immune checkpoint inhibitors and radiosurgery for newly diagnosed melanoma brain metastases. *J Neurooncol* 2018;140:55–62.
- 101. Falchook GS, Long GV, Kurzrock R, et al. Dabrafenib in patients with melanoma, untreated brain metastases, and other solid tumours: a phase 1 dose-escalation trial. *Lancet* 2012;379: 1893–901.
- Narayana A, Mathew M, Tam M, et al. Vemurafenib and radiation therapy in melanoma brain metastases. J Neurooncol 2013;113:411–6.
- 103. Trommer-Nestler M, Marnitz S, Kocher M, et al. Robotic stereotactic radiosurgery in melanoma patients with brain metastases under

simultaneous anti-PD-1 treatment. *Int J Mol Sci* 2018;19:2653–64.

- 104. Goldberg SB, Gettinger SN, Mahajan A, et al. Pembrolizumab for patients with melanoma or non-small-cell lung cancer and untreated brain metastases: early analysis of a non-randomised, open-label, phase 2 trial. *Lancet Oncol* 2016;17: 976–83.
- 105. Lonser RR, Song DK, Klapper J, et al. Surgical management of melanoma brain metastases in patients treated with immunotherapy. *J Neurosurg* 2011;115:30–6.
- 106. Menzies AM, Wilmott JS, Drummond M, et al. Clinicopathologic features associated with efficacy and long-term survival in metastatic melanoma patients treated with BRAF or combined BRAF and MEK inhibitors. *Cancer* 2015;121: 3826–35.
- 107. An Y, Jiang W, Kim BYS, et al. Stereotactic radiosurgery of early melanoma brain metastases after initiation of anti-CTLA-4 treatment is associated with improved intracranial control. *Radiother Oncol* 2017;125:80–8.
- Haueis SA, Kranzlin P, Mangana J, et al. Does the distribution pattern of brain metastases during BRAF inhibitor therapy reflect phenotype switching? *Melanoma Res* 2017;27:231–7.
- 109. Gummadi T, Zhang BY, Valpione S, et al. Impact of BRAF mutation and BRAF inhibition on melanoma brain metastases. *Melanoma Res* 2015;25:75–9.
- Konstantinou MP, Dutriaux C, Gaudy-Marqueste C, et al. Ipilimumab in melanoma patients with brain metastasis: a retrospective multicentre evaluation of thirty-eight patients. *Acta Derm Venereol* 2014;94:45–9.
- 111. Martin AM, Cagney DN, Catalano PJ, et al. Immunotherapy and symptomatic radiation necrosis in patients with brain metastases treated with stereotactic radiation. *JAMA Oncol* 2018;4: 1123–4.
- 112. Anderson ES, Postow MA, Wolchok JD, et al. Melanoma brain metastases treated with stereotactic radiosurgery and concurrent pembrolizumab display marked regression; efficacy and safety of combined treatment. *J Immunother Cancer* 2017;5:76–83.
- 113. Diao K, Bian SX, Routman DM, et al. Stereotactic radiosurgery and ipilimumab for patients with melanoma brain metastases: clinical outcomes and toxicity. *J Neurooncol* 2018;139: 421–9.
- 114. Patel BG, Ahmed KA, Johnstone PA, et al. Initial experience with combined BRAF and MEK inhibition with stereotactic radiosurgery for BRAF mutant melanoma brain metastases. *Melanoma Res* 2016;26:382–6.
- 115. Kroeze SG, Fritz C, Hoyer M, et al. Toxicity of concurrent stereotactic radiotherapy and targeted therapy or immunotherapy: a systematic review. *Cancer Treat Rev* 2017;53:25–37.
- 116. Tallet AV, Dhermain F, Le Rhun E, et al. Combined irradiation and targeted therapy or immune checkpoint blockade in brain metastases: toxicities and efficacy. *Ann Oncol* 2017;28: 2962–76.
- 117. Arscott WT, Zhu S, Plastaras JP, et al. Acute neurologic toxicity of palliative radiotherapy for brain metastases in patients receiving immune checkpoint blockade. *Neurooncol Pract* 2019;6: 297–304.

1489

- 118. Stera S, Balermpas P, Blanck O, et al. Stereotactic radiosurgery combined with immune checkpoint inhibitors or kinase inhibitors for patients with multiple brain metastases of malignant melanoma. *Melanoma Res* 2019;29:187–95.
- 119. Chen L, Douglass J, Kleinberg L, et al. Concurrent immune checkpoint inhibitors and stereotactic radiosurgery for brain metastases in non-small cell lung cancer, melanoma, and renal cell carcinoma. *Int J Radiat Oncol Biol Phys* 2018;100:916–25.
- Long, GV, Gonzalez, M. (2019). Anti-PD 1 brain collaboration + radiotherapy extension (ABC-X study) [online]. Available at: https://clinicaltrials. gov/ct2/show/NCT03340129 [Accessed 22 Aug. 2019].