RESEARCH

Open Access



Median nerve block increases the success rate of radial artery cannulation in women with gestational hypertension undergoing cesarean section

Xin Men¹, Qian Wang², Wen-shen Hu³, Yun Chai³, Ting-ting Ni⁴, Hong-ye Sho^{1*†} and Zhen-feng Zhou^{1*†}

Abstract

Background: The radial artery cannulation helps to maintain the stability of maternal hemodynamics and reduce complications, however, it is difficult for women with gestational hypertension. Ultrasound-guided median nerve block can cause arterial vasodilation, which may improve the success rate of radial artery cannulation.

Methods: Ninety-two women with gestational hypertension and risks of intra-operative bleeding undergoing cesarean section following failed ultrasound-guided cannulation were identified and randomized into the median nerve block group and control group. Median nerve block was performed under the guidance of ultrasound in the middle forearm and 5 ml of 0.5% lidocaine was injected. Subcutaneous local block was administered in the control group. The ultrasound-guided radial artery cannulation was performed ten minutes after blocking. Baseline measurements (T1) were performed after 10 minutes of rest. All variables were measured again at 10 (T2) and 30 (T3) minutes after median nerve block or local block. The primary outcome was the success rate of radial artery cannulation within 10 minutes after blocking. The puncture time, number of attempts, the overall complications, and ultrasonographic measurements including radial artery diameter and cross-sectional area were recorded before (T1), 10 minutes (T2) after, and 30 minutes (T3) after block.

Results: A total of 92 pregnant women were identified and completed the follow-up. As compared to control group, the first-attempt success rate of radial artery cannulation was significantly higher (95.7% vs78.3%, p = 0.027) and procedure time to success was significantly shorter (118 ± 19 s vs 172 ± 66 s, p < 0.001) in median nerve group. Median nerve group also had a significantly less overall number of attempts (p = 0.024). Compared with control group, the diameter and cross-sectional area of radial artery increased significantly at the T2 and T3 points in median nerve group (p < 0.001), as well as percentage change of radial artery diameter and CSA. No difference was observed in the overall complication at chosen radial artery, which including vasospasm (21.7% vs 28.3%; p = 0.470) and hematoma (4.3% vs 8.7%; p = 0.677).

[†]Hong-ye Sho and Zhen-feng Zhou have the same contribution in this article.

*Correspondence: shouhongyan66@163.com; zhenfeng9853@163.com

¹ Department of Anesthesiology, Hangzhou Women's Hospital (Hangzhou Maternity and Child Health Care Hospital, Hangzhou First People's Hospital Qianjiang New City Campus, The Affiliated Women's Hospital of Hangzhou Normal University), Hangzhou 315014, China Full list of author information is available at the end of the article



© The Author(s) 2022. **Open Access** This article is licensed under a Creative Commons Attribution 4.0 International License, which permits use, sharing, adaptation, distribution and reproduction in any medium or format, as long as you give appropriate credit to the original author(s) and the source, provide a link to the Creative Commons licence, and indicate if changes were made. The images or other third party material in this article are included in the article's Creative Commons licence, unless indicated otherwise in a credit line to the material. If material is not included in the article's Creative Commons licence and your intended use is not permitted by statutory regulation or exceeds the permitted use, you will need to obtain permission directly from the copyright holder. To view a copy of this licence, visit http://creativecommons.org/licenses/by/4.0/. The Creative Commons Public Domain Dedication waiver (http://creativecommons.org/1.0/) applies to the data made available in this article unless otherwise stated in a credit line to the data.

Conclusions: Ultrasound-guided median nerve block can increase the first-attempt success rate of chosen radial artery cannulation in women with gestational hypertension and risks of intra-operative bleeding undergoing cesarean section following failed radial artery cannulation, and especially for those anesthesiologists with less experienced in radial artery cannulation.

Trial registration: ChiCTR2100052862; http://www.chictr.org.cn, Principal investigator: MEN, Date of registration: 06/11/2021.

Keywords: Nerve block, Radial artery puncture, Pregnancy, Hypertension

Introduction

Globally, approximately 10% of women have gestational hypertension during pregnancy, and hypertensive disease remains an important cause of maternal and neonatal morbidity and mortality [1, 2]. Gestational hypertension includes preeclampsia and severe preeclampsia. The incidence of gestational hypertension may increase with the increased incidence of obesity, maternal age, and comorbidities [1]. Women with severe preeclampsia should receive the same standards of critical care as other acutely unwell patients [1]. Radial artery cannulation is a frequent procedure in emergency and critical care that helps to maintain the stability of maternal hemodynamics and reduce complications. Radial artery cannulation has several advantages, including shallow location, easy compression, distance from important nerves, presence of a collateral supply network, low complication rate, and unrestricted patient activity [3, 4].

However, it is difficult for women with gestational hypertension, as the basic pathological feature of gestational hypertension is systemic arteriole spasm [1]. Ultrasound guidance can significantly improve the success rate of radial artery cannulation [5–7]; however, the success rate of initial cannulation still varies from 51 to 95%. Furthermore, the success rate of initial cannulation in patients with gestational hypertension is unclear [8–12].

Currently, many studies have aimed to improve the success rate of arterial cannulation by expanding the arterial lumen. A recent study showed that median nerve block increased radial artery flow velocity and vascular dilation to a greater extent than other forearm nerve blocks [13, 14]. However, compared with traditional subcutaneous local anesthesia, it remains unclear whether forearm nerve block can improve the success rate of radial artery cannulation after the first attempt fails in women with gestational hypertension. Therefore, this study evaluated the effect of ultrasound-guided median nerve block on the diameter, blood flow, and area of the radial artery in women with gestational hypertension, as well as the success rate of radial artery puncture.

Methods Study design

This study was approved by The Ethics Committee of Hangzhou Women's Hospital (IRB:2021-A(6)-19). This prospective, randomized, and double-blind trial was conducted from November 10, 2021, to April 5, 2021, after receiving written informed consent from all participants, and 92 women were recruited.

Women with gestational hypertension and risks of intra-operative bleeding who should receive intraoperative invasive arterial blood pressure monitoring undergoing elective cesarean section will be screened, and the first attempt of radial artery puncture with ultrasound guidance will fail. Severe preeclampsia was defined as a BP of 160/100 mmHg or greater on two occasions at least 4h apart while the patient was on bed rest. Risks of intraoperative bleeding were placental abruption, placental implantation, multiple cesarean section and other risks according to the obstetrician's decision.

The exclusion criteria were emergency surgery, modified Allen's test negative (Modified Allen's test: In this modified test, the clinician compresses both the ulnar and radial arteries of the hand, while the patient repeatedly clenches the hand into a fist, causing the hand to blanch. The test is considered normal if the palm reddens less than ten seconds after release of pressure over the ulnar artery.), infection or external injury at or near the puncture site, history of coagulopathy, and history of vascular diseases such as vasculitis.

Standard monitoring was applied, and we suggested applying intraoperative invasive arterial blood pressure monitoring for women with gestational hypertension and risks of intra-operative bleeding during cesarean section at our medical institution. All women were supine with the arm extended to 60° and supported on the arm board during radial artery cannulation and ultrasonographic measurements.

Randomization and blinding

The pregnant women were randomly divided into a median nerve group and a control group at a 1:1 ratio by an independent researcher using numbered sealed envelopes. An independent researcher performed median

nerve block. a doctor experienced in vascular ultrasound examination performed the ultrasound examinations, who was blind to the group allocation. The outcome assessor who was unaware of the group allocation evaluated the cross-sectional area and diameter of the radial artery of all patients according to the ultrasound images. In addition, the included patients, surgical doctors, and data analysts were all blind to the group assignments.

Median nerve block

The forearm was placed in the supine position. A sterile gel was applied to provide ultrasonic coupling between the skin surface and the transducer. Under all aseptic precautions, median nerve block was performed under the guidance of ultrasound in the middle forearm [13] using 22G Stimuplex D nerve needles (Fig. 1A), and 5 ml of 0.5% lidocaine was injected. The location of the nerve block was the middle forearm (between shallow and deep compartments) [13]. Subcutaneous local block was administered in the control group without nerve block.

According to the preliminary test, compared with 1% lidocaine, we found that 0.5% lidocaine in 5 ml of median nerve block could dilate the radial artery to the same extent but had less effect on the movement and sensory function of the finger. The local anesthetic dose for median nerve block was determined based on the dose per nerve block for adult forearm nerve block. In adult hand and wrist surgery, $4 \sim 5$ ml local anesthetic for each nerve can meet the surgical needs [14].

Ultrasonographic measurements

Baseline measurements (T1) were performed after 10 minutes of rest. All variables were measured again at 10 (T2) and 30 (T3) minutes after median nerve block or local block.

The ultrasonic probe was placed longitudinally over the radial artery, and ultrasonographic measurements were recorded close to 2 cm from the radial styloid process. A Mindray machine (M9) with a 4–12 MHz variable frequency linear array transducer and a 1-5 MHz

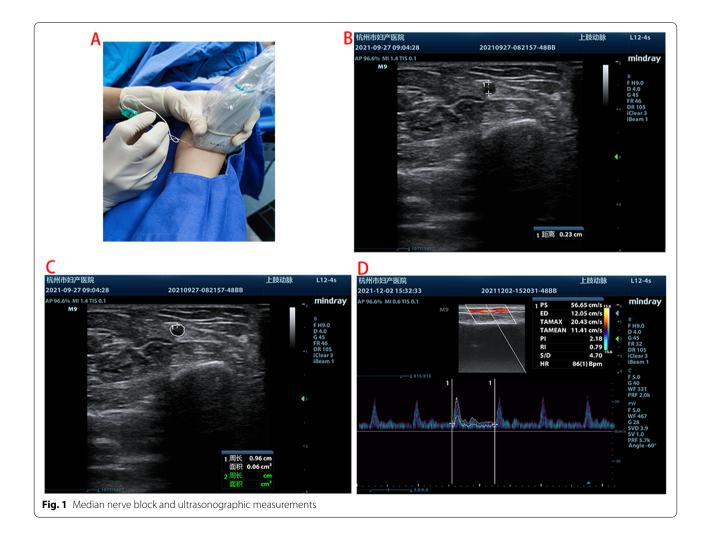

variable frequency convex array ultrasound transducer was applied. A set of vital signs and ultrasonographic parameters, such as a short-axis (out-of-plane) view of radial artery internal diameter (Fig. 1B) and the cross sectional area (Fig. 1C), were measured [5, 15]. Radial artery diameter is measured by an electronic caliper on a machine as the vertical distance between the inner walls of an artery [14], and the image corresponding to the end diastole is located by freezing the image at the end diastole.

After activating pulse Doppler ultrasound (PWD) mode, the volumetric gate was placed in the center of the arterial lumen. The arterial hemodynamics parameter package was displayed. The ultrasound angle was defined as the angle between the direction of blood flow and the ultrasound beam and remained between 30° and 60° in the process of the examination. The time average maximal velocity (TAMAX) was recorded as shown in Fig. 1D. According to a previous study [13], the volume of blood flow (ml/ sec) = cross-sectional area (CSA, cm2) × TAMAX (cm/ sec).

Radial artery Cannulation with ultrasound guidance

The radial artery was used 10 minutes after the failed first attempt of radial artery puncture with ultrasound guidance. We performed modified Allen's test to ensure that the ulnar artery was unobstructed. The puncture point was close to 2 cm from the radial styloid process. The operator performed ultrasound-guided puncture 10 minutes after blocking, and the puncture time was recorded. Invasive arterial blood pressure was monitored after radial artery cannulation.

We applied the short-axis view (out-plane) technique and a 20-gauge arterial catheter to perform arterial cannulation [16, 17]. During ultrasound-guided arterial catheterization, the operator was not allowed to intentionally puncture both walls of the artery (transfixion technique). However, to eliminate the influence of other techniques on the success rate and operation time, guide wires were not allowed in the study population. When the arterial waveform was confirmed on the monitor, it was assumed that the cannulation had been completed. If cannulation was not accomplished in 10 minutes, the case was considered to have failed at the selected radial artery [18]. The total operation time of arterial cannulation was defined as the time interval from the first puncture of the skin with the needle catheter to the confirmation of the arterial waveform on the monitor, regardless of the position of the arterial cannula. We also recorded intraoperative complications, including hematoma and vasospasm, which were defined as the radial artery diameter decreasing by more than 25% after cannulation [4, 19-24]. The patients' characteristics was collected, including age, weight, and American Society of Anesthesiologists physical condition classification.

Primary outcome

The primary outcome was the success rate of radial artery cannulation within 10 minutes after blocking. Secondary outcomes included the puncture time, number of attempts, radial artery diameter, and cross-sectional area before, 10 minutes after, and 30 minutes after block and the overall complications. According to previous studies, the duration of tibial nerve and common peroneal nerve sensory block was assessed by cold stimulation and bilateral comparison [25]. Thus, the nerve block duration was defined as the amount of time the two fingers felt similar.

Sample size

The success rate of radial artery puncture was 0.53 with ultrasound guidance [12], and the median nerve block can increase the cross-sectional area (nearly 3-fold) of the radial artery [26]. We assumed that the success rate would be improved with median nerve block by at least 50% in women with gestational hypertension. A one-tailed chi-squared test was performed, and we estimated that 88 patients were required to provide 80% power with a type I error probability of 0.05. Assuming that the follow-up loss rate was 5%, a total of 92 cases were needed. Analysis was computed using G-Power (version 3.1; Informer Technologies, Inc.).

Statistical analysis

Data analysis was performed with SPSS V.18.0 (SPSS, Chicago, Illinois, USA). Normally distributed variables will be expressed as the mean \pm SD plus 95% confidence interval (95% CI), and categorical variables will be expressed as frequency (percentage age). The Pearson test was used for the correlation analysis. Nonnormally distributed data are shown as the medians and interquartile ranges. Analysis of variance for repeated measurements was applied for repeated measured variables between the groups and the different times. Differences between the groups measured at the same time points were analyzed using Student's two-sample t test or the Mann–Whitney U test. Two-sided *p* values are shown, and the limit of statistical significance was set to *p* < 0.05.

Results

Baseline clinical parameters

Of the 110 women with gestational hypertension and risks of intra-operative bleeding who underwent cesarean section, 92 patients were identified and completed the follow-up, and 18 patients met the exclusion criteria, as shown in Fig. 2. The basic parameters of the two groups are summarized in Table 1, and no difference was found.

The average age of the study population was 32 years, the average BMI (Body mass index) was 27, the average estimated gestational age was 37 week, 31.5% had severe preeclampsia, and the other patients had mild preeclampsia.

Over time, no significant differences were observed in blood pressure and HR between the two groups.

Radial artery Cannulation

Compared to the control group, the first-attempt success rate of radial artery cannulation was significantly higher (95.7% vs. 78.3%, p = 0.027), and the procedure time to success within the first attempt was significantly shorter (118 ± 19 s vs. 172 ± 66 s, p < 0.001) in the median nerve group. The median nerve group also had a significantly lower overall number of attempts (p = 0.024). However, there was no difference in the second-attempt success rate within 10min (95.7% vs. 91.3%; p = 0.677) between the two groups. No difference was observed in the overall complications at the chosen radial artery, including vasospasm (21.7% vs. 28.3%; p = 0.470) and hematoma (4.3% vs. 8.7%; p = 0.677) (Table 2). The mean duration of sensory block time was 70.2 mins in the median nerve group, and no other complications were observed.

Ultrasonographic measurements

Over time, the diameter and CSA of the radial artery showed significant differences between the two groups (p < 0.001). Compared with the control group, the diameter and cross-sectional area of the radial artery increased

Table 1 Patient characteristics of control group and median nerve group for radial artery cannulation

	Control (N=46)	Median nerve (N = 46)	<i>p</i> -value
Age(y)	32 ± 5	32±4	0.602
Estimated gestational age (wk)	37.4 ± 1.8	37.5 ± 1.6	0.618
Body mass index (kg/m ²)	27 ± 4	27 ± 3	0.933
Baseline systolic pressure (mm Hg)	137±15	137±15	0.955
Baseline diastolic pressure (mm Hg)	80±13	79±10	0.593
Baseline heart rate (bpm)	84 ± 15	84 ± 15	0.961
Preeclampsia			> 0.999
Mild	31(67.4%)	32(69.6%)	
Severe	15(32.6%)	14(30.4%)	
Antihypertension treatment			0.770
Labetolol	14(30.4%)	13(28.3%)	
Nicardipine	3(6.5%)	5(10.9%)	
Nifedipine	0(0%)	0(0%)	
Magnesium	4(8.7%)	6(13.0%)	

Values are mean \pm SD or number (proportion)

significantly at the T2 and T3 points in the median nerve group(p < 0.001), as well as the percentage change in radial artery diameter and CSA (Table 3, Fig. 3A for diameter and Fig. 3B for CSA).

Over time, the TAMAX (P = 0.015) and volume of blood flow (P < 0.001) also showed significant differences between the two groups. Compared with the control group, TAMAX and volume of blood flow both increased significantly at the T2 and T3 points in the median nerve

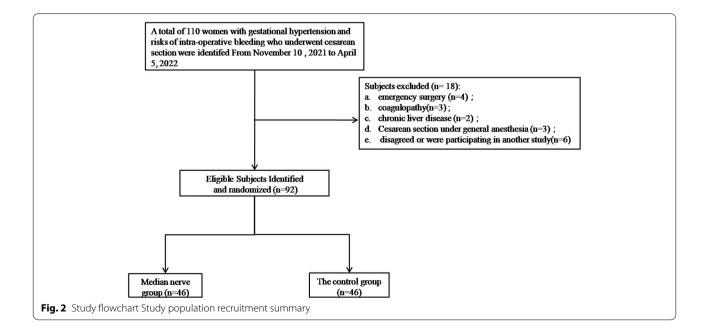

Table 2 Results of radial artery cannulation in control group and median nerve group

Variables	Control (<i>N</i> = 46)	Median nerve (N = 46)	<i>P</i> value
First-attempt success rate ofradial artery cannulation	36/46(78.3%)	44/46(95.7%)	0.027#
Procedure time to success within the firstattempt (s)	172 ± 66	118±19	< 0.001
Second-attempt success rate within 10 min(%)	42/46(91.3%)	44/46(95.7%)	0.677#
Overall number of attempts (1/2/3 attempt, n)	36/6/4	44/0/2	0.024
Overall complication at first chosen radial artery			
Vasospasm	13/46(28.3%)	10/46(21.7%)	0.470
Hematoma	4/46(8.7%)	2/46(4.3%)	0.677#

Values are mean \pm SD, or number (proportion)

 Table 3
 Results of ultrasonographic measurements in control group and median nerve group

	Control (<i>N</i> = 47)	Median nerve (N = 47)	<i>P</i> value
Radial artery diameter (mm)			< 0.001
T1	0.25 ± 0.04	0.25 ± 0.03	
T2	0.26 ± 0.04	0.30 ± 0.04	
Τ3	0.20 ± 0.04	0.25 ± 0.05	
Percentage change of radial artery diameter at T2(%)	4(0-8)	22(14–28)	< 0.001
Percentage change of radial artery diameter at T3(%)	-17[(-24)-9]	0[(-4.9)-8.7]	< 0.001
CSA (cm ²)			< 0.001
T1	0.052 ± 0.015	0.049 ± 0.014	
Τ2	0.054 ± 0.015	0.075 ± 0.018	
Т3	0.033 ± 0.013	0.049 ± 0.018	
Percentage change of CSA at T2(%)	0(0-17)	50(33–67)	< 0.001
Percentage change of CSA at T3(%)	-33[(-41)-(-25)]	0[(-3.6)-25.0]	< 0.001
TAMAX (cm/sec)			0.015
T1	18±9	16 ± 4	
Τ2	23 ± 10	31±8	
T3	22±8	30 ± 11	
Volume of blood flow (ml/sec)			< 0.001
T1	1.02 ± 0.84	0.79 ± 0.32	
T2	1.28 ± 0.92	2.34 ± 0.92	
T3	0.73 ± 0.57	1.53 ± 1.03	

Values are mean \pm SD, median (interquartile range) [range].T1 = Baseline; T2 = 10 minutes after median nerve block or local anesthesia; T3 = 30 minutes after median nerve block or local anesthesia. CSA Cross-sectional area, TAMAX Time Average Maximal Velocity

group (p < 0.001) (Table 3, Fig. 3C for TAMAX, Fig. 3D for blood flow).

to cannulation and the overall number of cannulation attempts.

Discussion

The main finding of this study was that ultrasoundguided median nerve block increased the first-attempt success rate of radial artery cannulation by increasing the diameter and cross-sectional area of the radial artery in women with gestational hypertension undergoing cesarean section following failed radial artery cannulation. We also found that the median nerve block decreased time Successful radial artery cannulation was challenging for pregnant women with gestational hypertension. First, the anesthesiologists have less experienced in ultrasoundguided arterial cannulation in this obstetrics and gynecology hospital. Second, the main challenge for successful radial artery catheterization in patients was the small size of the artery [18]. Generalised vasoconstriction is a feature of gestational hypertension [1]. Vasospasm or hematoma caused by failed attempts further reduces the inner

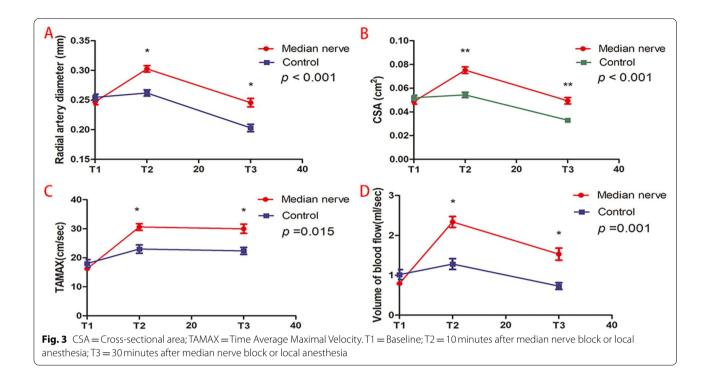

diameter of the artery and the success rate of radial artery cannulation [18, 21]. Since the radial artery is dominated by α 1-adrenergic receptors [27], the radial artery is prone to vasospasm during arterial cannulation attempts. Up to 57% of cases have transient vasospasm immediately after radial artery cannulation [28], and during adult transradial artery catheterization, the incidence of persistent vasospasm is 4 to 20% [19]. After the occurrence of vasospasm, the radial artery was successfully cannulated in nine cases and failed in five of the 14 patients in the control group. As a result, the control group had a higher risk of vasospasm or complete occlusion. Radial artery catheterization was successful in eight cases and failed in two cases in the median nerve group. The relatively large diameter of the radial artery in the median nerve block group may have increased the success rate of the second attempt. Additionally, a previous study noticed that the depth of the radial artery affects ultrasound-guided cannulation [28]. Compared to local block, a relatively lower depth of median nerve block might also be due to the higher success rate, although we did not measure depth. Furthermore, a subcutaneous local block might inject air bubbles, which can mask ultrasound images of the radial artery, which might contribute to a low success rate.

We found that the median nerve block not only increases the diameter and CSA of the radial artery but also increases Tamax and velocity blood flow, which is consistent with previous studies [13, 14]. There were several reasons that we performed median nerve block to increase the success rate of radial artery cannulation following failed cannulation. Ting Li et al. found that the blood flow of the radial artery was only increased by median nerve block but not by blockade of radial/ musculocutaneous nerves [26]. A recent study also confirmed that median nerve block alone could lead to arterial vasodilation, and no added benefit was found regarding other radial blocks along with median nerve block [13]. Finally, the median nerve block became easier and safer with the advent of ultrasound guidance.

We also noticed that the nerve block subsidence time of median nerve block was 70.2 mins, which means that women rarely return to the ward with numbness and weakness in their fingers. Therefore, it does not affect the baby being placed on the mother's chest for skin-toskin contact after delivery.

Although nerve blocks became easier and safer with ultrasonic guidance [7, 12] and we did not observe any other complications of median nerve block in this study, ultrasonic-guided median nerve block was still an intrusive operation, which raises potential concerns regarding complications such as nerve damage. We suggest that ultrasonic-guided median nerve block should be administered just after failed radial artery cannulation but not for routine use.

Limitations

The current study has some limitations. First, the total sample was relatively small. Second, we only assessed the radial artery diameter and distal perfusion intraoperatively. Since the time of extubation varies with the type of surgery and clinical conditions, we cannot assess the diameter of the radial artery and the distal perfusion after extubation.

Conclusions

In conclusion, ultrasound-guided median nerve block can increase the first-attempt success rate of chosen radial artery cannulation in women with gestational hypertension undergoing cesarean section following failed radial artery cannulation, and especially for those anesthesiologists with less experienced in radial artery cannulation.

Abbreviations

ASA: American Standards Association; BMI: Body Mass Index; BP: blood pressure; CSA: Cross-sectional Area; TAMAX: Time Average Maximal Velocity.

Supplementary Information

The online version contains supplementary material available at https://doi. org/10.1186/s12871-022-01793-4.

Additional file 1: Supplemental Fig. 1. Heart rate and Blood pressure.

Acknowledgements

Not applicable.

Authors' contributions

SHy and MX: Those authors helped design the study and wrote the paper. WQ and NTt: Those authors helped perform statistical analysis. ZZf, HWs and CY: Those authors helped do the work of patient recruitment and data collecting. All authors have read the manuscript and approved the final paper submitted.

Funding

This study was supported by National Health Commission Scientific Research Fund--Major Science and Technology Program of Medicine and Health of Zhejiang Province (grant WKJ-ZJ-1911) and the HangZhou municipal Health Commission (No.A20210287). The funder afforded part of the research fee, but they were not involved in the design of the study and collection, analysis, and interpretation of data and in writing the manuscript.

Availability of data and materials

All data generated or analysed during this study are included in this published article and its related files.

Declarations

Ethics approval and consent to participate

This study was approved by The Ethics Committee of Hangzhou Women's Hospital (IRB:2021-A(6)-19) and written informed consent was obtained from all subjects participating in the study. All methods were performed in accordance with the relevant guidelines and regulations.

Consent for publication

Not Applicable.

Competing interests

The authors declare that they have no competing interests.

Author details

¹Department of Anesthesiology, Hangzhou Women's Hospital (Hangzhou Maternity and Child Health Care Hospital, Hangzhou First People's Hospital Qianjiang New City Campus, The Affiliated Women's Hospital of Hangzhou Normal University), Hangzhou 315014, China. ²Department of Anesthesiology, The Affiliated ZheJiang Hospital, School of Medicine, Zhejiang University, Hangzhou 315014, China. ³Department of Obstetrics, Hangzhou Women's Hospital (Hangzhou Maternity and Child Health Care Hospital, Hangzhou First People's Hospital Qianjiang New City Campus, The Affiliated Women's Hospital of Hangzhou Normal University), Hangzhou 315014, China. ⁴Department of Anesthesiology, Ningbo NO.7 Hospital, Ningbo 320000, China.

Received: 11 May 2022 Accepted: 28 July 2022 Published online: 05 August 2022

References

- 1. Russell R. Preeclampsia and the anaesthesiologist: current management. Curr Opin Anaesthesiol. 2020;33(3):305–10.
- Theo Vos, Ryan M Barber, Brad Bell, Amelia Bertozzi-Villa, et al. Global, regional, and national incidence, prevalence, and years lived with disability for 301 acute and chronic diseases and injuries in 188 countries, 1990-2013: a systematic analysis for the global burden of disease study 2013. Lancet. 2015;386(9995):743–800.
- Kim EH, Lee JH, Song IK, Kim JT, Lee WJ, Kim HS. Posterior Tibial artery as an alternative to the radial artery for arterial Cannulation site in small children: a randomized controlled study. Anesthesiology. 2017;127(3):423–31.
- Brzezinski M, Luisetti T, London MJ. Radial artery cannulation: a comprehensive review of recent anatomic and physiologic investigations. Anesth Analg. 2009;109(6):1763–81.
- Song IK, Choi JY, Lee JH, et al. Short-axis/out-of-plane or long-axis/inplane ultrasound-guided arterial cannulation in children: a randomised controlled trial. Eur J Anaesthesiol. 2016;33(7):522–7.
- Ishii S, Shime N, Shibasaki M, Sawa T. Ultrasound-guided radial artery catheterization in infants and small children. Pediatr Crit Care Med. 2013;14(5):471–3.
- Schwemmer U, Arzet HA, Trautner H, Rauch S, Roewer N, Greim CA. Ultrasound-guided arterial cannulation in infants improves success rate. Eur J Anaesthesiol. 2006;23(6):476–80.
- Kiberenge RK, Ueda K, Rosauer B. Ultrasound-guided dynamic needle tip positioning technique versus palpation technique for radial arterial Cannulation in adult surgical patients: a randomized controlled trial. Anesth Analg. 2018;126(1):120–6.
- Kim N, Kim HI, Kim DH, Park D, Song SH, Byon HJ. A novel electromagnetic guidance ultrasound system on radial artery cannulation: a prospective randomized controlled trial. BMC Anesthesiol. 2021;21(1):21.
- White L, Halpin A, Turner M, Wallace L. Ultrasound-guided radial artery cannulation in adult and paediatric populations: a systematic review and meta-analysis. Br J Anaesth. 2016;116(5):610–7.
- Tangwiwat S, Pankla W, Rushatamukayanunt P, Waitayawinyu P, Soontrakom T, Jirakulsawat A. Comparing the success rate of radial artery Cannulation under ultrasound guidance and palpation technique in adults. J Med Assoc Thail. 2016;99(5):505–10.
- 12. Ueda K, Bayman EO, Johnson C, Odum NJ, Lee JJ. A randomised controlled trial of radial artery cannulation guided by Doppler vs. palpation vs. ultrasound. Anaesthesia. 2015;70(9):1039–44.
- Sinha C, Kumar A, Kumari P, Kumar A, Bhar D, Singh V. Does radial or median nerve blocks affect the area and blood flow of radial artery. Anaesth Crit Care Pain Med. 2021;40(2):100831.
- Badal JJ, Kiesau A, Boyle P. Effects of median nerve block on radial artery diameter and peak velocity. Local Reg Anesth. 2010;3:5–10.
- Varga EQ, Candiotti KA, Saltzman B, et al. Evaluation of distal radial artery cross-sectional internal diameter in pediatric patients using ultrasound. Paediatr Anaesth. 2013;23(5):460–2.
- 16. Quan Z, Tian M, Chi P, Cao Y, Li X, Peng K. Modified short-axis out-of-plane ultrasound versus conventional long-axis in-plane ultrasound to guide

radial artery cannulation: a randomized controlled trial. Anesth Analg. 2014;119(1):163–9.

- 17. Goh G, Tan C, Weinberg L. Dynamic ultrasound-guided, short axis, out-ofplane radial artery cannulation: the 'follow the tip' technique. Anaesth Intensive Care. 2013;41(3):431–2.
- Jang YE, Ji SH, Kim EH, et al. Subcutaneous nitroglycerin for radial arterial catheterization in pediatric patients: a randomized controlled trial. Anesthesiology. 2020;133(1):53–63.
- Ho HH, Jafary FH, Ong PJ. Radial artery spasm during transradial cardiac catheterization and percutaneous coronary intervention: incidence, predisposing factors, prevention, and management. Cardiovasc Revasc Med. 2012;13(3):193–5.
- Yildirim V, Akay HT, Bingol H, et al. Pre-emptive stellate ganglion block increases the patency of radial artery grafts in coronary artery bypass surgery. Acta Anaesthesiol Scand. 2007;51(4):434–40.
- Coppola J, Patel T, Kwan T, et al. Nitroglycerin, nitroprusside, or both, in preventing radial artery spasm during transradial artery catheterization. J Invasive Cardiol. 2006;18(4):155–8.
- Mehta Y, Juneja R. Continuous axillary block for ischemia following failed radial artery cannulation. J Cardiothorac Vasc Anesth. 1994;8(2):257.
- Scheer B, Perel A, Pfeiffer UJ. Clinical review: complications and risk factors of peripheral arterial catheters used for haemodynamic monitoring in anaesthesia and intensive care medicine. Crit Care. 2002;6(3):199–204.
- Dharma S, Kedev S, Patel T, Kiemeneij F, Gilchrist IC. A novel approach to reduce radial artery occlusion after transradial catheterization: postprocedural/prehemostasis intra-arterial nitroglycerin. Catheter Cardiovasc Interv. 2015;85(5):818–25.
- Christiansen CB, Madsen MH, Rothe C, Andreasen AM, Lundstrøm LH, Lange K. Volume of ropivacaine 0.2% and sciatic nerve block duration: a randomized, blinded trial in healthy volunteers. Acta Anaesthesiol Scand. 2020;64(2):238–44.
- Li T, Ye Q, Yeung J, et al. Regional haemodynamic changes after selective block of the four principal nerves in the arm: a double-blind randomised controlled study. Eur J Anaesthesiol. 2016;33(8):599–601.
- He GW, Yang CQ. Characteristics of adrenoceptors in the human radial artery: clinical implications. J Thorac Cardiovasc Surg. 1998;115(5):1136–41.
- Nakayama Y, Nakajima Y, Sessler DI, et al. A novel method for ultrasoundguided radial arterial catheterization in pediatric patients. Anesth Analg. 2014;118(5):1019–26.

Publisher's Note

Springer Nature remains neutral with regard to jurisdictional claims in published maps and institutional affiliations.

Ready to submit your research? Choose BMC and benefit from:

- fast, convenient online submission
- thorough peer review by experienced researchers in your field
- rapid publication on acceptance
- support for research data, including large and complex data types
- gold Open Access which fosters wider collaboration and increased citations
- maximum visibility for your research: over 100M website views per year

At BMC, research is always in progress.

Learn more biomedcentral.com/submissions

