

Short Communication

Expression of Steroidogenic Factor 1 and Pituitary Specific Transcription Factor 1 in Rat Pituitary Adenomas

Hironobu Yasuno^{1*}, Takeshi Watanabe¹, Yumiko Miyamoto¹, Hitoshi Kandori¹, Hideki Yamasaki¹, and Ryo Fukuda¹

¹ Drug Safety Research Laboratories, Takeda Pharmaceutical Company Limited, 26-1 Muraoka-Higashi 2-Chome, Fujisawa, Kanagawa 251-8555, Japan

Abstract: The protein expressions of steroidogenic factor 1 (SF-1) and pituitary-specific transcription factor 1 (Pit-1) were investigated immunohistochemically for 53 spontaneous pituitary adenomas of the pars distalis from male Crl:CD(SD) rats. Luteinizing hormone (LH)-positive/prolactin (PRL)-negative and LH-negative/PRL-positive adenomas showed that the expression of SF-1 and Pit-1 was exclusively related to the immunoreactivity of LH and PRL, respectively. All double-positive adenomas (positive for both LH and PRL) were positive for Pit-1 and were supposed to be derived from PRL cells, although some of them also showed SF-1 immunoreactivity. In addition, all null cell adenomas (negative for all anterior pituitary hormones) were positive for SF-1 and negative for Pit-1, indicating that they originated from the gonadotroph cell lineage. This is the first report focusing on the application of transcription factors for the classification of rat pituitary adenomas. (DOI: 10.1293/tox.26.209; *J Toxicol Pathol* 2013; 26: 209–213)

Key words: pituitary adenoma, steroidogenic factor 1, pituitary-specific transcription factor 1, rat

Immunohistochemical staining for pituitary anterior hormones is useful for the classification of pituitary tumors of the pars distalis¹. In Sprague-Dawley (SD) rats, most spontaneous pituitary tumors stained positively for prolactin (PRL) or luteinizing hormone (LH) and were classified as prolactinomas or gonadotropinomas, respectively². However, there are some functionally undifferentiated adenomas that do not produce sufficient hormones to be determined. Recently, transcription factors in the pituitary gland are being researched actively, since they are known to be involved in the development and differentiation of pituitary cells and the production of pituitary hormones. Now they are being applied to diagnose human pituitary tumors as new classification markers^{3, 4}. Steroidogenic factor 1 (SF-1) is known to be a transcriptional factor in the development of steroid hormone producing cells and to be expressed in gonadotrophs (LH/FSH cells) in the pituitary⁵. Pituitary-specific transcription factor 1 (Pit-1) is a prototypic member of the family of Pit-Oct-Unc (POU) transcription factors and plays a critical role in growth hormone (GH), PRL and thyroid-stimulating hormone β (TSH β) expression^{6, 7}. In the present study, we investigated SF-1 and Pit-1 expression in spon-

aneous pituitary adenomas of the pars distalis in rats to confirm the usability of these transcription factors for their classification.

Three normal pituitaries from 7-week-old male Crl:CD(SD) rats (Charles River Laboratories Japan, Inc.) and fifty three spontaneous pituitary adenomas of the pars distalis from 68- to 115-week-old male Crl:CD(SD) rats were used in the present study. These tissues were fixed in 10% neutral buffered formalin, embedded in paraffin and sectioned at 4 μ m. For normal pituitaries, double immunohistochemical staining for LH/SF-1, PRL/Pit-1, LH/Pit-1 and PRL/SF-1 was performed, and for adenomas, single immunohistochemical staining for LH, PRL, SF-1 and Pit-1 was conducted. Table 1 shows the primary antibodies used in the present study. The experiment was conducted in accordance with the Animal Care and Use Committee of Bozo Research Center or Takeda Pharmaceutical Company Limited.

In the pars distalis from the normal rats, double immunohistochemical staining for LH/SF-1 revealed that most of the LH-positive cells were SF-1 positive, while a few cells positive for LH only (negative for SF-1) or SF-1 only (negative for LH) were also observed (Fig. 1a). Expression of Pit-1 was confirmed in all PRL cells by PRL/Pit-1 double staining (Fig. 1b). Numerous cells positive for only Pit-1 (negative for PRL) were also observed and were considered to be TSH and GH cells, which can differentiate from the Pit-1 cell lineage. No double-positive cells were observed in LH/Pit-1 (Fig. 1c) or PRL/SF-1 (Fig. 1d) double staining. From these results, it was considered that SF-1 and Pit-1 were expressed not only during the ontogenic stage but also during the adult

Received: 3 December 2012, Accepted: 25 December 2012

*Corresponding author: H Yasuno (e-mail: hironobu.yasuno@takeda.com)

©2013 The Japanese Society of Toxicologic Pathology

This is an open-access article distributed under the terms of the Creative Commons Attribution Non-Commercial No Derivatives (by-nc-nd) License <<http://creativecommons.org/licenses/by-nc-nd/3.0/>>.

Table 1. Antibodies Used in the Study

Antibody ^a	Host	Dilution	Antigen retrieval ^b	Source ^c
LH	Rabbit	1: 2000	Trypsin	Accurate Chemical & Scientific Corp.
PRL	Rabbit	1: 8000 or 4000	Trypsin	AbD Serotec
PRL	Mouse	1: 1000	Trypsin	AbD Serotec
FSH	Rabbit	1: 4000	Trypsin	AbD Serotec
GH	Mouse	1: 200	Trypsin	R&D Systems, Inc.
TSH	Rabbit	1: 2500	Trypsin	AbD Serotec
ACTH	Mouse	1: 100	Trypsin	Novocastra Laboratories Ltd.
SF-1	Mouse	1: 1000	Citric acid	Perseus Proteomics Inc.
Pit-1	Mouse	1: 100	Citric acid	BD Biosciences

^a LH, luteinizing hormone; PRL, prolactin; FSH, follicle-stimulating hormone; GH, growth hormone; TSH, thyroid-stimulating hormone; ACTH, adrenocorticotrophic hormone. ^b Trypsin, 0.1% trypsin for 37 °C at 30 minutes; citric acid, 10 mmol/L citrate buffer for 121 °C at 15 minutes. ^c Accurate Chemical & Scientific Corporation, Westbury, NY, USA; AbD Serotec, Oxford, UK; R&D Systems, Inc., Minneapolis, MN, USA; Novocastra Laboratories Ltd., Wetzlar, Germany; Perseus Proteomics Inc., Tokyo, Japan; BD Biosciences, Franklin Lakes, NJ, USA.

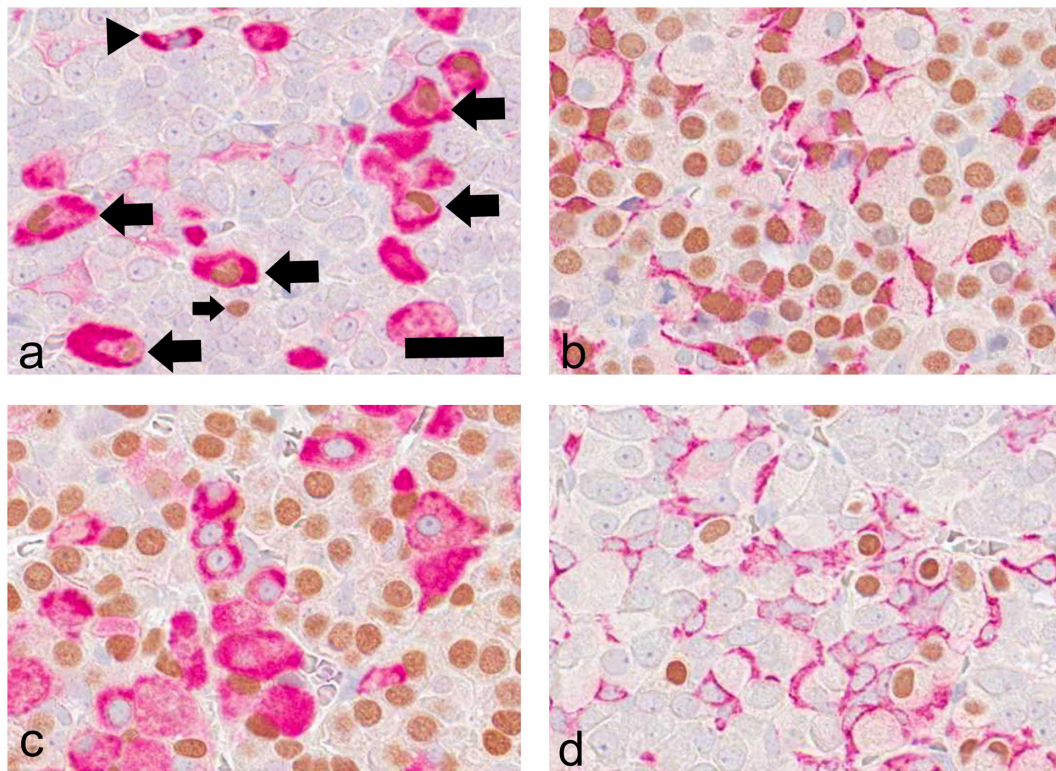

Fig. 1. Double immunohistochemical staining for LH/SF-1 (a), PRL/Pit-1 (b), LH/Pit-1 (c) and PRL/SF-1 (d) in the pars distalis from a normal rat. Red cytoplasm indicates positive for LH or PRL. Brown nuclei indicates positive for Pit-1 or SF-1. a) A number of LH-positive cells were SF-1 positive (arrows), while a few cells positive for LH only (negative for SF-1) (arrowhead) or SF-1 only (negative for LH) (small arrow) were also observed. b) Expression of Pit-1 was confirmed in all PRL cells. Numerous cells positive for Pit-1 only (negative for PRL) were also observed. c, d) No double-positive cells were observed in LH/Pit-1 and PRL/SF-1 double staining. Bar = 50 μ m.

stage.

Adenomas of the pars distalis were divided into 4 types by immunohistochemical staining for LH and PRL as follows: PRL-positive/LH-negative, LH-positive/PRL-negative, LH/PRL double-positive and LH/PRL double-negative adenomas. Table 2 shows SF-1 and Pit-1 expression in each type of adenoma. All PRL-positive/LH-negative adenomas,

the most common adenoma in this study, were positive for Pit-1 and negative for SF-1 (Fig. 2a–d) with 1 exception, which was positive for both Pit-1 and SF-1. Nine of 10 LH-positive/PRL-negative adenomas were positive for SF-1 and negative for Pit-1 (Fig. 2e–h). These results suggested that the expression of Pit-1 and SF-1 mostly corresponds to the immunoreactivity of PRL and LH, respectively. For

Table 2. SF-1 and Pit-1 Expression of Pituitary Adenomas with LH and/or PRL Immunoreactivity

SF-1/Pit-1 immunoreactivity	LH/PRL immunoreactivity			
	LH(-)/PRL(+)	LH(+)/PRL(-)	LH(+)/PRL(+)	LH(-)/PRL(-)
SF-1(-)/Pit-1(+)	25	0	5	0
SF-1(+)/Pit-1(-)	0	9	0	9
SF-1(+)/Pit-1(+)	1	0	3	0
SF-1(-)/Pit-1(-)	0	1	0	0
Total	26	10	8	9

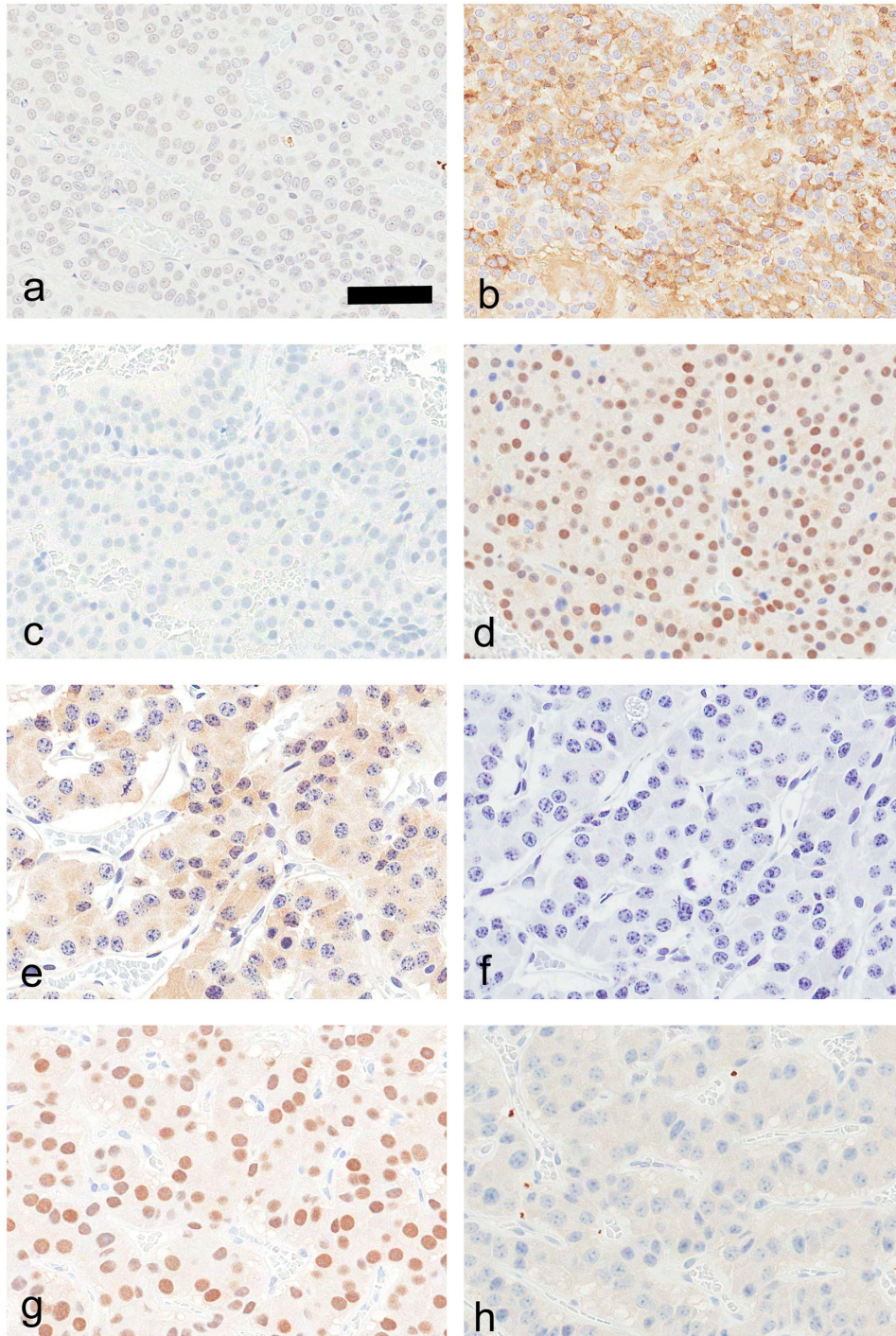

Fig. 2. Immunohistochemical staining for LH (a, e), PRL (b, f), SF-1 (c, g) and Pit-1 (d, h) in PRL-positive/LH-negative (a–d) and LH-positive/PRL-negative (e–h) adenomas. c, d) Most of the tumor cells that were PRL-positive/LH-negative were positive for Pit-1 and negative for SF-1. g, h) Most of the tumor cells that were LH-positive/PRL-negative were positive for SF-1 and negative for Pit-1. Bar = 50 μ m.

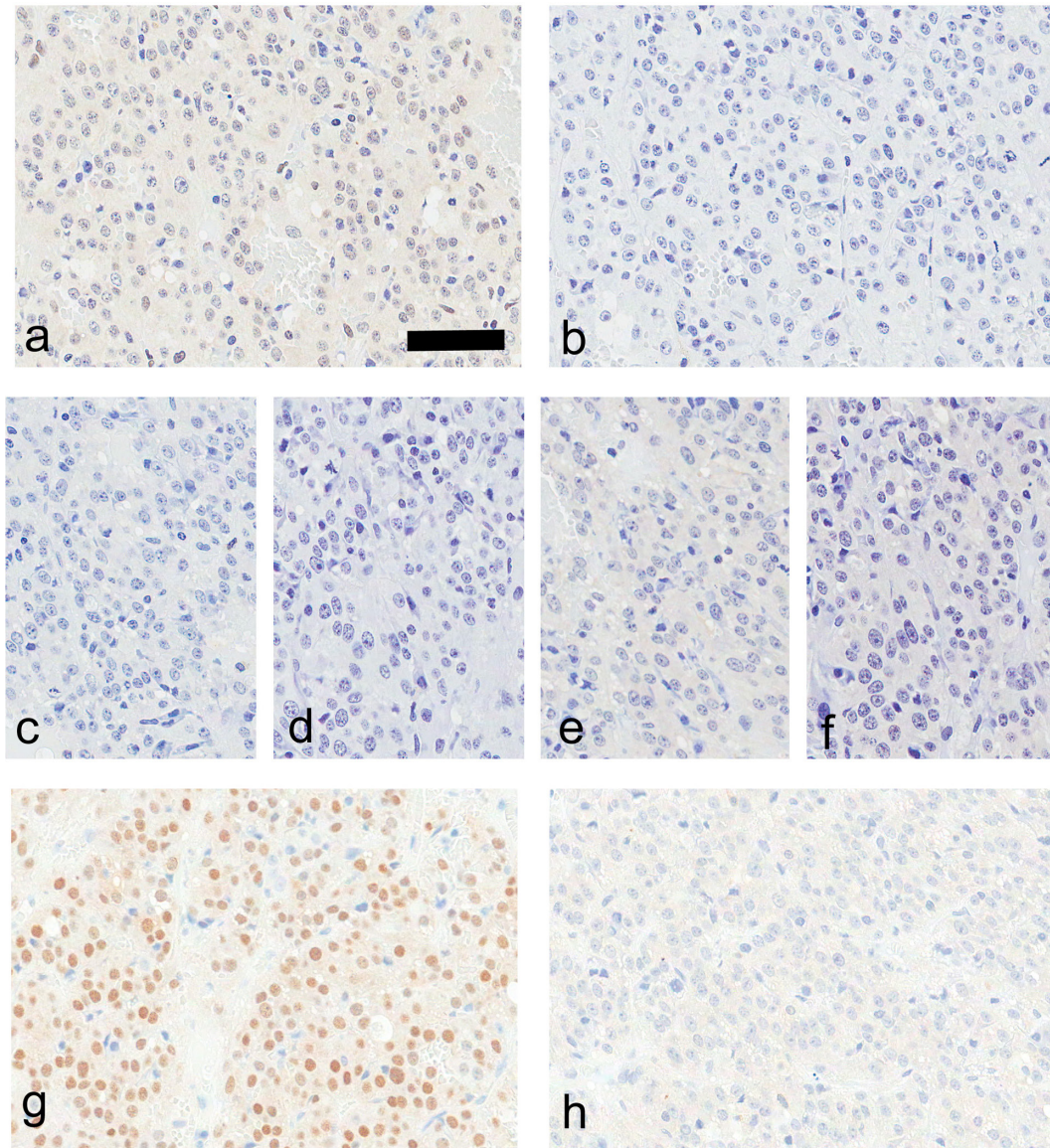

Fig. 3. Immunohistochemical staining for LH (a), PRL (b), FSH (c), GH (d), TSH (e), ACTH (f), SF-1 (g) and Pit-1 (h) in null cell adenomas. Null cell adenomas, which were negative for all anterior hormones, were positive for SF-1 and negative for Pit-1. Bar = 50 μ m.

one LH-positive/PRL-negative (SF-1/Pit-1 double negative) adenoma, further examination for other LH-inducible transcription factors such as early growth response protein 1, pituitary homeobox 1, gonadotropin-releasing hormone and DAX-1 might be necessary^{8, 9}. Eight of 53 adenomas consisted of both LH-positive regions and PRL-positive regions and were classified as LH/PRL double-positive adenomas. Additional double immunohistochemical staining for LH/PRL revealed that 7 of them had LH/PRL double-positive cells (data not shown). All these adenomas were positive for Pit-1, indicating that they were derived from PRL cells, although 3 of these adenomas also showed SF-1 expression. It was reported that LH/FSH cells could transdifferentiate into PRL cells with Pit-1 expression under pregnancy or estrogen treatment^{10, 11}. Therefore, some LH/PRL double-positive ad-

enomas might be plurihormonal adenomas originating from LH/FSH cells. Among the 53 adenomas, nine were negative for both LH and PRL (Fig 3a–b) and were diagnosed as null cell adenomas because additional immunostaining for other pituitary hormones, FSH, GH, TSH and ACTH, also gave negative results (Fig 3c–f). Interestingly, all null cell adenomas were positive for SF-1 and negative for Pit-1 (Fig. 3g–h). In humans, a large number of null cell adenomas are recognized as being of gonadotroph origin because they frequently express SF-1 and gonadotropin subunit genes, and β LH and β FSH production were confirmed *in vitro*^{4, 12, 13, 14}. It is quite likely that null cell adenomas in rats originate from the gonadotroph cell lineage as well.

From the above, we conclude that the expressions of SF-1 and Pit-1 were exclusively related to the immunoreac-

tivity of LH and PRL in rat pituitary adenomas, respectively. In addition, the null cell tumors examined in this study were considered to have originated from the gonadotroph cell lineage. This is the first report focusing on the usability of transcription factors in the classification of rat pituitary adenomas.

Acknowledgment: We would like to thank Dr. Eric Spicer for help in preparing the manuscript. Also, we wish to thank Drs. Yoshimasa Ishimura and Hisashi Anayama for their support during this work and Dr. Kazushi Okazaki for providing tumor samples.

References

- Bannasch P, and Gossner W. Pathology of Neoplasia and Preneoplasia in Rodents Volume 2. EULEP Color Atlas Shattauer, New York. 1997.
- McComb DJ, Kovacs K, Beri J, and Zak F. Pituitary adenomas in old Sprague-Dawley rats: a histologic, ultrastructural, and immunocytochemical study. *J Natl Cancer Inst.* **73**: 1143–1166. 1984. [[Medline](#)]
- Zhu X, Gleiberman AS, and Rosenfeld MG. Molecular physiology of pituitary development: signaling and transcriptional networks. *Physiol Rev.* **87**: 933–963. 2007. [[Medline](#)] [[CrossRef](#)]
- Osamura RY, Kajiya H, Takei M, Egashira N, Tobita M, Takekoshi S, and Teramoto A. Pathology of the human pituitary adenomas. *Histochem Cell Biol.* **130**: 495–507. 2008. [[Medline](#)] [[CrossRef](#)]
- Hoivik EA, Lewis AE, Aumo L, and Bakke M. Molecular aspects of steroidogenic factor 1 (SF-1). *Mol Cell Endocrinol.* **315**: 27–39. 2010. [[Medline](#)] [[CrossRef](#)]
- Dollé P, Castrillo JL, Theill LE, Deerinck T, Ellisman M, and Karin M. Expression of GHF-1 protein in mouse pituitaries correlates both temporally and spatially with the onset of growth hormone gene activity. *Cell.* **60**: 809–820. 1990. [[Medline](#)] [[CrossRef](#)]
- Simmons DM, Voss JW, Ingraham HA, Holloway JM, Broide RS, Rosenfeld MG, and Swanson LW. Pituitary cell phenotypes involve cell-specific Pit-1 mRNA translation and synergistic interactions with other classes of transcription factors. *Genes Dev.* **4**: 695–711. 1990. [[Medline](#)] [[CrossRef](#)]
- Jiang Q, Jeong KH, Horton CD, and Halvorson LM. Pituitary homeobox 1 (Pitx1) stimulates rat LHBeta gene expression via two functional DNA-regulatory regions. *J Mol Endocrinol.* **35**: 145–158. 2005. [[Medline](#)] [[CrossRef](#)]
- Ikeda Y, Swain A, Weber TJ, Hentges KE, Zanaria E, Lalli E, Tamai KT, Sassone-Corsi P, Lovell-Badge R, Camerino G, and Parker KL. Steroidogenic factor 1 and Dax-1 colocalize in multiple cell lineages: potential links in endocrine development. *Mol Endocrinol.* **10**: 1261–1272. 1996. [[Medline](#)] [[CrossRef](#)]
- Mukdsi JH, De Paul AL, Muñoz S, Aoki A, and Torres AI. Immunolocalization of Pit-1 in gonadotroph nuclei is indicative of the transdifferentiation of gonadotroph to lactotroph cells in prolactinomas induced by estrogen. *Histochem Cell Biol.* **121**: 453–462. 2004. [[Medline](#)] [[CrossRef](#)]
- Vidal S, Román A, Oliveira MC, De La Cruz LF, and Moya L. Simultaneous localization of Pit-1 protein and gonadotropins on the same cell type in the anterior pituitary glands of the rat. *Histochem Cell Biol.* **110**: 183–188. 1998. [[Medline](#)] [[CrossRef](#)]
- Asa SL, Gerrie BM, Singer W, Horvath E, Kovacs K, and Smyth HS. Gonadotropin secretion in vitro by human pituitary null cell adenomas and oncocytomas. *J Clin Endocrinol Metab.* **62**: 1011–1019. 1986. [[Medline](#)] [[CrossRef](#)]
- Asa SL, Cheng Z, Ramyar L, Singer W, Kovacs K, Smyth HS, and Muller P. Human pituitary null cell adenomas and oncocytomas in vitro: effects of adeno-hypophysiotropic hormones and gonadal steroids on hormone secretion and tumor cell morphology. *J Clin Endocrinol Metab.* **74**: 1128–1134. 1992. [[Medline](#)] [[CrossRef](#)]
- Asa SL, Bamberger AM, Cao B, Wong M, Parker KL, and Ezzat S. The transcription activator steroidogenic factor 1 is preferentially expressed in the human pituitary gonadotroph. *J Clin Endocrinol Metab.* **81**: 2165–2170. 1996. [[Medline](#)] [[CrossRef](#)]