CASE REPORT

Recurrent pain abdomen following appendectomy: Stump Appendicitis, a surgeon's dilemma

Tuhin Shah, Rakesh Kumar Gupta, Rikesh Jung Karkee & Chandra Shekhar Agarwal

Department of Surgery, BPKIHS, Dharan, Nepal

Correspondence

Tuhin Shah, Department of Surgery, BPKIHS, Dharan. Tel: +977-9841427401; E-mail: dr.tuhinshah@gmail.com

Funding Information

No sources of funding were declared for this study.

Received: 5 August 2016; Accepted: 25 November 2016

Clinical Case Reports 2017; 5(3): 215-217

doi: 10.1002/ccr3.781

Introduction

Acute appendicitis is the commonest surgical operation, and appendectomy forms a major bulk of the emergency surgery performed in the emergency room. Although stump appendicitis is a complication of appendectomy, it is rare, while wound infection, pelvic abscess, and adhesive bowel obstruction are more commonly seen among others. We clinicians do not consider stump appendicitis as a differential diagnosis when evaluating a patient with right lower abdomen pain who has undergone appendectomy in the past. Here, a 35-year female with stump appendicitis is described, with a previous history of appendectomy.

Case History/Examination

A 35-year female presented to our hospital with recurrent pain in right lower abdomen for 4 months which had increased in intensity in the last 24 h. She used to have on and off passage of altered blood in stool during previous attacks of pain but absent on this presentation. She had undergone open appendectomy four-and-half months back at another center. Her last pain episode was 1 month ago and was diagnosed as ileocolic intussusception and

Key Clinical Message

Although there are many causes of pain right lower abdomen, stump appendicitis should always strike a clinician in postappendectomy patients even if it is a rare diagnosis. Here, we are discussing a 35-year female with stump appendicitis who underwent completion appendectomy.

Keywords

Acute appendicitis, completion appendectomy, stump appendicitis.

was managed conservatively, at another center without an adverse outcome.

On clinical examination, the patient was afebrile and her vital signs were otherwise normal. Physical examination revealed a tender mass in right iliac fossa of $3 \times 2 \text{ cm}^2$ without evidence of guarding, rebound tenderness, or other peritoneal signs. Routine laboratory studies were remarkable for a WBC count of 10,000/ mm³ with 88% neutrophils. Urinalysis was negative.

An ultrasound of the abdomen and pelvis was performed which showed invagination of one bowel loop into another bowel loop with characteristic target sign which suggested the preoperative diagnosis of ileocolic intussusception. Exploratory laparotomy with a lower midline incision was performed under general anesthesia. The operative findings were adhered inflamed omentum forming a lump over the ileocecal junction with inflamed surrounding mesentery and acutely inflamed stump of appendix (~2 cm). Rest of the bowel was normal. As shown in Figures 1 and 2, completion appendectomy was performed and the postoperative period was uneventful, and on postoperative day 4, the patient was discharged. Her histopathological report showed acutely inflamed appendix, and she is asymptomatic till date.

© 2017 The Authors. Clinical Case Reports published by John Wiley & Sons Ltd.

This is an open access article under the terms of the Creative Commons Attribution-NonCommercial License, which permits use, distribution and reproduction in any medium, provided the original work is properly cited and is not used for commercial purposes.

Discussion

Acute appendicitis is the commonest abdominal surgical emergency encountered by a general surgeon [1]. It is a clinical diagnosis, and the patient usually presents with periumbilical pain that radiates to the right lower abdomen [2]. But then, it always poses a dilemma when a patient with a history of appendectomy presents with right iliac fossa pain.

The first appendectomy was performed in 1735 by Claudius Amyand, and in 1886, Reginald Fitz described the clinicopathological features, while Rose described stump appendicitis for the first time in 1945 [3]. There is a whole list of complications following appendectomy, the common ones being wound infection and pelvic abscesses [4].

Stump appendicitis is defined as a rare complication following appendectomy caused by inflammation of the

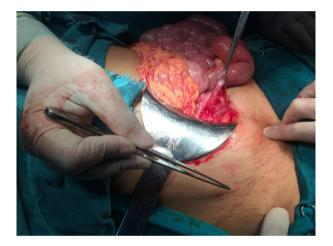

Figure 1. Operative finding showing stump appendicitis and the previous scar.

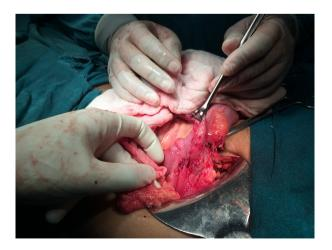

Figure 2. Stump appendicitis with ileocecal junction in view.

residual portion of the appendix left behind. The clinical presentation of stump appendicitis is similar to that of acute appendicitis [5]. Stump appendicitis has an incidence of one in 50,000 cases [6]. Clinically, these patients have the symptoms and signs similar to appendicitis. Stump appendicitis poses a dilemma if the clinician is not aware of this uncommon presentation.

Stump appendicitis is associated with late diagnosis and therefore has higher rate of perforation with increased morbidity [7]. The factors leading to stump appendicitis can be either anatomical or surgical. Anatomically, it can be retrocecal in position posing difficulty [8]. While the surgical factors include inadequate identification of the base of appendix because of local inflammation, difficult dissection or leaving a long stump behind due to fear of injury to cecum [9]. This can be seen in either open or laparoscopic approach [10, 11].

Generally, adequate visualization of the appendix base and the ileocecal region and a stump of <5 mm reduces the risk of stump appendicitis [12, 13]. Although stump appendicitis is thought to be a recent phenomenon that is mainly seen in laparoscopically performed appendectomies [14], the literature shows that 66% of stump appendicitis occurred after open appendectomy [15].

A preoperative diagnosis can be made by USG and CT scan [16]. However, USG is user dependent and a high suspicion for stump appendicitis is required. While CT scan is said to be superior to USG [17], but in a developing country like Nepal, CT scan is not readily available and relatively expensive to be done routinely. Also, laparoscopy has an important role in the diagnosis and has therapeutic value [18].

However, in our patient, stump appendicitis was an intraoperative diagnosis. We were misled by the previous history of appendectomy and USG finding of intussusception at this presentation. But intraoperatively, on finding omental lump over the ileocecal junction with an inflamed appendicular stump clenched the diagnosis of stump appendectomy. We then performed completion appendectomy, and the postoperative period was uneventful. The patient is asymptomatic since.

The treatment of choice is completion appendectomy, either open or laparoscopically [19]. Sometimes ileocolic resection may be required depending on the clinical presentation and inflammation around ileocecal region [20].

Conclusion

Although stump appendicitis is a rare complication after appendectomy, either open or laparoscopically, a clinician should keep in mind this possibility as the cause of right lower abdomen pain in a patient with previous history of appendectomy because of the increased risk of perforation and misdiagnosis.

Acknowledgment

The abstract titled: Recurrent pain abdomen following appendectomy: stump appendicitis, a surgeon's dilemma by Tuhin Shah, Rakesh Gupta, Rikesh Jung Karkee, and Chandra Shekhar Agarwal has been published in the Abstract Journal for General Surgery, ANZ J. Surg. 2016; 86 (S1) 62.

Authorship

TS and RKG: participated in study conception and design. TS: involved in acquisition of data. TS and RJK: analyzed and interpreted the data. TS, RKG, and CSA: drafted the manuscript. TS, RKG, and RJK: performed critical revision.

Conflict of Interest

None declared.

References

- 1. Humes, DJ, Simpson J. 2006. Acute appendicitis. *BMJ* 333 (7567):530–534.
- Kozol, R. A., D. L. Farmer, S. D. Tennenberg, and M. Mulligan. 1999. Surgical pearls. FA Davis, Philadelphia.
- 3. Rose, T. 1945. Recurrent appendiceal abscess. Med. J. Aust. 32:659–662.
- 4. Cama, J. K. 2010. Recurrent abdominal pain post appendectomy: a rare case. Pac. Health Dialog 16:78–81.
- 5. Aschkenasy, M. T., and F. J. Rybicki. 2005. Acute appendicitis of the appendiceal stump. J. Emerg. Med. 28:41–43.

- 6. Harris, C. R. 1989. Appendiceal stump abscess ten years after appendectomy. Am. J. Emerg. Med. 7:411-412.
- Roche-Nagle, G., C. Gallagher, C. Kilgallen, and M. Caldwell. 2005. Stump appendicitis: a rare but important entity. Surgeon 3:53–54.
- Clark, J., and N. Theodorou. 2004. Appendicitis after appendicectomy. J. R. Soc. Med. 97:543–544.
- Mangi, A. A., and D. L. Berger. 2000. Stump appendicitis. Am. Surg. 66:739–741.
- 10. Werbin, N. 2005. Unfinished surgery. Harefuah 144:894-908.
- Roberts, K. E., L. F. Starker, A. J. Duffy, and R. L. Bell. 2011. Stump appendicitis: a surgeon's dilemma. JSLS 15:373–378.
- Humes, D. J., and J. Simpson. 2006. Acute appendicitis. BMJ 333:530–534.
- Bickell, N. A., A. H. Jr Aufses, M. Rojas, and C. Bodian.
 2006. How time affects the risk of rupture in appendicitis. J. Am. Coll. Surg. 202:401–406.
- Greenberg, J. J., and T. J. Esposito. 1996. Appendicitis after laparoscopic appendectomy: a warning. J. Laparoendosc. Surg. 6:185–187.
- 15. Liang, M. K., H. G. Lo, and J. L. Marks. 2006. Stump appendicitis: a comprehensive review of literature. Am. Surg. 72:162–166.
- 16. Puylaert, J. B. 1986. Acute appendicitis: US evaluation using graded compression. Radiology 158:355–360.
- 17. Ishikawa, H. 2003. Diagnosis and treatment of Acute Appendicitis. JMAJ 46:217–221.
- Watkins, B. P., S. N. Kothari, and J. Landercasper. 2004. Stump appendicitis: case report and review. Surg. Laprosc. Endosc. Percutan. Tech. 14:167–171.
- O'Leary, D. P., E. Myers, J. Coyle, and I. Wilson. 2010. Case report of recurrent acute appendicitis in a residual tip. Cases J. 3:14.
- 20. De, U., and K. De Krishna. 2004. Stump appendicitis. J. Indian Med. Assoc. 102:329.