



Consideration of Therapeutic Plasma Exchange in Association With Inflammatory Lesions in ANCA-Associated Glomerulonephritis: A Real-World Retrospective Study From a Single Center

OPEN ACCESS

Edited by:

Haner Direskeneli, Marmara University, Turkey

Reviewed by:

Vladimir Tesar, Charles University, Czechia Luis Felipe Flores-Suárez, Instituto Nacional de Enfermedades Respiratorias-México (INER), Mexico

*Correspondence:

Björn Tampe bjoern.tampe@med.uni-goettingen.de

[†]These authors have contributed equally to this work and share senior authorship

Specialty section:

This article was submitted to Autoimmune and Autoinflammatory Disorders, a section of the journal Frontiers in Immunology

Received: 23 December 2020 Accepted: 01 June 2021 Published: 17 June 2021

Citation:

Tampe D, Ströbel P, Korsten P, Hakroush S and Tampe B (2021) Consideration of Therapeutic Plasma Exchange in Association With Inflammatory Lesions in ANCA-Associated Glomerulonephritis: A Real-World Retrospective Study From a Single Center. Front. Immunol. 12:645483. doi: 10.3389/fimmu.2021.645483 Désirée Tampe¹, Philipp Ströbel², Peter Korsten¹, Samy Hakroush^{2†} and Björn Tampe^{1*†}

¹ Department of Nephrology and Rheumatology, University Medical Center Göttingen, Göttingen, Germany, ² Institute of Pathology, University Medical Center Göttingen, Göttingen, Germany

Anti-neutrophil cytoplasmic antibody (ANCA)-associated vasculitis (AAV) is a systemic vasculitis, most frequently presenting as microscopic polyangiitis (MPA) or granulomatosis with polyangiitis (GPA). Pathogenic ANCAs trigger a deleterious immune response resulting in pauci-immune necrotizing and crescentic glomerulonephritis (GN). Standard therapeutical regimens include aggressive immunosuppressive therapy. Since some patients require renal replacement therapy (RRT) despite intensive immunosuppressive therapy, additional therapeutic plasma exchange (PEX) to deplete pathogenic ANCAs has been recommended but its value has recently been questioned. Because therapeutic decision making is crucial in these critically ill patients, we here aimed to identify inflammatory lesions in association with PEX consideration in a retrospective study from a single center tertiary hospital in a real-world population of 46 patients with severe AAV requiring intensive care treatment. The decision to consider PEX was more likely in patients with need for intensive care treatment and severe renal dysfunction. In contrast, short-term outcomes did not depend on clinical, or laboratory characteristics assessed at admission. Histopathological analysis confirmed active disease reflected by increased glomerular necrosis and crescents, but these histopathological findings did not associate with short-term outcome either. Interestingly, only increased global glomerular sclerosis in renal biopsies associated with a detrimental short-term outcome. In conclusion, our study investigated determinants for the consideration of therapeutic PEX in patients with severe AAV requiring intensive care treatment. This aspect underscores the need for renal biopsy and requires further investigation in a prospective controlled setting for therapeutic decision making especially in patients with severe AAV requiring intensive care treatment, especially important for treating intensivists.

Keywords: autoimmune diseases, ANCA-associated glomerulonephritis, therapeutic plasma exchange, acute kidney injury, renal replacement therapy, intensive care treatment, inflammatory lesions

INTRODUCTION

Anti-neutrophil cytoplasmic antibody (ANCA)-associated vasculitis (AAV) is a systemic vasculitis, which most frequently presents as microscopic polyangiitis (MPA) or granulomatosis with polyangiitis (GPA) (1). Renal involvement is a common and severe complication of AAV as it can cause requirement of renal replacement therapy (RRT), end-stage renal disease (ESRD) or death (2, 3). Pathogenic ANCAs trigger a deleterious immune response resulting in pauci-immune necrotizing and crescentic glomerulonephritis (GN), a typical manifestation of glomerular injury in AAV (4). Standard therapeutical regimens include aggressive immunosuppressive therapy to improve outcome in severe AAV (5). Since some patients require RRT despite intensive immunosuppressive therapy, additional therapeutic plasma exchange (PEX) to deplete pathogenic ANCAs has been recommended in patients with severe deterioration of kidney function due to rapidly progressive glomerulonephritis in new onset or relapse of disease, and for the treatment of severe diffuse alveolar hemorrhage (5-9). The MEPEX trial demonstrated that when compared with intravenous methylprednisolone, PEX increased the rate of renal recovery in AAV that presented with severe deterioration of kidney function (9). However, long-term outcomes (death or ESRD) did not differ among treatment groups (10). These observations were recently confirmed by the largest clinical trial of AAV to date (PEXIVAS), reporting no long-term benefit in outcomes (death or ESRD) of patients who received PEX in addition to standard immunosuppressive therapy (11). However, inclusion of patients with less severe renal dysfunction may limit the trial's ability to apply these findings in a subgroup of critically ill patients with severe deterioration of kidney function at risk for requirement of RRT and death which we regularly see at our center. Indeed, PEXIVAS seems to confirm data from MEPEX that PEX, at least temporarily, can reduce the risk of ESRD, which is especially important for treating intensivists (11). Because therapeutic decision making is crucial in these critically ill patients, we here aimed to identify determinants for PEX consideration in a retrospective study from a single center tertiary hospital in a previously described real-world population of severe AAV requiring intensive care treatment.

METHODS

Study Population

A total number of 46 patients with biopsy-proven AAV at the University Medical Center Göttingen were retrospectively included between 2015 and 2020, the patient cohort has, in part, previously been described (12–15). While no formal approval was required for the use of routine clinical data, a favorable ethical opinion was granted by the local Ethics committee (nos. 22/2/14 and 28/9/17). A detailed Strengthening the Reporting of Observational Studies in Epidemiology (STROBE) flow chart of patient disposition is shown in **Figure 1**, the patient cohort with severe AAV requiring intensive care treatment has previously been described (12). Medical records were used to obtain data on age, sex, diagnosis (MPO or PR3) and laboratory results (serum creatinine, C-reactive protein/CRP, urinary albumin/creatinine ratio). The estimated glomerular filtration rate (eGFR) was calculated using the Chronic Kidney Disease Epidemiology Collaboration (CKD-EPI) equation (16).

Definitions

At admission, the Birmingham Vasculitis Activity Score (BVAS) version 3 was calculated as described previously (17). The BVAS is assessed on a scale of 0 to 63, with a score of 0 indicating the absence of disease activity and higher scores indicating active disease. The simplified acute physiology score (SAPS) II was calculated according to published guidelines (18). Requirement of intensive care treatment was defined by admission to the intensive care unit (ICU) or intermediate care unit (IMC) and calculated by the time from admission to relocation to a non-ICU/non-IMC medical ward. All patients required critical care treatment >24 h, RRT was performed intermittently in all cases. Indications for RRT included serum creatinine \geq 500 µmol/L, severe electrolyte or acid-base abnormalities, volume overload or uremic encephalopathy. RRT was terminated when the eGFR surpassed 15 ml/min/1.73 m² in the absence of hyperkalemia, heart failure, edema or uremic encephalopathy. Pulmonary hemorrhage was mild in all cases without requirement for mechanical ventilation.

Renal Histopathology

Two renal pathologists (PS and SH) independently evaluated kidney biopsies and were blinded to data analysis. Within a renal biopsy specimen, each glomerulus was scored separately for the presence of necrosis, crescents and global sclerosis. Consequently, the percentage of glomeruli with any of these features was calculated as a fraction of the total number of glomeruli in each renal biopsy. Apart from these categories, the degree of interstitial fibrosis/tubular atrophy (IF/TA) was quantified. Based on these scorings, histopathological subgrouping according to Berden et al. (focal, crescentic, mixed or sclerotic class) and ARRS according to Brix et al. (low, medium or high risk) were performed (19, 20). Renal biopsies were also evaluated analogous to the Banff scoring system for allograft pathology (21).

Remission Induction Therapy

PEX was administered during the induction period at the discretion of the treating physicians. Glucocorticoids (GCs) were administered either as intravenous pulse therapy or orally with a tapering schedule. Choice of further remission induction therapy was dependent on previous regimens and individual patients with preference for cyclophosphamide (CYC) in patients with severe deterioration of kidney function, a higher likelihood to choose rituximab (RTX) in younger patients with toxicity of CYC being the main reason for this choice (22). RTX was administered as four intravenous doses at 375 mg/m² every week, RTX was not administered within 48 h before PEX treatment. As per our practice, PEX treatment was scheduled at least 48 h after RTX administration to avoid interference with the rapid immunosuppressive effects of RTX on circulating CD19-positive/CD20-positive lymphocytes as described previously

PEX in Severe ANCA GN

(23, 24). CYC was administered as three intravenous doses up to 15 mg/kg every two weeks followed by one infusion every three weeks for three to six months, adjusted for age and renal function according to the CYCLOPS protocol (25). Combination therapy was administered as four intravenous doses at 375 mg/m² RTX every week and two intravenous doses at 15 mg/kg CYC during the first and third RTX infusion. Prophylaxis to prevent pneumocystis (carinii) jiroveci infection was administered according to local practice.

Statistical Methods

Variables were tested for normal distribution using the Shapiro-Wilk test. Non-normally distributed continuous variables are expressed as median and interquartile range (IQR), categorical variables are presented as frequency and percentage. Statistical comparisons were not formally powered or prespecified. For group comparisons, the Mann–Whitney U-test was used to determine differences in medians. Non-parametric betweengroup-comparisons were performed with Pearson's Chi-square test. Data analyses were performed with GraphPad Prism (version 8.4.3 for MacOS, GraphPad Software, San Diego, California, USA).

RESULTS

At the discretion of the treating physicians, 18/46 (39.1%) patients with severe AAV received PEX (**Figure 1**). First, we analyzed clinical and laboratory characteristics at presentation for an association with the decision to initiate therapeutic PEX treatment. Our data revealed that the choice to consider PEX was more likely in patients with the need for intensive care treatment, severe renal dysfunction, requirement of RRT and

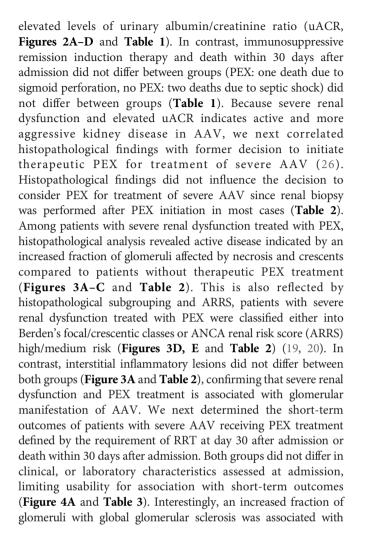

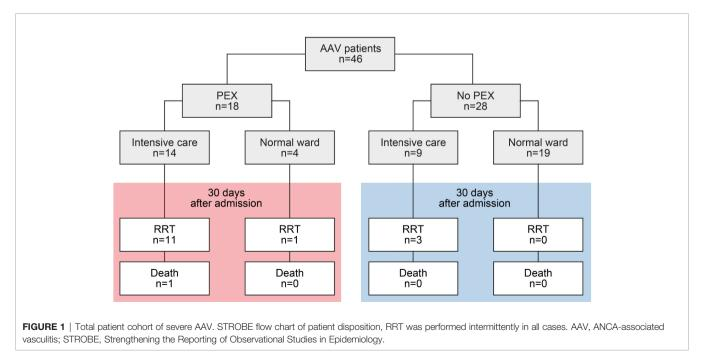

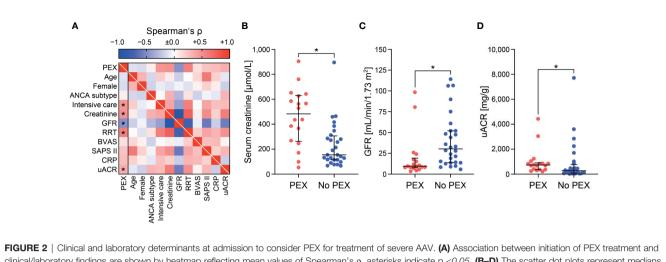

clinical/laboratory findings are shown by heatmap reflecting mean values of Spearman's ρ , asterisks indicate $\rho < 0.05$. (**B-D**) The scatter dot plots represent medians and IQR with individual data points summarizing association between initiation of PEX treatment and indicated clinical/laboratory findings, Mann–Whitney U-test was used to determine differences in medians and asterisks indicate $\rho < 0.05$. AAV, ANCA-associated vasculitis; ANCA, anti-neutrophil cytoplasmic antibodies; BVAS, Birmingham Vasculitis Activity Score; CRP, C-reactive protein; GFR, glomerular filtration rate (CKD-EPI); IQR, interquartile range; PEX, therapeutic plasma exchange; RRT, renal replacement therapy; SAPS II, simplified acute physiology score II; uACR, urinary albumin/creatinine ratio.

TABLE 1 | Characteristics of patients: PEX versus no PEX in severe AAV.

	PEX (n = 18)	No PEX (n = 28)	P value
Median sessions of PEX (IQR)—no.	5 (5–5.5)	NA	
Clinical data			
Median age (IQR)—years	62 (52.3–70)	69 (52–76)	0.4506
Female sex—no. (%)	6 (33.3)	13 (46.4)	0.3787
ANCA subtype MPO/PR3-no. (%)	10/8 (55.6/44.4)	14/14 (50/50)	0.7128
History of vasculitis—no. (%)	1 (2.2)	5 (10.9)	0.2266
Intensive care treatment-no. (%)	14 (77.8)	9 (32.1)	0.0025
Median intensive care treatment (IQR)-days	4 (1.5–8)	0 (0–2.75)	0.0012
Death within 30 days after admission-no. (%)	1 (5.6)	2 (7.1)	0.8315
Renal injury			
Median serum creatinine (IQR)—µmol/L	483 (263–631)	155 (114–306)	0.0008
Serum creatinine ≥500 µmol/L—no. (%)	9 (50)	1 (3.6)	0.0002
Median GFR (IQR)-ml/min/1.73 m ²	9.6 (7.7–19.2)	30.4 (13.9–52.1)	0.0011
RRT—no. (%)	12 (66.7)	3 (10.7)	<0.0001
Median RRT (IQR)-days	4 (0-11.8)	0 (0–0)	0.0002
Extrarenal manifestations			
Pulmonary hemorrhage-no. (%)	3 (16.7)	3 (10.7)	0.5585
Skin involvement-no. (%)	3 (16.7)	5 (17.9)	0.9172
Disease activity			
Median BVAS (IQR)-points	18 (16–20.5)	18 (15–20.8)	0.4482
Median SAPS II at admission (IQR)-points	26 (24–33)	22 (19-31.8)	0.1086
Median CRP (IQR)-mg/L	71.4 (42.4–178)	35.2 (10.7–100)	0.0662
Median uACR (IQR)-mg/g	728 (362-904)	273 (99.3–760)	0.0187
Remission induction therapy			
Intravenous steroid pulse-no. (%)	14 (77.8)	21 (75)	
Oral GCs—no. (%)	18 (100)	28 (100)	
RTX—no. (%)	5 (27.8)	11 (39.3)	
CYC-no. (%)	9 (50)	15 (53.6)	
RTX/CYC—no. (%)	4 (22.2)	2 (7.1)	
Follow-up		× *	
Median follow-up (IQR)-days	468 (215–798)	221 (66–445)	0.0697
RRT—no. (%)	3 (16.7)	2 (7.1)	0.3112
Death-no. (%)	0 (0)	0 (0)	

For group comparisons, the Mann–Whitney U-test was used to determine differences between medians. Non-parametric between-group-comparisons were performed with Pearson's Chi-square test. Bold indicates statistically significant values at group level. ANCA, anti-neutrophil cytoplasmic antibodies; BVAS, Birmingham Vasculitis Activity Score; CRP, C-reactive protein; GFR, glomerular filtration rate (CKD-EPI); IF/TA, interstitial fibrosis/tubular atrophy; IQR, interquartile range; MPO, myeloperoxidase; NA, not applicable; No., number; PEX, therapeutic plasma exchange; PR3, proteinase 3; RRT, renal replacement therapy; RTX, rituximab; SAPS II, simplified acute physiology score II; uACR, urinary albumin/creatinine ratio.

TABLE 2 | Renal histopathological findings: PEX versus no PEX in severe AAV.

	PEX (n = 18)	No PEX (n = 28)	P value
Initiation of PEX before kidney biopsy-no. (%)	13 (72.2)	NA	
Initiation of PEX before kidney biopsy-days (IQR)	5 (0.5–9.5)	NA	
Renal histology			
Median total glomeruli (IQR)—no.	13 (8.75–17.3)	17 (11.3–31)	0.0586
Median normal glomeruli (IQR)—%	34.3 (11.6–2.3)	55.4 (36.5–7.6)	0.0558
Median glomerular necrosis (IQR)—%	42.5 (11.6–70)	10 (0–26)	0.0119
Median glomerular crescents (IQR)—%	44.6 (18.3–70)	27.9 (4.6-51.4)	0.0364
Median glomerular sclerosis (IQR)-%	0 (0–18.9)	9.2 (0-29.9)	0.1755
Banff lesion			
Interstitial inflammation: i (IQR)—score	0 (0–0.25)	0 (0–0)	0.7010
Tubulitis: t (IQR)-score	1 (0–1)	0 (0-1)	0.2375
Arteritis: v (IQR)-score	0 (0-1)	0 (0-1)	0.9999
Glomerulitis: g (IQR)-score	2 (0-2)	2 (1–2)	0.7221
Interstitial fibrosis: ci (IQR)-score	2 (1–2.25)	1 (1–2)	0.2470
Tubular atrophy: ct (IQR)—score	1 (1–2)	1 (1–2)	0.7645
Arteriolar hyalinosis ah (IQR)-score	0 (0–1.75)	0 (0-1)	0.7510
Peritubular capillaritis: ptc (IQR)-score	0 (0–0)	0 (0–0)	0.6344
Total inflammation: ti (IQR)-score	1 (0–1)	1 (0–1)	0.3317
Inflammation in IFTA: <i>i-IFTA</i> (IQR)—score	2 (1–3)	2 (1–3)	0.5706
Tubulitis in IFTA: <i>t-IFTA</i> (IQR)—score	1 (0.75–1)	1 (0-1)	0.2252
Histopathological subgrouping			
Sclerotic class-no. (%)	2 (11,1)	1 (3.6)	
Focal class—no. (%)	7 (38.9)	16 (57.1)	
Crescentic class-no. (%)	9 (50)	6 (21.4)	
Mixed class-no. (%)	O (O)	5 (17.9)	0.0540
ARRS		. ,	
High risk—no. (%)	4 (22.2)	3 (10.7)	
Medium risk—no. (%)	10 (55.6)	9 (32.1)	
Low risk—no. (%)	4 (22.2)	16 (57.1)	0.0646

For group comparisons, the Mann–Whitney U-test was used to determine differences between medians. Non-parametric between-group-comparisons were performed with Pearson's Chi-square test. Bold indicates statistically significant values at group level. AAV, ANCA-associated vasculitis; ARRS, ANCA renal risk score; IF/TA, interstitial fibrosis/tubular atrophy; IQR, interquartile range; No., number; PEX, therapeutic plasma exchange.

detrimental short-term outcomes (RRT/death, **Figures 4A, B** and **Table 3**). Berden's histopathological subgrouping into sclerotic class along with ARRS high/medium risk classification identified patients for a detrimental short-term disease course (**Figures 4C, D** and **Table 3**), both considered to also show poorest long-term renal survival rates (19, 20). These findings indicate that although the decision to consider PEX in severe AAV was more likely in patients with severe renal dysfunction and active disease confirmed by histopathological analysis, there was no association of any clinical, laboratory or histopathological parameter for active disease with short-term outcomes. Although the choice for therapeutic PEX treatment in severe AAV did not associate with global glomerular sclerosis, this latter histopathological finding was associated with short-term outcomes.

DISCUSSION

According to current recommendations, therapeutic PEX should be considered for AAV patients with severe deterioration of kidney function (serum creatine levels >500 μ mol/L due to rapid-progressive GN in new onset or relapse of disease) and for the treatment of severe diffuse alveolar hemorrhage (6). It has been assumed that severe deterioration of renal function is associated with extensive amounts of chronic lesions for which PEX treatment

would not likely be successful. However, recent studies revealed that the majority of patients presenting with severe kidney dysfunction have extensive acute lesions and that a significant number of patients benefit from PEX treatment (27). Most biopsies in patients with severe deterioration of kidney function had extensive acute lesions with crescents and necrosis, whereas the amount of global glomerular sclerosis was relatively low. Recently, the largest clinical trial of AAV to date (PEXIVAS) indicated no long-term improvement in renal outcomes (death or ESRD) of patients who received PEX in addition to standard immunosuppressive therapy (11). However, it is possible that treating intensivists were reluctant to enroll the most critically ill patients because of random assignment to the no PEX regimen, thus creating a selection bias. Therefore, inclusion of patients with less severe renal dysfunction may limit the trial's ability to apply these findings to a subgroup of critically ill patients with severe deterioration of kidney function which we regularly see at our center (28). The largest trial performed in AAV with severe deterioration of kidney function (MEPEX) recruited patients with either a serum creatine >500 µmol/L or requirement of RRT (9). Therapeutic PEX appeared to prevent ESRD or death at 3 months, but long-term follow-up data revealed no statistically significant benefit for PEX treatment (9, 10). However, short-term outcomes are especially important for intensivists because a subgroup of patients with severe AAV need intensive care treatment at risk for

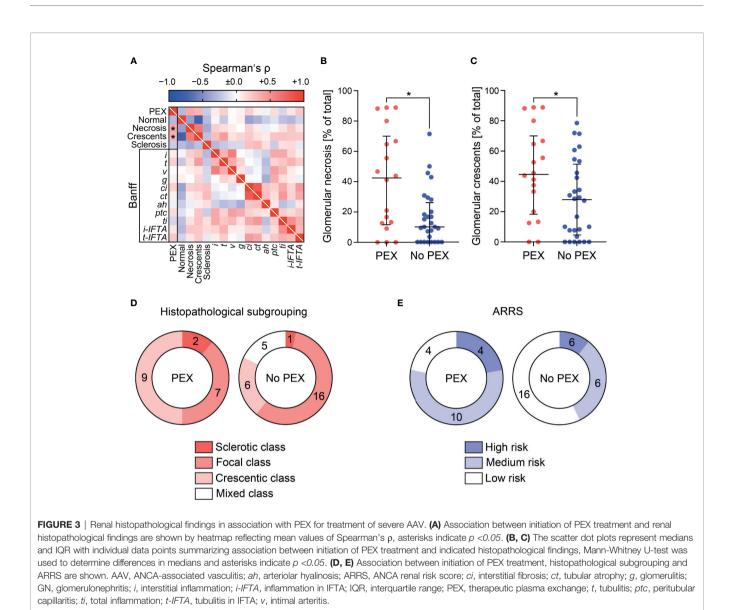

requirement of RRT and death. Here, we provide the first study to address choice for therapeutic PEX in a real-world population of patients with severe AAV requiring intensive care treatment, especially important for treating intensivists. We here identified inflammatory lesions associated with severe renal dysfunction and PEX treatment in a retrospective study from a single center tertiary hospital of previously described patients with severe AAV requiring intensive care treatment (12). The decision to consider PEX was more likely in patients with need for intensive care treatment and severe renal dysfunction. In contrast, short-term outcome did not associate with clinical or laboratory characteristics assessed at admission. Histopathological analysis confirmed active disease reflected by increased glomerular necrosis and crescents, also reflected by histopathological subgrouping and ARRS (19, 20). In contrast, interstitial inflammatory lesions did not differ between both groups, confirming that severe renal dysfunction and PEX treatment is associated with glomerular manifestation of AAV. This

is in line with our previous observation that the short-term renal outcome was associated with active glomerular lesions reflected by a lower fraction of normal glomeruli, increased glomerular necrosis and crescents (12). Conversely, only an increased fraction of glomeruli affected by global glomerular sclerosis in renal biopsies associated with a detrimental short-term outcome in patients with severe AAV receiving PEX treatment. Again, this is in line with our previous observation that presence of global glomerular sclerosis showed the strongest inverse relationship with short-term renal outcome in critically ill patients with AAV requiring intensive care treatment (12). Furthermore, these observations are in line with previous reports that chronic lesions, in both the glomerular and the interstitial compartments, are inversely correlated with renal recovery in AAV (29). Particularly, glomerular sclerosis and arteriosclerosis correlated with dialysis-dependent ESRD at one year follow-up in patients requiring RRT at diagnosis (29). It has been assumed that severe renal dysfunction is associated with

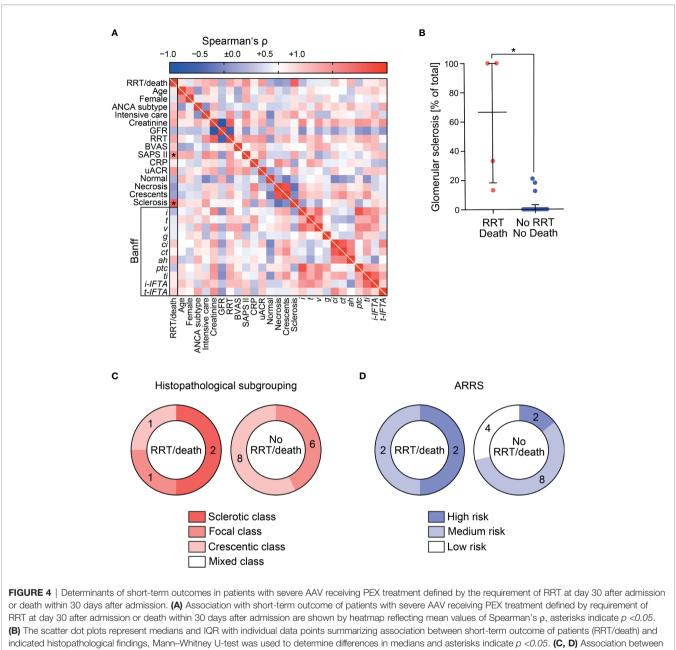

short-term outcome of patients (RRT/death), histopathological subgrouping and ARRS are shown. AAV, ANCA-associated vasculitis; ANCA, anti-neutrophil cytoplasmic antibodies; BVAS, Birmingham Vasculitis Activity Score; CRP, C-reactive protein; GFR, glomerular filtration rate (CKD-EPI); IF/TA, interstitial fibrosis/ tubular atrophy; IQR, interquartile range; PEX, therapeutic plasma exchange; RRT, renal replacement therapy; SAPS II, simplified acute physiology score II; uACR, urinary albumin/creatinine ratio.

excessive scarring and that aggressive immunosuppressive therapy including PEX cannot be successful in all AAV cases (8). This could be on part explained by the irreversibility of chronic lesions despite aggressive immunosuppressive therapy. However, AAV cases with low numbers of normal glomeruli and treated with therapeutic PEX may still recover from RRT (29). Our findings that renal biopsy findings enable to confirm both, active disease and scarring, further support early conduction of a renal biopsy whenever possible (28–32). The main limitations of our study are its retrospective design, different regimens of remission induction, the small patient number, influence of therapeutic PEX on histopathological findings because PEX treatment was initiated before renal biopsy in most cases, and limited data on long-term renal survival rates. Nevertheless, the number of critically ill patients with AAV at our center is considerable and our study identified determinants for the consideration of therapeutic PEX in patients with severe AAV requiring intensive care treatment

TABLE 3	Characteristics of	of patients	receiving	PEX: short-term	outcome within	30 days.
TABLE 3	Characteristics c	or patients	receiving	PEX: snort-term	outcome within	30 da

	RRT/death (n = 4)	No RRT/death (n = 14)	P value
RRT at day 30 after admission—no. (%)	3 (75)	NA	
Death within 30 days after admission-no. (%)	1 (25)	NA	
Clinical data			
Median age (IQR)-years	64 (51.3-74.5)	62 (52.3-69.3)	0.7389
Female sex-no. (%)	1 (25)	5 (35.7)	0.6885
ANCA subtype MPO/PR3-no. (%)	3/1 (75/25)	7/7 (50/50)	0.3749
History of vasculitis-no. (%)	O (O)	1 (7.1)	0.5823
Intensive care treatment-no. (%)	4 (100)	10 (71.4)	0.2254
Median intensive care treatment (IQR)-days	14.5 (25.5)	4 (0-6.5)	0.0905
Renal injury	, , , , , , , , , , , , , , , , , , ,		
Median serum creatinine (IQR)—µmol/L	586 (460-893)	411 (228–596)	0.1575
Serum creatinine ≥500 µmol/liter—no. (%)	3 (75)	6 (42.9)	0.2568
Median GFR (IQR)-ml/min/1.73 m ²	8.8 (4.6–10.3)	10.7 (7.9–24.6)	0.2327
Disease activity		- ()	
Median BVAS (IQR)—points	21 (15.8–24.8)	18 (16–19.3)	0.4294
Median SAPS II at admission (IQR)-points	37 (27–54.5)	24.5 (23.3–31.3)	0.0422
Median CRP (IQR)-mg/L	111 (33.3–204)	71.4 (42.4–117)	0.7980
Median uACR (IQR)-mg/g	1,940 (732–4,083)	685 (348–847)	0.0791
Renal histology		, , , , , , , , , , , , , , , , , , ,	
Median total glomeruli (IQR)—no.	13 (8.75–15)	13.5 (8.75–18.3)	0.6297
Median normal glomeruli (IQR)—%	10 (0–60)	39.9 (17.9–62.3)	0.2003
Median glomerular necrosis (IQR) – %	6.7 (0–38.3)	49.7 (15.6–82.1)	0.0755
Median glomerular crescents (IQR) – %	23.3 (12.7–42.4)	54.1 (33.1–82.1)	0.1170
Median glomerular sclerosis (IQR) – %	66.7 (18.3–100)	0 (0–3.1)	0.0013
Median IF/TA (IQR)-%	40 (22.5–65)	20 (8.75–33.8)	0.0925
Histopathological subgrouping			
Sclerotic class-no. (%)	2 (50)	O (O)	0.0193
Focal class—no. (%)	1 (25)	6 (42.9)	
Crescentic class-no. (%)	1 (25)	8 (57.1)	
ARRS	(-)	- (-)	
High risk—no. (%)	2 (50)	2 (14.3)	0.2280
Medium risk—no. (%)	2 (50)	8 (57.1)	
Low risk—no. (%)	O (O)	4 (28.6)	
Follow-up	- (-)		
Median follow-up (IQR)-days	378 (97.3–	531 (215–798)	0.5739
RRT—no. (%)	1,164)	O (O)	0.0004
Death – no. (%)	3 (75)	O (O)	
	O (O)	- (-/	

For group comparisons, the Mann–Whitney U-test was used to determine differences between medians. Non-parametric between-group-comparisons were performed with Pearson's Chi-square test. Bold indicates statistically significant values at group level. ANCA, anti-neutrophil cytoplasmic antibodies; BVAS, Birmingham Vasculitis Activity Score; CRP, C-reactive protein; GFR, glomerular filtration rate (CKD-EPI); IF/TA, interstitial fibrosis/tubular atrophy; IQR, interquartile range; MPO, myeloperoxidase; NA, not applicable; No., number; PEX, therapeutic plasma exchange; PR3, proteinase 3; RRT, renal replacement therapy; RTX, rituximab; SAPS II, simplified acute physiology score II; uACR, urinary albumin/creatinine ratio.

despite the negative results of the PEXIVAS trial. It has to be kept in mind, however, that the patients included in the PEXIVAS trial differed from the real-world population regularly admitted to our ICU. This new aspect underscores the need for renal biopsy and requires further investigation in a prospective controlled setting for therapeutic decision making and shortterm care especially in patients with severe AAV requiring intensive care treatment, especially important for treating intensivists (28, 30–32).

CONCLUSIONS

Renal involvement is a common and severe complication of AAV as it can cause requirement of RRT, ESRD or death. This study identifies determinants for PEX consideration in patients

with severe AAV requiring intensive care treatment. This aspect underscores the need for renal biopsy especially important in patients with severe AAV requiring intensive care treatment.

DATA AVAILABILITY STATEMENT

The original contributions presented in the study are included in the article. Further inquiries can be directed to the corresponding author.

ETHICS STATEMENT

The studies involving human participants were reviewed and approved by the Institutional Review Board of the University Medical Center Göttingen, Germany (no. 22/2/14 and 28/9/17). The patients/participants provided their written informed consent to participate in this study.

AUTHOR CONTRIBUTIONS

SH and BT conceived the study, collected and analyzed data and co-wrote the first draft. DT collected and analyzed data. PS and SH evaluated histopathological findings. PK analyzed data and edited the manuscript. SH and BT contributed equally as senior authors. All authors contributed to the article and approved the submitted version.

REFERENCES

- 1. Watts RA, Scott DG. Epidemiology of the Vasculitides. *Curr Opin Rheumatol* (2003) 15(1):11–6. doi: 10.1097/00002281-200301000-00003
- Pettersson EE, Sundelin B, Heigl Z. Incidence and Outcome of Pauci-Immune Necrotizing and Crescentic Glomerulonephritis in Adults. *Clin Nephrol* (1995) 43(3):141–9.
- 3. Hruskova Z, Stel VS, Jayne D, Aasarod K, De Meester J, Ekstrand A, et al. Characteristics and Outcomes of Granulomatosis With Polyangiitis (Wegener) and Microscopic Polyangiitis Requiring Renal Replacement Therapy: Results From the European Renal Association-European Dialysis and Transplant Association Registry. *Am J Kidney Dis* (2015) 66(4):613–20. doi: 10.1053/j.ajkd.2015.03.025
- Jennette JC, Wilkman AS, Falk RJ. Anti-Neutrophil Cytoplasmic Autoantibody-Associated Glomerulonephritis and Vasculitis. *Am J Pathol* (1989) 135(5):921–30.
- Pesce F, Stea E, Rossini M, Fiorentino M, Piancone F, Infante B, et al. Glomerulonephritis in AKI: From Pathogenesis to Therapeutic Intervention. *Front Med (Lausanne)* (2021) 7:582272. doi: 10.3389/fmed.2020.582272
- Yates M, Watts RA, Bajema IM, Cid MC, Crestani B, Hauser T, et al. Eular/ Era-EDTA Recommendations for the Management of ANCA-Associated Vasculitis. Ann Rheum Dis (2016) 75(9):1583–94. doi: 10.1136/ annrheumdis-2016-209133
- 7. Geetha D, Jefferson JA. Anca-Associated Vasculitis: Core Curriculum 2020. *Am J Kidney Dis* (2020) 75(1):124–37. doi: 10.1053/j.ajkd.2019.04.031
- Szpirt WM, Heaf JG, Petersen J. Plasma Exchange for Induction and Cyclosporine A for Maintenance of Remission in Wegener's Granulomatosis-a Clinical Randomized Controlled Trial. Nephrol Dial Transplant (2011) 26(1):206–13. doi: 10.1093/ndt/gfq360
- Jayne DR, Gaskin G, Rasmussen N, Abramowicz D, Ferrario F, Guillevin L, et al. Randomized Trial of Plasma Exchange or High-Dosage Methylprednisolone as Adjunctive Therapy for Severe Renal Vasculitis. J Am Soc Nephrol (2007) 18(7):2180–8. doi: 10.1681/ASN.2007010090
- Walsh M, Casian A, Flossmann O, Westman K, Hoglund P, Pusey C, et al. Long-Term Follow-Up of Patients With Severe ANCA-Associated Vasculitis Comparing Plasma Exchange to Intravenous Methylprednisolone Treatment Is Unclear. *Kidney Int* (2013) 84(2):397–402. doi: 10.1038/ki.2013.131
- Walsh M, Merkel PA, Peh CA, Szpirt WM, Puechal X, Fujimoto S, et al. Plasma Exchange and Glucocorticoids in Severe Anca-Associated Vasculitis. N Engl J Med (2020) 382(7):622–31. doi: 11:10.1056/NEJMoa1803537
- Hakroush S, Tampe D, Korsten P, Stroebel P, Zeisberg M, Tampe B. Histopathological Findings Predict Renal Recovery in Severe ANCA-Associated Vasculitis Requiring Intensive Care Treatment. Front Med (Lausanne) (2021) 7:622028. doi: 10.3389/fmed.2020.622028
- Hakroush S, Kluge IA, Strobel P, Korsten P, Tampe D, Tampe B. Systematic Histological Scoring Reveals More Prominent Interstitial Inflammation in Myeloperoxidase-ANCA Compared to Proteinase 3-ANCA Glomerulonephritis. J Clin Med (2021) 10(6):1231. doi: 10.3390/jcm10061231
- Hakroush S, Tampe D, Korsten P, Strobel P, Tampe B. Bowman's Capsule Rupture Links Glomerular Damage to Tubulointerstitial Inflammation in ANCA-Associated Glomerulonephritis. *Clin Exp Rheumatol* (2021) 39 Suppl 129(2):27–31.

FUNDING

BT was supported by the Research program, University Medical Center, University of Göttingen (1403720). The funding sources had no involvement in the design, collection, analysis, interpretation, writing or decision to submit the article.

ACKNOWLEDGMENTS

The authors thank Ulrike Ehbrecht for technical assistance.

- Tampe D, Korsten P, Strobel P, Hakroush S, Tampe B. Proteinuria Indicates Decreased Normal Glomeruli in ANCA-Associated Glomerulonephritis Independent of Systemic Disease Activity. J Clin Med (2021) 10(7):1538. doi: 10.3390/jcm10071538
- Levey AS, Stevens LA, Schmid CH, Zhang YL, Castro AF3rd, Feldman HI, et al. A New Equation to Estimate Glomerular Filtration Rate. *Ann Intern Med* (2009) 150(9):604–12. doi: 10.7326/0003-4819-150-9-200905050-00006
- Mukhtyar C, Lee R, Brown D, Carruthers D, Dasgupta B, Dubey S, et al. Modification and Validation of the Birmingham Vasculitis Activity Score (Version 3). Ann Rheum Dis (2009) 68(12):1827–32. doi: 10.1136/ard.2008.101279
- Le Gall JR, Lemeshow S, Saulnier F. A New Simplified Acute Physiology Score (Saps II) Based on a European/North American Multicenter Study. JAMA (1993) 270(24):2957–63. doi: 10.1001/jama.270.24.2957
- Berden AE, Ferrario F, Hagen EC, Jayne DR, Jennette JC, Joh K, et al. Histopathologic Classification of ANCA-Associated Glomerulonephritis. J Am Soc Nephrol (2010) 21(10):1628–36. doi: 10.1681/ASN.2010050477
- Brix SR, Noriega M, Tennstedt P, Vettorazzi E, Busch M, Nitschke M, et al. Development and Validation of a Renal Risk Score in ANCA-Associated Glomerulonephritis. *Kidney Int* (2018) 94(6):1177–88. doi: 10.1016/j.kint.2018.07.020
- Roufosse C, Simmonds N, Clahsen-van Groningen M, Haas M, Henriksen KJ, Horsfield C, et al. A 2018 Reference Guide to the Banff Classification of Renal Allograft Pathology. *Transplantation* (2018) 102(11):1795–814. doi: 10.1097/ TP.00000000002366
- Forbess LJ, Griffin KW, Spiera RF. Practice Patterns of ANCA-Associated Vasculitis: Exploring Differences Among Subspecialties at a Single Academic Medical Centre. *Clin Exp Rheumatol* (2014) 32(3 Suppl 82):S48–50.
- Darabi K, Berg AH. Rituximab Can Be Combined With Daily Plasma Exchange to Achieve Effective B-Cell Depletion and Clinical Improvement in Acute Autoimmune TTP. Am J Clin Pathol (2006) 125(4):592–7. doi: 10.1309/RLNMJ01WBJRNLH03
- Casal Moura M, Irazabal MV, Eirin A, Zand L, Sethi S, Borah BJ, et al. Efficacy of Rituximab and Plasma Exchange in Antineutrophil Cytoplasmic Antibody-Associated Vasculitis With Severe Kidney Disease. J Am Soc Nephrol (2020) 31 (11):2688–704. doi: 10.1681/ASN.2019111197
- de Groot K, Harper L, Jayne DR, Flores Suarez LF, Gregorini G, Gross WL, et al. Pulse Versus Daily Oral Cyclophosphamide for Induction of Remission in Antineutrophil Cytoplasmic Antibody-Associated Vasculitis: A Randomized Trial. Ann Intern Med (2009) 150(10):670–80. doi: 10.7326/ 0003-4819-150-10-200905190-00004
- Bakoush O, Segelmark M, Torffvit O, Ohlsson S, Tencer J. Urine IgM Excretion Predicts Outcome in ANCA-Associated Renal Vasculitis. *Nephrol Dial Transplant* (2006) 21(5):1263–9. doi: 10.1093/ndt/gfk074
- 27. de Lind van Wijngaarden RA, Hauer HA, Wolterbeek R, Jayne DR, Gaskin G, Rasmussen N, et al. Clinical and Histologic Determinants of Renal Outcome in ANCA-Associated Vasculitis: A Prospective Analysis of 100 Patients With Severe Renal Involvement. J Am Soc Nephrol (2006) 17(8):2264–74. doi: 10.1681/ASN.2005080870
- Cortazar FB, Niles JL. The Fate of Plasma Exchange and Glucocorticoid Dosing in ANCA-Associated Vasculitis After Pexivas. Am J Kidney Dis (2020) 76(4):595–7. doi: 10.1053/j.ajkd.2020.03.010
- 29. de Lind van Wijngaarden RA, Hauer HA, Wolterbeek R, Jayne DR, Gaskin G, Rasmussen N, et al. Chances of Renal Recovery for Dialysis-Dependent

ANCA-associated Glomerulonephritis. J Am Soc Nephrol (2007) 18(7):2189– 97. doi: 10.1681/ASN.2007010066

- Derebail VK, Falk RJ. Anca-Associated Vasculitis Refining Therapy With Plasma Exchange and Glucocorticoids. N Engl J Med (2020) 382(7):671–3. doi: 10.1056/NEJMe1917490
- Neumann I, Kain R, Regele H, Soleiman A, Kandutsch S, Meisl FT. Histological and Clinical Predictors of Early and Late Renal Outcome in ANCA-Associated Vasculitis. *Nephrol Dial Transplant* (2005) 20(1):96–104. doi: 10.1093/ndt/gfh563
- Jayne D. Vasculitis-When can Biopsy be Avoided? Nephrol Dial Transplant (2017) 32(9):1454–6. doi: 10.1093/ndt/gfx248

Conflict of Interest: The authors declare that the research was conducted in the absence of any commercial or financial relationships that could be construed as a potential conflict of interest.

Copyright © 2021 Tampe, Ströbel, Korsten, Hakroush and Tampe. This is an openaccess article distributed under the terms of the Creative Commons Attribution License (CC BY). The use, distribution or reproduction in other forums is permitted, provided the original author(s) and the copyright owner(s) are credited and that the original publication in this journal is cited, in accordance with accepted academic practice. No use, distribution or reproduction is permitted which does not comply with these terms.