CASE REPORT

Pericardial disease as a rare complication of pediatric appendicitis: a systematic literature search

Bibek Saha^{1,2}, Kazuyoshi Aoyama^{2,3*}, Maria-Alexandra Petre⁴, Marina Englesakis⁵, James Robertson² and Mark Levine²

Abstract

Background: Classic symptoms of acute appendicitis are well known but are uncommon and often misinterpreted in pediatric patients, potentially delaying diagnosis and resulting in rare sequelae.

Methods: We conducted a comprehensive systematic literature search of case reports detailing pericardial disease as a rare complication of pediatric appendicitis through MEDLINE, Embase, and Cochrane Databases. Inclusion criteria was that the patient must be < 18 years old and present with both pericardial disease and appendicitis.

Results: Our search yielded 7 cases with an average age of 10.3 ± 3.9 years old. The cases involved cardiac tamponade, pericarditis, and/or pericardial effusion. Five cases were diagnosed with appendicitis before complicated by pericardial disease. Most cases had an infectious component, but a majority had negative pericardial fluid cultures. Pleural effusion and abdominal abscesses were other common complications of pediatric appendicitis.

Conclusion: Awareness of this uncommon relationship may have prognostic value as this may facilitate appropriate management of pericardial effusions, tamponade, and/or appendicitis.

Keywords: Pericarditis, Pericardial effusion, Cardiac tamponade, Acute appendicitis, Pediatric anesthesia

Background

Acute appendicitis is the most common pediatric general surgical emergency [1]. Although the classic symptoms such as periumbilical pain migrating to the lower right quadrant and nausea are well known, they occur in less than 50% of children [2]. Additionally, many children without appendicitis present with these classic symptoms [2]. Furthermore, young children may not understand or be able to communicate these symptoms [2]. Taken together, making a diagnosis of acute appendicitis in the pediatric population may be challenging

* Correspondence: kazu.aoyama@utoronto.ca

²Department of Anesthesia and Pain Medicine, The Hospital for Sick Children, 555 University Ave, #2211, Toronto, ON M5G 1X8, Canada ³Program in Clinical Health Evaluative Sciences, The SickKids Research Institute, 555 University Ave, #2211, Toronto, ON M5G 1X8, Canada Full list of author information is available at the end of the article and/or delayed increasing the likelihood of perforation culminating in the development of rare complications [2, 3].

Pericardial disease, while uncommon, can be a lifethreatening condition in the pediatric emergency department and must be identified and treated rapidly to prevent a poor outcome [4]. Previously, we reported of a unique case with cardiac tamponade complicating perforated appendicitis in a 7-year-old girl [5] prompting us to investigate the relationship between pericardial disease and pediatric appendicitis further. The main objective of the current study was to explore temporal nature of this relationship. Additionally, given that pericardial disease could cause significant hemodynamic instability during general anesthesia, we also aimed to summarize anesthetic management of the eligible cases. Here, we present a comprehensive systematic literature search of

© The Author(s). 2020 **Open Access** This article is licensed under a Creative Commons Attribution 4.0 International License, which permits use, sharing, adaptation, distribution and reproduction in any medium or format, as long as you give appropriate credit to the original author(s) and the source, provide a link to the Creative Commons licence, and indicate if changes were made. The images or other third party material in this article are included in the article's Creative Commons licence, unless indicated otherwise in a credit line to the material. If material is not included in the article's Creative Commons licence and your intended use is not permitted by statutory regulation or exceeds the permitted use, you will need to obtain permission directly from the copyright holder. To view a copy of this licence, visit http://creativecommons.org/licenses/by/4.0/.







case reports detailing pericardial disease as a rare complication of appendicitis in the pediatric population and suggestions regarding management.

Methods

An information specialist (M.E.) was enlisted to conduct an extensive systematic search through MEDLINE, MEDLINE In-Process/ePubs, Embase, Cochrane Database of Systematic Reviews, and Cochrane CENTRAL, starting from their inception. There were no language restrictions. Search strategies (Supplementary online resource 1) were built to contain sets of terms reflecting our topic of interest including pericardial disease (pericarditis, pericardial effusion, cardiac tamponade), appendicitis, and the patient population (pediatric patients). De-duplication and screening of articles were undertaken using reference management software DistillerSR. Specifically, two of the authors (B.S. and M.A.P.) independently screened all titles and abstracts retrieved in the literature search for relevancy. The remaining articles underwent full-text assessment by the reviewers to determine eligibility based on the inclusion criteria that the patient must be < 18 years old and present with both pericardial disease and appendicitis. Any disagreements between the two reviewers were resolved through discussion. Information regarding study ID (author information, year and country of publication), population demographics (age, gender), patient presentation (evidence of appendicitis, evidence of pericardial disease, evidence of infection or inflammation), associated complications (pleural effusions, abdominal abscesses), and patient management were collected into a standardized data extraction form.

Results

Our search yielded 102 titles but only 10 articles were eligible for full-text assessment after de-duplication and the screening procedure (Fig. 1). Three of these articles did not meet the inclusion criteria and a fourth article did meet the inclusion criteria based on the abstract but was not accessible for full-text assessment [6]. The remaining 6 articles [5, 7-11], including our own, encompassed 7 relevant case reports which were used for data synthesis. The cases span across more than a century (119 years) and took place in 6 different countries (Australia, Britain, Canada, Netherlands, Taiwan,

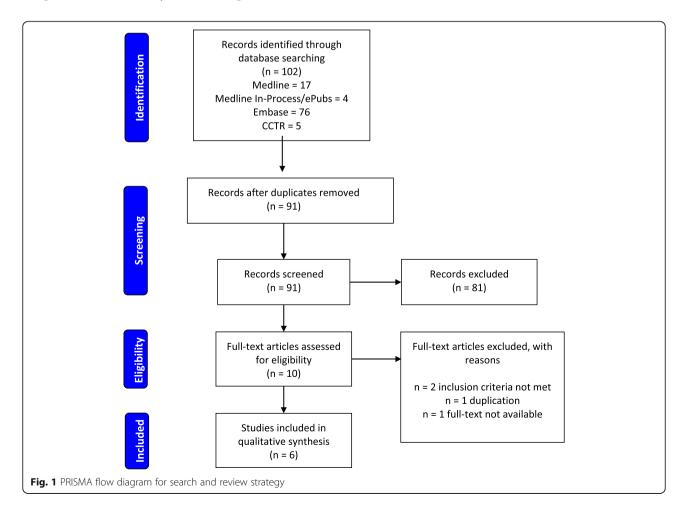

Author	Year published	Country of publication	Age	F) (M/	Description of appendicitis	Description of pericardial disease	Temporal relationship	Microbial analysis	Other parameters of infection/ inflammation/SIRS	Pleural effusion present (Y/N)	Abdominal abscess present (Y/N)	Anesthetic management
Saha et al. [5]	2020	Canada	\sim	щ.	Acute suppurative appendicitis with perforation was diagnosed based on H & P, ultrasound, and later pathological analysis	Cardiac tamponade was diagnosed based on H & P, imaging, and EKG.	Symptoms related to appendicitis began 3 days before tamponade diagnosis. Appendicitis was diagnosed 3 days later.	The bloody sanguineous pericardial fluid tested negative for viral (CMV, EBV, HHV6, adenovirus), bacterial, and fungal infection. The serous pleural fluid was negative for bacterial culture. The blood, cerebrospinal fluid and urine also tested negative for viral, bacterial and fungal infection.	Elevated CRP; fever, tachycardia; tachypnea elevated WBC count (15.0 × 10 ⁹ /L)	Y (right side)	Y (two interconnected abdominal abscesses)	Pericardiocentesis was performed under conscious sedation (ketamine, midazola, while maintaining spontaneous while maintaining spontaneous spontaneous vas performed under general anesthesia (propofol, midazolam, fentanyl, cocuronium, sevoflurane, and morphine)
Ku et al. [8]	2017	Australia	4	≥	Perforated appendicitis was diagnosed based on H & P.	Pericardial effusion was diagnosed based on H & P and imaging	Pericardial effusion was diagnosed at least 8 days after the diagnosis of appendicitis.	Microscopic analysis of the hemoserous pericardial fluid revealed gram-negative rods, gram-positive cocci, and gram-positive rods. The cul ture of the effusion grew en teric gram-negative rods and mixed anaerobes including <i>Streptococcus anginosus</i> (<i>S.</i> <i>millen</i>).	Fever; tachypnea; other parameters not reported	Y (bilateral)	Y (multiple abdominal abscesses)	Not reported
Tan et al. [9]	2004	Netherlands	12	ш	Severe periappendicitis was diagnosed based on H & P and pathologic examination after appendectomy	Pneumo- hydropericardium, recurrent pericardial effusions and constrictive pericarditis was diagnosed based on H & P and imaging.	Symptoms related to appendicitis began approximately 12 days before pericardial effusion was diagnosed. Appendicitis was diagnosed 16 days later. Nine days later she developed pericarditis.	Blood cultures were positive for <i>B. fragilis</i> and <i>S. milleri;</i> Culture of the serosanguinolent pericardial fluid was positive for <i>E. coli, S.</i> <i>viridans, C. albicans,</i> but no anærobes; abdominal cultures grew aerobic gram- negative rods, anæerobic gram-positive cocci, and enterococci	Elevated ESR (41 mm/h); fever; tachypnea; elevated WBC L); other D, other parameters not reported	~	Y (psoas abscess); lung abscess also present	Not reported
			13	ш	Appendicitis was diagnosed based on H & P and during appendectomy, perforated. A fecalith was	Purulent pericarditis was diagnosed based on H & P, imaging and EKG.	Appendicitis was diagnosed within 1–2 days of symptom presentation. Pericarditis was diagnosed after at least 17 days.	Pus evacuation occurred through the vagina and culture of the specimen grew <i>E. coli</i> , anaerobic rods (<i>B. vulgatus</i>), and peptostreptococcus species. Cultures of the pericardial fluid were negative.	Normal ESR (17 mm); fever; normal WBC count (11.5 x 10 ⁹ /L); Other parameters not reported	Not reported	Y (multiple intraabdominal abscesses including a Douglas abscess and subphrenic abscess	Not reported

Author Year publ	Year published	Year Country of published publication	Age	Sex (M/	Description of appendicitis	Description of pericardial disease	Temporal relationship	Microbial analysis	Other parameters of infection/ inflammation/SIRS	Pleural effusion present (Y/N)	Abdominal abscess present (Y/N)	Anesthetic management
					found in the appendix.							
Kao et al. [7]	2002	Taiwan	m	ш	Ruptured retrocecal appendix with an appendicolith was diagnosed based on H & P	Pericardial effusion diagnosed based on H & P	Symptoms related to appendicitis began at least 7 days prior to the diagnosis of a unptured retrocecal appendix. Pericardial effusion was diagnosed at least 4 days later.	Culture of the abscess yielded group D beta-hemolytic streptococcus, <i>E. coli, B. ova</i> <i>tus, and B. fragilis.</i> The culture of the pleural fluid grew <i>E.</i> <i>coli</i> and <i>B. ovatus.</i> Urine blood, and pericardial fluid cultures were all negative.	Fever, tachypnea; elevated WBC count (32,810/ mm ³) with left shift; other reported	Y (right side) and empyema	Y (right perinephric abscess)	Not reported
Speirs [11]	1951	Britain	=	≥	Gangrenous appendix with pus in the peritoneal cavity was diagnosed based on H & P	Recurrent pericardial effusions with pericarditis diagnosed based on H & P and imaging.	Appendicitis was diagnosed within 2 days of symptom presentation. Recurrent pericarditis with pericardial effusion was diagnosed months later.	Culture of liver abscesses grew coliform organisms, non- hemolytic streptococci and 5. albus. The perioactial fluid which was greenish-yellow and opalescent contained polymorphonuclear leukocytes and lymphocytes but was sterile when cultured	Fever; other parameters not reported	Y (right side)	Y (including liver abscesses)	Not reported
Mann [10]	1901	USA	12	щ	Diagnosis of appendicitis was made based on H & P	Diagnosis of pericardial effusion and suppurative pericarditis was made based on H & P and gross examination	Appendicitis was diagnosed within 3–4 days after symptom presentation. Pericarditis with pericardial effusion was diagnosed 8–9 days later.	Septic shock; the bloody n purulent pericardial fluid was positive for abundant pneumococcus	Fever; tachycardia; tachypnea; other parameters not reported	Not reported	Not reported	Ether was used for the pericardiocentesis; other information not reported

H & P history and physical, EKG electrocardiogram, CMV cytomegalovirus, EBV Epstein-Barr virus, HHV6 Human Herpesvirus 6, WBC white blood cell, ESR erythrocyte sedimentation rate, CRP C-reactive protein, SIRS systemic inflammatory response syndrome

and USA; Table 1). The majority of the patients were female (5/7) and the average age at presentation was 10.3 \pm 3.9 years old with a range of 3–14 years (Table 1).

Two cases presented with pericardial effusion alone, 1 case presented with pericarditis alone, 3 cases presented with both pericarditis and pericardial effusion, and 1 case presented with cardiac tamponade secondary to appendicitis (Table 1). In the majority of cases (5/7), appendicitis was diagnosed before pericardial disease, but in the remaining cases, this order was reversed (Table 1). Only two out of six articles described anesthetic management of a child with a pericardial disease in the context of appendicitis [5, 10]. The one published in 1901 described the use of Ether for their management but did not discuss potential hemodynamic instability of the case. Thus, our own case was the only report that sufficiently described such anesthetic management from a hemodynamic perspective, which underscored the maintenance of spontaneous ventilation with conscious sedation for the emergent pericardiocentesis prior to appendectomy (Table 1) [5].

All but one of the cases had some sort of infectious component (Table 1). However, cultures of the pericardial fluid were negative for 4/7 cases (Table 1). All patients were febrile during their hospital stay, where 3/7 patients had an elevated white blood cell (WBC) count, 1 patient had an elevated c-reactive protein (CRP) and another patient had an elevated erythrocyte sedimentation rate (ESR; Table 1). The criteria for systemic inflammatory response syndrome (SIRS) was met in 5/7 cases with the remaining cases lacking information to make an assessment. Pleural effusion, which was predominantly right sided or bilateral, complicated 5/7 cases (Table 1). Almost all cases (6/7) were complicated by one or multiple abdominal abscesses (Table 1).

Discussion

Although acute appendicitis is the major cause of emergency surgery in the pediatric population, diagnosing this condition in children remains challenging due to the fact that symptoms are not always typical and are often mistaken for gastroenteritis [2, 3]. A delayed diagnosis can lead to an increased risk of complications and associated morbidity and mortality [3, 8]. Cardiac tamponade is a life-threatening condition that is caused by cardiac compression secondary to fluid or gas accumulation in the pericardial space [4]. Major causes of tamponade include pericardial effusion, chest trauma, cardiac wall rupture, and aortic dissection. Additionally, pericardial effusion can be idiopathic or secondary to pericarditis, malignancy, uremia, infection, radiation, post-acute myocardial infarction, autoimmune disorders, collagen vascular disease, and hypothyroidism [4, 8].

To our surprise, the first reported case that detailed the rare relationship between pericardial disease and appendicitis in the pediatric population occurred in 1901 and 5/7 cases were reported after 2000 (Table 1). Additionally, the vast majority of cases were reported in developed countries (Table 1). Taken together, this may suggest that pericardial disease may be a more common complication of pediatric appendicitis but was under reported in the 1900s and in developing countries. Although in most of the cases, appendicitis was diagnosed prior to pericardial disease, which is in accordance with the idea that pericardial disease develops as a complication of appendicitis, in 2/7 cases, pericardial disease was diagnosed before appendicitis. Therefore, in the presence of pericardial disease, especially with symptoms associated with appendicitis, a workup of appendicitis may be warranted. Pleural effusions and abdominal abscesses were the other common complications of the appendicitis (Table 1).

The main finding of the current study was that we were able to characterize the association between pediatric appendicitis and pericardial disease. However, one limitation of our study is that we were unable to propose a definitive mechanism that explains the connection between these two conditions. Nevertheless, here, we describe a few possible mechanisms. First, the pericardium may have simply been directly infected due to bacteremia secondary to appendicitis. However, a majority of the cases we presented herein had negative cultures of the pericardial fluid (Table 1). While we were unable to assess 2/7 cases for the presence of SIRS due to a lack of information, the remaining cases all met the diagnostic criteria (Table 1). Therefore, SIRS secondary to the appendicitis may have been contributory to the pericardial disease. Similarly, in our previous case report, we attributed SIRS secondary to perforated appendicitis as the cause of the cardiac tamponade after ruling out/ providing evidence against other likely etiologies which included autoimmune/rheumatologic diseases, malignancy, infection, and trauma [5]. Additionally, another mechanism contributing to the etiology of pericardial disease may have been the contiguous spread of inflammation and/or infection from the retroperitoneal space to the mediastinum [12-14]. Finally, 71% of the cases were females (Table 1), and this may have been because women are more commonly affected by systemic inflammatory diseases (SID) than men and are more commonly affected by pericarditis related to SID [15].

With regard to our secondary objective to summarize anesthetic management of a child with a pericardial disease in the context of appendicitis, all cases, but our own, did not report the anesthetic management from a hemodynamic point of view (Table 1). Therefore, given the lack of data, we were unable to summarize such anesthetic management. In conclusion, diagnosis of acute appendicitis may be difficult and, therefore, delayed in the pediatric population resulting in a perforated appendix and associated rare complications. We should consider the presence of life-threatening pericardial disease when anesthetizing children with appendicitis. Pericardial diseases associated with pediatric appendicitis may be due to direct infection, SIRS, or the contiguous spread from retroperitoneal space to the mediastinum. Awareness of this uncommon association may have prognostic value as this may facilitate appropriate management of pericardial effusions, tamponade, and/or appendicitis.

Supplementary Information

The online version contains supplementary material available at https://doi. org/10.1186/s40981-020-00395-8.

Additional file 1. Summary of Search Strategies.

Abbreviations

CRP: C-reactive protein; ESR: Erythrocyte sedimentation eate; WBC: White blood cells

Acknowledgements

2018 Outcomes Research Award and 2019 Perioperative Services Summer Studentship Program, the Hospital for Sick Children.

Authors' contributions

BS was a reviewer for the search results and drafted the manuscript. KA conceived the manuscript and helped BS draft the manuscript. MAP was a reviewer for the search results. ME performed the systematic literature search. JR, KA, and ML provided input on the manuscript. All authors critically revised the manuscript and approved the final version of the manuscript.

Funding

This research received no specific grant from any funding agency in the public, commercial, or not-for-profit sectors

Availability of data and materials

All available data and materials are presented in the main and supplemental documents.

Ethics approval and consent to participate

Not applicable

Consent for publication

Not applicable

Competing interests

The authors declare that there is no conflict of interest.

Author details

¹ John A. Burns School of Medicine, University of Hawaii at Manoa, 651 Ilalo St, Honolulu, HI 96813, USA. ²Department of Anesthesia and Pain Medicine, The Hospital for Sick Children, 555 University Ave, #2211, Toronto, ON M5G 1X8, Canada. ³Program in Clinical Health Evaluative Sciences, The SickKids Research Institute, 555 University Ave, #2211, Toronto, ON M5G 1X8, Canada. ⁴Department of Pediatric Anesthesia, Montreal Children's Hospital 1001 Decarie Blvd, Montreal, QC H4A 3J1, Canada. ⁵Library and Information Services, University Health Network, 200 Elizabeth St, Toronto, ON M5G 2C4, Canada.

Received: 3 August 2020 Revised: 27 October 2020 Accepted: 28 October 2020 Published online: 09 November 2020

References

- Podany AB. Acute appendicitis in pediatric patients: an updated narrative review. J Clin Gastroenterol Treat. 2017;3:1–9.
- Rentea RM, St. Peter SD. Pediatric appendicitis. Surg Clin N Am. 2017;97:93– 112.
- Cappendijk VC, Hazebroek FWJ. The impact of diagnostic delay on the course of acute appendicitis. Arch Dis Child. 2000;83:64–6.
- Augenstein JA, Deen J, Thomas A, et al. Pediatric emergency medicine simulation curriculum: cardiac tamponade. MedEdPORTAL. 2018;14:10758.
 Saha B, Aoyama K, Levine M. Cardiac tamponade as a rare complication of
- pediatric perforated appendicitis. Can J Anesth. 2020;67:609–911.
- Khristov K, Boïcheva A, Kostova S, et al. Subphrenic abscess and suppurative pericarditis as complications in children with perforated appendicitis. Khirurgiia (Sofiia). 1990;43:21–4.
- Kao CT, Tsai JD, Lee HC, et al. Right perinephric abscess: a rare presentation of ruptured retrocecal appendicitis. Pediatr Nephrol. 2002;17:177–80.
- Ku D, Cassey JG, Mejia R. Pericardial effusion as a rare complication of a perforated appendicitis. Int J Surg Case Rep. 2017;35:98–100.
- Tan ECTH, Rieu PNMA, Nijveld A, et al. Pericarditis as complication of appendicitis. Ann Thorac Surg. 2004;78:1086–8.
- Mann AH. VIII. Suppurative Pericarditis following appendicitis; recovery after incision and drainage of pericardium. Ann Surg. 1901;34:548–54.
- 11. Speirs AL. Pericardial effusion as a sequel to subphrenic abscess. Br Med J. 1951;1:679–80.
- Vilaça AF, Reis AM, Vidal IM. The anatomical compartments and their connections as demonstrated by ectopic air. Insights Imaging. 2013;4:759–72.
- Dalbem CS, Nunes TF, Machado Mda S, et al. Pneumomediastinum and pneumoretroperitoneum: an extremely rare presentation of acute appendicitis. BMJ Case Rep. 2015;bcr2014:207–55.
- 14. Suresh B, Ramachandra L, Charudut S. Retrocaecal appendicular perforation causing retroperitoneal abscess extending to mediastinum with pneumomediastinum. Int J Surg. 2012;28:2–5.
- Imazio M, Brucato A. Management of pericarditis in women. Women Health. 2012;8:341–8.

Submit your manuscript to a SpringerOpen[®] journal and benefit from:

- Convenient online submission
- ► Rigorous peer review
- Open access: articles freely available online
- High visibility within the field
- Retaining the copyright to your article

Submit your next manuscript at **>** springeropen.com