



CD19 and CD70 Dual-Target Chimeric Antigen Receptor T-Cell Therapy for the Treatment of Relapsed and Refractory Primary Central Nervous System Diffuse Large B-Cell Lymphoma

OPEN ACCESS

Edited by:

Pierre Van Der Bruggen, Université Catholique de Louvain, Belgium

Reviewed by:

Baochun Zhang, Dana–Farber Cancer Institute, United States Zong Sheng Guo, School of Medicine, University of Pittsburgh, United States

*Correspondence:

Yuhua Li liyuhua2011gz@163.com

[†]These authors have contributed equally to this work

Specialty section:

This article was submitted to Cancer Immunity and Immunotherapy, a section of the journal Frontiers in Oncology

> Received: 18 August 2019 Accepted: 15 November 2019 Published: 04 December 2019

Citation:

Tu S, Zhou X, Guo Z, Huang R, Yue C, He Y, Li M, Chen Y, Liu Y, Chang L and Li Y (2019) CD19 and CD70 Dual-Target Chimeric Antigen Receptor T-Cell Therapy for the Treatment of Relapsed and Refractory Primary Central Nervous System Diffuse Large B-Cell Lymphoma. Front. Oncol. 9:1350. doi: 10.3389/fonc.2019.01350 Sanfang Tu^{1†}, Xuan Zhou^{1†}, Zhenling Guo¹, Rui Huang¹, Chunyan Yue¹, Yanjie He¹, Meifang Li¹, Yiran Chen¹, YuChen Liu², Lung-ji Chang^{2,3,4} and Yuhua Li^{1*}

¹ Department of Hematology, Zhujiang Hospital, Southern Medical University, Guangzhou, China, ² Department of Research and Development, Geno-Immune Medical Institute, Shenzhen, China, ³ School of Medicine, University of Electronic Science and Technology of China, Chengdu, China, ⁴ Department of Molecular Genetics and Microbiology, College of Medicine, University of Florida, Gainesville, FL, United States

Background: The therapeutic efficacy of chimeric antigen receptor (CAR) T-cells targeting CD19 has been illustrated in the treatment of diffuse large B-cell lymphoma (DLBCL). However, there is a 21–35% relapse rate after anti-CD19 CAR T-cell induced remission. In addition, CAR T-cell therapy has severe adverse reactions, such as cytokine release syndrome (CRS) and CART-related encephalopathy syndrome (CRES). Because of the potential mortality associated with severe CRES, patients with primary central nervous system lymphoma (PCNSL) are usually excluded from clinical trials involving CAR T-cell therapy. Here, we report a case of refractory and relapsed primary central nervous system diffuse large B-cell lymphoma (PCNS-DLBCL).

Case Presentation: The patient is a 67-year-old male who was diagnosed with PCNSL in 2011. He achieved complete remission (CR) after receiving 6 cycles of temozolomide and high-dose methotrexate. In December 2016, he experienced his first relapse and was treated with surgery and multicourse chemotherapy. He achieved CR again after the treatment. However, he experienced a second relapse in August 2017. MRI revealed a residual mass of 26 mm*35 mm*30 mm on the right side of the post-operative cavity and stale hemorrhage in the left basal ganglia. After confirming the expression of CD19 and CD70 in his tumor samples, the patient was given lymphodepletion chemotherapy followed by infusion of 4th generation CD19-CAR T-cells (4SCART19) and 4th generation CD70-CAR T-cells (4SCART70). One month later, the patient had symptomatic improvement, and brain MRI showed CR. Both CART19 and CART70 cells were detected in the 10th month after CAR T-cell infusion. Notably, neither CRS nor CRES occurred during treatment and follow-up. To date, the patient has maintained disease-free survival with more than 17 months of follow-up.

1

Conclusions: The results of this study indicate that combination of CD19- and CD70specific CAR T-cells may effectively target PCNSL and maintain disease-free survival without inducing CRS or CRES. Therefore, central nervous system lymphoma is not an absolute contraindication for dual-target CAR T-cell therapy.

Keywords: chimeric antigen receptor (CAR), central nervous system (CNS), diffuse large B-cell lymphoma (DLBCL), CD19, CD70

BACKGROUND

Primary central nervous system lymphoma (PCNSL) is a rare but highly malignant extranodal type of non-Hodgkin lymphoma, which accounts for \sim 3% of CNS tumors (1, 2). About onethird of patients with PCNSL appear to be resistant to first-line treatment, and half of the patients who have achieved remission will relapse (3). CAR T-cells targeting CD19 is a revolutionary immunotherapy in treating relapsed or refractory (R/R) B lineage malignancies (4) and has been reported to induce a 64-86% response rate in patients with DLBCL (5). However, CAR Tcell therapy remains controversial due to safety concerns. The incidence of cytokine release syndrome (CRS) or CART-related encephalopathy syndrome (CRES) in patients with hematological malignancies is significantly higher than that in patients with other solid malignancies (6). The incidence of CRES is reported to range from 19 to 64%, and the incidence of severe CRES (grade \geq 3) is reported to range from 12 to 28% (7–10). Due to the potential mortality associated with CRES, patients with PCNSL are excluded from almost all clinical trials of CAR Tcell therapy. There are few reports on the application of CD19targeted CAR T-cells for central nervous system lymphoma (11). In addition, the high relapse rate, especially that of CD19negative relapse, remains another problem to be solved (12). A potential strategy to prevent relapse due to antigen escape is to infuse T-cells capable of recognizing multiple antigens (13). CD70 is a promising therapeutic target due to its restricted expression in normal tissues and its overexpression in lymphoma tissues (14). In addition, it has been reported that anti-CD70 CAR T-cell therapy eliminated primary CD70-positive cells and had strong anti-tumor effects in preclinical animal models (15, 16).

The CAR T-cells used in our center are fourth-generation CAR (4SCAR) T-cells, and the double CART treatment involved infusion of CART19 and CART70 cells, respectively. As Figure S1 show, the 4SCART70 is composed of Secretory signal peptide, CD70 antigen binding domain, CD28 transmembrane domain, CD28 extracellular signal transduction domain, CD28 intracellular signal transduction domain, CD27 intracellular signal transduction domain, CD3 Zeta intracellular signal transduction domain, 2A sequence and inducible switch (iCasp9), which are arranged as follows: Secretory-CD70 scFv-CD28-CD27-CD3z-2A-iCasp9. The structure of 4SCART19 is similar to that described above. Compared to the second- or third-generation CAR T-cells, the embedding of the suicide gene (iCasp9) contributes to the elevated safety of 4SCAR T-cells. 4SCAR T-cells can be depleted when uncontrollable toxicity is observed following CAR T-cell infusion. The details of the CART manufacturing process are as previously described (17). The safety and efficacy of 4SCAR T-cells have been demonstrated in patients with highly resistant B-cell lymphoma (18, 19). No CRS response greater than grade 2 was observed in 35 of the 36 patients treated with single or multitarget 4SCAR T-cells. In addition, no neurotoxicity was observed (19).

To explore the safety and effectiveness of dual-target CAR Tcells in the treatment of PCNS-DLBCL, we conducted a clinical trial utilizing 4SCAR T-cells specifically targeting against both CD19 (4SCAR19) and CD70 (4SCAR70). Here, we report a case of R/R PCNSL that achieved long-term disease-free survival due to the therapy using a combination of CD19- and CD70-specific fourth-generation CAR T-cells.

CASE REPORT

A 67-year-old male was diagnosed with PCNS-DLBCL in 2011. He achieved complete remission (CR) after receiving treatment with six cycles of temozolomide plus high-dose methotrexate. In December 2016, he experienced his first relapse and was treated with one course of glucocorticoids and temozolomide as well as right frontal lobe spaceoccupying resection. This treatment was followed by one course of rituximab and temozolomide combined with highdose methotrexate and six cycles of rituximab and ibrutinib combined with high-dose methotrexate. He achieved CR again after the treatment. In August 2017, he had a second relapse with clinical symptoms, including dizziness, dysphagia, and distortion of commissure to the right and weakness in his left extremities. MRI suggested a residual mass (26 mm*35 mm*30 mm) on the right side of the post-operative cavity and stale hemorrhage in the left basal ganglia (Figure 1A). There were no lymphoma cells found in the cerebrospinal fluid (CSF). Immunohistochemical staining of tumor sections showed DLBCL with expression of CD19 and CD70. The patient was enrolled into a clinical trial (clinicaltrial.gov registry NCT03125577). Consent for publication in print and in electronic file was obtained from the patient. In October 2017, peripheral blood mononuclear cells were collected from the patient. The blood sample was sorted by anti-CD3 beads and then activated with anti-CD3/CD28 monoclonal antibodies before lentiviral 4SCAR infection. T-cells were transduced with a safety-engineered lentiviral vector coding a fourthgeneration CAR containing anti-CD19 or anti-CD70 scFv fused with multiple intracellular signaling domains (CD28-CD27-CD3z-2A-iCasp9). The patient received lymphodepleting

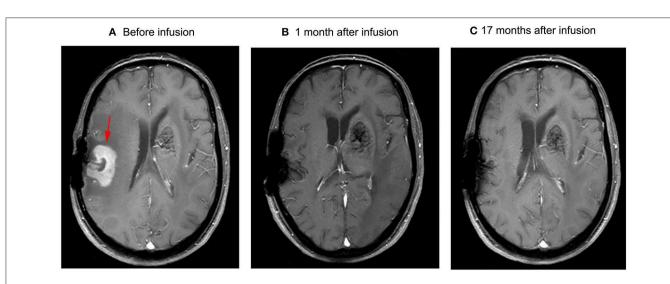

FIGURE 1 | Brain MRI (A) the residual mass on the right side of the post-operative cavity, which was ~26 mm*35 mm*30 mm (arrow) in volume, and the mass disappeared 1 month after infusion (B). No relapse occurred in subsequent follow-up (C).

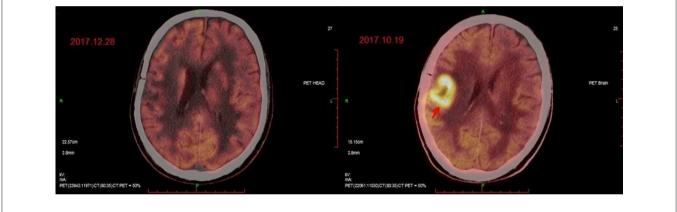

FIGURE 2 | PET/CT images before (Right) and after (Left) CAR T-cell infusion. The position indicated by the arrow is the location of the lesion.

chemotherapy consisting of fludarabine (30 mg/m²/d) and cyclophosphamide (300 mg/m²/d) on days -4 to -2 and then infusion of $1*10^8$ CAR19 T-cells and $8.2*10^7$ CAR70 T-cells on day 0.

The patient had a poor appetite and felt mild fatigue for a few days after both infusions. These clinical symptoms gradually resolved in 10 days. One month after CAR T-cell infusion, restaging cranial MRI indicated that the lesion area in the right temporal parietal lobe had disappeared (**Figure 1B**). PET/CT imaging confirmed no space occupying mass (**Figure 2**). This result suggested the achievement of CR. In April 2019, 17 months later, MRI suggested that the patient had achieved durable remission (**Figure 1C**). Only slight hematologic toxicity was found in this case. There was no indication of CRES or CRS. The copy number of CAR in the patient's peripheral blood was determined by qPCR. The number of CAR T-cells in the peripheral blood peaked on day 7, with the 4SCAR19 in the peripheral blood accounting for ~2.28% of circulating

mononuclear cells, while the 4SCAR70 was 0.46% of circulating mononuclear cells. 4SCAR19 and 4SCAR70 showed similar expansion kinetics *in vivo*. The amplification of CAR19 T-cells was more pronounced than that of the CAR70 T-cells (**Figure 3**). Both CAR19 and CAR70 T-cells were detectable more than 10 months after CAR T-cell infusion. The concentrations of cytokines, including IL-1 β , IL-6, IL-8, and IL-10, in his plasma and CSF was tested by flow cytometry at regular intervals (**Figure 4**). Although IL-1b and IL-8 were evidently increased and reached their peaks on the day 29, they did not reach the levels causing severe CRS. Notably, the levels of IL-6 and IL-8 decreased in the CSF, while the levels of IL-1 β and IL-10 remained stable.

DISCUSSION

PCNSL is a rare but highly malignant extranodal type of non-Hodgkin lymphoma, with more than 50% of patients aged 60–80 years (20). More than 90% of PCNSL patients are diagnosed as DLBCL (2), and almost half of patients are R/R. In the past few decades, the treatment of patients with PCNSL has significantly improved. It is reported that the median overall survival (OS) increased from 8 months in the 1970s to 35 months in the 2010s in elderly patients aged 50–69 years (20). However, the prognosis of primary R/R PCNSL remains poor, with a median survival of 2 months without additional treatment (21). Salvage treatment includes chemotherapy, radiotherapy, hematopoietic stem cell transplantation and novel targeted drugs (22–25). High-dose chemotherapy and autologous hematopoietic stem cell transplantation is used in patients with R/R PCNSL with a 3-year event-free survival of 53% and an OS of 64% (24). Although the

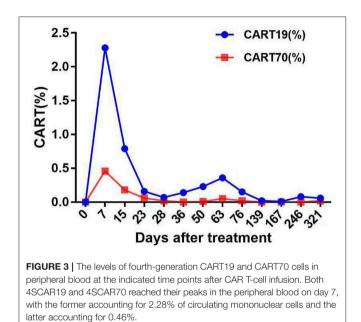

tumor is sensitive to radiotherapy, whole brain radiotherapy has an unacceptable response with a median overall survival (OS) of 11–16 months (25). At present, no consensus has been reached on the treatment of R/R PCNSL, and the OS of patients with R/R PCNSL is still unsatisfactory (2, 22, 23). New alternative treatments are imperative.

CAR T-cell therapy is an attractive method for generating an anti-tumor immune response. As early as 2010, a patient experienced a dramatic regression of his lymphoma after infusion of CART19 cells (26). Cumulative data have shown that immunotherapy with CAR T-cells provides hope for a high response rate in patients with R/R DLBCL (7-10). However, the occurrence of lethal cerebral edema after CAR T-cell therapy prevents most patients with central tumor infiltration from receiving CAR T-cell therapy. Moreover, elderly patients have a high risk of developing severe neurotoxic effects associated with immunotherapy treatment. In 2017, Abramson JS reported one case of successful CART19 therapy, which induced CR in a 68-year-old woman with CNS lymphoma (11). This study suggested that a CNS tumor is not an absolute contraindication to CAR T-cell therapy. Although new strategies for CART19 treatment have been developed in recent years, 21-35% of patients still experience relapse after anti-CD19 CAR T-cell induced remission (4). Simultaneously targeting another tumor antigen to prevent relapse has been proposed (27). As the cellular ligand of the tumor necrosis factor receptor family, CD70 is expressed on a wide variety of malignancies, including 71% of large B-cell lymphomas (14). A high level of CD70 expression is related to an unfavorable outcome for DLBCL, suggesting that this molecule may constitute a potential therapeutic target in selected DLBCLs (28, 29). Moreover, it has been shown that CD70-CARTs could effectively reduce tumor burden without impairing the immune response in experimental animal models (15).

In this study, we report the case of an elderly patient with R/R PCNS-DLBCL, who suffered a second relapse and failed

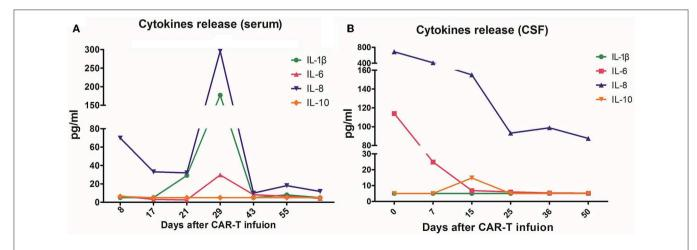

FIGURE 4 | The concentrations of interleukin (IL)-1 β , IL-6, IL-8, and IL-10 in plasma (A) and cerebrospinal fluid (CSF) (B) before and after CAR T-cell infusion. On day 29 after the infusion, the cytokines of the peripheral blood reached their highest peak, with IL-8 296 pg/mL and IL-1 β 177 pg/mL. In CSF, both IL- 6 and IL-8 showed a downward trend after infusion, while IL-1 β and IL-10 remained at low levels.

salvage treatment with high-dose chemotherapy. This patient was given CAR T-cell therapy targeting CD19 and CD70. The patient achieved 17 months disease-free survival without CRS, CRES or any other severe side effects. This case indicates that CAR T-cell therapy is a potentially promising treatment for patients with R/R PCNS-DLBCL. This is the first report presenting the feasibility of fourth-generation dual-target-specific CAR T-cell therapy in the treatment of PCNS-DLBCL. In this case, both 4SCAR19 and 4SCAR70 T-cells were still detectable on day 321 after CAR T-cell infusion. This result is consistent with a previous report that CAR T-cells can persist at high levels for a long time (30). The clinical symptoms of the patient were relieved by day 10, shortly after the peak expansion of both 4SCAR19 and 4SCAR70 T-cells that occurred on day 7 after infusion. A one-arm, multicenter, phase 1-2 trial has reported that 11 of the 32 evaluable patients (34%) maintained an ongoing response during follow-up for 24 months, but they no longer had detectable genetically marked CAR Tcells (31), which suggested that CR could be sustained after the disappearance of CAR T-cells in peripheral blood. The patient in our center achieved CR after 1 month and has maintained disease-free survival for 17 months after CAR T-cell therapy. It seems that the patient has a high probability of long-term disease-free survival according to the study, which suggested that achievement of complete or partial responses for 3 months might indicate long-term response durability (31).

It was reported that normal tissues of the CNS lack CD19 expression (32). CD70 expression is limited in CNS (33). To date, no serious adverse effects, such as CRS, have been reported in the preclinical studies of anti-CD70 CAR T-cell therapy (15, 34). The durable remission and absence of severe clinical toxicity in this patient indicates that the application of CAR19 T-cell therapy in combination with CAR70 T-cell therapy in patients with PCNS-DLBCL is potentially beneficial and safe.

The continued follow-up of this patient and the enrollment of more cases are needed to determine whether fourth-generation dual-target-specific CAR T-cell therapy is a therapeutic option for PCNSL.

DATA AVAILABILITY STATEMENT

The raw data supporting the conclusions of this article will be made available by the authors, without undue reservation, to any qualified researcher.

REFERENCES

- Kluin PM, Deckert M, Ferry JA. Primary diffuse large B-cell lymphoma of the CNS. In: Swerdlow SH, Campo E, Harris NL, editors. WHO Classification of Tumours of Haematopoietic and Lymphoid Tissues. Lyon: IARC Press (2008) p. 240–1.
- Low S, Han CH, Batchelor TT. Primary central nervous system lymphoma. *Ther Adv Neurol Disord.* (2018) 38:86–94. doi: 10.1177/17562864187 93562
- Hoang-Xuan K, Bessell E, Bromberg J, Hottinger AF, Preusser M, Rudà R, et al. Diagnosis and treatment of primary CNS lymphoma in immunocompetent patients: guidelines from the European Association for Neuro-Oncology. *Lancet Oncol.* (2015) 16:e322–32. doi: 10.1016/s1470-2045(15)00076-5

ETHICS STATEMENT

The studies involving human participants were reviewed and approved by Zhujiang Hospital, Southern Medical University Medical Ethics Committee. The patients/participants provided their written informed consent to participate in this study.

AUTHOR CONTRIBUTIONS

ST and XZ wrote the manuscript. ZG contributed to the data collection. RH revised the manuscript. CY contributed to patient management. YH took part in the registration of clinical research. ML completed the production of figures. YC was responsible for the detection of CAR T-cells and cytokines. YLiu and LC performed the production of CAR T-cells. YLi directed the clinical trial. All authors read and approved the final manuscript.

FUNDING

This study was supported by the Guangdong Science and Technology Department (No. 2017A020215183), the Startup Project for Clinical Trials of Southern Medical University (No. LC2016ZD027), the Major Program for Health Medical Collaborative Innovation of Guangzhou (No. 201704020216), and research funds from Natural Science Foundation of Guangdong Province, China (No. 2018B030311042), and Frontier Research Program of Guangzhou Regenerative Medicine and Health Guangdong Laboratory (No. 2018GZR110105014).

ACKNOWLEDGMENTS

The authors would like to thank all members of the study team, the patient, and his family.

SUPPLEMENTARY MATERIAL

The Supplementary Material for this article can be found online at: https://www.frontiersin.org/articles/10.3389/fonc. 2019.01350/full#supplementary-material

- Schuster SJ, Bishop, MR, Tam, CS, Waller EK, Borchmann P, McGuirk JP, et al. Tisagenlecleucel in adult relapsed or refractory diffuse large B-cell lymphoma. *N Engl J Med.* (2019) 380:45–56. doi: 10.1056/NEJMoa1804980
- June CH, Sadelain M. Chimeric antigen receptor therapy. N Engl J Med. (2018) 379:64–73. doi: 10.1056/NEJMra1706169
- Yu WL, Hua ZC. Chimeric antigen receptor T-cell (CAR T) therapy for hematologic and solid malignancies: efficacy and safety-a systematic review with meta-analysis. *Cancers*. (2019) 11:E47. doi: 10.3390/cancers11010047
- Neelapu SS, Locke FL, Bartlett NL, Lekakis LJ, Miklos DB, Jacobson CA, et al. Axicabtagene ciloleucel CAR T-cell therapy in refractory large B-cell lymphoma. N Engl J Med. (2017) 377:2531–44. doi: 10.1056/NEJMoa1707447
- 8. Schuster SJ, Bishop MR, Tam CS, Waller EK, Borchmann P, McGuirk JP, et al. Primary analysis of juliet: a global, pivotal, phase 2 trial of

CTL019 in adult patients with relapsed or refractory diffuse large B-cell lymphoma. *Blood.* (2017) 130:577. [Abstract retrieved from Abstracts in American Society of Hematology Annual Meeting. (Accession No. 577)]. doi: 10.1182/blood.V130.Suppl_1.577.577

- Schuster SJ, Bishop MR, Tam C, Waller EK, Borchmann P, Mcguirk J, et al. Global pivotal phase 2 trial of the CD19-targeted therapy CTL019 in adult patients with relapsed or refractory(R/R) diffuse large B-cell lymphoma (DLBCL)—an interim analysis. *Hematol. Oncol.* (2017) 35:27. [Abstract retrieved from Abstracts in 14th International Conference on Malignant Lymphoma Palazzo dei Congressi, Lugano (Switzerland). (Accession No. 27)]. doi: 10.1002/hon.2437_6
- Abramson SJ, Gordon L, Lia Palomba M, Alexander Lunning M, Arnason EJ, Forero-Torres A, et al. Updated safety and long term clinical outcomes in TRANSCEND NHL 001, pivotal trial of lisocabtagene maraleucel (JCAR017) in R/R aggressive NHL. J Clin Oncol. (2018) 36:7505. [Abstract retrieved from Abstracts in ASCO Annual Meeting. (Accession No. 27)]. doi: 10.1200/JCO.2018.36.15_suppl.7505
- Abramson JS, McGree B, Noyes S, Plummer S, Wong C, Chen YB, et al. Anti-CD19 CAR T Cells in CNS Diffuse Large-B-Cell Lymphoma. N Engl J Med. (2017) 377:783–4. doi: 10.1056/NEJMc1704610
- Chow VA, Shadman M, Gopal AK. Translating anti-CD19 CAR T-cell therapy into clinical practice for relapsed/refractory diffuse large B-cell lymphoma. *Blood.* (2018) 132:777–81. doi: 10.1182/blood-2018-04-839217
- Zhang E, Xu H. A new insight in chimeric antigen receptorengineered T cells for cancer immunotherapy. J Hematol Oncol. (2017) 10:1. doi: 10.1186/s13045-016-0379-6
- Lens SM, Drillenburg P, den Drijver BF, van Schijndel G, Pals ST, van Lier RA, et al. Aberrant expression and reverse signalling of CD70 on malignant B cells. *Br J Haematol.* (1999) 106:491–503.
- Shaffer DR, Savoldo B, Yi Z, Chow KK, Kakarla S, Spencer DM, et al. T cells redirected against CD70 for the immunotherapy of CD70-positive malignancies. *Blood.* (2011) 117:4304–14. doi: 10.1182/blood-2010-04-278218
- Park YP, Jin L, Bennett KB, Wang D, Fredenburg KM, Tseng JE, et al. CD70 as a target for chimeric antigen receptor T cells in head and neck squamous cell carcinoma. *Oral Oncol.* (2018) 78:145– 50. doi: 10.1016/j.oraloncology.2018.01.024
- Tu S, Huang R, Guo Z, Deng L, Song C, Zhou X, et al. Shortening the *ex vivo* culture of CD19-specific CAR T-cells retains potent efficacy against acute lymphoblastic leukemia without CRES or severe CRS. *Am J. Hematol.* (2019) 94: E322–5. doi: 10.1002/ajh.25630
- Chang LJ, Dong L, Zhu J, Ying Z, Kuo HH, Liu Y, et al. 4SCAR19 Chimeric antigen receptor-modified T cells as a breakthrough therapy for highly chemotherapy-resistant late-stage B cell lymphoma patients with bulky tumor mass. *Blood.* (2015) 126:264. [Abstract retrieved from Abstracts in American Society of Hematology Annual Meeting. (Accession No. 264)].
- Chang LJ, Li Y, Tu S, Lai X, Huang R, Tsao ST, et al. Phase I/II trial of multitarget chimeric antigen receptor modified T cells (4SCAR2.0) against relapsed or refractory lymphomas. *Blood.* (2018) 132:225. [Abstract retrieved from Abstracts in American Society of Hematology Annual Meeting. (Accession No. 225)]. doi: 10.1182/blood-2018-99-114396
- Mendez JS, Ostrom QT, Gittleman H, Kruchko C, DeAngelis LM, Barnholtz-Sloan JS, et al. The elderly left behind—changes in survival trends of primary central nervous system lymphoma over the past 4 decades. *Neuro Oncol.* (2018) 20:687–94. doi: 10.1093/neuonc/nox187
- Cai Q, Fang Y, Young KH. Primary central nervous system lymphoma: molecular pathogenesis and advances in treatment. *Transl Oncol.* (2019) 12:523–38. doi: 10.1016/j.tranon.2018.11.011
- Pentsova E, Deangelis LM, Omuro A. Methotrexate re-challenge for recurrent primary central nervous system lymphoma. J Neuro Oncol. (2014) 117:161– 5. doi: 10.1007/s11060-014-1370-0

- 23. Atilla E, Sahin U, Atilla PA, Merter M, Ozyurek E, Ceyhan K, et al. Allogeneic stem cell transplantation for relapsed primary central nervous system lymphoma: Is it feasible? *Hematol Oncol Stem Cell Ther.* (2018). doi: 10.1016/j.hemonc.2018.02.001. [Epub ahead of print].
- 24. Soussain C, Suzan F, Hoang-Xuan K, Cassoux N, Levy V, Azar N, et al. Results of intensive chemotherapy followed by hematopoietic stem-cell rescue in 22 patients with refractory or recurrent primary CNS lymphoma or intraocular lymphoma. J Clin Oncol. (2001) 19:742–9. doi: 10.1200/jco.2001.19.3.742
- Sierra del Rio M, Rousseau A, Soussain C, Ricard D, Hoang-Xuan K. Primary CNS lymphoma in immunocompetent patients. *Oncologist.* (2009) 14:526– 39. doi: 10.1634/theoncologist.2008-0236
- Kochenderfer JN, Wilson WH, Janik JE, Dudley ME, Stetler-Stevenson M, Feldman SA, et al. Eradication of B-lineage cells and regression of lymphoma in a patient treated with autologous T cells genetically engineered to recognize CD19. *Blood.* (2010) 116:4099–102. doi: 10.1182/blood-2010-04-2 81931
- Ruella M, Barrett DM, Kenderian SS, Shestova O, Hofmann TJ, Perazzelli J, et al. Dual CD19 and CD123 targeting prevents antigen-loss relapses after CD19-directed immunotherapies. J Clin Invest. (2016) 126:3814– 26. doi: 10.1172/JCI87366
- Phillips T, Barr PM, Park SI, Kolibaba K, Caimi PF, Chhabra S, et al. A phase 1 trial of SGN-CD70A in patients with CD70-positive diffuse large B cell lymphoma and mantle cell lymphoma. *Investigat New Drugs*. (2019) 37:297–306. doi: 10.1007/s10637-018-0655-0
- Bertrand P, Maingonnat C, Penther D, Guney S, Ruminy P, Picquenot JM, et al. The costimulatory molecule CD70 is regulated by distinct molecular mechanisms and is associated with overall survival in diffuse large B-cell lymphoma. *Genes Chromosomes Cancer.* (2013) 52:764–74. doi: 10.1002/gcc.22072
- Grupp SA, Kalos M, Barrett D, Aplenc R, Porter DL, Rheingold SR, et al. Chimeric antigen receptor-modified T cells for acute lymphoid leukemia. N Engl J Med. (2013) 368:1509–18. doi: 10.1056/NEJMoa12 15134
- Locke FL, Ghobadi A, Jacobson CA, Miklos DB, Lekakis LJ, Oluwole OO, et al. Long-term safety and activity of axicabtagene ciloleucel in refractory large B-cell lymphoma (ZUMA-1): a single-arm, multicentre, phase 1-2 trial. *Lancet Oncol.* (2019) 20:31–42. doi: 10.1016/S1470-2045(18)3 0864-7
- 32. Uckun FM, Jaszcz W, Ambrus JL, Fauci AS, Gajl-Peczalska K, Song CW, et al. Detailed studies on expression and function of CD19 surface determinant by using B43 monoclonal antibody and the clinical potential of anti-CD19 immunotoxins. *Blood.* (1988) 71:13–29.
- 33. Jin L, Ge H, Long Y, Yang C, Chang Y, Mu L, et al. CD70, a novel target of CAR T-cell therapy for gliomas. *Neuro Oncol.* (2018) 20:55– 65. doi: 10.1093/neuonc/nox116
- Wang QJ, Yu Z, Hanada KI, Patel K, Kleiner D, Restifo NP, et al. Preclinical evaluation of chimeric antigen receptors targeting CD70-expressing cancers. *Clin Cancer Res.* (2017) 23:2267–76. doi: 10.1158/1078-0432.CCR-16-1421

Conflict of Interest: The authors declare that the research was conducted in the absence of any commercial or financial relationships that could be construed as a potential conflict of interest.

Copyright © 2019 Tu, Zhou, Guo, Huang, Yue, He, Li, Chen, Liu, Chang and Li. This is an open-access article distributed under the terms of the Creative Commons Attribution License (CC BY). The use, distribution or reproduction in other forums is permitted, provided the original author(s) and the copyright owner(s) are credited and that the original publication in this journal is cited, in accordance with accepted academic practice. No use, distribution or reproduction is permitted which does not comply with these terms.