



Commentary: Efficacy and Safety of Dupilumab in Moderate-to-Severe Bullous Pemphigoid

Si-Hang Wang and Ya-Gang Zuo*

Department of Dermatology, State Key Laboratory of Complex Severe and Rare Diseases, Peking Union Medical College Hospital, Chinese Academy of Medical Science and Peking Union Medical College, National Clinical Research Center for Dermatologic and Immunologic Diseases, Beijing, China

Keywords: bullous pemphigoid, dupilumab, treatment, IL-4, IL-13

A Commentary on

Efficacy and Safety of Dupilumab in Moderate-to-Severe Bullous Pemphigoid

By Zhang Y, Xu Q, Chen L, Chen J, Zhang J, Zou Y, Gong T and Ji C (2021). Front. Immunol. 12:738907. doi: 10.3389/fimmu.2021.738907

OPEN ACCESS

Edited by:

Nobuo Kanazawa, Hyogo College of Medicine, Japan

Reviewed by:

Jun Yamagami, Keio University Hospital, Japan

*Correspondence:

Ya-Gang Zuo zuoyagang@263.net

Specialty section:

This article was submitted to Autoimmune and Autoinflammatory Disorders, a section of the journal Frontiers in Immunology

Received: 23 October 2021 Accepted: 08 November 2021 Published: 23 November 2021

Citation:

Wang S-H and Zuo Y-G (2021)
Commentary: Efficacy and Safety of
Dupilumab in Moderate-to-Severe
Bullous Pemphigoid.
Front. Immunol. 12:800609.
doi: 10.3389/fimmu.2021.800609

INTRODUCTION

Bullous pemphigoid (BP), a chronic autoimmune cutaneous blistering disorder affecting predominantly the elderly, is characterized by skin tense bullae formation and pruritus symptoms (1). Current treatments for mild BP patients include topical high potency corticosteroids, anti-inflammatory antibiotics (minocycline or doxycycline), and nicotinamide. Despite its toxicity and relatively high prevalence of adverse events, systemic nonspecific immunosuppressive therapies are applied for moderate to severe BP. Given the significant adverse effect caused by systemic steroids, novel targeted therapeutic approaches are warranted to provide corticosteroid-sparing with a favorable safety profile and induce durable drug responses. Additionally, traditional Chinese medicine, Tripterygium wilfordii Hook F (TwHF), in the treatment of BP is widespread in China on its immunomodulatory and anti-inflammatory properties. A low dose of 30-60 mg daily of TwHF is very well-tolerated and efficacious in mild or moderate BP patients (2). TwHF has been wildly used in our department as a corticosteroid-sparing agent, demonstrating a better safety profile than prednisolone monotherapy (2).

The improving awareness of the immunopathogenesis of BP has sparked an interest in newly-developed biologics as potentially efficient and safer alternative therapeutic options. Targeted therapies inhibiting T helper 2 (Th2) responses and its downstream immune cascade is appealing as increased evidence suggested their involvements in BP pathogenesis. Omalizumab targeting IgE, bertilimumab inactivating eotaxin-1, and mepolizumab blocking interleukin (IL)-5 have all recently been tested or applied in BP (3). In this respect, Zhang et al. recently described the efficacy and safety of dupilumab, an IL-4 receptor alpha unit antagonist inhibiting both IL-4 and IL-13 functions, in combination with conventional therapies (methylprednisolone and azathioprine) *versus* conventional therapies alone for treatment of 24 cases of moderate to severe BP (4). Time to stop new blisters formation and the total amount of conventional systemic therapies were significantly reduced in the dupilumab group, with a potent itching relieving activity showing in

1

Wang and Zuo Dupilumab in Bullous Pemphigoid

patients treated with dupilumab. More importantly, dupilumab introduction largely facilitated the tapering course of methylprednisolone, leading to disease control in a shorter time and a lower recurrence rate in a 32 weeks follow-up. This is the first retrospective case-control study in dupilumab treatment for BP.

Complicated immune interactions concerning the Th2 axis are markedly involved in BP pathogenesis (Figure 1). Th2 cells are strongly associated with the loss of tolerance of BP180 antigen in BP. Th2 cell epitope peptides, P2 (492-506 aa: VRKLKARVDE LERIR) and P5 (501-515 aa: ELERIRRSILPYGDS) from BP180 NC16A domain contributed to CD4+T cell activation, IL-4 expression, and B cells autoantibodies production in BP patients (5). Th2-associated cytokines (IL-4, IL-5, IL-13 and IL-31), and Th2-related chemokines (eotaxin, chemokine C-C motif ligand [CCL]13, and CCL18), as well as IgE and eosinophils, have been demonstrated to be significantly involved in the BP development (6-9). IL-4 and IL-13 are relevant to the recruitment and adhesion of eosinophil, differentiation of B lymphocytes, as well as the switch and synthesis of IgG4/IgE antibodies (7, 10-12). Levels of Th2-related chemokines CCL18 are also markedly higher in the blister fluids than in the sera of BP patients and control group. Furthermore, these elevated expressions correlate immediately with the disease course (13). In addition to causing dermal-epidermal separation and blistering formation, eosinophils may perpetuate

Th2 inflammation by secretion of IL-4, IL-5, and IL-13, indicating an eosinophil-Th2 cell interaction in BP (9). Also, eosinophils and cytokines such as IL-13 are closely connected with BP-related itching (14). Compared with healthy individuals, IL-4 and IL-13expressing T cells were elevated both in the sera and blisters of BP patients, showing a gradient between blister fluid and sera levels. After treatment with corticosteroids systemically, skin-homing IL-13 expressing T cells were significantly decreased, as well as an apparent clinical improvement, suggestive of a critical activity of IL-13 in the pathogenesis of BP lesions (11). One study detected the cytokine response to BP180 NC16A recombinant and proved a characteristic IgE and IL-4 effect with the strongest association with BP, providing evidence that IL-4 contributes significantly to BP pathogenesis (12). Given the vital role of IL-13 and IL-4 in BP development, inhibiting both of Th2 cytokines may result in a new therapeutic alternative in BP treatment.

Over the past five years, a variety of small case reports and series have described the efficacy of dupilumab in BP (15–19), in which a multicenter case series of 13 refractory BP patients was conducted in American, leading to satisfactory disease control in most cases (15). No dupilumab-related adverse events reported thus far. In clinical practice, similar efficacy was observed in our department when recalcitrant BP was treated with dupilumab combined with conventional therapies methylprednisolone and TwHF. Nevertheless, in some cases, transient eosinophilia was

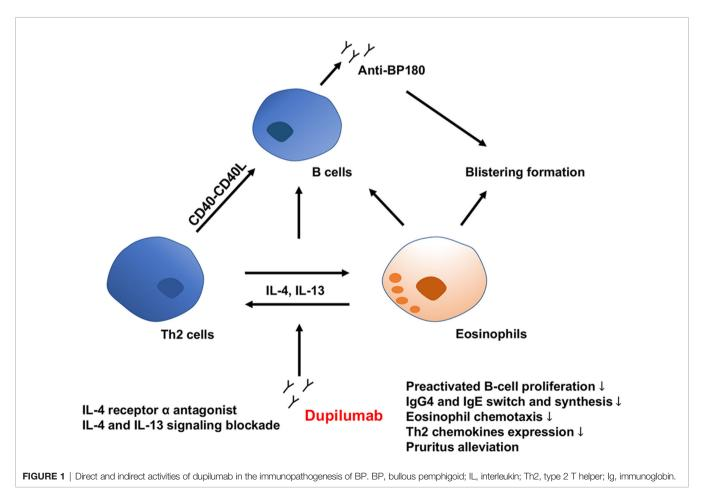

Wang and Zuo Dupilumab in Bullous Pemphigoid

observed in dupilumab monotherapy (unpublished data), which may be attributed to the unblocked Th2 cytokine IL-5 mediated eosinophil released from bone marrow. Concomitant nonspecific immunosuppressive therapies in dupilumab group may account for absent of eosinophilia in this study.

However, some concerns should be focused on. The medical history of 24 BP patients was not described in this study. Patients who take medications known to cause or aggravate BP (for example, angiotensin-converting enzyme inhibitors and dipeptidyl peptidase-4 inhibitors) and have other complications (for the possibility of tumor-associated BP) should be excluded or described clearly in methods. Also, the immunological effects of dupilumab such as anti-BP180 and anti-BP230 antibody titers and Th2-related cytokines/chemokines at pre-and post-treatment stages have not been elucidated. Additionally, the initial dosing regimen of concomitant systemic corticosteroids in the study was methylprednisolone 0.6 mg/kg/day for moderate and severe patients. According to the international guideline of BP, prednisolone 0.5 mg/kg/d and 0.75-1 mg/kg/d (methylprednisolone 0.4 mg/kg/d and 0.6-0.8 mg/kg/d) for moderate and severe patients, respectively, are maximally

REFERENCES

- Venning VA, Taghipour K, Mohd Mustapa MF, Highet AS, Kirtschig G. British Association of Dermatologists' Guidelines for the Management of Bullous Pemphigoid 2012. Br J Dermatol (2012) 167(6):1200–14. doi: 10.1111/ bjd.12072
- Ge XL, Li SZ, Jin X, Jin HZ, Zuo YG. Treatment of Bullous Pemphigoid in Chinese Patients With Tripterygium Wilfordii Hook F. *Dermatol Ther* (2020) 33(4):e13721. doi: 10.1111/dth.13721
- 3. Zhou T, Peng B, Geng S. Emerging Biomarkers and Therapeutic Strategies for Refractory Bullous Pemphigoid. *Front Immunol* (2021) 12:718073. doi: 10.3389/ fimmu.2021.718073
- Zhang Y, Xu Q, Chen L, Chen J, Zhang J, Zou Y, et al. Efficacy and Safety of Dupilumab in Moderate-To-Severe Bullous Pemphigoid. Front Immunol (2021) 12:738907. doi: 10.3389/fimmu.2021.738907
- Zhang J, Fang H, Shen S, Dang E, Li Q, Qiao P, et al. Identification of Immunodominant Th2-Cell Epitopes in Chinese Patients With Bullous Pemphigoid. J Invest Dermatol (2018) 138(9):1917–24. doi: 10.1016/j.jid.2018.03.1515
- Giomi B, Caproni M, Calzolari A, Bianchi B, Fabbri P. Th1, Th2 and Th3 Cytokines in the Pathogenesis of Bullous Pemphigoid. *J Dermatol Sci* (2002) 30(2):116–28. doi: 10.1016/s0923-1811(02)00067-1
- Rico MJ, Benning C, Weingart ES, Streilein RD, Hall RP3rd. Characterization of Skin Cytokines in Bullous Pemphigoid and Pemphigus Vulgaris. Br J Dermatol (1999) 140(6):1079–86. doi: 10.1046/j.1365-2133.1999.02907.x
- Gounni Abdelilah S, Wellemans V, Agouli M, Guenounou M, Hamid Q, Beck LA, et al. Increased Expression of Th2-Associated Chemokines in Bullous Pemphigoid Disease. Role of Eosinophils in the Production and Release of These Chemokines. Clin Immunol (2006) 120(2):220–31. doi: 10.1016/j.clim.2006.03.014
- Amber KT, Valdebran M, Kridin K, Grando SA. The Role of Eosinophils in Bullous Pemphigoid: A Developing Model of Eosinophil Pathogenicity in Mucocutaneous Disease. Front Med (Lausanne) (2018) 5:201. doi: 10.3389/ fmed.2018.00201
- Maglie R, Hertl M. Pharmacological Advances in Pemphigoid. Curr Opin Pharmacol (2019) 46:34–43. doi: 10.1016/j.coph.2018.12.007
- Teraki Y, Hotta T, Shiohara T. Skin-Homing Interleukin-4 and -13-Producing Cells Contribute to Bullous Pemphigoid: Remission of Disease is Associated With Increased Frequency of Interleukin-10-Producing Cells. *J Invest Dermatol* (2001) 117(5):1097–102. doi: 10.1046/j.0022-202x.2001.01505.x
- 12. Pickford WJ, Gudi V, Haggart AM, Lewis BJ, Herriot R, Barker RN, et al. T Cell Participation in Autoreactivity to NC16a Epitopes in Bullous

tolerable and efficacious (1). The study design should distinguish the different severity of BP receiving appropriate systemic steroids. Although increasing evidence suggests dupilumab treatment in recalcitrant BP, further prospective randomized controlled clinical trials with larger samples and more extended follow-up period are needed to clarify the optimized dosage and interval of dupilumab and define appropriate BP patient selection criteria.

AUTHOR CONTRIBUTIONS

The manuscript was written by S-HW with significant contributions from Y-GZ. All authors contributed to the article and approved the submitted version.

FUNDING

This study was supported by the National Natural Science Foundation of China (grant number 81972944) and the Beijing Natural Science Foundation (grant number 7192166).

- Pemphigoid. Clin Exp Immunol (2015) 180(2):189–200. doi: 10.1111/cei.12566
- Gunther C, Carballido-Perrig N, Kopp T, Carballido JM, Pfeiffer C. CCL18 is Expressed in Patients With Bullous Pemphigoid and Parallels Disease Course. Br J Dermatol (2009) 160(4):747–55. doi: 10.1111/j.1365-2133.2008.08979.x
- Hashimoto T, Kursewicz CD, Fayne RA, Nanda S, Shah SM, Nattkemper L, et al. Pathophysiologic Mechanisms of Itch in Bullous Pemphigoid. J Am Acad Dermatol (2020) 83(1):53–62. doi: 10.1016/j.jaad.2019.07.060
- Abdat R, Waldman RA, de Bedout V, Czernik A, McLeod M, King B, et al. Dupilumab as a Novel Therapy for Bullous Pemphigoid: A Multicenter Case Series. J Am Acad Dermatol (2020) 83(1):46–52. doi: 10.1016/j.jaad.2020.01.089
- Kaye A, Gordon SC, Deverapalli SC, Her MJ, Rosmarin D. Dupilumab for the Treatment of Recalcitrant Bullous Pemphigoid. *JAMA Dermatol* (2018) 154 (10):1225–6. doi: 10.1001/jamadermatol.2018.2526
- Seidman JS, Eichenfield DZ, Orme CM. Dupilumab for Bullous Pemphigoid With Intractable Pruritus. *Dermatol Online J* (2019) 25(11):13030/qt25q9w6r9. doi: 10.5070/D32511046147
- Seyed Jafari SM, Feldmeyer L, Bossart S, Simon D, Schlapbach C, Borradori L. Case Report: Combination of Omalizumab and Dupilumab for Recalcitrant Bullous Pemphigoid. Front Immunol (2020) 11:611549. doi: 10.3389/fimmu.2020.611549
- Saleh M, Reedy M, Torok H, Weaver J. Successful Treatment of Bullous Pemphigoid With Dupilumab: A Case and Brief Review of the Literature. Dermatol Online J (2021) 27(4):13030/qt0dv3f9h6. doi: 10.5070/D3274053155

Conflict of Interest: The authors declare that the research was conducted in the absence of any commercial or financial relationships that could be construed as a potential conflict of interest.

Publisher's Note: All claims expressed in this article are solely those of the authors and do not necessarily represent those of their affiliated organizations, or those of the publisher, the editors and the reviewers. Any product that may be evaluated in this article, or claim that may be made by its manufacturer, is not guaranteed or endorsed by the publisher.

Copyright © 2021 Wang and Zuo. This is an open-access article distributed under the terms of the Creative Commons Attribution License (CC BY). The use, distribution or reproduction in other forums is permitted, provided the original author(s) and the copyright owner(s) are credited and that the original publication in this journal is cited, in accordance with accepted academic practice. No use, distribution or reproduction is permitted which does not comply with these terms.