Respiratory Syndrome (SARS) has been associated with harm, and systematic review of corticosteroid use in patients with influenza was associated with increased mortality.<sup>11</sup> Thus, alternatives to corticosteroids were used to manage our patient with ES. IVIG, both diagnostic and therapeutic in this case, was used to treat our patient's thrombocytopenia. Thrombopoietin receptor agonists could also be considered in this scenario, as combination of these agents may be useful if platelet rebound is insufficient. It is difficult to know if autoimmune haemolytic anaemia in our patient is related to IVIG or underlying immune dysregulation from COVID-19. Nonetheless, treatment options are limited for patients with COVID-19 in this context, and further data are needed to guide the use of immunosuppression in patients with autoimmune complications of SARS coronavirus 2.

Based on the case above, we propose a framework for patients with COVID-19 with haematological dysfunction that addresses the acuity of bleeding, avoidance of immunosuppression, and support for both platelet and anaemia components of ES. Until more data emerge on the use of corticosteroids in setting of COVID-19, avoidance of corticosteroids should be considered in autoimmune haematological diseases in patients with COVID-19 in favour of alternative therapies.

### **Conflict of interest**

The authors have no potential conflict of interest to disclose.

Monica Li<sup>1</sup> Charles B. Nguyen<sup>1</sup> Zachary Yeung<sup>1</sup> Katherine Sanchez<sup>1</sup> Daniel Rosen<sup>2</sup> Sita Bushan<sup>1,2</sup> D <sup>1</sup>Baylor College of Medicine, and <sup>2</sup>Michael E. DeBakey VA Medical Center, Houston, TX, USA. E-mail: sita.bushan@bcm.edu

Keywords: clinical haematology, immune thrombocytopenia, anaemia

First published online 18 June 2020 doi: 10.1111/bjh.16846

#### References

- Lambotte O, Gelu-Simeon M, Maigne G, Kotb R, Buffet C, Delfraissy JF, et al. Pegylated interferon alpha-2a-associated life-threatening Evans' syndrome in a patient with chronic hepatitis C. J Infect. 2005;51:e113–5.
- Yamamoto G, Hosoi M, Miyagawa T, Ohmatsu H, Ichikawa M, Sugaya M, et al. Evans syndrome with cytomegalovirus infection followed by emerging peripheral T-cell lymphoma. *Ann Hematol.* 2012;91:123–4.
- Tanaka Y, Masuya M, Katayama N, Miyata E, Sugimoto Y, Shibasaki T, et al. Development of mixed-type autoimmune hemolytic anemia and Evans' syndrome following chicken pox infection in a case of low-titer cold agglutinin disease. *Int J Hematol.* 2006;84:220–3.
- Hyun DW, Kim DH, Jung JT, Sohn SK, Lee JT, Lee KB. A case of Epstein-Barr virus infection presented as Evans syndrome. *Korean J Hema*tol. 1998;33:438–42.
- Zhou F, Yu T, Du R, Fan G, Liu Y, Liu Z, et al. Clinical course and risk factors for mortality of adult inpatients with COVID-19 in Wuhan, China: a retrospective cohort study. *Lancet.* 2020;395:1054–62.
- Chen N, Zhou M, Dong X, Qu J, Gong F, Han Y, et al. Epidemiological and clinical characteristics of 99 cases of 2019 novel coronavirus pneumonia in Wuhan, China: a descriptive study. *Lancet.* 2020;395:507–13.
- Wu C, Chen X, Cai Y, Xia J, Zhou X, Xu S, et al. Risk factors associated with acute respiratory distress syndrome and death in patients with Coronavirus disease 2019 Pneumonia in Wuhan. *JAMA Intern Med.* 2020 [Epub ahead of print]. DOI: 10.1001/jamainternmed.2020.0994.
- Lippi G, Plebani M, Henry BM. Thrombocytopenia is associated with severe coronavirus disease 2019 (COVID-19) infections: a meta-analysis. *Clin Chim Acta*. 2020;506:145–8.
- Tang N, Li D, Wang X, Sun Z. Abnormal coagulation parameters are associated with poor prognosis in patients with novel coronavirus pneumonia. J Thromb Haemost. 2020;18:844–7.
- Centers for Disease Control. Interim Clinical Guidance for Management of Patients with Confirmed Coronavirus Disease (COVID-19). 2020. Available from: https://www.cdc.gov/coronavirus/2019-ncov/hcp/clinical-guida nce-management-patients.html.
- World Health Organization. Clinical management of severe acute respiratory infection (SARI) when COVID-19 disease is suspected 2020. Available from: https://www.who.int/publications-detail/clinical-management-of-severe-acuterespiratory-infection-when-novel-coronavirus-(ncov)-infection-is-suspected.
- Jaime-Perez JC, Aguilar-Calderon PE, Salazar-Cavazos L, Gomez-Almaguer D. Evans syndrome: clinical perspectives, biological insights and treatment modalities. J Blood Med. 2018;9:171–84.
- Duan N, Zhao M, Wang Y, Qu Y, Liu H, Wang H, et al. Expression of BTK/p-BTK is different between CD5(+) and CD5(-) B lymphocytes from Autoimmune Hemolytic Anemia/Evans syndromes. *Hematology*. 2019;24:588–95.
- Huang C, Wang Y, Li X, Ren L, Zhao J, Hu Y, et al. Clinical features of patients infected with 2019 novel coronavirus in Wuhan, China. *Lancet*. 2020;395:497–506.
- Bhimraj A, Morgan RL, Shumaker AH, Lavergne V, Baden L, Cheng VC, et al. Infectious Diseases Society of America Guidelines on the treatment and management of patients with COVID-19. *Clin Infect Dis.* 2020 [Epub ahead of print]. DOI: https://doi.org/10.1093/cid/ciaa478.

# COVID-19-associated immune thrombocytopenia

Thrombocytopenia is a risk factor for increased morbidity and mortality in patients infected with the new severe acute respiratory syndrome coronavirus 2, SARS-CoV-2 (COVID- 19 infection).<sup>1</sup> Thrombocytopenia in COVID-19 patients may be caused by disseminated intravascular coagulation (DIC), sepsis or be drug-induced. Recently a single case

© 2020 British Society for Haematology and John Wiley & Sons Ltd British Journal of Haematology, 2020, **190**, e57–e94

#### Correspondence

Table I. Patient characteristics of the three patients with COVID-19-associated immune thrombocytopenia.

	Patient 1	Patient 2	Patient 3	Reference range
Age	59	66	67	
Sex	Male	Female	Male	
Haemoglobin level (mmol/l)	8.3	8.0	9.3	8.6-10.5
Platelet count $(\times 10^9/l)$	<3	2	338	150-370
Leucocyte count (×10 <sup>9</sup> /l)	3.9	5.8	11.2	3.5-10
Lymphocyte count $(\times 10^{9}/l)$	0.4	0.7	0.86	0.5-5
PT (s)	12.5	10.4	n.d.	10.9-13.3
APTT (s)	22.0	22.8	n.d.	22.0-32.0
D-dimer (µg/l)	n.d.	1411	>35 200	0-500
Autoantibodies				
GPIb	Positive	Negative	n.d.	
GPIIBIIa	Positive	Negative	n.d.	
GPV	Positive	Negative	n.d.	
Anti-cardiolipin antibodies	n.d.	Negative	n.d.	
Anti-beta-2-glycoprotein I	n.d.	Negative	n.d.	
Thrombopoietin (Units/ml)	56	100	n.d.	4-32
Virus serology				
HIV	Negative	Negative	n.d.	
Hepatitis B and C	Negative	Negative	n.d.	
EBV	Negative	Negative	n.d.	
Parvo B19 virus	Negative	n.d.	n.d.	
CMV virus	Negative	n.d.	288/P	
Helicobacter pylori	Negative	Negative	n.d.	
Interleukin-6 (ng/l)	19	3	270	<10

GP, glycoprotein; HIV, human immunodeficiency virus; EBV, Epstein-Barr virus; CMV, cytomegalovirus; n.d., not done.

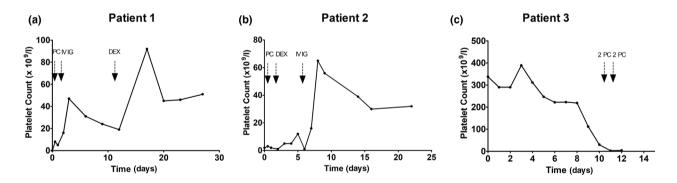

Fig 1. The course of platelet counts of three patients (A-C) with COVID-19-associated immune thrombocytopenia. Patient 3 (C) died at day 13 because of an intracerebral bleeding. IVIG, intravenous immunoglobulins (1 g/kg on two consecutive days); PC, platelet concentrate transfusion; DEX, 4 days 40 mg/day treatment with dexamethasone.

report suggested immune thrombocytopenia (ITP) may be associated with COVID-19 infection.<sup>2</sup> ITP is a rare autoimmune disease characterised by a platelet count  $<100 \times 10^{9}$ /l, leading to an increased risk of bleeding.<sup>3</sup> Several risk factors have been described for ITP including environmental (e.g. infection, malignancy and drugs) and genetic predisposition.<sup>4</sup> We report here the first case series of three patients with ITP associated with COVID-19 infection.

Patient 1 is a 59-year-old man, known for 10 years with a stage IV neuroendocrine tumour (NET) of the small bowel, who presented with oral mucosal petechiae and spontaneous

skin haematomas. He also experienced symptoms of coughing and fever 10 days before presentation and his partner had a documented COVID-19 infection. Full blood counts showed an isolated thrombocytopenia ( $<3 \times 10^9$ /l) without signs of dysplasia in the peripheral blood film and he tested positive for COVID-19 by polymerase chain reaction (PCR) on a nasopharyngeal swab. Additional diagnostic procedures showed no signs of NET progression or other infections (Table I; Figure S1A, B). After excluding other causes of thrombocytopenia, including DIC, bacterial sepsis and medication, he was diagnosed with COVID-19-associated ITP. He was treated with platelet transfusion, without increment, followed by intravenous immunoglobulins (IVIG) 1 g/kg for two days. Platelet autoantibodies were tested positive. After an increase to  $47 \times 10^9$ /l, platelet count dropped to  $19 \times 10^9$ /l when dexamethasone was started leading to a platelet count of  $51 \times 10^9$ /l on day 27 (Fig 1A).

Patient 2, a 66-year-old woman with hypertension, presented with petechiae, spontaneous epistaxis and increased blood loss from haemorrhoids since three weeks (Figure S2). Four weeks before admission she experienced fever, dyspnoea and coughing during a week, followed by diarrhoea and vomiting for several days. On admission, oropharyngeal swab PCR confirmed COVID-19 infection. Platelet counts at admission were  $2 \times 10^9$ /l (Table I). Additional diagnostics showed no signs of other infections, recent medication changes or antiphospholipid antibodies. Autoantibodies to platelets tested negative. One unit of platelets was administered without increment. She was diagnosed with COVID-19-associated ITP and treated with dexamethasone 40 mg daily for four days. Without any response on day 6 patient received IVIG resulting in a platelet count of  $32 \times 10^9$ /l on day 22 (Fig 1B).

Patient 3, a 67-year-old man with a history of hypertension and diabetes mellitus, presented with fever, coughing and dyspnoea since nine days. Blood counts were normal at admission and his computed-tomography (CT) scan showed bilateral infiltrates. He was diagnosed with COVID-19 by PCR on oropharyngeal swab. Because of respiratory failure he was transferred to the ICU at day 2 and intubated on day 3. On day 10 a CT scan was repeated due to lack of respiratory improvement, which showed segmental pulmonary embolism for which he was treated with unfractionated heparin. Platelet counts dropped from  $112 \times 10^{9}$ /l on day 10 to  $3 \times 10^{9}$ /l on day 12 (Fig 1C). His clinical condition as well as other coagulation parameters remained stable and heparin-induced thrombocytopenia was excluded (Table I). Laboratory examination excluded pseudothrombocytopenia and thrombotic thrombocytopenic purpura. Anticoagulant therapy was continued with a target platelet count of  $>40 \times 10^9/$ l. Unfortunately, he did not have increments on platelet transfusions and died of an intracerebral bleeding within 24 h. Based on the course of platelet counts and exclusion of other causes we consider the thrombocytopenia as COVID-19-associated ITP.

Viral infections are associated with ITP.<sup>4</sup> Here we describe the first case series of three patients with COVID-19-associated ITP. The ITP occurred not only during active COVID-19 infection, but also up to 10 days after the clinical COVID-19 symptoms subsided. Diagnosis of COVID-19-associated ITP may be difficult because of several other potential causes, for instance the coagulation activation by COVID-19 infection leading to DIC and subsequent thrombocytopenia. Also, treatments for COVID-19, including heparin, azithromycin and hydroxychloroquine, may lead to thrombocytopenia.<sup>1</sup>

© 2020 British Society for Haematology and John Wiley & Sons Ltd British Journal of Haematology, 2020, **190**, e57–e94

The goal of ITP treatment is preventing severe bleeding by providing a safe platelet count.<sup>3</sup> Treatment for COVID-19-associated ITP may pose several issues. Commonly used treatments include IVIG, glucocorticoids or thrombopoietin receptor agonists (TPO-RAs).<sup>3</sup> IVIG are generally reserved for ITP patients who require a rapid increase in platelet count. A disadvantage of IVIG is that they are not curative and often poorly tolerated.<sup>3</sup> As IVIG inhibit the phagocytic capabilities of macrophages,4 treatment with IVIG in an early stage of COVID-19 may be successful.<sup>5</sup> Additionally, some COVID-19 patients who suffered deterioration of clinical symptoms have been salvaged by IVIG treatment.<sup>6</sup> IVIG was chosen in patient 1 because of active bleeding and the relative contraindication of glucocorticoid treatment, which may interfere with the somatostatin analogue therapy for the NET, and in patient 2 because of failure of dexamethasone treatment. Glucocorticoids comprise the primary treatment of ITP.3 However, glucocorticoids are considered harmful for patients with COVID-19 infection as they inhibit immune responses and clearance of the SARS-COV-2 virus.7 Patient 2 received treatment with dexamethasone because she had no symptoms of the COVID-19 infection for over a week. She received a short course of high-dose dexamethasone rather than a longer period of prednisone which is associated with significant toxicities and a longer time to response.8 COVID-19 infection may be accompanied by thrombocytopenia as a result of DIC, which is associated with a strongly increased risk of thromboembolism reported in 30% of the patients.9 As treatment with TPO-RA has shown in selected cases to increase the risk of venous thromboembolism,<sup>10</sup> it should be used with caution in COVID-19 infection.

In conclusion, this is the first case series of three patients with a COVID-19-associated ITP. It is important to be aware of this severe complication of a COVID-19 infection and should be diagnosed and treated immediately. Failure to recognise it on time may ultimately lead to fatal complications, as shown in one of our patients. Choice of treatment of ITP should be based on balancing the risk of bleeding due to ITP *versus* potential deterioration of COVID-19 infection due to immunosuppressive therapy.

#### **Author Contributions**

FNC and AJGJ designed the project. GB, FNC, FWGL and AJGJ analysed the data and wrote the manuscript. GB, PGNJM, FWGL, PAWB and JH interpreted the data, commented, provided essential clinical input and reviewed the manuscript. All authors approved the final version of the manuscript.

## **Conflicts of Interest**

The authors declare that there are no conflicts of interest in carrying out this study.

Gienke Bomhof<sup>1</sup> Pim G. N. J. Mutsaers<sup>2</sup> Frank W. G. Leebeek<sup>2</sup> D Peter A. W. te Boekhorst<sup>2</sup> Johannes Hofland<sup>3</sup> F. Nanne Croles<sup>1</sup> A. I. Gerard Jansen<sup>2</sup>

<sup>1</sup>Department of Internal Medicine, Hospital St Jansdal, Harderwijk, <sup>2</sup>Department of Hematology, Erasmus University Medical Center and <sup>3</sup>Department of Internal Medicine, Section of Endocrinology, Erasmus University Medical Center, Rotterdam, the Netherlands. E-mail: a.j.g.jansen@erasmusmc.nl

First published online 8 June 2020 doi: 10.1111/bjh.16850

#### **Supporting Information**

Additional supporting information may be found online in the Supporting Information section at the end of the article.

Fig S1. (A) Bone marrow aspirate with May–Grünwald Giemsa staining and at  $613 \times$  magnification. Normal cellularity and an increase in ther amount of megakaryocytes were found.

**Fig S1.** (B) Bone marrow trephine biopsy (PAS staining, original object lens magnification  $20\times$ ) with a cluster of three megakaryocytes (Meg). The number is increased; however, they appear morphologically normal. Note the erythropoiesis organised in regularly spaced erythrons (E) and the mestastasis (M) of the neuroendocrine tumour. Although minimal localisation of NET cells was found in the bone marrow, no signs of dysplasia were found. Additionally, with

a normal haemoglobin value and leucocyte count we assumed localisation of the NET cells in the bone marrow could not explain the low platelet count, making the diagnosis of ITP more likely.

Fig S2. Petechiae on the left leg of patient 2.

#### References

- Liu Y, Sun W, Guo Y, Chen L, Zhang L, Zhao S, et al. Association between platelet parameters and mortality in coronavirus disease 2019: retrospective cohort study. *Platelets*. 2020;209:1–7.
- Zulfiqar AA, Lorenzo-Villalba N, Hassler P, Andres E. Immune thrombocytopenic purpura in a patient with COVID-19. N Engl J Med. 2020;382 (18):e43.
- Cooper N, Ghanima W. Immune thrombocytopenia. N Engl J Med. 2019;381:945–55.
- Swinkels M, Rijkers M, Voorberg J, Vidarsson G, Leebeek FWG, Jansen AJG. Emerging concepts in immune thrombocytopenia. *Front Immunol.* 2018;9:880.
- Cao W, Liu X, Bai T, Fan H, Hong K, Song H, et al. High-dose intravenous immunoglobulin as a therapeutic option for deteriorating patients with coronavirus disease 2019. *Open Forum Infect Dis.* 2020;7:ofaa102.
- Xie Y, Cao S, Dong H, Li Q, Chen E, Zhang W, et al. Effect of regular intravenous immunoglobulin therapy on prognosis of severe pneumonia in patients with COVID-19. J Infect. 2020. https://doi.org/10.1016/j.jinf. 2020.03.044
- Russell CD, Millar JE, Baillie JK. Clinical evidence does not support corticosteroid treatment for 2019-nCoV lung injury. *Lancet.* 2020;395: 473–5.
- Wang L, Xu L, Hao H, Jansen AJG, Liu G, Li H, et al. First line treatment of adult patients with primary immune thrombocytopenia: a real-world study. *Platelets*. 2020;31:55–61.
- Klok FA, Kruip MJHA, van der Meer NJM, Arbous MS, Gommers DAMPJ, Kant KM, et al. Incidence of thrombotic complications in critically ill ICU patients with COVID-19. *Thromb Res.* 2020. pii: S0049–3848 (20)30120–1. https://doi.org/10.1016/j.thromres.2020.04.013.
- Jansen AJG, Swart RM, te Boekhorst PAW. Thrombopoietin-receptor agonists for immune thrombocytopenia. N Engl J Med. 2011;365:2240–1.

# Clinical outcome of coronavirus disease 2019 in haematooncology patients

Since being identified in China in December 2019, coronavirus disease 2019 (COVID-19) has rapidly evolved into a global pandemic with over 4 million cases and more than 270 000 deaths.<sup>1</sup> Following the first reported cases in the United Kingdom (UK) in late January 2020, numbers have continued to rise, with 223 060 cases and 32 065 deaths reported as of May 11, 2020.<sup>2</sup> Initial reports from China have indicated that COVID-19 has an overall mortality rate of 1·4%. However, the prognosis varies widely between groups, with age over 60 years and underlying conditions (including hypertension, diabetes, cardiovascular disease and cancer) identified as risk factors for severe disease and death.<sup>3</sup> The initial reports from China show that patients with cancer are over-represented among individuals who develop severe COVID-19 after contracting the virus.<sup>4</sup> Patients with haema-tological malignancies are expected to be at increased risk of adverse outcomes from this viral infection, due to being immunosuppressed as a consequence of the underlying cancer, and from the effects of therapy. This has led to a variety of recommendations to reduce the risk from COVID-19, including 'shielding' by self-isolating at home for prolonged periods and alterations to therapy such as delaying or even