

How to learn and to perform endoscopic ultrasound and endobronchial ultrasound for lung cancer staging: A structured guide and review

Lars Konge, Sara Colella¹, Peter Vilmann², Paul Frost Clementsen¹

Centre for Clinical Education, University of Copenaghen and The Capital Region of Denmark, Copenaghen, ¹Department of Pulmonary Medicine, Gentofte University Hospital, Hellerup, ²Department of Surgical Gastroenterology, Copenaghen University Hospital, Herlev, Copenaghen, Denmark

ABSTRACT

The learning of transesophageal ultrasound guided fine needle aspiration (FNA) (endoscopic ultrasound-FNA), and endobronchial ultrasound guided transbronchial needle aspiration (endosonography) should be based on the following steps: Acquiring theoretical knowledge, training on simulators, and supervised performance on patients. Each step should be completed by passing a validated exam before proceeding to the next step. This approach will assure basic competency on all levels, and testing also facilitates learning and improves retention. Competence in endosonography can be based on a systematic an easy principle consisting of 2 times six anatomical landmarks.

Key words: Endosonography, training, technique

INTRODUCTION

Patients with tumors in the lungs and the mediastinum undergo computed tomographic evaluation (computed tomography [CT] scanning) and/or positron emission tomographic (PET) scanning. Unfortunately, these have limited specificity in both diagnosis and staging. Transesophageal ultrasound guided fine needle aspiration (FNA) (endoscopic ultrasound [EUS]-FNA) and endobronchial ultrasound guided transbronchial needle aspiration (EBUS-TBNA) (endosonography) can visualize and provide biopsies from these tumors and other structures that cannot be reached otherwise, and

Access this article online	
Quick Response Code:	Website: www.eusjournal.com
	DOI: 10.4103/2303-9027.151297

that cannot be correctly diagnosed with CT and PET. However, endosonography is very operator-dependent making it essential to have competent physicians. There is a need for systematic and efficient training and certification in endosonography.

How to learn endosonography

Miller described a four layered pyramid for acquiring competence [Figure 1].^[1] The two first steps ("knows" and "knows how") relate to the theoretical knowledge that should establish a base for practical training and performance. Step 3 ("shows how") is a performance in a simulated environment, and step 4 ("does") is the actual performance on patients.

A systematic training program in endosonography should be based on the same steps: Theoretical knowledge, performance on simulators, and supervised performance on patients. Each step should be completed by passing a validated exam before passing on to the next step. This approach will assure basic

Address for correspondence

Dr. Sara Colella, Department of Pulmonary Medicine, Gentofte University Hospital, Hellerup, Denmark. E-mail: colellasara@hotmail.it Received: 2013-11-26; Accepted: 2014-03-01

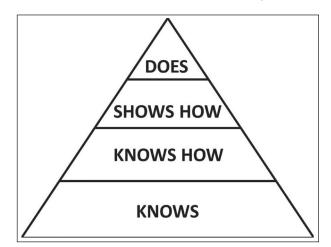

Figure 1. Miller's pyramid

competency on all levels, and testing also facilitates learning and improves retention.^[2]

Theoretical knowledge

The theoretical knowledge is the basis for proceeding to training on simulators and supervised clinical training. The anatomy of the mediastinum, and the theoretical approach to endosonography including indications and contraindications can be learned from textbooks, scientific journals and courses^[3,4] (Colella *et al.* this volume). The acquired knowledge should be tested using a validated theoretical exam, that is, a test based on multiple choice questions.

Simulation-based training

In an era with increased focus on patient safety, it is no longer acceptable to put the burden of initial training on the patients. The initial, steep part of the learning curve could be overcome using simulators. "Large effects for outcomes of knowledge, skills, and behaviors and moderate effects for patient-related outcomes" were found in a systematic review and metaanalysis regarding technology-enhanced simulation-based on 607 papers.^[5] Endosonography can be practiced on rubber models, animal organs, live anesthetized animals, and virtual-reality simulators. These methods all seem beneficial, and a study regarding computer simulation and wet lab simulation found both to be effective and complementary.^[6,7] Unfortunately, there are no commercially available virtual-reality simulators for practicing EUS-FNA, but it is possible to practice EBUS-TBNA on both the GI Bronch MentorTM (Simbionix, Cleveland, Ohio, USA) and the AccuTouch Flexible Bronchoscopy SimulatorTM (CAE Healthcare, Montreal, Que., Canada). Evidence for construct validity has been found for both simulators, and standardized

test including pass/fail-standards has been developed for the GI Bronch Mentor.^[8,9] As discussed above such an exam should be passed before proceeding to practicing on patients.

Supervised performance on patients

Not all aspects of the procedure can be practiced on simulators, and no simulator is 100% realistic. Even after passing a simulation-based test the trainee should perform the initial endosonography procedures under supervision — self-learning of endosonography should be discouraged.^[10] The number of supervised procedures necessary varies from trainee to trainee. Specific tools for assessment of performance in endosonography could be used for giving feedback and monitoring trainees' progression, [11,12] and all programs should continuously monitor their outcomes. It is impossible to quote a certain number of performed procedures that will guarantee basic competence in endosonography. Studies on EBUS learning curves have shown that performance of 50 procedures does not ensure basic competency,^[13,14] and a study exploring learning curves for EUS for lung cancer staging found that 20 procedures were not enough to ensure basic competency.^[15] The above-mentioned assessment tools could be an important help in determining when basic competency is acquired, and the trainee is ready to perform endosonography independently.

Systematic and stepwise approach to endosonography In learning and performing endosonography three steps should be followed:

- 1. "Pattern recognition": Learn to recognize anatomic landmarks by observing the procedure when performed by an experienced colleague in the clinical setting or on a simulator.
- 2. "Handling of the endoscope": Be able to insert the endoscope and to "produce" the pictures, which is much more difficult than watching an experienced examiner doing the procedure.
- 3. "How to take biopsies": Learn to position the transducer correctly and to use a sheet and the needle.

Pattern recognition

Six landmarks for basic pattern recognition in EUS and EBUS, respectively, are recognized. A more detailed description of anatomical landmarks and borders is found in the International Association for the Study of Lung Cancer staging map.^[16]

The six endoscopic ultrasound landmarks are shown in Figures 2 and 3 and are described in Table 1.

- 1. The liver: Introduce the EUS endoscope into the esophagus and go down below the diaphragm. Turn the handle slightly counterclockwise and find the left liver lobe.
- 2. Aorta: Turn the endoscope clockwise and find the aorta with the celiac trunk and the superior mesenteric artery.
- 3. The left adrenal gland: Turn the endoscope further clockwise and press the big wheel gently till you find the left adrenal gland (it resembles a small bird) close to the upper pole of the left kidney.
- 4. Station 7: Retract the endoscope to the mediastinum and find the subcarinal lymph node, station 7, close to the left atrium and the right pulmonary artery.

Table 1. Description of the six anatomical landmarks during EUS

Liver	Left liver lobe, just below the diaphragm
Aorta	Abdominal part of the aorta, with the origin of the celiac trunk and superior mesenteric artery
Left adrenal gland	Above the left kidney close to the transducer. It resembles a small bird
Station 7	Above the right pulmonary artery and the left atrium in the picture
Station 4L	Between the aortic arch and the left pulmonary artery. Notice the biopsy needle in 4L
Station 4R	The lymph node is seen to the left and the azygos vein to the right

EUS: Endoscopic ultrasound

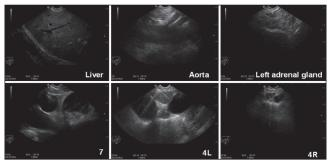

Figure 2. Ultrasound photos of the six endoscopic ultrasound landmarks. Figure 3 and Table 1 for additional details

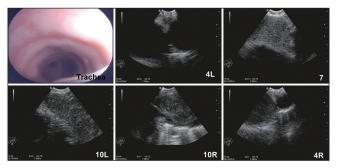

Figure 4. Ultrasound photos of the six endobronchial ultrasound guided landmarks. Figure 5 and Table 2 for additional details

- 5. Station 4L: Retract the endoscope a few centimeters and notice the reflections from the trachea. Turn counterclockwise and station 4L is found between the aortic arch and the left pulmonary artery (the vessels resemble the ears of mickey mouse).
- 6. Station 4R: Turn clockwise till you pass the trachea again and find the azygos vein. Retract the endoscope till it disappears into the superior caval vein and search for station 4R. However, it can hide behind the trachea.

The six endobronchial ultrasound landmarks are shown in Figures 4 and 5 and are described in Table 2.

- 1. Trachea: This landmark is easy to recognize, when you have first managed to introduce the endoscope.
- 2. Station 4L: Turn the endoscope counterclockwise and look for station 4L between the arch of the aorta and the left pulmonary artery. With this position of the transducer, you may also be able to discern station 5 and 6.
- 3. Station 7: Is found below the carina with the EBUS scope in the right or the left main bronchus facing medially.
- 4. Station 10L: Is found when looking upwards with the transducer in the left upper-lobe bronchus.
- 5. Station 10R: Is found when looking upwards with the transducer in the right upper-lobe bronchus. Station 10R lies caudal to the inferior border of the azygos vein close to the right main bronchus.

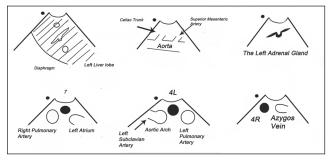

Figure 3. Schematic drawings of the six anatomical landmarks during endoscopic ultrasound

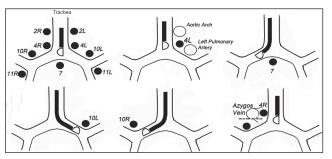

Figure 5. Schematic drawings of the six anatomical landmarks during endobronchial ultrasound guided

6. Station 4R: Look for the azygos vein by turning the transducer to the right in the trachea. The inferior border of the azygos vein marks the inferior border of station 4R.

Table 2. Description of the six anatomical landmarksduring EBUS

Trachea	After the introduction of the EBUS scope between the vocal cord and looking downwards. Notice the transducer in the lower right part of the picture
Station 4L	The transducer is in the left lower part of the trachea. Station 4L lies between the aortic arch and the left pulmonary artery
Station 7	The transducer is in the right main bronchus and is looking medially. Station 7 lies between the left atrium and the right pulmonary artery. You can also choose to find station 7 from the left main bronchus
Station 10L	The transducer is in the left upper lobe bronchus and is looking upwards
Station 10R	The transducer is in the right upper lobe bronchus and is looking upwards
Station 4R	The transducer is in the right lower part of the trachea and the azygos vein is seen to the right in the picture

EBUS: Endobronchial ultrasound

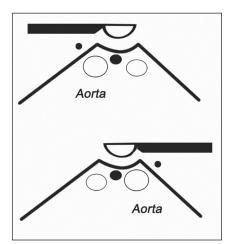

Figure 6. "The dot"

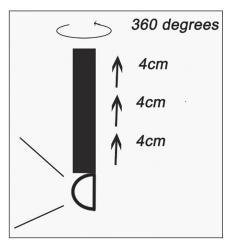

Figure 8. The sistematic inspection with the EUS scope

Handling of the endoscope: tips and tricks

"The dot" shows where the proximal part of the endoscope on the ultrasonic picture is located. It could be located either on the left or the right side [Figure 6].

Using the EUS scope, a rotation to the right (clockwise) of the handle moves the transducer to the right side of the body, when the transducer is directed ventrally, that is, is above the diaphragm. A rotation to the right moves the transducer to the left side of the body when the transducer is directed dorsally that is, is below the diaphragm [Figure 7].

All regions should be inspected systematically with a 360° rotation for every 4 cm. Do not overlook any structures near the esophagus or the central airways [Figure 8].

When performing EBUS, it must be remembered that the view is typically in an oblique direction of 30°, so it can be difficult to get access to the trachea [Figure 9].

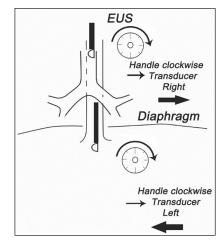

Figure 7. How to handle the EUS scope

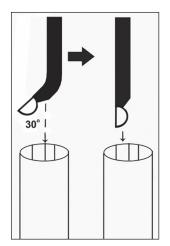

Figure 9. How to access in the trachea with an EBUS scope



Figure 10. The needle equipment mounted on an EBUS scope

How to take biopsies

When the target structure is identified, a biopsy can be taken.

- 1. Insert the sheet in the operative channel of the endoscope and lock it
- 2. Adjust the sheet with the tip a few millimeters outside the endoscope
- 3. Move the needle with the stylet a few millimeters forward
- 4. Retract the stylet 1 cm to make the needle sharp
- 5. Hit the target
- 6. Reinsert the stylet and then remove it
- 7. Connect the suction to the needle and move it back and forth
- 8. Stop moving needle and cease suction
- 9. Retract the needle and make sure the needle is in the upper position
- 10. Lock the needle and remove the equipment from the endoscope.

Needles from different companies are slightly different, but the main principles are the same. The most often used needle for both EUS-FNA and EBUS-TBNA is a 22 G needle, but a 19 G needle is also available for EUS-FNA [Figure 10].

The needle equipment mounted on an EBUS endoscope [Figure 11].

The arrow is pointing at the needle with the stylet inside coming out of the sheet.

How to handle the biopsy material

Even the most perfect endoscopic procedure could be wasted if the material is handled incorrectly. It is advisable that the operator stays in close touch with the



Figure 11. The arrow is pointing at the needle with the stylet inside coming out of the sheet

pathologist and others (for example microbiologist) to ensure optimal handling.

How to describe the findings

Finally, when the procedure is finished, a systematic description is mandatory. The 2 times six landmarks have to be recorded and making photos of the findings can be helpful. The appearance of lymph nodes regarding size (short axis), shape (oval or round), margin, echogenicity (homogeneous or heterogeneous), presence of a central hilar structure and hypoechoic areas as a sign of necrosis have to be recorded. This can also to some extent help to predict the probability of malignancy.^[17]

CONCLUSION

Endosonography is very dependent on the operator and should be learned and performed in a systematic way.

REFERENCES

- 1. Miller GE. The assessment of clinical skills/competence/performance. *Acad Med* 1990;65:S63-7.
- Kromann CB, Jensen ML, Ringsted C. The effect of testing on skills learning. *Med Educ* 2009;43:21-7.
- Clementsen P, Annema J, Konge L, et al. Lung cancers and mediastinal tumors. In: Deutsch JC, Banks MR, editors. Gastrointestinal Endoscopy in the Cancer Patient. 1st ed. New Jersey: Wiley-Blackwell; 2013 pp. 345-54.
- Vilmann P, Saftoiu A. Endoscopic ultrasound-guided fine needle aspiration biopsy: Equipment and technique. J Gastroenterol Hepatol 2006;21:1646-55.
- Cook DA, Hatala R, Brydges R, *et al*. Technology-enhanced simulation for health professions education: A systematic review and metaanalysis. *JAMA* 2011;306:978-88.
- Stather DR, MacEachern P, Chee A, et al. Wet laboratory versus computer simulation for learning endobronchial ultrasound: A randomized trial. Can Respir J 2012;19:325-30.
- Stather DR, Lamb CR, Tremblay A. Simulation in flexible bronchoscopy and endobronchial ultrasound: A review. J Bronchology Interv Pulmonol 2011;18:247-56.

- Konge L, Annema J, Clementsen P, et al. Using virtual-reality simulation to assess performance in endobronchial ultrasound. *Respiration* 2013;86:59-65.
- Stather DR, Maceachern P, Rimmer K, *et al.* Validation of an endobronchial ultrasound simulator: differentiating operator skill level. *Respiration* 2011;81:325-32.
- Polkowski M, Larghi A, Weynand B, et al. Learning, techniques, and complications of endoscopic ultrasound (EUS)-guided sampling in gastroenterology: European Society of Gastrointestinal Endoscopy (ESGE) Technical Guideline. *Endoscopy* 2012;44:190-206.
- 11. Konge L, Vilmann P, Clementsen P, *et al.* Reliable and valid assessment of competence in endoscopic ultrasonography and fine-needle aspiration for mediastinal staging of non-small cell lung cancer. *Endoscopy* 2012;44:928-33.
- 12. Davoudi M, Colt HG, Osann KE, *et al.* Endobronchial ultrasound skills and tasks assessment tool: Assessing the validity evidence for a test of endobronchial ultrasound-guided transbronchial needle aspiration operator skill. *Am J Respir Crit Care Med* 2012;186:773-9.
- Kemp SV, El Batrawy SH, Harrison RN, et al. Learning curves for endobronchial ultrasound using cusum analysis. *Thorax* 2010;65:534-8.
- 14. Steinfort DP, Hew MJ, Irving LB. Bronchoscopic evaluation of the

mediastinum using endobronchial ultrasound: A description of the first 216 cases carried out at an Australian tertiary hospital. *Intern Med J* 2011;41:815-24.

- Konge L, Annema J, Vilmann P, et al. Transesophageal ultrasonography for lung cancer staging: Learning curves of pulmonologists. J Thorac Oncol 2013;8:1402-8.
- Tournoy KG, Annema JT, Krasnik M, *et al.* Endoscopic and endobronchial ultrasonography according to the proposed lymph node map definition in the seventh edition of the tumor, node, metastasis classification for lung cancer. *J Thorac Oncol* 2009;4:1576-84.
- Fujiwara T, Yasufuku K, Nakajima T, et al. The utility of sonographic features during endobronchial ultrasound-guided transbronchial needle aspiration for lymph node staging in patients with lung cancer: A standard endobronchial ultrasound image classification system. *Chest* 2010;138:641-7.

How to cite this article: Konge L, Colella S, Vilmann P, Clementsen PF. How to learn and to perform endoscopic ultrasound and endobronchial ultrasound for lung cancer staging: A structured guide and review. Endosc Ultrasound 2015;4:4-9.

Source of Support: Nil. Conflict of Interest: None declared.